### CASE REPORT

# **Amoebic Liver Abscess in Newly Detected HIV Infection**

Hardik Patel<sup>1</sup>, Virendra C. Patil<sup>1\*</sup>, Akshay Kulkarni<sup>1</sup>, Amol Bhoite<sup>2</sup>

Department of Medicine, <sup>2</sup>Department of Radiology, Krishna Institute of Medical Sciences, Karad415110 (Maharashtra) India

### **Abstract:**

Amoebic Liver Abscess (ALA) is a most common extraintestinal manifestation of amoebiasis which is most commonly present with high grade fever with right upper quadrant abdominal pain. Here we present a case of 32 year male patient newly diagnosed as People Living with HIV/AIDS (PLHIV) with ALA. Patient was treated with Metronidazole (500 mg 8 hourly) and therapeutic drainage.

**Keywords:** Amoebic liver abscess, People Living with HIV/AIDS

### **Introduction:**

Liver abscesses are divided into pyogenic and amoebic liver abscess. Amoebiasis is an infection caused by intestinal protozoa Entamoeba histolytica (E. histolytica). E. histolytica was first described by Losch in 1875 [1]. About 90% of patients are asymptomatic and remaining 10% show variety of clinical syndromes. Amoebic Liver Abscess (ALA) is the most common extraintestinal manifestation of amoebiasis. ALA usually presents as an acute illness with right upper quadrant pain, fever and tender hepatomegaly. Poor hygiene, malnutrition, immunosuppression and oral anal sexual practise increases risk for developing ALA [2]. Patients with Human Immunodeficiency Virus (HIV) represent one of the highest risk for invasive amoebiasis. HIV infected patients with invasive amoebiasis are predominantly men who have sex with men [3].

## **Case Report:**

A 32 year old male patient was admitted with complains of high grade fever which was intermittent in nature and right upper quadrant abdominal pain since 15 days. Patient also had weight loss of about 5 kg in the previous one month. There was no history of cough, night sweats, loose stools, vomiting and headache. On admission, patient was febrile, vitals were stable with tender hepatomegaly. Laboratory parameters at the time of admission are shown in Table 1.

Patient underwent non invasive imaging. Ultrasound (USG) abdomen showed poorly defined hypoechoic lesion  $(3.3 \times 4.8 \text{ cm})$  with irregular, lobulated hyperechoic margins and Contrast Enhanced Computed Tomography (CECT) abdomen had hypodense oval lesion measuring  $(4.5 \times 4 \times 4.1 \text{ cm})$  in segment IVa of liver with enlarged liver (15.7 cm).

Patient underwent ultrasound guided percutaneous drainage of solitary liver abscess with all aseptic precautions and informed written consent. Around 60 ml of abscess fluid was removed and examined for cytology, staining and Adenosine Deaminase (ADA). (Table 2) Subsequently patient's serum IgG level for amoeba was sent which was positive for *Entamoeba histolytica* (value 5.85, ref. value < 0.90).

Table 1: Laboratory Parameters at Time of Admission		
Parameters	Value	
Haemoglobin	13.4 g/dl	
Total Leukocytes Count	11200/ul	
Platelet Count	165000/cumm	
Prothrombin Time (PT), International Normalised Ratio( INR)	1.3	
Urine examination	Normal	
Erythrocyte Sedimentation Rate (ESR)	70 mm/hr	
Rapid Malaria Test (RMT)	Negative	
Dengue Serology (NS1 antigen, IgM & IgG antibody)	Negative	
WIDAL	Negative	
Blood sugar level	88 mg/dl	
Blood urea	43 mg/dl	
Serum creatinine	0.7 mg/dl	
Serum sodium	137 mEq/L	
Serum potassium	4.6 mEq/L	
Liver Function Test (LFT)	Normal	
Serum Albumin	3.3 g/dl	
HIV ELISA	Reactive	
HbsAg, HCV ELISA	Non reactive	
CD4 count	215 cells/microlitre	

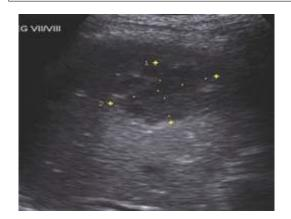

Fig. 1a: USG Abdomen

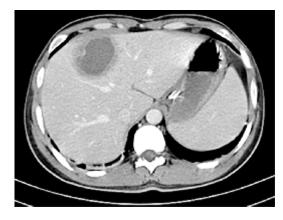

Fig. 1b: CECT Abdomen

Table 2: Abscess Fluid Examination		
Investigation	Value	
Cell cytology	TLC 6500 (N 65, L 35)	
KOH mount	Negative for fungal elements	
Adenosine Deaminase (ADA)	6.59 (normal)	
Ziehl-Neilsen (ZN) stain	Negative	
Culture	Sterile	

Patient was diagnosed as having ALA and HIV infection. Patient was treated with IV Metronidazole 500 mg 8 hourly and Ceftriaxone 1g 12 hourly for 10 days and percutaneous ultrasound guided therapeutic abscess drainage (around 60 ml) with informed and written consent. Patient's fever and abdominal pain subsided after 48 hours of starting metronidazole and improved significantly. On discharge patient was prescribed Anti Retroviral Therapy (ART) and Tablet Iodoquinol (650 mg 8 hourly for 20 days and was asymptomatic on follow up after 1 month.

## **Discussion:**

ALA develops in 10% of patients who develop amoebiasis. ALA is more commonly seen in young adults [3]. ALA usually presents with fever and right upper quadrant pain but sometimes it can be presented with right shoulder pain. ALA most commonly presents over right lobe of liver as a single solitary lesion. Wu *et al.* had reported diagnostic criteria for ALA which is shown in Table 3. Our patient had high grade fever with right upper quadrant pain and imaging study showed abscess with serology positive for *E. histolytica*. Studies showed use of Metronidazole (750 mg 8 hourly) with Iodoquinol (650 mg 8 hourly) for treating ALA [6].

Shuian *et al.* noted that those causative organisms are same in both HIV infected patient and non HIV patient for developing liver abscesses. It is believed to be dysregulation of T cell activity in patient with HIV for developing ALA. Study also showed that clinical feature is same in both group patients [3].

Table 3: Criteria for Diagnosis of ALA		
Clinical symptoms like fever, chills and abdominal pain		
Radiological findings of liver abscess on ultrasound or computed tomography		
Serology positive for E. Histolytica		
Negative bacterial culture of liver abscess aspirate		
Response to Metronidazole		
History of travel to endemic area		

In a study by Wiwanitkiton, 62 patients with HIV infection had shown less frequently fever and abdominal pain occurred with lower WBC count, AST and ALT levels (due to reduced inflammatory response related to HIV) and high IHA titre noted[4]. Studies done on CD4 count in HIV infected patient having ALA shows range of CD4 count between 14 to 798/ul but in 95% of patients CD4 count is between 200 to 349/ul [3,4]. In our case CD4 count was 215/ul. A study by Wuerz et al. on review of ALA for clinicians in nonendemic setting reported that serologic test by enzyme linked immunosorbent assay has a sensitivity of 94% and specificity of 95%. They also reported gold standard treatment for ALA which consists of Metronidazole (750 mg 8 hourly) for 7 to 10 days followed by luminal amebicide [7]. Wuerz et al. had given differential points between ALA and pyogenic liver abscess which were similar to those given by Wiwanikit [4, 7] (Table 4).

The most common complication of ALA is pleuropulmonary involvement which manifests as sterile effusion and rupture into pleural cavity. Other complications are rupture of abscess into peritoneum and pericardium. Cerebral involvement into ALA occurs in < 0.1% patients [1]. In our case patient was treated with Metronidazole (750 mg 8 hourly) and Ceftriaxone (1 gm 12 hourly). Patient improved well with above treatment and did not have any complication. Our patient was discharged on luminal antiamoebic (Iodoquinol 650 mg 8 hourly), anti retroviral therapy (Tenofovir 300 mg, Lamivudine 150 mg and Efavirenz 600 mg) and advised for regular follow up.

### **Conclusion:**

As ALA is the most common extraintestinal manifestation of amoebiasis which sometimes presents as only fever, hence one should keep in mind as a differential while evaluating Fever of Unknown Origin (FUO). ALA presents as initial manifestation for more than half of HIV infected patients. Hence one must screen for HIV in ALA. Early diagnosis and treatment in ALA has good prognosis. Preventive measures for amoebiasis include adequate sanitation and eradication of cyst carriage because an asymptomatic carrier may excrete up to 15 million cysts per day.

Table 4: Comparison between Amoebic and Pyogenic Liver Abscess

Parameters	Amoebic Liver Abscess	<b>Pyogenic Liver Abscess</b>
Sex	Males	No gender preference
Age at presentation	Young	Old
History of travel	Common	Uncommon
Underlying hepatobiliary condition	Uncommon	Common
Abscess	Single	Multiple
Hypoalbuminaemia	Common	Uncommon
Elevation of right hemidiaphragm	Common	Uncommon
Amoebic serology	Present	Absent

#### References

- Rajagopalan S, Langer V. Hepatic abscesses. Med J Armed Forces India 2012; 68(3):271-5.
- 2. Mathur S, Gehlot RS, Mohta A, Bhargava N. Clinical profile of amoebic liver abscess. *JIACM* 2002; 3(4):367-73.
- 3. Hsu MS, Hsieh SM, Chen MY, Hung CC, Chang SC. Association between amebic liver abscess and Human Immunodeficiency Virus infection in Taiwanese subjects. *BMC Infect Dis* 2008; 8:48.
- 4. Wiwanitkit V. A note on clinical presentation of amoebic liver abscess: an overview from 62 Thai patients. *BMC Fam Pract* 2002; 3:13.

- 5. Broz P, Jacob AL, Fehr J, Kissel CK. An unusual presentation of amoebic liver abscesses. *CMAJ* 2010; 182(16): 1755-7.
- 6. Wu KS, Tsai HC, Lee SS, Liu YC, Wann SR, Wang YH, *et al.* Comparison of clinical characteristics of amebic liver abscess in HIV infected and non HIV infected patients. *J Microbiol Immunol Infect*; 41(6): 456-61.
- 7. Wuerz T, Kane JB, Boggild AK, Krajden S, Keystone JS, Fuksa M, *et al.* A review of amoebic liver abscess for clinicians in a nonendemic setting. *Can J Gastroenterol* 2012; 26(10):729-33.

\*Author for Correspondence: Dr. Virendra C. Patil, Department of Medicine, KIMS Malkapur, Karad, Maharashtra- 415539 Email: virendracpkimsu@rediffmail.com Cell: 9665328390