

PDF hosted at the Radboud Repository of the Radboud University Nijmegen

The following full text is a publisher's version.

For additional information about this publication click this link.

<http://hdl.handle.net/2066/200366>

Please be advised that this information was generated on 2019-06-02 and may be subject to change.



Reply to the letter from Bhagirath et al.: Imaging for cardiac resynchronisation therapy requires cardiac magnetic resonance

U. C. Nguyễn^{1,2} · M. J. M. Cluitmans² · F. W. Prinzen¹ · C. Mihal³ · K. Vernooy^{2,4}

Published online: 7 November 2018
 © The Author(s) 2018

We thank Dr Bhagirath and co-authors for their knowledgeable comments on our study [1]. We agree that cardiac magnetic resonance imaging (CMR) has many applications that are relevant to cardiac resynchronisation therapy (CRT) implantation guidance. Indeed, as pointed out by Bhagirath and co-authors, a study from the London group [2] proposed coronary venous anatomy imaging by CMR. The same group also demonstrated the comprehensive use of computed tomography in selecting the optimal coronary vein for left ventricular lead placement by targeting regions of late mechanical activation and avoiding scarring [3].

The scope of our study was not to prove the superiority of one technique to the other. Instead, our study focused on sharing our clinical experience with coronary venous anatomy visualisation by computed tomography and comparing this with fluoroscopic angiography, as the latter technique is traditionally used in coronary venous anatomy delineation.

Many cardiac imaging modalities have been studied for left ventricular lead guidance and CRT response prediction with each having its own strengths and limitations. The utility of each technique may depend on its purpose. Both CMR and computed tomography indeed have the potential to image the coronary veins. CMR has the advantage of avoiding ionising radiation and is more commonly used in clinical practice for focal scar evaluation using delayed

enhancement and for functional analyses of the left ventricle using cine imaging. However, CMR has lower spatial resolution compared with computed tomography, which is a factor particularly relevant for the visualisation of small and delicate blood vessels [4].

Furthermore, a substantial number of CRT candidates already have existing pacing systems, and thus a contraindication for CMR. On the other hand, coronary venous computed tomography using contrast media may be contraindicated in patients with severe kidney impairment.

The future of image-guided CRT may not be a single imaging technique, but an integration of multiple modalities combining the strengths of multiple techniques. Key components in this process (and relevant for left ventricular lead guidance) include coronary venous anatomy, electrical or mechanical activation, and scar or viability delineation (Fig. 1). Each aspect may be assessed through

✉ U. C. Nguyễn
 u.nguyen@maastrichtuniversity.nl

¹ Department of Physiology, Cardiovascular Research Institute Maastricht (CARIM), Maastricht University Medical Center (MUMC+), Maastricht, The Netherlands

² Department of Cardiology, Cardiovascular Research Institute Maastricht (CARIM), Maastricht University Medical Center (MUMC+), Maastricht, The Netherlands

³ Department of Radiology & Nuclear Medicine, Cardiovascular Research Institute Maastricht (CARIM), Maastricht University Medical Center (MUMC+), Maastricht, The Netherlands

⁴ Department of Cardiology, Radboud University Medical Center, Nijmegen, The Netherlands

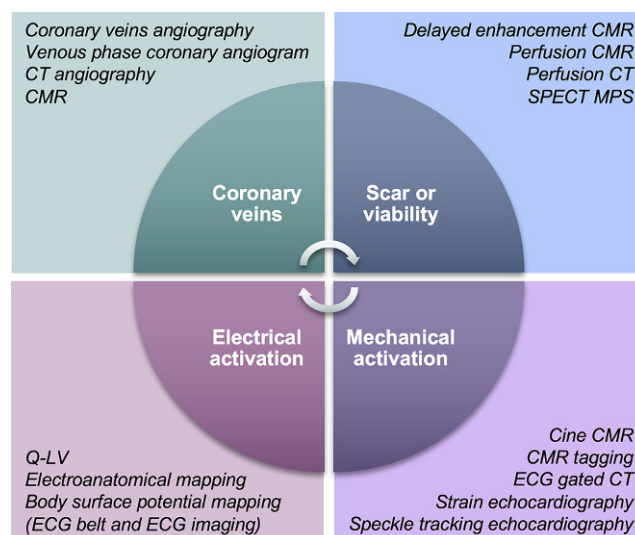

Fig. 1 Schematic overview representing the key components relevant for left ventricular lead placement including the imaging techniques that may evaluate these aspects (CMR cardiac magnetic resonance imaging, CT computed tomography, ECG electrocardiography, SPECT single-photon emission tomography, MPS myocardial perfusion scintigraphy, Q-LV intrinsic local electrical delay at the left ventricular lead)



different imaging techniques complementing each other to reach a common goal.

Open Access This article is distributed under the terms of the Creative Commons Attribution 4.0 International License (<http://creativecommons.org/licenses/by/4.0/>), which permits unrestricted use, distribution, and reproduction in any medium, provided you give appropriate credit to the original author(s) and the source, provide a link to the Creative Commons license, and indicate if changes were made.

References

1. Bhagirath P, Zweerink A, Allaart C, Götte M. Imaging for cardiac resynchronisation therapy requires cardiac magnetic resonance. *Neth Heart J*. 2018;26(9):422.
2. Shetty AK, Duckett SG, Ginks MR, et al. Cardiac magnetic resonance-derived anatomy, scar, and dyssynchrony fused with fluoroscopy to guide LV lead placement in cardiac resynchronization therapy: a comparison with acute haemodynamic measures and echocardiographic reverse remodelling. *Eur Heart J Cardiovasc Imaging*. 2013;14(7):692–9.
3. Behar JM, Rajani R, Pourmorteza A, et al. Comprehensive use of cardiac computed tomography to guide left ventricular lead placement in cardiac resynchronization therapy. *Heart Rhythm*. 2017;14(9):1364–72.
4. Chen YA, Nguyen ET, Dennie C, et al. Computed tomography and magnetic resonance imaging of the coronary sinus: anatomic variants and congenital anomalies. *Insights Imaging*. 2014;5(5):547–57.