

## PDF hosted at the Radboud Repository of the Radboud University Nijmegen

The following full text is a publisher's version.

For additional information about this publication click this link.

<http://hdl.handle.net/2066/193614>

Please be advised that this information was generated on 2019-06-02 and may be subject to change.

# Image enhancement technology in bronchoscopy: a prospective multicentre study in lung cancer

Erik H F M van der Heijden,<sup>1</sup> Piero Candoli,<sup>2</sup> Igor Vasilev,<sup>3</sup> Alessandro Messi,<sup>2</sup> Javier Pérez Pallarés,<sup>4</sup> Piotr Yablonskii,<sup>3</sup> Anna van der Vorm,<sup>1,5</sup> Olga C J Schuurbijs,<sup>1</sup> Wouter Hoefsloot<sup>1</sup>

**To cite:** van der Heijden EHF, Candoli P, Vasilev I, *et al*. Image enhancement technology in bronchoscopy: a prospective multicentre study in lung cancer. *BMJ Open Resp Res* 2018;**5**:e000295. doi:10.1136/bmjresp-2018-000295

Received 14 March 2018  
Revised 17 April 2018

## ABSTRACT

**Introduction** Patients with lung cancer may present with additional lesions in the central airways. Earlier studies have shown a relationship between vessel diameter, pattern and grade of malignancy. High-definition (HD+) bronchoscopy with image enhancement techniques (i-scan) detected more vascular abnormalities but correlation with pathology has not yet been established.

**Methods** In this investigator-initiated, randomised, controlled, crossover, multicentre study in patients with suspected lung cancer, a HD+ bronchoscopy was performed with i-scan1 and i-scan2 settings in random order. Biopsies, visual grade and vascular pattern classification were obtained by endoscopists and blinded evaluation.

**Results** In 107 patients, vascular patterns were classified in 48 tumours. Abrupt-ending vessels were predominantly found in squamous cell carcinoma but overall correlation between vessel pattern and histology was not significant ( $p=0.339$ ). Additional lesions were detected in 35 patients (33%) with a correlation between vessel pattern and high-grade (pre-)invasive lesions ( $p<0.001$ ). In 8.4% of the patients, relevant second lesions were detected which determined treatment and staging in 3% of all patients. Interobserver agreement was excellent for visual grading of the airway epithelium, but low for classifying vascular patterns. No significant detection rate difference was found by blinded and unblinded evaluation.

**Conclusion** HD+ bronchoscopy with i-scan image enhancement readily detects additional lesions. In one-third of all the patients, additional lesions were detected. Their vascular pattern correlates to pathology outcome, but the interobserver correlation for vascular pattern classification is low. These lesions were relevant in 8.4% and affected treatment and work-up in 3% of the cases.

**Trial registration number** NCT02285426; Results.

## INTRODUCTION

Bronchoscopy is one of the most important diagnostic procedures in lung cancer. This procedure not only aims to obtain a diagnosis but also renders important anatomical information. Furthermore, subtle changes in the airway epithelium and vascular patterns of the bronchial tree are clues to guide the endoscopist to the site of biopsy, help to

## Key messages

- ▶ Can bronchoscopes equipped with real-time per pixel image enhancement technology detect more lesions with subtle changes in epithelial vascular patterns in patients with lung cancer, is there a relation between vessel pattern and pathology of tumours and/or premalignant lesions and are these lesions clinically relevant?
- ▶ This study shows that high-definition bronchoscopy with real-time image enhancement detects additional separate lesions in one-third of all patients and shows that the classification of vascular pattern correlates with the grade of premalignant second lesions.
- ▶ This study also shows that the interobserver agreement for classification of these vascular lesions is low and that clinically relevant second lesions were detected in 8% of the cases and influenced treatment in 3%, underlining the role for routine endobronchial evaluation in all new patients with lung cancer and the need for training to classify vessel patterns better.

determine resectability or local treatment in case of centrally located lung cancer and is the only tool to detect multifocal premalignant disease.

Three meta-analyses showed diagnostic superiority of autofluorescence bronchoscopy (AFB) over routine white light bronchoscopy (WLB) in detecting premalignant lesions.<sup>1–3</sup> The superiority of AFB over WLB is especially significant in older studies using fiberoptic endoscopes. The use of video-endoscopes further improved detection in the AFB setting.<sup>4–6</sup> Yet AFB is not widely used and is available in a few specialised centres only. In the most recent guideline of the American College of Chest Physicians, the use of AFB is recommended ‘when available’.<sup>7</sup> Uncertainty on the natural history and the risk of progression from premalignant lesions to invasive carcinoma and the high rate of false positive



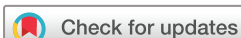

<sup>1</sup>Department of Pulmonary Diseases (614), Radboud University Medical Center, Nijmegen, The Netherlands

<sup>2</sup>Ospedale Umberto I, Viale Dante Alighieri, Ravenna, Italy

<sup>3</sup>Center of Thoracic Surgery, St-Petersburg Research Institute of TB and Thoracic Surgery, St Petersburg, Russia

<sup>4</sup>Hospital General Universitario Santa Lucia, Cartagena, Spain

<sup>5</sup>Technical Medicine Faculty, Twente University, Enschede, The Netherlands

## Correspondence to

Dr Erik H F M van der Heijden;  
erik.vanderheijden@radboudumc.nl

AFB findings further question its use.<sup>7</sup> However, AFB surveillance in a high-risk group appeared to significantly contribute in detecting new tumours in high-risk patients with known preinvasive lesions where 62% of the lung cancers were detected by AFB compared with 38% by CT.<sup>8</sup> In a time where endo-bronchial ultrasound (EBUS) often is being used as the first and sole diagnostic procedure in patients with suspected lung cancer, this finding may support the need for systematic bronchoscopic evaluation in all cases.

Alternatively, the use of filters transmitting only part of the white light (narrow band imaging (NBI)) has been shown to be of additional value to detect angiogenic squamous dysplasia (as a precursor for invasive tumours)<sup>9–11</sup> and was reported to be approximately equal to (video-)AFB in terms of sensitivity and had slightly better specificity.<sup>12,13</sup> The type of vascular pattern was also related to histological subtype; dotted vessels correlated to adenocarcinoma (AC) and abrupt vessel endings to squamous-cell carcinoma (SqCC).<sup>13</sup>

Through technological improvement, new imaging techniques have become available in the form of high-definition (HD+) bronchoscopy. In combination with an improved video processor, this HD+ bronchoscope offers postprocessing real-time image enhancement (i-scan technology).<sup>14</sup> In different settings, per pixel real-time adjustments can be made improving visualisation of minute changes in the epithelial layer (surface enhancement (SE)) and modify the colour spectrum (tone enhancement (TE)). In an earlier exploratory study, we found that HD+ bronchoscopy with i-scan image enhancement detected significantly more sites with abnormal and suspicious vascular patterns compared with routine WLB, AFB and HD+ bronchoscopy.<sup>15</sup> In the evaluation of the gastrointestinal tract, real-time image enhancement has been shown to improve diagnostic yield.<sup>16</sup> What the impact is of this i-scan technique with HD+ videobronchoscopy on the diagnostic performance is unknown. We hypothesise that image enhancement technology increases detection rate of synchronous lesions.

In this prospective investigator-initiated multicentre study, we therefore aim to investigate the diagnostic performance in daily clinical use of HD+ bronchoscopy, with or without SE or TE and relate visual imaging to biopsy outcome of all detected sites with abnormal and/or suspicious vascular patterns in patients with suspected lung cancer. Furthermore, this study aims to determine if these findings as a result of systematic evaluation of the central airways influence clinical work-up or choice of treatment.

## METHODS

### Design

This study is an investigator-initiated, randomised, biopsy-controlled, crossover, multicentre study. Each patient served as its own control for pathology outcome and for

blinded versus unblinded interobserver agreement analysis.

### Patients and procedure

Patients with suspected lung cancer and an indication for diagnostic bronchoscopy following the local guidelines were included in four participating medical centres: Hospital Umberto I, Ravenna, Italy; St-Petersburg Research Institute of TB and Thoracic Surgery, Saint-Petersburg, Russia; Hospital Universitario Santa Lucia, Murcia, Spain; and Radboudumc, Nijmegen, the Netherlands. Exclusion criteria were ASA physical status  $\geq 4$ , age  $< 18$  years, bleeding disorders, indication for the continued use of anticoagulant therapy, known allergy for lidocaine, known pulmonary hypertension, recent and/or uncontrolled cardiac disease, comprised upper airways, prior radiotherapy involving central airways, pregnancy and inability to consent. Patients were included from October 2014 until December 2016.

### Study procedure

Patients underwent bronchoscopy investigating the entire bronchial tree with the use of local anaesthesia and type of sedation in accordance with local protocol. All bronchoscopies were performed using the HD+ bronchoscope EB-1990i (Pentax, Japan) in combination with the EPK-I series processors (EPK-i7000, EPK-i5000 or EPK-I, Pentax). Three different imaging modes were used as described earlier (see [figure 1](#)): HD+ (settings: brightness +0 average, redness 0, enhancement level +4, SE +0, TE off, colour enhancement off, noise reduction low); i-scan 1=HD+SE (HD with SE settings: brightness +0 average, redness 0, enhancement level +4, SE +4, TE off, colour enhancement off, noise reduction low); and i-scan-2=HD+SE+TE (HD with SE and TE; settings: brightness +1 average, redness 0, enhancement level +4, SE +4, TE on, colour enhancement off, noise reduction low).<sup>15</sup>

The order of different modes was randomised to avoid scope-induced and/or cough lesion bias. Videos were made for each mode and stored without patient identification information.

Tissue biopsies were taken from the tumour site and all sites with vascular abnormalities detected by the unblinded bronchoscopist after changing to a normal bronchoscope with a larger working channel. In addition, tissue biopsies from a normal secondary carina on the contralateral site were taken as a control sample when vascular lesions were detected and biopsied. New biopsy forceps were used for each anatomically different location to avoid cross-contamination. The gold standard was histology of biopsies graded according to the WHO International Histological Classification of Tumours.<sup>17</sup>

All videos were reviewed separately by four experienced investigators (EHFMvdH, WH, OCJS and AvdV) in random order and blinded for initial classifications and patient outcome. The central airway epithelial abnormalities were



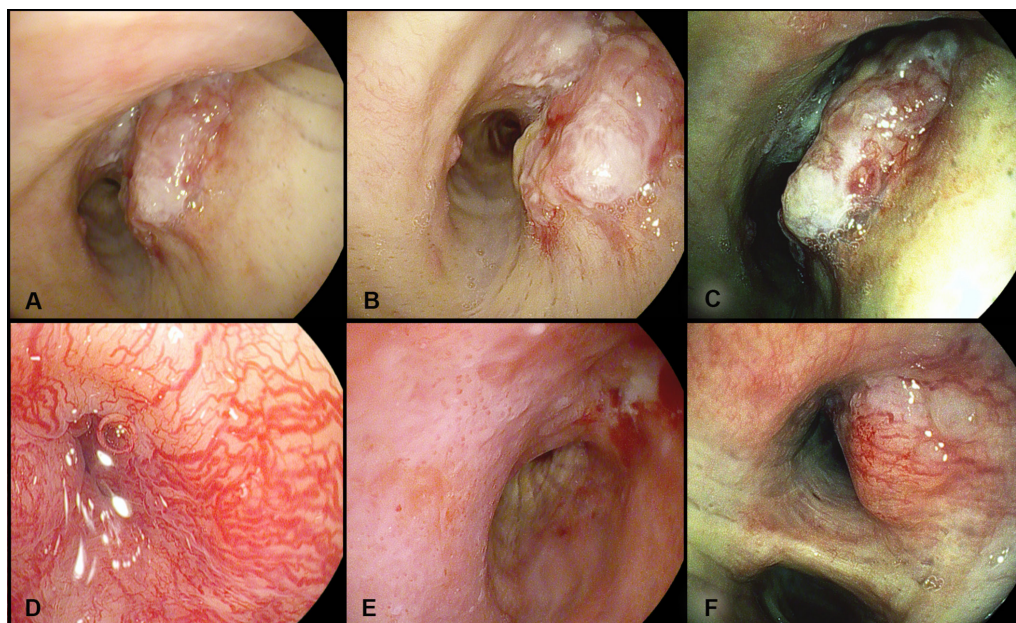

**Figure 1** Sample figures of typical bronchoscopy findings illustrating the effect of i-scan image enhancement technique and differences in vascular patterns. (A–C) A centrally located squamous cell carcinoma in the right main stem bronchus with high-definition bronchoscopy (A), surface enhancement (i-scan1, B) and the combination of surface and tone enhancement (i-scan 2, C). (D–F) Different vascular patterns are illustrated. (D) Tortuous or spiral vessels, (E) dotted vessels and (F) abrupt ending vessels.

visually classified individually by both the bronchoscopist and the blinded readers of the video's following the scoring system categorised as normal, abnormal, suspicious and tumour.<sup>5 12</sup> In this scoring system, the following definitions were used: abnormal is defined as visible area of erythema, swelling and/or thickening of mucosa, airway inflammation, fibrosis, trauma or granulation tissue. Suspicious was scored when nodular, polypoid lesions, irregular mucosa and/or focal thickening of subcarina was present. Tumour is defined as a visible endobronchial tumour and normal as the absence of any of the above.<sup>5 12</sup> Vascular abnormalities are scored on vascular pattern following the Shibuya descriptors: tortuous, dotted and abrupt ending vessels (figure 1).<sup>11 13</sup> This Shibuya classification was slightly modified; for this study, spiral and tortuous vessel patterns were grouped as one since differences between these two categories are difficult to define.

### Statistical analysis

With an estimated prevalence of additional lesions in 50% of the patients,<sup>12 13 15</sup> the power analysis indicated that 130 patients were needed for this diagnostic study.

Patient characteristics are given in means (SD) for continuous variables and in percentages or counts for categorical variables. Fisher's exact tests (two-sided) cross-tabulation tests were used to investigate the correlation between prospectively assessed tumour sites and the found vascular lesions, and their histological outcome. Cohen's kappa concordance was calculated to assess the interobserver agreement between prospectively (unblinded) and retrospectively (blinded) detected tumours and vascular lesions' grading and classification. Wilcoxon signed-rank

tests were used to evaluate differences between different image enhancement techniques in the blinded evaluation. Analyses were performed using STATA/SE V.11.2 software (Stata), and  $p < 0.05$  was considered statistically significant.

## RESULTS

### General findings

Of 294 potentially eligible patients, 134 patients were randomised and included in this study. From these, 8 patients had an incomplete dataset, 14 were shown to have a benign disease and 5 were diagnosed with a malignant tumour other than lung cancer (singular cases of melanoma, liposarcoma, mesothelioma, lymphoma and papillary adenoma). As a result, 107 patients with proven lung cancer were analysed (figure 2). Their baseline characteristics are summarised in table 1.

Most lung cancers were located in the upper lobes, and based on imaging, suspected stage III lung cancer was most prevalent at the moment of bronchoscopy. The majority of bronchoscopies were performed under propofol sedation or general anaesthesia (respectively 36% and 26%) or moderate sedation using  $4.7 \pm 0.4$  mg of midazolam (23%). In 14% of the cases, no sedation was used. In 27% of the procedures, fluoroscopy guidance was used. The average study procedure time was  $11 \pm 0.8$  min (table 1). Complications were reported in 10 cases: 5 patients needed local application of topical vasoconstrictive agents; no severe bleeding or pneumothoraxes were reported (table 1). The visual grading and pathology outcome are summarised in tables 2 and 3; SqCC and AC were most frequently diagnosed. Control biopsy specimens were obtained when vascular lesions were detected. The pathology results from



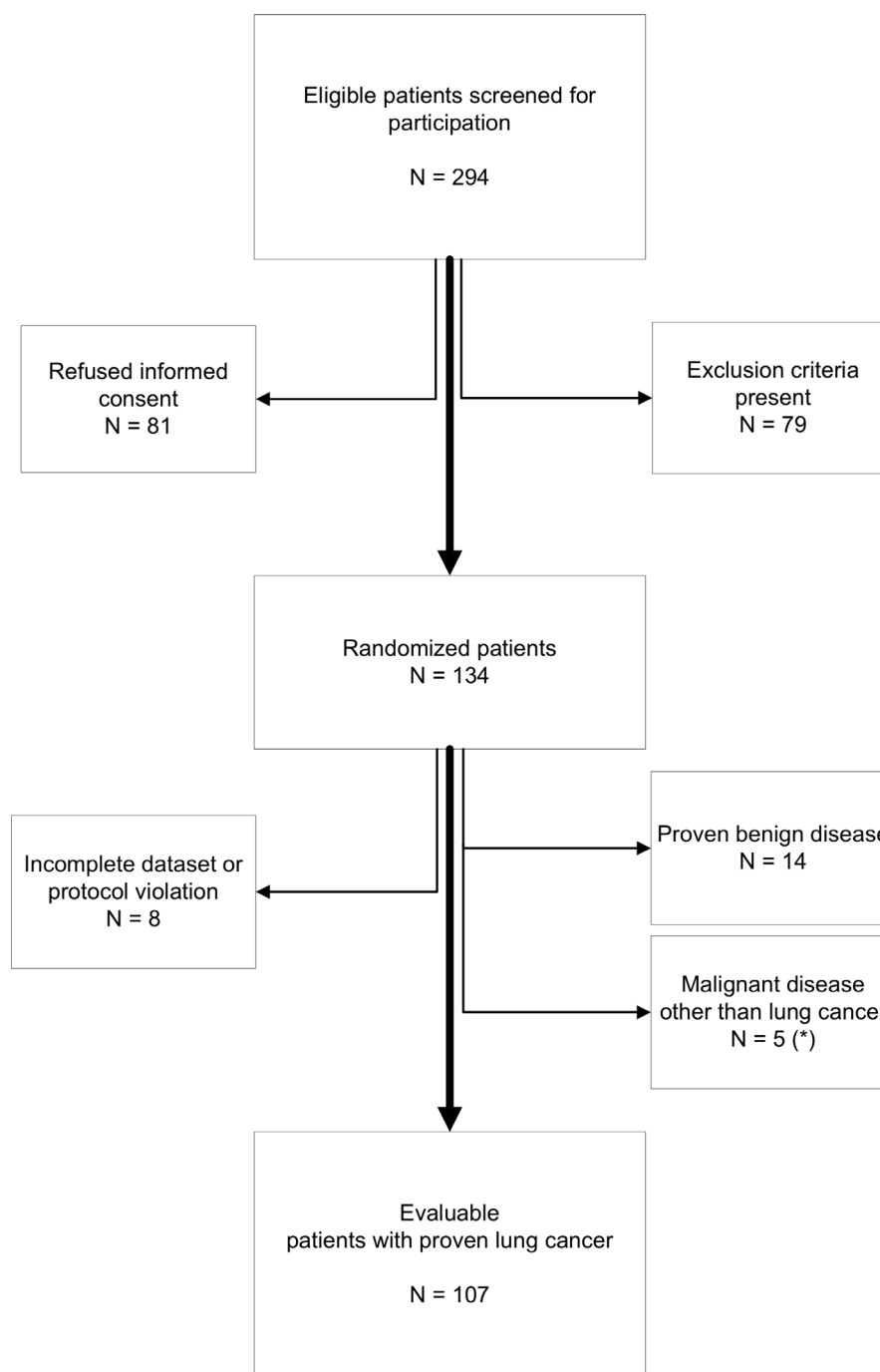

**Figure 2** Consort diagram i-scan multicentre trial NCT02285426 (clinicaltrials.gov). \*The non-lung cancer diagnosis found metastasis of melanoma, metastasis of liposarcoma, malignant mesothelioma, pulmonary lymphoma localisation and a papillary adenoma. The most frequently found reason for exclusion in the screened patients was an alternative explanation found by CT or positron emission tomography scan for the presumed lung cancer suspected on chest X-ray on referral and prior radiotherapy treatment involving the central airways.

these control biopsy sites showed normal epithelium in 62%, inflammation in 36% and squamous metaplasia in 2% of the samples (table 3).

#### HD bronchoscopy visual grade and vascular pattern characterisation of target tumour area

In the 107 patients with lung cancer, the tumour target area was judged normal in 40 cases by the (unblinded)

bronchoscopist, which indicates parenchymal localisation of the tumour beyond the visible part of the central airways and the subsegmental bronchi. In 56 cases, the target area was classified as tumour, and in 7 cases the epithelial surface in the target area was classified as suspicious (table 2). In the tumour target area, 48 vascular patterns were scored, abrupt ending vessels were most frequently reported (n=27, 56%) followed by dotted vessels (n=11,

**Table 1** baseline characteristics i-scan multicentre study

Baseline characteristics, n=107	N	%
Age (median; range 23–85 years)	67	
Gender (female:male)	32:75	30:70
Performance status		
ECOG 0	43	40
ECOG 1	50	47
ECOG 2	12	11
ECOG 3	1	1
Preprocedure evaluation (available imaging prior to bronchoscopy)		
CT thorax		92%
PET-CT		76%
Localisation tumour target lesion		
LUL	30	28
LLL	9	8
RUL	45	42
ML	10	9
RLL	18	17
Clinical TNM stage (v7) prior to bronchoscopy		
Ia	16	15
Ib	8	8
IIa	10	9
IIb	3	3
IIIa	40	37
IIIb	7	7
IV	23	22
Bronchoscopy details		
Sedation for bronchoscopy		
None	15	14
Midazolam (mean dose: 4.72±0.4 mg, range 1.3–9.0 mg)	25	23
Propofol	39	36
General anaesthesia	28	26
Study procedure time (min)	11±0.8	
Use of fluoroscopy	29	27
Complications		
Haemorrhage needing topical agents	5	4.7
Severe haemorrhage	0	0
Dyspnoea	1	0.9

ECOG, Eastern Cooperative Oncology Group; LLL, left lower lobe; LUL, left upper lobe; ML, middle lobe; PET, positron emission tomography; RLL, right lower lobe; RUL, right upper lobe; TNM, tumour, node, metastases.

23%) and spiral or tortuous vessel (n=10, 21%, [figure 1](#), [table 2](#)). No clear correlation could be detected between vascular pattern and histology outcome in the entire group (p=0.339, [table 4](#)). When focusing on the AC versus SqCC,

**Table 2** High-definition bronchoscopy findings<sup>5 11–13</sup>

Bronchoscopy outcome	Target tumour		Secondary lesions	
	N	%	N	%
<i>Visual grade</i>				
Normal	40	37	4	8
Abnormal	3	3	35	69
Suspicious	7	7	9	18
Tumour	56	52	3	6
<i>Vascular pattern</i>				
Spiral/tortuous vessel pattern	10	21	38	76
Dotted vessels	11	23	9	18
Abrupt ending vessels	27	56	3	6

Definitions for visual grade and vascular pattern described in 'Methods' section and in refs.<sup>5 11–13</sup>

abrupt ending vessels were more often detected in SqCC but no significant correlation was reached between vascular pattern and subtype of NSCLC (p=0.116).

#### HD bronchoscopy visual grade and vascular pattern characterisation of central airways

Besides the tumour targets, 51 additional lesions were detected in 35 patients by the bronchoscopist not detected by the CT and/or positron emission tomography (PET) scans. In 22 patients, one additional lesion was detected; in 10 patients two, and in 3 patients three additional, anatomically separated, lesions.

The visual grade classification of these lesions was graded as normal in 4 cases, abnormal in 35, suspicious in 9 and as tumour in 3 cases ([table 2](#)). Pathology outcome of the additional lesions detected is available for all 51 lesions and listed in [table 3](#), and vascular pattern characterisation is reported in 50 lesions ([table 2](#)).

Pathology outcome was grouped in two categories: normal to moderate dysplasia (low-risk/normal) and severe dysplasia to invasive carcinoma (high-risk/invasive). A significant correlation was found between vascular pattern and outcome (p<0.001, [table 5](#)). Non-target lesions with spiral/tortuous vessel pattern were significantly more frequent in the benign group whereas abrupt ending vessels were only detected in the high-grade dysplasia to invasive carcinoma group.

#### Correlation between blinded and unblinded evaluation and differences between image enhancement settings

As described in the 'Methods' section, the bronchoscopist responsible for the diagnostic procedure inspected the bronchial tree with all three imaging modes in random order (to avoid systematic scope lesions) and subsequently sampled all abnormal lesions and performed all diagnostic procedures as indicated and following local protocol. Four readers blinded for all patient and

**Table 3** Bronchoscopy pathology outcome

Bronchoscopy pathology outcome	Target tumour		Secondary lesions		Control biopsies	
	N	%	N	%	N	%
Pathology outcome	107		51		53	
Normal	–	–	15	29	33	62
Inflammation	–	–	17	33	19	36
Hyperplasia	–	–	2	4	–	–
Squamous metaplasia	–	–	3	6	1	2
Mild dysplasia	–	–	3	6	–	–
Moderate dysplasia	–	–	0	0	–	–
Severe dysplasia	–	–	1	2	–	–
CIS	–	–	1	2	–	–
Invasive carcinoma	107	100	9	18	–	–
NSCLC—SqCC	43	40	1	2	–	–
NSCLC—AC	39	36	7	14	–	–
NSCLC—LCNOS	5	5	–	–	–	–
LCNEC	2	2	–	–	–	–
SCLC	11	10	–	–	–	–
Typical carcinoid	6	6	–	–	–	–
Mucoepidermoid cell carcinoma	1	1	–	–	–	–
LGSDC*	–	–	1	2	–	–

\*Published as case report.<sup>18</sup>

AC, adenocarcinoma; CIS, carcinoma in situ; LCNEC, large cell neuroendocrine carcinoma; LCNOS, large cell not otherwise classified; LGSDC, low-grade salivary duct cell carcinoma; NSCLC, non-small cell lung cancer, SCLC, small cell lung cancer; SqCC, squamous cell carcinoma.

procedure-related information retrospectively analysed the videos of the bronchoscopy in random order and scored all abnormalities independently.

The interobserver analysis summarised in table 6 shows excellent correlation on the visual grade classification (Cohen's kappa >0.6) for all imaging modalities and poor to moderate correlation on the vascular pattern classification (Cohen's kappa >0.2, table 6).

**Table 4** Correlation between vascular pattern and pathology outcome of the target tumour lesions (n=48 lesions with vascular patterns classified)

Target tumour vascular lesions (n=48)	Vascular pattern		
	Spiral/tortuous	Dotted	Abrupt ending
Pathology outcome			
Adenocarcinoma	5	4	4
Squamous cell carcinoma	3	4	14
LCNOS	1	1	1
SCLC	1	2	4
Typical carcinoid	0	0	4

Fisher's exact testing is not significant:  $p = 0.339$ . No vascular pattern classification available of the mucoepidermoid cell carcinoma (n = 1) and LCNEC's (n = 2).  
LCNEC, large cell neuroendocrine carcinoma; LCNOS, large cell not otherwise classified; SCLC, small cell lung cancer.

In the blinded evaluation, less lesions were reported using SE imaging mode (i-scan1,  $p=0.0353$ , table 7) and significantly more vascular lesions using SE+TE imaging mode (i-scan2,  $p=0.0050$ ) were reported compared with the HD setting. Visual grade classification was not different between the different settings. Overall the total number of lesions detected with visual grading and vascular pattern classification was not significantly different between blinded and unblinded reading ( $p=0.0631$  and  $0.1489$ , respectively).

#### Clinical impact of detected additional lesions

In 11 lesions found in nine patients (21.6% and 8.4%, respectively), a clinically relevant diagnosis was obtained

**Table 5** Correlation between vascular pattern and pathology outcome of second, anatomically separated lesions detected (n=48 classified lesions)

Secondary vascular lesions (n=51)	Vascular pattern		
	Spiral/tortuous	Dotted	Abrupt ending
Pathology outcome			
Normal – Moderate dysplasia	36	4	0
Severe dysplasia – Invasive carcinoma	3	5	3

Fisher's exact testing shows a significant relation;  $p = 0.000$ .

**Table 6** Cohen's kappa interobserver agreement ( $\pm$ SE)

	HD+		SE (i-scan1)		SE+TE (i-scan2)	
	Kappa	P values	Kappa	P values	Kappa	P values
Visual grade	0.616 $\pm$ 0.073	0.0000	0.631 $\pm$ 0.078	0.0000	0.683 $\pm$ 0.094	0.0000
Vascular pattern	0.261 $\pm$ 0.084	0.0010	0.228 $\pm$ 0.101	0.0119	0.303 $\pm$ 0.071	0.0000

HD+, high-definition bronchoscopy; SE, surface enhancement; TE, tone enhancement.

from an anatomically distinct location. Pathology outcome in these lesions ranged from severe dysplasia (n=1) to invasive malignancies (AC (n=7), SqCC (n=1), carcinoma in situ (n=1) and low-grade salivary duct cell carcinoma (n=1))<sup>18</sup> (table 3). In two patients, this finding resulted in additional treatments with curative intent, in one patient proof of stage IV due to contralateral pulmonary metastasis was obtained preventing additional diagnostic procedures. In the remaining six patients, tumour, node, metastases (TNM) stage was influenced but disease stage not altered, mostly since stage IV disease was diagnosed based on extrapulmonary metastases. Details of these individual patient characteristics and findings are listed in table 8.

## DISCUSSION

This investigator-initiated, randomised, controlled, cross-over, multicentre study shows that i-scan image enhancement technology in diagnostic bronchoscopy readily detects vascular patterns in airway epithelial layer. In this study, approximately half of the patients presented with endobronchial visible tumours. Additional lesions were detected with HD+ bronchoscopy and image enhancement techniques in one-third of all patients. From these detected lesions, 22% had a clinical relevant pathology outcome, potentially influencing treatment. These lesions were found in 8.4% of the patients and altered treatment or prevented additional procedures in 3%. A significant correlation was found with pathology outcome and independently classified vascular pattern for additional lesions. Abrupt ending vessels and dotted vessel patterns are indicative for high-grade preinvasive or invasive malignancy. Characterisation of the vascular patterns on the visible tumours did not reach significance to differentiate but abrupt ending vessels were more frequently found in SqCC.

Zaric found a correlation between dotted vessels and AC, and abrupt ending and tortuous vessels and SqCC

in 65 patients with endobronchially visible tumours using NBI.<sup>13</sup> Our study confirms that in SqCC abrupt ending vessels are more frequently found but dotted vessels were equally scored in AC and SqCC. Compared with the study by Zaric,<sup>13</sup> our group with visible NSCLC's was smaller since we studied all patients with suspected lung cancer and did not limit inclusion to central tumours only. Furthermore, we had a relatively high number of carcinoids and small cell carcinomas which may explain this discrepancy. Another explanation may be that all earlier studies used a consensus-based classification of vascular patterns whereas in our study experienced bronchoscopists independently classified the found patterns (unblinded using all image enhancement settings in random order per patient at the different study centres and blinded in randomised order in the central reading). The low interobserver agreement for classification of vascular patterns (kappas of 0.23–0.26) shows that agreement in classification is poor despite the experience level. This may be caused by the fact that often some parts of the tumour appear to have mixed vascular patterns. Possibly only extreme presentations with singular dotted or abrupt ending vessels are more easily classified and mixed patterns are likely to be judged as tortuous or spiral types. To avoid human error in classification, an automated algorithm may be useful but this will require a very large dataset of images with known pathology outcome. The present dataset does not allow such an automated evaluation (unpublished observation). There is no principal technological argument in favour or against superiority of NBI or i-scan over the other. Although in pulmonology more studies have been published using NBI compared with i-scan, in gastroenterology i-scan technology has been widely established as a tool for optical diagnosis.<sup>16</sup>

The detection of additional lesions is clinically relevant. In one-third of the patients with suspected lung cancers, additional lesions were detected. In our study in 8.4% of

**Table 7** Wilcoxon signed-rank test i-scan1 and i-scan2 compared with high-definition (HD+) bronchoscopy and blinded randomised evaluation compared with unblinded primary evaluation in randomised order

	SE (i-scan1) vs HD+		SE+TE (i-scan2) vs HD+		Blinded vs unblinded	
	Z	P values	Z	P values	Z	P values
Visual grade	1.092	0.2747	-0.031	0.9755	-1.859	0.0631
Vascular pattern	2.105	0.0353	-2.807	0.0050	-1.443	0.1489

SE, surface enhancement; TE, tone enhancement.



**Table 8** Detailed patient characteristics and bronchoscopy findings of patients with clinically relevant second lesions (severe dysplasia or worse at second, anatomical separate location)

Patient code	Age	Sex	Imaging-based cTNM	Target tumour location/VG/VP	Pathology target tumour	Second lesion location/VG/VP	Pathology outcome second lesion	Third lesion location/VG/VP	Pathology outcome third lesion	Initial treatment target tumour	Additional or altered treatment; effect on cTNM
Nij10	67	m	cT2aN1M0	RB9/t/ae	SqCC	LC1/s/d	LGSDC	-	-	Lobectomy RLL; pT2a pN1 cM0 SqCC	Local endobronchial resection+follow-up
Nij12	63	m	cT2bN2M1b	RB2/t/s	AC	RC1/a/s	AC	-	-	Chemotherapy	None (proven distant bone metastasis); upstaging to cT3
Nij13	58	m	cT2aN1M1b	LB1/t/s	AC	LB4/a/s	AC	-	-	Chemotherapy	None (proven distant bone metastasis); upstaging to cT3
Nij17	72	m	cT3N0M0	RIB/t/ae	SqCC	LC2/a/d	Severe dysplasia	-	-	Radiotherapy right-sided tumour	Local treatment LC2+follow-up
Nij28	54	f	cT3N2M1b	RB8/n/x	AC	RC1/t/ae	AC	LMB/s/d	AC	Chemotherapy	None (LAG metastasis proven with EUSb); upstaging to cT4 and cM1a
Nij54	73	m	cT3N2M1a	RB8/t/d	AC	RC1/s/ae	AC	-	-	Chemotherapy	None (pleural metastases proven); upstaging to cT4
Nij79	61	m	cT4N3M1b	RB2/t/d	AC	LMB/t/d	AC	Tr/t/d	AC	Chemotherapy	None (lung, brain and bone metastases); upstaging cT4 (central) and cM1a (contralateral)>M1b proof no longer required
Rav6	57	m	cT2aN2M1a	LB2/t/a	SqCC	LMB/a/s	CIS	-	-	Chemotherapy	None (pleural metastasis proven)
Rav7	66	m	cT3N2M0	RB1/t/ae	SqCC	RIB/a/ae	SqCC	-	-	Chemoradiotherapy	None (N2 disease proven); upstaging to cT4

Imaging-based cTNM indicates stage based on imaging available before the bronchoscopy (TNM V.7).

n = 11 lesions in n = 9 patients, that is, 21.6% of a total of 51 secondary lesions detected in 8.45% of the total of 107 patients with lung cancer.

Nij10: case report published, see ref.<sup>18</sup>

Visual grade (VG): a, abnormal; n, normal; s, suspicious; t, tumour.

Vascular pattern (VP): ae, abrupt ending; d, dotted; s, spiral/tortuous; x, missing.

AC, adenocarcinoma; LB4, left bronchial segment 4; LC1, left carina 1; LC2, left carina 2; LCNOC, large cell neuroendocrine carcinoma; LCNOS, large cell not otherwise classified; LGSDC, low-grade salivary duct cell carcinoma; LMB, left main stem bronchus; NSCLC, non-small cell lung cancer; RC1, right carina 1; RIB, right bronchus intermedius; RMB, right main stem bronchus; SCLC, small cell lung cancer; SqCC, squamous cell carcinoma; TNM, tumour, node, metastases; Tr, trachea.

the patients, lesions were detected of high-grade preinvasive or invasive nature. This finding second lesions with clinically relevant pathology was the sole factor affecting stage and/or treatment in 3% of these patients. This finding supports the results of a study by van Boerdonk<sup>8</sup> in which patients with high-grade dysplasia were carefully followed using CT and AFB. Surveillance of 164 subjects with preinvasive lesions detected 61 lung cancers in 55 subjects after 16.5 months (median). In total, 38% of those were detected by CT, and 62% were detected by AFB and 60% of the cancers developed from separate, rather than initial lesion sites.<sup>8</sup>

In our study, the majority of patients where additional high-grade preinvasive or invasive carcinomas were detected had stage IV disease. However, our findings support careful full inspection of the airways to remain mandatory and HD+ image enhancement techniques will aid the detection and biopsy of such additional lesions. Follow-up bronchoscopy may be considered in selected cases and is indicated in high-grade premalignant lesions.<sup>7 8 11-13</sup> With this study we do not advocate a role for HD+ bronchoscopy in lung cancer screening since the clinical relevance is too low. For daily use the ability to see and compare different settings of image enhancement techniques simultaneous seems the optimal setting but this cannot be established in this study.

### STUDY LIMITATIONS

One of the limitations of this study is that the endoscopist was unblinded for the different settings and had to determine which lesions to biopsy. Therefore, when the blinded readers detect additional lesions, biopsy samples were available only when the initial endoscopist also had detected this lesion. In the blinded evaluation, the combined SE and TE (i-scan2) mode significantly more synchronous lesions were detected ( $p=0.005$ ) and using SE significantly less compared with HD+ bronchoscopy alone ( $p=0.0353$ ). However, in the interobserver analysis we found no significant differences between the blinded and unblinded detection rates. Combining multiple imaging modes may in fact decrease the number of false positives as described using AFB but our study cannot answer this question.

A further limitation in the design of this study is that the used EB1990i HD+ bronchoscope has a working channel of 1.2mm for which no disposable biopsy forceps was available. Therefore, for taking biopsies and all additional diagnostic procedures the bronchoscopy was continued after switching to a normal WLB. This may have resulted in suboptimal biopsy forceps positioning and sampling since small lesions may have been more difficult to detect without the HD+ image.

Finally, we show that the interobserver agreement for vessel pattern classifications is low. Previous studies<sup>11-13</sup> all used consensus-based classification which does not resemble everyday practice. Before the start of the study, all involved bronchoscopists were trained in the different

vascular patterns and sample figures were included in the case report file for reference. However, given this low interobserver agreement and the fact that vessel patterns may not be uniformly present over the total surface of tumours, human error in classification will be of influence. In the gastroenterology, the need for better classification was also recognised<sup>16</sup> and training has been underlined.<sup>16 19</sup> In our experience, the use of simultaneous dual image viewing of both i-scan1 and i-scan2 (available on top-end video processors) is the optimal mode for rapid and thorough evaluation and classification.

In conclusion, this multicentre randomised controlled study shows that i-scan image enhancement HD+ bronchoscopy readily detects centrally located tumours and detects additional lesions in approximately one-third of the patients with lung cancer. In a considerable number of patients (8%), these additional findings had clinical relevant pathology outcome and was the only factor to change stage and treatment in 3% of the patients. Abrupt ending or dotted vessels on these additional lesions are indicative of malignant behaviour and biopsies should be taken. Our findings support the importance of careful evaluation of the airways and addressing vessel characterisation as reported in earlier studies using NBI imaging<sup>11 13</sup> but also shows that this classification is challenging and the interobserver agreement for vascular pattern classification is low. Additional training for correct classification of vascular patterns is strongly advised.

In all patients with suspected lung cancer, the central airways should be carefully inspected and the use of HD+ bronchoscopes with image enhancement techniques helps detecting additional lesions which may influence treatment and follow-up strategy in a small subset of patients.

**Acknowledgements** The authors thank Priya Vart, PhD, assistant professor biostatistics at the Department of Epidemiology, Biostatistics and Health Evidence at Radboudumc Nijmegen for his advice and his statistical analysis. Tom Jansen MSc, Carlijn Tenbergen MSc and prof Ferdi van der Heijden from the Department of Robotics and Mechatronics and Medical Applications University of Twente, faculty Technical Medicine Enschede, The Netherlands, for their help and advice in this project in our attempts to develop an automated vascular pattern classification. Dr Irina Tabanakova MD, PhD, co-investigator at the St-Petersburg Research Institute of TB and Thoracic Surgery Center of Thoracic Surgery, Ligovsky str 2-4 Saint-Petersburg, Russia, for her help in collecting patient data. Finally, Linda Garms, clinical research coordinator at Radboudumc Nijmegen, the Netherlands, for her support and trial coordination.

**Contributors** The study concept was initiated by EHFVvdH. The design of this study was critically reviewed by EHFVvdH, PC, IV, OCJS and WH. The manuscript was drafted by EHFVvdH and he is the corresponding author for this work. All authors have critically revised the data and the interpretation thereof, revised the manuscript and approved its intellectual content, and the accuracy of integrity of the work investigated. All authors have acquired patient data.

**Funding** Unrestricted research grants and support from Ankie Hak foundation, Pentax Medical Systems Europe and Radboud Oncology Fund.

**Competing interests** EHFVvdH reports unrestricted research grants from Ankie Hak Foundation, Pentax Medical Europe, and Radboud Oncology Fund during the conduct of this study. Outside the content of the submitted work EHFVvdH reports personal fees from Pentax Medical, grants and other from Astra Zeneca Oncology, other from MSD oncology, grants from Philips Medical Systems, non-financial support from Medtronic. WH reports grants from Insmed Incorporated, non-financial support from Novartis, personal fees from Insmed Incorporated.

**Patient consent** Not required.

**Ethics approval** The study was approved by Central Medical Ethical committee Nijmegen, local medical ethical committee boards and registered in clinicaltrials.gov under identifier NCT02285426.

**Provenance and peer review** Not commissioned; externally peer reviewed.

**Data sharing statement** All relevant and obtained data are presented in this manuscript. For further inquiries please contact the corresponding author.

**Open Access** This is an Open Access article distributed in accordance with the Creative Commons Attribution Non Commercial (CC BY-NC 4.0) license, which permits others to distribute, remix, adapt, build upon this work non-commercially, and license their derivative works on different terms, provided the original work is properly cited and the use is non-commercial. See: <http://creativecommons.org/licenses/by-nc/4.0/>

© Article author(s) (or their employer(s) unless otherwise stated in the text of the article) 2018. All rights reserved. No commercial use is permitted unless otherwise expressly granted.

## REFERENCES

- Chen W, Gao X, Tian Q, *et al.* A comparison of autofluorescence bronchoscopy and white light bronchoscopy in detection of lung cancer and preneoplastic lesions: a meta-analysis. *Lung Cancer* 2011;73:183–8.
- Sun J, Garfield DH, Lam B, *et al.* The value of autofluorescence bronchoscopy combined with white light bronchoscopy compared with white light alone in the diagnosis of intraepithelial neoplasia and invasive lung cancer: a meta-analysis. *J Thorac Oncol* 2011;6:1336–44.
- Zhang J, Wu J, Yang Y, *et al.* White light, autofluorescence and narrow-band imaging bronchoscopy for diagnosing airway pre-cancerous and early cancer lesions: a systematic review and meta-analysis. *J Thorac Dis* 2016;8:3205–16.
- Ikeda N, Honda H, Hayashi A, *et al.* Early detection of bronchial lesions using newly developed videoendoscopy-based autofluorescence bronchoscopy. *Lung Cancer* 2006;52:21–7.
- Lee P, Brox HA, Postmus PE, *et al.* Dual digital video-autofluorescence imaging for detection of pre-neoplastic lesions. *Lung Cancer* 2007;58:44–9.
- Divisi D, Di Tommaso S, De Vico A, *et al.* Early diagnosis of lung cancer using a SAFE-3000 autofluorescence bronchoscopy. *Interact Cardiovasc Thorac Surg* 2010;11:740–4.
- Wisnivesky JP, Yung RC, Mathur PN, *et al.* Diagnosis and treatment of bronchial intraepithelial neoplasia and early lung cancer of the central airways: Diagnosis and management of lung cancer, 3rd ed: American College of Chest Physicians evidence-based clinical practice guidelines. *Chest* 2013;143:e263S–e77S.
- van Boerdonk RA, Smessem I, Heideman DA, *et al.* Close Surveillance with Long-Term Follow-up of Subjects with Preinvasive Endobronchial Lesions. *Am J Respir Crit Care Med* 2015;192:1483–9.
- Shibuya K, Hoshino H, Chiyo M, *et al.* High magnification bronchovideoscopy combined with narrow band imaging could detect capillary loops of angiogenic squamous dysplasia in heavy smokers at high risk for lung cancer. *Thorax* 2003;58:989–95.
- Shibuya K, Hoshino H, Chiyo M, *et al.* Subepithelial vascular patterns in bronchial dysplasias using a high magnification bronchovideoscope. *Thorax* 2002;57:902–7.
- Shibuya K, Nakajima T, Fujiwara T, *et al.* Narrow band imaging with high-resolution bronchovideoscopy: a new approach for visualizing angiogenesis in squamous cell carcinoma of the lung. *Lung Cancer* 2010;69:194–202.
- Herth FJ, Eberhardt R, Anantham D, *et al.* Narrow-band imaging bronchoscopy increases the specificity of bronchoscopic early lung cancer detection. *J Thorac Oncol* 2009;4:1060–5.
- Zaric B, Perin B, Stojic V, *et al.* Relation between vascular patterns visualized by Narrow Band Imaging (NBI) videobronchoscopy and histological type of lung cancer. *Med Oncol* 2013;30:374.
- Kodashima S, Fujishiro M. Novel image-enhanced endoscopy with i-scan technology. *World J Gastroenterol* 2010;16:1043–9.
- van der Heijden EH, Hoefsloot W, van Hees HW, *et al.* High definition bronchoscopy: a randomized exploratory study of diagnostic value compared to standard white light bronchoscopy and autofluorescence bronchoscopy. *Respir Res* 2015;16:33.
- East JE, Vleugels JL, Roelandt P, *et al.* Advanced endoscopic imaging: European Society of Gastrointestinal Endoscopy (ESGE) technology review. *Endoscopy* 2016;48:1029–45.
- Travis WD, Brambilla E, Burke AP, *et al.* Introduction to The 2015 World Health Organization classification of tumors of the lung, pleura, thymus, and heart. *J Thorac Oncol* 2015;10:1240–2.
- Visser NC, van der Heijden EH, van Herpen CM, *et al.* Low-grade salivary duct carcinoma in the bronchus. *Histopathology* 2016;68:758–60.
- Dumas C, Fielding D, Coles T, *et al.* Development of a novel image-based program to teach narrow-band imaging. *Ther Adv Respir Dis* 2016;10:300–9.