

CLINICAL IMAGE

Metachronous gastric metastasis from lung primary, with synchronous pancreatic neuroendocrine carcinoma

Ihab I. El Hajj^{1,2}  | Karen A. Lawrence³ | Temel Tirkes⁴ | Safi Shahda⁵ | Stuart Sherman¹

¹Division of Gastroenterology, Indiana University School of Medicine, Indianapolis, IN, USA

²Division of Gastroenterology, Saint George Hospital University Medical Center, University of Balamand, Beirut, Lebanon

³Department of Pathology and Laboratory Medicine, Indiana University School of Medicine, Indianapolis, IN, USA

⁴Department of Radiology, Indiana University School of Medicine, Indianapolis, IN, USA

⁵Division of Hematology/Oncology, Indiana University School of Medicine, Indianapolis, IN, USA

Correspondence

Ihab I. El Hajj, Indiana University School of Medicine, Indianapolis, IN, USA.
Email: ihabelhajj@hotmail.com

Key Clinical Message

The finding of gastric metachronous metastasis, several years after the diagnosis of primary lung large cell carcinoma is rare and incidental. Even more extremely rare is the finding of a synchronous primary pancreas cancer. EUS-FNA with immunohistochemistry is useful for diagnosing metastatic lesions and differentiating those from synchronous primary lesions.

KEY WORDS

endoscopic ultrasound, gastric metastasis, lung cancer, neuroendocrine carcinoma, pancreatic cancer

1 | CASE DESCRIPTION

A 59-year-old man presented with eight-week history of nausea, abdominal pain, and 20-lbs weight loss. Two years prior to the current presentation, the patient was diagnosed with a stage T1A non-small cell lung cancer of the right upper lobe (large cell carcinoma) and his initial staging Positron Emission Tomography and Computed Tomography (PET-CT) was negative except for the above-mentioned lesion. The patient refused surgery at the time and completed Stereotactic Body Radiation Therapy (SBRT). His serial six-month interval surveillance imaging has been negative.

With his prior history of cancer and the current presentation, a total body PET-CT was ordered. This showed thickening of the wall of the gastric fundus, a mass in the tail of the pancreas (both with increased radiotracer uptake), and a

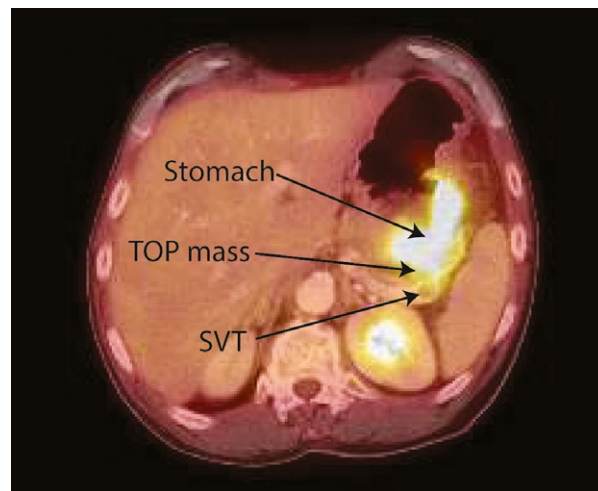

FIGURE 1 PET-CT image showing thickening of the wall of the gastric fundus, a mass in the tail of the pancreas (both with increased radiotracer uptake), and a 1.1-cm filling defect within the splenic vein

This is an open access article under the terms of the Creative Commons Attribution License, which permits use, distribution and reproduction in any medium, provided the original work is properly cited.

© 2018 The Authors. *Clinical Case Reports* published by John Wiley & Sons Ltd.

1.1-cm filling defect within the splenic vein consistent with thrombus (Figure 1). Upper endoscopy showed a 5-cm infiltrative and ulcerated mass with heaped-up margins and necrotic center located in the gastric fundus (Figure 2). Gastric biopsies showed poorly differentiated carcinoma (positive TTF1 and cytokeratin AE1-3, negative CDX-2) (Figure 3), suggestive of metachronous metastasis from a lung primary. Endoscopic ultrasound (EUS) was performed and showed a 26 mm × 23 mm hypoechoic round mass in the tail of the pancreas with local vascular involvement and splenic vein thrombus (Figure 4). EUS-guided fine needle aspiration (FNA) and fine needle biopsy (FNB) of the mass was performed through the gastric lumen (away from the gastric tumor to avoid tumor contamination or seeding by the needle tract). This confirmed neuroendocrine carcinoma (positive synaptophysin and chromogranin, positive Ki-67 and CDX-2, negative TTF1) (Figure 3). Findings were suggestive of

synchronous primary pancreatic neuroendocrine carcinoma. Treatment options were discussed with the patient and his family. Patient opted for palliative care and received symptomatic treatment.

Metastasis of primary lung tumor to the stomach is infrequent and sporadic.¹ The pathogenesis is thought to be related to the tumor cell spread via the hematogenous and lymphatic routes, but there is no specific data demonstrating a particular tropism for a segment of the gastrointestinal (GI) tract.¹ Only 21 sporadic cases have been reported in the English literature and involved different malignant cell types: squamous cell carcinoma (10 cases), adenocarcinoma (6 cases), small cell carcinoma (2 cases), pleomorphic (2 cases), and large cell carcinoma (1 case).² Symptomatic cases presented with epigastric pain, chronic anemia, signs of GI bleed (hematemesis, melena), and gastric perforations (in two cases). The definite role of

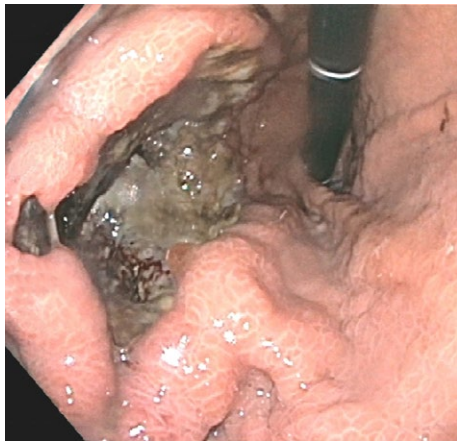

FIGURE 2 Endoscopy image showing a 5-cm infiltrative and ulcerated mass with heaped-up margins and necrotic center in the gastric fundus



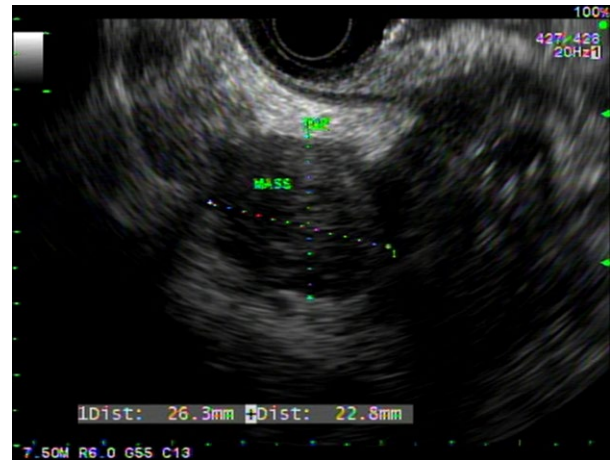

FIGURE 4 EUS image showing a 26 mm × 23 mm hypoechoic round mass in the tail of the pancreas with local vascular involvement and splenic vein thrombus

FIGURE 3 Fine needle aspirate (FNA) of the tail of pancreas mass exhibits loosely cohesive groups of cells with high nuclear/cytoplasmic ratios and nuclear molding (Diff Quik, x40). Gastric biopsy exhibits sheets of closely packed cells with vesicular nuclei and scant to absent cytoplasm (H&E, x20)



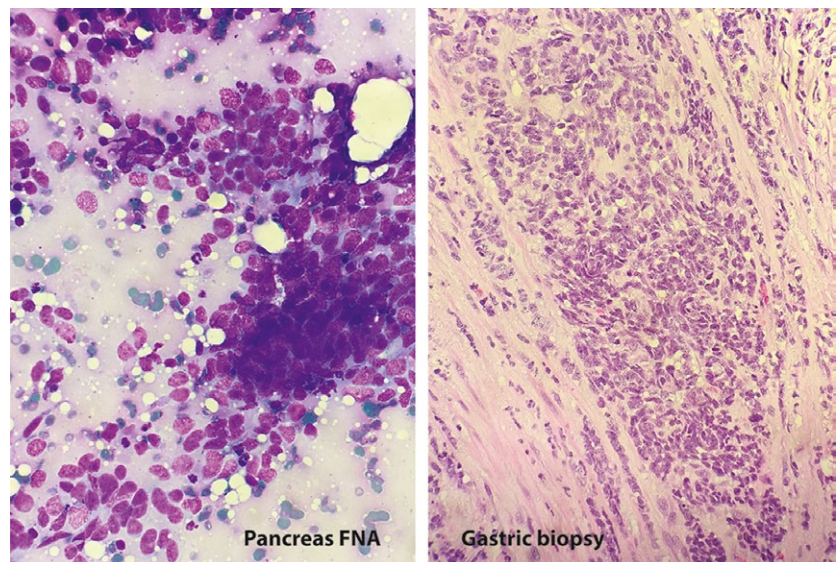

PET-CT in the diagnosis of GI metastasis from lung cancer is still controversial because of the few cases and lack of enough clinical data.¹ EUS-FNA in combination with immunohistochemistry is useful for diagnosing metastatic lesions and differentiating those from synchronous primary lesions.^{3,4}

CONFLICT OF INTEREST

None declared.

CONSENT

Informed consent was obtained for this case report.

AUTHORSHIP

IE and SS: involved in management of the patient. TT: reviewed the radiology images. KL: reviewed the cytology and pathology slides. All authors were involved in revision of the manuscript and approval of the final draft.

ORCID

Ihab I. El Hajj  <http://orcid.org/0000-0001-5835-7940>

REFERENCES

1. Yang CJ, Hwang JJ, Kang WY, et al. Gastro-intestinal metastasis of primary lung carcinoma: clinical presentations and outcome. *Lung Cancer*. 2006;54:319-323.
2. Azar I, Koutroumpakis E, Patel R, Mehdi S. Squamous cell lung carcinoma presenting as melena: a case report and review of the literature. *Rare Tumors*. 2017;9:7164.
3. Yamao K, Kitano M, Kudo M, Maenishi O. Synchronous pancreatic and gastric metastasis from an ovarian adenocarcinoma diagnosed by endoscopic ultrasound-guided fine-needle aspiration. *Endoscopy*. 2015;47(Suppl 1):UCTN:E596-7.
4. Sileri P, D'Ugo S, Del Vecchio Blanco G, et al. Solitary metachronous gastric metastasis from pulmonary adenocarcinoma: report of a case. *Int J Surg Case Rep*. 2012;3:385-388.

How to cite this article: El Hajj II, Lawrence KA, Tirkes T, Shahda S, Sherman S. Metachronous gastric metastasis from lung primary, with synchronous pancreatic neuroendocrine carcinoma. *Clin Case Rep*. 2018;6:1368–1370. <https://doi.org/10.1002/ccr3.1571>