



## University of Dundee

### Non-Invasive Imaging in Diabetic Cardiomyopathy

Mordi, Ify R.

*Published in:*  
Journal of Cardiovascular Development and Disease

*DOI:*  
[10.3390/jcdd6020018](https://doi.org/10.3390/jcdd6020018)

*Publication date:*  
2019

*Document Version*  
Publisher's PDF, also known as Version of record

[Link to publication in Discovery Research Portal](#)

*Citation for published version (APA):*  
Mordi, I. R. (2019). Non-Invasive Imaging in Diabetic Cardiomyopathy. *Journal of Cardiovascular Development and Disease*, 6(2), 1-11. [18]. <https://doi.org/10.3390/jcdd6020018>

#### General rights

Copyright and moral rights for the publications made accessible in Discovery Research Portal are retained by the authors and/or other copyright owners and it is a condition of accessing publications that users recognise and abide by the legal requirements associated with these rights.

- Users may download and print one copy of any publication from Discovery Research Portal for the purpose of private study or research.
- You may not further distribute the material or use it for any profit-making activity or commercial gain.
- You may freely distribute the URL identifying the publication in the public portal.

#### Take down policy

If you believe that this document breaches copyright please contact us providing details, and we will remove access to the work immediately and investigate your claim.

Review

# Non-Invasive Imaging in Diabetic Cardiomyopathy

Ify R Mordi

Division of Molecular and Clinical Medicine, University of Dundee, Ninewells Hospital and Medical School, Dundee, DD1 9SY, UK; i.mordi@dundee.ac.uk

Received: 5 March 2019; Accepted: 15 April 2019; Published: 16 April 2019

**Abstract:** There is increasing recognition of a specific diabetic cardiomyopathy beyond ischemic cardiomyopathy, which leads to structural and functional myocardial abnormalities. The aim of this review is to summarize the recent literature on diagnostic findings and prognostic significance of non-invasive imaging including echocardiography, nuclear imaging, computed tomography and cardiovascular magnetic resonance in diabetic cardiomyopathy.

**Keywords:** diabetic cardiomyopathy; heart failure; echocardiography; nuclear imaging; cardiac MRI

---

## 1. Introduction

The high incidence and prevalence of heart failure (HF) in individuals with type 2 diabetes (T2D) is well-established. Observational studies have shown an association between diabetes and risk of HF, as well as a link between worse glycaemic control and HF [1]. In diabetes trials the incidence of HF hospitalization was up to 13% [2]. Previously, it was commonly thought that T2D caused HF as a result of macrovascular disease (i.e. myocardial infarction) leading to HF with reduced ejection fraction (HFrEF). There is increasing recognition however of the existence of HF with preserved ejection fraction (HFpEF) as a distinct entity. HFpEF is typically associated with left ventricular hypertrophy (LVH), diastolic dysfunction and subclinical left ventricular systolic impairment. Many of these changes occur in individuals with T2D, and in the absence of other causes such as coronary artery disease (CAD), hypertension or valvular heart disease, this process can be described as diabetic cardiomyopathy (DCM) [3,4]. The pathophysiology of DCM is multi-factorial, but is thought to relate to the milieu of hyperglycaemia, hyperinsulinaemia and insulin resistance which leads to inflammation, oxidative stress, fibrosis, impaired myocyte metabolism and microvascular dysfunction.

Non-invasive imaging has the ability to provide important pathophysiological insights into the processes that lead to development of DCM. The aim of this review is to summarize the literature on the diagnostic and prognostic use of non-invasive imaging techniques in DCM.

## 2. Echocardiography

Measurement of left ventricular ejection fraction (LVEF) by echocardiography remains the first-line technique for evaluation of DCM. Diabetes is a highly prevalent comorbidity in patients with HF [5], independent of the presence of coronary artery or other causes of HF [6,7]. LVEF is as strongly associated with prognosis in T2D patients compared to those without T2D, and should be used for treatment decisions as per standard HF guidelines. Nevertheless, it is widely recognized that 2-dimensional assessment of LVEF has its limitations, and thus there is interest in other echocardiographic parameters in diagnosis and prognosis of DCM.

T2D has been strongly associated with adverse LV remodeling, most commonly concentric in nature. In several longitudinal cohort studies T2D has been independently associated with increased

LV mass [8–10]. As in non-T2D populations, the presence of left ventricular hypertrophy (LVH) remains a marker of poor prognosis [11,12]. In the Framingham Offspring study of 4127 patients, T2D was independently associated with a more rapid increase in LV mass over the 16 year follow-up period [13]. Another large cohort study found that T2D was associated with LV dilatation and eventually a decline in LV systolic function over time [14]. There has also been some observational data suggesting that improvements in blood glucose control may be associated with reduction in LV mass, though this may be confounded [15]. There is limited randomized trial data on T2D therapies regressing LV mass in patients with T2D, although the EMPA-HEART trial (NCT02998970) did report some reduction in LV mass compared to the placebo. Extrapolating from hypertension data however, it is likely that regression of LVH by any pharmacological means is likely to improve outcome (though certain drug classes, such as angiotensin-converting enzyme inhibitors may be more likely to cause LV mass regression) [16,17].

Diastolic dysfunction has also been frequently characterized as one of the key echocardiographic findings in DCM. An early small study of 46 asymptomatic males with T2D found that diastolic dysfunction, defined as either abnormal relaxation or pseudonormalisation of left ventricular filling, assessed by transmitral pulse wave velocity imaging (E/A) and pulmonary venous recordings, was present in over half of the patients [18]. A larger study of 1760 T2D patients reported a diastolic dysfunction prevalence of 23% using tissue Doppler imaging (specifically E/e' ratio > 15) [19]. In this study the presence of diastolic dysfunction was also associated with increased risk of death and subsequent HF. A more recent study also replicated this finding, reporting the prognostic significance of E/e' ratio > 15 in 406 T2D patients [20]. It is important to note however that diastolic dysfunction can also be caused by many comorbid conditions frequently found in T2D patients such as age, obesity and hypertension, and many of these studies did not take these into account when attempting to ascertain the independent nature of T2D for the development of diastolic dysfunction. Indeed, studies have reported that when these other variables are excluded, diastolic dysfunction may not be such an early component of DCM [21].

More recently, advanced echocardiography methods such as strain imaging using speckle-tracking have identified subclinical alterations in systolic myocardial function in patients with T2D and preserved LVEF (typically  $\geq 50\%$ ) [22]. Strain is a measurement of myocardial deformation which is typically reported in three dimensions—longitudinal, circumferential and radial [23]. Strain is reported as a percentage change from diastole to systole, therefore due to the longitudinal and circumferential shortening of the myocardium lower values of longitudinal and circumferential strain represent better systolic function, whereas due to systolic myocardial thickening, higher values represent better systolic radial function. An example of strain imaging is shown in Figure 1. Global longitudinal strain (GLS) is the most studied parameter as it is more robust and reproducible, and also has independent, incremental risk prediction above and beyond ejection fraction [23,24]. GLS is frequently reduced even in T2D patients without overt structural heart disease compared to non-T2D patients [22]. Studies suggest that alterations in GLS may actually be a more sensitive marker of DCM than diastolic dysfunction [21].



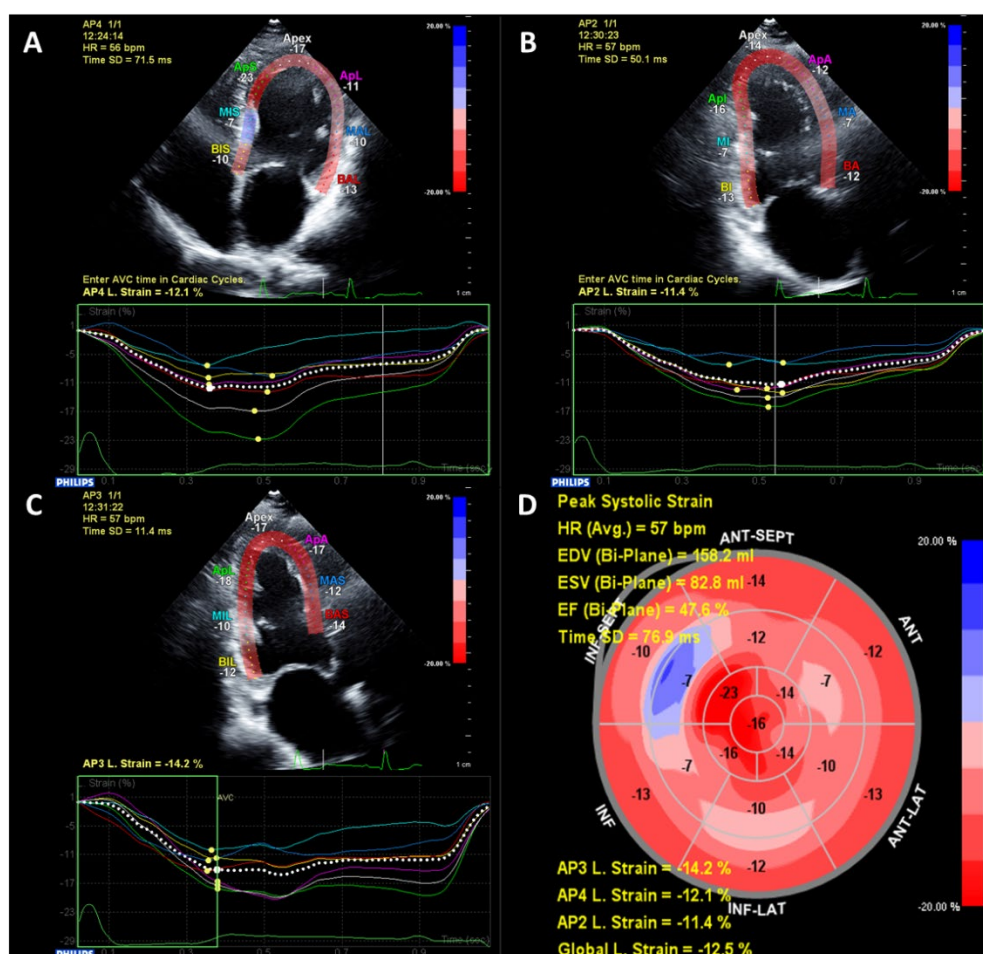

**Figure 1.** An example of echocardiographic speckle-tracking strain analysis. Images are taken in the apical 4-chamber (A), 2-chamber (B) and 3-chamber (C). A bullseye plot combining all three views is generated with reduced global longitudinal strain of  $-12.5\%$  and reduced LVEF ( $47.6\%$ ) (D).

GLS also appears to have prognostic significance. In one study of 172 asymptomatic patients with T2D, reductions in GLS at baseline have been associated with higher LV end-systolic volumes and LV relative wall thickness, as well as reduced likelihood of a decrease in LV volumes at three years [25]. Extending this further to hard outcomes, in a study of 230 asymptomatic T2D patients with LVEF  $\geq 50\%$ , almost half of the patients actually had subclinical evidence of systolic impairment with a reduction in GLS [26]. After 10 years of follow-up, GLS was independently associated with the primary endpoint of all-cause mortality and hospitalization, with a relative risk increase of 10% per 1% decrease in GLS. These results have been replicated in other studies [27].

Although the majority of studies have focused on the left ventricle, reduced left atrial GLS has also been reported in T2D patients [28,29]. Reductions in right atrial and ventricular GLS in T2D patients compared to controls have also been described [30]. No studies have specifically examined the prognostic significance of these parameters in T2D patients, however they do appear to have some association with outcome in HF population studies which have included T2D individuals [31–33].

There has also been some evidence that DCM is associated with alterations in left ventricular function during exercise or stress echocardiography. Similar to the general population, identification of epicardial CAD using stress echocardiography has prognostic significance [34,35]. There is now increasing recognition of the prevalence of coronary microvascular disease in patients with T2D, and stress echocardiography can be used to identify this. An initial study using tissue Doppler imaging did not find any significant stress-induced myocardial response in T2D patients undergoing dobutamine stress echo (DSE) compared to controls [36], however another study using exercise echocardiography (which may be more physiological) did find that T2D patients had abnormal longitudinal functional

reserve [37]. Recent work has also suggested that the use of GLS during DSE may identify even more subtle early changes in asymptomatic T2D patients compared to controls [38].

Stress echocardiography may also provide some additional prognostic information. Measurement of coronary flow reserve (CFR), which in the absence of flow-limiting epicardial coronary artery stenosis is reflective of microvascular disease, was found to be associated with major adverse cardiovascular events in T2D patients with suspected angina and non-obstructed coronary arteries on invasive angiography [39]. Similarly, reduced CFR in the absence of resting wall motion abnormalities was also significantly associated with adverse outcome in asymptomatic patients [40].

Overall, echocardiography is the workhorse for clinical assessment of cardiac structure and function, and provides excellent temporal resolution for evaluation of subclinical LV dysfunction using strain and diastolic function. It has a wealth and depth of long-term prognostic information, and comprehensive echocardiography should certainly be considered as a key part of the evaluation of DCM.

### 3. Nuclear Imaging

The most common use of nuclear medicine in non-invasive CV imaging is for ischemia testing. Stress testing using single-positron emission computed tomography (SPECT) has been the most widely studied modality and has been shown to have similar diagnostic accuracy in T2D patients compared to non-T2D for detection of significant CAD compared to invasive angiography [41]. As with stress echocardiography, detection of ischemia in T2D patients is also associated with adverse prognosis [42]. In a study of 575 T2D patients with suspected angina referred for SPECT, the presence of any ischemia was associated with twice the risk of CV death or non-fatal myocardial infarction over a median of 4.4 years of follow-up (5.7% vs. 2.6%) [43]. This prognostic association is also apparent in asymptomatic T2D patients. In a large cohort of 1427 patients, a high-risk SPECT study (defined as summed stress score  $\leq 47$ ) was identified in 18% of the cohort and was significantly associated with mortality over a 10-year follow-up period, again with almost double the risk compared to those with low-risk studies (5.9% vs. 3.6%) [44]. Similar results have been reported in other smaller cohorts [45,46].

Alterations in CFR can also be detected by nuclear imaging, and similar to echocardiography, even asymptomatic T2D patients with normal coronary arteries demonstrate reduced CFR compared to controls measured during technetium sestamibi scanning [47]. Myocardial blood flow (MBF) and CFR can be more accurately quantified during PET (positron emission tomography) scanning. PET studies have also showed reductions in MBF during dipyridamole stress in asymptomatic T2D patients compared to controls [48]. Using rubidium-PET, Potier et al. studied 175 patients, without significant obstructive CAD, including 118 T2D patients, and found reduced myocardial flow reserved compared to non-T2D individuals [49]. Furthermore, the authors found a significant association with presence of albuminuria, suggesting that there may be a shared microvascular pathology. Prognostic data on PET is also available. In a large study, Murthy et al. evaluated 2783 consecutive patients (1172 T2D, 1611 non-T2D) and reported several findings [50]. First, similar to other modalities, T2D patients had significantly lower CFR and MBF. Second, while individuals with impaired CFR had significantly higher risk of death during follow-up regardless of T2D status, those with T2D had an even higher mortality risk. Indeed, T2D patients with impaired CFR had an outcome comparable to non-T2D patients with known CAD.

PET may also provide some useful information on other parameters. Rijzewijk et al. reported that T2D patients who underwent PET scanning displayed a reduction in myocardial glucose uptake and increases in fatty acid uptake and oxidation, although these were not correlated with LV diastolic function [51]. A recent study also using PET also reported that T2D was associated with decreased myocardial glucose metabolism [52].

Nuclear imaging remains widely used, particularly in ischemia assessment where its diagnostic and prognostic value has been extensively validated. There is no evidence to suggest that the prognostic value of nuclear imaging is any different in T2D patients compared to non-T2D. Nuclear

imaging also allows assessment of myocardial blood flow, and some assessment of metabolism, which might provide further pathophysiological insights into DCM.

#### 4. Cardiovascular Computed Tomography

The main use of cardiac computed tomography (CCT) is for non-invasive visualization of coronary arteries. CCT offers unparalleled anatomical delineation of cardiac structures compared to other non-invasive imaging methods. The majority of CCT studies have focused more on identification of CAD than DCM, however CCT may play an important role in confirming DCM by excluding significant CAD as a cause for HF. As in non-T2D populations, the presence of significant obstructive CAD is associated with adverse cardiovascular outcomes. In asymptomatic individuals, a large meta-analysis of 10 studies including 5012 individuals with T2D reported that the presence of both obstructive CAD ( $\geq 50\%$  stenosis) and non-obstructive were significantly associated with adverse events, as was the extent of CAD [53]. T2D patients also have higher calcium scores than non-T2D individuals, and again, this is associated with adverse prognosis [54].

Beyond assessment of the coronary arteries however, there have been few large studies assessing the role of CCT in DCM. It is possible to measure ventricular function using CCT, although given the ionizing radiation dose, other methods such as echocardiography are preferred [55]. Perfusion imaging can also be performed using CCT, although it is not routinely used in clinical practice, again due to the increased radiation dose required to conduct the study. As with other modalities, T2D patients with suspected CAD but no obvious perfusion defect displayed reduced MBF compared to non-T2D individuals [56]. Reduced MBF may be associated with longer duration of diabetes [57].

The main role of CCT in DCM is in providing a non-invasive method to exclude significant CAD as the underlying aetiology. Given that most guidelines do suggest that high-risk patients such as those with T2D should undergo invasive coronary artery assessment, CCT does not play a huge role in assessment of DCM. It may, however, be valuable in those unable to undergo invasive coronary angiography or cardiac magnetic resonance imaging, or in those whose echocardiographic images are sub-optimal.

#### 5. Cardiovascular Magnetic Resonance

Cardiovascular magnetic resonance imaging (CMR) is becoming increasingly utilized to provide further pathophysiological insight into myocardial structure and function. As well as being the gold-standard for measurement of left ventricular volumes, function and mass, CMR also has unique tissue characterization properties which have helped shed light on the patterns and prevalence of DCM, some of which have also been shown to be prognostically significant.

The most widely studied CMR technique is that of late gadolinium enhancement (LGE). This technique is usually performed by taking CMR images 10–15 min after the injection of intravenous gadolinium contrast agents. Gadolinium is an extracellular contrast agent, and therefore in normal healthy myocardium where there is very little extracellular space, no gadolinium remains, and the myocardium appears black. In areas where there is extracellular space (e.g. infarct, fibrosis, scarring), the myocardium appears white due to the gadolinium contrast [58]. The presence of an infarct pattern of LGE can predict unrecognized, “silent” myocardial infarction in patients with diabetes and is associated with worse cardiovascular outcome [59]. This may herald underlying significant CAD and hence may prompt changes in preventative therapies as well as invasive coronary angiography.

LGE techniques are predominantly only able to identify focal areas of fibrosis. More recently, there has been intense interest in measuring diffuse myocardial fibrosis using T1 mapping techniques [60]. T1 mapping provides a quantitative measure of the myocardial T1 relaxation time and can be performed without contrast (native) or post-gadolinium contrast (allowing calculation of myocardial extracellular volume, ECV). T1 mapping techniques can differentiate between patients with cardiomyopathy and healthy controls independent of ejection fraction and are also related to exercise capacity, subclinical LV dysfunction and prognosis [61–63]. In patients with T2D without any LGE, increased interstitial fibrosis (shorter post-contrast T1 time) was significantly associated with GLS and diastolic dysfunction [64]. In another CMR study, asymptomatic T2D patients with

microalbuminuria had higher ECV and high-sensitivity troponin as well as diastolic dysfunction [65]. Although there is no specific prognostic data for T1 mapping or ECV in T2D patients, given that T2D patients have higher ECV than controls it is likely that a similar prognostic association would be seen as in the general population.

Magnetic resonance spectroscopy (MRS) imaging has also been utilized to demonstrate increased myocardial triglyceride content in T2D using proton ( $^1\text{H}$ ) MRS, reflecting cardiac steatosis which is present even in individuals with preserved LVEF [66]. This steatosis is associated with reductions in systolic strain and concentric LV remodeling that are features of DCM as well as impaired myocardial energetics measured using  $^{31}\text{P}$  (phosphorus) MRS [67]. Indeed, measurement of the myocardial phosphocreatinine to adenosine triphosphate ratio (PCr/ATP) using  $^{31}\text{P}$  MRS is a non-invasive measure of myocardial energetics which is reduced in individuals with T2D, correlates with impaired perfusion and oxygenation, coronary microvascular dysfunction, diastolic dysfunction and subclinical systolic impairment [68].

CMR has also been used to identify epicardial adipose tissue (EAT), which is associated with T2D and insulin resistance. EAT has been associated with reduced systolic strain in DCM [69] and peripheral arterial stiffness [70], and thus may play an important pathophysiological role in DCM. Finally, stress perfusion CMR can also be used to identify T2D patients with suspected ischemia in a similar manner to MPS or DSE [71], but also identifies microvascular ischemia in the absence of significant epicardial CAD [72].

## 6. Future Directions

In this review the main non-invasive imaging techniques used in clinical practice have been summarized. Nevertheless, many of the advanced techniques discussed such as speckle-tracking echocardiography, PET and cardiovascular magnetic resonance are not routine used by clinicians and are limited to research. It is likely, as more prognostic data becomes available, that these techniques are used more in the future. In particular, some of the changes identified in DCM using these techniques (such as altered MBF, myocardial substrate utilization and energetics) may become treatment targets and require monitoring using advanced non-invasive imaging. With the increasing interest in CMR T1 mapping techniques, there will almost certainly be prognostic data on diffuse myocardial fibrosis in DCM, and whether therapies can be developed to reduce this fibrosis. There is also increasing focus on combining imaging techniques, either in cluster analysis (to identify patients with similar phenotypes who might have differing prognosis and respond to treatment differently) [73] or alongside biomarkers [74]. As novel imaging techniques continue to be refined and more clinical data becomes available, non-invasive imaging will continue to provide valuable insights into DCM.

## 7. Conclusions

T2D patients are at significantly increased risk of CV events compared to the general population. Beyond CAD, T2D itself appears to be associated with a number of myocardial structural and functional changes leading to DCM and HF. Non-invasive imaging techniques can play a key role in identification of these changes even prior to the development of overt HF [75]. Figure 2 summarizes the various myocardial changes seen in DCM and the non-invasive imaging techniques that can be used for their identification. Larger studies are now needed to determine the prognostic significance of these newer techniques in addition to traditional risk markers, and intervention trials to determine whether targeting these imaging parameters improves CV outcome.



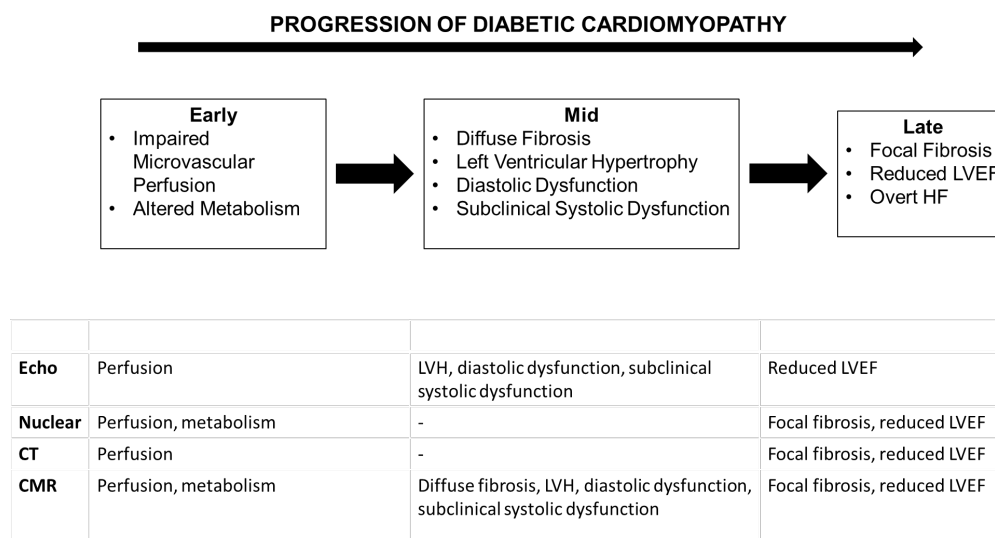

**Figure 2.** Overview of the structural and functional abnormalities occurring in the progression of diabetic cardiomyopathy and the non-invasive imaging techniques that can be used to assess these.

**Funding:** IRM is supported by an NHS Education Scotland/Chief Scientist Office Post-Doctoral Clinical Lectureship (PCL 17/07).

**Conflicts of Interest:** The author declares no conflict of interest.

## Reference

1. Iribarren, C.; Karter, A.J.; Go, A.S.; Ferrara, A.; Liu, J.Y.; Sidney, S.; Selby, J.V. Glycemic control and heart failure among adult patients with diabetes. *Circulation* **2001**, *103*, 2668–2673.
2. McMurray, J.J.; Gerstein, H.C.; Holman, R.R.; Pfeffer, M.A. Heart failure: a cardiovascular outcome in diabetes that can no longer be ignored. *Lancet Diabetes Endocrinol.* **2014**, *2*, 843–851.
3. Lee, M.M.Y.; McMurray, J.J.V.; Lorenzo-Almoros, A.; Kristensen, S.L.; Sattar, N.; Jhund, P.S.; Petrie, M.C. Diabetic cardiomyopathy. *Heart* **2018**, doi:10.1136/heartjnl-2016-310342.
4. Jia, G.; Hill, M.A.; Sowers, J.R. Diabetic Cardiomyopathy: An Update of Mechanisms Contributing to This Clinical Entity. *Circ. Res.* **2018**, *122*, 624–638.
5. McKee, P.A.; Castelli, W.P.; McNamara, P.M.; Kannel, W.B. The natural history of congestive heart failure: the Framingham study. *New Engl. J. Med.* **1971**, *285*, 1441–1446.
6. Kannel, W.B.; Hjortland, M.; Castelli, W.P. Role of diabetes in congestive heart failure: the Framingham study. *Am. J. Cardiol.* **1974**, *34*, 29–34.
7. Ehl, N.F.; Kuhne, M.; Brinkert, M.; Muller-Brand, J.; Zellweger, M.J. Diabetes reduces left ventricular ejection fraction-irrespective of presence and extent of coronary artery disease. *Eur. J. Endocrinol.* **2011**, *165*, 945–951.
8. Devereux, R.B.; Roman, M.J.; Paranicas, M.; O'Grady, M.J.; Lee, E.T.; Welty, T.K.; Fabsitz, R.R.; Robbins, D.; Rhoades, E.R.; Howard, B.V. Impact of diabetes on cardiac structure and function: the strong heart study. *Circulation* **2000**, *101*, 2271–2276.
9. Eguchi, K.; Boden-Albala, B.; Jin, Z.; Rundek, T.; Sacco, R.L.; Homma, S.; Di Tullio, M.R. Association between diabetes mellitus and left ventricular hypertrophy in a multiethnic population. *Am. J. Cardiol.* **2008**, *101*, 1787–1791.
10. Lee, M.; Gardin, J.M.; Lynch, J.C.; Smith, V.E.; Tracy, R.P.; Savage, P.J.; Szklo, M.; Ward, B.J. Diabetes mellitus and echocardiographic left ventricular function in free-living elderly men and women: The Cardiovascular Health Study. *Am. Heart J.* **1997**, *133*, 36–43.
11. Stewart, M.H.; Lavie, C.J.; Shah, S.; Englert, J.; Gilliland, Y.; Qamruddin, S.; Dinshaw, H.; Cash, M.; Ventura, H.; Milani, R. Prognostic Implications of Left Ventricular Hypertrophy. *Prog. Cardiovasc. Dis.* **2018**, *61*, 446–455.
12. Vakili, B.A.; Okin, P.M.; Devereux, R.B. Prognostic implications of left ventricular hypertrophy. *Am. Heart J.* **2001**, *141*, 334–341.



13. Lieb, W.; Xanthakis, V.; Sullivan, L.M.; Aragam, J.; Pencina, M.J.; Larson, M.G.; Benjamin, E.J.; Vasan, R.S. Longitudinal tracking of left ventricular mass over the adult life course: clinical correlates of short- and long-term change in the framingham offspring study. *Circulation* **2009**, *119*, 3085–3092.
14. Markus, M.R.; Stritzke, J.; Wellmann, J.; Duderstadt, S.; Siewert, U.; Lieb, W.; Luchner, A.; Doring, A.; Keil, U.; Schunkert, H., et al. Implications of prevalent and incident diabetes mellitus on left ventricular geometry and function in the ageing heart: the MONICA/KORA Augsburg cohort study. *Nutr. Metab. Cardiovasc. Dis.* **2011**, *21*, 189–196.
15. Felicio, J.S.; Ferreira, S.R.; Plavnik, F.L.; Moises, V.; Kohlmann, O., Jr.; Ribeiro, A.B.; Zanella, M.T. Effect of blood glucose on left ventricular mass in patients with hypertension and type 2 diabetes mellitus. *Am. J. Hypertens.* **2000**, *13*, 1149–1154.
16. Lonnebakken, M.T.; Izzo, R.; Mancusi, C.; Gerdt, E.; Losi, M.A.; Cancelliello, G.; Giugliano, G.; De Luca, N.; Trimarco, B.; de Simone, G. Left Ventricular Hypertrophy Regression During Antihypertensive Treatment in an Outpatient Clinic (the Campania Salute Network). *J. Am. Heart Assoc.* **2017**, *6*.
17. Diamond, J.A.; Phillips, R.A. Regression of left ventricular hypertrophy: are there preferred drugs? *Curr. Hypertens. Rep.* **2003**, *5*, 368–371.
18. Poirier, P.; Bogaty, P.; Garneau, C.; Marois, L.; Dumesnil, J.G. Diastolic dysfunction in normotensive men with well-controlled type 2 diabetes: importance of maneuvers in echocardiographic screening for preclinical diabetic cardiomyopathy. *Diabetes Care* **2001**, *24*, 5–10.
19. From, A.M.; Scott, C.G.; Chen, H.H. The development of heart failure in patients with diabetes mellitus and pre-clinical diastolic dysfunction a population-based study. *J. Am. Coll. Cardiol.* **2010**, *55*, 300–305.
20. Blomstrand, P.; Engvall, M.; Festin, K.; Lindstrom, T.; Lanne, T.; Maret, E.; Nystrom, F.H.; Maret-Ouda, J.; Ostgren, C.J.; Engvall, J. Left ventricular diastolic function, assessed by echocardiography and tissue Doppler imaging, is a strong predictor of cardiovascular events, superior to global left ventricular longitudinal strain, in patients with type 2 diabetes. *Eur. Heart J.-Card. Img.* **2015**, *16*, 1000–1007.
21. Ernande, L.; Bergerot, C.; Rietzschel, E.R.; De Buyzere, M.L.; Thibault, H.; Pignonblanc, P.G.; Croisille, P.; Ovize, M.; Groisne, L.; Moulin, P.; et al. Diastolic dysfunction in patients with type 2 diabetes mellitus: is it really the first marker of diabetic cardiomyopathy? *J. Am. Soc. Echocardiogr.* **2011**, *24*, 1268–1275 e1.
22. Potter, E.; Marwick, T.H. Assessment of Left Ventricular Function by Echocardiography: The Case for Routinely Adding Global Longitudinal Strain to Ejection Fraction. *Jacc Cardiovasc. Imag.* **2018**, *11*, 260–274.
23. Collier, P.; Phelan, D.; Klein, A. A Test in Context: Myocardial Strain Measured by Speckle-Tracking Echocardiography. *J. Am. Coll. Cardiol.* **2017**, *69*, 1043–1056.
24. Stanton, T.; Leano, R.; Marwick, T.H. Prediction of all-cause mortality from global longitudinal speckle strain: comparison with ejection fraction and wall motion scoring. *Circ. Cardiovasc. Imag.* **2009**, *2*, 356–364.
25. Ernande, L.; Bergerot, C.; Girerd, N.; Thibault, H.; Davidsen, E.S.; Gautier Pignon-Blanc, P.; Amaz, C.; Croisille, P.; De Buyzere, M.L.; Rietzschel, E.R., et al. Longitudinal myocardial strain alteration is associated with left ventricular remodeling in asymptomatic patients with type 2 diabetes mellitus. *J. Am. Soc. Echocardiogr.* **2014**, *27*, 479–488.
26. Holland, D.J.; Marwick, T.H.; Haluska, B.A.; Leano, R.; Hordern, M.D.; Hare, J.L.; Fang, Z.Y.; Prins, J.B.; Stanton, T. Subclinical LV dysfunction and 10-year outcomes in type 2 diabetes mellitus. *Heart* **2015**, *101*, 1061–1066.
27. Liu, J.H.; Chen, Y.; Yuen, M.; Zhen, Z.; Chan, C.W.; Lam, K.S.; Tse, H.F.; Yiu, K.H. Incremental prognostic value of global longitudinal strain in patients with type 2 diabetes mellitus. *Cardiovasc. Diabetol.* **2016**, *15*, 22.
28. Mondillo, S.; Cameli, M.; Caputo, M.L.; Lisi, M.; Palmerini, E.; Padeletti, M.; Ballo, P. Early detection of left atrial strain abnormalities by speckle-tracking in hypertensive and diabetic patients with normal left atrial size. *J. Am. Soc. Echocardiogr.* **2011**, *24*, 898–908.
29. Kadappu, K.K.; Boyd, A.; Eshoo, S.; Haluska, B.; Yeo, A.E.; Marwick, T.H.; Thomas, L. Changes in left atrial volume in diabetes mellitus: more than diastolic dysfunction? *Eur. Heart J.-Card. Imag.* **2012**, *13*, 1016–1023.
30. Tadic, M.; Celic, V.; Cuspidi, C.; Ilic, S.; Pencic, B.; Radojkovic, J.; Ivanovic, B.; Stanisavljevic, D.; Kocabay, G.; Marjanovic, T. Right heart mechanics in untreated normotensive patients with prediabetes and type 2 diabetes mellitus: a two- and three-dimensional echocardiographic study. *J. Am. Soc. Echocardiogr.* **2015**, *28*, 317–327.
31. Hamada-Harimura, Y.; Seo, Y.; Ishizu, T.; Nishi, I.; Machino-Ohtsuka, T.; Yamamoto, M.; Sugano, A.; Sato, K.; Sai, S.; Obara, K.; et al. Incremental Prognostic Value of Right Ventricular Strain in Patients With Acute Decompensated Heart Failure. *Circ. Cardiovasc. Imag.* **2018**, *11*, e007249.

32. Motoki, H.; Borowski, A.G.; Shrestha, K.; Hu, B.; Kusunose, K.; Troughton, R.W.; Tang, W.H.; Klein, A.L. Right ventricular global longitudinal strain provides prognostic value incremental to left ventricular ejection fraction in patients with heart failure. *J Am Soc Echocardiogr.* **2014**, *27*, 726–732, doi:10.1161/CIRCIMAGING.117.007249.
33. Cameli, M.; Lisi, M.; Focardi, M.; Reccia, R.; Natali, B.M.; Sparla, S.; Mondillo, S. Left atrial deformation analysis by speckle tracking echocardiography for prediction of cardiovascular outcomes. *Am. J. Cardiol.* **2012**, *110*, 264–269.
34. Marwick, T.H.; Case, C.; Sawada, S.; Vasey, C.; Short, L.; Lauer, M. Use of stress echocardiography to predict mortality in patients with diabetes and known or suspected coronary artery disease. *Diabetes Care* **2002**, *25*, 1042–1048.
35. Albers, A.R.; Krichavsky, M.Z.; Balady, G.J. Stress testing in patients with diabetes mellitus: diagnostic and prognostic value. *Circulation* **2006**, *113*, 583–592.
36. Fang, Z.Y.; Najos-Valencia, O.; Leano, R.; Marwick, T.H. Patients with early diabetic heart disease demonstrate a normal myocardial response to dobutamine. *J. Am. Coll. Cardiol.* **2003**, *42*, 446–453.
37. Ha, J.W.; Lee, H.C.; Kang, E.S.; Ahn, C.M.; Kim, J.M.; Ahn, J.A.; Lee, S.W.; Choi, E.Y.; Rim, S.J.; Oh, J.K.; et al. Abnormal left ventricular longitudinal functional reserve in patients with diabetes mellitus: implication for detecting subclinical myocardial dysfunction using exercise tissue Doppler echocardiography. *Heart* **2007**, *93*, 1571–1576.
38. Philouze, C.; Obert, P.; Nottin, S.; Benamor, A.; Barthez, O.; Aboukhouidir, F. Dobutamine Stress Echocardiography Unmasks Early Left Ventricular Dysfunction in Asymptomatic Patients with Uncomplicated Type 2 Diabetes: A Comprehensive Two-Dimensional Speckle-Tracking Imaging Study. *J. Am. Soc. Echocardiogr.* **2018**, *31*, 587–597.
39. Cortigiani, L.; Rigo, F.; Gherardi, S.; Galderisi, M.; Bovenzi, F.; Sicari, R. Prognostic meaning of coronary microvascular disease in type 2 diabetes mellitus: a transthoracic Doppler echocardiographic study. *J. Am. Soc. Echocardiogr.* **2014**, *27*, 742–748.
40. Cortigiani, L.; Gherardi, S.; Faggioni, M.; Bovenzi, F.; Picano, E.; Petersen, C.; Molinaro, S.; Sicari, R. Dual-Imaging Stress Echocardiography for Prognostic Assessment of High-Risk Asymptomatic Patients with Diabetes Mellitus. *J. Am. Soc. Echocardiogr.* **2017**, *30*, 149–158.
41. Kang, X.; Berman, D.S.; Lewin, H.; Miranda, R.; Erel, J.; Friedman, J.D.; Amanullah, A.M. Comparative ability of myocardial perfusion single-photon emission computed tomography to detect coronary artery disease in patients with and without diabetes mellitus. *Am. Heart J.* **1999**, *137*, 949–957.
42. Kang, X.; Berman, D.S.; Lewin, H.C.; Cohen, I.; Friedman, J.D.; Germano, G.; Hachamovitch, R.; Shaw, L.J. Incremental prognostic value of myocardial perfusion single photon emission computed tomography in patients with diabetes mellitus. *Am. Heart J.* **1999**, *138*, 1025–1032.
43. Bourque, J.M.; Patel, C.A.; Ali, M.M.; Perez, M.; Watson, D.D.; Beller, G.A. Prevalence and predictors of ischemia and outcomes in outpatients with diabetes mellitus referred for single-photon emission computed tomography myocardial perfusion imaging. *Circ.-Cardiovasc. Imag.* **2013**, *6*, 466–477.
44. Rajagopalan, N.; Miller, T.D.; Hodge, D.O.; Frye, R.L.; Gibbons, R.J. Identifying high-risk asymptomatic diabetic patients who are candidates for screening stress single-photon emission computed tomography imaging. *J. Am. Coll. Cardiol.* **2005**, *45*, 43–49.
45. Vanzetto, G.; Halimi, S.; Hammoud, T.; Fagret, D.; Benhamou, P.Y.; Cordonnier, D.; Denis, B.; Machecourt, J. Prediction of cardiovascular events in clinically selected high-risk NIDDM patients. Prognostic value of exercise stress test and thallium-201 single-photon emission computed tomography. *Diabetes Care* **1999**, *22*, 19–26.
46. De Lorenzo, A.; Lima, R.S.; Siqueira-Filho, A.G.; Pantoja, M.R. Prevalence and prognostic value of perfusion defects detected by stress technetium-99m sestamibi myocardial perfusion single-photon emission computed tomography in asymptomatic patients with diabetes mellitus and no known coronary artery disease. *Am. J. Cardiol.* **2002**, *90*, 827–832.
47. Storto, G.; Pellegrino, T.; Sorrentino, A.R.; Luongo, L.; Petretta, M.; Cuocolo, A. Estimation of coronary flow reserve by sestamibi imaging in type 2 diabetic patients with normal coronary arteries. *J. Nucl. Cardiol.* **2007**, *14*, 194–199.
48. Yokoyama, I.; Momomura, S.; Ohtake, T.; Yonekura, K.; Nishikawa, J.; Sasaki, Y.; Omata, M. Reduced myocardial flow reserve in non-insulin-dependent diabetes mellitus. *J. Am. Coll. Cardiol.* **1997**, *30*, 1472–1477.

49. Potier, L.; Chequer, R.; Roussel, R.; Mohammedi, K.; Sismail, S.; Hartemann, A.; Amouyal, C.; Marre, M.; Le Guludec, D.; Hyafil, F. Relationship between cardiac microvascular dysfunction measured with <sup>82</sup>Rubidium-PET and albuminuria in patients with diabetes mellitus. *Cardiovasc. Diabetol.* **2018**, *17*, 11.
50. Murthy, V.L.; Naya, M.; Foster, C.R.; Gaber, M.; Hainer, J.; Klein, J.; Dorbala, S.; Blankstein, R.; Di Carli, M.F. Association between coronary vascular dysfunction and cardiac mortality in patients with and without diabetes mellitus. *Circulation* **2012**, *126*, 1858–1868.
51. Rijzewijk, L.J.; van der Meer, R.W.; Lamb, H.J.; de Jong, H.W.; Lubberink, M.; Romijn, J.A.; Bax, J.J.; de Roos, A.; Twisk, J.W.; Heine, R.J., et al. Altered myocardial substrate metabolism and decreased diastolic function in nonischemic human diabetic cardiomyopathy: studies with cardiac positron emission tomography and magnetic resonance imaging. *J. Am. Coll. Cardiol.* **2009**, *54*, 1524–1532.
52. Hu, L.; Qiu, C.; Wang, X.; Xu, M.; Shao, X.; Wang, Y. The association between diabetes mellitus and reduction in myocardial glucose uptake: a population-based (18)F-FDG PET/CT study. *Cardiovasc. Disord.* **2018**, *18*, 203.
53. Beller, E.; Meinel, F.G.; Schoeppe, F.; Kunz, W.G.; Thierfelder, K.M.; Hausleiter, J.; Bamberg, F.; Schoepf, U.J.; Hoffmann, V.S. Predictive value of coronary computed tomography angiography in asymptomatic individuals with diabetes mellitus: Systematic review and meta-analysis. *J. Cardiovasc. Comput. Tomogr.* **2018**, *12*, 320–328.
54. Malik, S.; Zhao, Y.; Budoff, M.; Nasir, K.; Blumenthal, R.S.; Bertoni, A.G.; Wong, N.D. Coronary Artery Calcium Score for Long-term Risk Classification in Individuals With Type 2 Diabetes and Metabolic Syndrome From the Multi-Ethnic Study of Atherosclerosis. *JAMA Cardio.* **2017**, *2*, 1332–1340.
55. Levine, A.; Hecht, H.S. Cardiac CT Angiography in Congestive Heart Failure. *J. Nucl. Med.* **2015**, *56 Suppl 4*, 46S–51S.
56. Vliegenthart, R.; De Cecco, C.N.; Wichmann, J.L.; Meinel, F.G.; Pelgrim, G.J.; Tesche, C.; Ebersberger, U.; Pugliese, F.; Bamberg, F.; Choe, Y.H.; et al. Dynamic CT myocardial perfusion imaging identifies early perfusion abnormalities in diabetes and hypertension: Insights from a multicenter registry. *J. Cardiovasc. Comput. Tomogr.* **2016**, *10*, 301–308.
57. Tomizawa, N.; Fujino, Y.; Kamitani, M.; Chou, S.; Yamamoto, K.; Inoh, S.; Nojo, T.; Nakamura, S. Longer diabetes duration reduces myocardial blood flow in remote myocardium assessed by dynamic myocardial CT perfusion. *J. Diabetes Complicat.* **2018**, *32*, 609–615.
58. Kim, R.J.; Wu, E.; Rafael, A.; Chen, E.L.; Parker, M.A.; Simonetti, O.; Klocke, F.J.; Bonow, R.O.; Judd, R.M. The use of contrast-enhanced magnetic resonance imaging to identify reversible myocardial dysfunction. *New Engl. J. Med.* **2000**, *343*, 1445–1453.
59. Kwong, R.Y.; Sattar, H.; Wu, H.; Vorobiof, G.; Gandla, V.; Steel, K.; Siu, S.; Brown, K.A. Incidence and prognostic implication of unrecognized myocardial scar characterized by cardiac magnetic resonance in diabetic patients without clinical evidence of myocardial infarction. *Circulation* **2008**, *118*, 1011–1020.
60. Jellis, C.L.; Kwon, D.H. Myocardial T1 mapping: modalities and clinical applications. *Cardiovasc. Diagn.* **2014**, *4*, 126–137.
61. Kammerlander, A.A.; Marzluf, B.A.; Zotter-Tufaro, C.; Aschauer, S.; Duca, F.; Bachmann, A.; Knechtelsdorfer, K.; Wiesinger, M.; Pfaffenberger, S.; Greiser, A.; et al. T1 Mapping by CMR Imaging: From Histological Validation to Clinical Implication. *JACC: Cardiovasc. Imag.* **2016**, *9*, 14–23.
62. Puntmann, V.O.; Carr-White, G.; Jabbour, A.; Yu, C.Y.; Gebker, R.; Kelle, S.; Hinojar, R.; Doltra, A.; Varma, N.; Child, N., et al. T1-Mapping and Outcome in Nonischemic Cardiomyopathy: All-Cause Mortality and Heart Failure. *JACC: Cardiovasc. Imag.* **2016**, *9*, 40–50.
63. Mordi, I.R.; Singh, S.; Rudd, A.; Srinivasan, J.; Frenneaux, M.; Tzemos, N.; Dawson, D.K. Comprehensive Echocardiographic and Cardiac Magnetic Resonance Evaluation Differentiates Among Heart Failure With Preserved Ejection Fraction Patients, Hypertensive Patients, and Healthy Control Subjects. *JACC: Cardiovasc. Imag.* **2018**, *11*, 577–585.
64. Ng, A.C.; Auger, D.; Delgado, V.; van Elderen, S.G.; Bertini, M.; Siebelink, H.M.; van der Geest, R.J.; Bonetti, C.; van der Velde, E.T.; de Roos, A., et al. Association between diffuse myocardial fibrosis by cardiac magnetic resonance contrast-enhanced T(1) mapping and subclinical myocardial dysfunction in diabetic patients: a pilot study. *Circ.-Cardiovasc Imag.* **2012**, *5*, 51–59.
65. Swoboda, P.P.; McDiarmid, A.K.; Erhayiem, B.; Ripley, D.P.; Dobson, L.E.; Garg, P.; Musa, T.A.; Witte, K.K.; Kearney, M.T.; Barth, J.H.; et al. Diabetes Mellitus, Microalbuminuria, and Subclinical Cardiac Disease: Identification and Monitoring of Individuals at Risk of Heart Failure. *J. Am. Heart Assoc.* **2017**, *6*.

66. McGavock, J.M.; Lingvay, I.; Zib, I.; Tillery, T.; Salas, N.; Unger, R.; Levine, B.D.; Raskin, P.; Victor, R.G.; Szczepaniak, L.S. Cardiac steatosis in diabetes mellitus: a 1H-magnetic resonance spectroscopy study. *Circulation* **2007**, *116*, 1170–1175.
67. Levelt, E.; Mahmood, M.; Piechnik, S.K.; Ariga, R.; Francis, J.M.; Rodgers, C.T.; Clarke, W.T.; Sabharwal, N.; Schneider, J.E.; Karamitsos, T.D., et al. Relationship Between Left Ventricular Structural and Metabolic Remodeling in Type 2 Diabetes. *Diabetes* **2016**, *65*, 44–52.
68. Levelt, E.; Rodgers, C.T.; Clarke, W.T.; Mahmood, M.; Ariga, R.; Francis, J.M.; Liu, A.; Wijesurendra, R.S.; Dass, S.; Sabharwal, N., et al. Cardiac energetics, oxygenation, and perfusion during increased workload in patients with type 2 diabetes mellitus. *Eur. Heart J.* **2016**, *37*, 3461–3469.
69. Levelt, E.; Pavlides, M.; Banerjee, R.; Mahmood, M.; Kelly, C.; Sellwood, J.; Ariga, R.; Thomas, S.; Francis, J.; Rodgers, C., et al. Ectopic and Visceral Fat Deposition in Lean and Obese Patients With Type 2 Diabetes. *J. Am. Coll. Cardiol.* **2016**, *68*, 53–63.
70. Al-Talabany, S.; Mordi, I.; Graeme Houston, J.; Colhoun, H.M.; Weir-McCall, J.R.; Matthew, S.Z.; Looker, H.C.; Levin, D.; Belch, J.J.F.; Dove, F., et al. Epicardial adipose tissue is related to arterial stiffness and inflammation in patients with cardiovascular disease and type 2 diabetes. *BMC Cardiovasc. Disor.* **2018**, *18*, 31.
71. Heydari, B.; Juan, Y.H.; Liu, H.; Abbasi, S.; Shah, R.; Blankstein, R.; Steigner, M.; Jerosch-Herold, M.; Kwong, R.Y. Stress Perfusion Cardiac Magnetic Resonance Imaging Effectively Risk Stratifies Diabetic Patients With Suspected Myocardial Ischemia. *Circ. Cardiovasc. Imag.* **2016**, *9*, e004136.
72. Levelt, E.; Piechnik, S.K.; Liu, A.; Wijesurendra, R.S.; Mahmood, M.; Ariga, R.; Francis, J.M.; Greiser, A.; Clarke, K.; Neubauer, S., et al. Correction to: Adenosine stress CMR T1-mapping detects early microvascular dysfunction in patients with type 2 diabetes mellitus without obstructive coronary artery disease. *J. Cardiovasc. Magn. Reson.* **2017**, *19*, 99.
73. Ernande, L.; Audureau, E.; Jellis, C.L.; Bergerot, C.; Henegar, C.; Sawaki, D.; Czibik, G.; Volpi, C.; Canoui-Poitaine, F.; Thibault, H., et al. Clinical Implications of Echocardiographic Phenotypes of Patients With Diabetes Mellitus. *J. Am. Coll. Cardiol.* **2017**, *70*, 1704–1716.
74. Lorenzo-Almoros, A.; Tunon, J.; Orejas, M.; Cortes, M.; Egido, J.; Lorenzo, O. Diagnostic approaches for diabetic cardiomyopathy. *Cardiovasc. Diabetol.* **2017**, *16*, 28.
75. Budoff, M.J.; Raggi, P.; Beller, G.A.; Berman, D.S.; Druz, R.S.; Malik, S.; Rigolin, V.H.; Weigold, W.G.; Soman, P. Noninvasive Cardiovascular Risk Assessment of the Asymptomatic Diabetic Patient: The Imaging Council of the American College of Cardiology. *JACC: Cardiovasc. Imag.* **2016**, *9*, 176–192.



© 2019 by the author. Licensee MDPI, Basel, Switzerland. This article is an open access article distributed under the terms and conditions of the Creative Commons Attribution (CC BY) license (<http://creativecommons.org/licenses/by/4.0/>).