

ORIGINAL ARTICLE

High prevalence of malignancy in HIV-positive patients with mediastinal lymphadenopathy: A study in the era of antiretroviral therapy

JOANA ALÇADA,¹ MAGALI N. TAYLOR,² PENNY J. SHAW,² SAM M. JANES,^{1,3} NEAL NAVANI^{1,3*} AND ROBERT F. MILLER^{4,5*}

¹Department of Thoracic Medicine, University College London Hospitals, ³Lungs for Living Research Centre, UCL Respiratory, ⁴Research Department of Infection and Population Health, University College London, ²Department of Radiology, University College London Hospitals, and ⁵Department of Clinical Research, Faculty of Infections and Tropical Diseases, London School of Hygiene and Tropical Medicine, London, UK

ABSTRACT

Background and objective: Mediastinal lymphadenopathy (MLN) in human immunodeficiency virus (HIV) infection has a wide spectrum of aetiologies with different prognoses and treatments. The decision to pursue a histopathological diagnosis represents a clinical challenge as patients present with non-specific symptoms. This study aimed to determine the aetiology and predictive factors of MLN in a cohort of HIV-infected patients in the combination antiretroviral therapy (cART) era.

Methods: Single-centre retrospective cohort study of 217 consecutive HIV-infected patients who underwent computed tomography (CT) of the chest between January 2004 and December 2009. Fifty-two patients were identified to have MLN (>10 mm in short axis). CT images were re-reviewed by an independent radiologist blinded to the clinical information. Final diagnoses of MLN were obtained from clinical records. Multivariate analysis was performed to identify predictors of aetiology of MLN.

Results: Seventeen patients (33%) had a diagnosis of malignancy. Consolidation on CT was associated with a reduced likelihood of malignancy odds ratio (OR) 0.03 (95% confidence interval 0.002–0.422), and larger lymph nodes were associated with an increase in the odds of malignancy (OR 2.89; 95% confidence interval 1.24–6.71). CD4 count was found not to be a predictor of aetiology of MLN.

Conclusions: In the era of combination cART, opportunistic infections and malignancy remain to be the

SUMMARY AT A GLANCE

We evaluated radiological, laboratory and clinical data of HIV patients with MLN in the era of combination ART. Opportunistic infections and malignancy remain frequent causes of MLN in HIV-positive patients, but the prevalence of non-HIV-related malignancy has increased compared with previous studies, emphasizing the need for histological diagnosis.

Key words: frequent causes of MLN in HIV-positive patients, but the prevalence of non-HIV related malignancy has increased compared with previous studies. Although certain findings are predictors of non-malignant disease, pathological diagnosis of MLN in HIV-positive patients should be pursued whenever possible.

Key words: antiretroviral agent, computed tomography scan, human immunodeficiency virus, lymph node, mediastinum.

Abbreviations: cART, combination antiretroviral therapy; CT, computed tomography; HIV, human immunodeficiency virus; IRIS, immune reconstitution inflammatory syndrome; MLN, mediastinal lymphadenopathy; OR, odds ratio.

INTRODUCTION

Combination antiretroviral therapy (cART) has changed the landscape of human immunodeficiency virus (HIV) infection, with significant declines in associated morbidity and mortality. Prior to the advent of cART, pulmonary disorders were among the most common complications of HIV infection. They were predominantly infectious diseases and were linked to unfavourable outcomes.^{1–3} With the introduction of cART, the epidemiology of pulmonary complications emerging in successfully treated HIV-infected patients has shifted. The spectrum includes

Correspondence: Neal Navani, Consultant in Thoracic Medicine, University College London Hospital, 4th Floor East, 250 Euston Road, London NW1 2PG, UK. Email: n.navani@ucl.ac.uk

*Joint senior authors.

Received 14 June 2013; invited to revise 4 August 2013, 9 November 2013; revised 22 October 2013, 19 November 2013; accepted 24 November 2013 (Associate Editor: David Feller-Kopman).

This is an open access article under the terms of the Creative Commons Attribution License, which permits use, distribution and reproduction in any medium, provided the original work is properly cited.

fewer infections, fewer acquired immune deficiency syndrome-defining cancers and an increased frequency of chronic obstructive pulmonary disease^{4,5} and non-acquired immune deficiency syndrome-defining cancers, particularly lung cancer.^{6,7}

Mediastinal lymphadenopathy (MLN) has been previously reported to occur in 35–40% of patients infected with HIV.^{8,9} The broad range of aetiologies and the non-specific clinical presentation represent a diagnostic challenge.^{8,10}

The utility of chest computed tomography (CT) for assessing pulmonary disease in HIV infection has been widely explored and is a key initial radiological investigation.⁹ It allows characterization of non-specific radiographic patterns and detection of occult lung disease as well as assessment of the mediastinum and airways.¹¹ However, the role of chest CT in the aetiological diagnosis of MLN in patients with HIV infection is not well characterized. In addition, previously published series were conducted prior to the era of cART.^{8,9} Although nodal biopsy is ultimately the gold standard for clarifying the aetiology of MLN,^{12–14} it is important to identify whether clinical, laboratory or radiological predictors can be used to guide or obviate the need for invasive sampling. Such variables may, in fact, be useful in predicting a specific diagnosis and thus help developing a tailored management strategy in this group of patients.

To our knowledge, no study to date has focused on the mode of diagnosis of MLN in HIV-infected patients in the era of cART. In this study, we aimed to identify the causes of MLN in HIV-infected patients presenting to a specialist unit and to characterize their mode of diagnosis and follow-up. We also aimed to identify clinical and radiological predictors of MLN aetiology in this patient group.

METHODS

Participants, setting and data collection

We conducted a retrospective analytical cohort study of HIV-positive patients who underwent CT scanning of the chest at University College London Hospitals between 1 January 2004 and 31 December 2009 for investigation of respiratory symptoms. For patients with more than one scan, only their initial CT scan was included for analysis. Data were collected from January 2010 through January 2012. A total of 271 consecutive patients were identified. All patients were known to be HIV-1 antibody positive at the time of scanning. Clinical indications for CT were collected for all 271 patients (Fig. 1).

CT scan of the thorax was performed using an electron beam scanner (Siemens SOMATOM Sensation Multislice CT scanner, Siemens Healthcare AG, Erlangen, Germany). CT images were reviewed in the standard axial plane, with coronal reconstructions, on both mediastinal (soft tissue) and lung window settings. CT slice thickness varied between 1 and 3 mm. The scanning protocols adopted were: standard arterial phase chest CT (36-s post-intravenous contrast), high-resolution CT and CT pulmonary angiogram depending on the clinical indication at the time.

All original CT reports were reviewed by the same observer (J.A.), and MLN was initially identified in 56 patients. These CT images were then evaluated independently by one thoracic radiologist (M.T.) who was blinded to all clinical data, except for HIV status. The conventional CT cut-off for significant intrathoracic lymphadenopathy of 10 mm in short-axis¹⁵ was employed.

The radiological features were recorded using the Fleischner Society Glossary of Terms for Thoracic Imaging.¹⁶ Location and size of MLN, presence of necrosis and of extrathoracic lymphadenopathy were recorded. The lung parenchyma was evaluated for presence of consolidation, ground-glass opacification, cavity or cyst formation, lung nodules and airways disease (indicated by emphysema, bronchial wall thickening or bronchiectasis).

Baseline demographic, laboratory and clinical data were collected from electronic medical records and included age, sex, HIV risk factors, ethnicity, most recent CD4 cell count and duration of receipt of cART. All 52 patients were followed up for at least 12 months after the initial assessment.

Diagnostic criteria

Final diagnoses of MLN were based on positive pathology or microbiology and clinical and radiological follow-up of at least 6 months duration. Definitions for particular conditions can be found in Appendix S1 in the online supporting information.

Statistical analysis

For descriptive analysis, 52 patients with HIV infection and MLN on CT scan of the thorax were included. For univariate and multivariate analysis of CT findings, CD4 cell count and duration of cART as predictors of specific aetiology, we restricted our analysis to patients with a definitive final diagnosis ($n = 48$). Due to the sample size and to allow correct modelling, we restricted our analysis to groups of aetiologies accounting for at least a third of patients.

CD4 cell counts were converted into categorical variables and stratified into three groups >500, 200–500, and <200 cells/mm³ in accordance with the 2008 Center for Disease Control and Prevention Revised Classification System for HIV infection.¹⁷ Times between CT and start of cART were converted into dichotomous variables (before and after CT).

For univariate analysis, odds ratios (OR) and 95% confidence intervals were calculated to assess the risk for having cancer (lymphoma, lung cancer, other malignancy). A two-sided P -value ≤ 0.05 was used to define statistical significance.

For multivariate analysis, we calculated adjusted OR for radiological and laboratory findings associated with malignancy by using logistic regression with backward elimination (likelihood ratios). Variables were chosen based on statistical significance ($P < 0.1$) in univariate analysis or previously published evidence.^{8,9}

Statistical analysis was performed using the software SPSS version 18 (IBM Corporation, Armonk, NY, USA) and Stata Version 10 (Statcorp, Houston, TX, USA).

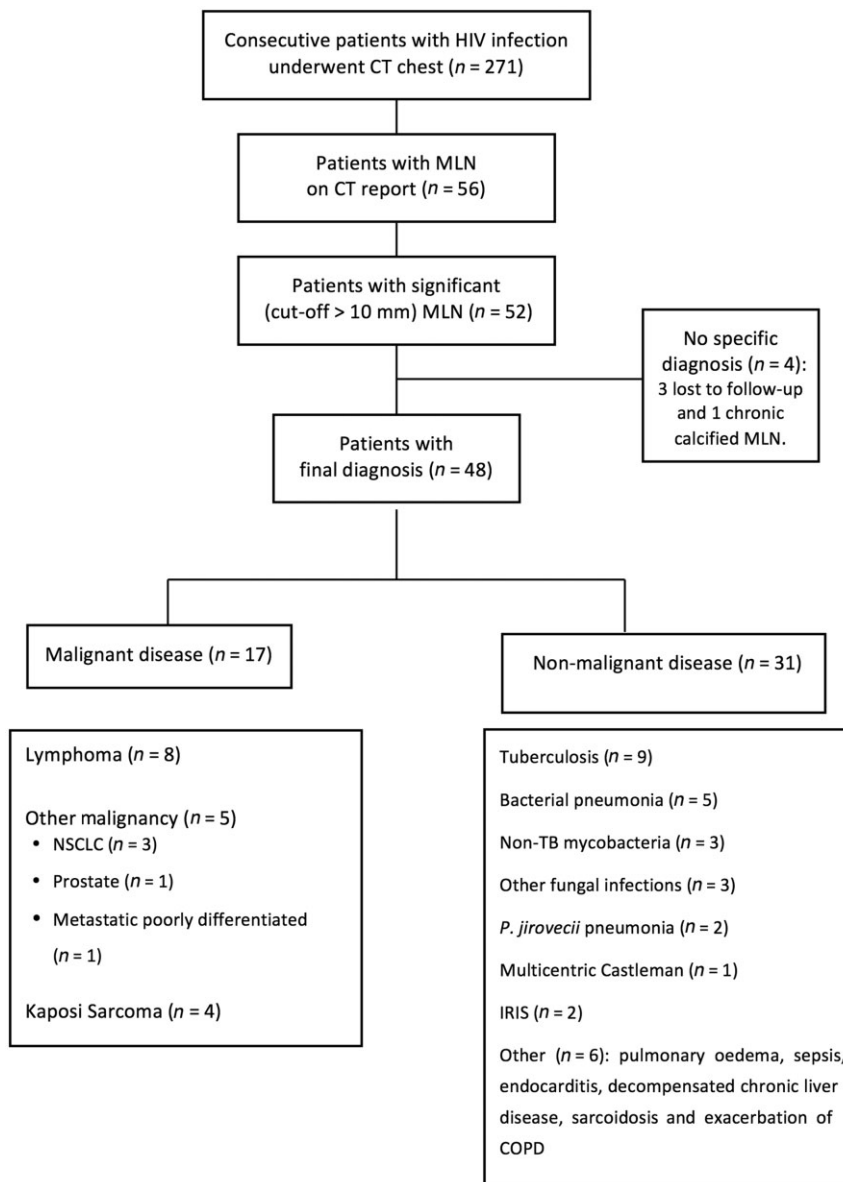

Figure 1 Flowchart of human immunodeficiency virus (HIV)-positive patients undergoing computed tomography (CT) chest diagnosed with intrathoracic lymphadenopathy. COPD, chronic obstructive pulmonary disease; IRIS, immune reconstitution inflammation syndrome; MLN, mediastinal lymphadenopathy; NSCLC, non-small-cell lung cancer; TB, tuberculosis.

The observational nature of the study meant that ethical approval was not required, as determined by the United Kingdom National Research Ethics Service. The design, analysis and report of this study conform to the Standard of Reporting Diagnostic Accuracy statement.¹⁸

RESULTS

Two hundred seventy-one consecutive patients underwent chest CT in the study period. All patients were HIV-1 antibody-positive. Significant (>10 mm) intrathoracic lymphadenopathy was present in 52 patients (19%). A specific diagnosis was made in 48 cases (92%). Of the four patients without a diagnosis, three were lost to follow-up, and one patient had persistent calcified MLN attributed to previous mycobacterial infection.

Clinical indication for CT

Abnormal chest X-ray (21.8%), weight loss plus night sweats and/or fever (10.3%), and shortness of breath (5.9%) were the three commonest clinical indications for CT (Table S1 in the online supporting information for full details).

Demographic, clinical and pathological characteristics

The median age (interquartile range) of the population with intrathoracic lymphadenopathy was 40 (35–44) years, and their demographic characteristics are summarized in Table 1.

Twenty-four (46%) patients were receiving cART, 19 were cART-naïve, and cART status was unclear for nine (17%) patients. There were no relevant differences in demographic characteristics between the cART/cART-naïve patients. The majority (61%) had

Table 1 Demographic characteristics of the study population

Variable	Number (%)
Age, median years (IQR)	40 (35–44)
Sex	
Male	46 (88.5)
Female	6 (11.5)
Ethnicity	
White	32 (61.5)
African Caribbean	12 (23.1)
Asian	2 (3.8)
Other	6 (11.5)
HIV risk factor [†]	
MSM	28 (53.8)
Heterosexual	20 (38.5)
Bisexual	1 (1.9)
Vertical transmission	1 (1.9)
Intravenous drug use	5 (9.6)

[†] One heterosexual patient was infected through vertical transmission; one MSM patient and one heterosexual patient were intravenous drug users.

IQR, interquartile range; MSM, men who have sex with men.

started cART at least 1 year prior to undergoing CT thorax. Seventeen (90%) of the 19 cART-naïve patients had started cART following CT.

Twenty-seven patients had a CD4 lymphocyte count below 250 cells \times 10⁶/L at the time of CT (see Table 2).

Spectrum of disease

The aetiologies of MLN are summarized in Table 2. Tuberculosis was the single most common diagnosis accounting for nine (17%) cases. In total, 17 patients (33%) had a diagnosis of malignancy with lymphoma accounting for eight (15%) cases. Two cases of immune reconstitution inflammation syndrome (IRIS) were identified.

In patients on cART, lymphoma (17%) and bacterial pneumonia (13%) were the commonest diagnoses with tuberculosis accounting for 8% of cases only. In cART-naïve patients, tuberculosis (26%) was the commonest diagnosis, with lymphoma and bacterial pneumonia accounting for 11% of cases each.

Mode of diagnosis

Final diagnoses were established by histopathology in 24 cases (50%), histopathology with microbiology in five cases (10%), microbiology in seven (15%), and clinical and/or radiological follow-up in 11 patients (23%). Flexible bronchoscopy was done in nine cases (17%).

Histopathological sampling was performed using ultrasound-guided aspiration of peripheral lymph nodes (ultrasound-guided fine needle aspiration) ($n = 19$), mediastinoscopy ($n = 3$) or endobronchial ultrasound-guided transbronchial needle aspiration ($n = 3$).

CT findings

Using the Mountain–Dresler lymph node map,¹⁹ the most frequently involved mediastinal node stations were 2, 4, 7 and 8 (see Table 3). Lymph node size varied from 1 to 7 cm with a median size (interquartile range) of 1.55 cm (1.28–2.55).

The radiological features observed for each diagnosis are shown in Table S2 in the online supporting information. Extrathoracic lymphadenopathy, lung nodules and consolidation were the three most common radiological findings and were observed in 58% ($n = 30$), 54% ($n = 28$) and 37% ($n = 19$) of patients, respectively. Extrathoracic lymphadenopathy was a feature in six cases (75%) of lymphoma and all cases of Kaposi's sarcoma.

Clinical and radiographic predictors

In the logistic regression model for predicting a diagnosis of malignancy, the following covariates were included: age, ethnicity, HIV risk factor, absolute CD4 count, parenchymal CT findings, presence of extrathoracic lymphadenopathy, lymph node maximum size and presence of necrotic lymph nodes.

In the univariate analysis, increased size of lymph nodes appeared to be associated with an increased risk of malignancy, whereas lung consolidation on CT appeared to be associated with non-malignant disease.

The multivariate analysis confirmed that the presence of consolidation on CT scan significantly reduced the OR of malignancy in the MLN (OR 0.03, 95% confidence interval 0.002–0.422; $P = 0.009$). It also confirmed that larger lymph nodes were more likely to be malignant, with an increase of 1 cm in short axis resulting in a 2.89 increase in the odds of malignancy (95% confidence interval 1.24–6.71; $P = 0.014$). Age, ethnicity, HIV risk factor, absolute CD4 count, extrathoracic lymphadenopathy and presence of necrotic lymph nodes were not associated with malignancy (Table 4).

DISCUSSION

This is the first study to assess the aetiology and mode of diagnosis of HIV-infected patients with MLN in the era of combination ART. Important findings have been made that impact diagnosis and management.

Significant MLN was a common finding (19%) in HIV-infected patients undergoing chest CT for assessment of respiratory symptoms. Malignancy was a frequent diagnosis, accounting for a third of cases (33%) with non-HIV-related malignancies representing a significant proportion of neoplasms (29%). IRIS was identified for the first time as an aetiology of MLN. Radiographic findings that may be useful predictors of the aetiology of MLN were identified. Finally, MLN sampling in this population is often necessary and can be successfully and safely accomplished by either endoscopic ultrasound-fine needle aspiration or endobronchial ultrasound-guided transbronchial needle aspiration.

Two other previously published studies addressed the significance of MLN in HIV-infected patients;^{8,10}

Table 2 Aetiologies of MLN and CD4 count at time of diagnosis

Diagnosis	CD4 lymphocyte count (cells × 10 ⁶ /L) [†]				Total n (%)
	<200	200–500	>500	Unknown	
Tuberculosis	7	1	1	0	9 (17)
Non-tuberculous mycobacteria	1	1	1	0	3 (6)
PCP	1	1	0	0	2 (4)
Bacterial pneumonia	1	3	1	0	5 (10)
Other fungal infections [‡]	0	2	1	0	3 (6)
Lymphoma	2	3	1	2	8 (13.3)
Other malignancy [‡]	1	1	2	1	5 (10)
Kaposi sarcoma	1	1	2	0	4 (8)
Castleman's disease	0	1	0	0	1 (2)
IRIS	2	0	0	0	2 (4)
Other [‡]	2	3	1	0	6 (11)
Unknown				4	4 (8)
Total	18	17	10	7	52

[†] CD4 groups according to CDC surveillance case definition for HIV.¹⁷

[‡] Three patients with non-small cell lung cancer (one poorly differentiated non-small cell lung cancer, one anaplastic large cell carcinoma and one squamous cell lung cancer), one patient with prostate cancer and one patient with metastatic poorly differentiated carcinoma.

[§] One patient with *Aspergillosis*, one patient with *Cryptococcus*, one patient with *Candida*.

[¶] One patient with pulmonary oedema, one patient with sepsis, one patient with endocarditis, one patient with decompensated chronic liver disease, one patient with sarcoidosis and one patient with infective exacerbation of chronic obstructive pulmonary disease.

CDC, Center for Disease Control and Prevention; HIV, human immunodeficiency virus; IRIS, immune reconstitution inflammatory syndrome; MLN, mediastinal lymphadenopathy; PCP, *Pneumocystis jirovecii* pneumonia.

Table 3 Distribution of enlarged mediastinal lymph nodes by station¹⁹

LN station	Number of patients (n)
1	19
2	33
3	27
4	30
5	19
6	15
7	30
8	30
9	6
10	28
11	8

LN, lymph node.

however, both were undertaken in the pre-ART era. The frequency of MLN in our study (20%) is comparable with the series by Jasmer *et al.* (35%).⁸ In both series tuberculosis, bacterial pneumonia and lymphoma were the three most common diagnosis, whereas mycobacterial disease and lymphoma accounted for the majority of cases in the Fishman and Sagar series.¹⁰ However, some differences can be observed in the spectrum of disease. Compared with Jasmer *et al.*, our series shows an important decline in the diagnosis of bacterial pneumonia (21% vs 10%) and a marked increase in the number of non-HIV related malignancies (3% vs 11%).

In our series, we also describe two cases of IRIS, which were not identified by Jasmer *et al.* To our knowledge, this is the first time IRIS is reported as aetiology of MLN in HIV-infected patients. Although it has been associated with a range of opportunistic infections, mycobacteria are the infections most commonly implicated in IRIS.²⁰ In our series, one of the IRIS cases was associated with *Mycobacterium avium* complex infection. The patient had a baseline CD4 count of 70 cells × 10⁶/L and presented with fever and lymphadenitis within 1 month of starting combination ART. This is in line with the typical presentation of *Mycobacterium avium* complex IRIS.²¹ The other patient with IRIS had been diagnosed with cryptococcal meningitis the year before, and cART was started at that stage.

The observed differences can have several explanations. First, and perhaps more importantly, the study periods were different with the Jasmer *et al.* series reporting findings when cART was not available. In fact, when stratified by cART status, the spectrum of disease of the cART-naïve group was similar to that observed by Jasmer *et al.* Our findings are also consistent with the results from several recent studies^{5,22–24} that have shown a change in the overall spectrum of pulmonary disease in patients with HIV infection with the use of cART. In fact, data from two major longitudinal studies^{22,24} have demonstrated a reduction in the rates of bacterial pneumonia and the emergence of IRIS associated with antiretroviral treatment. Other studies have demonstrated that the proportion of non-HIV-related cancers has increased significantly with the use of cART.^{25,26} Differences between study populations, particularly ethnicity

Table 4 Univariate and multivariate analyses of factors predictive of malignancy in HIV-positive patients with MLN

Covariate	Unadjusted OR for malignancy	Univariate, <i>P</i> -value	Adjusted OR for malignancy (95% CI)	Multivariate, <i>P</i> -value
Age	1.022 (0.957–1.091)	0.522	—	—
Ethnicity	0.939 (0.665–1.327)	0.722	—	—
Sexual Orientation	1.564 (0.683–3.582)	0.290	—	—
Absolute CD4 count	1.533 (0.638–3.679)	0.339	—	—
LN necrosis	1.038 (0.264–4.089)	0.957	—	—
Lung parenchymal cavity/cyst formation	0.211 (0.024–1.845)	0.160	—	—
Extrathoracic LN	1.267 (0.539–2.982)	0.587	1.809 (0.530–6.163)	0.344
LN maximum size (cm)	1.452 (0.927–2.274)	0.103	2.890 (1.245–6.709)	0.014
Lung consolidation	0.141 (0.028–0.712)	0.018	0.031 (0.002–0.422)	0.009

—, not calculated as univariate *P*-value >0.1; CI, confidence interval; HIV, human immunodeficiency virus; LN, lymph node; MLN, mediastinal lymphadenopathy; OR, odds ratio.

(our population was predominantly White (61.5%), whereas in Jasmer *et al.*, White and African American ethnic groups accounted for 43% and 41% of cases) and HIV risk factors (intravenous drug use 9.6% vs 30%), may also explain the variation in the results.

Previous studies established necrotic lymph nodes for mycobacterial disease, airways disease for bacterial pneumonia and absence of pulmonary nodules for lymphoma as radiological predictors for those aetiologies.⁸ In our series, multivariate analysis demonstrated that the presence of consolidation (OR 0.03, *P* = 0.009) is an independent predictor for having a diagnosis of non-malignant disease, whereas larger lymph nodes increase the likelihood (OR 2.89, *P* = 0.014) of malignancy. The results demonstrate that the high frequency of MLN and the wide spectrum of disease pose important diagnostic challenges. The high prevalence of malignancy in this setting also emphasizes the need for a pathological diagnosis where possible. In our study, 68% of histological samples were obtained by ultrasound-guided aspiration of peripheral lymph nodes, underlining the importance of a thorough physical exam. For MLN sampling, mediastinoscopy was performed as frequently as endobronchial ultrasound-guided transbronchial needle aspiration. This may owe to the limited availability of endobronchial ultrasound-guided transbronchial needle aspiration throughout the first years covered by our study. Recent studies have demonstrated that endobronchial ultrasound-guided transbronchial needle aspiration can obviate the need for mediastinoscopy in patients with MLN.^{14,27}

Our study has a number of limitations. Data were obtained retrospectively from electronic records review. However, we attempted to enhance the validity of the results by independent blinded review of the chest CT scans with prospective recording of findings. Due to the retrospective design, there were no standardized criteria for having a CT scan of the chest and so it is difficult to exclude some selection bias. However, our study is consistent with previous reports in regards to incidence of MLN and main diagnoses.^{8,9} Finally, this is a single-centre study with a relatively small sample size, and therefore, the

results may not be generalizable, as significant discrepancies in demographics, access to care, mode of transmission, and availability of cART are common among the HIV-infected population.

In the era of cART, opportunistic infections remain frequent causes of MLN in HIV-positive patients, but malignancy now may have a higher prevalence. Although certain findings are predictors of non-malignant disease, pathological diagnosis of MLN in HIV-positive patients should be pursued whenever possible.

Acknowledgement

This study was partly undertaken at University College London Hospitals/University College London who received a proportion of funding from the Department of Health's NIHR Biomedical Research Centres funding scheme (N.N., S.M.J.). S.M.J. is a Wellcome Trust Senior Fellow in Clinical Science.

REFERENCES

- Wallace JM, Hansen NI, Lavange L, Glassroth J, Browdy BL, Rosen MJ, Kvale PA, Mangura BT, Reichman LB, Hopewell PC. Respiratory disease trends in the Pulmonary Complications of HIV Infection Study cohort. Pulmonary Complications of HIV Infection Study Group. *Am. J. Respir. Crit. Care Med.* 1997; **155**: 72–80.
- Rosen MJ, Clayton K, Schneider RF, Fulkerson W, Rao AV, Stansell J, Kvale PA, Glassroth J, Reichman LB, Wallace JM *et al.* Intensive care of patients with HIV infection: utilization, critical illnesses, and outcomes. Pulmonary Complications of HIV Infection Study Group. *Am. J. Respir. Crit. Care Med.* 1997; **155**: 67–71.
- Miller R. HIV series HIV-associated respiratory diseases. *Lancet* 1996; **348**: 307–12.
- Crothers K, Butt AA, Gibert CL, Rodriguez-Barradas MC, Crystal S, Justice AC. Increased COPD among HIV-positive compared to HIV-negative veterans. *Chest* 2006; **130**: 1326–33.
- Crothers K, Huang L, Goulet JL, Goetz MB, Brown ST, Rodriguez-Barradas MC, Oursler KK, Rimland D, Gibert CL, Butt AA *et al.* HIV infection and risk for incident pulmonary diseases in the combination antiretroviral therapy era. *Am. J. Respir. Crit. Care Med.* 2011; **183**: 388–95.
- Shiels MS, Pfeiffer RM, Gail MH, Hall HI, Li J, Chaturvedi AK, Bhatia K, Uldrick TS, Yarchoan R, Goedert JJ *et al.* Cancer burden in the HIV-infected population in the United States. *J. Natl Cancer Inst.* 2011; **103**: 753–62.

- 7 Frisch M, Biggar RJ, Engels EA, Goedert JJ. Association of cancer with AIDS-related immunosuppression in adults. *JAMA J. Am. Med. Assoc.* 2001; **285**: 1736–45.
- 8 Jasmer RM, Gotway MB, Creasman JM, Webb WR, Edinburgh KJ, Huang L. Clinical and radiographic predictors of the etiology of computed tomography-diagnosed intrathoracic lymphadenopathy in HIV-infected patients. *J. Acquir. Immune Defic. Syndr.* 2002; **31**: 291–8.
- 9 Hartman TE, Primack SL, Müller NL, Staples CA. Diagnosis of thoracic complications in AIDS: accuracy of CT. *Am. J. Roentgenol.* 1994; **162**: 547–53.
- 10 Fishman JE, Sagar M. Thoracic lymphadenopathy in HIV patients: spectrum of disease and differential diagnosis. *AIDS Patient Care STDS* 1999; **13**: 645–9.
- 11 Kang EY, Staples CA, McGuinness G, Primack SL, Müller NL. Detection and differential diagnosis of pulmonary infections and tumors in patients with AIDS: value of chest radiography versus CT. *Am. J. Roentgenol.* 1996; **166**: 15–9.
- 12 De Leyn P, Lardinois D, Van Schil PE, Rami-Porta R, Passlick B, Zielinski M, Waller DA, Lerut T, Weder W. ESTS guidelines for preoperative lymph node staging for non-small cell lung cancer. *Eur. J. Cardiothorac. Surg.* 2007; **32**: 1–8.
- 13 Lowe SM, Kocjan GI, Edwards SG, Miller RF. Diagnostic yield of fine-needle aspiration cytology in HIV-infected patients with lymphadenopathy in the era of highly active antiretroviral therapy. *Int. J. STD AIDS* 2008; **19**: 553–6.
- 14 Navani N, Molyneaux PL, Breen RA, Connell DW, Jepson A, Nankivell M, Brown JM, Morris-Jones S, Ng B, Wickremasinghe M *et al.* Utility of endobronchial ultrasound-guided transbronchial needle aspiration in patients with tuberculous intrathoracic lymphadenopathy: a multicentre study. *Thorax* 2011; **66**: 889–93.
- 15 Glazer GM, Gross BH, Francis IA, Bookstein FL, Orringer B. Number and size according to american thoracic society mapping normal nodes: mediastinal lymph. *Am. J. Roentgenol.* 1985; **144**: 261–5.
- 16 Hansell DM, Bankier AA, MacMahon H, McLoud TC, Müller NL, Remy J. Fleischner Society: glossary of terms for thoracic imaging. *Radiology* 2008; **246**: 697–722.
- 17 Schneider E, Whitmore S, Glynn KM, Dominguez K, Mitsch A, McKenna MT. Revised surveillance case definitions for HIV infection among adults, adolescents, and children aged <18 months and for HIV infection and AIDS among children aged 18 months to <13 years. *MMWR Recomm. Rep.* 2008; **57**(RR-10): 1–12.
- 18 Bossuyt PM, Reitsma JB, Bruns DE, Gatsonis CA, Glasziou PP, Irwig LM, Lijmer JG, Moher D, Rennie D, de Vet HCW. Towards complete and accurate reporting of studies of diagnostic accuracy: the STARD initiative. *BMJ* 2003; **326**: 41–4.
- 19 Mountain CF, Dresler CM. Regional lymph node classification for lung cancer staging. *Chest* 1997; **111**: 1718–23.
- 20 Lawn SD, Bekker LG, Miller RF. Immune reconstitution disease associated with mycobacterial infections in HIV-infected individuals receiving antiretrovirals. *Lancet Infect. Dis.* 2005; **5**: 361–73.
- 21 French MA, Price P, Stone SF. Immune restoration disease after antiretroviral therapy. *AIDS* 2004; **18**: 1615–27.
- 22 Grubb JR, Moorman AC, Baker RK, Masur H. The changing spectrum of pulmonary disease in patients with HIV infection on antiretroviral therapy. *AIDS* 2006; **20**: 1095–107.
- 23 Hull MW, Phillips P, Montaner JSG. Changing global epidemiology of pulmonary manifestations of HIV/AIDS. *Chest* 2008; **134**: 1287–98.
- 24 Crothers K, Thompson BW, Burkhardt K, Morris A, Flores SC, Diaz PT, Chaisson RE, Kirk GD, Rom WN, Huang L. HIV-associated lung infections and complications in the era of combination antiretroviral therapy. *Proc. Am. Thorac. Soc.* 2011; **8**: 275–81.
- 25 Bonnet F, Burty C, Lewden C, Costagliola D, May T, Bouteloup V, Rosenthal E, Jouglu E, Cacoub P, Salmon D *et al.* Changes in cancer mortality among HIV-infected patients: the Mortalité 2005 survey. *Clin. Infect. Dis.* 2009; **48**: 633–9.
- 26 Cheung MC, Pantanowitz L, Dezube BJ. AIDS-related malignancies: emerging challenges in the era of highly active antiretroviral therapy. *Oncologist* 2005; **10**: 412–26.
- 27 Navani N, Lawrence DR, Kolvekar S, Hayward M, McAsey D, Kocjan G, Falzon M, Capitanio A, Shaw P, Morris S *et al.* Endobronchial ultrasound-guided transbronchial needle aspiration prevents mediastinoscopies in the diagnosis of isolated mediastinal lymphadenopathy: a prospective trial. *Am. J. Respir. Crit. Care Med.* 2012; **186**: 255–60.

Supporting information

Additional Supporting Information may be found in the online version of this article at the publisher's web-site:

Table S1 Clinical indications for CT scan of the chest in the study population.

Table S2 Radiological features by diagnosis.

Appendix S1 Diagnostic criteria for different aetiologies of mediastinal lymphadenopathy in HIV-infected patients.