

REVIEW

¹⁸F-2-fluoro-2-deoxyglucose uptake in or adjacent to blood vessel walls

Yoichi Otomi¹, Hideki Otsuka², Kaori Terazawa¹, Hayato Nose^{1,3}, Michiko Kubo¹, Kazuhide Yoneda¹, Kaoru Kitsukawa¹, and Masafumi Harada¹

¹Department of Radiology, Institute of Health Bioscience, the University of Tokushima Graduate School, Tokushima, Japan, ²Department of Medical Imaging, Institute of Health Bioscience, the University of Tokushima Graduate School, Tokushima, Japan, ³Department of Radiology, Oe Kyodou Hospital, Tokushima, Japan

Abstract : Incidental ¹⁸F-2-fluoro-2-deoxyglucose (FDG) uptake in blood vessel walls is sometimes demonstrated during routine oncologic imaging with positron emission tomography/computed tomography (PET/CT). FDG uptake in vessel walls can also be seen under some non-physiological conditions such as vasculitis and arteriosclerosis. Radiologists need to be aware of the diseases which can exhibit FDG uptake in the vessel wall for proper interpretation. *J. Med. Invest.* 60 : 15-20, February, 2013

Keywords : blood vessel wall, ¹⁸F-2-fluoro-2-deoxyglucose, positron emission tomography/computed tomography

INTRODUCTION

¹⁸F-2-fluoro-2-deoxyglucose (FDG) positron emission tomography/computed tomography (PET/CT) has an expanding role in the diagnosis and staging of many tumors. During routine oncology PET/CT scanning we sometimes see incidental FDG uptake in blood vessel walls. Herein, we show FDG-PET/CT images and discuss cases where there was uptake of FDG in or adjacent to the vessel wall.

ARTERIOSCLEROSIS

In daily PET examination patients without a history of vasculitis often exhibit a certain degree of FDG uptake in the artery walls. It is believed that

this is related to the inflammatory component of arteriosclerosis and that FDG is taken up by inflammatory cells, predominantly the macrophages (1). Mild to moderate FDG accumulation in the artery walls is observed in arteriosclerosis (Fig. 1). This is quite a frequent finding and it has been reported that among 149 patients (61 males and 88 females ; age range 5-83 years) who underwent whole-body PET scans for the assessment of non-cardiovascular disorders, 145 were noted to have visible uptake in at least one segment of the large vessels (1).

ARTERIAL PLAQUE

In the case shown in Figure 2 high levels of FDG accumulation were observed in the arterial plaque and this was believed to be due to active atherosclerotic changes in the arteries. In contrast, it has been reported that sites of calcification considered to represent inactive and stable atherosclerosis did not show FDG uptake (2). It was found that 50 out of 85 patients had at least one area of FDG uptake

Received for publication December 3, 2012 ; accepted February 26, 2013.

Address correspondence and reprint requests to Yoichi Otomi, Department of Radiology, Tokushima University Hospital, 2-50-1 Kuramoto-cho, Tokushima 770-8503, Japan and Fax : +81-88-633-7174.

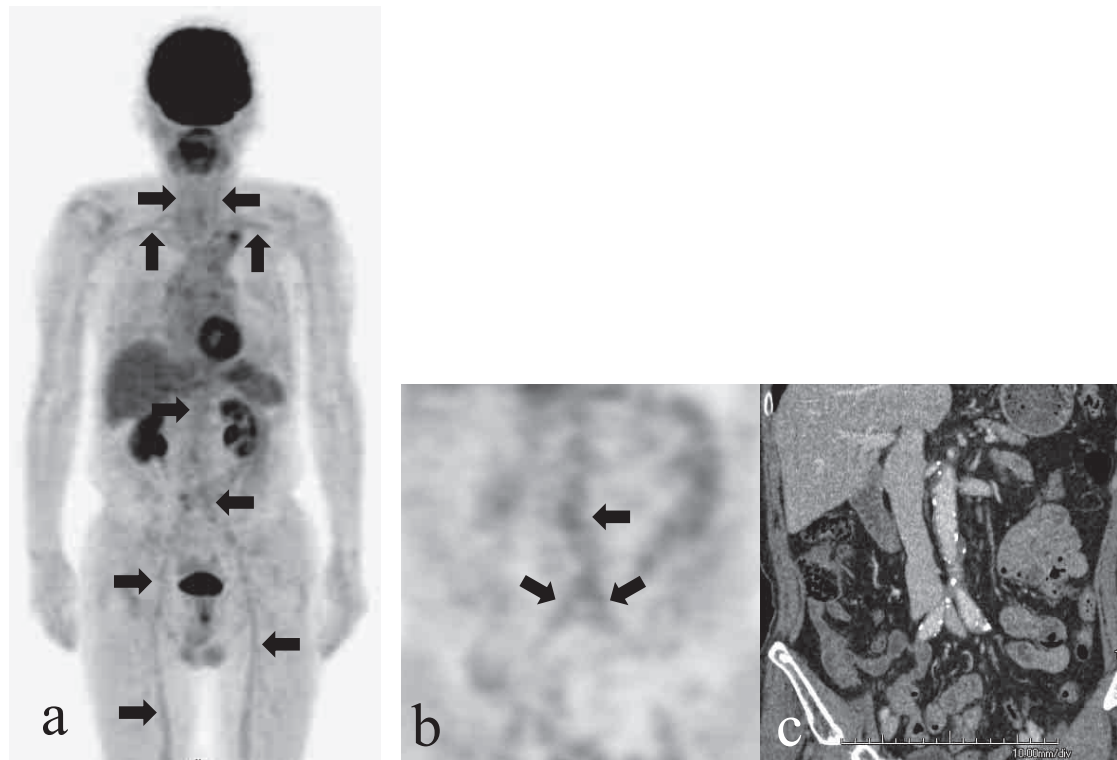

Fig. 1. A 78-year-old man with arteriosclerosis. (a) FDG-PET 3D MIP image, (b) coronal FDG-PET image and (c) coronal contrast-enhanced CT image. Mild to moderate FDG uptake in the artery walls is shown (arrows).

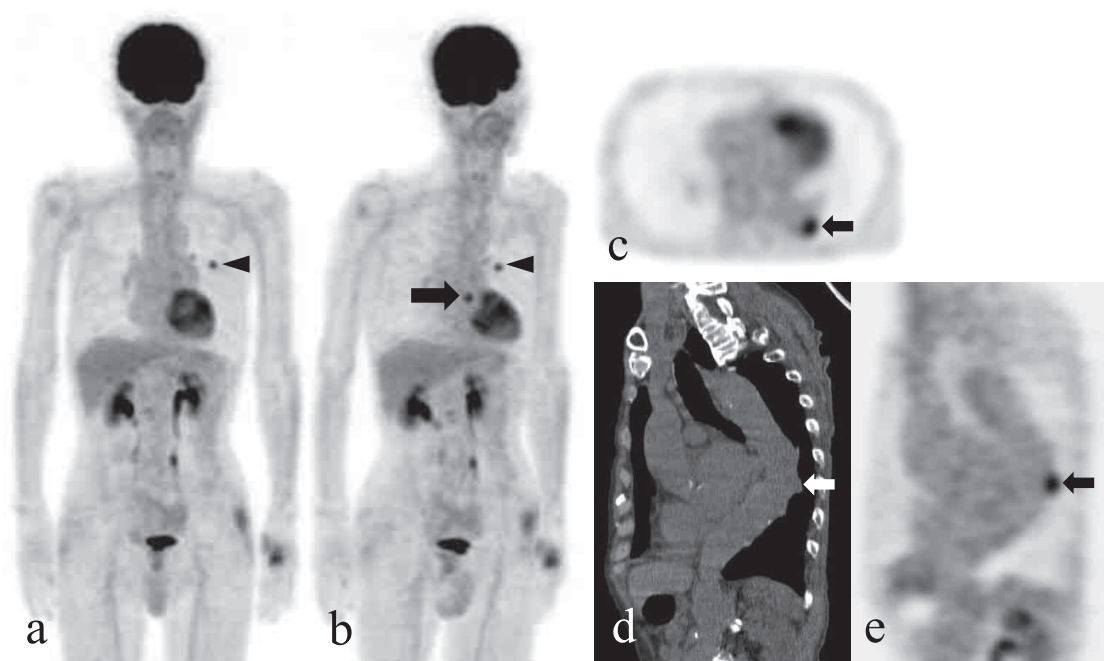

Fig. 2. A 77-year-old man with arterial plaque. (a, b) FDG-PET 3D MIP images, (c) axial FDG-PET image, (d) sagittal CT image and (e) sagittal FDG-PET image. Focal uptake that can be seen in the thoracic descending aorta is considered to be arterial plaque (arrows). Small nodular shaped FDG uptake area visible in the left lung lobe was certified pathologically as lung cancer (arrowhead).

in the thoracic aortic wall (2). Fourteen of these 50 patients showed focal FDG uptake. The FDG uptake sites were mostly distinct from the calcification sites and may possibly have been located in

areas of metabolic activity associated with atherosclerotic changes (2). PET can reveal active arterial plaque.

TAKAYASU DISEASE

In the case with Takayasu disease, high levels of FDG accumulation were observed in large vessels such as the thoracic and abdominal aorta, the subclavian artery and the common carotid artery. Contrast CT examinations revealed wall thickening accompanying contrast effects at locations corresponding to the accumulation areas as shown in Figure 3. It has been reported that FDG imaging identifies more regions of the aorta and its branches that are involved in the inflammatory process than MRI, and that FDG-PET is more reliable than MRI in the early recognition of aortitis (3, 4). If the diagnosis of Takayasu disease is late, it may become life-threatening or necessitate surgery. PET/CT is valuable in the recognition of the early phase of Takayasu disease.

GRAFT INFECTION

In the case in which high levels of focal FDG uptake were observed in parts of the grafted areas of the great vessels, a diagnosis of graft infection was obtained (Fig. 4). This uptake disappeared after antibiotic treatment and proved useful in assessing the

treatment effect (Fig. 4). However, even in cases involving no infection or inflammation, diffuse FDG uptake was sometimes observed along the graft due

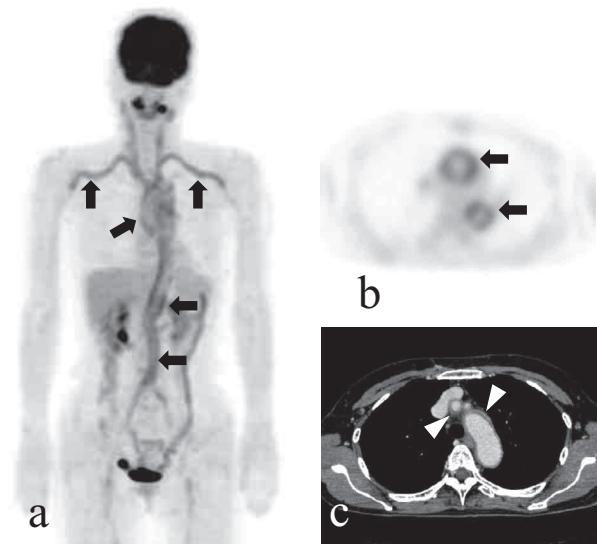

Fig. 3. A 62-year-old woman with Takayasu disease. (a) FDG-PET 3D MIP image, (b) axial FDG-PET image and (c) axial contrast-enhanced CT image. Strong uptake can be seen in the artery walls of the aorta, the subclavian arteries, the common carotid arteries (arrows). Contrast-enhanced CT examination shows wall thickening accompanying contrast effects at locations corresponding to the uptake areas (arrowheads).

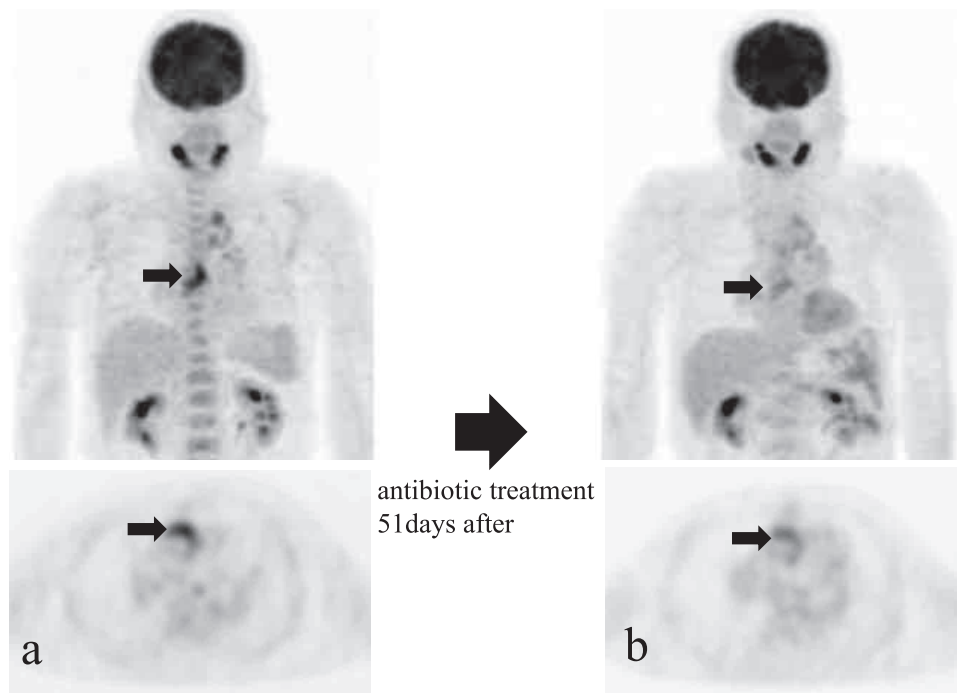

Fig. 4. A 69-year-old man with graft infection. (a) FDG-PET 3D MIP and axial FDG-PET images before antibiotic treatment, (b) FDG-PET 3D MIP and axial FDG-PET images at 51 days after antibiotic treatment. Localized FDG uptake can be seen in part of the grafted area of the aortic arch (arrows). After antibiotic treatment, this uptake became minimal and the symptoms of fever disappeared.

to granulation tissue in the grafted area. Although such cases are considered to indicate physiological uptake, the identification of such uptake is often difficult. To distinguish between infected and non-infected aortic grafts, the pattern of FDG uptake in the grafted areas is important. Focal or segmental FDG uptake has been shown to be associated with active infection, and diffuse uptake along the graft with nonspecific inflammation (5). Focal FDG uptake can be a sign of graft infection. In cases with a history of artery graft placement and high levels of focal uptake in grafted areas, with the symptoms and the findings of inflammation, it is necessary to consider the possibility of graft infections. FDG-PET is therefore useful for reasons such as the ability to assess whether there is a focus suspected of being inflammation in any other region.

SUPERIOR VENA CAVA INVASION BY MEDIASTINAL LARGE B-CELL LYMPHOMA

Invasion by nearby malignant tumors can cause abnormal uptake through the vessel wall and into the lumen. We present a case of malignant lymphoma with superior vena cava (SVC) syndrome (Fig. 5). This patient suffered face edema and ultrasonography located a mass which had caused SVC occlusion. SVC invasion by malignant lymphoma is one factor which can cause SVC syndrome (6). Primary mediastinal large B-cell lymphoma is a

frequent cause of superior vena cava syndrome. We examined malignant tumors such as retroperitoneal leiomyosarcomas that arose primarily from the inferior vena cava or were secondarily involved. These lesions also showed abnormally high uptake of FDG in the vessel wall (Fig. 6).

RETROPERITONEAL FIBROSIS

Retroperitoneal fibrosis (RPF) is a rare collagen vascular disease characterized by fibro-inflammatory tissue, typically surrounding the abdominal aorta and iliac arteries. RPF is generally idiopathic but secondary RPF can be associated with certain drugs, malignant diseases, infection and surgery (7). In idiopathic RPF, an exaggerated inflammatory response to atherosclerosis has been implicated in its pathogenesis. Therefore, some investigators use the term chronic periaortitis rather than idiopathic RPF (7).

In our case, moderate FDG uptake along the abdominal aorta and iliac artery was proven to correspond to outgrowth of soft tissue using CT (Fig. 7). FDG-PET allows for whole-body imaging. As such, it can reveal other diseased sites such as those seen in multifocal fibrosclerosis, and it can also detect occult neoplastic or infectious processes with which RPF can be associated or secondary to. Finally, in idiopathic RPF, FDG-PET can be used to assess the full extent of vascular inflammatory involvement (8).

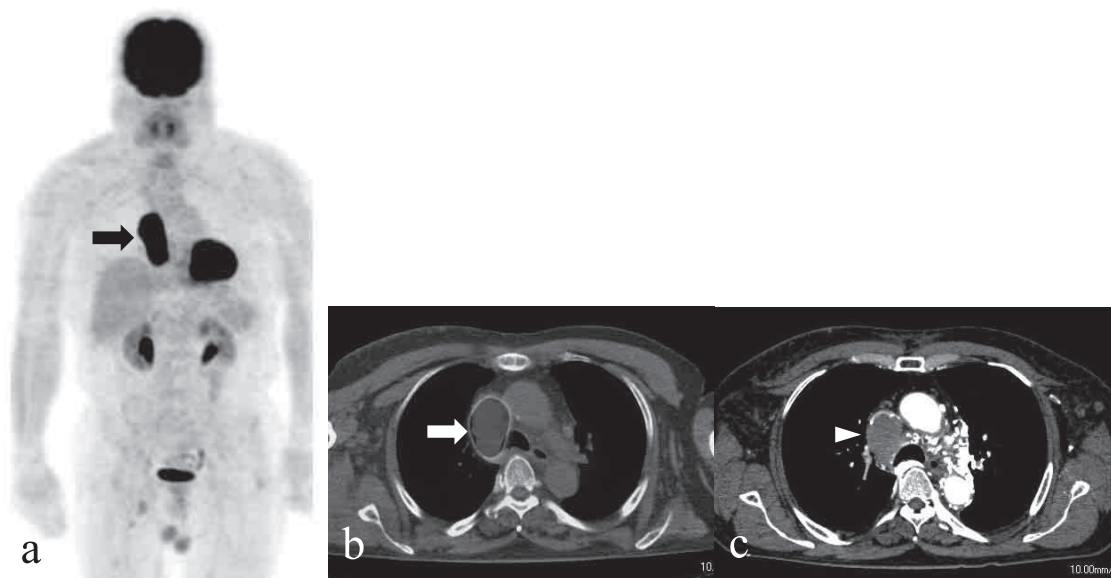

Fig. 5. A 74-year-old man with SVC invasion of a large mediastinal B-cell lymphoma. (a) FDG-PET 3D MIP image, (b) axial PET/CT fusion image and (c) axial contrast-enhanced CT image and showing high FDG uptake in the blood vessels (arrows). A tumor with soft tissue density can be seen in the superior vena cava (arrowhead).

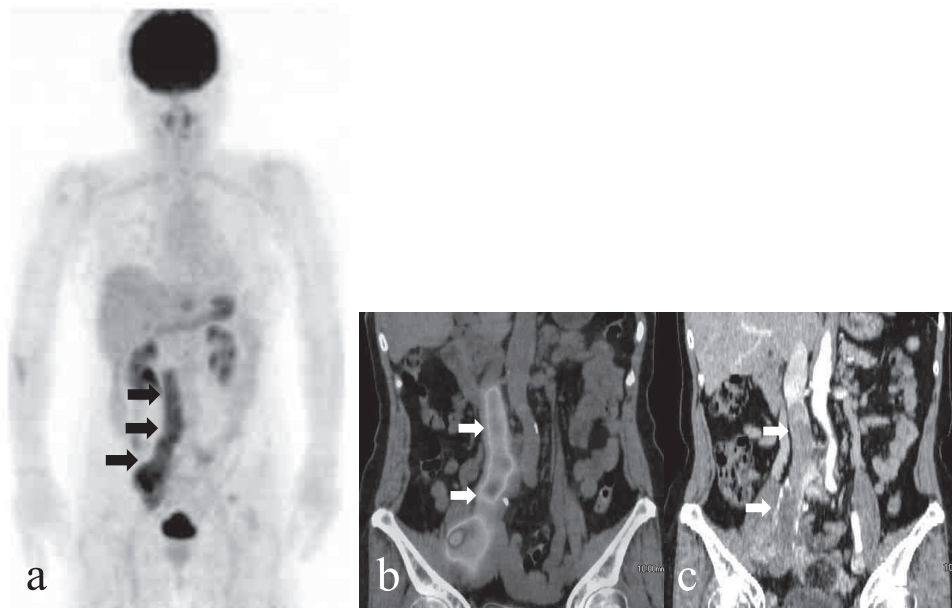

Fig. 6. A 63-year-old woman with retroperitoneal leiomyosarcoma. (a) FDG-PET 3D MIP image, (b) coronal PET/CT fusion image and (c) coronal contrast-enhanced CT image. Strong FDG uptake can be observed in the tumor progressing to the lumen of the inferior vena cava (arrows).

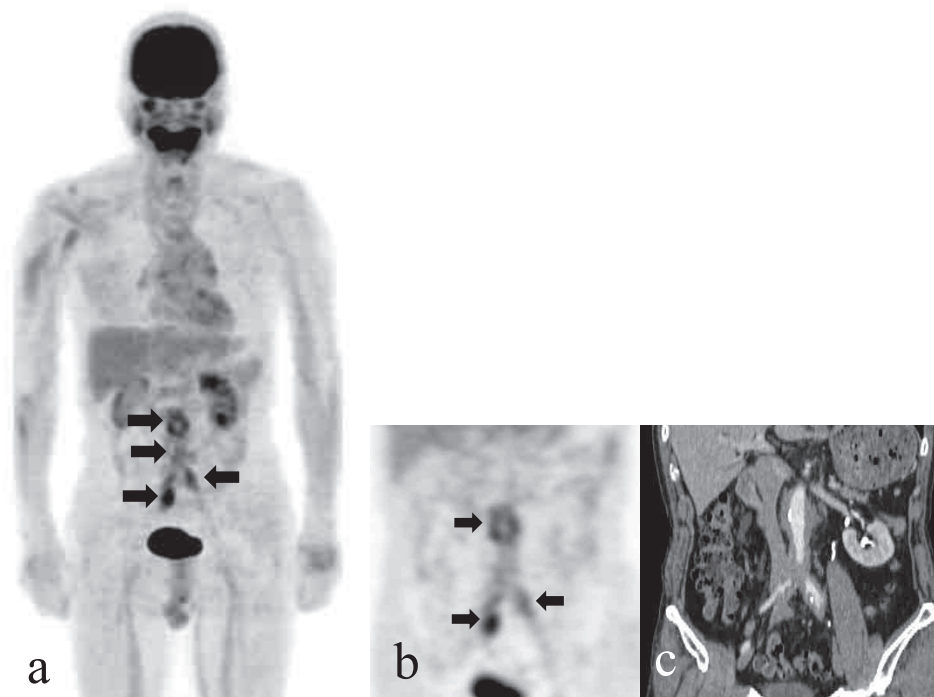

Fig. 7. A 79-year-old man with retroperitoneal fibrosis. (a) FDG-PET 3D MIP image, (b) coronal FDG-PET image and (c) coronal contrast-enhanced CT image. There initially appeared to be uptake in the artery walls of the abdominal aorta and both common iliac arteries (arrows), but comparisons with contrast-enhanced CT images revealed that there was uptake in areas demonstrating the outgrowth of soft tissue surrounding the arteries.

CONCLUSION

FDG uptake in vessel walls can be seen under some non-physiological conditions. We present images of various diseases which show FDG uptake

in the blood vessel walls, such as in areas associated with arteriosclerosis and Takayasu disease, and in areas adjacent to blood vessel walls such as those involving invasion by nearby malignant tumors and RPF.

CONFLICT OF INTEREST

None of the authors have any conflicts of interest associated with this study.

REFERENCES

1. Bural GG, Torigian DA, Chamroonrat W, Houseni M, Chen W, Basu S, Kumar R, Alavi A : FDG-PET is an effective imaging modality to detect and quantify age-related atherosclerosis in large arteries. *Eur J Nucl Med Mol Imaging* 35 : 562-569, 2008
2. Tatsumi M, Cohade C, Nakamoto Y, Wahl RL : Fluorodeoxyglucose uptake in the aortic wall at PET/CT : possible finding for active atherosclerosis. *Radiology* 229 : 831-837, 2003
3. Meller J, Grabbe E, Becker W, Vosschenrich R : Value of F-18 FDG hybrid camera PET and MRI in early Takayasu aortitis. *Eur Radiol* 13 : 400-405, 2003
4. Meller J, Strutz F, Siefker U, Scheel A, Sahlmann CO, Lehmann K, Conrad M, Vosschenrich R : Early diagnosis and follow-up of aortitis with [18F]FDG PET and MRI. *Eur J Nucl Med* 30 : 730-736, 2003
5. Fukuchi K, Ishida Y, Higashi M, Tsunekawa T, Ogino H, Minatoya K, Kiso K, Naito H : Detection of aortic graft infection by fluorodeoxyglucose positron emission tomography : comparison with computed tomography. *J Vasc Surg* 42 : 919-925, 2005
6. Maryniak RK, Roszkowska-Purska K : Primary mediastinal large B-cell lymphoma is an important differential among mediastinal tumours. *Pol J Pathol* 53 : 139-144, 2002
7. Jansen I, Hendriksz TR, Han SH, Huiskes AW, van Bommel EF : (18)F-fluorodeoxyglucose position emission tomography (FDG-PET) for monitoring disease activity and treatment response in idiopathic retroperitoneal fibrosis. *Eur J Intern Med* 21 : 216-221, 2010
8. Salvarani C, Pipitone N, Versari A, Vaglio A, Serafini D, Bajocchi G, Salvo D, Buzio C, Greco P, Boiardi L : Positron emission tomography (PET) : evaluation of chronic periaortitis. *Arthritis Rheum* 53 : 298-303, 2005