

CASE REPORT

Safe and successful treatment with afatinib in three postoperative non-small cell lung cancer patients with recurrences following gefitinib/erlotinib-induced hepatotoxicity

Hiroaki Toba, Shoji Sakiyama, Hiromitsu Takizawa, and Akira Tangoku

Department of Thoracic and Endocrine Surgery and Oncology, Institute of Health Biosciences, University of Tokushima Graduate School

Abstract : Background : Gefitinib and/or erlotinib-induced hepatotoxicity sometimes lead to treatment failure in EGFR mutation-positive patients with non-small cell lung cancer (NSCLC), even though the therapeutic effect is evident. **Cases :** Here, we report three postoperative NSCLC patients with recurrences who experienced severe hepatotoxicity while receiving gefitinib and/or erlotinib treatment but could be safely switched to afatinib treatment. **Conclusion :** Afatinib could be a well-tolerated EGFR-TKI that could be chosen for its relatively low hepatotoxicity, which is attributable to its having a different metabolic mechanism compared to other EGFR-TKIs. *J. Med. Invest.* 63 : 149-151, February, 2016

Keywords : afatinib, gefitinib/erlotinib-induced hepatotoxicity, postoperative recurrence, non-small cell lung cancer

INTRODUCTION

Gefitinib and/or erlotinib-induced hepatotoxicity sometimes lead to treatment failure in EGFR mutation-positive patients with non-small cell lung cancer (NSCLC), even though the therapeutic effect is evident. Afatinib is a second-generation EGFR-TKI with a metabolism different from those of gefitinib and erlotinib, although severe transaminase elevation of grade ≥ 3 occurs in 0.4% of afatinib-treated patients (1). Here, we report three postoperative NSCLC patients with recurrences who experienced severe hepatotoxicity while receiving gefitinib and/or erlotinib treatment but could be safely switched to afatinib treatment.

Case 1

A 73-year-old nonsmoking female received left upper lobectomy for adenocarcinoma of the lung (pT2aN0M0, Stage IB, EGFR : exon 21 L858R mutation) (Case 1 in Table 1). Bilateral adrenal metastases occurred at 8 months after operation (Figure 1A). Gefitinib treatment was initiated. After 8 weeks, her serum AST and ALT had increased markedly to 253 U/L and 316 U/L, respectively (grade 3 toxicity according to the Common Terminology Criteria for Adverse Events (CTCAE, version 4.0) (Figure 1B) although computed tomography (CT) revealed tumor size reductions. Next, she received erlotinib treatment. After 6 weeks, her serum AST and ALT levels had increased markedly to 615 U/L and 442 U/L (grade 3) again (Figure 1B). After the regrowth of recurrent sites, afatinib treatment was finally commenced as a fourth-line treatment at a daily dose of 20 mg at 8 months after recurrence. After 7 months of afatinib administration, CT demonstrated that the tumor sizes were reduced without an elevation of transaminase (Figure 1B and 1C).

Case 2

A 63-year-old nonsmoking male received right middle lobectomy for adenocarcinoma of the lung (pT2aN1M0, Stage IIA, EGFR : exon 21 L858R mutation) (Case 2 in Table 1). Multiple plural disseminations occurred at 73 months after operation. Gefitinib treatment was initiated. After 4 weeks, his serum AST and ALT had increased markedly to 267 U/L and 414 U/L (grade 3). Afatinib treatment was commenced as a second-line treatment at a daily dose of 30 mg at 4 months after recurrence. After 7 months of afatinib administration, CT revealed tumor size reductions without an elevation of transaminase.

Case 3

A 63-year-old nonsmoking female received right upper lobectomy for adenocarcinoma of the lung (pT2aN0M0, Stage IB, EGFR : exon 19 deletion) (Case 3 in Table 1). Multiple plural disseminations, and pulmonary and mediastinal lymph node metastases occurred with elevated carcinoembryonic antigen (CEA) at 28 months after operation. Gefitinib treatment was initiated. After 8 weeks, her serum AST and ALT had markedly increased to 397 U/L and 687 U/L (grade 3) although tumor size reductions were evident. After regrowth of the recurrent sites, afatinib treatment was finally commenced at a daily dose of 20 mg as a fifth-line treatment at 23 months after recurrence. After 7 months of afatinib administration, the serum CEA levels showed a marked decrease and CT revealed tumor size reductions without an elevation of transaminase.

DISCUSSION

This is the first report to demonstrate that afatinib treatment could be safely and successfully performed following gefitinib/erlotinib-induced hepatotoxicity in postoperative NSCLC patients with recurrences.

EGFR-TKIs are well known to be key therapeutic drugs for EGFR mutation-positive NSCLC patients. However, despite their evident therapeutic efficacy, they sometimes have to be discontinued due

Received for publication September 18, 2015 ; accepted January 12, 2016.

Address correspondence and reprint requests to Hiroaki Toba, Thoracic and Endocrine Surgery and Oncology, Institute of Health Biosciences, University of Tokushima Graduate School, 18-15 Kuramoto-cho 3, Tokushima 770-8503, Japan and Fax : +81-88-633-9031.

Table 1. Characteristics of patients

	Case 1	Case 2	Case 3
Age (year)/Sex	73/F	63/M	63/F
PS	1	0	0
Smoking	Never	Never	Never
Histology	Ad	Ad	Ad
Operation	Left upper lobectomy	Right middle lobectomy	Right upper lobectomy
Pathological stage	IB	IIA	IB
EGFR-mutation	Exon 21 L858R	Exon 21 L858R	Exon 19 delation
Recurrent site	Bilateral adrenal glands	Pleural dissemination	Pleural dissemination Lung Mediastinal lymph node
D.F.I. (months)	8	73	28
Previous treatments	1st. Gefitinib 2nd. Erlotinib 3rd. CBDCA/PEM	1st. Gefitinib	1st. CBDCA/PEM 2nd. Gefitinib 3rd. S-1 4th. DOC
Hepatotoxicity (grade)	3	3	3
Dose of afatinib (mg)	20	30	20
Duration of afatinib treatment (months)	4	4	4
Response	PR	PR	PR
Adverse events	Paronychia (grade 2) Diarrhea (grade 1) Taste disturbance (grade 1)	Skin rash (grade 2) Diarrhea (grade 1)	Paronychia (grade 1)

Ad : adenocarcinoma, PS : performance status, D.F.I. : disease free interval, CBDCA : carboplatin, PEM : pemetrexed, DOC : docetaxel, PR : partial response

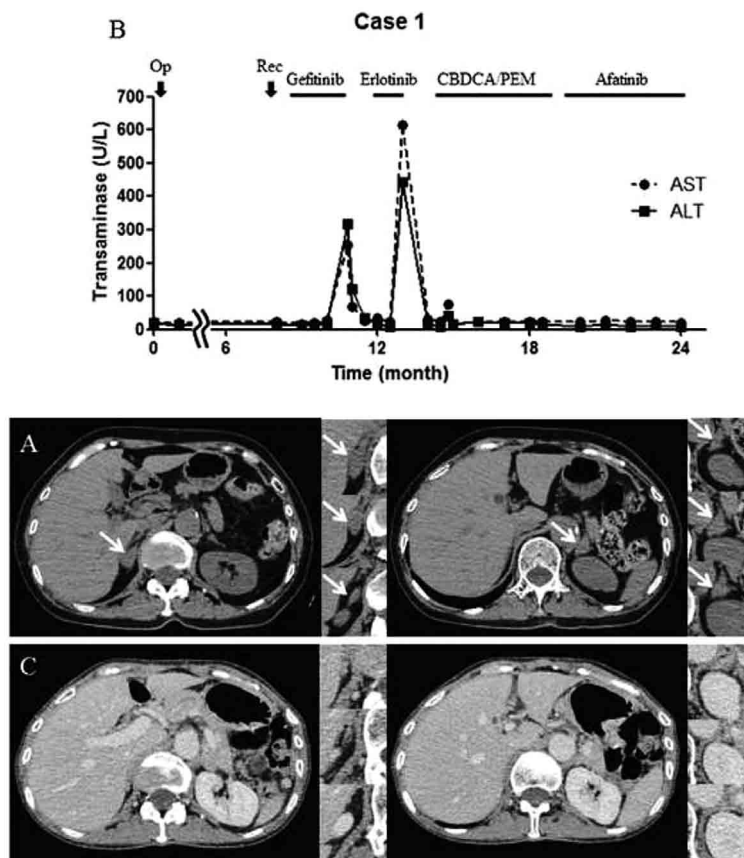

Figure 1. Clinical course in Case 1. A : Computed tomography (CT) revealed enlargement of the bilateral adrenal glands (arrows) at 8 months after operation. B : Changes in alanine aminotransferase (ALT) and aspartate aminotransferase (AST) during gefitinib, erlotinib and afatinib treatment. C : CT revealed the size reduction of recurrent sites after afatinib treatment.

Op : operation, Rec : recurrence, CBDCA/PEM : Carboplatin/Pemetrexed.

to hepatotoxicity or other adverse events (AEs). Thus one study reported a severe transaminase elevation of grade ≥ 3 in 23.6% of gefitinib-treated Japanese patients (the WJTOG3405 study) (2). Afatinib is a second-generation EGFR-TKI and an irreversible inhibitor of all ERBB family receptor tyrosine kinases, and has already shown favorable results for EGFR mutation-positive NSCLC patients in the LUX-Lung 3 study (1). It also induces grade ≥ 3 hepatotoxicity in 0.4% of patients (1). However, it has a different metabolic mechanism than gefitinib and erlotinib. Gefitinib and erlotinib are metabolized in the liver by cytochrome P450 enzymes (CYP) such as CYP3A4, with more than 80% of the administered dose being found in feces (3). On the other hand, Stopfer *et al.* (4) indicated that the metabolism of afatinib is negligible because it exhibits high plasma protein binding of 94.6% in healthy volunteers, and only a small fraction of the total plasma concentration is directly exposed to hepatic metabolism and excretion. This difference has been considered the reason why afatinib treatment exhibits much lower hepatotoxicity compared to gefitinib/erlotinib treatment.

In case 1, both gefitinib and erlotinib were administered, and grade 3 hepatotoxicity occurred even though the therapeutic effects were evident. Conventional chemotherapy would be chosen before afatinib in such a case. However, in this case we judged that an EGFR-TKI would be effective, and indeed, administration of afatinib has so far provided a major therapeutic benefit without hepatotoxicity. On the other hand, in cases 2 and 3, afatinib treatment was directly chosen after the failure of gefitinib treatment, even though erlotinib might not cause severe hepatotoxicity, because 1) the incidence of hepatotoxicity was thought to be much less, and 2) an EGFR-TKI was expected to have an greater therapeutic effect. Takimoto *et al.* (5) reported that polymorphisms of the CYP2D6 gene are associated with gefitinib- and/or erlotinib-induced hepatotoxicity, and thus analysis of these polymorphisms might lead to the choice of an appropriate EGFR-TKI, and a corresponding reduction in drug-induced hepatotoxicity.

Kato *et al.* (6) analyzed just Japanese patients in the LUX-Lung 3 trial. Consequently, 75.9% Japanese patients had dose reductions to 30 mg (33.3%) and 20 mg (42.6%) due to AEs. However, progression-free survival was significant longer with afatinib than cisplatin/pemetrexed, indicating that the lower dose is also acceptable in Japanese patients in terms of its efficacy. That is the reason why we used the lower doses in these 3 patients.

At the present time, afatinib should be used as a second-line EGFR-TKI. However, in the future, afatinib might potentially be chosen as a first-line EGFR-TKI if its effect can be shown to be as good as or better than gefitinib and erlotinib in LUX-Lung 7 and 8 studies.

CONCLUSION

Our case report indicated that afatinib could be a well-tolerated EGFR-TKI that could be chosen for its relatively low hepatotoxicity, which is attributable to its having a different metabolic mechanism compared to other EGFR-TKIs.

CONFLICTS OF INTEREST

None declared.

REFERENCES

1. Sequist LV, Yang JC, Yamamoto N, O'Byrne K, Hirsh V, Mok T, Geater SL, Orlov S, Tsai C, Boyer M, Su W, Bennaoui J, Kato T, Gorbunova V, Lee KH, Shah R, Massey D, Zazulina V, Shahidi M, Schuler M : Phase III study of afatinib or cisplatin plus pemetrexed in patients with metastatic lung adenocarcinoma with EGFR mutations. *J Clin Oncol* 31 : 3327-34, 2013
2. Mitsudomi T, Morita S, Yatabe Y, Negoro S, Okamoto I, Tsurutani J, Seto T, Satouchi M, Tada H, Hirashima T, Asami K, Katakami N, Takada M, Yoshioka H, Shibata K, Kudoh S, Shimizu E, Saito H, Toyooka S, Nakagawa K, Fukuoka M : Gefitinib versus cisplatin plus docetaxel in patients with non-small-cell lung cancer harbouring mutations of the epidermal growth factor receptor (WJTOG3405) : an open label, randomised phase 3 trial. *Lancet Oncol* 11 : 121-8, 2010
3. Ling J, Johnson KA, Miao Z, Rakhit A, Pantze MP, Hamilton M, Lum BL, Prakash C : Metabolism and excretion of erlotinib, a small molecule inhibitor of epidermal growth factor receptor tyrosine kinase, in healthy male volunteers. *Drug Metab Dispos* 34 : 420-6, 2006
4. Stopfer P, Marzin K, Narjes H, Gansser D, Shahidi M, Utterreuther-Fischer M, Ebner T : Afatinib pharmacokinetics and metabolism after oral administration to healthy male volunteers. *Cancer Chemother Pharmacol* 69 : 1051-61, 2012
5. Takimoto T, Kijima T, Otani Y, Nonen S, Namba Y, Mori M, Yokota S, Minami S, Komuta K, Uchida J, Imamura F, Furukawa M, Tsuruta N, Fujio Y, Azuma J, Tachibana I, Kumanogoh A : Polymorphisms of CYP2D6 Gene and Gefitinib-Induced Hepatotoxicity. *Clin Lung Cancer* 14 : 502-7, 2013
6. Kato T, Yoshioka H, Okamoto I, Yokoyama A, Hida T, Seto T, Kiura K, Massey D, Seki Y, Yamamoto N : Afatinib versus cisplatin plus pemetrexed in Japanese patients with advanced non-small cell lung cancer harboring activating EGFR mutations : Subgroup analysis of LUX-Lung 3. *Cancer Sci* 106 : 1202-1211, 2015