

Current status of hepatocellular carcinoma treatment in Japan: Hepatic arterial infusion chemotherapy

著者	Yamashita Tatsuya
journal or publication title	Clinical Drug Investigation
volume	32
number	SUPPL. 2
page range	15-23
year	2012-08-08
URL	http://hdl.handle.net/2297/32482

doi: 10.2165/1163022-S0-000000000-00000

Current Status of Hepatocellular Carcinoma Treatment in Japan: Hepatic Arterial Infusion Chemotherapy

Tatsuya Yamashita^{1,2}

1 Department of Community Medicine and Medical Education, Kanazawa University Graduate School of Medical Science, Kanazawa, Ishikawa, Japan

2 Department of Gastroenterology, Kanazawa University Hospital, Kanazawa, Ishikawa, Japan

Running title: Hepatocellular Carcinoma Treatment in Japan: HAIC

Corresponding author: Tatsuya Yamashita, Department of Gastroenterology, Kanazawa University Hospital, 13-1 Takara-Machi, Kanazawa, Ishikawa, 920-8641 Japan; Tel.: +81-76-265-2861; Fax: +81-76-234-4214; email: ytatsuya@m-kanazawa.jp.

Acknowledgements: The author would like to thank Lyndal Staples and Melanie Gatt from *inScience Communications*, Springer Healthcare, for medical writing support funded by Bayer, Japan. Tatsuya Yamashita is a speaker for Bayer and has no other conflicts of interest and financial disclosure.

Table of Contents

Abstract.....	4
Introduction.....	5
Current Status of Chemotherapy for Hepatocellular Carcinoma in Japan.....	6
Guideline Recommendations for the Use of Hepatic Artery Infusion Chemotherapy in Patients with Hepatocellular Carcinoma.....	6
Japan	6
Other Countries.....	7
Hepatic Arterial Infusion Chemotherapy Versus Systemic Chemotherapy	7
Standard Hepatic Artery Infusion Chemotherapy Protocols	8
Cisplatin plus 5-Fluorouracil	9
Interferon plus 5-Fluorouracil.....	9
Single-Agent Cisplatin.....	10
Case Studies of Patients Treated with Hepatic Artery Infusion Chemotherapy	10
Complications of Hepatic Artery Infusion Chemotherapy	11
Hepatic Artery Infusion Chemotherapy Compared with Sorafenib	12
Sequential Therapy with Sorafenib and Hepatic Artery Infusion Chemotherapy	13
Concurrent Therapy with Sorafenib and Hepatic Artery Infusion Chemotherapy	134
Conclusions.....	15
References.....	16

Figure legend

Figure 1A. Treatment modality in newly diagnosed patients with hepatocellular carcinoma from 1996 to 2005 according to data from the 14th to 18th Nationwide Follow-up Survey of Primary Liver Cancer in Japan (percentages for 1996–1997 and 1998–1999 were calculated from the original Japanese version of the data).^[3, 5-8]

TACE = transcatheter arterial embolization.

Figure 1B. Method of chemotherapy administration in newly diagnosed patients with hepatocellular carcinoma from 1996 to 2005 according to data from the 14th to the 18th Nationwide Follow-up Survey of Primary Liver Cancer in Japan (percentages for 1998–1999, 2000–2001 and 2002–2003 were calculated from the original Japanese version of the data).^[3, 5-8] **HAIC** = hepatic arterial infusion chemotherapy.

Figure 1C. Response rates to chemotherapy for newly diagnosed patients with hepatocellular carcinoma from 1996 to 2005 according to data from the 14th to the 18th Nationwide Follow-up Survey of Primary Liver Cancer in Japan.^[3, 5-8]

Figure 2. Computed tomography images (a) after sorafenib therapy but before hepatic artery infusion chemotherapy and (b) after sorafenib treatment followed sequentially by hepatic artery infusion chemotherapy comprising 5-fluorouracil, cisplatin, and interferon in a 70-year-old male with type C liver cirrhosis diagnosed with hepatocellular carcinoma.

Abstract

Hepatic artery infusion chemotherapy (HAIC) allows long-term administration of cytotoxic drugs to the liver. In Japan, HAIC has traditionally been used to treat patients with advanced hepatocellular carcinoma (HCC) with vascular invasion and/or multiple intrahepatic lesions. The most common chemotherapy drugs used for HAIC in Japan are 5-fluorouracil and cisplatin.

Although HAIC is associated with a high rate of response in some studies, it is not associated with a survival benefit. Furthermore, HAIC is associated with complications that are not observed with systemic chemotherapy, including peptic ulcer, arterial occlusion and port infection.

Recently, a molecular targeted agent, sorafenib, became the standard therapy for advanced HCC on the basis of data from two randomized controlled trials. For this reason, the position of HAIC in the treatment of advanced HCC in Japan is under discussion. Clinical trials must be undertaken to establish standardized protocols and regimens for HAIC, and to determine the efficacy of HAIC in comparison with other therapies for HCC. Without evidence from such trials, HAIC may not find an established role in the treatment of HCC, and may even fall out of use.

Recent evidence suggests that HAIC may be useful in combination with molecular targeted therapy; this is currently being investigated in a number of clinical trials.

<<Dear author, Reviewer 1 said: My understanding is that outside of Japan, TACE and hepatic arterial infusion are used as combination but just one of these procedures is used in Japan. It has been suggested that the merit of combination therapy with TACE and hepatic arterial infusion could be suggested to Japanese doctors. Can you comment on this in your paper/add this to the section on Future Prospects of TACE?

Our reply would be that HAIC for HCC is primarily used in Japan and some Asian countries, hence the Reviewer's proposed comment is not relevant for this paper. Please let us know what you think. Thank you.>>

Introduction

Conventional chemotherapy for advanced hepatocellular carcinoma (HCC) comprises systemic chemotherapy (administered intravenously or orally) or hepatic arterial infusion chemotherapy (HAIC). Both systemic chemotherapy and HAIC have been shown to be effective in patients with advanced HCC in Japan.^[1]

HAIC allows long-term administration of cytotoxic drugs to the liver through the use of an indwelling catheter-port system. Compared with systemic chemotherapy, HAIC delivers a higher local drug concentration directly to liver tumours and is associated with fewer significant systemic side effects.^[2] In the past, catheters were placed surgically under general anaesthesia; however, owing to recent advances in interventional radiological techniques, it is now possible to insert catheter-port systems percutaneously under local anaesthesia.^[2]

In Japan, HCC is a common malignancy,^[3] and is one of the leading causes of cancer mortality.^[4] HAIC is a treatment for HCC that is used primarily in Japan and some other Asian countries, including Korea. Data from some studies indicate that HAIC is associated with a high response rate; however, treatment response has not been consistent across studies and there is little evidence of a survival benefit with HAIC.

Recently, molecular targeted therapy became a new field of cancer chemotherapy for patients with HCC. The introduction of such agents has meant that the role of HAIC in patients with advanced HCC is under discussion. The current review discusses the current status of HAIC for the treatment of HCC in Japan and the role that this form of treatment may play in the future. The contents of this review are based on a Medline literature search (from 20xx to 20yy) using the following search terms:

<<Author please list search terms>>.

Current Status of Chemotherapy for Hepatocellular Carcinoma in Japan

According to data from the 14th to the 18th Nationwide Follow-up Survey of Primary Liver Cancer conducted in Japan between 1996 and 2005,^[3, 5-8] chemotherapy was used as initial therapy in 3.4% of newly diagnosed patients with HCC in 1996–1997, increasing to 5.5% of patients in 2004–2005 (figure 1A). Of those patients who were initially treated with chemotherapy, HAIC was the most common administration method (figure 1B); between 2000 and 2005, the proportion of chemotherapy patients who received treatment in the form of HAIC was approximately 90%.^[3, 5-8] In the same time period, the proportion of patients with HCC who had a complete response to chemotherapy (assessed according to various criteria) ranged from 13.5%–19.9%. During the same time period, 25.5%–30.2% of patients had a partial response to chemotherapy (figure 1C).^[3, 5-8]

Guideline Recommendations for the Use of Hepatic Artery Infusion Chemotherapy in Patients with Hepatocellular Carcinoma

Japan

The Clinical Practice Guidelines for Hepatocellular Carcinoma (J-HCC) were the first evidence-based guidelines for the treatment of HCC in Japan. The J-HCC guidelines were compiled by an expert panel supported by the Japanese Ministry of Health, Labour, and Welfare, and encompass the prevention, diagnosis, surveillance, and treatment of HCC. They were first developed in 2005, and were subsequently revised in 2009. The most recent version of the J-HCC guidelines recommend the use of

HAIC or transcatheter arterial embolization (TACE) in patients with multifocal HCC (four or more tumours) who have Child-Pugh class A or B liver disease. HAIC (or hepatectomy or TACE) is also recommended for those patients with Child-Pugh class A liver disease accompanied by vascular invasion.^[9] An English translation of the guidelines is available at the following URL:

<http://www.jsh.or.jp/english/examination.html>.

Other Countries

Although HAIC is recommended for the treatment of HCC in certain situations in Japan, as described previously, a number of international practice guidelines do not endorse the use of HAIC in patients with HCC. The Barcelona-Clinic Liver Cancer staging classification and treatment schedule^[10] does not include HAIC in its list of treatment options for HCC, while the American Association for Study of Liver Disease practice guidelines^[11] state that “systemic or selective intra-arterial chemotherapy is not recommended and should not be used as standard of care”.

Although the 2010 version of the practice guidelines for hepatobiliary cancers developed by the National Comprehensive Cancer Network recommends the use of systemic single-agent or multiple-agent chemotherapy or intra-arterial chemotherapy in patients with unresectable HCC, this is restricted to those patients participating in a clinical trial.^[12]

Hepatic Arterial Infusion Chemotherapy Versus Systemic

Chemotherapy

There are almost no well-designed, controlled studies that have directly compared systemic chemotherapy and HAIC for the treatment of HCC, and there are insufficient data to show that one treatment is better than the other. Indeed, in the 2009 version of

the J-HCC guidelines it is noted that there is “no sufficient scientific evidence that hepatic arterial infusion chemotherapy is more beneficial than systemic chemotherapy”.^[13] In developing the guidelines, an analysis of response rates in trials that investigated each type of chemotherapy in 30 or more patients was undertaken. Data from these trials showed that the rate of response was 22%–71% with HAIC compared with 0%–28% with single-agent systemic chemotherapy and 2.5%–39% with multiple-agent systemic chemotherapy; the median survival time (MST) with these treatment modalities was 4.4–32.4, 1.9–13.7, and 3.0–30.9 months, respectively.^[13] These data suggested that HAIC was more beneficial than systemic chemotherapy; however, there was great variability in the outcomes assessed, most likely as a result of the different sample sizes and selection criteria of the individual studies. The final recommendation that HAIC was no better than systemic chemotherapy was based on the results of a randomized trial that directly compared the effects of doxorubicin administered as HAIC or as systemic chemotherapy in 64 patients with unresectable HCC.^[14] Although the proportion of patients who experienced a complete response or a partial response was numerically higher in the HAIC group versus the systemic chemotherapy group (60.0% vs. 44.1% of patients), MST was not significantly different in the two treatment groups (7.0 vs. 6.5 months).

Standard Hepatic Artery Infusion Chemotherapy Protocols

In contrast to what has been observed for other malignant tumours, there are relatively few large-scale, randomized controlled studies that have investigated the efficacy of chemotherapy for the treatment of HCC.^[13] As such, according to the expert panel that developed the 2009 J-HCC guidelines, there is no established standard chemotherapy protocol for the treatment of advanced HCC.^[13]

Within Japan, 5-fluorouracil (5-FU) and cisplatin (CDDP) are the most common chemotherapy drugs used for HAIC; these agents account for more than 50% of those used for HAIC.^[15-18] HAIC may involve multiple agents or a single agent. In Japan, representative HAIC protocols include 5-FU plus CDDP (primarily at low doses), interferon (IFN) plus 5-FU, and CDDP alone; however, the optimal regimens of these protocols have not been established.

Cisplatin plus 5-Fluorouracil

HAIC with low-dose 5-FU plus CDDP is commonly used in patients with advanced HCC, but requires careful monitoring of haematological function.^[19] In studies involving 16–97 patients,^[19-30] HAIC with 5-FU plus CDDP was associated with a complete or partial response in 8%–71% of patients and an MST of 6.0–15.9 months. There was much variation in the dose of 5-FU and CDDP administered in these studies, as well as variation in the timing and duration of the two treatments. To establish the optimum regimen of HAIC with 5-FU plus CDDP, the dose, infusion time, and dosing interval of 5-FU as well as the dose, infusion time, and dosing duration of CDDP should be standardized in future. Further research should also focus on the combination of 5-FU and CDDP with leucovorin/isovorin^[31, 32] and lipiodol^[33]; preliminary data from small-scale studies show that these combinations may be suitable for patients with advanced HCC.

Interferon plus 5-Fluorouracil

Combination chemotherapy with IFN and 5-FU has been shown to be effective in patients with HCC. In studies involving 10–116 patients with HCC,^[34-42] HAIC with IFN plus 5-FU was associated with a response rate of 14%–85% and an MST of 6.5–31.8 months. In several of the studies, 5-FU was administered as a continuous

infusion at a dose of approximately 500 mg/day, whereas the type and the dose of IFN varied. Further research should focus on the optimum IFN species (IFN α -2b, natural IFN α , or pegylated IFN) to use, the patient groups for which HAIC with IFN plus 5-FU is indicated, and the rationale for combining IFN with a cytotoxic drug. In addition, research should assess the feasibility of combining IFN, 5-FU and CDDP; although data suggest that HAIC with IFN, 5-FU and CDDP may be beneficial in patients with HCC,^[43] no standard regimen for this combination has been established.

Single-Agent Cisplatin

In studies involving 10–80 patients,^[44-48] HAIC with CDDP was associated with response rates of 14–42% and an MST of 2.6–10.7 months (mean survival time of 19.7 months in one study). Although the first CDDP formulation (fine powder) intended for HAIC (IA call[®]; Nippon Kayaku, Tokyo, Japan) was approved and marketed in Japan in 2004, the optimum formulation, dose, and dosing interval of this drug has yet to be determined. Further research into the efficacy of CDDP in combination with lipiodol should be undertaken; data from a phase I/II study conducted in patients with unresectable HCC has shown this combination to be effective and well tolerated.^[49]

Case Studies of Patients Treated with Hepatic Artery Infusion

Chemotherapy

A number of patients with advanced HCC have shown a dramatic response to several cycles of HAIC. Such patients were treated with curative therapy, including hepatic resection and radiofrequency ablation, following treatment with HAIC and went on to survive for more than five years. Two such case studies are described here. Despite that the patients showed a dramatic response to HAIC, few prospective studies have

evaluated the survival of HCC patients following treatment with HAIC.

A 70-year-old male with type C liver cirrhosis (Child-Pugh score 7/class B) presented to the clinic. The patient had multifocal HCC (major lesion, 11 cm) with tumour thrombus in the right portal branch (VP3) and leg veins, but had no lymph node or distant metastases. Nine cycles of HAIC with IFN plus 5-FU were administered from November 2004, resulting in a 48% reduction in tumour size (partial response). Two subsequent cycles of HAIC with IFN, 5-FU, and CDDP were given but further tumour regression was not observed. In October 2006, the patient underwent hepatic resection as salvage therapy. As of March 2010, the patient was alive and recurrence free. Owing to the effect of salvage therapy, the survival time from the start of HAIC was more than 65 months. This experience reemphasizes the importance of salvage therapy.

A 60-year-old male with type B liver cirrhosis (Child-Pugh score 8/class B) with multifocal HCC (major lesion, 5.3 cm), tumour thrombus in the right to left portal branches (VP4), and no lymph node or distant metastases presented for treatment. Five cycles of HAIC with IFN plus 5-FU were administered from December 2004 onwards. A 47% decrease in tumour size was observed, as was regression of portal invasion. Suspected residual tumours were treated by radiofrequency ablation. The patient was subsequently treated with three cycles of radio frequency ablation for recurrence in segment 5 and has survived for more than five years. The survival time from the start of HAIC was more than 64 months.

Complications of Hepatic Artery Infusion Chemotherapy

HAIC requires the precise placement of the catheter tip so as to optimize hepatic chemoinfusion and to reduce extrahepatic cytotoxic side effects.^[2] To this end,

specific skills for arterial catheterization are required.

Because HAIC requires the implantation of a catheter-port system, it is considered invasive for patients. Furthermore, the process is associated with complications that are not observed with systemic chemotherapy, including bruising and formation of hematomas at the puncture and port pocket site. Additional complications may include dislocation of the catheter, thrombotic occlusion of the catheter and/or the hepatic artery, and stroke.^[2] Development of abdominal pain following HAIC has also been observed by the author. Further investigation with gastric endoscopy in the affected patient showed a red lesion with an ulcerated centre in the vestibule, suggesting that the cytotoxic drug used for HAIC may have leaked into the gastrointestinal tract causing a peptic ulcer.

Vascular complications of HAIC, including hepatic arterial vasculitis and occlusion, port infection, and catheter occlusion, may also occasionally occur.

Hepatic Artery Infusion Chemotherapy Compared with Sorafenib

Within Japan, HAIC is considered an unsuitable treatment option in patients with HCC with multiple intrahepatic nodules or HCC with portal invasion, lymph node involvement, and/or distant metastasis. Thus, HAIC is restricted to patients with HCC with extensive vascular invasion (VP3/4), HCC with very extensive portal invasion (VP4) and a massive intrahepatic lesion, or bilobar multifocal HCC with multiple intrahepatic lesions that are unresponsive to TACE.

Recently, the role of HAIC for the treatment of advanced HCC in Japan has been revisited. This has been prompted by the publication of the results of two randomized, controlled, phase III trials, which showed that the molecular targeted therapy,

sorafenib, was effective for the treatment of advanced HCC.^[50, 51] These results led to sorafenib being preferentially indicated for the treatment of HCC with distant metastasis, multiple intrahepatic lesions, and/or vascular invasion, thereby, in the author's opinion, reducing the role of HAIC in the treatment of HCC in Japan. If HAIC is to be considered a recognized treatment for HCC and not fall out of use, clinical studies that establish its efficacy in comparison with other therapies for HCC, as well as the optimal treatment protocol and regimen, should be conducted.

Sorafenib was approved for use in Japan in May 2009.^[52] In the absence of direct comparative data, a comparison of HAIC and sorafenib with regard to regional usage, advantages, disadvantages, tumour response rate, patient survival and cost of treatment is provided in table I.

Sequential Therapy with Sorafenib and Hepatic Artery Infusion

Chemotherapy

It is the author's experience that sequential therapy with sorafenib then HAIC may be effective. Treatment with sorafenib then HAIC was trialled in a 70-year-old male with type C liver cirrhosis who was referred to the author's clinic in May 2009, one month after a diagnosis of HCC. The patient was an alcoholic with a family history of HCC. Computed tomography (CT) and CT hepatic arteriography showed bilobar multifocal HCC with multiple intrahepatic lesions. At baseline, the patient had Child-Pugh class A liver disease. Following treatment with sorafenib 800 mg/day, the patient experienced fever, rash and back pain. The back pain was the result of bone metastasis that was not present at the initial diagnosis; radiotherapy was directed toward the bone metastasis. Response to sorafenib was judged as progressive disease. Following two cycles of HAIC with IFN, 5-FU, and CDDP, the liver tumour size was

reduced by 34% (partial response according to version 1 of the Response Evaluation Criteria In Solid Tumors^[53]) (Figure 2). The patient remains alive 13 months after the initiation of sorafenib therapy. This case study is intriguing as it highlights the possibility that prior treatment with sorafenib may render tumour cells more sensitive to cytotoxic effects. Further experience with HAIC in other patients unresponsive to sorafenib also suggests prior treatment with sorafenib may enhance tumour response to cytotoxic drugs.

Concurrent Therapy with Sorafenib and Hepatic Artery Infusion Chemotherapy

Concurrent treatment with HAIC and sorafenib is now under investigation in several clinical trials in Japan, including the Phase III SILIUS trial (ClinicalTrials.gov identifier, NCT01214343; UMIN clinical trials registry identifier, UMIN000004315). This randomized, open-label trial will compare the efficacy of 28-day cycles of sorafenib alone (400mg bid) and sorafenib plus HAIC comprising low-dose CDDP (20 mg/m² on days 1 and 8), and 5-FU (330 mg/m² administered continuously on days 1–5 and 8–12) in 190 patients with advanced HCC aged >20 years. Treatment will be continued until radiographic or symptomatic progression, or development of unacceptable toxicity. The primary outcome measure is overall survival, but time to disease progression, progression-free survival, change in tumour markers, and biomarkers predicting efficacy will also be evaluated. This trial commenced in October 2010; as of February 2012, recruitment was ongoing and completion of the study and primary outcome measure data collection was planned for September 2013.

The safety of sorafenib and CDDP HAIC has recently been investigated in a Phase I, non-randomized, dose-finding clinical trial in patients with advanced HCC (UMIN

clinical trials registry identifier, UMIN000001496). Twenty-one patients aged between 20 and 79 years received sorafenib 400 mg twice daily combined with six courses of CDDP administered every 4–6 weeks. Results from this study are anticipated as the date of first enrolment was December 2008 and as of January 2012, study recruitment had ceased.

Conclusions

Traditionally, HAIC has been used in Japan to treat HCC with vascular invasion and/or multiple intrahepatic lesions. Although HAIC has been associated with high response rates in some studies, the outcome of therapy has not been consistent. Furthermore, there is little evidence of a survival benefit with HAIC. Sorafenib, a molecular targeted drug, has been established as the new standard of care in patients with HCC, based upon the results of two randomized, controlled clinical trials. As such, the position of HAIC for the treatment of advanced HCC is under discussion. If HAIC is to be considered a recognized treatment for HCC, clinical studies that establish its efficacy in comparison with other therapies for HCC as well as the optimal treatment protocol and regimen must be undertaken. In the absence of such data, HAIC may fall out of use. Recently, it has emerged that HAIC may be useful when combined (either sequentially or concurrently) with sorafenib. The combination of HAIC with molecular targeted therapy is currently being investigated in a number of clinical trials, the results of which are awaited with interest.

References

1. Kudo M. The 2008 Okuda lecture: Management of hepatocellular carcinoma: from surveillance to molecular targeted therapy. *J Gastroenterol Hepatol* 2010; 25 (3): 439-52
2. Ganeshan A, Upponi S, Hon LQ, Warakaulle D, Uberoi R. Hepatic arterial infusion of chemotherapy: the role of diagnostic and interventional radiology. *Ann Oncol* 2008; 19 (5): 847-51
3. Ikai I, Itai Y, Okita K, et al. Report of the 15th follow-up survey of primary liver cancer. *Hepatol Res* 2004; 28 (1): 21-9
4. Makuuchi M, Kokudo N. Clinical practice guidelines for hepatocellular carcinoma: the first evidence based guidelines from Japan. *World J Gastroenterol* 2006; 12 (5): 828-9
5. Ikai I, Arii S, Ichida T, et al. Report of the 16th follow-up survey of primary liver cancer. *Hepatol Res* 2005; 32 (3): 163-72
6. Ikai I, Arii S, Okazaki M, et al. Report of the 17th Nationwide Follow-up Survey of Primary Liver Cancer in Japan. *Hepatol Res* 2007; 37 (9): 676-91
7. Ikai I, Kudo M, Arii S, et al. Report of the 18th follow-up survey of primary liver cancer in Japan. *Hepatology Research* 2010; 40 (11): 1043-1059
8. Yoshio Y, Shigeki A, Kyoichi I, et al. Survey and follow-up study of primary liver cancer in Japan. Report 14. *Acta Hepatologica Japonica* 2000; 41 (12): 799-811
9. The Japan Society of Hepatology. The Japanese HCC Clinical Practice

- Guideline. Treatment algorithm for hepatocellular carcinoma. *Hepatology Research* 2010; 40 (Suppl. 1): 8-9
10. Llovet JM, Burroughs A, Bruix J. Hepatocellular carcinoma. *Lancet* 2003; 362 (9399): 1907-17
 11. Bruix J, Sherman M. AASLD practice guideline: management of hepatocellular carcinoma: an update [online]. Available from URL: <http://www.aasld.org/practiceguidelines/Documents/Bookmarked%20Practice%20Guidelines/HCCUpdate2010.pdf> [Accessed 2011 Jan 25]
 12. National Comprehensive Cancer Network. Clinical practice guidelines in oncology: hepatobiliary cancers V.2.2012 [online]. Available from URL: http://www.nccn.org/professionals/physician_gls/f_guidelines.asp [Accessed 2012 Feb 09]
 13. The Japan Society of Hepatology. The Japanese HCC Clinical Practice Guideline. Chapter 4: Chemotherapy and radiotherapy. *Hepatology Research* 2010; 40 (Suppl. 1): 74–95
 14. Tzoracoleftherakis EE, Spiliotis JD, Kyriakopoulou T, Kakkos SK. Intra-arterial versus systemic chemotherapy for non-operable hepatocellular carcinoma. *Hepatogastroenterology* 1999; 46 (26): 1122-5
 15. Kudo M, Arii S, Ikai I, et al. Report of the 17th Follow-up Survey of Primary Liver Cancer (in Japanese). Kyoto: Media Planning, 2006
 16. Liver Cancer Study Group Japan. Survey and follow-up study of primary liver cancer in Japan - Report 15 (in Japanese). *Kanzo* 2003; 44: 157-75

17. Liver Cancer Study Group of Japan Survey and follow-up study of primary liver cancer in Japan - Report 14 (in Japanese). *Kanzo* 2000; 41: 799-811
18. Liver Cancer Study Group of Japan. Report of the 16th follow-up survey of primary liver cancer (2001-2002) (in Japanese). *Kanzo* 2005; 46: 234-54
19. Ueshima K, Kudo M, Takita M, et al. Hepatic arterial infusion chemotherapy using low-dose 5-fluorouracil and cisplatin for advanced hepatocellular carcinoma. *Oncology* 2010; 78 (Suppl 1): 148-53
20. Ando E, Tanaka M, Yamashita F, et al. Hepatic arterial infusion chemotherapy for advanced hepatocellular carcinoma with portal vein tumor thrombosis: analysis of 48 cases. *Cancer* 2002; 95 (3): 588-95
21. Eun JR, Lee HJ, Moon HJ, Kim TN, Kim JW, Chang JC. Hepatic arterial infusion chemotherapy using high-dose 5-fluorouracil and cisplatin with or without interferon-alpha for the treatment of advanced hepatocellular carcinoma with portal vein tumor thrombosis. *Scand J Gastroenterol* 2009; 44 (12): 1477-86
22. Lai YC, Shih CY, Jeng CM, et al. Hepatic arterial infusion chemotherapy for hepatocellular carcinoma with portal vein tumor thrombosis. *World J Gastroenterol* 2003; 9 (12): 2666-70
23. Naganuma A, Toyoda M, Hamada T, et al. [Clinical study of low-dose cisplatin and 5-fluorouracil chemotherapy via implanted fusion port in 20 patients with advanced hepatocellular carcinoma with portal vein tumor thrombosis]. *Gan To Kagaku Ryoho* 2007; 34 (5): 729-34
24. Okuda K, Tanaka M, Shibata J, et al. Hepatic arterial infusion chemotherapy

with continuous low dose administration of cisplatin and 5-fluorouracil for multiple recurrence of hepatocellular carcinoma after surgical treatment.

Oncol Rep 1999; 6 (3): 587-91

25. Park JY, Ahn SH, Yoon YJ, et al. Repetitive short-course hepatic arterial infusion chemotherapy with high-dose 5-fluorouracil and cisplatin in patients with advanced hepatocellular carcinoma. *Cancer* 2007; 110 (1): 129-37
26. Sumie S, Yamashita F, Ando E, et al. Interventional radiology for advanced hepatocellular carcinoma: comparison of hepatic artery infusion chemotherapy and transcatheter arterial lipiodol chemoembolization. *AJR Am J Roentgenol* 2003; 181 (5): 1327-34
27. Tanioka H, Tsuji A, Morita S, et al. Combination chemotherapy with continuous 5-fluorouracil and low-dose cisplatin infusion for advanced hepatocellular carcinoma. *Anticancer Res* 2003; 23 (2C): 1891-7
28. Kim BK, Park JY, Choi HJ, et al. Long-term clinical outcomes of hepatic arterial infusion chemotherapy with cisplatin with or without 5-fluorouracil in locally advanced hepatocellular carcinoma. *J Cancer Res Clin Oncol* 2010; 137 (4): 659-67 [Epub 2010 Jun 16]
29. Cheong JY, Lee KM, Cho SW, et al. Survival benefits of intra-arterial infusion chemotherapy in patients with advanced hepatocellular carcinoma with portal vein tumor thrombosis. *Hepatol Res* 2005; 32 (2): 127-33
30. Murata K, Shiraki K, Kawakita T, et al. Low-dose chemotherapy of cisplatin and 5-fluorouracil or doxorubicin via implanted fusion port for unresectable hepatocellular carcinoma. *Anticancer Res* 2003; 23 (2C): 1719-22

31. Yamasaki T, Kimura T, Kurokawa F, et al. Prognostic factors in patients with advanced hepatocellular carcinoma receiving hepatic arterial infusion chemotherapy. *J Gastroenterol* 2005; 40 (1): 70-8
32. Yamasaki T, Kurokawa F, Takami T, et al. Arterial infusion chemotherapy using cisplatin, 5-fluorouracil, and isovorin for patients with advanced hepatocellular carcinoma, pilot study: Is a high dose of the biochemical modulator effective? *Hepatol Res* 2003; 27 (1): 36-44
33. Nagamatsu H, Hiraki M, Mizukami N, et al. Intra-arterial therapy with cisplatin suspension in lipiodol and 5-fluorouracil for hepatocellular carcinoma with portal vein tumour thrombosis. *Aliment Pharmacol Ther* 2010; 32 (4): 543-50
34. Enjoji M, Morizono S, Kotoh K, et al. Re-evaluation of antitumor effects of combination chemotherapy with interferon-alpha and 5-fluorouracil for advanced hepatocellular carcinoma. *World J Gastroenterol* 2005; 11 (36): 5685-7
35. Hirooka M, Koizumi Y, Kisaka Y, et al. Mass reduction by radiofrequency ablation before hepatic arterial infusion chemotherapy improved prognosis for patients with huge hepatocellular carcinoma and portal vein thrombus. *AJR Am J Roentgenol* 2010; 194 (2): W221-6
36. Kuroda M, Kobayashi Y, Urawa N, et al. Hepatic arterial infusion of 5-fluorouracil in combination with subcutaneous interferon-alpha for advanced hepatocellular carcinoma. *Hepatogastroenterology* 2007; 54 (74): 518-21
37. Nagano H, Miyamoto A, Wada H, et al. Interferon-alpha and 5-fluorouracil

- combination therapy after palliative hepatic resection in patients with advanced hepatocellular carcinoma, portal venous tumor thrombus in the major trunk, and multiple nodules. *Cancer* 2007; 110 (11): 2493-501
38. Obi S, Yoshida H, Toune R, et al. Combination therapy of intraarterial 5-fluorouracil and systemic interferon-alpha for advanced hepatocellular carcinoma with portal venous invasion. *Cancer* 2006; 106 (9): 1990-7
39. Ota H, Nagano H, Sakon M, et al. Treatment of hepatocellular carcinoma with major portal vein thrombosis by combined therapy with subcutaneous interferon-alpha and intra-arterial 5-fluorouracil; role of type 1 interferon receptor expression. *Br J Cancer* 2005; 93 (5): 557-64
40. Sakon M, Nagano H, Dono K, et al. Combined intraarterial 5-fluorouracil and subcutaneous interferon-alpha therapy for advanced hepatocellular carcinoma with tumor thrombi in the major portal branches. *Cancer* 2002; 94 (2): 435-42
41. Uka K, Aikata H, Takaki S, et al. Similar effects of recombinant interferon-alpha-2b and natural interferon-alpha when combined with intra-arterial 5-fluorouracil for the treatment of advanced hepatocellular carcinoma. *Liver Int* 2007; 27 (9): 1209-16
42. Uka K, Aikata H, Takaki S, et al. Pretreatment predictor of response, time to progression, and survival to intraarterial 5-fluorouracil/interferon combination therapy in patients with advanced hepatocellular carcinoma. *J Gastroenterol* 2007; 42 (10): 845-53
43. Baba H, Matsumoto G, Tsuruta K, et al. [Successful hepatic arterial infusion therapy of CDDP/5-FU/IFN-beta3 for recurrent hepatocellular carcinoma].

Gan To Kagaku Ryoho 2004; 31 (11): 1705-7

44. Carr BI, Dvorchik I. Effects of cisplatin dose intensity on response and survival for patients with unresectable and untransplantable hepatocellular carcinoma: an analysis of 57 patients. *Gan To Kagaku Ryoho* 2000; 27 (Suppl 2): 432-5
45. Chung YH, Song IH, Song BC, et al. Combined therapy consisting of intraarterial cisplatin infusion and systemic interferon-alpha for hepatocellular carcinoma patients with major portal vein thrombosis or distant metastasis. *Cancer* 2000; 88 (9): 1986-91
46. Court WS, Order SE, Siegel JA, et al. Remission and survival following monthly intraarterial cisplatin in nonresectable hepatoma. *Cancer Invest* 2002; 20 (5-6): 613-25
47. Kajanti M, Rissanen P, Virkkunen P, Franssila K, Mantyla M. Regional intra-arterial infusion of cisplatin in primary hepatocellular carcinoma. A phase II study. *Cancer* 1986; 58 (11): 2386-8
48. Yoshikawa M, Ono N, Yodono H, Ichida T, Nakamura H. Phase II study of hepatic arterial infusion of a fine-powder formulation of cisplatin for advanced hepatocellular carcinoma. *Hepatol Res* 2008; 38 (5): 474-83
49. Yamashita YI, Taketomi A, Itoh S, et al. Phase I/II study of the lipiodolization using DDP-H (CDDP powder; IA-call®) in patients with unresectable hepatocellular carcinoma. *Cancer Chemother Pharmacol* 2009; 65 (2): 301-7
50. Llovet JM, Ricci S, Mazzaferro V, et al. Sorafenib in advanced hepatocellular carcinoma. *N Engl J Med* 2008; 359 (4): 378-90

51. Cheng AL, Kang YK, Chen Z, et al. Efficacy and safety of sorafenib in patients in the Asia-Pacific region with advanced hepatocellular carcinoma: a phase III randomised, double-blind, placebo-controlled trial. *Lancet Oncol* 2009; 10 (1): 25-34
52. Bayer. Nexavar approved in Japan for the treatment of advanced liver cancer [online]. Available from URL: <http://www.onyx-pharm.com/view.cfm/589/Nexavar-Approved-in-Japan-for-the-Treatment-of-Advanced-Liver-Cancer>. [Accessed 2011 Jan 25]
53. Therasse P, Arbuck SG, Eisenhauer EA, et al. New guidelines to evaluate the response to treatment in solid tumors. European Organization for Research and Treatment of Cancer, National Cancer Institute of the United States, National Cancer Institute of Canada. *J Natl Cancer Inst* 2000; 92 (3): 205-16
54. Furuse J, Ishii H, Nakachi K, Suzuki E, Shimizu S, Nakajima K. Phase I study of sorafenib in Japanese patients with hepatocellular carcinoma. *Cancer Sci* 2008; 99 (1): 159-65

Tables

Table I. Key characteristics of hepatic artery infusion chemotherapy (HAIC) and sorafenib for the treatment of hepatocellular carcinoma.

	HAIC	Sorafenib
Primary country of use	Japan and Korea	USA, Europe
Advantages	Substantial tumour shrinkage possible	Survival benefit demonstrated in well-designed clinical trials
	Regression of tumour thrombi possible	Orally active
	Long-term survival possible if treatment is effective	
Disadvantages	No standardized treatment protocol/regimen	Poor rate of tumour shrinkage
	Uncertain survival benefit	Restricted to patients with preserved liver function (Child-Pugh class A liver disease)
	Very few trials comparing HAIC with systemic chemotherapy	May cause serious adverse reactions that necessitate treatment discontinuation
	Specific skill required for administration (e.g., arterial catheterization)	Not well utilized in Japan [†]
	Associated with unique complications	Drug withdrawal criteria not yet established
Tumour response rate	14%–85% ^[35, 45]	2%–3.7% ^[50, 54]
Survival time (months)	2.6–31.8 ^[35, 45]	6.5–15.6 ^[51, 54]
Cost	¥1,000,000–¥2,000,000 (including the cost of arterial catheterization and port implantation)	¥600,000 per month

[†] Although available in Japan since May 2009,^[52] sorafenib has only been used in approximately 5,000 patients (personal communication May 2010).

Current Status of Hepatocellular Carcinoma Treatment in Japan: Hepatic Arterial Infusion Chemotherapy

AUTHOR(S): Dr. Tatsuya Yamashita

SPONSORED BY: Bayer

EDITORIAL SUPPORT: Melanie Gatt and Lyndal Staples, *inScience*
Communications, a Wolters Kluwer business

WKH PROJECT #: **BAYJZZ2379**

TARGET JOURNAL: Symposium Proceedings Supplement for CDI

	JOURNAL LIMITS*	CURRENT MANUSCRIPT*
ABSTRACT WORD COUNT:	400–500 words	210 words
TOTAL WORD COUNT:	≤3500 words	3180 words
NUMBER OF REFERENCES:		48 references
NUMBER OF TABLES AND FIGURES:		1 Table; 4 Figures

* Note: the length of the manuscript cannot exceed the limits imposed by the target journal. If the manuscript is close to the maximum length, and you add additional content, please offer suggestions for the removal of content elsewhere in the manuscript in order to keep the manuscript within the guidelines of the journal.

Current Status of Hepatocellular Carcinoma Treatment in Japan: Hepatic Arterial Infusion Chemotherapy

Tatsuya Yamashita^{1,2}

1 Department of Community Medicine and Medical Education, Kanazawa University Graduate School of Medical Science, Kanazawa, Ishikawa, Japan

2 Department of Gastroenterology, Kanazawa University Hospital, Kanazawa, Ishikawa, Japan

Running title: Hepatocellular Carcinoma Treatment in Japan: HAIC

Corresponding author: Tatsuya Yamashita, Department of Gastroenterology, Kanazawa University Hospital, 13-1 Takara-Machi, Kanazawa, Ishikawa, 920-8641 Japan; Tel.: ~~+81-76-265-2861~~~~TBC~~; Fax: ~~TBC~~~~+81-76-234-4214~~; email: ~~TBC~~Cytatsuya@m-kanazawa.jp^[LJS1]

Acknowledgements: The author would like to thank Lyndal Staples and Melanie Gatt from *inScience Communications*, a Wolters Kluwer business, for medical writing support funded by Bayer, Japan. ^{[Tatsuya Yamashita is a speaker for Bayer}^[O2]^[LJS3]

Table of contents

<<A table of contents will be generated at submission package stage>>

Abstract

Hepatic artery infusion chemotherapy (HAIC) allows long-term administration of cytotoxic drugs to the liver. In Japan, HAIC has traditionally been used to treat patients with advanced hepatocellular carcinoma (HCC) with vascular invasion and/or multiple intrahepatic lesions. The most common chemotherapy drugs used for HAIC in Japan are 5-fluorouracil and cisplatin.

Although HAIC is associated with a high rate of response in some studies, it is not associated with a survival benefit. Furthermore, HAIC is associated with complications that are not observed with systemic chemotherapy, including peptic ulcer, arterial occlusion, and port infection.

Recently, the molecular target drug sorafenib became the standard therapy for advanced HCC on the basis of data from two randomized controlled trials. For this reason, the position of HAIC in the treatment of advanced HCC in Japan is under discussion. Clinical trials must be undertaken to establish standardized protocols and regimens for HAIC, and to determine the efficacy of HAIC in comparison with other therapies for HCC. Without evidence from such trials, HAIC may not find an established role in the treatment of HCC, and may even fall out of use.

Recent evidence suggests that HAIC may be useful in combination with molecular targeted therapy. This possibility is currently being investigated in a number of clinical trials.

Abstract word count: 210 (word count limit is up to 400–500 words)

Introduction

Conventional chemotherapy for advanced hepatocellular carcinoma (HCC) comprises systemic chemotherapy (administered intravenously or orally) or hepatic arterial infusion chemotherapy (HAIC). Both systemic chemotherapy and HAIC have been shown to be effective in patients with advanced HCC in Japan. {Kudo, 2010 #13}

HAIC allows long-term administration of cytotoxic drugs to the liver through the use of an indwelling catheter-port system. Compared with systemic chemotherapy, HAIC delivers a higher local drug concentration directly to liver tumours and is associated with fewer significant systemic side effects. {Ganeshan, 2008 #11} In the past, catheters were placed surgically under general anaesthesia; however, owing to recent advances in interventional radiological techniques, it is now possible to insert catheter-port systems percutaneously under local anaesthesia. {Ganeshan, 2008 #11}

In Japan, HCC is a common malignancy, {Ikai, 2004 #14} and is one of the leading causes of cancer mortality. {Makuuchi, 2006 #27} HAIC is a treatment for HCC that is used primarily in Japan and some other Asian countries, including Korea. Data from some studies indicate that HAIC is associated with a high response rate; however, treatment response has not been consistent across studies and there is little evidence of a survival benefit with HAIC.

Recently, molecular targeted therapy became a new field of cancer chemotherapy for patients with HCC. The introduction of such agents has meant that the role of HAIC in patients with advanced HCC is under discussion. The current review discusses the current status of HAIC for the treatment of HCC in Japan and the role that this form of treatment may play in the future.

Current status of chemotherapy for hepatocellular carcinoma in Japan

According to data from the 14th to the 18th Nationwide Follow-up Survey of Primary Liver Cancer conducted in Japan between 1996 and 2005, {Ikai, 2005 #15; Ikai, 2007 #16; Ikai, 2004 #14; Ikai, 2010 #18; Yoshio, 2000 #26} chemotherapy was used as initial therapy in 3.4% of newly diagnosed patients with HCC in 1996–1997, increasing to 5.5% of patients in 2004–2005 (Figure 1A). Of those patients who were initially treated with chemotherapy, HAIC was the most common administration method (Figure 1B); between 2000 and 2005, the proportion of chemotherapy patients who received treatment in the form of HAIC was approximately 90%. {Ikai, 2004 #14; Ikai, 2005 #15; Ikai, 2007 #16; Ikai, 2010 #18; Yoshio, 2000 #26} In the same time period, the proportion of patients with HCC who had a complete response to chemotherapy (assessed according to various criteria) ranged from 13.5%–19.9%. During the same time period, 25.5%–30.2% of patients had a partial response to chemotherapy (Figure 1C). {Ikai, 2004 #14; Ikai, 2005 #15; Ikai, 2007 #16; Ikai, 2010 #18; Yoshio, 2000 #26}

Guideline recommendations for the use of hepatic artery infusion chemotherapy in patients with hepatocellular carcinoma

Japan

The Clinical Practice Guidelines for Hepatocellular Carcinoma (J-HCC) were the first evidence-based guidelines for the treatment of HCC in Japan. The J-HCC guidelines were compiled by an expert panel supported by the Japanese Ministry of Health, Labour, and Welfare, and encompass the prevention, diagnosis, surveillance, and treatment of HCC. They were first developed in 2005, and were subsequently revised in 2009. The most recent version of the J-HCC guidelines recommend the use of HAIC (or transcatheter arterial embolization [TACE]) in patients with multifocal

HCC (four or more tumours) who have Child-Pugh class A or B liver disease. HAIC (or hepatectomy or TACE) is also recommended for those patients with Child-Pugh class A liver disease accompanied by vascular invasion. {The Japan Society of Hepatology, 2010 #10} An English translation of the guidelines is available at the following URL: <http://www.jsh.or.jp/english/examination.html>.

Other countries

Although HAIC is recommended for the treatment of HCC in certain situations in Japan, as described previously, a number of international practice guidelines do not endorse the use of HAIC in patients with HCC. The Barcelona-Clinic Liver Cancer staging classification and treatment schedule {Llovet, 2003 #12} does not include HAIC in its list of treatment options for HCC, while the American Association for Study of Liver Disease practice guidelines {Bruix, 2010 #4} state that “systemic or selective intra-arterial chemotherapy is not recommended and should not be used as standard of care”. Although the 2010 version of the practice guidelines for hepatobiliary cancers developed by the National Comprehensive Cancer Network recommends the use of systemic single-agent or multiple-agent chemotherapy or intra-arterial chemotherapy in patients with unresectable HCC, this is restricted to those patients participating in a clinical trial. {National Comprehensive Cancer Network, 2010 #3}

Hepatocellular carcinoma versus systemic chemotherapy

There are almost no well-designed, controlled studies that have directly compared systemic chemotherapy and HAIC for the treatment of HCC, and there are insufficient data to show that one treatment is better than the other. Indeed, in the 2009 version of the J-HCC guidelines it is noted that there is “no sufficient scientific evidence that hepatic arterial infusion chemotherapy is more beneficial than systemic

chemotherapy”. {The Japan Society of Hepatology, 2010 #5} In developing the guidelines, an analysis of response rates in trials that investigated each type of chemotherapy in 30 or more patients was undertaken. Data from these trials showed that the rate of response was 22%–71% with HAIC compared with 0%–28% with single-agent systemic chemotherapy and 2.5%–39% with multiple-agent systemic chemotherapy; the median survival time (MST) with these treatment modalities was 4.4–32.4, 1.9–13.7, and 3.0–30.9 months, respectively. {The Japan Society of Hepatology, 2010 #5} These data suggested that HAIC was more beneficial than systemic chemotherapy; however, there was great variability in the outcomes assessed, most likely as a result of the different sample sizes and selection criteria of the individual studies. The final recommendation that HAIC was no better than systemic chemotherapy was based on the results of a randomized trial that directly compared the effects of doxorubicin administered as HAIC or as systemic chemotherapy in 64 patients with unresectable HCC. {Tzoracoleftherakis, 1999 #1} Although the proportion of patients who experienced a complete response or a partial response was numerically higher in the HAIC group versus the systemic chemotherapy group (60.0% vs. 44.1% of patients), MST was not significantly different in the two treatment groups (7.0 vs. 6.5 months).

Standard hepatic artery infusion chemotherapy protocols

In contrast to what has been observed for other malignant tumours, there are relatively few large-scale, randomized controlled studies that have investigated the efficacy of chemotherapy for the treatment of HCC. {The Japan Society of Hepatology, 2010 #5} As such, according to the expert panel that developed the 2009 J-HCC guidelines, there is no established standard chemotherapy protocol for the treatment of advanced HCC. {The Japan Society of Hepatology, 2010 #5}

Within Japan, 5-fluorouracil (5-FU) and cisplatin (CDDP) are the most common chemotherapy drugs used for HAIC; these agents account for more than 50% of those used for HAIC. HAIC may involve multiple agents or a single agent. In Japan, representative HAIC protocols include 5-FU plus CDDP (primarily at low doses), interferon (IFN) plus 5-FU, and CDDP alone; however, the optimal regimens of these protocols have not been established.

Cisplatin plus 5-fluorouracil

HAIC with low-dose 5-FU plus CDDP is commonly used in patients with advanced HCC, but requires careful monitoring of haematological function. {Ueshima, 2010 #25} In studies involving 16–97 patients {LJS10}, {O11} {Ando, 2002 #29; Eun, 2009 #37; Lai, 2003 #33; Naganuma, 2007 #36; Okuda, 1999 #28; Park, 2007 #35; Sumie, 2003 #32; Tanioka, 2003 #30; Ueshima, 2010 #25; Kim, 2010 #39; Cheong, 2005 #34; Murata, 2003 #31} HAIC with 5-FU plus CDDP was associated with a complete or partial response in 5{LJS12}% {O13}–71% of patients and an MST of 6.0–15.9 months. There was much variation in the dose of 5-FU and CDDP administered in these studies, as well as variation in the timing and duration of the two treatments. To establish the optimum regimen of HAIC with 5-FU plus CDDP, the dose, infusion time, and dosing interval of 5-FU as well as the dose, infusion time, and dosing duration of CDDP should be standardized in future. Further research should also focus on the combination of 5-FU and CDDP with leucovorin/isovorin {Yamasaki, 2005 #40; Yamasaki, 2003 #41} and lipiodol {Nagamatsu, 2010 #42}; preliminary data from small-scale studies show that these combinations may be suitable for patients with advanced HCC.

Interferon plus 5-fluorouracil

Combination chemotherapy with IFN and 5-FU has been shown to be effective in

patients with HCC. In studies involving 10–116 patients with HCC, {Enjoji, 2005 #44; Hirooka, 2010 #51; Kuroda, 2007 #47; Nagano, 2007 #48; Obi, 2006 #46; Ota, 2005 #45; Sakon, 2002 #43; Uka, 2007 #49; Uka, 2007 #50} HAIC with IFN plus 5-FU was associated with a response rate of 14%–85% and an MST of 6.5–31.8 months. In several of the studies, 5-FU was administered as a continuous infusion at a dose of approximately 500 mg/day, whereas the type and the dose of IFN varied. Further research should focus on the optimum IFN species (IFN α -2b, natural IFN α , or pegylated IFN) to use, the patient groups for which HAIC with IFN plus 5-FU is indicated, and the rationale for combining IFN with a cytotoxic drug. In addition, research should assess the feasibility of combining IFN, 5-FU and CDDP; although data suggest that HAIC with IFN, 5-FU and CDDP may be beneficial in patients with HCC, {Baba, 2004 #52} no standard regimen for this combination has been established.

Single-agent cisplatin

In studies involving 10–84 patients {Carr, 2000 #53; Chung, 2000 #54; Court, 2002 #55; Kajanti, 1986 #56} HAIC with CDDP was associated with response rates of 5%–42% and an MST of 7.1–10.7 months (mean survival time of 19.7 months in one study). Although the first CDDP formulation (fine powder) intended for HAIC (IA call[®]; Nippon Kayaku, Tokyo, Japan) was approved and marketed in Japan in 2004, the optimum formulation, dose, and dosing interval of this drug has yet to be determined. Further research into the efficacy of CDDP in combination with lipiodol should be undertaken; data from a phase I/II study conducted in patients with unresectable HCC has shown this combination to be effective and well tolerated. {Yamashita, 2009 #58}

Case studies of patients treated with hepatic artery infusion

chemotherapy

A number of patients with advanced HCC have shown a dramatic response to several cycles of HAIC. Such patients were treated with curative therapy, including hepatic resection and radiofrequency ablation, following treatment with HAIC and went on to survive for more than five years. Two such case studies are described here. Despite that the patients showed a dramatic response to HAIC, few prospective studies have evaluated the survival of HCC patients following treatment with HAIC.

A 70-year-old male with type C liver cirrhosis (Child-Pugh score 7/class B) presented to the clinic. The patient had multifocal HCC (major lesion, 11 cm) with tumour thrombus in the right portal branch (VP3) and leg veins, but had no lymph node or distant metastases. Nine cycles of HAIC with IFN plus 5-FU were administered from November 2004, resulting in a 48% reduction in tumour size (partial response). Two subsequent cycles of HAIC with IFN, 5-FU, and CDDP were given but further tumour regression was not observed. In October 2006, the patient underwent hepatic resection as salvage therapy. As of March 2010, the patient was alive and recurrence free. Owing to the effect of salvage therapy, the survival time from the start of HAIC was more than 65 months. This experience reemphasizes the importance of salvage therapy.

A 60-year-old male with type B liver cirrhosis (Child-Pugh score 8/class B) with multifocal HCC (major lesion, 5.3 cm), tumour thrombus in the right to left portal branches (VP4), and no lymph node or distant metastases presented for treatment. Five cycles of HAIC with IFN plus 5-FU were administered from December 2004 onwards. A 47% decrease in tumour size was observed, as was regression of portal invasion. Suspected residual tumours were treated by radiofrequency ablation. The patient was subsequently treated with three cycles of radio frequency ablation for

recurrence in segment 5 and has survived for more than five years. The survival time from the start of HAIC was more than 64 months.

Complications of hepatic artery infusion chemotherapy

HAIC requires the precise placement of the catheter tip so as to optimize hepatic chemoinfusion and to reduce extrahepatic cytotoxic side effects. {Ganeshan, 2008 #11} To this end, specific skills for arterial catheterization are required.

Because HAIC requires the implantation of a catheter-port system, it is considered invasive for patients. Furthermore, the process is associated with complications that are not observed with systemic chemotherapy, including bruising and formation of hematomas at the puncture and port pocket site. Additional complications may include dislocation of the catheter, thrombotic occlusion of the catheter and/or the hepatic artery, and stroke. {Ganeshan, 2008 #11} Development of abdominal pain following HAIC has also been observed by the author. Further investigation with gastric endoscopy in the affected patient showed a red lesion with an ulcerated centre in the vestibule, suggesting that the cytotoxic drug used for HAIC may have leaked into the gastrointestinal tract causing a peptic ulcer.

Vascular complications of HAIC, including hepatic arterial vasculitis and occlusion, port infection, and catheter occlusion, may also occasionally occur.

Hepatic artery infusion chemotherapy compared with sorafenib

Within Japan, HAIC is considered an unsuitable treatment in patients with HCC with multiple intrahepatic nodules and in patients with HCC with portal invasion, lymph node involvement, and/or distant metastasis. Thus, HAIC is restricted to patients with HCC with extensive vascular invasion (VP3/4), patients with HCC with very extensive portal invasion (VP4) and a massive intrahepatic lesion, and in patients with

bilobar multifocal HCC with multiple intrahepatic lesions that are unresponsive to TACE.

Recently, the role of HAIC for the treatment of advanced HCC in Japan has been revisited. This has been prompted by the publication of the results of two randomized controlled clinical trials, which showed that the molecular target therapy sorafenib was effective for the treatment of advanced HCC. {Llovet, 2008 #20; Cheng, 2009 #21} The outcomes of these trials has led to sorafenib being preferentially indicated for the treatment of HCC with distant metastasis, multiple intrahepatic lesions, and/or vascular invasion, thereby, in the author's opinion, reducing the role of HAIC in the treatment of HCC in Japan. If HAIC is to be considered a recognized treatment for HCC and not fall out of use, clinical studies that establish its efficacy in comparison with other therapies for HCC as well as the optimal treatment protocol and regimen should be conducted.

Sorafenib was approved for use in Japan in May 2009. {Bayer, 2009 #22} A comparison of HAIC and sorafenib with regard to regional usage, advantages, disadvantages, tumour response rate, patient survival and cost of treatment is shown in Table 1.

Sequential therapy with sorafenib and hepatic artery infusion chemotherapy

It is the author's experience that sequential therapy with sorafenib then HAIC may be effective. Treatment with sorafenib then HAIC was trialled in a 70-year-old male with type C liver cirrhosis diagnosed with HCC in April 2009 and referred to the author's clinic in May 2009. The patient was an alcoholic and had a family history of HCC. Computed tomography (CT) and CT hepatic arteriography showed bilobar multifocal HCC with multiple intrahepatic lesions. At baseline the patient had Child-Pugh

class A liver disease. The patient was treated with sorafenib 800 mg/day but experienced fever, rash and back pain. Further investigation showed that the back pain was the result of bone metastasis that was not present at the initial diagnosis. The response to sorafenib was judged as progressive disease and radiotherapy was directed toward the bone metastasis. The patient then received two cycles of HAIC with IFN, 5-FU, and CDDP and the liver tumour size was reduced by 34% (partial response according to version 1 of the Response Evaluation Criteria In Solid Tumors {Therasse, 2000 #23}) (Figure 2). The patient remains alive 13 months after the start of sorafenib therapy. This case study is intriguing as it highlights the possibility that prior treatment with sorafenib may render tumour cells more sensitive to cytotoxic effects. Further experience with HAIC in other patients unresponsive to sorafenib also suggests prior treatment with sorafenib may enhance tumour response to cytotoxic drugs.

Concurrent treatment with HAIC and sorafenib is now under investigation in several clinical trials in Japan, including the Phase III SILIUS trial (clinicaltrials.gov identifier, [NCT01214343](#)^{[LJS22][Y23]}; UMIN clinical trials registry identifier, UMIN000004315). This randomized, open-label trial will compare the efficacy of 28-day cycles of sorafenib alone (400 mg twice daily) and sorafenib plus HAIC comprising low-dose CDDP (20 mg/m² on days 1 and 8), and 5-FU (330 mg/m² administered continuously on days 1–5 and days 8–12) in 190 patients with advanced HCC aged >20 years. Treatment will be continued until radiographic or symptomatic progression or the development of unacceptable toxicity. The primary outcome of the trial is overall survival, but time to disease progression, progression-free survival, change in tumour markers, and biomarkers predicting efficacy will also be evaluated. The start date of the trial was October 2010, and the estimated completion date is

September 2013. As of January 2011, recruitment into the trial was ongoing.

The safety of sorafenib and CDDP HAIC is also being investigated in a Phase I, non-randomized, dose-finding clinical trial in patients with advanced HCC (UMIN clinical trials registry identifier, UMIN000001496). Twenty-one patients aged between 20 and 79 years will receive sorafenib 400 mg twice daily combined with six courses of CDDP administered every 4–6 weeks. The date of first enrolment into the study was December 2010.

Conclusions

Traditionally, HAIC has been used in Japan to treat HCC with vascular invasion and/or multiple intrahepatic lesions. Although HAIC has been associated with high response rates in some studies, the outcome of therapy has not been consistent. Furthermore, there is little evidence of a survival benefit with HAIC. Sorafenib, a molecular target drug, has been established as the new standard of care in patients with HCC, based upon the results of two randomized controlled clinical trials. As such, the position of HAIC for the treatment of advanced HCC is under discussion. If HAIC is to be considered a recognized treatment for HCC, clinical studies that establish its efficacy in comparison with other therapies for HCC as well as the optimal treatment protocol and regimen must be undertaken. In the absence of such data, HAIC may fall out of use. Recently, it has emerged that HAIC may be useful when combined (either sequentially or concurrently) with sorafenib. The combination of HAIC with molecular targeted therapy is currently being investigated in a number of clinical trials, the results of which are awaited with interest.

References

<<*References will be unnumbered until submission package stage*>>

Ando, E., M. Tanaka, et al. (2002). "Hepatic arterial infusion chemotherapy for advanced hepatocellular carcinoma with portal vein tumor thrombosis: analysis of 48 cases." *Cancer* 95(3): 588-95.

Baba, H., G. Matsumoto, et al. (2004). "[Successful hepatic arterial infusion therapy of CDDP/5-FU/IFN-beta3 for recurrent hepatocellular carcinoma]." *Gan To Kagaku Ryoho* 31(11): 1705-7.

Bayer. (2009). "Nexavar approved in Japan for the treatment of advanced liver cancer." Retrieved 25 Jan, 2011, from <http://www.onyx-pharm.com/view.cfm/589/Nexavar-Approved-in-Japan-for-the-Treatment-of-Advanced-Liver-Cancer>.

Bruix, J. and M. Sherman. (2010). "AASLD practice guideline: management of hepatocellular carcinoma: an update." Retrieved 25 Jan, 2011, from <http://www.aasld.org/practiceguidelines/Documents/Bookmarked%20Practice%20Guidelines/HCCUpdate2010.pdf>

Carr, B. I. and I. Dvorchik (2000). "Effects of cisplatin dose intensity on response and survival for patients with unresectable and untransplantable hepatocellular carcinoma: an analysis of 57 patients." *Gan To Kagaku Ryoho* 27 Suppl 2: 432-5.

Cheng, A. L., Y. K. Kang, et al. (2009). "Efficacy and safety of sorafenib in patients in the Asia-Pacific region with advanced hepatocellular carcinoma: a phase III randomised, double-blind, placebo-controlled trial." *Lancet Oncol* 10(1): 25-34.

Cheong, J. Y., K. M. Lee, et al. (2005). "Survival benefits of intra-arterial infusion chemotherapy in patients with advanced hepatocellular carcinoma with portal vein tumor thrombosis." *Hepatol Res* 32(2): 127-33.

Chung, Y. H., I. H. Song, et al. (2000). "Combined therapy consisting of intraarterial cisplatin infusion and systemic interferon-alpha for hepatocellular carcinoma patients with major portal vein thrombosis or distant metastasis." *Cancer* 88(9): 1986-91.

Court, W. S., S. E. Order, et al. (2002). "Remission and survival following monthly intraarterial cisplatin in nonresectable hepatoma." *Cancer Invest* 20(5-6): 613-25.

Enjoji, M., S. Morizono, et al. (2005). "Re-evaluation of antitumor effects of combination chemotherapy with interferon-alpha and 5-fluorouracil for advanced hepatocellular carcinoma." *World J Gastroenterol* 11(36): 5685-7.

Eun, J. R., H. J. Lee, et al. (2009). "Hepatic arterial infusion chemotherapy using high-dose 5-fluorouracil and cisplatin with or without interferon-alpha for the treatment of advanced hepatocellular carcinoma with portal vein tumor thrombosis." *Scand J Gastroenterol* 44(12): 1477-86.

Ganeshan, A., S. Upponi, et al. (2008). "Hepatic arterial infusion of chemotherapy: the role of diagnostic and interventional radiology." *Ann Oncol* 19(5): 847-51.

Hirooka, M., Y. Koizumi, et al. (2010). "Mass reduction by radiofrequency ablation before hepatic arterial infusion chemotherapy improved prognosis for patients with huge hepatocellular carcinoma and portal vein thrombus." *AJR Am J Roentgenol* 194(2): W221-6.

Ikai, I., S. Aii, et al. (2005). "Report of the 16th follow-up survey of primary liver cancer." *Hepatol Res* 32(3): 163-72.

Ikai, I., S. Aii, et al. (2007). "Report of the 17th Nationwide Follow-up Survey of Primary Liver Cancer in Japan." *Hepatol Res* 37(9): 676-91.

Ikai, I., Y. Itai, et al. (2004). "Report of the 15th follow-up survey of primary liver cancer." *Hepatol Res* 28(1): 21-29.

Ikai, I., M. Kudo, et al. (2010). "Report of the 18th follow-up survey of primary liver cancer in Japan." *Hepatology Research* 40(11): 1043-1059.

Kajanti, M., P. Rissanen, et al. (1986). "Regional intra-arterial infusion of cisplatin in primary hepatocellular carcinoma. A phase II study." *Cancer* 58(11): 2386-8.

Kim, B. K., J. Y. Park, et al. (2010). "Long-term clinical outcomes of hepatic arterial infusion chemotherapy with cisplatin with or without 5-fluorouracil in locally advanced hepatocellular carcinoma." *J Cancer Res Clin Oncol*.

Kudo, M. (2010). "The 2008 Okuda lecture: Management of hepatocellular carcinoma: from surveillance to molecular targeted therapy." *J Gastroenterol Hepatol* 25(3): 439-52.

Kuroda, M., Y. Kobayashi, et al. (2007). "Hepatic arterial infusion of 5-fluorouracil in combination with subcutaneous interferon-alpha for advanced hepatocellular carcinoma." *Hepatogastroenterology* 54(74): 518-21.

Lai, Y. C., C. Y. Shih, et al. (2003). "Hepatic arterial infusion chemotherapy for hepatocellular carcinoma with portal vein tumor thrombosis." *World J Gastroenterol* 9(12): 2666-70.

Llovet, J. M., A. Burroughs, et al. (2003). "Hepatocellular carcinoma." *Lancet* 362(9399): 1907-17.

Llovet, J. M., S. Ricci, et al. (2008). "Sorafenib in advanced hepatocellular carcinoma." *N Engl J Med* 359(4): 378-90.

Makuuchi, M. and N. Kokudo (2006). "Clinical practice guidelines for hepatocellular carcinoma: the first evidence based guidelines from Japan." *World J Gastroenterol* 12(5): 828-9.

Murata, K., K. Shiraki, et al. (2003). "Low-dose chemotherapy of cisplatin and 5-fluorouracil or doxorubicin via implanted fusion port for unresectable hepatocellular carcinoma." *Anticancer Res* 23(2C): 1719-22.

Nagamatsu, H., M. Hiraki, et al. (2010). "Intra-arterial therapy with cisplatin suspension in lipiodol and 5-fluorouracil for hepatocellular carcinoma with portal vein tumour thrombosis." *Aliment Pharmacol Ther* 32(4): 543-50.

Nagano, H., A. Miyamoto, et al. (2007). "Interferon-alpha and 5-fluorouracil combination therapy after palliative hepatic resection in patients with advanced hepatocellular carcinoma, portal venous tumor thrombus in the major trunk, and multiple nodules." *Cancer* 110(11): 2493-501.

Naganuma, A., M. Toyoda, et al. (2007). "[Clinical study of low-dose cisplatin and 5-fluorouracil chemotherapy via implanted fusion port in 20 patients with advanced hepatocellular carcinoma with portal vein tumor thrombosis]." *Gan To Kagaku Ryoho* 34(5): 729-34.

National Comprehensive Cancer Network. (2010). "Clinical practice guidelines in oncology: hepatobiliary cancers V.2.2010." Retrieved 25 Jan, 2011, from http://www.nccn.org/professionals/physician_gls/f_guidelines.asp

Obi, S., H. Yoshida, et al. (2006). "Combination therapy of intraarterial 5-fluorouracil and systemic interferon-alpha for advanced hepatocellular carcinoma with portal venous invasion." *Cancer* 106(9): 1990-7.

Okuda, K., M. Tanaka, et al. (1999). "Hepatic arterial infusion chemotherapy with continuous low dose administration of cisplatin and 5-fluorouracil for multiple recurrence of hepatocellular carcinoma after surgical treatment." *Oncol Rep* 6(3): 587-91.

Ota, H., H. Nagano, et al. (2005). "Treatment of hepatocellular carcinoma with major portal vein thrombosis by combined therapy with subcutaneous interferon-alpha and intra-arterial 5-fluorouracil; role of type 1 interferon receptor expression." *Br J Cancer* 93(5): 557-64.

Park, J. Y., S. H. Ahn, et al. (2007). "Repetitive short-course hepatic arterial infusion chemotherapy with high-dose 5-fluorouracil and cisplatin in patients with advanced hepatocellular carcinoma." *Cancer* 110(1): 129-37.

Sakon, M., H. Nagano, et al. (2002). "Combined intraarterial 5-fluorouracil and subcutaneous interferon-alpha therapy for advanced hepatocellular carcinoma with tumor thrombi in the major portal branches." *Cancer* 94(2): 435-42.

Sumie, S., F. Yamashita, et al. (2003). "Interventional radiology for advanced hepatocellular carcinoma: comparison of hepatic artery infusion chemotherapy and transcatheter arterial lipiodol chemoembolization." *AJR Am J Roentgenol* 181(5): 1327-34.

Tanioka, H., A. Tsuji, et al. (2003). "Combination chemotherapy with continuous 5-fluorouracil and low-dose cisplatin infusion for advanced hepatocellular carcinoma." *Anticancer Res* 23(2C): 1891-7.

The Japan Society of Hepatology (2010). "The Japanese HCC Clinical Practice Guideline. Chapter 4: Chemotherapy and radiotherapy." *Hepatology Research* 40(Suppl. 1): 74-95.

The Japan Society of Hepatology (2010). "The Japanese HCC Clinical Practice Guideline. Treatment algorithm for hepatocellular carcinoma." *Hepatology Research* 40(Suppl. 1): 8-9.

Therasse, P., S. G. Arbuck, et al. (2000). "New guidelines to evaluate the response to treatment in solid tumors. European Organization for Research and Treatment of Cancer, National Cancer Institute of the United States, National Cancer Institute of Canada." *J Natl Cancer Inst* 92(3): 205-16.

Tzoracoleftherakis, E. E., J. D. Spiliotis, et al. (1999). "Intra-arterial versus systemic chemotherapy for non-operable hepatocellular carcinoma." *Hepatogastroenterology* 46(26): 1122-5.

Ueshima, K., M. Kudo, et al. (2010). "Hepatic arterial infusion chemotherapy using low-dose 5-fluorouracil and cisplatin for advanced hepatocellular carcinoma." *Oncology* 78 Suppl 1: 148-53.

Uka, K., H. Aikata, et al. (2007). "Similar effects of recombinant interferon-alpha-2b and natural interferon-alpha when combined with intra-arterial 5-fluorouracil for the treatment of advanced hepatocellular carcinoma." *Liver Int* 27(9): 1209-16.

Uka, K., H. Aikata, et al. (2007). "Pretreatment predictor of response, time to progression, and survival to intraarterial 5-fluorouracil/interferon combination therapy in patients with advanced hepatocellular carcinoma." *J Gastroenterol* 42(10): 845-53.

Yamasaki, T., T. Kimura, et al. (2005). "Prognostic factors in patients with advanced hepatocellular carcinoma receiving hepatic arterial infusion chemotherapy." *J Gastroenterol* 40(1): 70-8.

Yamasaki, T., F. Kurokawa, et al. (2003). "Arterial infusion chemotherapy using cisplatin, 5-fluorouracil, and isovorin for patients with advanced hepatocellular carcinoma, pilot study: Is a high dose of the biochemical modulator effective?" *Hepatol Res* 27(1): 36-44.

Yamashita, Y. I., A. Taketomi, et al. (2009). "Phase I/II study of the lipiodolization using DDP-H (CDDP powder; IA-call((R))) in patients with unresectable hepatocellular carcinoma." *Cancer Chemother Pharmacol*.

Yoshio, Y., A. Shigeki, et al. (2000). "Survey and follow-up study of primary liver cancer in Japan. Report 14." *Acta Hepatologica Japonica* 41(12): 799-811.

Tables

Table 1. Key characteristics of hepatic artery infusion chemotherapy (HAIC) and sorafenib for the treatment of hepatocellular carcinoma.

	HAIC	Sorafenib
Primary country of use	Japan and Korea	USA, Europe
Advantages	<p>Substantial tumour shrinkage possible</p> <p>Regression of tumour thrombi possible</p> <p>Long-term survival possible if treatment is effective</p>	<p>Survival benefit demonstrated in well-designed clinical trials</p> <p>Orally active</p>
Disadvantages	<p>No standardized treatment protocol/regimen</p> <p>Uncertain survival benefit</p> <p>Very few trials comparing HAIC with systemic chemotherapy</p> <p>Specific skill required for administration (e.g., arterial catheterization)</p> <p>Associated with unique complications</p>	<p>Poor rate of tumour shrinkage</p> <p>Restricted to patients with preserved liver function (Child-Pugh class A liver disease)</p> <p>May cause serious adverse reactions that necessitate treatment discontinuation</p> <p>Not well utilized in Japan[†]</p> <p>Drug withdrawal criteria not yet established</p>
Tumour response rate	0%–85%	2%–11%
Survival time (months)	1.6–31.8	6.5–15.6
Cost	¥10,000,000–¥20,000,000 (including the cost of arterial catheterization and port implantation)	¥600,000 per month

[†] Although available in Japan since May 2009, {Bayer, 2009 #22} sorafenib has only been used in approximately 5,000 patients (personal communication [LJS35]) [O36].

Figures

Figure 1A. [LJS37]T[LJS38][O39]reatment modality in newly diagnosed patients with hepatocellular carcinoma from 1996 to 2005 according to data from the 14th to 18th Nationwide Follow-up Survey of Primary Liver Cancer in Japan. {Ikai, 2004 #14; Ikai, 2005 #15; Ikai, 2007 #16; Ikai, 2010 #18; Yoshio, 2000 #26} **TACE** = transcatheter arterial embolization.

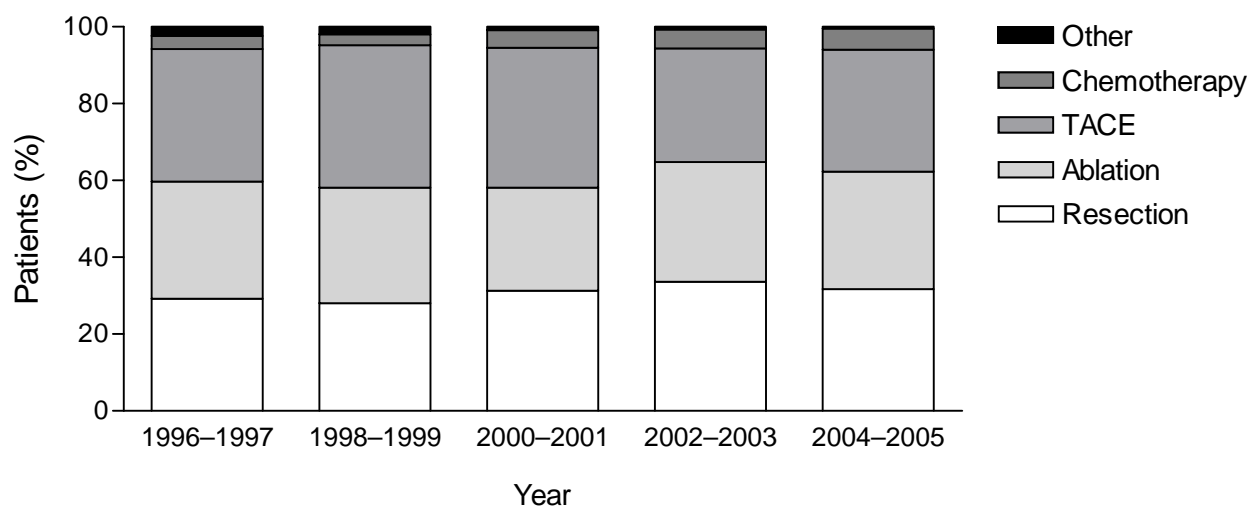

Figure 1B. [LJS40][LJS41]M[O42]ethod of chemotherapy administration in newly diagnosed patients with hepatocellular carcinoma from 1996 to 2005 according to data from the 14th to the 18th Nationwide Follow-up Survey of Primary Liver Cancer in Japan. {Ikai, 2004 #14; Ikai, 2005 #15; Ikai, 2007 #16; Ikai, 2010 #18; Yoshio, 2000 #26} **HAIC** = hepatic arterial infusion chemotherapy.

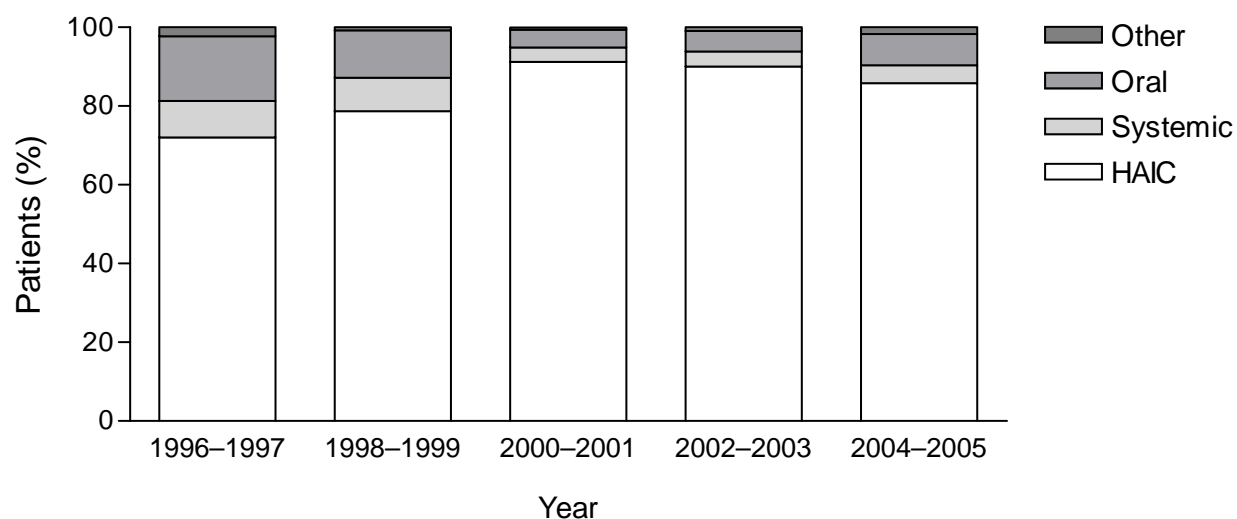

Figure 1C. [LJS43]Response rates to chemotherapy for newly diagnosed patients with hepatocellular carcinoma from 1996 to 2005 according to data from the 14th to the 18th Nationwide Follow-up Survey of Primary Liver Cancer in Japan. {Ikai, 2004 #14; Ikai, 2005 #15; Ikai, 2007 #16; Ikai, 2010 #18; Yoshio, 2000 #26}[LJS44][O45]

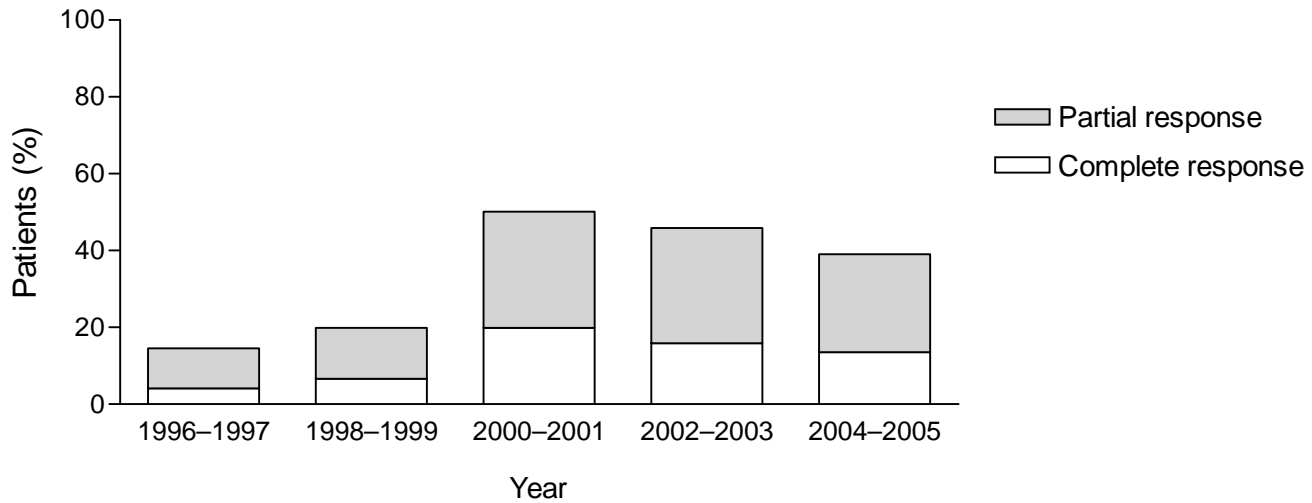

Figure 2. Computed tomography images (a) before [LJS46][O47]and (b) after treatment with sorafenib followed sequentially by hepatic artery infusion chemotherapy comprising 5-fluorouracil, cisplatin, and interferon in a 70-year-old male with type C liver cirrhosis diagnosed with hepatocellular carcinoma.[LJS48][O49]

