

Deformity correction and lengthening of lower legs with an external fixator

著者	Matsubara Hidenori, Tsuchiya Hiroyuki, Sakurakichi Keisuke, Watanabe Koji, Tomita Katsuro
volume	30
number	6
page range	550-554
year	2006-12-01
URL	http://hdl.handle.net/2297/7384

doi: 10.1007/s00264-006-0133-8

Deformity correction and lengthening of lower legs with an external fixator

Hidenori Matsubara•Hiroyuki Tsuchiya•Keisuke Sakurakichi•Koji Watanabe•Katsuro Tomita

Department of Orthopaedic Surgery, School of Medicine, Kanazawa University, 13-1 Takara-machi, Kanazawa 920-8641, Japan

Offprint requests to Hiroyuki Tsuchiya

Department of Orthopaedic Surgery, Graduate School of Medical Science, Kanazawa University,

13-1 Takara-machi, Kanazawa 920-8641, Japan

E-mail: tsuchi@med.kanazawa-u.ac.jp

Phone: +81-76-2652373, Fax: +81-76-2344261

Abstract Deformities combined with shortening in 34 lower limb segments from 28 patients were treated using an Ilizarov external fixator or a Taylor spatial frame at the same level as the osteotomy. We compared an acute correction group (A) with a gradual correction group (G) in patients undergoing deformity correction followed by lengthening. We retrospectively examined the amount of deformity correction, length gained, distraction index, maturation index, and external fixation index in both groups. The mean age of subjects was 12.9 years for A, 17.9 years for G. The mean deformity correction was 17.8° for A, 25.1° for G. Mean lengthening was 5.5 cm for A, 5.0 cm for G. Mean distraction index was 16.4 days/cm for A, 10.6 days/cm for G ($p < 0.05$). Mean maturation index was 40.5 days/cm for A, 29.5 days/cm for G ($p = 0.081$). Mean external fixation index was 58.6 days/cm for A, 42.5 days/cm for G ($p < 0.05$). The distraction index and external fixation index differences between the two groups were statistically significant. Gradual correction may represent a better approach than acute correction with the use of external fixators to treat deformity combined with shortening.

Introduction

Deformities combined with shortening of the lower extremities are caused by congenital anomaly, trauma, tumor, or infection. Although these deformities can sometimes lead to disabling impairments in activities of daily life in severe cases, multiple studies have recently reported good treatment results [1, 2, 6, 7, 9, 10, 12]. However, there was no study concerning the comparison between acute correction and gradual correction followed lengthening until now.

In this study, we retrospectively compared an acute correction group (A) with a gradual correction group (G). Patients in both groups underwent limb lengthening at the completion of their deformity corrections, using an external fixator at the same level as the osteotomy.

Materials and methods

Patients

Between 1993 and 2004, 53 lower limb segments in 47 patients were treated at our institution. Eight segments in eight patients treated with a double level osteotomy were excluded from this study, 11 segments in 11 patients whose length gain was less than 3cm were also excluded because of published findings that a short lengthening distance, especially less than 3cm, caused prolongation of the external fixation index [8]. Thus, a total of 34 segments in 28 patients were retrospectively reviewed, including 20 segments in 15 males and 14 segments in 13 females. The acute correction group contained 15 segments, and the gradual correction group contained 19 segments. The mean age of the patients was 15.1 years, ranging from five to 39 years (A: 12.9 years, G: 17.9 years; $p=0.072$). The affected site was the femur in 17 segments (A: 11 segments, G: six segments) and the tibia in 17 segments (A: four segments, G: 13 segments). The osteotomy was located at the diaphysis in 21 segments (A: six segments, G: 15 segments) and at the metaphysis in 13 segments (A: nine segments, G: four segments). The etiologies of deformity combined with shortening were as follows: growth plate injury in 14 segments (A: seven segments, G: seven segments); congenital anomaly in 13 segments (A: six segments, G: seven segments); and tumor in seven segments (A: two segments, G: five segments). No significant differences between the two groups were observed with respect to etiologies.

Operative technique

The operative technique was as follows.

Ilizarov external fixators were used for 27 segments in 21 patients from 1993 to 2001,

and Taylor spatial frames were used in seven segments in seven patients from 2002 to 2004. Preoperatively, the center of rotation of angulation (CORA) was estimated from radiographs (frontal and lateral views) using the malalignment test proposed by Paley [6]. When patients were treated using an Ilizarov external fixator, deformity correction was performed with Ilizarov hinges placed at the CORA using an image intensifier. An osteotomy for deformity correction was performed as close to the CORA as possible, and then the deformity was corrected acutely during operation or gradually after operation. The lengthening procedure was started after a full completion of deformity correction in principle. In patients treated with a Taylor spatial frame, an osteotomy was performed as close to CORA as possible, and deformity correction and lengthening were then gradually performed after the operation in accordance with the program posted on website. In the cases treated with an Ilizarov external fixator, the method of deformity correction (acute or gradual) was determined by an intraoperative check of the circulatory state of the skin after completion of the osteotomy. Paleness of the skin was considered to be an indication favoring gradual correction. Generally, deformities under 20° were corrected acutely, and deformities over 20° were corrected gradually. In all the cases of Taylor spatial frame, deformity correction and lengthening were gradually performed after the operation regardless of the amount of deformity.

Evaluations

The following values were evaluated: length gained, amount of deformity correction, distraction index (DI), maturation index (MI), external fixation index (EFI), and complications. DI was obtained by dividing the total duration of distraction by the length gained. MI was obtained by dividing the total duration of maturation by the length gained. EFI was obtained by dividing the total duration of external fixation by the length gained [11].

Means and standard deviations were calculated for all values. Statistical testing was performed using the unpaired t test; the level of significant difference was defined as $p < 0.05$.

Results

The mean length gained was 5.2 cm, ranging from 2.3 to 10.6 cm (A: 5.5 cm, G: 5.0 cm), and the mean angular correction was 21.9° , ranging from 5° to 53° (A: 17.8° , G: 25.1°). Mean DI was 13.2 days/cm (A: 16.4 days/cm, G: 10.6 days/cm ; $p < 0.05$); mean MI was 34.3 days/cm (A: 40.5 days/cm, G: 29.5 days/cm ; $p = 0.081$); and mean average EFI was 49.5 days/cm (A: 58.6 days/cm, G: 42.5 days/cm ; $p < 0.05$). DI and EFI

were significantly smaller in the gradual correction group than in the acute correction group (Table 1). Good alignments of lower legs were obtained after deformity correction in all patients. Seven patients (A: four patients, G: three patients) had signs of superficial wire tract infection but no one developed a deep extension of the infection. Premature consolidation occurred in one patient in the acute correction group, and this patient underwent re-osteotomy. During external fixation, all patients had limitations of range of motion (ROM) in adjacent joints. However, except for three patients (A: one patient, G: two patients), all patients recovered full ROM in the affected joints after removal of the external fixator.

Case presentations

Case 1 was treated by both acute and gradual corrections in the same patient at different times, using Ilizarov external fixators in all instances. Case 2 was treated using a Taylor spatial frame.

Case 1

Case 1 is a male patient suffering from deformity combined with shortening caused by a distal growth plate injury of the left distal femur. He was treated using an Ilizarov external fixator at the age of ten (Fig. 1a). Gradual correction of his 19° deformity was performed after the operation; thereafter a 4.0 cm lengthening was performed, resulting in good alignment and almost equal length of the bilateral lower limbs (Fig. 1b,c). DI was 14.0 days/cm, MI was 28.8 days/cm, and EFI was 43.8 days/cm. At the age of 14, recurrent deformity with shortening was again treated using an Ilizarov external fixator (Fig. 1d). An acute correction of 22° was performed during the operation (Fig. 1e); thereafter a 4.0 cm lengthening was performed (Fig. 1f), resulting in good alignment and almost equal length of the bilateral lower limbs (Fig. 1g). This time, DI was 19.3 days/cm, MI was 37.3 days/cm, and EFI was 59.8 days/cm.

Case 2

Case 2 is a five-year-old girl suffering from congenital deformity combined with shortening of her right tibia. She was treated using a Taylor spatial frame (Fig. 2a). The operation consisted of the application of a Taylor spatial frame and an osteotomy. After the operation, correction of a 5° deformity in the frontal plane and an 11° deformity in the sagittal plane were performed gradually and simultaneously with a 4.4 cm lengthening in accordance with the program posted on website. Upon discovery that her sagittal deformity was increasing during the lengthening procedure, her program was revised and the deformity correction with lengthening was then continued, resulting

in good alignment and almost equal length of the bilateral lower limbs (Fig. 2b-1,2,3). DI was 7.7 days/cm, MI was 13.0 days/cm, and EFI was 22.3 days/cm (Fig. 2c). Three years and two months after the operation, the patient has no leg length discrepancy and no problems with her activities of daily living (Fig. 2d).

Discussion

The results of this study comparing acute correction with gradual correction suggest that gradual correction of deformity combined with shortening should be expected to result in a smaller EFI.

Many reports have affirmed the usefulness of an external fixator in the treatment for deformity combined with shortening [1, 2, 6, 7, 9, 10, 12]. However, no clinical study has compared deformity correction and lengthening by acute correction versus gradual correction until now. In this study, the gradual correction group had smaller DI and EFI. We suspect that these findings were the outcome of acute correction causing more damage to surrounding soft tissues, producing a sudden gap between bone fragments that interfered with the sequence of callus formation. Consequently, lengthening speed had to be delayed because of poor callus formation, resulting in a larger DI.

Several factors influence bone formation, including age, affected site, and osteotomy site. Younger patients have faster bone formation. Bone formation is faster for the femur than for the tibia because of the greater amount of soft tissues that surrounds the femur. Metasphyseal osteotomy yields faster bone formation than diaphyseal osteotomy [4].

Reviewing the patients in this study with respect to these three factors, one would expect the acute correction group to have faster bone formation than the gradual correction group, because the acute correction subjects tended to be younger and had higher percentages of affected femurs and metaphyseal osteotomies. However, the acute correction group actually had delayed bone formation, as evidenced by a significantly larger DI and EFI, compared with the gradual correction group. This result suggests that gradual correction might produce faster bone formation and shorter treatment time.

We also found that different people have different capabilities of bone formation. In this study, two patients underwent both acute and gradual corrections followed by lengthening at different times (Case 1). Both patients had a smaller EFI when treated by gradual correction, an outcome suggesting that gradual correction was the superior approach.

Donnan *et al.* found that most patients with a maximum angulatory correction greater than 30° in any one plane and many patients treated for deformities of the tibia had unacceptable results, with poor callus formation and many complications following

acute correction [1]. This observation is supportive of our results, indicating that a patient with severe deformity or an affected tibia should be treated by gradual correction. On the other hand, Kamegaya *et al.* evaluated limb lengthening with immediate correction of the angulation deformity in 11 patients using an unilateral fixator. They observed no significant differences in healing indices between their series and a simple lengthening group [3]. Noonan *et al.* also examined the results of combined shortening with angulation treated by acute correction and gradual lengthening. They concluded that immediate correction and lengthening was suitable only in children and adolescents because of the poorer results observed in older patients [5]. However, these reports [3, 5] show only favorable results for children and adolescents and do not include cases requiring an alignment of the lower limbs. Realignment of the mechanical axis is difficult with periarticular or multilevel deformity using an unilateral external fixator [3, 5]. Moreover, the lengthening procedure sometimes worsens the deformity due to tension on soft tissues (Case 2), which is difficult to manage with an unilateral external fixator. Furthermore, the inability of unilateral external fixators to bear the full weight of a larger patient can lead to impairment in the activities of daily living.

Recently, a newly developed external fixator called the Taylor spatial frame has been finding increasingly wide usage. This external fixator uses the slow correction principles of the Ilizarov system combined with a six-axis deformity analysis incorporated within a computer program.

The Taylor spatial frame system treats deformities combined with shortening by correcting the angle deformities gradually and simultaneously with the lengthening procedure more easily than is possible with either the Ilizarov external fixator or an unilateral external fixator. Furthermore, the Taylor spatial frame can effectively manage deformities arising during the course of treatment due to the lengthening procedure itself. The Taylor spatial frame is proving to be a very effective tool for the treatment of deformity combined with shortening [7, 9].

Conclusions

Gradual correction may represent a better approach than acute correction in conjunction with the use of external fixators to treat deformity combined with shortening. A Taylor spatial frame is attracting increasing attention because of its ability to simultaneously perform gradual correction of angle deformities and limb lengthening.

References

1. Donnan LT, Saleh M, Rigby AS (2003) Acute correction of lower limb deformity

and simultaneous lengthening with a monolateral fixator. *J Bone Joint Surg Br* 85 : 254-260

2. Fadel M, Hosny G. (2005) The Taylor spatial frame for deformity correction in the lower limbs. *Int Orthop* 29 :125-129
3. Kamegaya M, Shinohara Y, Shinada Y (1996) Limb lengthening and correction of angulation deformity: immediate correction by using a unilateral fixator. *J Pediatr Orthop* 16 : 477-479
4. Noonan KJ, Leyes M, Forriol F, Canadell J (1998) Distraction osteogenesis of the lower extremity with use of monolateral external fixation. A study of two hundred and sixty-one femora and tibiae. *J Bone Joint Surg Am* 80 : 793-806
5. Noonan KJ, Price CT, Sproul JT, Bright RW (1998) Acute correction and distraction osteogenesis for the malaligned and shortened lower extremity. *J Pediatr Orthop* 18 : 178-186
6. Paley D, Herzenberg JE, Tetsworth K, McKie J, Bhave A (1994) Deformity planning for frontal and sagittal plane corrective osteotomies. *Orthop Clin North Am* 25 : 425-465
7. Sakurakichi K, Tsuchiya H, Kabata T, Yamashiro T, Watanabe K, Tomita K (2005) Correction of juxtaarticular deformities in children using the Ilizarov apparatus. *J Orthop Sci* 10 : 360-366
8. Sakurakichi K, Tsuchiya H, Uehara K, Kabata T, Tomita K (2002) The relationship between distraction length and treatment indices during distraction osteogenesis. *J Orthop Sci* 7 : 298-303
9. Saldanha KA, Saleh M, Bell MJ, Fernandes JA (2004) Limb lengthening and correction of deformity in the lower limbs of children with osteogenesis imperfecta. *J Bone Joint Surg Br* 86 : 259-265
10. Sluga M, Pfeiffer M, Kotz R, Nehrer S (2003) Lower limb deformities in children: two-stage correction using the Taylor spatial frame. *J Pediatr Orthop B* 12 : 123-128
11. Tsuchiya H, Tomita K, Minematsu K, Mori Y, Asada N, Kitano S (1997) Limb salvage using distraction osteogenesis. A classification of the technique. *J Bone Joint Surg Br* 79 : 403-411
12. Tsuchiya H, Uehara K, Tomita K (2002) Deformity correction followed by lengthening with the Ilizarov method. *Clin Orthop Relat Res* 402 : 176-183

Figure legends

Fig. 1 (Case 1)

- a. Radiograph before the operation at age 10
- b. Radiograph after deformity correction and lengthening
- c. Radiograph after removal of the Ilizarov external fixator
- d. Radiograph before the operation at age 14
- e. Radiograph after acute correction during the operation
- f. Radiograph after lengthening
- g. Radiograph after removal of the Ilizarov external fixator

Fig. 2 (Case 2)

- a. Radiographs before the operation at age 5
- b-1. Radiographs just after the operation
- b-2. Radiographs during deformity correction and lengthening (observe the worsened deformity)
- b-3. Radiographs after completion of the revised deformity correction and lengthening program
- c. Radiographs after removal of the Taylor spatial frame
- d. Radiographs at the final follow up

Table 1

Result of the each groups

Table 1 Results of the each groups

Parameter	Acute	Gradual	p Value
Age (years)	12.8 ± 1.8	17.9 ± 2.0	0.721
Tibia	4	13	
Femur	11	6	
Lengthening (cm)	5.5 ± 0.6	5.0 ± 0.5	0.542
Correction angle (°)	17.9 ± 2.6	24.6 ± 2.8	0.104
DI (days/cm)	16.4 ± 1.9	10.7 ± 0.7	0.004
MI (days/cm)	40.5 ± 5.5	29.5 ± 3.3	0.081
EFI (days/cm)	58.6 ± 6.5	42.5 ± 3.6	0.029

DI, Distraction Index ; MI, Maturation Index ; EFI, External Fixation Index

Fig.1a

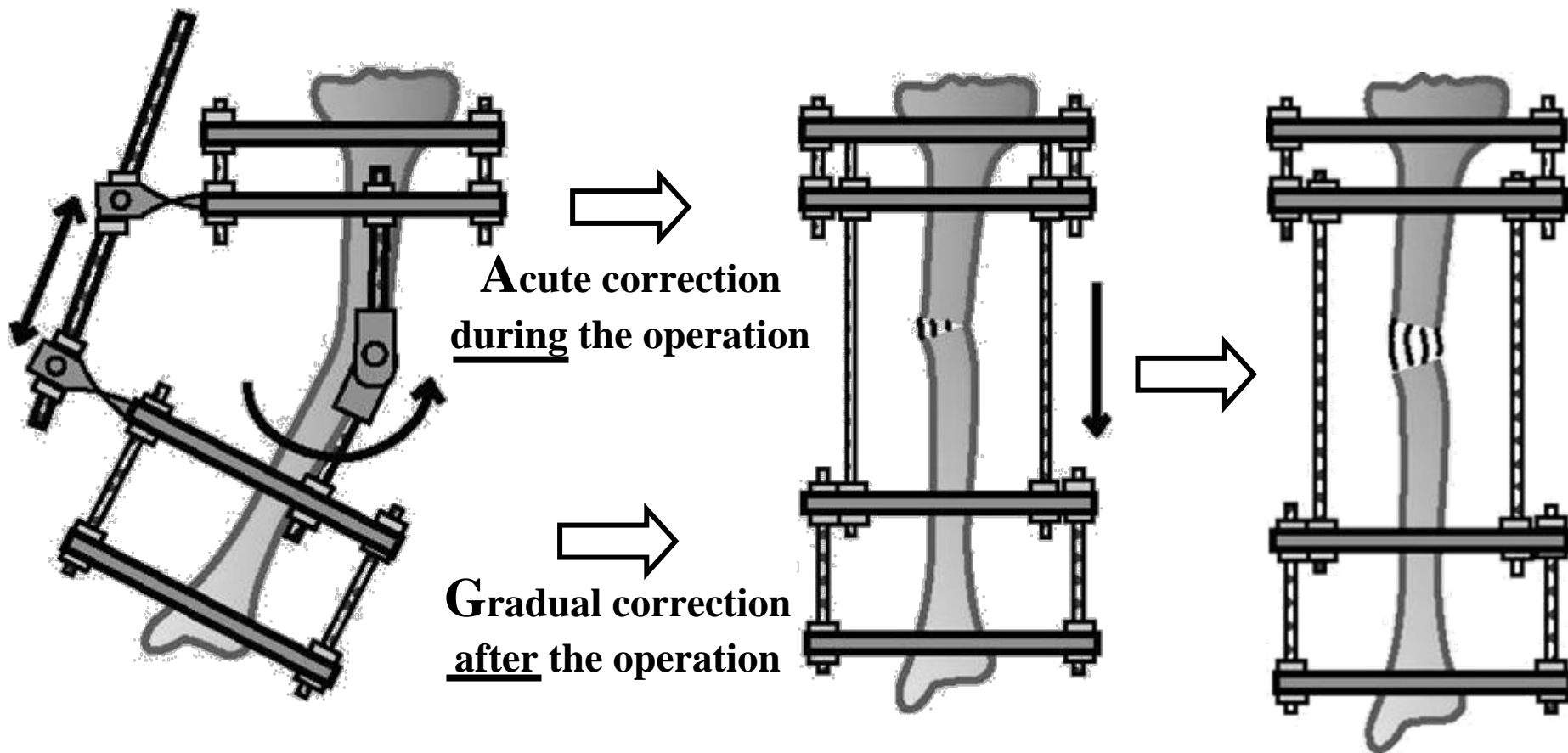

Fig.1b

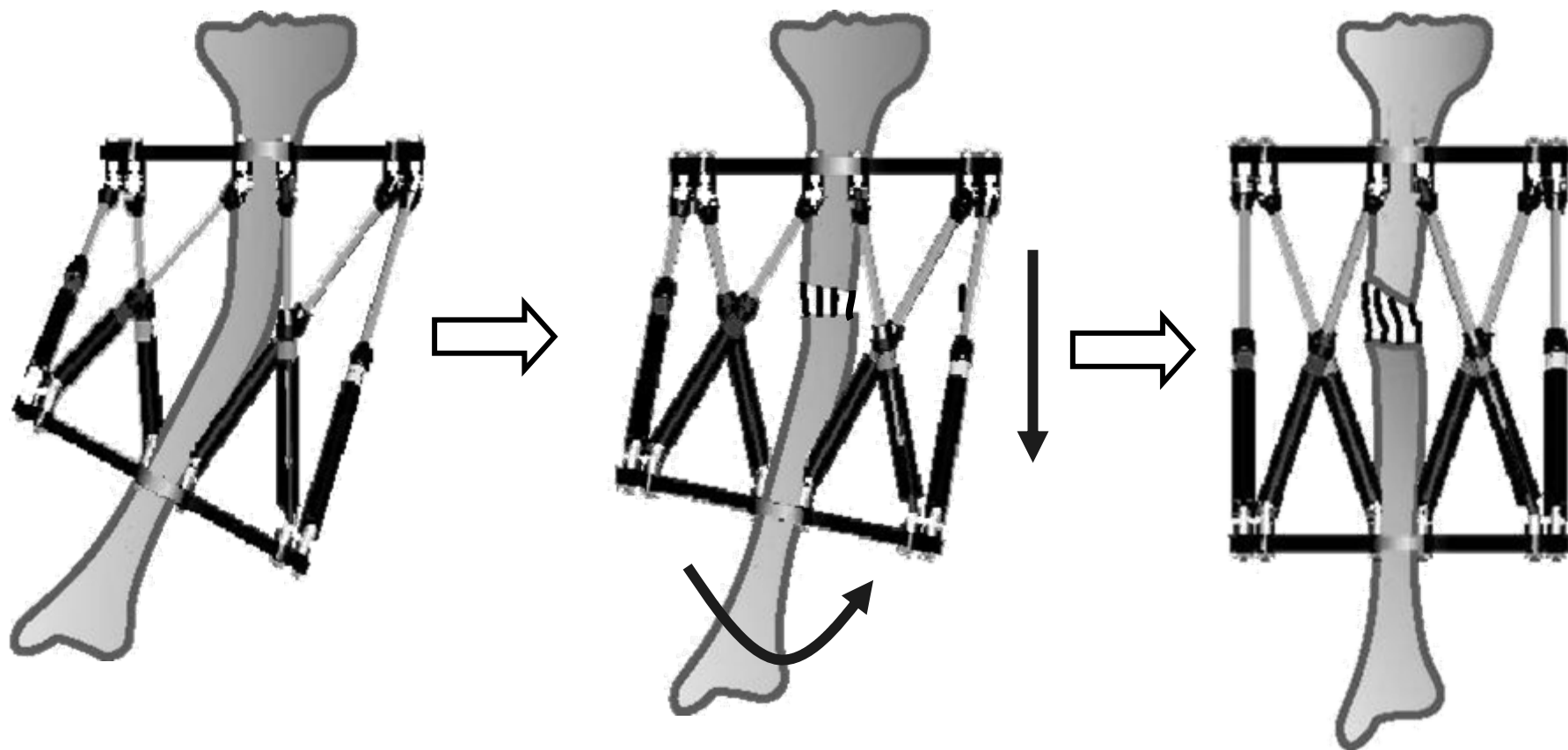

Fig.2a

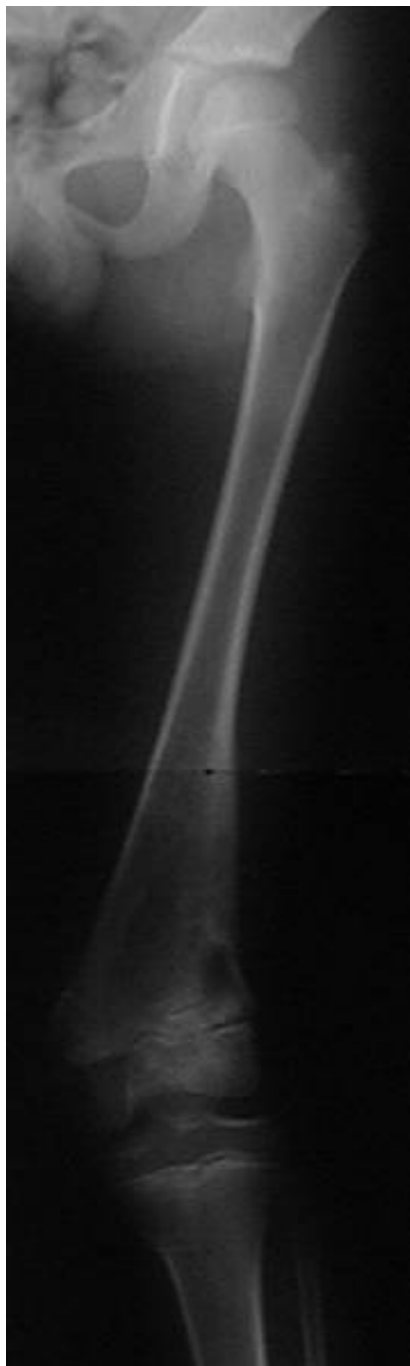

Fig.2b



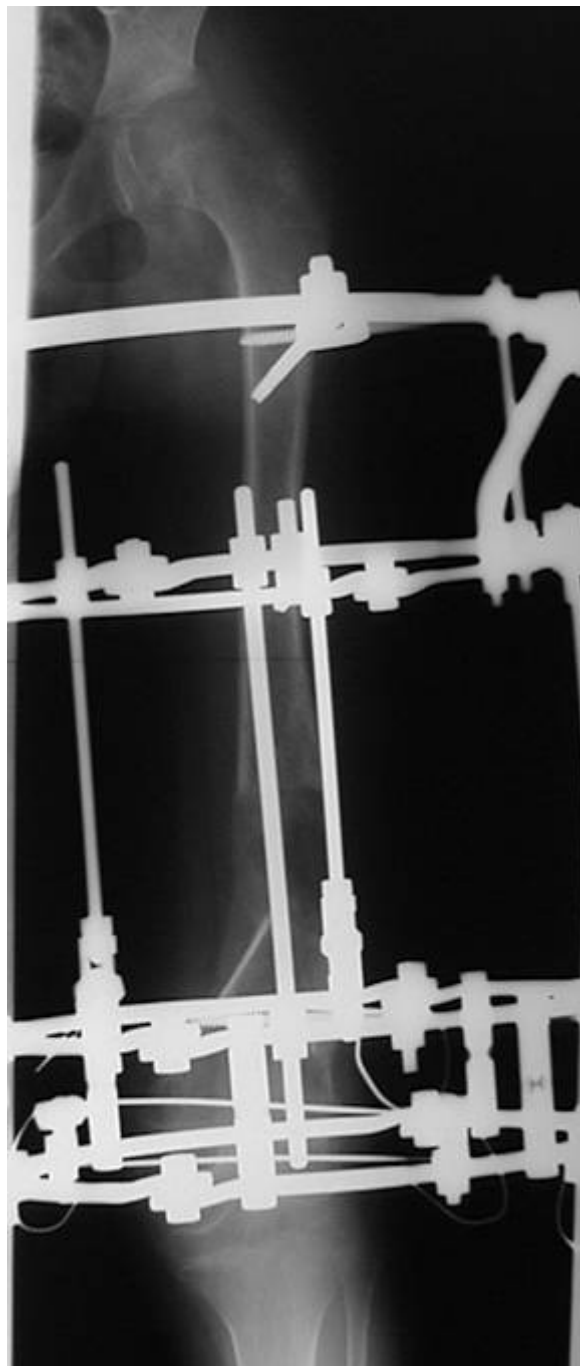

Fig.2c



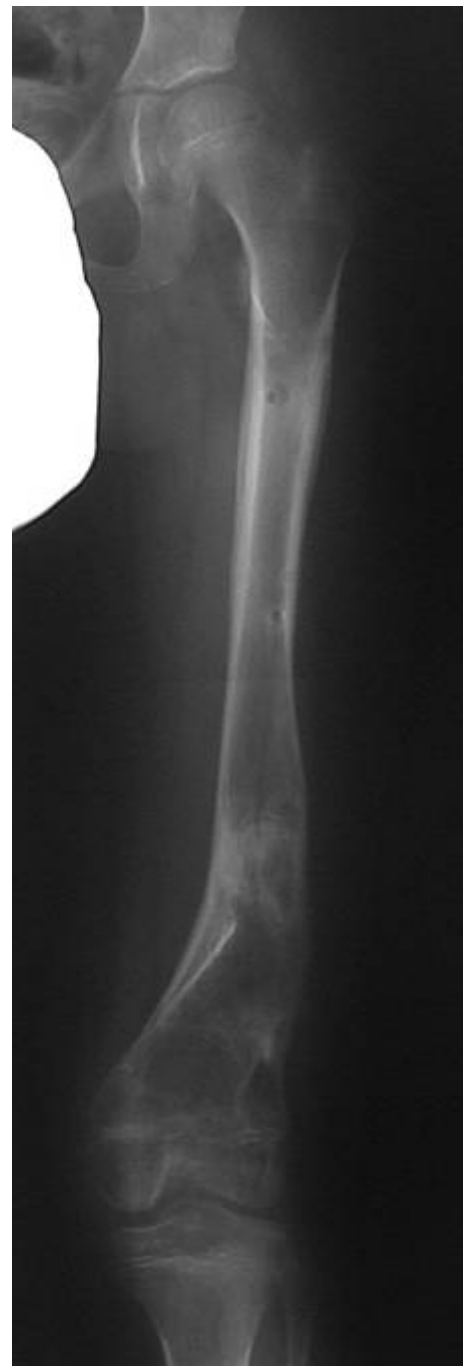

Fig.2d



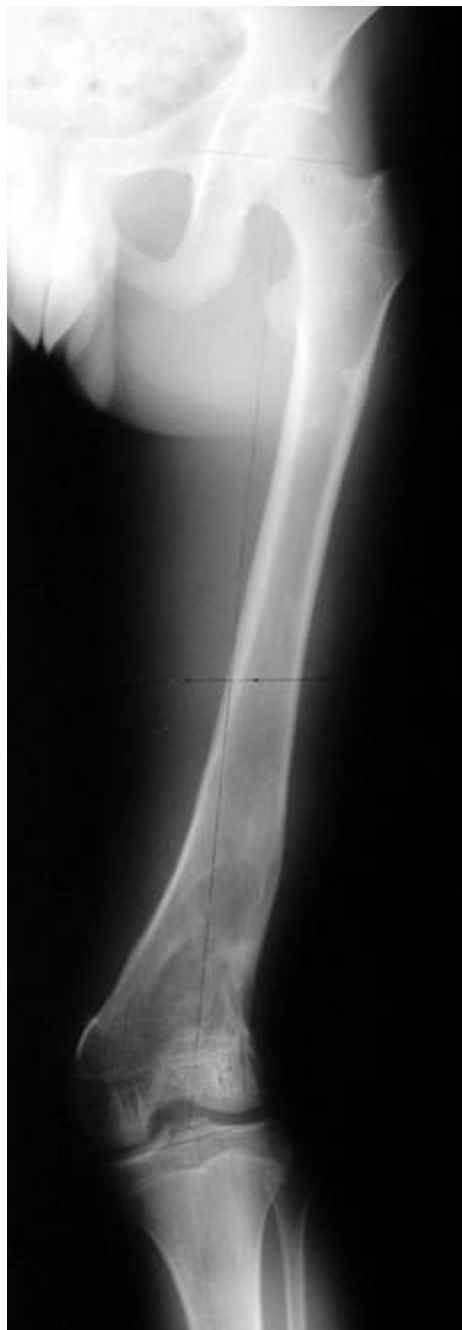

Fig.2e



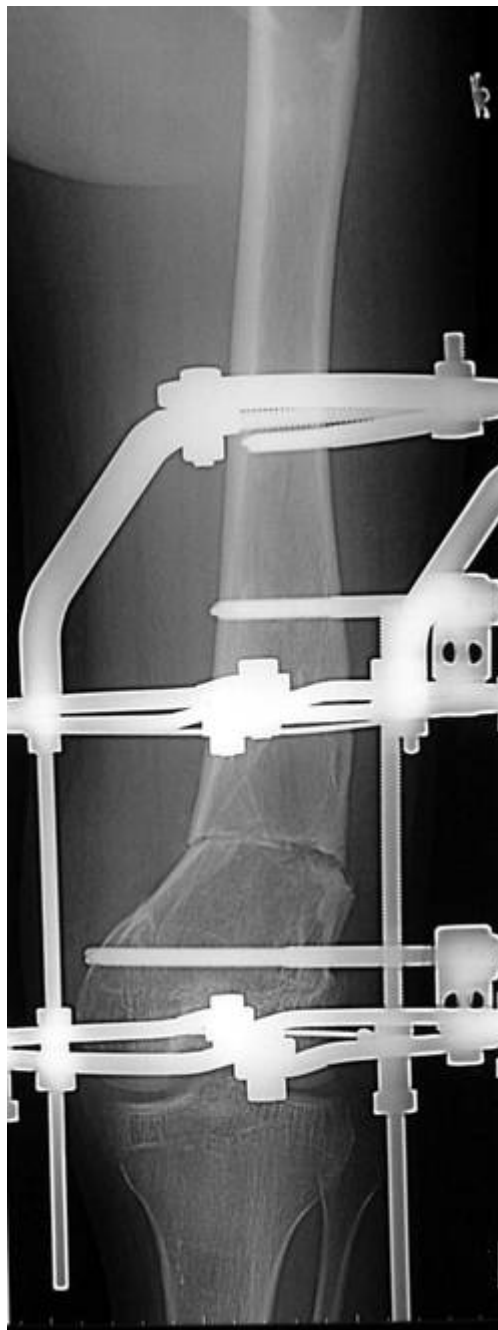

Fig.2f

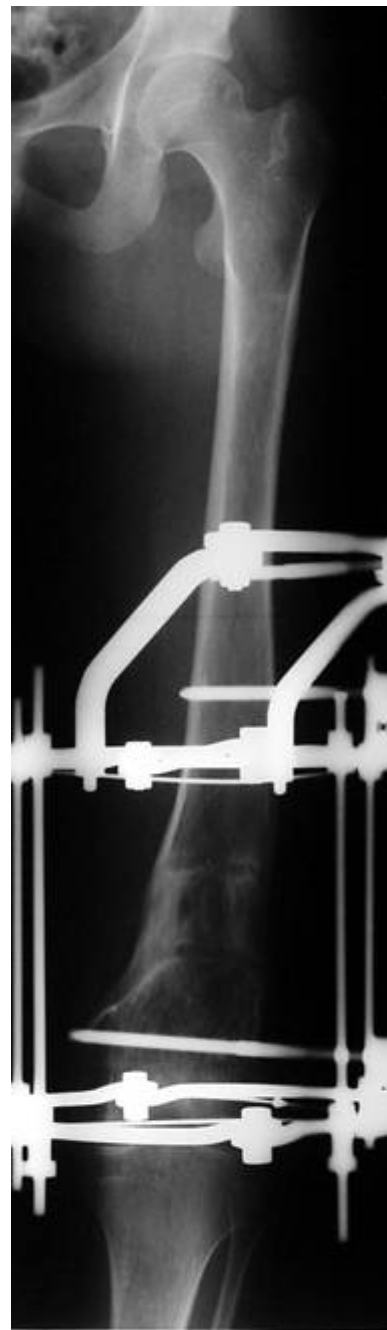

Fig.2g



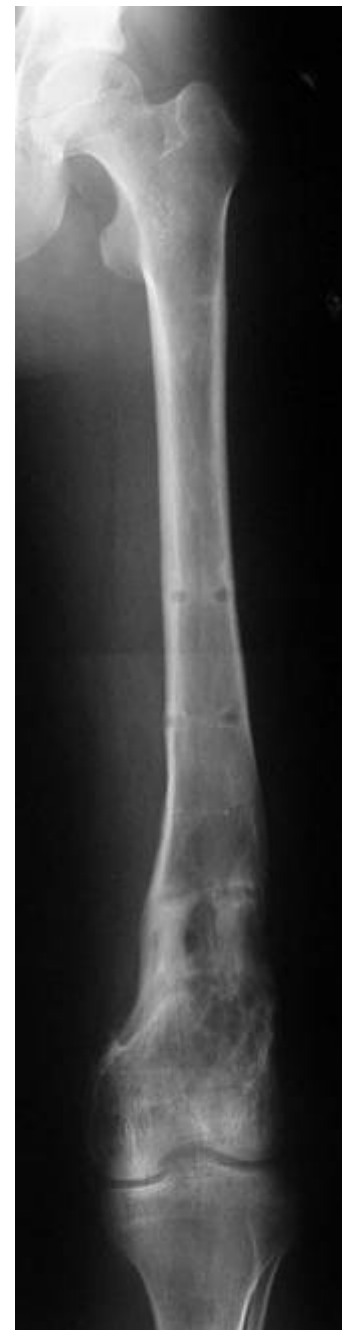

Fig.3a



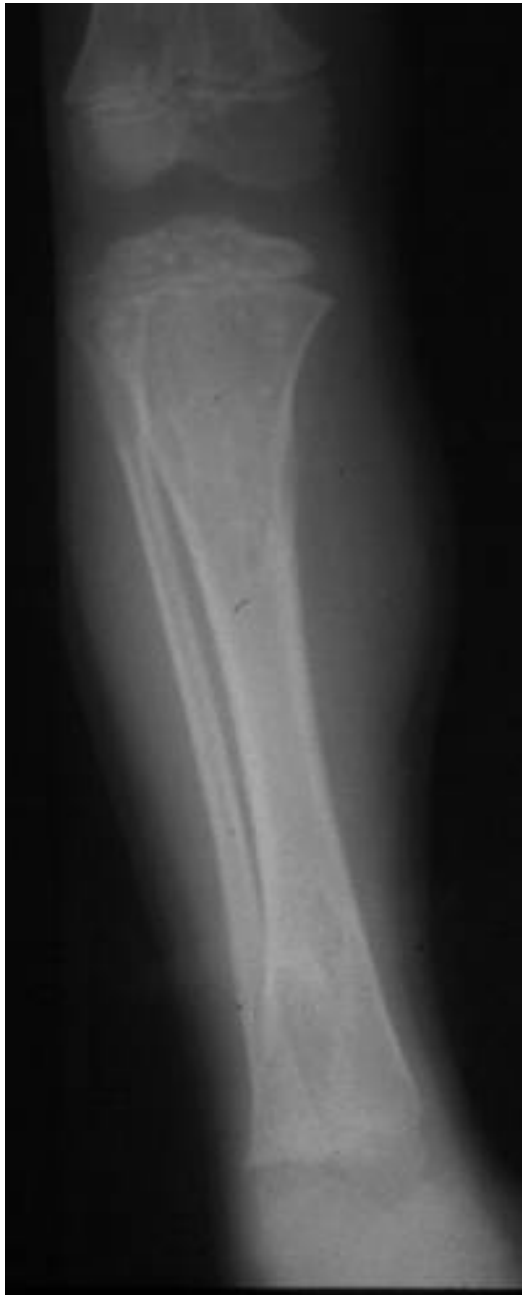

Fig.3b

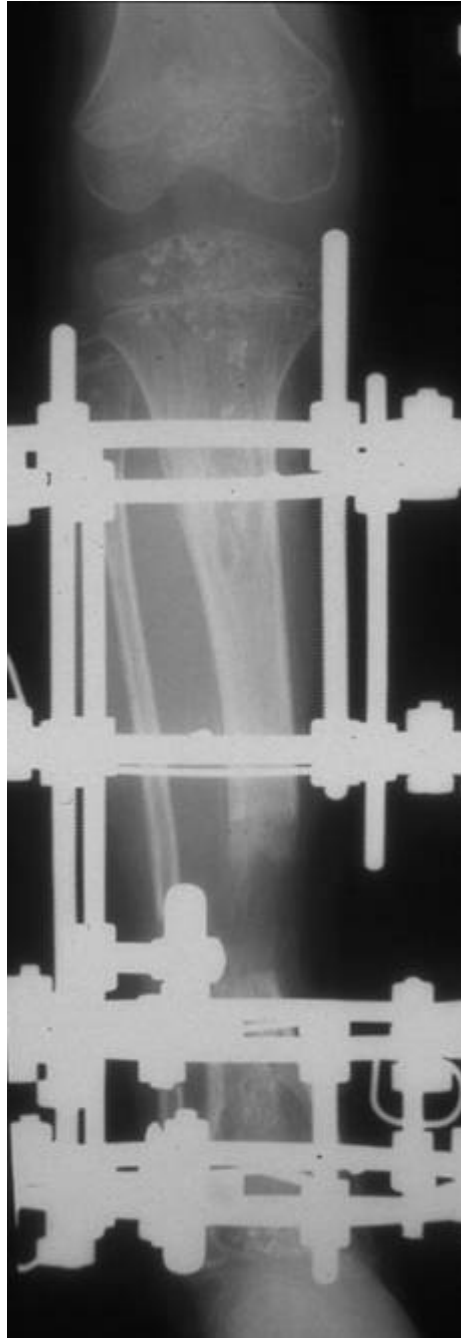

Fig.3c



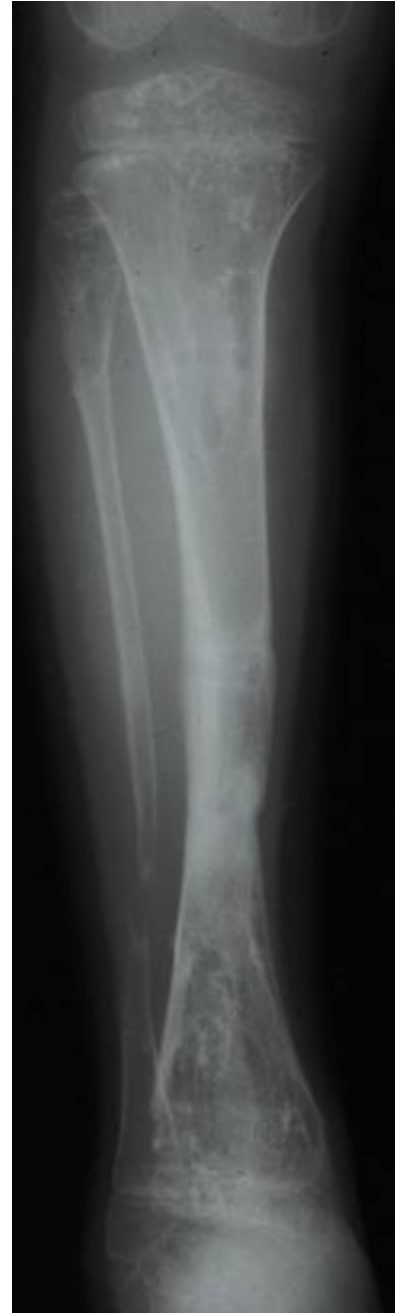

Fig.3d



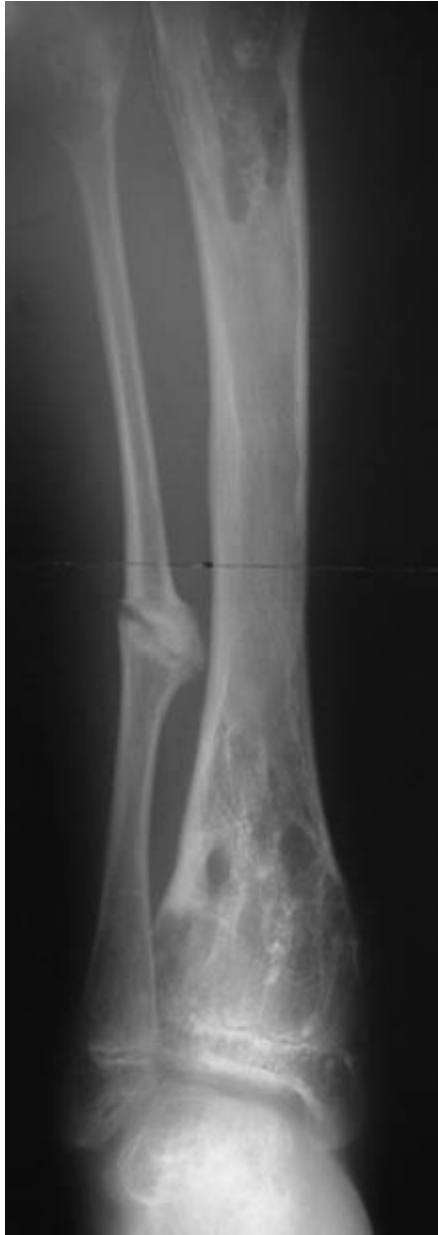

Fig.3e



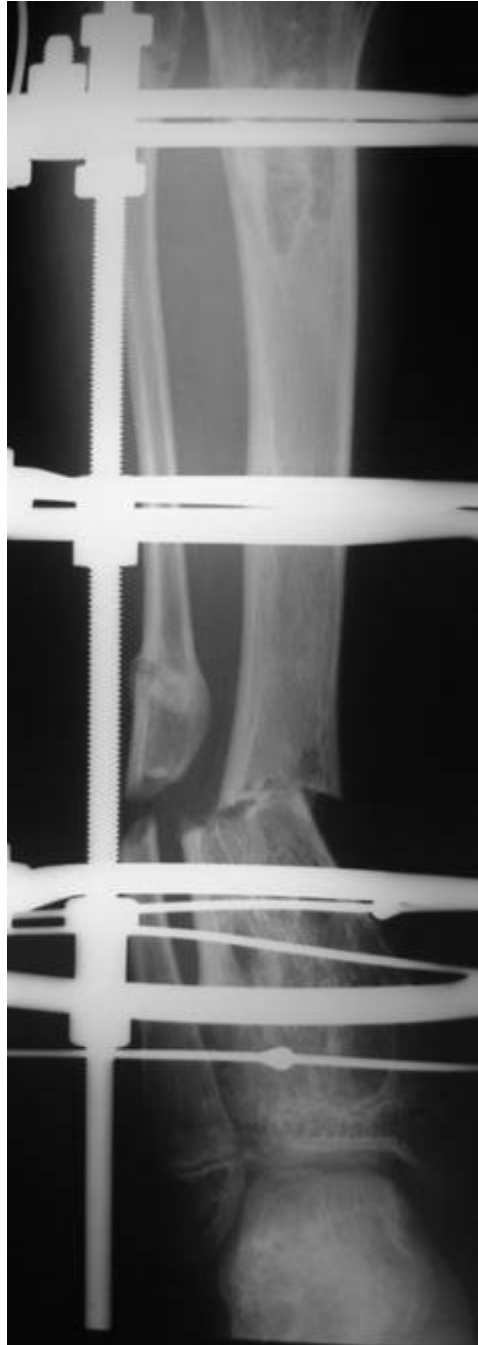

Fig.3f



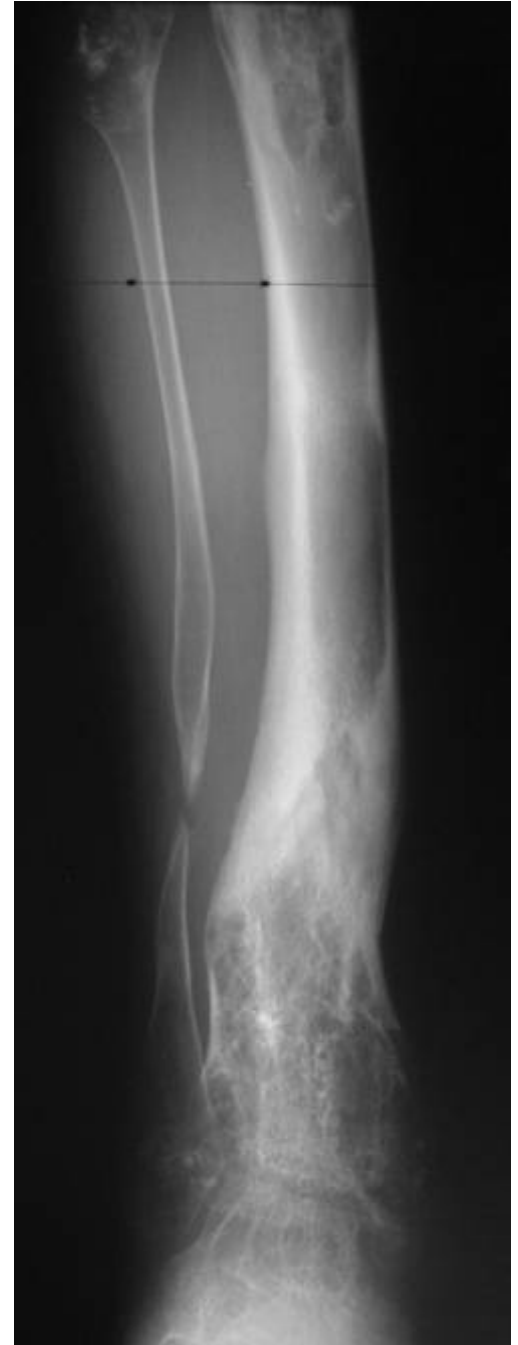

Fig.3g



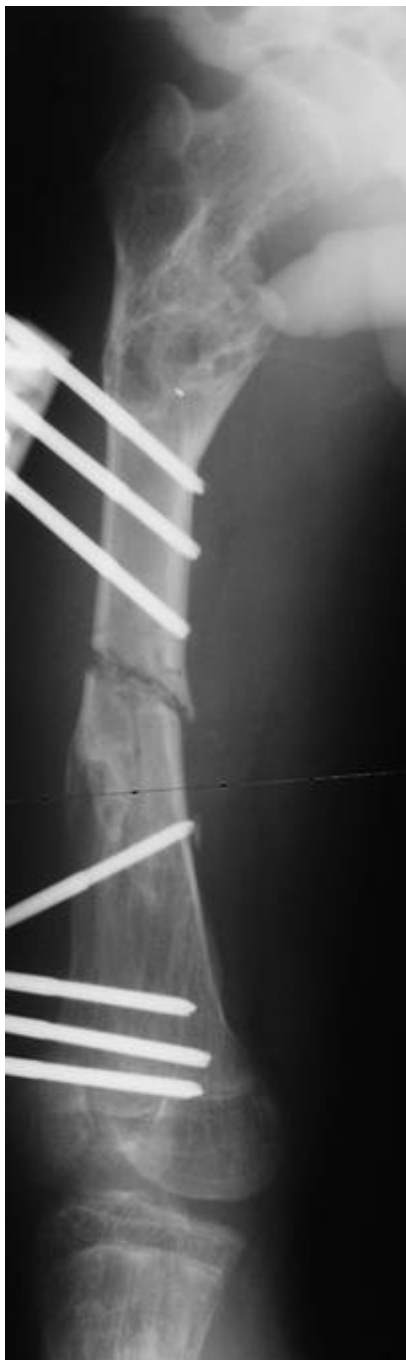

Fig.3h



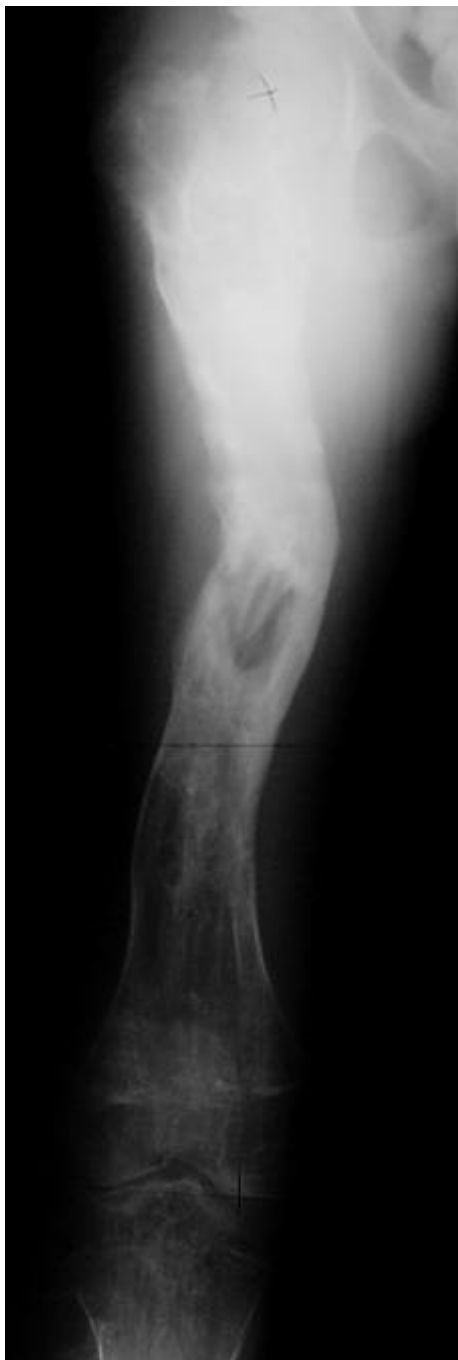

Fig.3i



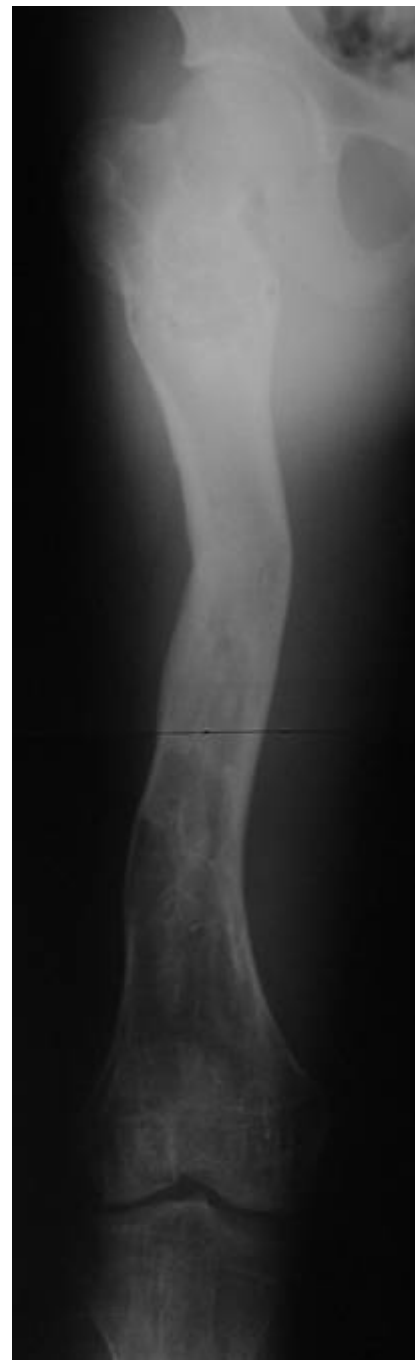

Fig.4a



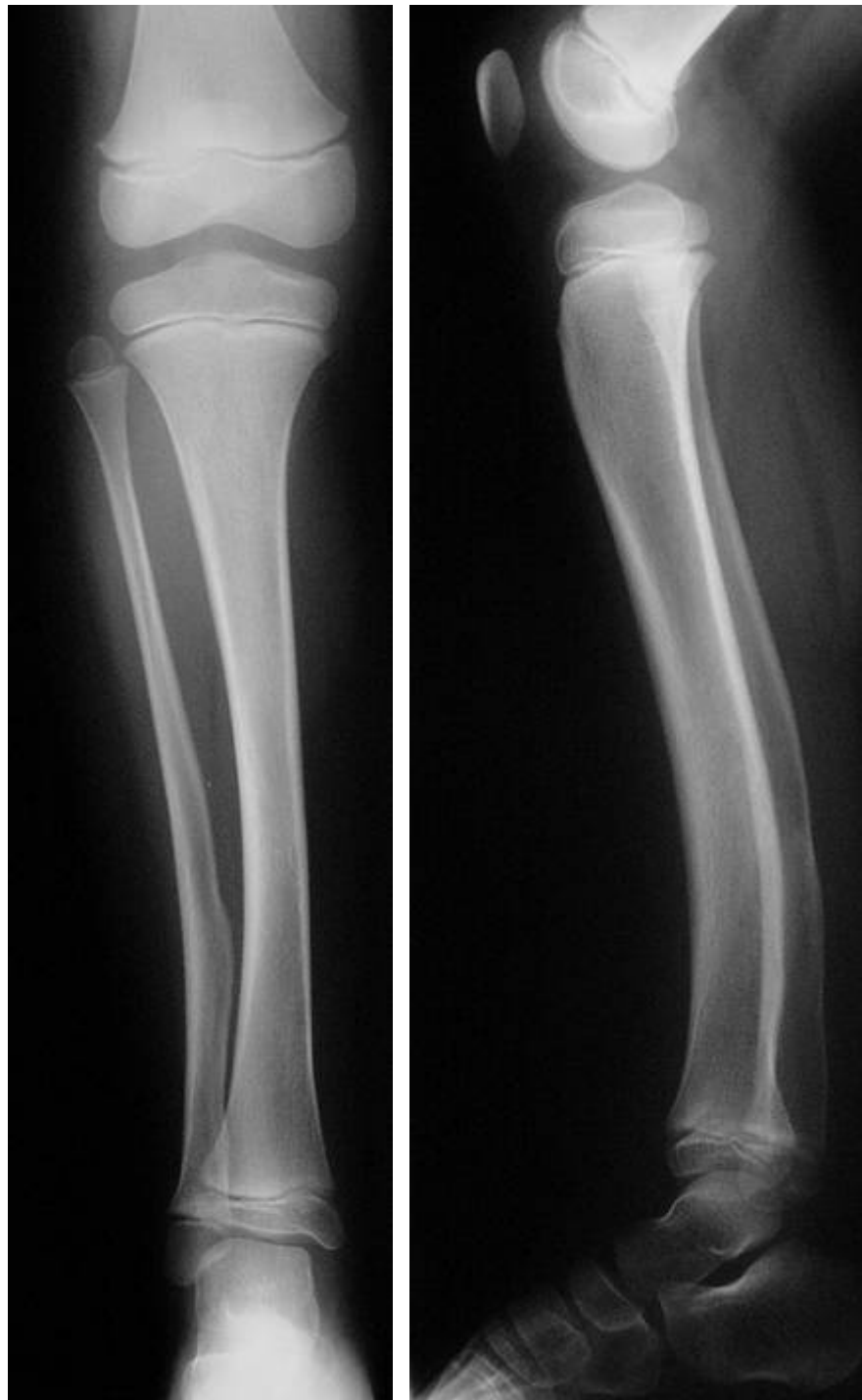

Fig.4b-1

Fig.4b-2

Fig.4b-3

Fig.4c



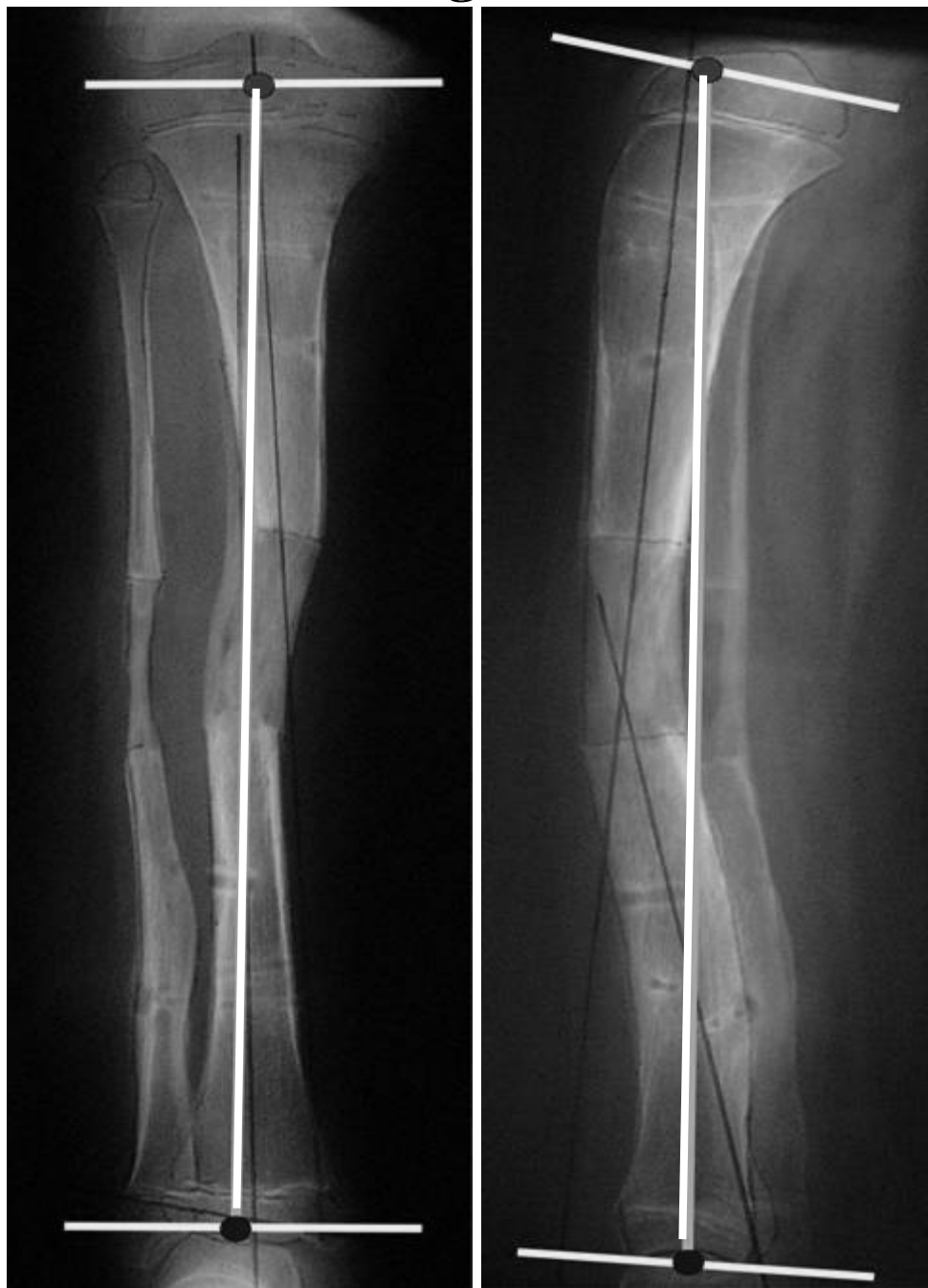

Fig.4d



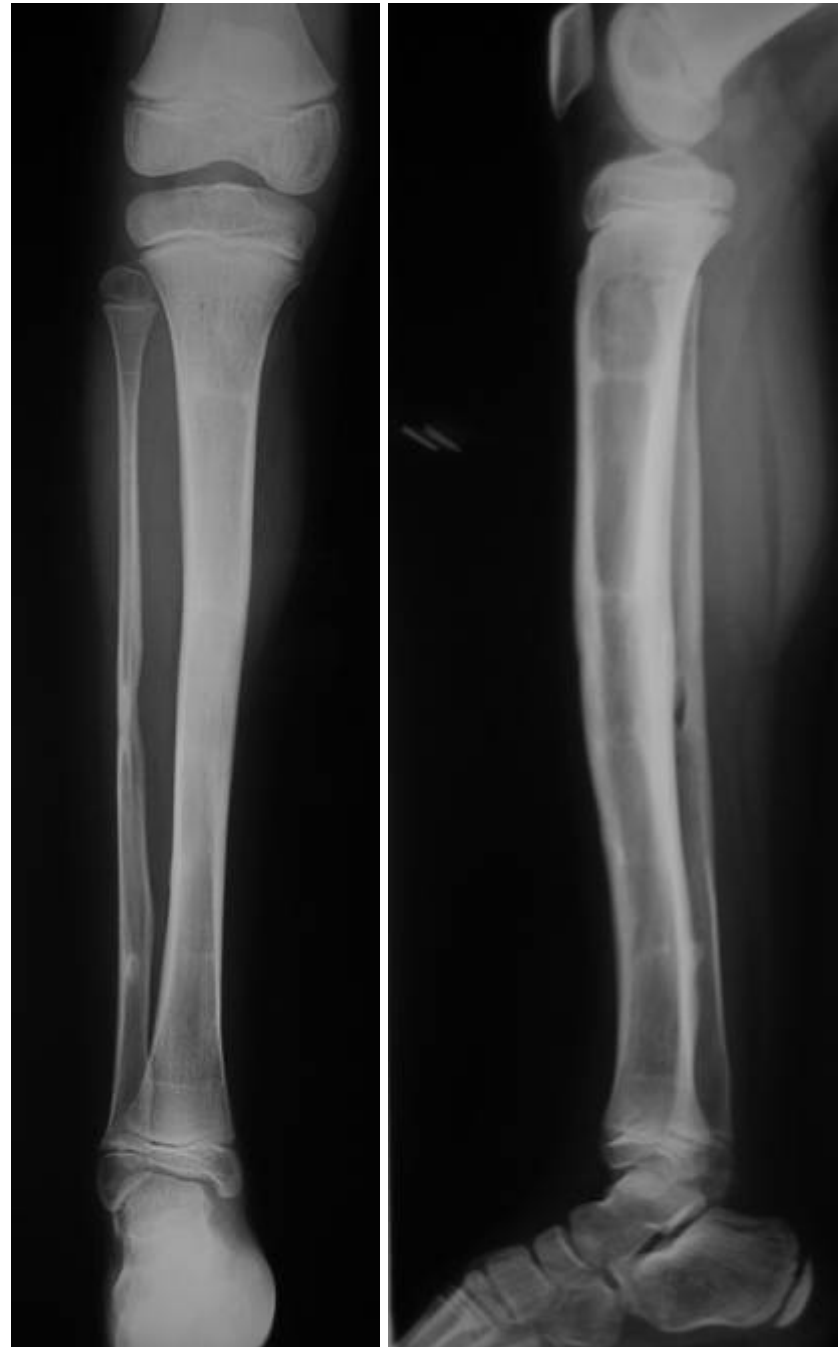

Table 1 : Results

Parameter	Acute	Gradual	p Value
Age (years)	12.8 ± 1.8	17.9 ± 2.0	0.721
Tibia	11	6	
Femur	4	13	
Lengthening (cm)	5.5 ± 0.6	5.0 ± 0.5	0.542
Correction angle (°)	17.9 ± 2.6	24.6 ± 2.8	0.104
DI (days/cm)	16.4 ± 1.9	10.7 ± 0.7	<u>0.004</u>
MI (days/cm)	40.5 ± 5.5	29.5 ± 3.3	0.081
EFI (days/cm)	58.6 ± 6.5	42.5 ± 3.6	<u>0.029</u>