

Hindawi Publishing Corporation
Gastroenterology Research and Practice
Volume 2011, Article ID 857508, 6 pages
doi:10.1155/2011/857508

Review Article

Eosinophilic Colitis: University of Minnesota Experience and Literature Review

Wolfgang B. Gaertner,¹ Jennifer E. MacDonald,² Mary R. Kwaan,¹ Christopher Shepela,³ Robert Madoff,¹ Jose Jessurun,⁴ and Genevieve B. Melton¹

¹Division of Colon and Rectal Surgery, Department of Surgery, University of Minnesota, 420 Delaware Street SE, Mayo Mail Code 450, Minneapolis, MN 55455, USA

²Medical School, University of Minnesota, 420 Delaware Street SE, Mayo Mail Code 450, Minneapolis, MN 55455, USA

³Division of Gastroenterology, Department of Medicine, University of Minnesota, 420 Delaware Street SE, Mayo Mail Code 450, Minneapolis, MN 55455, USA

⁴Department of Laboratory Medicine and Pathology, Department of Medicine, University of Minnesota, 420 Delaware Street SE, Mayo Mail Code 450, Minneapolis, MN 55455, USA

Correspondence should be addressed to Genevieve B. Melton, gmelton@umn.edu

Received 19 May 2011; Accepted 17 June 2011

Academic Editor: Hejin Hahn

Copyright © 2011 Wolfgang B. Gaertner et al. This is an open access article distributed under the Creative Commons Attribution License, which permits unrestricted use, distribution, and reproduction in any medium, provided the original work is properly cited.

Eosinophilic colitis is a rare form of primary eosinophilic gastrointestinal disease that is poorly understood. Neonates and young adults are more frequently affected. Clinical presentation is highly variable depending on the depth of inflammatory response (mucosal, transmural, or serosal). The pathophysiology of eosinophilic colitis is unclear but is suspected to be related to a hypersensitivity reaction given its correlation with other atopic disorders and clinical response to corticosteroid therapy. Diagnosis is that of exclusion and differential diagnoses are many because colonic tissue eosinophilia may occur with other colitides (parasitic, drug-induced, inflammatory bowel disease, and various connective tissue disorders). Similar to other eosinophilic gastrointestinal disorders, steroid-based therapy and diet modification achieve very good and durable responses. In this paper, we present our experience with this rare pathology. Five patients (3 pediatric and 2 adults) presented with diarrhea and hematochezia. Mean age at presentation was 26 years. Mean duration of symptoms before pathologic diagnosis was 8 months. Mean eosinophil count per patient was 31 per high-power field. The pediatric patients responded very well to dietary modifications, with no recurrences. The adult patients were treated with steroids and did not respond. Overall mean followup was 22 (range, 2–48) months.

1. Introduction

Primary eosinophilic gastrointestinal disease (EGID) is a rare chronic inflammatory bowel condition of unknown etiology that was originally described by Kaijser in 1937 [1]. EGID is a spectrum of gastrointestinal (GI) disorders characterized by inflammation rich in eosinophils without evidence of other known causes of eosinophilia (i.e., parasitic, infectious, drug reaction, or malignancy) [2]. The disease can affect any segment or combination of segments of the GI tract from the esophagus to the rectum, giving rise to various clinical presentations.

Eosinophilic colitis (EC) represents the least frequent manifestation of EGID whether or not it affects other segments of the GI tract [3]. Since secondary eosinophilic

inflammation may occur in numerous GI disorders such as IgE-mediated food allergy, gastroesophageal reflux disease, and inflammatory bowel disease, the true incidence and prevalence of primary EGID remains largely unknown. A recently established world-wide-web registry found that this disease mainly affects the pediatric population, although it has been reported in patients up to 68 years of age [3]. Most recently, eosinophilic esophagitis has been increasingly recognized as a distinct condition that affects about 1% of the population, both in pediatric and adult populations [4].

2. Patients and Methods

We searched the computerized database of the Department of Pathology at the University of Minnesota for all cases

TABLE 1: Case series of four patients with eosinophilic colitis.

Patient	Age gender	Symptoms	Relevant history	Colon involved	Location and mean eosinophil count per HPF	Treatment	Outcome
1	2 months-M	Hematochezia	Vesicoureteral reflux with hydronephrosis	Sigmoid	Lamina propria-23	Dietary modification	Resolution of symptoms. No recurrence
2	4 months-M	Hematochezia	GERD, C. diff colitis.	Ascending	Lamina propria-33	Dietary modification	Resolution of symptoms. No recurrence
3	3 years-M	Persistent diarrhea	Selective IgA deficiency	Ascending	Lamina propria and muscularis mucosae-38	Dietary modification	Resolution of symptoms. No recurrence
4	53 years-F	Persistent diarrhea	T-cell lymphoma (status after BMT), C. diff colitis	Ascending & rectum	Lamina propria and muscularis mucosae-29	Prednisone	Deceased after 2 months
5	73 years-F	Severe diarrhea	History of rheumatoid arthritis	Ascending and transverse colon	Lamina propria and muscularis mucosae-32	Budesonide	Incomplete response to initial treatment

HPF: high-power field, GERD: gastroesophageal reflux disease, C. diff: clostridium difficile, BMT: bone marrow transplant.

of EC occurring between 2003 and 2010. Search criteria specifically included the terms “eosinophilic colitis”, “colon eosinophilia”, and “primary eosinophilic gastrointestinal disease.” This study was approved by the Institutional Review Board of the University of Minnesota. A detailed review of each patient’s medical chart was undertaken, concentrating on demographics, presentation, diagnosis, therapy, and outcome. Diagnostic criteria included a colonic biopsy showing focal aggregates of eosinophils in the lamina propria, crypt epithelium, and muscularis mucosa of at least 20 eosinophils per high-power field. Patients with evidence of secondary systemic eosinophilia or tissue eosinophilia were excluded.

3. Case Series

A total of five patients (3 males, 3 pediatric, and 2 adults) with a mean age of 26 years (range, 2 months to 73 years) were diagnosed with symptomatic EC (Table 1). Five patients with secondary EC were excluded. The most common symptoms at presentation were diarrhea and hematochezia. The mean duration of symptoms before pathologic diagnosis was 8 (range, 1–14) months. One pediatric patient also had selective IgA deficiency, but a pertinent workup for celiac sprue was negative. The mean eosinophil count per patient was 31 per high-power field, and eosinophil infiltration occurred in the lamina propria in all patients, with three patients also having muscularis mucosae infiltration. The most frequently observed histologic alteration was neutrophilic cryptitis in three patients (2 pediatric and 1 adult). The most common site of colonic involvement was the ascending colon. Two patients also had gastric involvement, and one patient had

involvement of the rectum. The most common endoscopic findings included mucosal congestion and lymphonodular hyperplasia. Three of the five patients were treated with dietary modifications and had excellent responses with no recurrence. Of the two adult patients treated with oral steroid therapy, one had an incomplete response with only partial improvement of symptoms, and the other patient died after two months because of multiorgan failure. This last patient had full-thickness involvement of the colon as well as T-cell non-Hodgkin’s lymphoma involving mediastinal and cervical lymph nodes. Pathologic evaluation on this patient revealed negative mast cell immunoreactivity for CD25 and had no evidence that malignancy was the cause of systemic or tissue eosinophilia. The overall mean followup for the entire group was 22 (range, 2–48) months.

4. Etiology

The etiology of primary EGID remains largely unknown. Several studies have suggested a relationship with specific food allergies. Approximately, 75% of affected patients have a history of allergy or atopy [2]. Cow’s milk and soy proteins are the foods most frequently implicated in the infantile form of EC, although the condition has been described in infants exclusively breast fed or given protein hydrolyzed formulas [2]. Even less is known about the potential causes of the adult form of primary EC. A case report by Inamura et al. [5] demonstrated the accumulation of mast cells in the colon interstitium after immunohistochemical staining for mast cell tryptase, which may suggest a possible pathogenic role of IgE. Specific eosinophil chemoattractants, such as

interleukin-5 and eotaxins, may also have a pathogenic role in EC [6]. Hahn and Hornick [7] specifically evaluated mast cells in mucosal biopsies from patients with systemic mastocytosis and a group of patients with diverse inflammatory disorders. They found that systemic mastocytosis patients have significantly higher densities of mast cells in aggregates or sheets on GI mucosal biopsies and positive immunoreactivity for CD25. These diagnostic criteria can be helpful in excluding patients with secondary EC.

5. Clinical Presentation

EC appears to have a bimodal distribution that affects neonates and young adults with no gender preference [2]. In general, EC has three hallmarks including peripheral eosinophilia, segmental eosinophilic infiltration of the colon, and functional abnormalities.

Symptoms and signs of EC are usually nonspecific and, depending on the affected segment, include abdominal pain, nausea, vomiting, diarrhea, bleeding, obstruction, weight loss, and ascites. In 1970, Klein et al. [8] subdivided the disease based on the layer of intestinal wall most extensively infiltrated by eosinophils. This classification provides good correlation with the physical symptoms and the pathologic findings. Mucosa-predominant disease results in diarrhea, malabsorption and protein wasting [9]. Transmural disease has been associated with bowel wall thickening on imaging studies, obstruction, volvulus [9], intussusceptions [10, 11], and even perforation [12, 13]. Serosal involvement is often distinguished by the presence of eosinophilic ascites (Figure 1) [14].

6. Diagnosis

The diagnosis of EC is made from the presence of gastrointestinal symptoms, peripheral eosinophilia, endoscopic and histological findings, and eosinophilic ascites, with no well-defined causes of eosinophilia on further evaluation. Twenty to 90% of patients have an increase in the eosinophil count in peripheral blood. Because some patients will not have this finding, peripheral eosinophilia is not sufficient as an initial screening tool. Radiological findings also depend on the region and layer affected and may show strictures, thickening of the bowel wall and mucosal folds [15], a rigid ileocecal valve open to reflux, and ulcerative or polypoid lesions.

At colonoscopy, some patients have lymphonodular hyperplasia while others have endoscopic features of mild colitis including mucosal edema, patchy erythema, and loss of vascularity (Figure 2). Changes can occur throughout the colon but tend to be more prominent in the ascending colon and rectum. The only clear diagnostic criteria for any of the EGID entities pertain to eosinophilic esophagitis, which is defined by the presence of more than 15 eosinophils per high-power field in the esophageal squamous mucosa [16]. No such consensus exists for EC, although most authors have used a diagnostic threshold of 20 eosinophils per high-power field. Of note, normal values for tissue eosinophils vary widely between different segments of the colon, ranging from



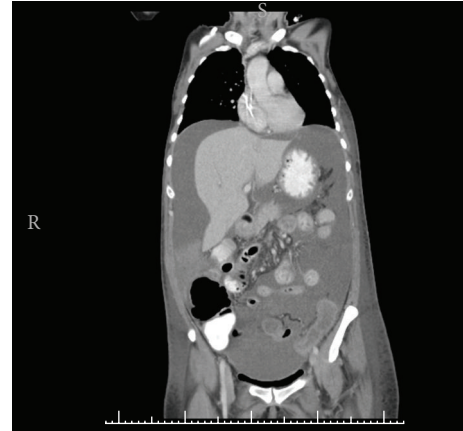

FIGURE 1: Computed tomography of the abdomen and pelvis showing colonic wall thickening and ascites in patient 4 with full-thickness eosinophilic colitis.

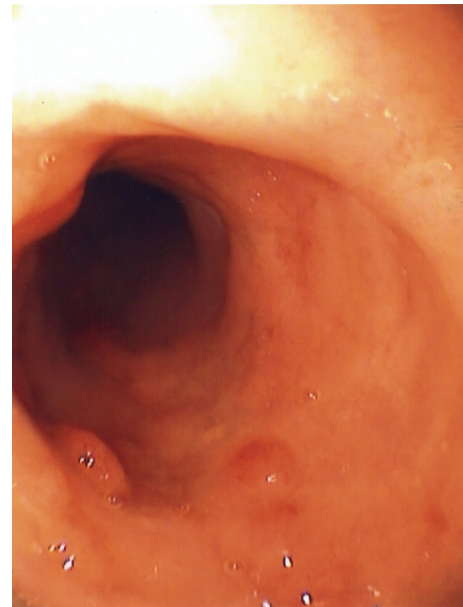

FIGURE 2: Colonoscopic view of a patient with eosinophilic colitis showing mild inflammatory changes, mucosal edema, patchy erythema, and loss of vascularity.

<10 eosinophils per high-power field in the rectum to >30 in the cecum [17], thus, location of colonic biopsy is critically important for proper interpretation of findings. Histological features include focal aggregates of eosinophils in the lamina propria, crypt epithelium and muscularis mucosa (Figure 3).

Tissue eosinophilia in the colon may result from a number of conditions (Table 2), and EC remains a diagnosis of exclusion. Colonoscopic biopsies obtained from patients with inflammatory bowel disease, particularly with Crohn's colitis, often show severe tissue eosinophilia [18]. Parasitic infection of the colon may lead to marked eosinophilic infiltration, and repeated stool or serological testing may be needed to confirm this specific etiology. Drug-induced

TABLE 2: Differential diagnoses of eosinophilic colitis.

Inflammatory bowel disease
Drug-induced colitis
Clozapine
Carbamazepine
Rifampicin
Gold
NSAID's
Tacrolimus
Parasitic colitis
<i>Enterobius vermicularis</i>
<i>Strongyloides stercoralis</i>
<i>Trichuris trichiura</i>
Hypereosinophilic syndrome
Systemic mastocytosis
Allogeneic bone marrow transplantation
Tolosa-Hunt syndrome

NSAID: nonsteroidal antiinflammatory drug.

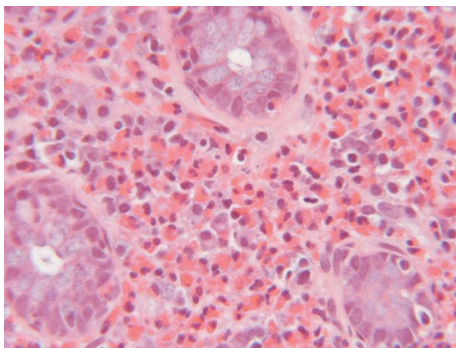

FIGURE 3: Microscopic view of the colon wall demonstrating tissue eosinophilia.

EC has also been described in response to several medications, including clozapine, carbamazepine, rifampicin, nonsteroidal antiinflammatory agents, tacrolimus, and gold [19–25]. Other conditions associated with EC include systemic mastocytosis, malignancy, autoimmune connective tissue disease including scleroderma, dermatomyositis and polymyositis, [9, 26, 27] allogeneic bone marrow transplantation [28], and the rare Tolosa-Hunt syndrome that features inflammatory ophthalmoparesis [29]. Idiopathic hypereosinophilic syndrome may also affect the colon, but this rare condition presents with sustained and marked peripheral eosinophilia with end-organ damage that extends beyond the gastrointestinal tract (e.g., heart and skin) [30].

7. Treatment

Currently, there is no level I evidence to guide treatment of EC. Therapies for EGID have been based mainly on case reports and small case series. The beneficial effect of withdrawing offending dietary triggers and prescribing elemental diets have been limited to cases with specific

food allergies, especially in treating neonatal disease [31]. In contrast, the response of adults to dietary modification is less clear, and those with more severe symptoms receive some sort of pharmacologic therapy.

Allergy testing can aid in the identification of specific antigens and the development of an elimination diet. However, allergy testing has low sensitivity and specificity with high false-positive rates and should be interpreted with caution. In a study of 35 patients with eosinophilic esophagitis who were placed on an empiric elimination diet for a 6-week trial, 74% showed improvement on esophageal biopsy [32].

Corticosteroids are the mainstay for initial management and have proven to be effective for symptom control in EC [2, 33, 34]. The majority of cases will respond within 2 weeks of treatment. Relapse is frequent and requires recurrent courses, which can lead to steroid dependence. Several studies have evaluated the efficacy of steroids in the various types of EGID and have shown significant improvement in symptom management. However, no histologic correlation has been demonstrated in EC. Also, the optimal duration of corticosteroid therapy has not yet been established. Often, a dosing strategy similar to that used in inflammatory bowel disease has been utilized. Budesonide, a synthetic oral corticosteroid, has shown to be effective in EC, particularly when the right colon and ileum are affected [35]. In a randomized, double-blind, placebo-controlled trial, Straumann et al. [36] showed that a 15-day regimen of oral budesonide was highly effective in inducing a histologic and clinical remission in adolescent and adult patients with active eosinophilic esophagitis. Oral viscous budesonide has also been found to be an effective treatment of eosinophilic esophagitis in children, improving symptoms and both endoscopic and histologic features [37]. Topical corticosteroid treatment (inhaled fluticasone) has been used in patients with eosinophilic esophagitis and has shown to be effective in symptom control but with frequent recurrences after treatment discontinuation [38, 39]. It must be emphasized that efforts to rule out parasitic or drug-induced EC are important since empiric treatment with corticosteroids may worsen the patient's condition.

Immunomodulating therapies may provide an alternative to corticosteroids for chronic maintenance therapy. These include mast cell inhibitors, antihistamines, leukotriene receptor antagonists, and newer biologic immunotherapies. Ketotifen, an H1 antihistamine, has been shown to decrease symptoms as well as tissue eosinophilia in EGID [40, 41]. The leukotriene inhibitor montelukast, an agent that blocks the action of eosinophil chemoattractant leukotriene D4, appears also to have efficacy [42, 43]. Mast cell stabilizers, such as cromolyn, are effective by inhibiting the release of mast cell mediators such as histamine, platelet activating factor, and leukotoxin [44]. More recently, the role of immunotherapy has also been studied, with favorable outcomes reported by using monoclonal antibodies targeting interleukin 5 (mepolizumab) and IgE (omalizumab) [45, 46].

Currently, the only level I evidence for EGID treatment is for eosinophilic duodenitis. In a double-blinded, randomized, and controlled study evaluating the efficacy of montelukast in 40 children and adolescents, Friesen

et al. [47] showed significant symptom improvement in the montelukast arm (62%) versus the placebo arm (32%) [48]. Of importance, most studies evaluating pharmacologic treatment of EC are largely observational, and medications were evaluated in combination with other treatment modalities such as dietary modifications.

Operative treatment is only indicated for the complications of EC. These include obstruction, volvulus, intussusception and perforation. Segmental anatomic colonic resection is recommended with no clear consensus or evidence to support primary anastomosis or diversion. One must consider the degree of peritoneal contamination and overall physiologic status of the patient, as with other indications for colonic surgery. Of importance, eosinophilic ascites in the presence of colitis may be misdiagnosed as a free perforation. Depending on the patient's overall status, a diagnostic paracentesis or diagnostic peritoneal lavage may be considered initially to confirm the diagnosis and potentially avoid major surgery in an immunocompromised patient.

8. Conclusions

EC is a rare manifestation of EGID without a primary etiology for tissue hypereosinophilia. The pathophysiology of this condition is not well understood, but a hypersensitivity mechanism is suspected given its increased association with other atopic conditions and clinical improvement with corticosteroids. In contrast to increased trends seen in esophageal disease, the prevalence of EC does not appear to be increasing. This may suggest a different pathophysiology for EC. Symptoms are non-specific and correlate with the degree of eosinophilic infiltration of the colonic wall. The definitive diagnosis of EC is made with endoscopic biopsy demonstrating colonic tissue hypereosinophilia and the absence of any primary disorders that may cause secondary eosinophilic infiltrates. No clear consensus exists with regards to the degree of tissue eosinophilia or the presence of distinct pathologic findings. While the pediatric form of EC often subsides without intervention or after the withdrawal of atopic stimuli, the adult form may relapse and require short-term or repeated courses of steroid therapy. EC is primarily a diagnosis of exclusion but needs to be included in the differential diagnosis of many GI conditions that present with non-specific symptoms and eosinophilia. Additional studies are needed to further delineate the pathophysiology of EGID and to determine optimal treatment regimens for EC.

Financial Disclosure

The authors have no financial disclosures to declare.

References

- [1] R. Kaijser, "Zur Kenntnis der allergischen affektionen des verdauungskanals vom standput des chirurgen aus," *Archiv für Klinische Chirurgie*, vol. 188, pp. 36–64, 1937.
- [2] M. E. Rothenberg, "Eosinophilic gastrointestinal disorders (EGID)," *Journal of Allergy and Clinical Immunology*, vol. 113, no. 1, pp. 11–29, 2004.
- [3] J. R. Guajardo, L. M. Plotnick, J. M. Fende, M. H. Collins, P. E. Putnam, and M. E. Rothenberg, "Eosinophil-associated gastrointestinal disorders: a world-wide-web based registry," *Journal of Pediatrics*, vol. 141, no. 4, pp. 576–581, 2002.
- [4] A. S. Arora and K. Yamazaki, "Eosinophilic esophagitis: asthma of the esophagus?" *Clinical Gastroenterology and Hepatology*, vol. 2, no. 7, pp. 523–530, 2004.
- [5] H. Inamura, Y. Kashiwase, J. Morioka, K. Suzuki, Y. Igarashi, and M. Kurosawa, "Accumulation of mast cells in the interstitium of eosinophilic colitis," *Allergologia et Immunopathologia*, vol. 34, no. 5, pp. 228–230, 2006.
- [6] E. S. N. Lamoué-Smith and G. T. Furuta, "Eosinophils in the gastrointestinal tract," *Current Gastroenterology Reports*, vol. 8, no. 5, pp. 390–395, 2006.
- [7] H. P. Hahn and J. L. Hornick, "Immunoreactivity for CD25 in gastrointestinal mucosal mast cells is specific for systemic mastocytosis," *American Journal of Surgical Pathology*, vol. 31, no. 11, pp. 1669–1676, 2007.
- [8] N. C. Klein, R. L. Hargrove, M. H. Sleisenger, and G. H. Jeffries, "Eosinophilic gastroenteritis," *Medicine*, vol. 49, no. 4, pp. 299–319, 1970.
- [9] R. E. Clouse, D. H. Alpers, D. M. Hockenberg, and K. DeSchryver-Kecsckemeti, "Pericrypt eosinophilic enterocolitis and chronic diarrhea," *Gastroenterology*, vol. 103, no. 1, pp. 168–176, 1992.
- [10] W. G. Shin, C. H. Park, Y. S. Lee et al., "Eosinophilic enteritis presenting as intussusception in adult," *Korean Journal of Internal Medicine*, vol. 22, no. 1, pp. 13–17, 2007.
- [11] J. C. Box, J. Tucker, A. L. Watne, and G. Lucas, "Eosinophilic colitis presenting as a left-sided colocolonic intussusception with secondary large bowel obstruction: an uncommon entity with a rare presentation," *American Surgeon*, vol. 63, no. 8, pp. 741–743, 1997.
- [12] G. Fraile, J. L. Rodriguez-Garcia, R. Beni-Perez, and C. Redondo, "Localized eosinophilic gastroenteritis with necrotizing granulomas presenting as acute abdomen," *Postgraduate Medical Journal*, vol. 70, no. 825, pp. 510–512, 1994.
- [13] O. Minciu, D. Wegmann, and J. O. Gebbers, "Eosinophilic colitis-an unusual cause of acute abdomen. Case report and literature review," *Schweizerische Medizinische Wochenschrift*, vol. 122, pp. 1402–1408, 1992.
- [14] L. P. Kravis, M. A. South, and M. L. Rosenlund, "Eosinophilic gastroenteritis in the pediatric patient," *Clinical Pediatrics*, vol. 21, no. 12, pp. 713–717, 1982.
- [15] C. M. Lee, C. S. Changchien, P. C. Chen et al., "Eosinophilic gastroenteritis: 10 years experience," *American Journal of Gastroenterology*, vol. 88, no. 1, pp. 70–74, 1993.
- [16] G. T. Furuta, C. A. Liacouras, M. H. Collins et al., "Eosinophilic esophagitis in children and adults: a systematic review and consensus recommendations for diagnosis and treatment," *Gastroenterology*, vol. 133, no. 4, pp. 1342–1363, 2007.
- [17] N. Gonsalves, "Food allergies and eosinophilic gastrointestinal illness," *Gastroenterology Clinics of North America*, vol. 36, no. 1, pp. 75–91, 2007.
- [18] C. A. Rubio, "A method for the detection of eosinophilic granulocytes in colonoscopic biopsies from IBD patients," *Pathology Research and Practice*, vol. 199, no. 3, pp. 145–150, 2003.

- [19] J. W. Friedberg, F. R. Frankenburg, J. Burk, and W. Johnson, "Clozapine-caused eosinophilic colitis," *Annals of Clinical Psychiatry*, vol. 7, no. 2, pp. 97–98, 1995.
- [20] V. J. Anttila and M. Valtonen, "Carbamazepine-induced eosinophilic colitis," *Epilepsia*, vol. 33, no. 1, pp. 119–121, 1992.
- [21] P. Lange, H. Oun, S. Fuller, and J. H. Turney, "Eosinophilic colitis due to rifampicin," *Lancet*, vol. 344, no. 8932, pp. 1296–1297, 1994.
- [22] A. J. Bridges, J. B. Marshall, and A. A. Diaz-Arias, "Acute eosinophilic colitis and hypersensitivity reaction associated with naproxen therapy," *American Journal of Medicine*, vol. 89, no. 4, pp. 526–527, 1990.
- [23] M. Jiménez-Sáenz, R. González-Cámpora, E. Linares-Santiago, and J. M. Herrerías-Gutiérrez, "Bleeding colonic ulcer and eosinophilic colitis: a rare complication of nonsteroidal anti-inflammatory drugs," *Journal of Clinical Gastroenterology*, vol. 40, no. 1, pp. 84–85, 2006.
- [24] S. A. Saeed, M. J. Integlia, R. G. Pleskow et al., "Tacrolimus-associated eosinophilic gastroenterocolitis in pediatric liver transplant recipients: role of potential food allergies in pathogenesis," *Pediatric Transplantation*, vol. 10, no. 6, pp. 730–735, 2006.
- [25] D. M. Martin, J. A. Goldman, J. Gilliam, and S. M. Nasrallah, "Gold-induced eosinophilic enterocolitis: response to oral cromolyn sodium," *Gastroenterology*, vol. 80, no. 6, pp. 1567–1570, 1981.
- [26] D. A. Barbie, A. A. Mangi, and G. Y. Lauwers, "Eosinophilic gastroenteritis associated with systemic lupus erythematosus," *Journal of Clinical Gastroenterology*, vol. 38, no. 10, pp. 883–886, 2004.
- [27] M. Ahmad, R. M. Soetikno, and A. Ahmed, "The differential diagnosis of eosinophilic esophagitis," *Journal of Clinical Gastroenterology*, vol. 30, no. 3, pp. 242–244, 2000.
- [28] T. Ashida, T. Shimada, K. Kawanishi, J. Miyatake, and A. Kanamaru, "Eosinophilic colitis in a patient with acute myeloid leukemia after allogeneic bone marrow transplantation," *International Journal of Hematology*, vol. 78, no. 1, pp. 76–78, 2003.
- [29] S. I. Kosugi, K. Date, M. Minagawa et al., "Eosinophilic colitis accompanied by Tolosa-Hunt syndrome: report of a case," *Journal of Gastroenterology*, vol. 38, no. 6, pp. 613–614, 2003.
- [30] F. E. Roufosse, M. Goldman, and E. Cogan, "Hyper-eosinophilic syndromes," *Orphanet Journal of Rare Diseases*, vol. 2, no. 1, article 37, 2007.
- [31] S. M. Hill and P. J. Milla, "Colitis caused by food allergy in infants," *Archives of Disease in Childhood*, vol. 65, no. 1, pp. 132–133, 1990.
- [32] A. F. Kagalwalla, T. A. Sentongo, S. Ritz et al., "Effect of six-food elimination diet on clinical and histologic outcomes in Eosinophilic esophagitis," *Clinical Gastroenterology and Hepatology*, vol. 4, no. 9, pp. 1097–1102, 2006.
- [33] M. J. Chen, C. H. Chu, S. C. Lin, S. C. Shih, and T. E. Wang, "Eosinophilic gastroenteritis: clinical experience with 15 patients," *World Journal of Gastroenterology*, vol. 9, no. 12, pp. 2813–2816, 2003.
- [34] S. Khan, "Eosinophilic gastroenteritis," *Best Practice & Research Clinical Gastroenterology*, vol. 33, no. 1, pp. 43–46, 2005.
- [35] A. C. Tan, J. W. Kruiemel, and T. H. J. Naber, "Eosinophilic gastroenteritis treated with non-enteric-coated budesonide tablets," *European Journal of Gastroenterology and Hepatology*, vol. 13, no. 4, pp. 425–427, 2001.
- [36] A. Straumann, S. Conus, L. Degen et al., "Budesonide is effective in adolescent and adult patients with active eosinophilic esophagitis," *Gastroenterology*, vol. 139, no. 5, pp. 1526–1537, 2010.
- [37] R. Dohil, R. Newbury, L. Fox, J. Bastian, and S. Aceves, "Oral viscous budesonide is effective in children with eosinophilic esophagitis in a randomized, placebo-controlled trial," *Gastroenterology*, vol. 139, no. 2, pp. 418–429, 2010.
- [38] A. S. Arora, J. Perrault, and T. C. Smyrk, "Topical corticosteroid treatment of dysphagia due to eosinophilic esophagitis in adults," *Mayo Clinic Proceedings*, vol. 78, no. 7, pp. 830–835, 2003.
- [39] E. F. Helou, J. Simonson, and A. S. Arora, "3-yr follow-up of topical corticosteroid treatment for eosinophilic esophagitis in adults," *American Journal of Gastroenterology*, vol. 103, pp. 2194–2199, 2008.
- [40] J. Suzuki, Y. Kawasaki, R. Nozawa et al., "Oral disodium cromoglycate and ketotifen for a patient with eosinophilic gastroenteritis, food allergy and protein-losing enteropathy," *Asian Pacific Journal of Allergy and Immunology*, vol. 21, no. 3, pp. 193–197, 2003.
- [41] I. Melamed, S. J. Feanny, P. M. Sherman, and C. M. Roifman, "Benefit of ketotifen in patients with eosinophilic gastroenteritis," *American Journal of Medicine*, vol. 90, no. 3, pp. 310–314, 1991.
- [42] M. R. Neustrom and C. Friesen, "Treatment of eosinophilic gastroenteritis with montelukast," *Journal of Allergy and Clinical Immunology*, vol. 104, no. 2, p. 506, 1999.
- [43] D. A. Schwartz, D. S. Pardi, and J. A. Murray, "Use of montelukast as steroid-sparing agent for recurrent eosinophilic gastroenteritis," *Digestive Diseases and Sciences*, vol. 46, no. 8, pp. 1787–1790, 2001.
- [44] A. Pérez-Millán, J. L. Martín-Lorente, A. López-Morante, L. Yuguero, and F. Sáez-Royuela, "Subserosal eosinophilic gastroenteritis treated efficaciously with sodium cromoglycate," *Digestive Diseases and Sciences*, vol. 42, no. 2, pp. 342–344, 1997.
- [45] M. L. Stein, M. H. Collins, J. M. Villanueva et al., "Anti-IL-5 (mepolizumab) therapy for eosinophilic esophagitis," *Journal of Allergy and Clinical Immunology*, vol. 118, no. 6, pp. 1312–1319, 2006.
- [46] S. Foroughi, B. Foster, N. Kim et al., "Anti-IgE treatment of eosinophil-associated gastrointestinal disorders," *Journal of Allergy and Clinical Immunology*, vol. 120, no. 3, pp. 594–601, 2007.
- [47] C. A. Friesen, G. L. Kearns, L. Andre, M. Neustrom, C. C. Roberts, and S. M. Abdel-Rahman, "Clinical efficacy and pharmacokinetics of montelukast in dyspeptic children with duodenal eosinophilia," *Journal of Pediatric Gastroenterology and Nutrition*, vol. 38, no. 3, pp. 343–351, 2004.
- [48] C. A. Friesen, G. L. Kearns, L. Andre, M. Neustrom, C. C. Roberts, and S. M. Abdel-Rahman, "Clinical efficacy and pharmacokinetics of montelukast in dyspeptic children with duodenal eosinophilia," *Journal of Pediatric Gastroenterology and Nutrition*, vol. 38, no. 3, pp. 343–351, 2004.



Hindawi
Submit your manuscripts at
<http://www.hindawi.com>

