

Int J Cardiovasc Imaging (2011) 27:883–892
DOI 10.1007/s10554-010-9734-9

ORIGINAL PAPER

The assessment of Shin's method for the prediction of creatinine kinase-MB elevation after percutaneous coronary intervention: an intravascular ultrasound study

Eun-Seok Shin · Hector M. Garcia-Garcia ·
Scot Garg · Jongha Park · Shin-Jae Kim ·
Patrick W. Serruys

Received: 1 October 2010 / Accepted: 12 October 2010 / Published online: 24 October 2010
© Springer Science+Business Media, B.V. 2010

Abstract Cardiac enzyme release is common after percutaneous coronary intervention (PCI). At present there is no established relationship between the quantity of necrotic core and dense calcium, as assessed by Shin's method using intravascular ultrasound virtual histology (VH-IVUS), and post-PCI creatinine kinase-MB (CK-MB) elevation. A total of 112 consecutive patients with unstable angina and a normal pre-PCI CK-MB level were imaged using VH-IVUS. Patients were divided into 2 groups according to the presence (CK-MB group, $n = 22$) or absence (non CK-MB group, $n = 90$) of a post-PCI CK-MB elevation >1.0 the upper limit of normal (3.6 ng/ml). Using Shin's method contours were drawn around the IVUS catheter (instead of the lumen), and the vessel. Mean area and volume of necrotic core and dense calcium were significantly greater in CK-MB group than in non CK-MB group (1.7 ± 0.9 mm² vs. 0.9 ± 0.6 mm², $P < 0.001$; 17.2 ± 8.8 mm³ vs. 8.8 ± 5.8 mm³, $P < 0.001$, and 0.9 ± 0.6 mm² vs. 0.4 ± 0.4 mm², $P = 0.001$; 9.1 ± 5.8 mm³ vs. 3.9 ± 3.7 mm³, $P < 0.001$,

respectively). Percent necrotic core and dense calcium area calculated by external elastic membrane (EEM) area were significantly greater in CK-MB group than in non CK-MB group (11.9 ± 5.1 vs. $6.6 \pm 4.0\%$, $P < 0.001$ and 6.5 ± 4.0 vs. $3.0 \pm 2.9\%$, $P < 0.001$, respectively). In the multivariate analysis, dense calcium volume and percent necrotic core to EEM at the most diseased segment were the only independent predictors of post-PCI CK-MB elevation (odds ratio: 1.22; 95% confidence interval: 1.09–1.37, $P < 0.001$ and odds ratio: 1.26; 95% confidence interval: 1.12–1.43, $P < 0.001$). Lesions with a greater amount of dense calcium volume and percent necrotic core to EEM, which can be easily identified and quantified on VH-IVUS analyzed using Shin's method, are responsible for post-PCI CK-MB elevation. With a rapid analyzing time, Shin's method may increase the identification of high risk lesions likely to induce a post-procedural myocardial injury in the catheterization laboratory facilitating on-line clinical decision making.

Keywords Intravascular ultrasound virtual histology · Percutaneous coronary intervention · CK-MB elevation

E.-S. Shin (✉) · J. Park · S.-J. Kim
Ulsan University Hospital, University of Ulsan College of
Medicine, 290-3 Jeonha-dong, Dong-gu, Ulsan 682-714,
South Korea
e-mail: ses@uuh.ulsan.kr

E.-S. Shin · H. M. Garcia-Garcia · S. Garg ·
P. W. Serruys
Thoraxcenter, Erasmus Medical Center, Rotterdam,
The Netherlands

Introduction

Myocardial necrosis as indicated by an elevation of creatinine kinase-myoglobin band (CK-MB) occurs

in 5–30% of patients following percutaneous coronary intervention (PCI), and is associated with increased mortality even following low rises in CK-MB [1–3]. CK-MB elevation after PCI has been seen linked with side-branch occlusion, thrombus formation, a large atherosclerotic plaque burden as assessed by intravascular ultrasound (IVUS) and an aggressive interventional procedure [4, 5]. A recent study has indicated that a significant relationship exists between plaque components, notably necrotic core, and cardiac enzyme elevation after PCI [6]. Although IVUS Virtual Histology (VH-IVUS) has demonstrated its utility in quantifying coronary plaque components with a high predictive accuracy both in vitro and in vivo [7, 8], it is used infrequently in the catheterization laboratory for the purpose of clinical decision making, which is partly because it is not easy to immediately draw the contours required for analysis. Shin's method for the analysis of VH-IVUS images is described elsewhere; in brief, the method entails drawing the contour of the IVUS catheter instead of the lumen contour, and it is therefore suitable for the measurement of necrotic core and dense calcium. Shin's method is well correlated with the conventional methods employed to measure necrotic core and calcium, and beneficially has a significantly shorter analysis time [9]. The purpose of the present study was to investigate the relationship of pre-PCI necrotic core and calcium content, as determined using VH-IVUS and Shin's method, to CK-MB elevation after PCI.

Methods

Study population

This study was conducted in a single Korean center, and enrolled 112 consecutive patients with unstable angina, who had a normal CK-MB level on admission, underwent pre-PCI VH-IVUS and had successful elective coronary artery stenting to a single, native, *de novo* coronary lesion. All patients had unstable angina, defined as new-onset severe angina, accelerated angina, or angina at rest without ST segment elevation in the ECG. Successful coronary artery stenting was defined as a final residual diameter stenosis <30% on visual assessment and normal distal coronary flow at the end of the

procedure. Patients with an elevated baseline pre-PCI CK-MB, a side branch occlusion originating from a stented segment after PCI, or intracoronary thrombus in the target vessel on angiography or IVUS before and after PCI, were excluded. Other exclusions included patients presenting with acute myocardial infarction, patients who had left main disease, chronic total occlusions, patients with impaired left ventricular function on echocardiography, and those who required multi-vessel PCI and/or use of an atherectomy device. All patients received aspirin (100–200 mg) and clopidogrel (300 mg) for at least 24 h before PCI. All patients provided written informed consent and the study was approved by the hospital's institutional review board.

CK-MB analysis

Venous blood samples were obtained from all patients at admission, 1 h before PCI, and at eight hourly intervals for 24 h post PCI. The upper normal cutoff value for CK-MB according to the assay used in all patients was 3.6 ng/ml. After PCI, patients were divided into 2 groups: post-PCI CKMB >1 the upper limit of normal (CK-MB group) versus post-PCI CKMB ≤1 the upper limit of normal (non CK-MB group).

Angiographic analysis

All studies were reviewed by an experienced angiographer who was blinded as to whether there was a CK-MB elevation. Morphologic characteristics of individual lesions were recorded, and the American College of Cardiology/American Heart Association (ACC/AHA) grading system was used to classify lesions into types A, B, and C. Lesion length was determined by callipers. Flow in the epicardial coronary arteries was assessed using Thrombolysis in Myocardial Infarction (TIMI) flow grade and the corrected TIMI frame count [10, 11]. Side branch occlusion was assessed thoroughly using side-by-side analysis of cine loops before PCI, and of the final result. Any angiographically visible side branch likely to be directed toward the left ventricular myocardium was considered; only atrial and right ventricular arteries were excluded. Side branch impairment was defined as any non-transient impairment in flow, either TIMI 1 or TIMI 0 [12].

VH-IVUS examination and analysis

All pre-PCI VH-IVUS examinations were performed after intracoronary administration of 200 µg intracoronary nitroglycerin using a motorized transducer pullback system (0.5 mm/s). The 2.9-F IVUS imaging catheter (Eagle Eye, Volcano Corp., Rancho Cordova, California) incorporated a 20-MHz phased-array transducer. Off-line analyses were performed using VH program software (Volcano Therapeutics, Rancho Cordova, California) by an investigator who was blinded to the patient's clinical characteristics. The VH-IVUS analysis classified and color-coded tissue into 2 components: white (dense calcium), and red (necrotic core) [8]. The region of interest comprised of the most diseased 10-mm segment within the culprit lesion that contained the largest plaque burden. The culprit lesion was defined as the coronary lesion thought responsible for the patient's symptoms and was treated with PCI. The external elastic membrane (EEM) was measured, and percent necrotic core and dense calcium areas or volumes to EEM volume were calculated as necrotic core or dense calcium areas or volumes divided by EEM volume. The VH-IVUS analysis was reported as

absolute differences and as a percent necrotic core and dense calcium to EEM.

Shin's method for analysis of necrotic core and dense calcium

Shin's method also used the offline software pcVH 2.2. Instead of measuring the lumen as described above for the conventional method, in Shin's method the lumen contour is drawn around the IVUS catheter, that is, without following the leading edge of the interface lumen intima [9]. When there is a "flare" (ring-down artifact) around the IVUS catheter, this catheter contour must be drawn away from this flare (Fig. 1). The catheter contour was manually detected.

Statistical analysis

All analyses were performed using SPSS (version 17.0; SPSS Inc, Chicago, Illinois). Discrete variables were presented as percentages and relative frequencies; comparisons were conducted by chi-square statistics or Fisher exact test. Continuous variables were presented as the mean \pm 1 SD; comparisons were conducted by Student *t* test or nonparametric

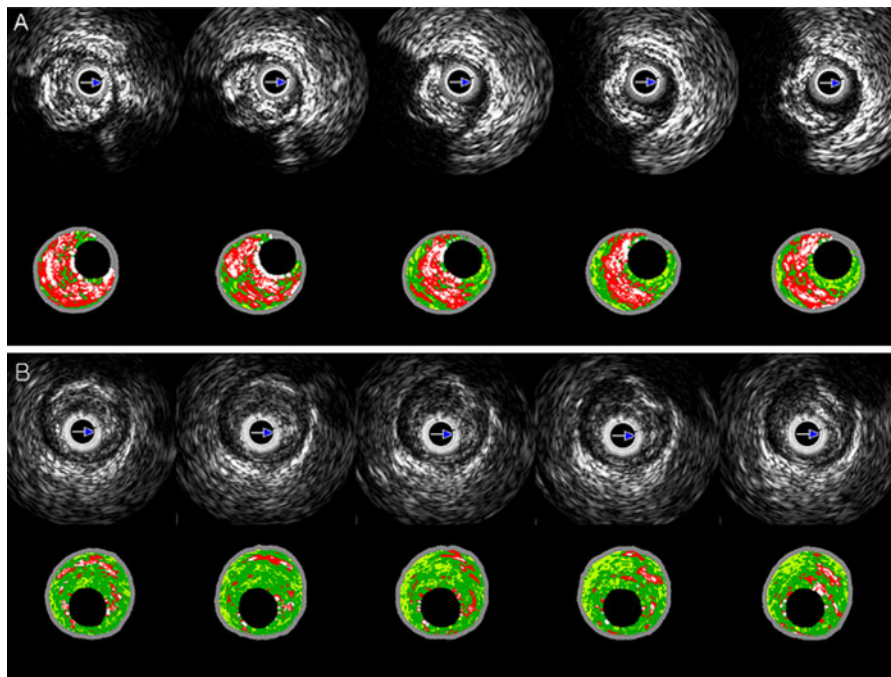

Fig. 1 Comparison of intravascular ultrasound virtual histology images before coronary stenting in patients with CK-MB elevation (A) and non CK-MB elevation (B)

Wilcoxon test for normally and non-normally distributed data, respectively. A Spearman correlation coefficient was used if the normality assumption was not satisfied. Logistic regression analysis was used to assess demographic, angiographic, procedural and ultrasonographic characteristics associated with CK-MB elevation. Variables with a significance level <0.2 in the univariate analysis were considered to be candidate variables for inclusion in the multivariable analysis and a step-down logistic regression was performed. Only variables with a significance level of <0.05 were retained in the final models. Odds ratio and the associated 95% CIs were reported for both the univariable and multivariable logistic regression analyses. Statistical significance was accepted as p less than 0.05.

Results

Table 1 shows the baseline characteristics of the patients. Mean age of study subjects was 62 years;

CK-MB group was older than non CK-MB group. Overall, 66 (59%) were male subjects. There were no differences in levels of lipid or high sensitivity C-reactive protein (hsCRP) between both groups. All patients had taken aspirin and clopidogrel before PCI, whilst Glycoprotein IIb/IIIa inhibitors were not used. The peak CK-MB level was 16.7 ± 11.7 ng/ml in CK-MB group and 1.9 ± 1.1 mg/ml in non CK-MB group.

Angiographic findings and procedural results

Table 2 shows the angiographic findings and procedural results. The studied vessel was the left anterior descending artery in 66 patients (58.9%), the left circumflex artery in 14 (12.5%) and the right coronary artery in 32 (28.6%). There were more patients with ACC/AHA Type B2 and C lesions in CK-MB group compared with non CK-MB group (86.4 vs. 64.4%, $P = 0.07$). All lesions were treated with stent implantation: 75 lesions with sirolimus-eluting stents, 2 lesion with paclitaxel-eluting stent,

Table 1 Baseline characteristics

	CK-MB ($n = 22$)	Non CK-MB ($n = 90$)	P
Age, years	65.5 ± 8.3	61.4 ± 8.3	0.06
Male	11 (50)	55 (61.1)	0.35
History			
Previous MI	2 (9.1)	4 (4.4)	0.34
Previous PCI	3 (13.6)	17 (18.9)	0.76
Previous CABG	2 (9.1)	1 (1.1)	0.1
Risk factors			
Hypertension	16 (72.7)	46 (51.1)	0.09
Hypercholesterolemia	14 (63.6)	48 (53.3)	0.48
Diabetes mellitus	5 (22.7)	29 (32.2)	0.45
Current smoking	1 (4.5)	23 (25.6)	0.04
Previous statin use	6 (27.3)	19 (21.1)	0.57
Before PCI aspirin use	22 (100)	90 (100)	>0.99
Before PCI clopidogrel use	22 (100)	90 (100)	>0.99
Glycoprotein IIb/IIIa inhibitor use	0	0	
Ejection fraction, %	63.5 ± 5.3	63.4 ± 7.1	0.92
Total cholesterol, mg/dl	192.9 ± 39.3	189.0 ± 43.3	0.70
Triglyceride, mg/dl	132.9 ± 55.1	151.5 ± 82.5	0.32
HDL cholesterol, mg/dl	40.6 ± 6.1	42.1 ± 13.9	0.63
LDL cholesterol, mg/dl	116.6 ± 33.4	106.3 ± 36.7	0.63
Serum creatinine, mg/dl	1.04 ± 0.12	1.11 ± 0.55	0.53
hsCRP, mg/L	2.0 ± 3.1	1.8 ± 3.6	0.83
Peak CKMB, ng/ml	16.7 ± 11.7	1.9 ± 1.1	<0.001

Values are presented as number (%) or mean \pm SD. *MI* myocardial infarction, *PCI* percutaneous coronary intervention, *CABG* coronary artery bypass grafting, *HDL* high-density lipoprotein, *LDL* low-density lipoprotein, *hsCRP* high sensitivity C-reactive protein

Table 2 Angiographic findings and procedural results

	CK-MB (<i>n</i> = 22)	Non CK-MB (<i>n</i> = 90)	<i>P</i>
Study vessel			
LAD	11 (50)	55 (61.1)	0.35
LCX	5 (22.7)	9 (10)	0.15
RCA	6 (27.3)	26 (28.9)	>0.99
Lesion type, B2 and C	19 (86.4)	58 (64.4)	0.07
Side branch	14 (63.6)	54 (60.0)	0.81
Lesion length, mm	26.5 ± 19.9	24.2 ± 17.5	0.59
Degree of stenosis	63.1 ± 19.9	59.8 ± 17.9	0.46
Stent type			0.65
Sirolimus-eluting stent	13 (59.1)	62 (68.9)	
Paclitaxel-eluting stent	0	2 (2.2)	
Everolimus-eluting stent	5 (22.7)	13 (14.4)	
Bare-metal stent	4 (18.2)	13 (14.4)	
Number of stents	1.6 ± 0.6	1.3 ± 0.6	0.11
Stent diameter, mm	3.3 ± 0.3	3.4 ± 0.3	0.23
Stent length, mm	32.8 ± 16.3	30.9 ± 18.8	0.62
Stent-balloon maximum pressure, atm	14.1 ± 3.1	15.1 ± 3.4	0.19
Post-stent balloon use	19 (86.4)	72 (80)	0.76
Post-stent balloon size, mm	3.6 ± 0.4	3.9 ± 0.5	0.46
Post-stent balloon maximum pressure, atm	17.2 ± 1.9	16.9 ± 3.0	0.64
Post-PCI TIMI flow grade 0/1	0	0	
Post-PCI corrected TIMI frame count	16.0 ± 7.3	12.6 ± 5.1	0.07

Values are presented as number (%) or mean ± SD. LAD left anterior descending artery, LCX left circumflex artery, RCA right coronary artery

18 lesions with everolimus-eluting stents and 17 lesions with bare-metal stents. There was no significant difference between groups in the frequency of side branches, the lesion length and degree of stenosis. The size of balloon used for post-stenting dilatation, and the maximum pressure used was similar for both groups. No patients had a post-PCI TIMI flow grade 0/1, and post-PCI corrected TIMI frame count was not significantly different between groups (16.0 ± 7.3 vs. 12.6 ± 5.1 , $P = 0.07$).

IVUS results

Table 3 shows the geometrical and compositional findings. Patients in both groups had a comparable plaque burden ($67.1 \pm 7.8\%$ in CK-MB group and $66.2 \pm 8.3\%$ in non CK-MB group, $P = 0.63$), mean EEM area and remodeling index. The mean necrotic core and dense calcium area were significantly greater in CK-MB group (Fig. 2). In addition, the necrotic core and dense calcium volumes were significantly greater in the CK-MB group than in the non CK-MB group. Percent necrotic core area and

Table 3 Geometrical and compositional characteristics

	CK-MB (<i>n</i> = 22)	Non CK-MB (<i>n</i> = 90)	<i>P</i>
Remodelling index	1.1 ± 0.3	1.0 ± 0.2	0.16
Volumetric analysis, mm ³			
EEM	143.2 ± 37.5	137.2 ± 33.1	0.46
Dense calcium	9.1 ± 5.8	3.9 ± 3.7	<0.001
Necrotic core	17.2 ± 8.8	8.8 ± 5.8	<0.001
Mean area, mm ²			
EEM	14.1 ± 3.7	13.6 ± 3.2	0.48
Dense calcium	0.9 ± 0.6	0.4 ± 0.4	0.001
Necrotic core	1.7 ± 0.9	0.9 ± 0.6	<0.001
Percent area to EEM, %			
Dense calcium	6.5 ± 4.0	3.0 ± 2.9	<0.001
Necrotic core	11.9 ± 5.1	6.6 ± 4.0	<0.001

Values are presented mean ± SD. EEM external elastic membrane

volume, and percent dense calcium area and volume to EEM were also significantly greater in the CK-MB group compared to the non CK-MB group. A representative case of VH-IVUS is shown in Fig. 1.

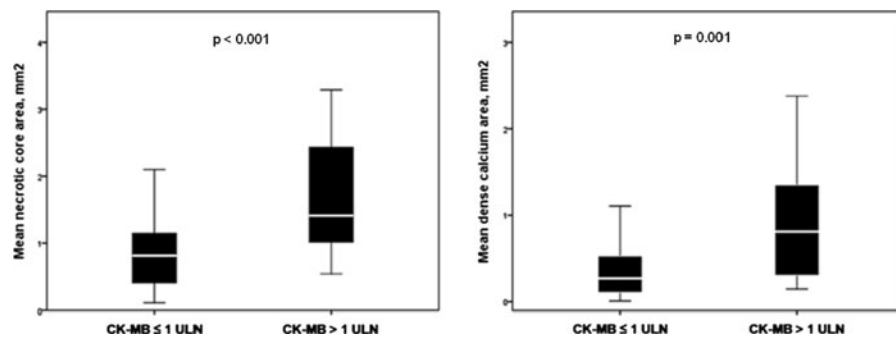

Fig. 2 Comparisons of mean necrotic core and dense calcium areas before coronary stenting with CK-MB elevation and non CK-MB elevation

Correlations to peak CK-MB level

The peak CK-MB level correlated with: (1) necrotic core volume ($r = 0.438$, $P < 0.001$) and mean necrotic core area ($r = 0.428$, $P < 0.001$); (2) dense calcium volume ($r = 0.414$, $P < 0.001$) and mean dense calcium area ($r = 0.428$, $P < 0.001$); (3) percent necrotic core area to EEM ($r = 0.384$, $P < 0.001$); (4) percent dense calcium area to EEM ($r = 0.358$, $P < 0.001$) at the most diseased segment (Fig. 3).

Independent predictors of post-PCI CK-MB elevation

Demographic, angiographic, procedural and ultrasonographic variables as they relate to CK-MB elevation are shown in Table 4. Those variables that were independently predictive of CK-MB elevation are shown in Table 5. Dense calcium volume and percent necrotic core to EEM were the only independent predictors of post-PCI CK-MB elevation (odds ratio: 1.22; 95% confidence interval: 1.09–1.37, $P = 0.001$ and odd ratio: 1.26; 95% confidence interval: 1.12–1.43, $P < 0.001$). The area under the receiver-operator characteristic curve for percent necrotic core area to EEM at the most diseased segment predicting post-PCI CK-MB elevation >1 the upper limit of normal was 0.791 (Fig. 4).

Discussion

The present study is the first report to demonstrate that necrotic core and dense calcium measured by Shin's method using pre-PCI VH-IVUS is associated

with post-PCI CK-MB elevation. CK-MB elevation post PCI has been validated as a marker of short- and long-term prognosis [2, 13–15]. The most common definition of peri-procedural MI is a CK-MB elevation ≥ 3 times the upper limit of normal, however, this is only an arbitrary cutoff [3]. A recent study showed that the lack of substantial agreement between cardiac enzymes and late gadolinium enhancement by cardiac MRI for the diagnosis of small-sized periprocedural myocardial damage after PCI [16]. However, contrast enhanced MRI has demonstrated that even low levels of CK-MB elevation can correspond to discrete areas of micro-infarction [17]. Alternatively, even small, asymptomatic elevations of CK-MB have been clearly associated with a poorer long-term outcome [1, 18, 19]. The aim of the current study was to demonstrate the association between CK-MB elevation and plaque composition, and therefore those patients with other factors known to increase CK-MB levels such as side-branch occlusion, intracoronary thrombus and no-reflow after stent implantation were excluded. Recently, several studies have shown the relationship between VH-IVUS findings and post-PCI distal embolization. Kawaguchi et al. studied high-risk plaque and distal embolization after stent deployment in patients with acute ST-segment elevation myocardial infarction with VH-IVUS. Results showed that the volume of necrotic core clearly predicted ST-segment re-elevation, which was used as a surrogate to evaluate distal embolization in this study after stent deployment [20]. Kawamoto et al. studied the relationship between coronary plaque components and the small embolic particles produced during stenting, and also examined the influence of this on the coronary microcirculation using VH-IVUS. They

Fig. 3 Correlations of CK-MB level and **A** necrotic core volume, **B** dense calcium volume, **C** mean necrotic core area, **D** mean dense calcium area, **E** percent necrotic core area to EEM, **F** percent dense calcium area to EEM (*EEM* external elastic membrane)



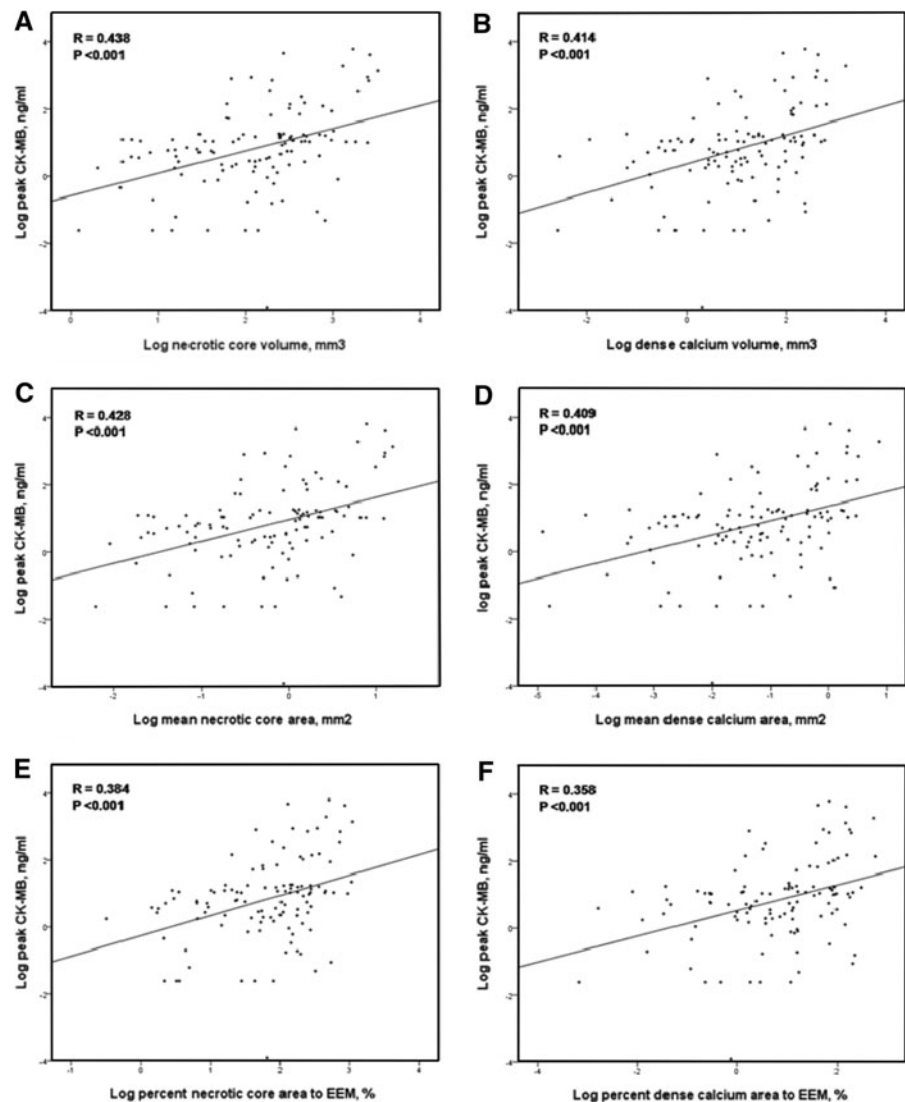

showed that the necrotic core component was related to liberation of small embolic particles during coronary stenting, which resulted in the poorer recovery of coronary flow reserve velocity [21]. Although VH-IVUS may play an important role in detecting which lesions are at high risk for myocardial necrosis after PCI, it is not used routinely in the catheterization laboratory for clinical decision making, which is partly because it is not easy to immediately draw the contours. In particular, lumen contour detection takes a long time and it is especially challenging in patients with high risk lesions (i.e., acute coronary syndrome) because there is no clear separation between luminal thrombi and intima [9]. Shin's

method is well correlated with conventional methods for the measurement of necrotic core and calcium content, whilst also being significantly quicker to perform [9]. In the present study, post-PCI CK-MB elevation occurred in lesions with a large dense calcium volume and percent necrotic core area to EEM at the most diseased 10 mm segment of the lesion. The CK-MB elevation correlated with necrotic core volume and area, dense calcium volume and area, percent necrotic core area and percent dense calcium area to EEM at the most diseased segment. In the multivariate analysis, dense calcium volume and percent necrotic core area to EEM at the most diseased segment were the only independent

Table 4 Univariate analysis of CK-MB elevation (CK-MB > 3.6 ng/ml)

	OR	95% CI	P
Demographic			
Age	1.05	0.10–1.10	0.08
Male	0.64	0.25–1.62	0.34
Previous MI	2.15	0.37–12.57	0.40
Previous PCI	0.68	0.18–2.56	0.57
Previous CABG	8.90	0.77–103.03	0.08
Hypertension	2.55	0.92–7.11	0.07
Hypercholesterolemia	1.50	0.57–3.92	0.41
Diabetes mellitus	0.62	0.21–1.84	0.39
Current smoking	0.14	0.02–1.09	0.06
Angiographic			
Lesion type, B2 and C	3.49	0.96–12.72	0.06
Side branch	1.17	0.44–3.06	0.75
Lesion length	1.01	0.98–1.03	0.59
Degree of stenosis	1.01	0.98–1.04	0.46
Procedural			
Number of stents	1.79	0.86–3.71	0.12
Stent-balloon maximum pressure	0.91	0.80–1.05	0.20
Post-stent balloon use	1.58	0.42–5.94	0.50
Post-stent balloon maximum pressure	1.04	0.86–1.25	0.71
Intravascular ultrasound			
Remodelling index	5.26	0.52–53.17	0.16
EEM volume	1.01	0.99–1.02	0.45
Dense calcium volume	1.26	1.12–1.40	<0.001
Necrotic core volume	1.16	1.08–1.25	<0.001
Mean EEM area	1.05	0.91–1.21	0.47
Mean dense calcium area	10.22	3.29–31.74	<0.001
Mean necrotic core area	4.65	2.23–9.67	<0.001
Percent dense calcium to EEM	1.32	1.14–1.54	<0.001
Percent necrotic core to EEM	1.29	1.14–1.45	<0.001

EEM external elastic membrane

Table 5 Multivariable predictors of CK-MB elevation (CK-MB > 3.6 ng/ml)

	OR	95% CI	P
Dense calcium volume	1.22	1.09–1.37	0.001
Percent necrotic core to EEM	1.26	1.12–1.43	<0.001

EEM external elastic membrane

predictors of post-PCI CK-MB elevation (odds ratio: 1.22; 95% confidence interval: 1.09–1.37, $P = 0.001$ and odd ratio: 1.26; 95% confidence interval: 1.12–1.43, $P < 0.001$). Thus, Shin's method may be

a useful modality for detecting lesions at risk for myocardial necrosis during PCI.

Clinical implications

Post-PCI myonecrosis has been shown to be significantly reduced following the administration before PCI of pharmacological treatments such as glycoprotein IIb/IIIa inhibitors [22–24] and statin therapy [25], or the use of distal emboli protection devices [26]. However, the precise indications for using these interventions have not been clearly established.

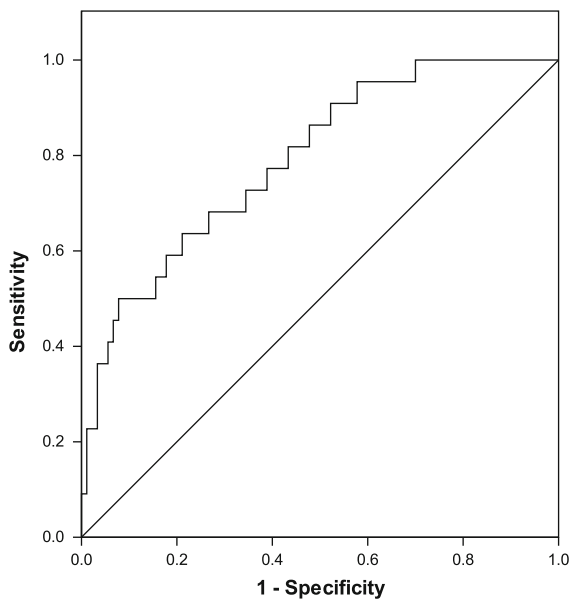

Fig. 4 Receiver-operator characteristic curve for percent necrotic core area to EEM predicting CK-MB level; the area under the receiver-operator characteristic curve for percent necrotic core area to EEM at the most diseased segment predicting post-PCI CK-MB elevation > 1 the upper limit of normal was 0.791 (*EEM* external elastic membrane)

Measurement of necrotic core by Shin's method may increase the identification of those lesions likely to induce a post-procedural myocardial injury, and therefore indicate which lesions would benefit most from these interventions for myocardial protection.

Limitations

First, this study is based on a relatively small sample size and arbitrary definition of post-PCI myocardial injury. Second, diffuse atherosclerotic disease in the target lesion are important factor affecting post-procedural CK-MB elevation [5]. We did not evaluate total plaque volume in the target lesion and its relationship with post-PCI CK-MB elevation. Third, this was a retrospective single-center study. The results of this study need to be verified by multi-center, prospective studies. Lastly, Shin's method does not offer information about the location of the necrotic core and dense calcium in relation to the lumen.

Conclusions

Lesions with a higher content of dense calcium and percent necrotic core to EEM, which can be easily identified and quantified on VH-IVUS analyzed using Shin's method, are responsible for post-PCI CK-MB elevation. With a shorter analysis time, Shin's method may increase the identification of high risk lesions likely to induce a post-procedural myocardial injury in the catheterization laboratory facilitating a real-time clinical decision.

Conflict of interest We declare that there is no conflict of interest for any author.

References

1. Topol EJ, Ferguson JJ, Weisman HF et al (1997) Long-term protection from myocardial ischemic events in a randomized trial of brief integrin β_3 blockade with percutaneous coronary intervention. *JAMA* 278:479–484
2. Tardiff BE, Califf RM, Tchong JE et al (1999) Clinical outcomes after detection of elevated cardiac enzymes in patients undergoing percutaneous intervention. *J Am Coll Cardiol* 33:88–96
3. Califf RM, Abdelmeguid AE, Kuntz RE et al (1998) Myonecrosis after revascularization procedures. *J Am Coll Cardiol* 31:241–251
4. Ricciardi MJ, Davidson CJ, Gubernikoff G et al (2003) Troponin I elevation and cardiac events after percutaneous coronary intervention. *Am Heart J* 145:522–528
5. Mehran R, Dangas G, Mintz GS et al (2000) Atherosclerotic plaque burden and CK-MB enzyme elevation after coronary interventions: intravascular ultrasound study of 2256 patients. *Circulation* 101:604–610
6. Hong YJ, Mintz GS, Kim SW et al (2009) Impact of plaque composition on cardiac troponin elevation after percutaneous coronary intervention: an ultrasound analysis. *JACC Cardiovasc Imaging* 2:458–468
7. Nasu K, Tsuchikane E, Katoh O et al (2006) Accuracy of in vivo coronary plaque morphology assessment: a validation study of in vivo virtual histology compared with in vitro histopathology. *J Am Coll Cardiol* 47:2405–2412
8. Nair A, Kuban BD, Tuzcu EM, Schoenhagen P, Nissen SE, Vince DG (2002) Coronary plaque classification with intravascular ultrasound radiofrequency data analysis. *Circulation* 106:2200–2206
9. Shin ES, Garcia-Garcia HM, Serruys PW (2010) A new method to measure necrotic core and calcium content in coronary plaques using intravascular ultrasound radiofrequency-based analysis. *Int J Cardiovasc Imaging* 26: 387–396
10. The Thrombolysis in Myocardial Infarction (TIMI) trial (1985) Phase I findings. TIMI study group. *N Engl J Med* 312:932–936

11. Gibson CM, Cannon CP, Daley WL et al (1996) TIMI frame count: a quantitative method of assessing coronary artery flow. *Circulation* 93:879–888
12. Porto I, Selvanayagam JB, Van Gaal WJ et al (2006) Plaque volume and occurrence and location of periprocedural myocardial necrosis after percutaneous coronary intervention: insights from delayed-enhancement magnetic resonance imaging, thrombolysis in myocardial infarction myocardial perfusion grade analysis, and intravascular ultrasound. *Circulation* 114:662–669
13. Hong MK, Mehran R, Dangas G et al (1999) Creatine kinase-MB enzyme elevation following successful saphenous vein graft intervention is associated with late mortality. *Circulation* 100:2400–2405
14. Akkerhuis KM, Alexander JH, Tardiff BE et al (2002) Minor myocardial damage and prognosis: are spontaneous and percutaneous coronary intervention-related events different? *Circulation* 105:554–556
15. Kong TQ Jr, Davidson CJ, Meyers SN, Tauke JT, Parker MA, Bonow RO (1997) Prognostic implication of creatine kinase elevation following elective coronary artery interventions. *JAMA* 277:461–466
16. Locca D, Bucciarelli-Ducci C, Ferrante G et al (2010) New universal definition of myocardial infarction applicable after complex percutaneous coronary interventions? *JACC Cardiovasc Interv* 3:950–958
17. Ricciardi MJ, Wu E, Davidson CJ et al (2001) Visualization of discrete microinfarction after percutaneous coronary intervention associated with mild creatine kinase-MB elevation. *Circulation* 103:2780–2783
18. Brener SJ, Lytle BW, Schneider JP, Ellis SG, Topol EJ (2002) Association between CK-MB elevation after percutaneous or surgical revascularization and three-year mortality. *J Am Coll Cardiol* 40:1961–1967
19. Bhatt DL, Topol EJ (2005) Periprocedural cardiac enzyme elevation predicts adverse outcomes. *Circulation* 112: 906–922
20. Kawaguchi R, Oshima S, Jingu M et al (2007) Usefulness of virtual histology intravascular ultrasound to predict distal embolization for ST-segment elevation myocardial infarction. *J Am Coll Cardiol* 50:1641–1646
21. Kawamoto T, Okura H, Koyama Y et al (2007) The relationship between coronary plaque characteristics and small embolic particles during coronary stent implantation. *J Am Coll Cardiol* 50:1635–1640
22. (2000) Novel dosing regimen of eptifibatide in planned coronary stent implantation (ESPRIT): a randomised, placebo-controlled trial. *Lancet* 356:2037–2044
23. Bonz AW, Lengenfelder B, Strotmann J et al (2002) Effect of additional temporary glycoprotein IIb/IIIa receptor inhibition on troponin release in elective percutaneous coronary interventions after pretreatment with aspirin and clopidogrel (TOPSTAR trial). *J Am Coll Cardiol* 40: 662–668
24. Valgimigli M, Percoco G, Barbieri D et al (2004) The additive value of tirofiban administered with the high-dose bolus in the prevention of ischemic complications during high-risk coronary angioplasty: The advance trial. *J Am Coll Cardiol* 44:14–19
25. Briguori C, Visconti G, Focaccio A et al (2009) Novel approaches for preventing or limiting events (Naples) II trial: impact of a single high loading dose of atorvastatin on periprocedural myocardial infarction. *J Am Coll Cardiol* 54:2157–2163
26. Angelini A, Rubartelli P, Mistrorigo F et al (2004) Distal protection with a filter device during coronary stenting in patients with stable and unstable angina. *Circulation* 110: 515–521