

Visualization of postoperative anterior cruciate ligament reconstruction bone tunnels

Reliability of standard radiographs, CT scans, and 3D virtual reality images

Duncan E Meuffels¹, Jan-Willem Potters¹, Anton H J Koning², Charles H Brown Jr³, Jan A N Verhaar¹, and Max Reijman¹

¹Department of Orthopaedic Surgery and ²Department of Bioinformatics, Erasmus MC, University Medical Center Rotterdam, the Netherlands; ³Abu Dhabi Knee and Sports Medicine Center, Abu Dhabi, United Arab Emirates

Correspondence: d.meuffels@erasmusmc.nl

Submitted 10-11-28. Accepted 11-06-13

Background and purpose Non-anatomic bone tunnel placement is the most common cause of a failed ACL reconstruction. Accurate and reproducible methods to visualize and document bone tunnel placement are therefore important. We evaluated the reliability of standard radiographs, CT scans, and a 3-dimensional (3D) virtual reality (VR) approach in visualizing and measuring ACL reconstruction bone tunnel placement.

Methods 50 consecutive patients who underwent single-bundle ACL reconstructions were evaluated postoperatively by standard radiographs, CT scans, and 3D VR images. Tibial and femoral tunnel positions were measured by 2 observers using the traditional methods of Amis, Aglietti, Hoser, Stäubli, and the method of Benereau for the VR approach.

Results The tunnel was visualized in 50–82% of the standard radiographs and in 100% of the CT scans and 3D VR images. Using the intraclass correlation coefficient (ICC), the inter- and intraobserver agreement was between 0.39 and 0.83 for the standard femoral and tibial radiographs. CT scans showed an ICC range of 0.49–0.76 for the inter- and intraobserver agreement. The agreement in 3D VR was almost perfect, with an ICC of 0.83 for the femur and 0.95 for the tibia.

Interpretation CT scans and 3D VR images are more reliable in assessing postoperative bone tunnel placement following ACL reconstruction than standard radiographs.

Non-anatomic bone tunnel placement has been reported to be the most common cause of a failed ACL reconstruction (Khal-fayan et al. 1996, Zantop et al. 2007). Although the anatomic attachment sites of the ACL have been well described, the optimal bone tunnel placement for ACL grafts remains controversial. Given the importance of bone tunnel placement for the success of the procedure, radiographic methods to post-

operatively assess bone tunnel placement would be helpful in documenting postoperative outcomes.

Recent studies have validated the use of 3D CT scans and MRI for evaluation of ACL bone tunnel placement postoperatively (Abebe et al. 2009, Forsythe et al. 2010). The authors have questioned the reliability of conventional radiographs to evaluate ACL bone tunnel placement (Forsythe et al. 2010).

MRI is a good imaging modality for direct visualization of the ACL graft (McCauley et al. 2003, Moon et al. 2008). However, there have been no studies on the reliability of MRI scans to document bone tunnel placement following ACL reconstruction. Recently, a new 3D viewing and measurement method was developed for visualization of the ACL reconstruction. This method uses CT data and an immersive virtual reality system. We evaluated the reliability of standard radiographs, CT scans, and a 3D VR approach for evaluation of ACL bone tunnel placement.

Patients and methods

We prospectively evaluated 50 consecutive patients (mean age 27 (18–41) (6.9 SD) years, 38 men) who underwent a primary ACL reconstruction from January 2007 until May 2008 (trial number ISRCTN 40231111). Patients gave their written consent and permission to participate in the study and institutional approval for the study was granted by the Medical Review Board of our institute.

ACL reconstruction was performed using an arthroscopic, single-incision, single-bundle, transtibial surgical technique using either bone-patella tendon-bone (BPTB) or a looped semi-tendinosus, gracilis autograft. The femoral and tibial bone tunnels were positioned within the native anatomic ACL footprint. ACL reconstructions performed using a BPTB graft

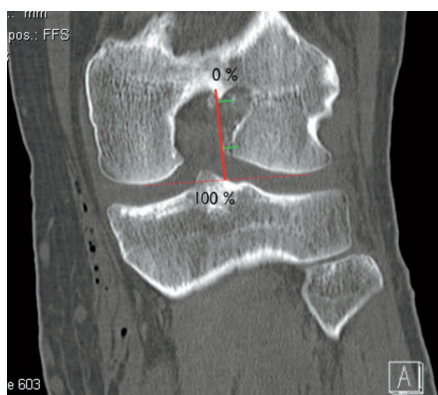

Figure 1. Measurement of the femoral tunnel on the coronal CT reconstruction, performed according to Hoser et al. (2005). The tunnel is measured in comparison to the line perpendicular to the most distal points of the femoral condyles. The measurement is compared to the line from the intracondylar roof to the distal femoral condyles.

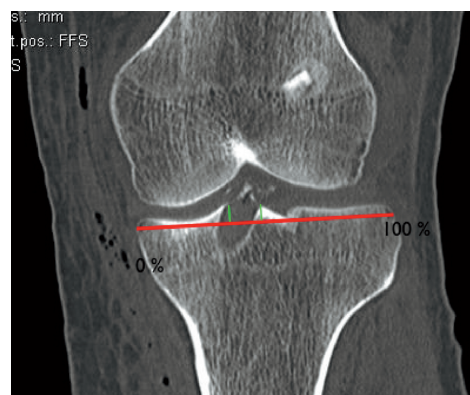

Figure 2. Medial-lateral measurement in the coronal CT reconstruction of the tibial tunnel. The tunnel measurement is compared to the line through the most medial and lateral part of the tibial plateau.

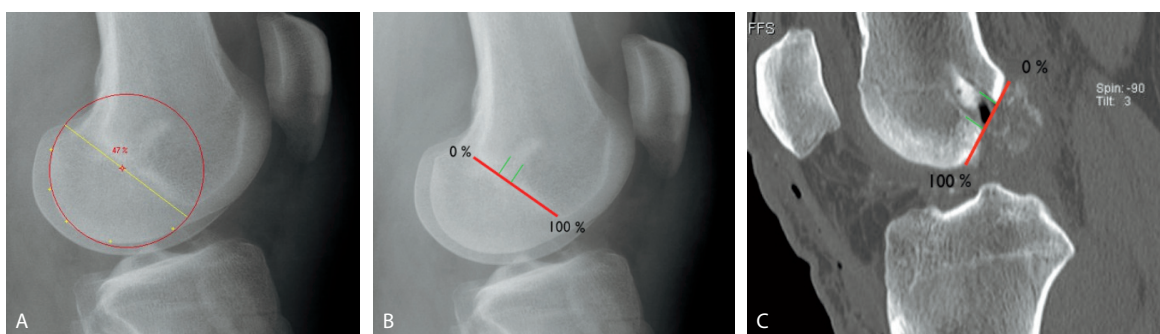

Figure 3. A. Lateral view of the lateral femoral condyle by the method of Amis (Amis et al. 1994). The yellow dots are the user-defined edges of the posterior femoral condyle. A circle is automatically fitted on to the dots and can be rotated, in such a way that the diameter is parallel to Blumensaat's line. B. Lateral view of the lateral femoral condyle by the method of Aglietti (Aglietti et al. 1995). These authors compare the tunnel measurement to a line parallel to the most posterior and anterior part of Blumensaat's line. C. Measurement according to Aglietti on the sagittal femoral CT reconstruction.

were fixed on both sides using a resorbable interference screw (BIORCI; Smith and Nephew, Andover, MA). Hamstring ACL reconstructions were fixed using an extracortical button technique (Endobutton; Smith and Nephew) on the femoral side and a resorbable interference screw on the tibial side (BIORCI).

Imaging

Standard radiographs were taken 6 weeks postoperatively when the patient was able to bear weight fully and to fully extend the knee. The AP radiograph was taken with the patient bearing full weight on the operative knee. The lateral radiograph was taken with the knee in extension, with an optimal overlay of the femoral condyles.

A 64-channel multi-slice technology CT scanner (Somatom; Siemens Medical Solutions, Forchheim, Germany) with helical acquisition in 1.0-mm sections (120 kV, 160 mAs, rotation time 1.0 s) was used to perform CT scans. The knee CT imaging was performed from the top of the suprapatellar collection

to the superior tibial and fibula diaphysis, one day postoperatively.

Measurements

Measurements were performed digitally on all radiographs and CT slices. For all radiographic measurements, a tunnel was only rated as being visible if the tunnel and the necessary points to carry out the measurement were visible. In the AP image, we measured the femoral tunnel according to Hoser (Hoser et al. 2005) and the position of the tibial tunnel was measured as a percentage of the total tibial width from medial to lateral. These 2 measurements were also performed on coronal CT reconstructions (Figures 1 and 2).

On the lateral radiograph, the methods of Aglietti et al. (1995) and Amis et al. (1994) were used to measure the position of the femoral tunnel (Figure 3). On the sagittal CT images, the femoral tunnel was measured by the method of Aglietti since the Amis method is not feasible because Blumensaat's line and the femoral condyles are not in the same



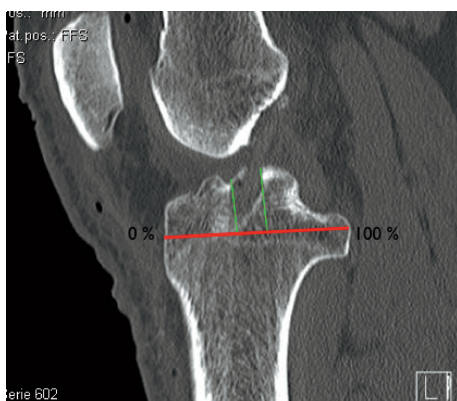

Figure 4. Measurement according to Stäubli (Stäubli and Rauschnig, 1994) on the sagittal tibial CT reconstruction. The aperture of the tibial tunnel is compared to the line parallel to the joint line, through the most anterior and posterior points of the intracondylar tibial plateau.

sagittal CT slice. The tibial tunnel position was measured as a percentage of the anterior to posterior tibia diameter in both the standard radiograph and in CT images according to method of Stäubli et al. (1994) (Figure 4).

Measurements were performed blind on images in such a way that each method was performed in random order for all patients before starting with another method. This protocol avoided the possibility that the observer could use the information from one measurement method in another method. 2 observers carried out all measurements independently. The experience of the observers in interpreting ACL reconstruction positioning images ranged from none with the 3D VR system to more than 12 years with the standard radiographs. After 6 weeks, all measurements were performed a second time by one observer to calculate intraobserver reproducibility. In the second sequence of CT measurements, the observer had to decide (again) the slide on which to perform the measurement.

3D virtual reality measurements

Measurements were performed using an I-Space immersive virtual reality system (I-Space; Barco NV, Kortrijk, Belgium) in 3D, which works similarly to the triangle method by Benateau (Figure 5) (Chouteau et al. 2007). The 3D VR approach uses a 4-sided immersive virtual environment where—with the aid of 8 projectors and polarizing glasses—the bony structures are projected as free-floating 3D objects in the room. The system uses the V-Scope direct volume-rendering software developed at our institute, and high resolution CT scans to visualize the bones (Koning 2009). Using a wireless joystick, it is possible to rotate the bones in three dimensions and point out distinctive points on the bony structure with a precision of 0.1 mm (Verwoerd-Dikkeboom et al. 2008).

Statistics

Intraclass correlation coefficient (ICC) was calculated using

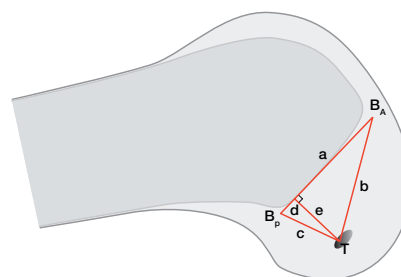

Figure 5. View of the lateral femoral condyle. The red triangle is used in the 3D visualization technique calculations. a = line equal to Blumenfaat's line. BA = the most anterior point of Blumenfaat's line. BP = the most posterior point. T = tunnel entrance. e = the line perpendicular to a , from the tunnel entrance. Lines b and c are the lines connecting T with BA and BP , respectively. This makes it possible to calculate the length of d , thus giving a percentage of the AP positioning of the tunnel position on the Blumenfaat line comparable to Aglietti's method.

the percentages of the different measurements. The calculation of the ICC is based on an analysis of variance (ANOVA) model. The first source of variance is the difference between the patients we measured. The second source of variability is the variance among the observers. The ICC calculations that were performed used the 2-way mixed model for absolute agreement. The ICC can be expressed on a scale from 0 to 1, where 0 expresses disagreement and 1 is perfect agreement. A score of 0.7 and higher is generally considered to be good in reliability studies (Nunnally 1994). We used chi-square test to determine the difference in radiographic visibility of the tunnels between the graft types.

Results

Tunnel visibility

CT allowed visualization of the femoral and tibial tunnels in both the AP and the lateral planes in all cases; visualization was less for the standard radiographs. It was more difficult to visualize the femoral tunnel (26/50) than the tibial tunnel (41/50) ($p = 0.01$). Femoral tunnel visibility on the lateral knee radiograph was lower in the ACL reconstruction with hamstring (4/16) than with BPTB (22/34) ($p = 0.01$).

Interobserver reliability (Table)

In the AP radiographs, the ICC of the femoral method was 0.39 and that of the tibial was 0.43. On the lateral radiograph, the method of Amis gained the highest ICCs. The Amis method gave 0.62 as opposed to 0.53 for the method of Aglietti. The ICC for the tibial position on the lateral radiograph was 0.53.

CT gave higher ICCs than the radiographs. The femur in the coronal plane gave the lowest ICC (0.49). The ICC of the tibia in the coronal plane (0.76) was considered good. The ICCs of the femur (0.71) and tibia (0.61) in the sagittal plane were in substantial agreement.

Intraclass correlation coefficients (ICCs)

	Interobserver ICC (95% CI)	Intraobserver ICC (95% CI)
AP radiograph		
Femur (Hoser)	0.39 (–0.32 to 0.81)	0.47 (–0.12 to 0.83)
Tibia (med-lat)	0.43 (0.12–0.66)	0.43 (0.05–0.71)
Lateral radiograph		
Femur (Aglietti)	0.53 (0.03–0.82)	0.83 (0.50–0.95)
Femur (Amis)	0.62 (0.20–0.84)	0.72 (0.23–0.92)
Tibia (Stäubli)	0.53 (0.21–0.75)	0.82 (0.60–0.92)
CT coronal		
Femur (Hoser)	0.49 (0.25–0.68)	0.60 (0.39–0.75)
Tibia (med-lat)	0.76 (0.27–0.90)	0.90 (0.83–0.94)
CT sagittal		
Femur (Aglietti)	0.71 (0.47–0.84)	0.87 (0.79–0.93)
Tibia (Stäubli)	0.61 (–0.05 to 0.84)	0.63 (0.18–0.82)
3D Virtual Reality		
Femur (Benareau)	0.83 (0.70–0.90)	0.85 (0.75–0.92)
Tibia (Stäubli)	0.95 (0.92–0.97)	0.96 (0.93–0.98)

The 3D VR approach resulted in the highest interobserver ICCs of all methods: 0.83 for the femur and 0.95 for the tibia.

Discussion

The 3D VR approach resulted in the highest ICCs and showed that measurement of the complex anatomy of the knee can be carried out reliably. The existing methods, using standard radiographs, showed a significantly lower visibility, especially regarding the use of the hamstring graft. At its best, the inter- and intraobserver agreement was substantial. CT showed optimal visibility, but only showed slightly better agreement—especially for the femur—because of its complex 3D shape.

Only 1 previous study has determined the reliability of measurements on the lateral femur (Klos et al. 2000). The authors reported an ICC of 0.68 with the method of Amis, but with fluoroscopically controlled placement before drilling of a femoral tunnel. The ICC found is in concordance with our findings, where the method of Amis produced the best ICC for radiographs (0.62). Furthermore, only one study has investigated the best modality (Hoser et al. 2005) and the authors concluded that there was no significant difference in the values of the tunnel position in the lateral femur measured on the radiograph and by CT. Based on our study, however, CT is more reliable than radiography in the lateral femur measurements.

Another method is the use of the clock, a popular reference method for intraoperative positioning of the femoral tunnel. It has been used in numerous studies, both clinical (Behrend et al. 2006) and anatomical (Amis et al. 1994, Giron et al. 2006). The method has certain disadvantages: there is no standardized clock shape or position, and it is very difficult to standardize the measurement since there are a number of variables that influence the measurement (Yoo et al. 2008). The variables to consider are (1) the position of the knee and its flexion angle

and coronal positioning, (2) the viewpoint of the observer, and (3) the shape of the intercondylar space.

Conventional radiographs showed low ICC and also poor visibility, especially in the AP projection. We encountered a relatively low visibility rate compared to other studies, because we used a biologically resorbable fixation screw, which is not radio-opaque. Previous studies may have measured the metal interference screw position or the femoral aiming device position, which, however, need not correlate with the actual tunnel or graft position (Klos et al. 2000). In addition, the time between the surgery and radiography was short, so there were no sclerotic lines present, which could have helped to identify the position of the tunnel.

The CT scans gave more reliable measurements than the radiographs. However, one must bear in mind that CT scans are more expensive and that the patient is exposed to a higher dose of radiation. There has been growing interest in visualization of the ACL insertions and their relationship to bony landmarks using high-resolution volume rendering CT (Baskies et al. 2009, Purnell et al. 2008). This technique uses the same CT images as in our study, but visualization and measurement is done on a computer screen. This measurement, however, limits the measurements to the 2 dimensions of the screen being viewed and probably makes it more susceptible to positioning inaccuracies, as shown in the moderate ICCs obtained for our CT measurements.

Based on the present study, the 3D VR approach is the most reliable system for performing measurements on the reconstructed ACL. The possibility to visualize the bone from any desired position allows many possibilities for measurement of other distances also, and for evaluation of anatomy. However, the use of virtual reality solutions to evaluate patients in clinical practice remains somewhat futuristic, and this method has not yet been introduced in clinical practice. The disadvantages of an immersive virtual reality system are, for example, that the system is expensive and labor-intensive. At present, a tabletop VR system offering the same functionality is being developed to overcome some of the disadvantages mentioned above.

DM designed the study, performed the measurements, analyzed the data, and wrote the manuscript together with CB. JP collected data and also performed the measurements. AK assisted with the acquisition of virtual reality data. JV supervised the analysis. MR performed the statistical analysis and edited the manuscript.

No competing interests declared.

Abebe E S, Moorman C T, Dziedzic T S, Spritzer C E, Cothran R L, Taylor D C, et al. Femoral tunnel placement during anterior cruciate ligament reconstruction: an in vivo imaging analysis comparing transtibial and 2-incision tibial tunnel-independent techniques. *Am J Sports Med* 2009; 37 (10): 1904–11.

- Aglietti P, Zaccherotti G, Menchetti P P, De Biase P. A comparison of clinical and radiological parameters with two arthroscopic techniques for anterior cruciate ligament reconstruction. *Knee Surg Sports Traumatol Arthrosc* 1995; 3 (1): 2-8.
- Amis A A, Beynon B, Blankevoort L, Chambat P, Christel P, Durselen L, et al. Proceedings of the ESSKA Scientific Workshop on Reconstruction of the Anterior and Posterior Cruciate Ligaments. *Knee Surg Sports Traumatol Arthrosc* 1994; 2 (3): 124-32.
- Basdekis G, Christel P, Anne F. Validation of the position of the femoral tunnels in anatomic double-bundle ACL reconstruction with 3-D CT scan. *Knee Surg Sports Traumatol Arthrosc* 2009; 17 (9): 1089-94.
- Behrend H, Stutz G, Kessler M, Rukavina A, Giesinger K, Kuster M. Tunnel placement in anterior cruciate ligament (ACL) reconstruction: quality control in a teaching hospital. *Knee Surg Sports Traumatol Arthrosc* 2006; 14 (11): 1159-65.
- Chouteau, Benareau, Testa, Fessy, Lerat, Moyen. Comparative study of knee anterior cruciate ligament reconstruction with or without fluoroscopic assistance: a prospective study of 73 cases. *Arch Orthop Trauma Surg* 2007; 128 (9): 945-50.
- Forsythe B, Kopf S, Wong A K, Martins C A Q, Anderst W, Tashman S, et al. The location of femoral and tibial tunnels in anatomic double-bundle anterior cruciate ligament reconstruction analyzed by three-dimensional computed tomography models. *J Bone Joint Surg (Am)* 2010; 92 (6): 1418-26.
- Giron F, Cuomo P, Aglietti P, Bull A M J, Amis A A. Femoral attachment of the anterior cruciate ligament. *Knee Surg Sports Traumatol Arthrosc* 2006; 14: 250-6.
- Hoser C, Tecklenburg K, Kuenzel K H, Fink C. Postoperative evaluation of femoral tunnel position in ACL reconstruction: plain radiography versus computed tomography. *Knee Surg Sports Traumatol Arthrosc* 2005; 13 (4): 256-62.
- Khalfayan E, Sharkey P, Alexander A, Bruckner J, Bynum E. The Relationship Between Tunnel Placement and Clinical Results After Anterior Cruciate Ligament Reconstruction. *Am J Sports Med* 1996; 24 (3): 335-41.
- Klos T V, Harman M K, Habetz R J, Devilee R J, Banks S A. Locating femoral graft placement from lateral radiographs in anterior cruciate ligament reconstruction: a comparison of 3 methods of measuring radiographic images. *Arthroscopy* 2000; 16 (5): 499-504.
- Koning A. V-Scope: Design and implementation of an immersive and desktop virtual reality volume visualization system. In: *Medicine Meets Virtual Reality 17, NextMed: Design for the Well Being* (eds James D Westwood, Susan W Westwood, Randy S, Haluk et al.) *Studies in Health Technology and Informatics*, Volume 142, IOS Press, Amsterdam, 2009: 136-8.
- McCauley T R, Elfar A, Moore A, Haims A H, Jokl P, Lynch J K, et al. MR arthrography of anterior cruciate ligament reconstruction grafts. *AJR*. 2003; 181 (5): 1217-23.
- Moon S G, Hong S H, Choi J-Y, Jun W S, Choi J-A, Park E-A, et al. Grading anterior cruciate ligament graft injury after ligament reconstruction surgery: diagnostic efficacy of oblique coronal MR imaging of the knee. *Korean J Radiol* 2008; 9 (2): 155-61.
- Nunnally J C B I. *Psychometric Theory*. 3 rd ed: McGraw-Hill Inc., 1994.
- Purnell M L, Larson A I, Clancy W. Anterior cruciate ligament insertions on the tibia and femur and their relationships to critical bony landmarks using high-resolution volume-rendering computed tomography. *Am J Sports Med* 2008; 36 (11): 2083-90.
- Stäubli H U, Rauschnig W. Tibial attachment area of the anterior cruciate ligament in the extended knee position. *Knee Surg Sports Traumatol Arthrosc* 1994; 2: 138-46.
- Verwoerd-Dikkeboom C M, Koning A H, Hop W C, Rousian M, Van Der Spek P J, Exalto N, et al. Reliability of three-dimensional sonographic measurements in early pregnancy using virtual reality. *Ultrasound Obstet Gynecol* 2008; 32 (7): 910-6.
- Yoo J, Yi S, Son B. The prone kneeling view of the intercondylar notch for radiographic assessment of the femoral tunnel position in anteriorcruciate ligament reconstruction. *Arthroscopy* 2008; 24 (4): 465-71.
- Zantop T, Kubo S, Petersen W, Musahl V, Fu F. Current techniques in anatomic anteriorcruciate ligament reconstruction. *Arthroscopy* 2007; 23 (9): 938-47.