

Evaluation of intra-lesional corticosteroids in the treatment of peri-ocular haemangioma of infancy: still an alternative besides propranolol

Sherief R. Janmohamed · Gerard C. Madern ·
 Klaske Nieuwenhuis · Peter C. J. de Laat ·
 Arnold P. Oranje

Accepted: 29 November 2011 / Published online: 27 December 2011
 © The Author(s) 2011. This article is published with open access at [Springerlink.com](#)

Abstract

Purpose Haemangioma of infancy (HOI) is the most frequently occurring benign tumour of infancy. Alarming HOI require treatment. Current therapy is empirically based; corticosteroids are often administered but in recent publications propranolol was reported to be more effective. Peri-ocular HOI are highly sensitive to corticosteroids. Our goal was to evaluate the effectiveness of intra-lesional corticosteroids in the treatment of peri-ocular HOI.
Methods We selected all patients with peri-ocular HOI who had only been treated with intra-lesional

corticosteroids at our hospital from 1993 until 2009. Treatment was standardized according to a prospective protocol.

Results A total of $n = 34$ patients were included. There were no complications at all after therapy. A second intra-lesional injection was necessary in five patients. At follow-up after 6 and 12 months after injection, 94 and 91% of the patients, respectively, had regression of the HOI. Astigmatism, Haemangioma Activity Score and global assessments all had improved after therapy.

Conclusions This study shows that intra-lesional therapy with corticosteroids is very safe in the treatment of peri-ocular HOI. It remains a good and safe alternative besides propranolol or when propranolol therapy is not possible (e.g. asthma, PHACE syndrome, and certain cardiac diseases).

S. R. Janmohamed and G. C. Madern contributed equally to this work. Gerard C. Madern, Peter C. J. de Laat and Arnold P. Oranje belong to WEVAR team: workgroup on vascular abnormalities Rotterdam (multidisciplinary patient consultation group).

S. R. Janmohamed · G. C. Madern
 Department of Paediatric Surgery, Erasmus MC-Sophia
 Children's Hospital, University Medical Center Rotterdam,
 Rotterdam, The Netherlands

S. R. Janmohamed · A. P. Oranje
 KinderHaven, Havenziekenhuis, Rotterdam, The Netherlands

S. R. Janmohamed · A. P. Oranje (✉)
 Division of Paediatric Dermatology, Department of Paediatrics,
 Erasmus MC-Sophia Children's Hospital, University Medical
 Center Rotterdam, Room Sp-1528, P.O. Box 2060,
 3000 CB Rotterdam, The Netherlands
 e-mail: a.oranje@inter.nl.net

K. Nieuwenhuis · P. C. J. de Laat
 Department of Paediatrics, Erasmus MC-Sophia Children's
 Hospital, University Medical Center Rotterdam,
 Rotterdam, The Netherlands

A. P. Oranje
 Department of Dermatology, Maasstadziekenhuis,
 Rotterdam, The Netherlands

Keywords Haemangioma · Intra-lesional
 corticosteroids · Propranolol · Therapy

Introduction

Haemangioma of infancy (HOI) [1] is the most common, benign, self-limiting tumour of infancy [2, 3] and therefore needs no treatment [4]. It is commonly located on the face [5]. However, HOI may cause severe complications [4], generally because of extensive growth or location, leading to (besides psychological problems) life-threatening or disabling complications [6] (e.g. compression of the airways, heart failure, ulceration and visual problems). Amblyopia or reduced vision in the affected eye, secondary to astigmatism or visual deprivation affects 43–60% of the children with peri-ocular HOI [1]. Of course, such HOI require treatment. However, the current therapy in HOI is empirically based. Systemic or intra-lesional corticosteroid



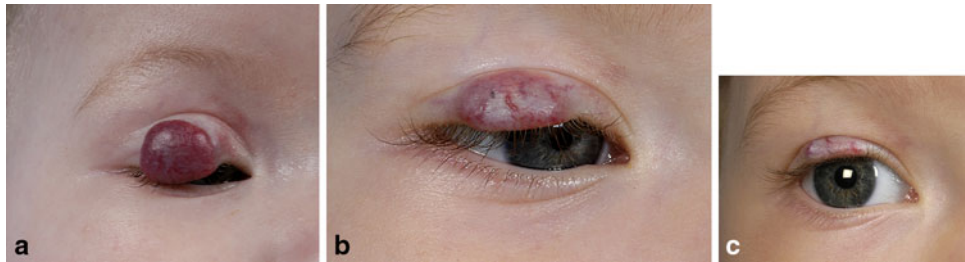

Fig. 1 **a** A peri-ocular haemangioma of infancy (HOI) in an almost six months old girl at $t = 0$. Note the swelling which closes the eye. **b** Six months after treatment with intra-lesional corticosteroids: the

HOI is in regression and the eye can be opened again. **c** 12 months after treatment with intra-lesional corticosteroids: the HOI is almost gone

treatment is often administered [7]. Peri-ocular HOI are particularly sensitive to corticosteroids. In recent publications, propranolol [8, 9] was reported to be either more or at least equally effective in treating proliferative HOI. Other alternatives among others are [10] laser therapy, intravenous vincristine, cyclophosphamide and recombinant interferon alfa [11] (high risk for adverse events), local/intra-lesional imiquimod, becaplermin (recombinant platelet-derived growth factor) and bleomycin. Apart from waiting for involution or surgical resection, treatment aims at inducing or accelerating the natural involution process [12]. Although there is extensive literature, objective measures of astigmatism and anisometropia before and after treatment are limited. In this article we evaluate the effectiveness of intra-lesional corticosteroids in the treatment of peri-ocular HOI.

Methods

Study design and patient selection

In 1993 Oranje, de Laat and Madern started a special outpatient clinic called workgroup on vascular abnormalities Rotterdam (WEVAR) at our hospital, for children with threatening, very large, or fast-growing vascular abnormalities. This outward clinic is multi-disciplinary and includes as a basic team paediatric dermatologist (APO), paediatrician (PCJL) and paediatric surgeon (GCM). Other specialists are consulted if necessary. Treatment (when necessary) is standardized. One of the therapy options is intra-lesional corticosteroids (a mixture of 2 ml kenacort-A 40 mg/ml and 3 ml celestone 4 mg/ml), and these are administered at a dose of 1–5 ml at one or multiple sites, depending on the size of the lesion. Corticosteroids are injected with a 23G 1 in. needle. During the procedure, the paediatric surgeon (visually) checks the site of injection. The position of the needle is checked both visually and by palpation. Injection in a great vessel is prevented by checking for blood return in the needle (aspirate). After the

procedure, pressure on the injection site(s) with gauze and using the fingers was performed by the paediatric surgeon until haemostasis had been reached. Standard controls after the procedure consist of checking the site of injection, the eye, general condition, and, by indication, hormonal controls or eye examinations by an ophthalmologist. Figure 1a–c show the course of a peri-ocular HOI, treated with intra-lesional corticosteroids.

Patients with alarming (threatening) peri-ocular HOI who needed treatment, e.g. because they were (at risk of) developing amblyopia, were treated according to a WEVAR protocol including ultrasonography of the peri-ocular region and eye examinations prior to therapy. These eye examinations (cycloplegic refractions of both eyes) were also protocolized and performed by a paediatric ophthalmologist. Patients received one drop of a solution containing 2.5% phenylephrine and 0.5% tropicamide in each eye. After 15–20 min this was repeated. The examination started 15–20 min after the second drops were administered to the patients. Spherical and cylindrical abnormalities were assessed using skiascopy. All patients were awake during the eye examinations.

Inclusion and exclusion criteria

All of the patients with alarming peri-ocular HOI (i.e. the eye was at risk because of such threatening HOI) who were treated with intra-lesional corticosteroids from 1993 until 2009 were included in this study. Patients who were treated with both systemic and intra-lesional corticosteroids were excluded, as were patients with HOI at another location than peri-ocular. Patients with intra-orbital HOI are not treated with intra-lesional therapy. Data was obtained by investigating the patients' medical dossiers. Photographs that had been taken were assessed.

Scoring HOI

The effect of treatment was evaluated by the Haemangioma Activity Score (HAS) [13]. This scoring system focuses on

Table 1 Demographics and baseline characteristics of $n = 34$ patients with peri-ocular HOI treated only with intra-lesional therapy

Characteristic	Rx/intra-lesional corticosteroids ($n = 34$)
Sex (%)	Female: 88 Male: 12
Gestational age (%)	>37 weeks: 82 Premature: 18 ^a
Gemini (%)	No: 91 Yes: 9
Median age of development of HOI	0.4 months (10th percentile = 0.0; 90th percentile = 1.75)
Median number of HOI per patient	1 (10th percentile = 1; 90th percentile = 4)
Size of HOI (assessed by ultrasonography) (%)	<3 cm: 71 3–10 cm: 26 >10 cm: 3
Median age at start intra-lesional therapy	3.8 months (10th percentile = 2; 90th percentile = 9)

^a Five patients with a gestational age between 33 and 35 weeks, one patient with a gestational age of 25 3/7 weeks

the (disease) proliferative activity of a HOI at a certain time point. Scores at multiple time points of one HOI in one patient can be compared with each other.

Outcome measures

HAS before and after treatment was calculated at $t = 0$, 6 and 12 months from the photographs. We searched all patients' medical dossiers for complications. The global assessments at the check-ups on the size of the HOI were collected as were the ophthalmic measurements made by the ophthalmologist.

Statistical methods

SPSS version 15.0.0 was used for the database and statistical measures. Differences in astigmatism, in matters of

refractive cylindrical value, and HAS between the three time points were assessed using Friedman's test.

Results

In the period 1993–2009 a total of $n = 67$ patients with HOI were treated with intra-lesional corticosteroids. After excluding patients with concomitant HOI other than peri-ocular HOI ($n = 28$) and patients who had both systemic and intra-lesional therapy ($n = 5$), a total of $n = 34$ patients were included. These patients were treated with only intra-lesional corticosteroids because of an alarming peri-ocular HOI. Their baseline characteristics are shown in Table 1. 88% of patients were females and 82% full term (gestational age >37 weeks). 9% of patients were twins. The mean age at which the HOI started to develop was 0.63 months (SD 0.67 months). The number of HOI in

Table 2 Outcomes of intra-lesional corticosteroid therapy in $n = 34$ patients with alarming peri-ocular haemangioma of infancy (HOI) at $t = 0$ (baseline, just before intra-lesional therapy), 6 and 12 (6 and 12 months after injection)

	$t = 0$	$t = 6$ months	$t = 12$ months
Mean HAS	3.0 (SD 1.3)	2.1 (SD 0.9)	1.6 (SD 0.7)*
Refraction: mean astigmatism (diopters)	2.57 (SD 1.49)	1.84 (SD 1.01)	1.44 (SD 1.26)**
Occlusion therapy (for amblyopia) (%)			
Yes	46	40	28
No	54	60	72
Therapy effect (evaluation by the doctor) (%)			
Smaller		94	91
Same		6	6
Worse		0	3
Complications (%)			
Yes		0	0
No		100	100
Plastic surgery required until 2009? (%)			
Yes			9
No			81

* $p < 0.001$

** $p = 0.011$

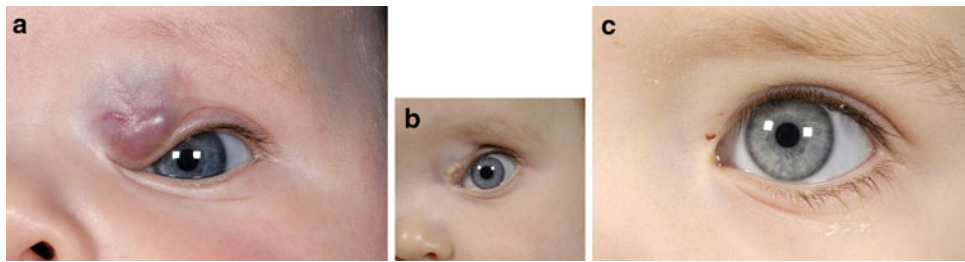

Fig. 2 **a** A peri-ocular haemangioma of infancy (HOI) in a four months old boy at $t = 0$. **b** Six months after intra-lesional corticosteroids: the HOI is in regression. Note the peri-ocular

calcification. **c** Two years after intra-lesional corticosteroids: the peri-ocular calcification appeared to be reversible

each patient ranged from 1 to 5 but most patients had 1 HOI (median number = 1, 10th percentile = 1, 90th percentile = 4) and most HOI were small (71% < 3 cm, 3% > 10 cm, greatest diameter taken on ultrasonography). Finally, the median age of first intra-lesional therapy was 3.8 months (10th percentile = 2, 90th percentile = 9).

Of these $n = 34$ patients, 5 patients were given a second intra-lesional corticosteroid injection. Table 2 shows the outcomes of the therapy at 6 and 12 months after the first injection. HAS declined from 3 (SD 1.3) at baseline to 2.1 (SD 0.9) after 6 months and 1.6 (SD 0.7) after 12 months after the first injection ($p = 0.000$). Global scores by the doctor strengthen the (reduction in) HAS: after 6 months 94% was scored as 'smaller', after 12 months this was 91% (6% was the same and 3% worse). Astigmatism shows a similar trend as the HAS: mean cylindrical diopters dropped from 2.57 (SD 1.49) at baseline to 1.84 (SD 1.01) after 6 months and 1.44 (SD 1.26) after 12 months ($p = 0.011$). At baseline, 46% of the patients had occlusion therapy, after 6 months 40% and after 12 months only 28% of all patients still had occlusion therapy. Until now, 9% of patients had plastic surgery. Most importantly we did not see any (lasting) complications. In one patient we did see peri-ocular calcification, but this appeared to be reversible.

Discussion

This study showed that intra-lesional therapy with corticosteroids is a very safe alternative in the treatment of (peri-ocular) HOI as no complications were observed by us. HAS, eye examinations, and clinical appearance all improved after intra-lesional therapy. Since HOI is a self-limiting tumour, the expectation is that HAS and clinical appearance would eventually improve, but we were able to demonstrate that when an eye is at risk of visual impairment, intra-lesional therapy is highly effective: all eye examinations (especially cylindrical abnormalities) improved after treatment.

In 9% of our cases, plastic surgery was indicated in a later stage. However, this did not mean that intra-lesional

therapy was not effective. The HOI did regress faster. We think that without the intra-lesional therapy or with another therapy, a scar would have eventually developed that required plastic surgery. It is possible that this percentage may have been higher because some patients could have gone to another hospital or may require plastic surgery in the future.

Our results of the treatment with intra-lesional corticosteroids for peri-ocular HOI are excellent with a success rate of 85% after one injection and 100% after two injections, without any adverse events. These percentages are somewhat higher than those reported in the literature. 50% of HOI respond after therapy with corticosteroids, peri-ocular HOI are more sensitive, with rates up to 64% [10, 14, 15]. These differences are probably attributed to other measures of effect and success. Often, the amount of corticosteroids that were administered in those cases is also difficult to establish. We treated all patients in a standardized manner.

The possible side effects are as follows: injection pressure during intra-lesional injection usually exceeds systemic arterial pressure and poses a risk of corticosteroid particle embolization into the ocular circulation due to retrograde arterial flow. Serious ocular complications include ophthalmic artery occlusion, retinal embolization and central retinal artery occlusion. Others are eyelid hypopigmentation, linear subcutaneous fat atrophy, sclerodermiform linear atrophy, eyelid necrosis and peri-ocular calcification. Rare systemic side effects include cushingoid features, growth deceleration and adrenal suppression [10, 15]. We did not encounter any of these side effects. Peri-ocular calcification was seen in one patient but appeared to be reversible (see Fig. 2a–c). The most important thing is to aspirate for blood after injection and inject with care. For example, if the HOI is located in the eyeball, intra-lesional therapy is dangerous because the HOI expands while corticosteroids are administered leading to compromised perfusion and visual loss. An extension of the HOI into the orbital cavity can also be associated with complications, and therefore we do not treat such patients with intra-lesional therapy.

Table 3 Advantages and disadvantages of intra-lesional corticosteroid treatment and propranolol treatment of peri-ocular haemangioma of infancy (HOI)

	Intra-lesional corticosteroids	Propranolol
Advantages	<p>Often just one injection, instead of long-term administration of medicine</p> <p>Local, once</p> <p>Good response on peri-ocular HOI</p> <p>A lot of experience with this therapy: not many side effects</p> <p>Can be given when propranolol fails, or in PHACE syndrome</p>	<p>Seems to work at least as good as intra-lesional corticosteroids without the side effects of intra-lesional therapy</p>
Disadvantages	<p>Anaesthesia is recommended to minimize side effects</p> <p>Other HOI than peri-ocular have a success rate of only 50%</p> <p>1 day hospitalization, limited ultrasound evaluation</p> <p>Sometimes the therapy has to be repeated later on (with another narcosis)</p> <p>When administered by non-experienced physicians: retinal occlusion/optic nerve compression is a rare complication</p>	<p>Systemic</p> <p>Side effects have not yet been properly investigated at this age (watch out: do not give in patients with PHACE. Several published case reports with hypoglycaemia). Blue coloured hands and feet</p> <p>1 day hospitalization, expensive multiple ultrasound pre-treatment evaluation</p> <p>Doses and duration of therapy is still unknown. Additional investigations are necessary</p> <p>Contra-indicated in vascular malformations of internal organs and PHACE syndrome [16]</p>

Furthermore, female to male ratio is slightly high in our study, but agrees with the reported findings that HOI is more common in girls [12]. We also observed that most patients had a small (<3 cm) HOI.

In spite of these good results, intra-lesional therapy of HOI with corticosteroids is undergoing a transformation. Today there is an increasing interest on propranolol in the treatment of HOI with promising results and until now few reported side effects. We think that it has almost become the first choice of treatment. The results of this study showed that intra-lesional injection with corticosteroids is still a safe alternative for treating (peri-ocular) HOI when propranolol is not effective or when propranolol is (relatively) contra-indicated (e.g. asthma, certain cardiac diseases, multiple medication causing extra burden and PHACE syndrome [16]). The recent study reported by Greenberger et al. [17] elucidated the effect of corticosteroids on angiogenesis and vasculogenesis. Certain advantages and disadvantages of both propranolol and intra-lesional therapy are summarized in Table 3. We conclude that intra-lesional therapy with corticosteroids still has a valuable place in the treatment of HOI.

Conflicts of interest The authors declare that they have no conflict of interest.

Open Access This article is distributed under the terms of the Creative Commons Attribution Noncommercial License which permits any noncommercial use, distribution, and reproduction in any medium, provided the original author(s) and source are credited.

References

1. Bruckner AL, Frieden IJ (2003) Hemangiomas of infancy. *J Am Acad Dermatol* 48(4):477–493 (quiz 494–476)
2. Boye E, Olsen BR (2009) Signaling mechanisms in infantile hemangioma. *Curr Opin Hematol* 16(3):202–208
3. Chang EI, Chang EI, Thangarajah H, Hamou C, Gurtner GC (2007) Hypoxia, hormones, and endothelial progenitor cells in hemangioma. *Lymphat Res Biol* 5(4):237–243
4. Bruckner AL, Frieden IJ (2006) Infantile hemangiomas. *J Am Acad Dermatol* 55(4):671–682
5. Lo K, Mihm M, Fay A (2009) Current theories on the pathogenesis of infantile hemangioma. *Semin Ophthalmol* 24(3):172–177
6. Sun ZY, Yi CG, Zhao H, Yin GQ, Gao M, Liu YB, Qin JD, Wang SF, Guo SZ (2008) Infantile hemangioma is originated from placental trophoblast, fact or fiction? *Med Hypotheses* 71(3):444–448
7. Kushner BJ (1982) Intralesional corticosteroid injection for infantile adnexal hemangioma. *Am J Ophthalmol* 93(4):496–506
8. Leaute-Labreze C, Dumas de la Roque E, Hubiche T, Boralevi F, Thambo JB, Taieb A (2008) Propranolol for severe hemangiomas of infancy. *N Engl J Med* 358(24):2649–2651
9. Sans V, de la Roque ED, Berge J, Grenier N, Boralevi F, Mazereeuw-Hautier J, Lipsker D, Dupuis E, Ezzedine K, Vergnes P, Taïeb A, Léauté-Labreze C (2009) Propranolol for severe infantile hemangiomas: follow-up report. *Pediatrics* 124(3):e423–e431
10. Weiss AH, Kelly JP (2008) Reappraisal of astigmatism induced by periocular capillary hemangioma and treatment with intralesional corticosteroid injection. *Ophthalmology* 115(2):390–397 e391
11. Lawley LP, Siegfried E, Todd JL (2009) Propranolol treatment for hemangioma of infancy: risks and recommendations. *Pediatr Dermatol* 26(5):610–614

12. Boye E, Jinnin M, Olsen BR (2009) Infantile hemangioma: challenges, new insights, and therapeutic promise. *J Craniofac Surg* 20(Suppl 1):678–684
13. Janmohamed SR, de Waard-van der Spek FB, Madern GC, de Laat PC, Hop WC, Oranje AP (2011) Scoring the proliferative activity of haemangioma of infancy: the Haemangioma Activity Score (HAS). *Clin Exp Dermatol* 36(7):715–723
14. Verity DH, Rose GE, Restori M (2008) The effect of intralesional steroid injections on the volume and blood flow in periocular capillary haemangiomas. *Orbit* 27(1):41–47
15. Nguyen J, Fay A (2009) Pharmacologic therapy for periocular infantile hemangiomas: a review of the literature. *Semin Ophthalmol* 24(3):178–184
16. Sidbury R (2010) Update on vascular tumors of infancy. *Curr Opin Pediatr* 22(4):432–437
17. Greenberger S, Boscolo E, Adini I, Mulliken JB, Bischoff J (2010) Corticosteroid suppression of VEGF-A in infantile hemangioma-derived stem cells. *N Engl J Med* 362(11):1005–1013