



CASE REPORT

Metaphyseal dysplasia associated with chronic facial nerve palsy

Loucas Christodoulou¹ · Efterpi Pavlidou¹ · Cristina Spyridou¹ · Simon Eccles² ·
Alistair Calder³ · Kshitij Mankad^{1,4} · Maria Kinali¹

Received: 21 August 2015 / Accepted: 8 January 2016 / Published online: 4 February 2016
© The Author(s) 2016. This article is published with open access at Springerlink.com

Abstract

Introduction Metaphyseal dysplasia (Pyle disease) is a rare autosomal recessive disease with impressive and characteristic radiological findings but relatively mild clinical features. It is usually incidentally diagnosed, despite the impressive radiological findings of gross metaphyseal widening and thinning of cortical bone.

Case report Herein, we report an exceptionally unusual case of metaphyseal dysplasia in association with chronic facial nerve palsy.

Discussion Chronic facial nerve palsy due to compression of the facial nerve in a patient with Pyle disease represents an unusual novelty. Furthermore, this case delineates the clinical spectrum and phenotype of such a rare clinical entity. To the best of our knowledge, this is the first time that such an association is being described.

Keywords Pyle disease · Metaphyseal dysplasia · Erlenmeyer flask sign · Facial nerve palsy

Introduction

Pyle disease (metaphyseal dysplasia) was first described by Edwin Pyle in 1931, as “a case of unusual bone development” [1]. Since then only few cases have been reported worldwide with a prevalence <1 per million [2]. It is usually mild and incidentally diagnosed, despite the impressive radiological findings of gross metaphyseal widening and thinning of cortical bone [3]. There is a considerable overlap with craniometaphyseal dysplasia (CMD), which is far more common and has more severe phenotypic features, including deafness and visual impairment [4].

We report an eight-year-old girl, who presented with chronic facial nerve palsy, dental malocclusion, and incidental skeletal dysplasia on imaging studies. To the best of our knowledge, this is the first time that metaphyseal dysplasia is reported in association with cranial nerve compression. The clinical and radiological evidence for and against metaphyseal dysplasia and craniometaphyseal dysplasia is considered.

Case report

An eight-year-old girl was referred to our Pediatric Neurology service with a 6-year history of right-sided facial palsy. Her speech became acutely slurred but subsequently improved. There was no history of preceding trauma, recent infection, immunizations, or a rash. Parents declined to receive oral steroids. Brain magnetic resonance imaging (MRI) was initially obtained a year after the onset of her symptoms and was reported as normal, but it was unavailable for us to review.

At first evaluation, she was making good academic progress and she had been healthy over the last few years with normal development and physical growth. However, she had long-standing dental malocclusion for which she required extraction of five teeth.

Dr Maria Kinali is the senior author.

✉ Maria Kinali
m.kinali@imperial.ac.uk

¹ Pediatric Neurology Department, Chelsea and Westminster Hospital, 369 Fulham Road, London SW109NH, UK

² Department of Craniofacial Surgery, Chelsea and Westminster Hospital, London, UK

³ Department of Radiology, Great Ormond Street Hospital, London, UK

⁴ Department of Radiology, Chelsea and Westminster Hospital, London, UK

The child was born at term by elective Caesarean section to healthy non-consanguineous parents. The mother had amniocentesis during this pregnancy as both she and father were carriers of beta thalassemia trait but without perinatal complications. She had a 16-year-old brother, who was fit and well, while family history was negative.

She had no features of facial dysmorphism such as wide nasal bridge, prominent forehead, hypertelorism, and prominent jaw. There was obvious tooth crowding with malocclusion. The rest of the neurological examination was normal. Laboratory evaluation with autoimmune and infectious screens was negative, while beta thalassemia trait was confirmed. Vitamin D deficiency was noted and replacement therapy was started.

A repeat brain MRI revealed significant bone abnormalities, with thickening of skull vault and skeletal skull base, but normal intracranial appearances. In view of these findings, a brain computed tomography (CT) scan was obtained (Fig. 1) and the findings were consistent with a grossly abnormal skull base and a narrowed right facial canal, which led to the right facial nerve palsy. The visualized bones showed generalized expansion, with cancellous bone demonstrating ground glass appearance. In addition, there was abnormal pneumatization of the paranasal and mastoid air cells, with just a few small pneumatized foci in the mastoids, and there was no pneumatization of the sphenoid or maxillary antra. The clivus was expanded and it was abnormal.

A skeletal survey was also performed, which revealed abnormal thickening of the skull base and calvarium, dental malocclusion and mild deformities of the long bones with abnormal tubulation (Fig. 2a). There was widening of the lesser diaphyseal region and bowing of the humeri and radial bones (Fig. 2b). Widening of the metacarpals and phalanges (Fig. 2c) and also widening of the metatarsals and phalanges of both feet, of the clavicles, and of the ribs were also noted. The vertebral bodies



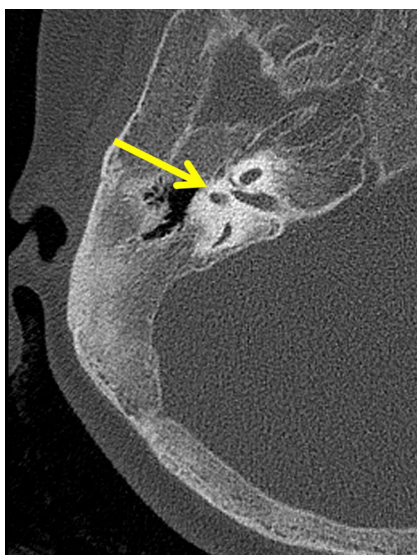

Fig. 1 Diffuse hyperostosis of the bones of the skull. The facial canal is narrowed on the right (arrow)

were normal in appearance. Typical Erlenmeyer flask deformities were noted to both femurs with grossly widened metaphyses of long bones and marked cortical thinning and osteopenia (Fig. 2d, e). Based on the above radiological findings, the diagnosis of Pyle's disease with facial nerve compression leading to chronic facial nerve palsy was set.



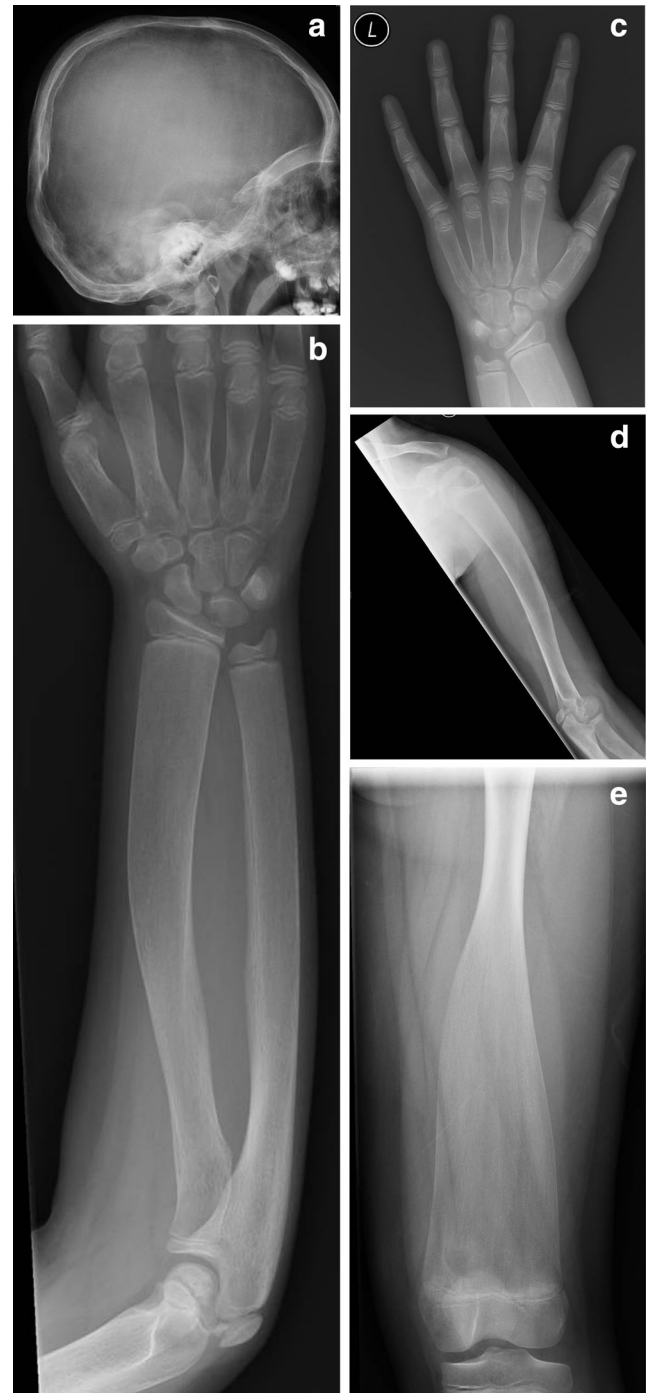

Fig. 2 a–e There is thickening of the calvarium and mid-skull base sclerosis. The long bones are under modeled. Erlenmeyer flask deformity of the femora and distal tapering of the humeri is noted. The tubular bones of the hand are under tabulated. There is distal broadening of the radius

Table 1 Craniometaphyseal dysplasias vs Pyle's disease

	CMD AR type	CMD AD type	Pyle disease
Dysmorphic features	++++	++	–
Cranial sclerosis	+++	++	+
Cranial nerve palsy	++	+	–
Dental malocclusion	+	+	+
Bone fragility	–	–	+
Modeling defects in long bones	+	+	++
Erlenmeyer flask	+	+	+
Club-shaped configuration	+	+	–

CMD AR type craniometaphyseal dysplasia autosomal recessive type, *CMD AD type* craniometaphyseal dysplasia autosomal dominant type

Discussion

Pyle disease is a rare autosomal recessive disease with impressive and characteristic radiological findings but relatively mild clinical features. The clinically asymptomatic heterozygote may have minor disturbances of modeling of the tubular bones [5]. The condition is due to a defect in metaphyseal remodeling that results in gross widening of the metaphyses of long bones, marked thinning of the cortex, and osteoporosis [6]. The characteristic appearance of the long bones is described as Erlenmeyer flask deformity (EFD) and is usually more prominent in distal femur and proximal tibia. Spinal and jaw involvement have been described, while dental malocclusion is also a consistent finding [7, 8]. Patients with Pyle disease are often asymptomatic although genu valgus deformity may be a feature [9]. Dental anomalies may require orthodontic interventions, while skeletal anomalies may need orthopedic surgery [8].

The diagnosis of Pyle disease is usually made on the basis of clinical and radiological features, although the clinical signs are usually subtle and the diagnosis is made incidentally. The differential diagnosis of metaphyseal dysplasia from craniometaphyseal dysplasia is difficult, but important for the prognosis [10]. Table 1 shows the clinical and radiological characteristics of craniometaphyseal disease (autosomal dominant and recessive) and Pyle's disease. In particular, Pyle disease has been confused mainly with the autosomal dominant form of craniometaphyseal dysplasia, which is milder than the recessive type [9]. Pyle disease differs from craniometaphyseal dysplasia clinically by the absence of any dysmorphic facial feature, milder skull involvement, lack of cranial nerve compression, and more striking long bone modeling defects leading to typical EFD [11, 12]. Our patient had no facial dysmorphic features, while she had a typical Erlenmeyer flask deformity in the long bones. The interesting finding is that this patient had an intense thickening of the skull and the calvarium, which led to narrowing of the right facial canal and to the compression of the facial nerve. Cranial nerve compression in Pyle's disease has never been previously

reported, since the limited cases described so far in the literature had either none or mild involvement of the skull.

As far as the management is concerned, surgical reconstruction of the facial nerve could have been an option [4]. However, as there was such a significant improvement surgical intervention was not deemed to be appropriate. Dental malocclusion was another significant problem for our patient and teeth extractions were necessary. Otherwise, she is able-bodied and lives a normal life.

Chronic facial nerve palsy due to compression of the facial nerve in a patient with Pyle's disease represents an unusual novelty, with a strong clinical impact, especially regarding the management and the prognosis. Furthermore, this case delineates the clinical spectrum and phenotype of such a rare clinical entity.

Compliance with ethical standards

Conflict of interest The authors declare that they have no conflict of interest.

Open Access This article is distributed under the terms of the Creative Commons Attribution 4.0 International License (<http://creativecommons.org/licenses/by/4.0/>), which permits unrestricted use, distribution, and reproduction in any medium, provided you give appropriate credit to the original author(s) and the source, provide a link to the Creative Commons license, and indicate if changes were made.

References

1. Pyle E (1931) A case of unusual bone development. *J Bone Joint Surg Am* 13:874–876
2. Davies RW, Hall CM, Apley AG (1985) *Atlas of skeletal dysplasias*. Churchill Livingstone, New York
3. Bakwin H, Krida A (1937) Familial metaphyseal dysplasia. *Am J Dis Child* 53:1521–1527
4. Kim SR, Han YS (2013) Craniometaphyseal dysplasia. *Arch Plast Surg* 40:157–159
5. Gupta N, Kabra M, Das CJ, Gupta A (2008) Pyle metaphyseal dysplasia. *Indian Pediatr* 45:323–325

6. Raad MS, Beighton P (1978) Autosomal recessive inheritance of metaphyseal dysplasia (Pyle disease). *Clin Genet* 14:251–256
7. Heselson NG, Raad MS, Hamersma H, Cremin BJ, Beighton P (1979) The radiological manifestations of metaphyseal dysplasia (Pyle disease). *Br J Radiol* 52:431–440
8. Beighton P (1987) Metaphyseal dysplasia. *J Med Genet* 24:321–324
9. Hu Y, Chen IP, de Almeida S, Tiziani V, Do Amaral SM, Gowrishankar K, Passos-Bueno MR, Reichenberger EJ (2013) A novel autosomal recessive GJA1 missense mutation linked to craniometaphyseal dysplasia. *Plos One* 8:e73576
10. Gorlin RJ, Koszalka MF, Spranger J (1970) Pyle's disease (familial metaphyseal dysplasia): a presentation of two cases and argument for its separation from craniometaphyseal dysplasia. *J Bone Joint Surg Am* 52:347–354
11. Faden M, Krakow D, Ezgu F, Rimoin D, Lachman R (2009) The Erlenmeyer flask bone deformity in the skeletal dysplasias. *Am J Med Genet A* 149A:1334–1345
12. Beighton P (1995) Craniometaphyseal dysplasia (CMD), autosomal dominant form. *J Med Genet* 32:370–374