View metadata, citation and similar papers at core.ac.uk
brought to you by CORE
provided by AIR Universita degli studi di Milano

1 http://dx.doi.org/10.1016/j.vetimm.2017.06.006

2

3 **Widespread extrahepatic expression of acute-phase proteins in healthy chicken (*Gallus gallus*)**
4 **tissues**

5 Andreia T. Marques [a,*], Laura Nordio [a], Cristina Lecchi [a], Guido Grilli [a], Chiara Giudice [a], Fabrizio
6 Ceciliani [a]

7 [a] *Università degli Studi di Milano, Department of Veterinary Medicine, Via Celoria 10, 20133*
8 *Milano, Italy.*

9

10 * Corresponding author:

11 Andreia T. Marques
12 Department of Veterinary Medicine – Università degli Studi di Milano,
13 Via Celoria, 10 - 20133 Milan (Italy).
14 E-mail address: andreia.tomas@unimi.it
15 Tel.: + 39 3291545829

Abstract

Acute phase proteins (APP) are plasma proteins that can modify their expression in response to inflammation caused by tissue injury, infections, immunological disorders or stress. Although APP are produced mainly in liver, extrahepatic production has also been described. As a prerequisite to get insight the expression of APP in chicken during diseases, this study investigated the presence of five APP, including alpha1-acid glycoprotein (AGP), Serum Amyloid A (SAA), PIT54, C-Reactive protein (CRP) and Ovotransferrin (OVT) in twenty tissues collected from healthy chicken (*Gallus gallus*) by quantitative Real Time PCR and immunohistochemistry. As expected, APP gene abundance was higher in liver compared with other tissues. The mRNA coding for CRP, OVT and SAA was detected in all analyzed tissues with a higher expression in gastrointestinal tract, respiratory and lymphatic samples. SAA expression was particularly high in cecal tonsil, lung, spleen and Meckel's diverticulum, whereas OVT in lung, bursa of Fabricius and pancreas. AGP and PIT54 mRNA expression were detected in all tissues but at negligible levels. Immunohistochemical expression of AGP and OVT was variably detected in different organs, being identified in endothelium of every tissue. Positive cells were present in the epithelium of the mucosal layer of gastrointestinal tract and kidney. Lung and central nervous system stained for both proteins. No positive staining was detected in lymphoid tissues and muscle. These results suggest that most tissues can express different amount of APP even in healthy conditions and are therefore capable to mount a local acute phase reaction.

Keywords: acute phase proteins; animal welfare; chicken; extrahepatic expression; *Gallus gallus*

Introduction

Acute phase proteins (APP) are plasma proteins whose concentration is increased in the frame of the systemic response to inflammation caused by physical trauma, microbial infections, immunological disorders, neoplasia, or stress (Gabay and Kushner, 1999). From a diagnostic perspective, the increased concentrations of APP are meaningful as nonspecific biomarkers in the assessment of animal welfare (Murata et al., 2004).

APP may provide a similar use for poultry disease diagnostics. In chicken, at least five proteins, namely Alpha1-acid Glycoprotein (AGP), Serum Amyloid A (SAA), PIT54, Ovotrasferrin (OVT) and C-Reactive Protein (CRP) were found to be differentially expressed during diseases or stress (O'Reilly and Eckersall, 2014).

Elevated serum AGP levels have been observed in chickens infected with bacterial or viral pathogens (Inoue et al., 1997; Takahashi et al., 1998). SAA was overexpressed in broilers infected with *S. aureus* (Chamanza et al., 1999) and in chickens infected with Infectious Bronchitis Virus (IBV) (Asasi et al., 2013). PIT54 has been associated with *S. gallinarium* and *S. aureus* infections (Garcia et al., 2009), *E. coli* and *E. tenella* infections (Georgieva et al., 2010) and IBV infections (Asasi et al., 2013). CRP has been identified in birds after bacterial and viral infection (Patterson and Mora, 1964; Rauber et al., 2014; Seifi et al., 2014). Chickens infected with *Staphylococcus* spp., *E. coli* or parasites as *E. maxima* and *E. tenella* showed a significant increase in the levels of serum OVT (Chamanza et al., 1999; Rath et al., 2009). OVT concentrations were also higher when chickens were challenged with LPS (Horrocks et al., 2011; Koppenol et al., 2015).

Although liver is considered as the major source of APP, they can also be synthesized in other tissues and organs (Schrodl et al., 2016), even in healthy conditions. Extrahepatic expression of some APP has been previously described in farm animals such as SAA in cattle and horses (Berg et al., 2011; Lecchi et al., 2012), Hp in cattle (Dilda et al., 2012; Lecchi et al., 2012), AGP in cattle (Lecchi et al., 2009; Rahman et al., 2015). No information about the extrahepatic expression in poultry is presently available. The aim of the present study was to bridge this gap by investigating the distribution pattern of the five major APP in twenty tissues collected from six healthy chicken. The mRNA abundance was measured by quantitative PCR and the location on the protein was confirmed by immunohistochemistry where antibodies were available.

66 **Material and methods**

67 *Tissue collection and preservation*

68 The samples were collected during routinely slaughtering procedures from six healthy
69 hybrid ROSS 708 female broilers, 55 days old (Table 1). The clinical status of the animals was
70 assessed by ante- and post-mortem inspection.

71 Portions of each tissue were removed immediately after slaughtering, preserved in RNAlater
72 (Sigma–Aldrich) or frozen into liquid nitrogen and afterwards stored at −80ºC before RNA
73 extraction. Adipose tissue was stored without previous immersion in RNAlater. Samples for
74 immunohistochemistry analysis were fixed in 10% buffered formalin.

75 *Qualitative and quantitative mRNA expression*

76 Total RNA was extracted using QIAzol lysis reagent according to the manufacturer's
77 protocol (Qiagen) and treated with DNase I (Thermo Fisher Scientific, Fermentas). Total RNA was
78 quantified using a NanoDrop ND-1000 UV–vis spectrophotometer. Reverse transcription was
79 carried out with 1 µg RNA using the iScript cDNA Synthesis Kit (BioRad). The cDNA was used as
80 template for PCRs.

81 Qualitative PCR was performed in 10 µL final volume containing 1x buffer, 1.5 mM $MgCl_2$,
82 0.2 mM each deoxynucleotide triphosphate (dNTP), 1 µM each primer and 0.025 U Taq polymerase
83 (LeGene Biosciences). PCR conditions were 35 cycles of 94ºC for 30 s, 60ºC for 30 s and 72ºC for
84 45 s (Eppendorf Mastercycler). PCR products were visualized on 1.6% agarose gel stained with
85 ethidium bromide. The same primers were used in qualitative and quantitative PCR (Table 2).

86 Quantitative real time PCR (qPCR) was performed using 12 µL Eva Green Supermix
87 (BioRad), 250 nM AGP and PIT54, 300 nM SAA, CRP and OVT and 400 nM GAPDH, YWHAZ
88 and RPL4, using Eco Real-Time PCR System (Illumina). GAPDH, RPL4 and YWHAZ were
89 selected as reference genes based on previous studies and literature (Yang et al., 2013; Yue et al.,
90 2010). In order to evaluate the PCR efficiency using a relative standard curve, series of dilution
91 were prepared by performing fourfold serial dilution starting from the pooled sample composed by
92 a liver cDNA mix from six animals. Each sample was tested in duplicate. Non-reverse transcribed
93 controls were performed by omitting reverse transcription and no template controls were conducted
94 by adding nuclease free water. The thermal profile used (95°C for 10 min, 40 cycles of 95°C for 10
95 s and 60°C for 30 s; for melting curve construction, 55°C for 15 s and 80 cycles starting to 55°C
96 and increasing 0.5°C each 10 s) was the same for each target gene. The MIQE guidelines were

97 followed (Bustin et al., 2009). For all genes studied, the standard curves derived from serial dilution
98 of pooled sample gave correlation coefficients (R^2) greater than 0.990 and efficiencies greater than
99 94%. Results were compared using the comparative $^{\Delta\text{-}\Delta}$ Cq method.

100 *Western blotting validation of cross-reactivity of polyclonal anti-boAGP antibody*

101 Chicken and bovine serum were separated on a 12% sodium dodecyl sulphate
102 polyacrylamide gel electrophoresis (SDS–PAGE) and blotted onto nitrocellulose membrane. Before
103 gel separation, 1 µl ß-mercaptoethanol (Sigma Aldrich) was added to each sample. Immunolabeling
104 was performed using a rabbit polyclonal anti-bovine AGP (anti-boAGP) (Ceciliani et al., 2007) as
105 primary antibody (1:4000 dilution for 1 h min at RT), while an anti-rabbit IgG labelled with
106 peroxidase (Vector Laboratories) was used as secondary antibody (1:4000 dilution for 45 min at
107 RT). Both antibodies were diluted using Roti®-Block (Carl Roth). Immunoreactive bands were
108 visualized by enhanced chemiluminescence (ECL) using Immobilon Western Chemiluminescent
109 HRP Substrate (Millipore). In order to further assess the specificity of the antibody for chicken
110 protein, Western blotting experiments were repeated after overnight incubation of the anti-boAGP
111 with purified bovine AGP using a 1:1 molar ratio, in order to block every anti-AGP specific
112 reactive sites and to detect any possible non-specific reactions. The solution was then utilized as
113 primary antibody for immunohistochemistry. Bovine serum was used as positive control.

114 *Immunohistochemistry*

115 The immunolocalization was carried out as previously described (Rahman et al., 2015).
116 Formalin-fixed tissue specimens were routinely processed for histology and paraffin embedded.
117 Sections of 5 µm thick were obtained from paraffin blocks and mounted on poly-lysine-coated
118 slides. The sections were then deparaffinized in xylene and rehydrated through a descending series
119 of ethanol concentrations.

120 The endogenous peroxidase activity was blocked with 0.3% H_2O_2 in methanol for 30 min.
121 Antigen retrieval was performed by heating the slides in citrate buffer solution (pH=6.5) in a water
122 bath at 95°C for 30 min. The sections were cooled for 40 min at RT and then rinsed in Tris buffered
123 saline (TBS). The slides were therefore incubated for 20 min at RT with normal goat serum (1:70)
124 to block any nonspecific protein binding. Sections were incubated at 4°C overnight in a humidified
125 chamber with the two primary antibodies anti-boAGP, 1:200 (Ceciliani et al., 2007) and rabbit
126 polyclonal anti-chicken OVT, 1:800 (My BioSource, San Diego, CA, USA, Catalog nr. MBS71
127 5799).

128 The sections were then rinsed in TBS for 3 times of 3 min each and then incubated with
129 PolyView mouse/rabbit nanopolymer detection reagents (Enzo Life Sciences, Inc.) for 20 min at
130 RT. After three washes in TBS, the chromogen 3-amino-9-ethylcarbazole (AEC) (Vector
131 Laboratories) was applied for 20 min and, after rinsing in tap water, slides were counterstained with
132 Mayer’s haematoxylin (Diapath srl) for 2 min. Slides were therefore rinsed in tap water for 5 min,
133 dried in a stove at 45°C for 12 h and therefore mounted in aqueous mounting agent (Aquatex,
134 Merck). Immunohistochemical staining was evaluated and semi-quantitatively scored as mild,
135 moderate or intense.

136 Histological sections of liver served as positive controls. Additionally, paraffin embedded
137 samples of oviduct from normal hens were retrieved from the departmental archives and served as
138 positive controls for OVT. Negative controls were prepared by replacing the respective primary
139 antibody with normal rabbit IgG (Santa Cruz Biotechnology, Inc.).

140 *Statistical analysis*

141 Statistical analysis was performed using XLSTAT for Windows (Addinsoft), mean and
142 standard error of the mean (SEM) values were calculated.

143 **Results**

144 *Detection and measurement of acute phase protein mRNA abundance in chicken tissues*

145 In a preliminary set of experiments, the primers quality was assessed by qualitative PCR.
146 Gene specific amplification was confirmed by a single band with the expected size in agarose gel
147 electrophoresis as showed in Fig. 1 of supplemental material, and confirmed by a single peak in
148 melt-curve analysis by qPCR.

149 qPCR was used to quantify extrahepatic expression of AGP, SAA, PIT54, CRP and OVT in
150 the tissues listed in Table 1. Liver was used as reference tissue (mRNA expression=1) (Table 3).

151 mRNA coding for SAA, CRP and OVT was detected in all tissues analyzed, although its
152 concentration appeared to vary considerably between different tissues (Fig. 1). Its amounts ranged
153 from 0.002 to 0.72, 0.001 to 0.06 and 0.003 to 0.26, respectively, as compared to liver, with cecal
154 tonsil and lung having the highest concentration. SAA mRNA expression was higher in cecal tonsil,
155 lung, spleen, Meckel's diverticulum, pericardial adipose tissue and mucosa of gizzard (0.72, 0.69,
156 0.26, 0.21, 0.13 and 0.12, respectively). CRP mRNA expression was high just in brain and visceral
157 adipose tissue (0.06 and 0.03, respectively). OVT was more expressed in lung, followed by
158 pericardial adipose tissue and bursa of Fabricius (0.26, 0.19 and 0.13, respectively), whereas brain,
159 cerebellum, pancreas, visceral adipose tissue and subcutaneous adipose tissue showed around 0.10
160 mRNA expression.

161 Expression of AGP and PIT54 was negligible as compared to liver (from 0.0001 to 0.001).
162 Nonetheless, both APP were detected in all the tissues.

163

164 *Localization of acute phase proteins in chicken tissues by immunohistochemistry*

165 To the best of our knowledge, no antibodies specific for chicken CRP, PIT54 and SAA has
166 been reported so far in literature. Therefore, histological immunolocalization was carried out only
167 for OVT, by using a commercially available antibody, and AGP, by using the anti-boAGP that was
168 shown as cross-reacting with a most prominent band with a molecular weight (MW) of 55–65 kDa
169 in serum (Fig. 2, Supplemental). In order to assess whether the reactive bands were related to AGP,
170 blocking of the anti-boAGP specific sites was carried out by incubating an aliquot of antibody with
171 purified bovine AGP. The mixture was then utilized as primary antibody on Western blotting
172 membrane. Chicken serum did not show any reactive band after reaction with anti-boAGP

173 polyclonal antibody incubated with purified AGP (Fig. 2, Supplemental), thus confirming that the
174 bands were derived from AGP. The results indicated that anti-boAGP monoclonal antibody (a)
175 specifically reacts with bovine and chicken plasma and (b) does not react with other proteins in
176 bovine and chicken plasma.

177 Immunohistochemical expression of AGP and OVT was variably detected in tested tissues,
178 with similar pattern of expression for both markers (Fig. 2 and 3). Detailed results are given in
179 Table 4. The presence of AGP and OVT proteins was also clearly identified in endothelium of
180 every tissue, confirming they are circulating proteins that can easily reach any tissue by
181 bloodstream. At immunohistochemical examination, liver and oviduct were used as positive
182 controls and stained for AGP and both AGP and OVT, respectively.

183 Briefly, multifocal positivity was detected in adipose and connective tissue for both AGP
184 and OVT. Scattered positive cells, for both markers, were variably present in the epithelium of the
185 mucosal layer of organs of the gastrointestinal tract (crop, mucosa of proventriculus, duodenum,
186 caecum and Meckel's diverticulum). In the liver, hepatocytes were mildly and diffusely positive,
187 whereas ductal epithelium exhibited intense multifocal granular intracytoplasmic positivity, as also
188 seen in kidney tubular epithelium. Pancreatic islets were intensively positive but acini always
189 negative. Lung was diffusely positive in its different anatomic regions. Central nervous tissue was
190 multifocally positive according to different areas. No positive staining was detected in lymphoid
191 tissues (thymus, intestinal Peyer's patches, bursa of Fabricius, spleen) and muscle.

192 **Discussion**

193 The present study reports for the first time the extrahepatic expression of five APP, namely
194 AGP, SAA, PIT54, CRP and OVT, in 20 tissues collected from healthy chicken. Where antibodies
195 were commercially available, protein localization was also determined by immunohistochemical
196 studies. Acute phase proteins mRNA was detected in all tissues included in this experiment,
197 although liver was confirmed to be the main source of APP. Extrahepatic production of APP
198 mRNA was found to be particularly abundant in the gastrointestinal tract, lymphatic system and
199 lung.

200 Among the five APP, SAA mRNA was the most abundantly expressed. SAA is a major APP
201 in vertebrates and can increase its concentration up to 1000-fold as response to a stimuli (Gabay and
202 Kushner, 1999). SAA belongs to a family of apolipoproteins that are incorporated into high-density
203 lipoprotein to be afterward released into the circulation (Benditt and Eriksen, 1977). In mammals,
204 multiple SAA genes have been described (Uhlar and Whitehead, 1999; Upragarin et al., 2005). In
205 chickens, on the other hand, only one SAA gene has been identified so far (Ovelgönne et al., 2001).
206 SAA exhibits significant immunological activity being chemotactic for neutrophils and mast cells,
207 and takes part to the so called cytokine-serum amyloid A-chemokine network (De Buck et al.,
208 2016). In humans, SAA can act as pathogenic pattern recognition protein by opsonizing Gram-
209 negative bacteria, increasing meanwhile macrophages and neutrophil phagocytosis (Shah et al.,
210 2006). Furthermore, SAA can activate the inflammasome cascade (Eklund et al., 2012). Given the
211 background of its immune-modulatory activity, it is not surprising that the extrahepatic tissues
212 where SAA was found to be mostly expressed were those related to immune defenses, such as for
213 example cecal tonsils, in which SAA mRNA abundance almost equals the amount produced by
214 liver (72%). This finding supports the hypothesis that cecal tonsil, which is the major lymphoid
215 district within the gut-associated lymphoid tissue (GALT) (Yun et al., 2000), is the second main
216 source of SAA in chicken. Spleen was the other tissue where SAA was found to be abundantly
217 expressed (26% as compared with liver), in agreement with previous findings reporting splenic
218 expression of SAA in chickens orally infected with *S. enteritidis* (Matulova et al., 2012) and *A. galli*
219 (Dalgaard et al., 2015). The mRNA abundance of SAA in the cecal tonsil and spleen tissues
220 confirms in chicken that, as has been demonstrated in humans and laboratory rodents, SAA is also
221 involved in the development of adaptive immunity, as shown by its capability to overexpress IL-
222 17A and IL-17F from CD4+ T cells (Ather et al., 2011; 2013). This hypothesis is also supported by
223 the finding of SAA mRNA in Meckel's diverticulum, which is regarded as a fully mature lymphoid
224 tissue in chicken (Casteleyn et al., 2010). SAA mRNA expression was also detected in pancreas, in

225 a similar way already reported by Lecchi et al. (2012) and, for the first time, in gizzard's mucosa,
226 which is a part of the digestive tract of birds. The potential presence of SAA in this district is
227 interesting, since provides the evidence that also locally produced innate-immunity related proteins
228 can protect the mucosa of the mechanical stomach of poultry. The last tissue where SAA was highly
229 expressed was lung (60% as compared with liver). Respiratory system provides the second main
230 entrance for many pathogens in mammals as well as in avian species in birds (Smiałek et al., 2011).
231 The finding of SAA expression in lung is consistent with what has been recently reported about
232 lung and spleen SAA overexpression in chickens experimentally challenged with after H5N1
233 influenza virus (Burggraaf et al., 2014).

234 Beside SAA, also OVT was heavily expressed in lungs (26% as compared to liver). The
235 product of expression, namely the OVT protein, was also detected at the protein level by
236 immunohistochemistry, identifying lungs as another important source of APP in chicken.
237 Ovotransferrin provides an useful biomarker of inflammatory diseases in chicken (Rath et al.,
238 2009), but no information about its extrahepatic expression was available before the present study.
239 The high level of expression of OVT in lungs may also explain the early appearance of this protein
240 in serum after experimental challenging with avian influenza virus (Sylte and Suarez, 2012).
241 Ovotransferrin is a multi-functional protein with a major role in avian natural immunity (Giansanti
242 et al., 2012). It was shown that OVT could permeate *E. coli* outer membrane, accessing to their
243 inner membrane and causing ion leakage inside bacteria, eventually driving to the uncoupling the
244 respiratory-dependent energy production (Aguilera et al., 2003). Consistently with its immune-
245 related function, OVT mRNA was found expressed also in bursa of Fabricius (13% as compared
246 with liver), which is a central lymphoid organ for B cells production and lymphocyte maturation
247 (Ratcliffe, 2002). On the background of its distribution along the mucosa and the immune districts
248 associated to gastro enteric system, we may therefore speculate that OVT may contribute to the first
249 line of defense against invading pathogens. High expression of OVT was also detected on pancreas
250 (11%), pericardial adipose tissue (19%) and brain (11%). Its identification in brain suggests that
251 OVT may fulfill its activity of iron-binding uptake (Taylor and Morgan, 1991) also in chicken
252 central nervous system. We may also not rule out the possibility that one of OVT function in brain
253 includes the scavenging of iron radical in order to protect neural cells from reactive oxygen species
254 damages. The physiological role of OVT in pancreas remains elusive.

255 CRP mRNA was found to be moderately expressed in brain and visceral adipose tissue (6%
256 and 3% as compared to liver, respectively). CRP has the ability to bind directly to necrotic cells,
257 cellular debris and polysaccharides on bacteria, fungi, and parasites, thus acting as an opsonin. In as

258 such, CRP activates the complement system when bound to one of its ligands and binds to
259 phagocytic cells, modulating both humoral and cellular components of inflammation (Petersen et
260 al., 2004). In humans, CRP overespression in brain and adipose tissue is associated to brain
261 diseases, or metabolic disorders related to inflamed adipose tissue, respectively (Brooks et al., 2010;
262 Islam, 2016). The biological significance of CRP expression in these two tissues in chickens has yet
263 to be elucidated.

264 Although detected in all tissues included in this studies, the extrahepatic mRNA expression
265 of AGP and PIT54 was found to be negligible as compared to liver (<0.01). For what concerns
266 AGP, these findings look somehow contradictory if compared with immunohistochemistry result,
267 since the presence of the protein was demonstrated in many tissues. This result can be partially
268 explained by the long half-life of AGP after its synthesis (Ceciliani and Pocacqua, 2007). It cannot
269 also be ruled out the possibility that the protein found in the tissues also derive, at least partially,
270 from the liver and carried out to tissues via blood circulation.

271 In conclusion, the data presented here demonstrated that the five acute phase proteins AGP,
272 SAA, PIT54, CRP and OVT, are constitutively expressed in all chicken tissues even in absence of a
273 systemic acute phase response. The APP mRNA abundance of SAA and OVT was found to be
274 higher in three systems, namely respiratory, gastrointestinal and lymphoid system. The results
275 presented in this study suggest the hypothesis that extrahepatic APP, in particular those produced at
276 mucosal levels, might play important roles in the innate and adaptive immunity by providing the
277 first line of defense against pathogens or locally modulating the inflammation.

278 Further research is needed to investigate the relationship between local and systemic
279 reactions and to determine the significance of its local production in avian species. Understanding
280 where APP are produced and secreted is the first step for their proper utilization as biomarkers
281 during diseases.

282 **Conflict of interest statement**

283 We wish to confirm that there are no known conflicts of interest associated with this
284 publication and there has been no significant financial support for this work that could have
285 influenced its outcome. Moreover, none of the authors has any financial or personal relationships
286 that could inappropriately influence or bias the content of the paper.

287

288 **Acknowledgements**

289 The authors hereby acknowledge Helena Ariño-Bassols for her valuable contribution in
290 carrying out qPCR and extend our gratitude towards Dr. Marco Colombo for his assistance on
291 image editing.

292

293 **References**

294 Aguilera, O., Quiros, L.M., Fierro, J.F., 2003. Transferrins selectively cause ion efflux
295 through bacterial and artificial membranes. FEBS Lett. 548, 5-10.

296 Asasi, K., Mohammadi, A., Boroomand, Z., Hosseinian, S.A., Nazifi, S., 2013. Changes of
297 several acute phase factors in broiler chickens in response to infectious bronchitis virus infection.
298 Poult Sci. 92, 1989-1996.

299 Ather, J.L., Ckless, K., Martin, R., Foley, K.L., Suratt, B.T., Boyson, J.E., Fitzgerald, K.A.,
300 Flavell, R.A., Eisenbarth, S.C., Poynter, M.E., 2011. Serum amyloid A activates the NLRP3
301 inflammasome and promotes Th17 allergic asthma in mice. J Immunol. 187, 64-73.

302 Ather, J.L., Fortner, K.A., Budd, R.C., Anathy, V., Poynter, M.E., 2013. Serum amyloid A
303 inhibits dendritic cell apoptosis to induce glucocorticoid resistance in CD4(+) T cells. Cell Death
304 Dis. 4, e786.

305 Benditt, E.P., Eriksen, N., 1977. Amyloid protein SAA is associated with high density
306 lipoprotein from human serum. Proc Natl Acad Sci U S A. 74, 4025-4028.

307 Berg, L.C., Thomsen, P.D., Andersen, P.H., Jensen, H.E., Jacobsen, S., 2011. Serum
308 amyloid A is expressed in histologically normal tissues from horses and cattle. Vet Immunol
309 Immunopathol. 144, 155-159.

310 Brooks, G.C., Blaha, M.J., Blumenthal, R.S., 2010. Relation of C-reactive protein to
311 abdominal adiposity. Am J Cardiol. 106, 56-61.

312 Burggraaf, S., Karpala, A.J., Bingham, J., Lowther, S., Selleck, P., Kimpton, W., Bean,
313 A.G., 2014. H5N1 infection causes rapid mortality and high cytokine levels in chickens compared
314 to ducks. Virus Res. 185, 23-31.

315 Bustin, S.A., Benes, V., Garson, J.A., Hellemans, J., Huggett, J., Kubista, M., Mueller, R.,
316 Nolan, T., Pfaffl, M.W., Shipley, G.L., Vandesompele, J., Wittwer, C.T., 2009. The MIQE
317 guidelines: minimum information for publication of quantitative real-time PCR experiments. Clin
318 Chem. 55, 611-622.

319 Casteleyn, C., Doom, M., Lambrechts, E., Van den Broeck, W., Simoens, P., Cornillie, P.,
320 2010. Locations of gut-associated lymphoid tissue in the 3-month-old chicken: a review. Avian
321 Pathol. 39, 143-150.

322 Ceciliani, F., Pocacqua, V., Miranda-Ribera, A., Bronzo, V., Lecchi, C., Sartorelli, P., 2007. 323 Alpha(1)-acid glycoprotein modulates apoptosis in bovine monocytes. Vet Immunol Immunopathol. 324 116, 145-152.

325 Ceciliani, F., Pocacqua, V., 2007. The acute phase protein alpha1-acid glycoprotein: a 326 model for altered glycosylation during diseases. Curr Protein Pept Sci. 8, 91-108.

327 Chamanza, R., Toussaint, M.J., van Ederen, A.M., van Veen, L., Hulskamp-Koch, C., Fabri, 328 T.H., 1999. Serum amyloid A and transferrin in chicken. A preliminary investigation of using 329 acute-phase variables to assess diseases in chickens. Vet Q. 21, 158-162.

330 Dalgaard, T.S., Skovgaard, K., Norup, L.R., Pleidrup, J., Permin, A., Schou, T.W., 331 Vadekær, D.F., Jungersen, G., Juul-Madsen, H.R., 2015. Immune gene expression in the spleen of 332 chickens experimentally infected with Ascaridia galli. Vet Immunol Immunopathol. 164, 79-86.

333 De Buck, M., Gouwy, M., Wang, J.M., Van Snick, J., Proost, P., Struyf, S., Van Damme, J., 334 2016. The cytokine-serum amyloid A-chemokine network. Cytokine Growth Factor Rev. 30, 55-69.

335 Dilda, F., Pisani, L.F., Rahman, M.M., Modina, S., Tessaro, I., Sartorelli, P., Ceciliani, F., 336 Lecchi, C., 2012. Distribution of acute phase proteins in the bovine forestomachs and abomasum. 337 Vet J. 192, 101-105.

338 Eklund, K.K., Niemi, K., Kovanen, P.T., 2012. Immune functions of serum amyloid A. Crit 339 Rev Immunol. 32, 335-348.

340 Gabay, C., Kushner, I., 1999. Acute-phase proteins and other systemic responses to 341 inflammation. N Engl J Med. 340, 448-454.

342 Garcia, K.O., Berchieri Junior, A., Santana, A.M., Freitas Neto, O.C., Fagliari, J.J., 2009. 343 Experimental infection of commercial layers using a Salmonella enterica serovar Gallinarum strain: 344 leukogram and serum acute-phase protein concentrations. Braz. J. Poult. Sci. 11, 263-270.

345 Georgieva, T.M., Koinarski, V.N., Urumova, V.S., Marutsov, P.D., Christov, T.T., Nikolov, 346 J., Chaprazov, T., Walshe, K., Karov, R.S., Georgiev, I.P., Koinarski, Z.V., 2010. Effects of 347 Escherichia coli infection and Eimeria tenella invasion on blood concentrations of some positive 348 acute phase proteins (haptoglobin (PIT 54), fibrinogen and ceruloplasmin) in chickens. Rev. Med. 349 Vet. 161, 84-89.

350 Giansanti, F., Leboffe, L., Pitari, G., Ippoliti, R., Antonini, G., 2012. Physiological role of
351 ovotransferrin. Biochim Biophys Acta. 1820, 218-125.

352 Horrocks, N.P.C., Tieleman, B.I., Matson KD, 2011. A simple assay for measurement of
353 ovotransferrin - a marker of inflammation and infection in birds. Methods Ecol. Evol. 2, 518-526.

354 Inoue, M., Satoh, W., Murakami, H., 1997. Plasma alpha 1-acid glycoprotein in chickens
355 infected with infectious bursal disease virus. Avian Dis. 41, 164-170.

356 Islam, M.T., 2017. Oxidative stress and mitochondrial dysfunction-linked neurodegenerative
357 disorders. Neurol Res. 39, 73-82.

358 Koppenol, A., Everaert, N., Buyse, J., Delezie, E., 2015. Challenge with lipopolysaccharides
359 or Freund’s adjuvant? What is the best option to trigger acute phase protein production in broilers?
360 Res Vet Sci. 99, 96-98.

361 Lecchi, C., Avallone, G., Giurovich, M., Roccabianca, P., Ceciliani, F., 2009. Extra hepatic
362 expression of the acute phase protein alpha 1-acid glycoprotein in normal bovine tissues. Vet J. 180,
363 256-258.

364 Lecchi, C., Dilda, F., Sartorelli, P., Ceciliani, F., 2012. Widespread expression of SAA and
365 Hp RNA in bovine tissues after evaluation of suitable reference genes. Vet Immunol
366 Immunopathol. 145, 556-562.

367 Marques, A.T., Lecchi, C., Grilli, G., Giudice, C., Nodari, S.R., Vinco, L.J., Ceciliani, F.,
368 2016. The effect of transport stress on turkey (Meleagris gallopavo) liver acute phase proteins gene
369 expression. Res Vet Sci. 104, 92-95.

370 Matulova, M., Rajova, J., Vlasatikova, L., Volf, J., Stepanova, H., Havlickova, H., Sisak, F.,
371 Rychlik, I., 2012. Characterization of chicken spleen transcriptome after infection with Salmonella
372 enterica serovar Enteritidis. PLoS One. 7, e48101.

373 Murata, H., Shimada, N., Yoshioka, M., 2004. Current research on acute phase proteins in
374 veterinary diagnosis: an overview. Vet J. 168, 28-40.

375 O'Reilly, E.L., Eckersall, P.D., 2014. Acute phase proteins: a review of their function,
376 behaviour and measurement in chickens. Worlds Poult. Sci. J. 70, 27-44.

377 Ovelgönne, J.H., Landman, W.J., Gruys, E., Gielkens, A.L., Peeters, B.P., 2001. Identical
378 amyloid precursor proteins in two breeds of chickens which differ in susceptibility to develop
379 amyloid arthropathy. Amyloid. 8, 41-51.

380 Patterson, L.T., Mora, E.C., 1964. Occurrence of a substance analogous to C-reactive
381 protein in the blood of the domestic fowl. Tex Rep Biol Med. 22, 716-721.

382 Petersen, H.H., Nielsen, J.P., Heegaard, P.M., 2004. Application of acute phase protein
383 measurements in veterinary clinical chemistry. Vet Res. 35, 163-187.

384 Rahman, M.M., Lecchi, C., Sauerwein, H., Mielenz, M., Häußler, S., Restelli, L., Giudice,
385 C., Ceciliani, F., 2015. Expression of α1-acid glycoprotein and lipopolysaccharide binding protein
386 in visceral and subcutaneous adipose tissue of dairy cattle. Vet J. 203, 223-227.

387 Ratcliffe, M.J., 2002. B cell development in gut associated lymphoid tissues. Vet Immunol
388 Immunopathol. 87, 337-340.

389 Rath, N.C., Anthony, N.B., Kannan, L., Huff, W.E., Huff, G.R., Chapman, H.D., Erf, G.F.,
390 Wakenell, P., 2009. Serum ovotransferrin as a biomarker of inflammatory diseases in chickens.
391 Poult Sci. 88, 2069-2074.

392 Rauber, R.H., Perlin, V.J., Fin, C.D., Mallmann, A.L., Miranda, D.P., Giacomini, L.Z.,
393 Nascimento, V.P.D., 2014. Interference of Salmonella typhimurium lipopolysaccharide on
394 performance and biological parameters of broiler chickens. Braz. J. Poult. Sci. 16, 77-81.

395 Schrödl, W., Büchler, R., Wendler, S., Reinhold, P., Muckova, P., Reindl, J., Rhode, H.,
396 2016. Acute phase proteins as promising biomarkers: Perspectives and limitations for human and
397 veterinary medicine. Proteomics Clin Appl. 10, 1077-1092.

398 Shah, C., Hari-Dass, R., Raynes, J.G., 2006. Serum amyloid A is an innate immune opsonin
399 for Gram-negative bacteria. Blood. 108, 1751-1757.

400 Seifi, S., Samakkhah, A.S.H., Fard, A.K., 2014. Acute phase response in experimentally
401 infected broilers with avian infectious bronchitis virus serotype 4/91. J Hellenic Vet Med Soc. 65,
402 17-22.

403 Smiałek, M., Tykałowski, B., Stenzel, T., Koncicki, A., 2011. Local immunity of the
404 respiratory mucosal system in chickens and turkeys. Pol J Vet Sci. 14, 291-297.

405 Sylte, M.J., Suarez, D.L., 2012. Vaccination and acute phase mediator production in
406 chickens challenged with low pathogenic avian influenza virus; novel markers for vaccine efficacy?
407 Vaccine. 30, 3097-3105.

408 Takahashi, K., Miyake, N., Ohta, T., Akiba, Y., Tamura, K., 1998. Changes in plasma alpha
409 1-acid glycoprotein concentration and selected immune response in broiler chickens injected with
410 Escherichia coli lipopolysaccharide. Br Poult Sci. 39, 152-155.

411 Taylor, E.M., Morgan, E.H., 1991. Role of transferrin in iron uptake by the brain: a
412 comparative study. J Comp Physiol B. 161, 521-524.

413 Uhlar, C.M., Whitehead, A.S., 1999. Serum amyloid A, the major vertebrate acute-phase
414 reactant. Eur J Biochem. 265, 501-523.

415 Upragarin, N., Landman, W.J., Gaastra, W., Gruys, E., 2005. Extrahepatic production of
416 acute phase serum amyloid A. Histol Histopathol. 20, 1295-1307.

417 Yang, F., Lei, X., Rodriguez-Palacios, A., Tang, C., Yue, H., 2013. Selection of reference
418 genes for quantitative real-time PCR analysis in chicken embryo fibroblasts infected with avian
419 leukosis virus subgroup J. BMC Res Notes. 6, 402.

420 Yue, H., Lei, X.W., Yang, F.L., Li, M.Y., Tang, C., 2010. Reference gene selection for
421 normalization of PCR analysis in chicken embryo fibroblast infected with H5N1 AIV. Virol Sin.
422 25, 425-431.

423 Yun, C.H., Lillehoj, H.S., Choi, K.D., 2000. Eimeria tenella infection induces local gamma
424 interferon production and intestinal lymphocyte subpopulation changes. Infect Immun. 68, 1282-
425 1288.

426 **Table 1.** Samples list.

Adipose tissue	Subcutaneous adipose tissue Visceral adipose tissue Pericardial adipose tissue	
Muscular system	Pectoral muscle	
Lymphatic system	Thymus Spleen Cecal tonsil Bursa of Fabricius	
Central nervous system	Brain Cerebellum	
Urogenital system	Kidney	
Respiratory system	Lung	
Gastrointestinal tract	Crop	
	Stomach	Mucosa of proventriculus Mucosa of gizzard
	Pancreas	
	Intestine	Duodenum Caecum
	Meckel's diverticulum	
	Liver	

427

428

429 **Table 2.** Sequences of oligonucleotide primers for acute phase proteins and reference genes.

Gene	GenBank	Primer Forward (5'-3')	Primer Reverse (5'-3')	Length (bp)
AGP	NM_204541.2	GGTGTACATCATGGGTGCCT	CGCATGTTTCATTCAGCCTCA	143
SAA	XM_003206257.1	TGCTTCGTGTTGCTCTCCAT	CATGTCCCGGTATGCTCTCC	123
PIT54	XM_003202017	GCCAGTGCAATTTGTTCAGA	TCCCGTAAATCCCAGTTGTC	146
CRP	EU106581.1	ATCCCATGCTCAACTTCACC	CCGACGTAGAAGCGGTACTC	145
OVT	NM_205304.1	AGCCATTGCGAATAATGAGG	ATGGGCTTCAGCTTGTATGG	90
GAPDH	GQ184819.1	GATCCCTTCATCGACCTGAA	ACAGTGCCCTTGAAGTGTCC	77
RPL4	XM_003209573.1	TGTTTGCCCCAACCAAGACT	TCCTCAATGCGGTGACCTTT	136
YWHAZ	XM_003205203.1	TTCCCTTGCAAAAACGGCTT	TTCAGCTTCGTCTCCTTGGG	148

430 SAA, PIT54, CRP, GAPDH, RPL4 and YWHAZ were from Marques et al. (2016). AGP and OVT primers were
431 designed using Primer 3 (http://bioinfo.ut.ee/primer3-0.4.0).

432

433 **Table 3.** Extrahepatic expression of APP ± standard error of the mean (SEM) compared to liver
434 expression values (set to 1). Data shows the mean value of 6 animals.

Tissues	Genes				
	AGP	SAA	PIT54	CRP	OVT
Subcutaneous adipose tissue	5.30E-05 ± 0.0000	7.26E-02 ± 0.0495	9.49E-05 ± 0.0001	6.26E-03 ± 0.0030	6.67E-02 ± 0.0130
Visceral adipose tissue	3.05E-05 ± 0.0000	1.33E-02 ± 0.0033	2.10E-05 ± 0.0000	3.17E-02 ± 0.0197	9.93E-02 ± 0.0503
Pericardial adipose tissue	5.27E-04 ± 0.0005	1.38E-01 ± 0.0310	3.65E-04 ± 0.0003	9.38E-03 ± 0.0030	1.89E-01 ± 0.0330
Pectoral muscle	9.70E-06 ± 0.0000	2.38E-03 ± 0.0010	8.24E-06 ± 0.0000	2.65E-04 ± 0.0002	3.41E-03 ± 0.0009
Thymus	2.05E-05 ± 0.0000	7.09E-02 ± 0.0201	3.27E-04 ± 0.0001	1.91E-03 ± 0.0009	8.55E-03 ± 0.0019
Spleen	8.70E-04 ± 0.0003	2.57E-01 ± 0.0631	9.99E-04 ± 0.0003	1.08E-03 ± 0.0004	1.91E-02 ± 0.0028
Brain	1.23E-04 ± 0.0000	9.32E-03 ± 0.0037	1.45E-04 ± 0.0000	5.90E-02 ± 0.0576	1.08E-01 ± 0.0273
Cerebellum	7.58E-05 ± 0.0000	1.68E-02 ± 0.0070	1.02E-04 ± 0.0000	3.53E-04 ± 0.0001	1.07E-01 ± 0.0330
Kidney	9.67E-04 ± 0.0004	6.56E-02 ± 0.0274	5.59E-04 ± 0.0002	3.69E-03 ± 0.0013	3.44E-02 ± 0.0097
Lung	5.33E-04 ± 0.0003	6.94E-01 ± 0.3031	2.91E-04 ± 0.0002	8.14E-03 ± 0.0033	2.59E-01 ± 0.0676
Crop	3.48E-05 ± 0.0000	3.79E-02 ± 0.0276	4.76E-05 ± 0.0000	2.99E-04 ± 0.0002	1.40E-02 ± 0.0073
Mucosa of proventriculus	3.40E-04 ± 0.0001	1.36E-02 ± 0.0036	2.26E-04 ± 0.0001	7.35E-03 ± 0.0056	2.78E-02 ± 0.0044
Mucosa of gizzard	1.55E-04 ± 0.0001	1.16E-01 ± 0.0507	2.06E-04 ± 0.0002	5.22E-03 ± 0.0020	3.51E-02 ± 0.0103
Pancreas	1.45E-04 ± 0.0001	3.30E-02 ± 0.0117	2.67E-04 ± 0.0001	2.21E-03 ± 0.0010	1.12E-01 ± 0.0253
Duodenum	1.61E-05 ± 0.0000	1.83E-02 ± 0.0068	1.26E-04 ± 0.0001	6.41E-04 ± 0.0003	1.78E-02 ± 0.0135
Meckel's diverticulum	6.61E-06 ± 0.0000	2.06E-01 ± 0.1290	1.34E-05 ± 0.0000	5.44E-03 ± 0.0047	3.13E-02 ± 0.0227
Caecum	1.77E-05 ± 0.0000	2.41E-02 ± 0.0059	7.65E-06 ± 0.0000	5.71E-04 ± 0.0001	8.39E-03 ± 0.0012
Cecal tonsil	5.08E-05 ± 0.0000	7.22E-01 ± 0.2917	1.93E-05 ± 0.0000	8.26E-04 ± 0.0002	4.11E-02 ± 0.0113
Bursa of Fabricius	5.23E-05 ± 0.0000	3.00E-02 ± 0.0134	3.39E-05 ± 0.0000	2.68E-03 ± 0.0013	1.26E-01 ± 0.0280

435

436

437 **Table 4.** Results of the immunohistochemical examination.

Tissue		AGP	OVT
Subcutaneous adipose tissue	**Adipocytes**	+ (intense, with scattered less positive)	+ (multifocal to diffuse intense)
	Connective tissue	+ (multifocal)	+ (multifocal)
Visceral adipose tissue	**Adipocytes**	+ (intense multifocal to diffuse)	+ (multifocal)
	Connective tissue	+ (multifocal)	+ (multifocal)
Pericardial adipose tissue	**Adipocytes**	+ (diffuse)	+ (multifocal)
Pectoral muscle	**Muscular fibers**	Negative	Negative
Thymus	**Lymphocytes**	Negative	Negative
Spleen	**Lymphocytes**	Negative	Negative
Brain	**Neurons**	+ (mild diffuse)	+ (mild diffuse)
	Axons	Negative	Negative
	Choroid plexus	+ (diffuse)	+ (diffuse)
Cerebellum	**White matter**	Negative	Negative
	Granule cell layer, Purkinje cell layer	Negative	Negative
	Molecular layer	+ (mild)	+ (mild)
Kidney	**Tubular epithelium**	+ (multifocal cytoplasmic)	+ (multifocal granular cytoplasmic)
	Glomeruli	Negative	Negative
Lung	**Parabronchi, atria, air capillaries, bronchi**	+	+
Crop	**Epithelium**	stratum corneum: +, stratum lucidum and stratum granulosum: -, stratum spinosum and stratum basale: +	stratum corneum: +, stratum lucidum and stratum granulosum: -, stratum spinosum and stratum basale: +
	Muscle	Negative	Negative
Mucosa of proventriculus	**Mucosal columnar epithelium**	+ (in the basilar zone of the cytoplasm)	+ (in the basilar zone of the cytoplasm)
	Ductal epithelium	+ (faint diffuse)	+ (moderate multifocal)
	Oxynticopeptic cells	+ (faint patchy)	+ (faint patchy)
Mucosa of gizzard	**Epithelium, koilin, muscle**	Negative	Negative
Pancreas	**Islets**	+ (intense)	+ (intense)
	Acini	Negative	Negative
Intestine	**Duodenum, ceacum epithelium, Meckel's diverticulum epithelium**	+ (mild scattered single cells)	+ (mild scattered single cells)
	Lymphoid follicles (GALT, cecal tonsil)	Negative	Negative
Bursa of Fabricius	**Lymphocytes**	Negative	Negative
	Epithelium	+ (mild multifocal)	+ (mild multifocal)
Liver	**Hepatocytes**	+ (faint diffuse)	+ (faint multifocal)
	Ductal epithelium	+ (mild multifocal)	+ (intense multifocal)

438 +/- = mild, + = moderate, ++ = intense

439

440 **Figure 1.** Relative extrahepatic expression of SAA, OVT and CRP in chicken healthy tissues
441 studied by qPCR. Liver was used as reference tissue and data are means ± SEM of six animals.

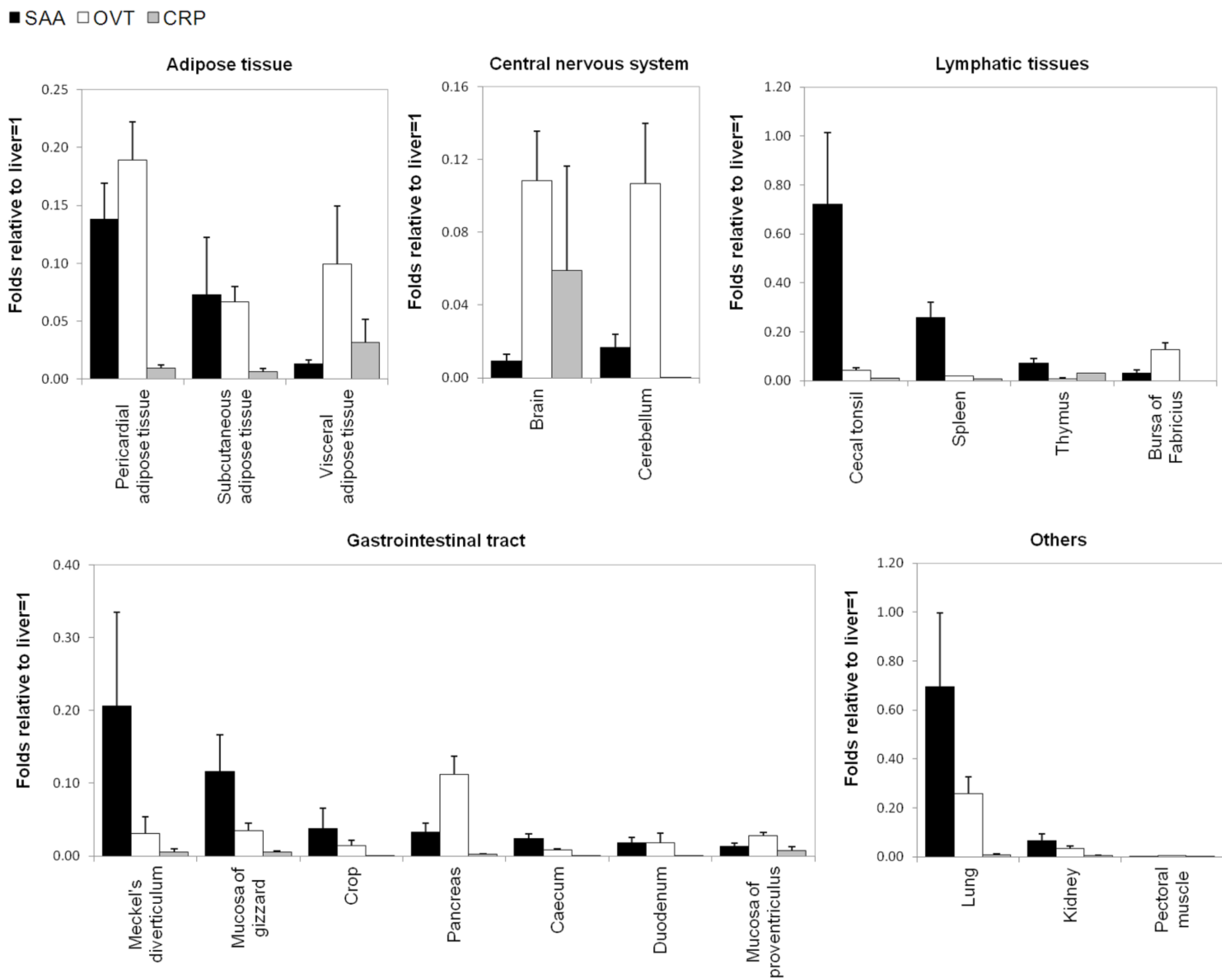

442

443

Figure 2. Immunohistochemical staining of chicken tissues for OVT (A, C, E, G) and AGP (B, D, F, H) (standard ABC method, AEC red chromogen). A-B. Brain: neurons are positively stained while white matter is negative. C-D. Kidney: mild, multifocal staining of tubular epithelium. E-F. Adipose tissue: diffuse positive staining of adipocytes. G-H. Lung: moderate, diffuse positive staining of capillary epithelium. Bar, 12.5, 25 and 50 micrometers.

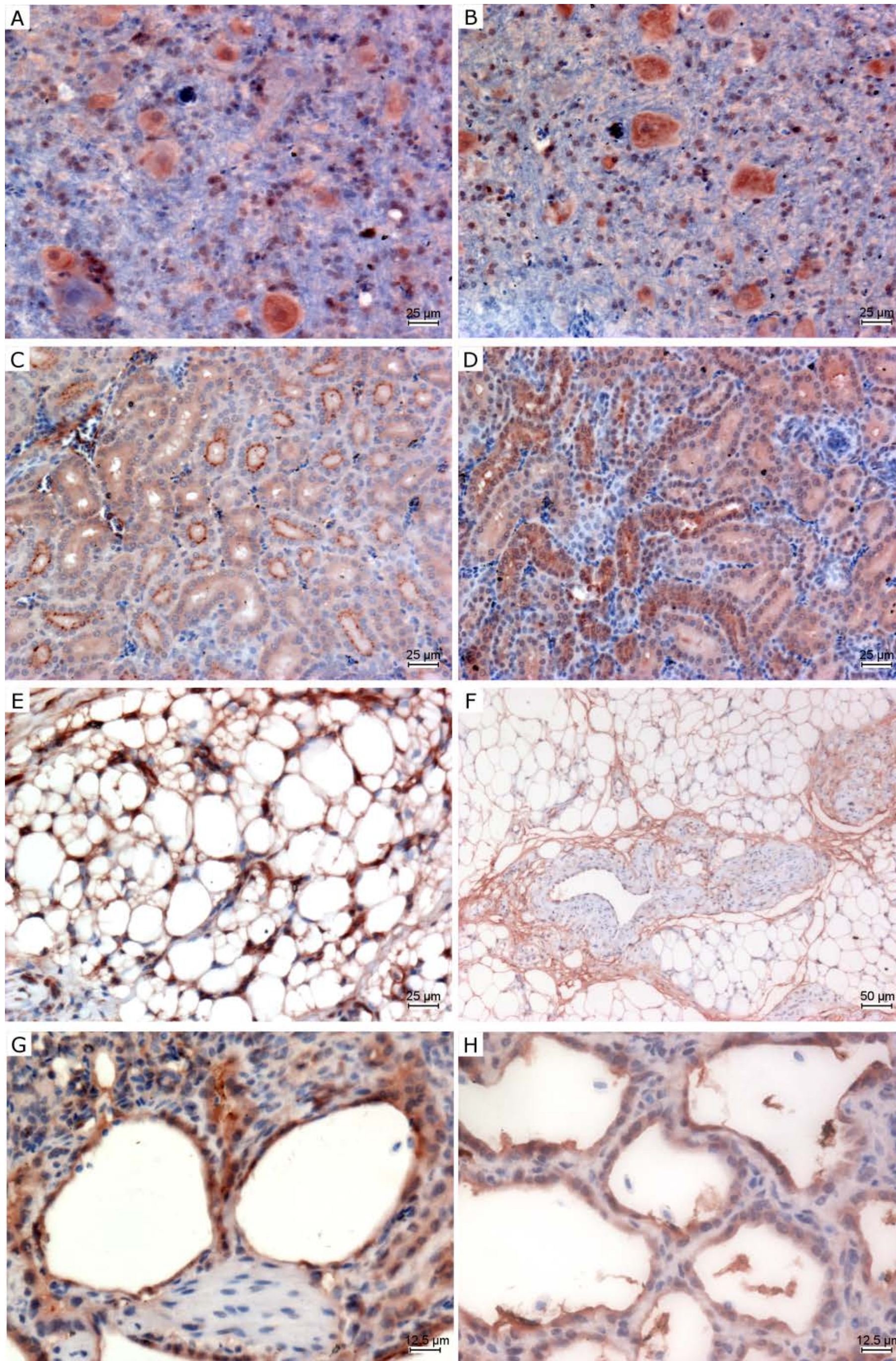

451 **Figure 3.** Immunohistochemical staining of chicken tissues for OVT (I, K, M, O) and AGP (J, L, N, P) (standard ABC method, AEC red chromogen). I-J. Pancreas: intense positive staining of endocrine islet. Exocrine pancreas is negative. K-L. Liver: mild diffuse staining of hepatocytes and moderate to intense staining of bile duct epithelium. M-N. Proventriculus: diffuse, moderate positive staining of the basilar portion of lining epithelium. O-P. Crop: diffuse, intense positive staining of squamous epithelium (stratum corneum and stratum basale). Bar, 25 and 50 micrometers.

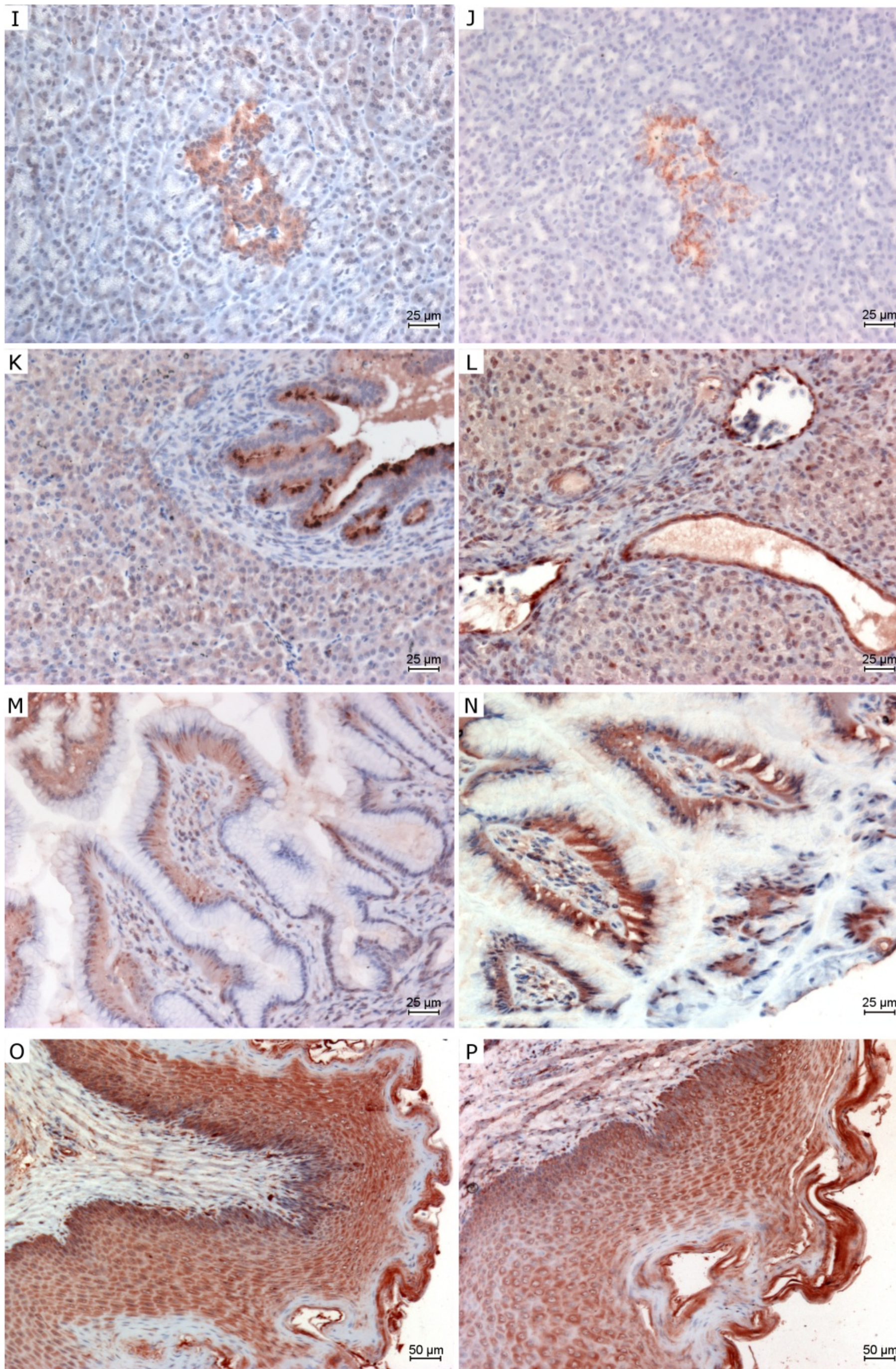

458
459

460 **Figure 1.** Supplemental material.

461 PCR amplification products of AGP, SAA, PIT54, CRP and OVT in liver chicken mRNA separated
462 by agarose gel electrophoresis (1.6%) stained with ethidium bromide. Non-template reaction was
463 used as negative control.

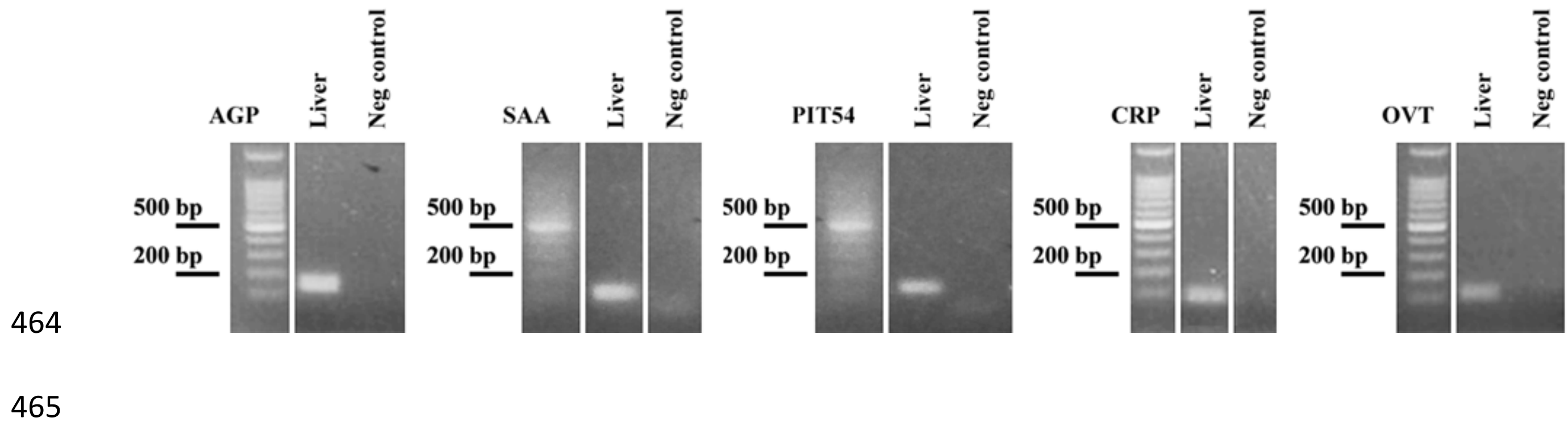

464

465

466 **Figure 2.** Supplemental material.

467 Detection of chicken AGP by Western blotting in serum. Left panel: anti-boAGP primary antibody. Right 468 panel: anti-boAGP primary antibody after blocking specific sites with purified bovine AGP.

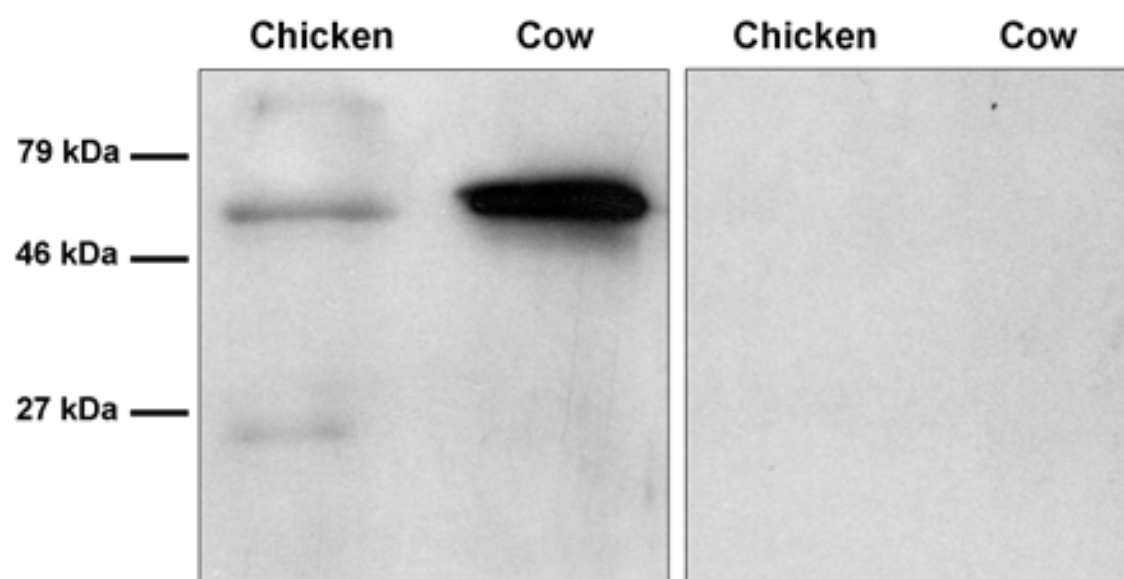

469

470