Provided by MUCC (Crossref)

Hindawi Publishing Corporation Case Reports in Gastrointestinal Medicine Volume 2013, Article ID 846037, 1 page http://dx.doi.org/10.1155/2013/846037



Erratum

Erratum to "Small Intestinal Ischemia with Pneumatosis in a Young Adult: What Could Be the Cause?"

Amara Jyothi Nidimusili, 1 Jenna Mennella, 1 and Khaldoon Shaheen 2

¹ Department of Medicine, Trinitas Regional Medical Center, Seton Hall University Health Sciences, Elizabeth, NJ 07202, USA

Correspondence should be addressed to Khaldoon Shaheen; khaldoonshaheen@yahoo.com

Received 4 April 2013; Accepted 15 April 2013

 $Copyright © 2013\ Amara\ Jyothi\ Nidimusili\ et\ al.\ This\ is\ an\ open\ access\ article\ distributed\ under\ the\ Creative\ Commons\ Attribution\ License,\ which\ permits\ unrestricted\ use,\ distribution,\ and\ reproduction\ in\ any\ medium,\ provided\ the\ original\ work\ is\ properly\ cited.$

The affiliation of Dr. Nidimusili and Dr. Mennella is corrected to be "Department of Medicine, Trinitas Regional Medical Center, Seton Hall University Health Sciences, Elizabeth, NJ 07202, USA."

² Department of Hospital Medicine, Institute of Medicine, Cleveland Clinic, Cleveland, OH 44195, USA













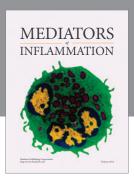

Submit your manuscripts at http://www.hindawi.com







Computational and Mathematical Methods in Medicine



Neurology







