

Original citation:

Amarasekera, Hiran W., Campbell, P. C., Parsons, Nicholas R., Achten, Juul, Masters, J., Griffin, Damian R. and Costa, M. L. (2013) The effect of surgical approach on the histology of the femoral head following resurfacing of the hip : analysis of retrieval specimens. Bone and Joint Research, Volume 2 (Number 9). pp. 200-205. ISSN 2046-3758

Permanent WRAP url:

http://wrap.warwick.ac.uk/56846

Copyright and reuse:

The Warwick Research Archive Portal (WRAP) makes this work of researchers of the University of Warwick available open access under the following conditions.

This article is made available under the Creative Commons Attribution 3.0 (CC BY 3.0) license and may be reused according to the conditions of the license. For more details see: <u>http://creativecommons.org/licenses/by/3.0/</u>

A note on versions:

The version presented in WRAP is the published version, or, version of record, and may be cited as it appears here.

For more information, please contact the WRAP Team at: publications@warwick.ac.uk



highlight your research

http://wrap.warwick.ac.uk



The effect of surgical approach on the histology of the femoral head following resurfacing of the hip

ANALYSIS OF RETRIEVAL SPECIMENS

Objectives

HIP

We aimed to determine the effect of surgical approach on the histology of the femoral head following resurfacing of the hip.

Methods

We performed a histological assessment of the bone under the femoral component taken from retrieval specimens of patients having revision surgery following resurfacing of the hip. We compared the number of empty lacunae in specimens from patients who had originally had a posterior surgical approach with the number in patients having alternative surgical approaches.

Results

We found a statistically significant increase in the percentage of empty lacunae in retrieval specimens from patients who had the posterior approach compared with other surgical approaches (p < 0.001).

Conclusions

This indicates that the vascular compromise that occurs during the posterior surgical approach does have long-term effects on the bone of the femoral head, even if it does not cause overt avascular necrosis.

Cite this article: Bone Joint Res 2013;2:200–5.

Keywords: Retrieval, Hip resurfacing, Femoral head vascularity, Histology, Nuclei counts, Avascular necrosis

Article focus

- We studied the long-term effects of surgical approach on vascularity of femoral head using retrieval specimens from failed hip resurfacings
- We used a nuclei-counting method to compare the vascularity of femoral heads between posterior and anterior type approaches, such as the trochanteric flip and anterolateral approaches
 - The research question we aimed to answer by this study is: "Does the posterior surgical approach have any longterm effects on vascularity of the femoral head compared with other anterior-type approaches?"

Key messages

There is a statistically significant increase in the percentage of empty lacunae in retrieval specimens from patients who had the posterior approach compared with other surgical approaches

The posterior surgical approach does have long-term effects on the bone of the femoral head, even if it does not cause overt avascular necrosis

Strengths and limitations

- The main strength of this study was the systematic analysis of 47 histology slides from 12 retrieval specimens
- Limitations include the relatively small number of specimens and the potential effect of thermal necrosis in cemented specimens

Introduction

Modern hip resurfacing arthroplasty has been a popular option for treating young active patients with arthritis of the hip for the last decade.¹ Its potential advantages over

H. W. Amarasekera, P. C. Campbell, N. Parsons, J. Achten, J. Masters, D. R. Griffin, M. L. Costa

From University of Warwick and University Hospitals of Coventry and Warwickshire NHS Trust, Coventry, United Kingdom

H. W. Amarasekera, MS, FRCS(Ed), Orthopaedic PhD Fellow

 J. Achten, MSc, PhD, Senior Research Fellow
 D. R. Griffin, MA(Cantab), MPhil(Cantab), FRCS(Tr & Orth), Professor of Trauma and Orthopaedic Surgery
 Warwick Medical School, Warwick University, Coventry CV4 7AL, UK.

P. C. Campbell, PhD, Adj. Professor Orthopaedic Hospital, 2400 S. Flower Street, Los Angeles, California 90007. USA.

N. Parsons, PhD, Statistician Warwick Medical School, Statistics and Epidemiology, Warwick University, Coventry CV4 7AL, UK.

J. Masters, BSc, MBBS, Academic Foundation Doctor University Hospitals Coventry and Warwickshire NHS Trust, Clifford Bridge Road, Coventry CV2 2DX, UK.

M. L. Costa, PhD, FRCS(Tr & Orth), Professor of Trauma and Orthopaedic Surgery Warwick Clinical Trials Unit, Gibbet Hill Road, Coventry CV4 7AL, UK.

Correspondence should be sent to H. W. Amarasekera; e-mail: hiran.amarasekera@warwick.ac.uk

10.1302/2046-3758.29.2000179 \$2.00

Characteristics	Other approaches [*] (n = 6)	Posterior approach (n = 6)
Mean age at revision (yrs) (range)	52 (37 to 66)	54 (40 to 57)
Male (n, %)	3 (50)	2 (33)
Fixation (n, %)		
Cemented	4 (67)	4 (67)
Uncemented	2 (33)	2 (33)
Mean time since initial surgery to revision (mths) (range)	43 (11 to 70)	40 (8 to 120)

Table I. Patient details of the two groups

* comprising four trochanteric flip and two anterolateral approaches

conventional total hip replacement (THR) include relatively less bone resection, lower dislocation rates and the ability to convert to a THR in a subsequent operation if the need arises.^{2,3}

There have been encouraging reports of medium-term survival of metal-on-metal (MoM) resurfacing of the hip,⁴ but complications such as avascular necrosis, persistent groin pain, neck reabsorption, pseudotumours and metallosis have been noted as reasons for failure.^{5,6} Several studies have reported these complications and attempted to understand the underlying causes.⁷⁻⁹ When resurfacing was first introduced, the role of blood flow to the femoral head and the surgical approach was considered to play a key role in deciding the final outcome of surgery.¹⁰⁻¹² In a previous study,¹³ we reported that the fall in the intraoperative blood flow to the femoral head is higher with the posterior approach compared with the trochanteric flip approaches during resurfacing of the hip.¹³ However, a follow-up study revealed that at the end of one year, the vascularity had returned to similar levels in both groups.¹⁴

In this study our aim is to assess the vascular compromise between posterior surgical approach and alternative approaches in 12 retrieval specimens taken from failed hip resurfacing arthroplasties.

Materials and Methods

The regional Research and Development department and the local ethics committee approved the study.

We retrieved femoral heads from consecutive patients who underwent revision for failed resurfacing arthroplasty at a single institution (University Hospitals of Coventry and Warwickshire NHS Trust) between August 2007 and August 2009. The exclusion criteria were badly damaged femoral heads that were unsuitable for the retrieval analysis and patients with multiple surgeries of the resurfaced hip before revision. None of the initial surgery was performed for avascular necrosis (AVN) as it is considered a contraindication for hip resurfacing in our institution.

A total of 19 implants were retrieved. Seven were excluded: five femoral heads were badly damaged and unsuitable for retrieval analysis and two patients had undergone multiple surgeries on the hip. The 12 remaining

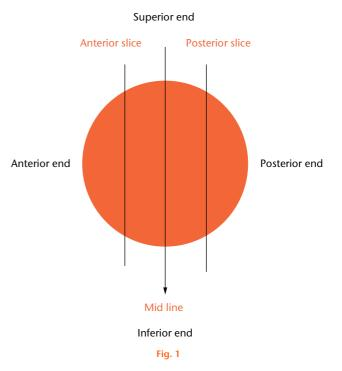

Cutting diagram showing the coronal sections of the femoral head.

femoral heads were divided into two groups based on the surgical approach used during the initial resurfacing operation. The patient details are given in Table I.

Preparation of specimens. At the time of revision surgery, the specimens were transported in 0.9% normal saline containers and then stored in 10% neutral buffered formalin solution. All specimens were handled according to national guidelines on human tissue use.¹⁵

The specimens were transported to the retrieval analysis laboratory (Orthopaedic Hospital, University of California Los Angeles). At the laboratory, each specimen was orientated and fixed in a supportive cement block. Two sections 2.5 mm thick were cut using an implant cutting saw (Exakt Technologies, Gottingen, Germany); one from the anterior and the other from the posterior half of each specimen. In order to maintain uniformity and accuracy of the cuts, a cutting diagram (Fig. 1) was used as a template to mark each specimen.

Preparation of histological slides. The metal implant and adjacent bone cement was then removed from each section. Each anterior and each posterior section was further cut into a superior and an inferior half. The sections were then decalcified using decalcifying solution (Surgipath Decalcifier II solution; Surgipath Medical Industries, Inc., Richmond, Illinois).

Once decalcification was complete, the sections were embedded in paraffin, and sectioned at 5 μ m. The sections were mounted on slides and stained with haematoxylin & eosin. A total of 47 slides were analysed; 24 in the posterior approach group and 23 in the non-posterior group.

Table II. Comparison study results



Fig. 2

Sample slide showing where the 'mid' and 'most' strips are marked for counting.

Each slide was scanned using a slide scanner (3DHistech Ltd, Budapest, Hungary) and viewed using the corresponding software on a computer. The degree of bone necrosis was assessed by counting the percentage of empty lacunae within a single strip of bone in the middle of each section.^{8,16} A rectangular area 0.5 mm wide extending vertically from the proximal to the distal end at the mid-point of the slide was selected as the counting area (Fig. 2).

The mid strip was selected as it gave the widest cross section from margin to the centre of the bone. However, to ensure that the 'mid' strip was representative of the bone within the slide, we performed a comparison study in 13 slides: seven from the non-posterior and six from the posterior group (Table II). The number of nuclei in the 'mid' strip was compared with an identical strip from another area identified as the 'most' strip (Fig. 2).

Data and statistical analysis. Any lacunae that did not have a nucleus were defined as 'empty'. Any nuclei that were seen within a lacuna or within the counting area were included in the count. All lacunae that were on the borders were considered as inside and counted.

We tested the intra- and inter-observer variability in nuclei count (Table III). A selected area of six slides were assessed, the lacunae were counted and classified as either nucleated or empty by two authors (HWA, JM) and by the same individual (HWA) at two separate occasions two days apart. The proportions of empty cells were compared using a two-sample test for equality of proportions (R statistical software; University of Vienna, Vienna, Austria).¹⁷

Slide	Empty lacunae iı 'mid' strip (%)	n Empty lacunae in 'most' strip (%)	p-value (chi-squared)
Non-poste	erior		
1	23.80	26.88	0.745
2	21.42	22.61	0.896
3	15.45	19.28	0.356
4	16.38	14.06	0.665
5	19.56	18.09	0.989
6	16.88	15.51	0.958
7	8.22	7.65	0.975
Posterior			
1	18.37	18.37	0.910
2	18.93	20.84	0.601
3	23.36	24.85	0.708
4	26.50	27.71	0.765
5	24.95	36.47	< 0.001
6	54.44	51.16	0.525

Once the comparison study and the agreement study were completed, we compared the proportion of empty lacunae in the posterior approach group and non-posterior groups using a chi-squared test (Table III). We looked for any interaction between the surgical approach and the position (anterior of posterior) of the section using logistic regression analysis.

Finally, as a control test, the results were compared with the histology of a femoral head taken from a patient who had a hip replacement for established Ficat and Arlet stage 4^{18,19} avascular necrosis (AVN). In this AVN slide, we counted three identical strips of bone similar to the 'mid' strips used in the posterior approach and non-posterior groups; the strips were identified as 'mid', 'left' and 'right'.

Results

Table II shows the percentage of empty lacunae in the 'mid' strip compared with the 'most' strip in the 13 comparison slides taken from the two groups. These results show that there was no statistically significant difference between the 'mid' and 'most' strips in either group (except one in the posterior group: p < 0.001), indicating that the 'mid' strips were representative of the bone in each specimen.

The inter- and intra-observer agreement was good. The first observer counted a total 379 cells (124 empty) and the second observer counted 343 (99 empty). Estimated rates of empty cells were 32.7% and 28.9% respectively (p-value = 0.299; two-sample test for equality of proportions) providing no evidence that rates differed between individuals. The first observer repeated the assessment and counted a total of 372 cells (112 empty), giving a rate of 30.1%. A further test of equality of proportions provided no evidence to indicate that this was different from the first count (p = 0.489).

Table III and Figure 3 show the comparison between the posterior approach group and non-posterior group.

Table III. Total cell counts and empty cell rates by group (non-posterior and posterior) and section (anterior and posterior)

Group/Section	Cell count (n)	Nucleated (n)	Empty (n <i>,</i> %)
Non-posterior			
Anterior	2307	1758	549 (23.8)
Posterior	4329	3251	1078 (24.9)
Posterior			
Anterior	3993	2559	1434 (35.9)
Posterior	4117	2659	1458 (35.4)
Total	14 746	10 227	4519 (30.6)

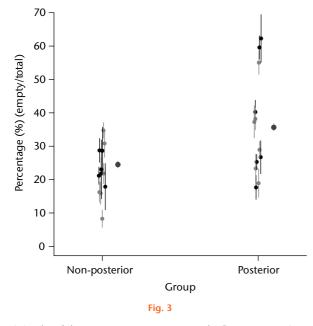

Strip plot of the mean percentage empty nuclei (bars represent 95% confidence intervals), by group (non-posterior and posterior), with shading to indicate section (anterior, black; posterior, grey) within groups; the x-axis values have been jittered by adding a small random component to aid presentation.

 Table IV. Proportion of empty lacunae counted from the three strips in the control (avascular necrosis)

Strip	Total (n)	Empty (n, %)
Mid	41	38 (92.7)
Right	81	68 (84.0)
Left	39	35 (89.7)
Mean	161	141 (87.6)

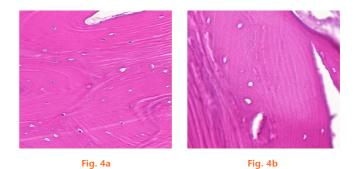

Slide from a) the non-posterior group showing nucleated lacunae (magnification $\times 20$) and b) the hip with avascular necrosis, showing mostly empty lacuna (magnification $\times 40$, both haematoxylin and eosin).

Logistic regression analysis for empty cell numbers showed a significant effect due to surgical approach (p < 0.001, for model regression coefficient), but no evidence of statistical significance for anterior or posterior location within the head (p = 0.319) or for an interaction between position and group (p = 0.282). Parameter estimates from the regression model suggest that the odds ratio for empty nuclei was 1.71 (95% confidence interval (Cl) 1.59 to 1.83) for the posterior approach group *versus* the non-posterior group; i.e. the data indicates that there were significantly more empty cells in the posterior approach group than the non-posterior group.

Control study. When comparing the AVN slide with both posterior and non-posterior groups we found that the AVN slide to have a mean percentage of empty lacunae of 88%, compared with 35% in the non-posterior group was 35% and 24% in the posterior group (Table IV, Fig. 4).

Discussion

The relationship between surgical approach and blood flow to the femoral head following resurfacing of the hip has been a subject of interest to surgeons for several years.^{12,20-22} Most intra-operative studies have confirmed a drop in blood flow during the posterior approach compared with other surgical approaches.^{13,23} However, the question still remains as to whether this reduction in blood flow during surgery leads to permanent changes in the bone of the femoral head?

We found a statistically significant difference in the percentage of empty lacunae in retrieval specimens from patients who underwent the posterior approach compared with other surgical approaches. This indicates that the vascular compromise that occurs during the posterior surgical approach does have long-term effects on the bone of the femoral head. Steffen et al⁸ reported only 9% empty lacunae in retrieval specimens from hip replacements done for osteoarthritis, compared with 85% in revision hip replacement done for failed resurfacings due to femoral neck fractures where avascular necrosis would be expected. Other studies of histological retrieval specimens have also shown high rates of avascular necrosis after hip resurfacing.^{24,25} In contrast, our study demonstrated only 35% empty lacunae in the posterior surgical approach group and 23% empty lacunae in the nonposterior group. These results suggests that although the posterior approach seems to cause more vascular compromise than other surgical approaches, it may not be enough to cause avascular necrosis, at least in the majority of cases.

In our study, the average percentage of empty lacunae in the femoral head of a patient with well-established avascular necrosis was 89% (Table IV), which is in keeping with other studies.⁸ The advantage of our study is that we took pre-defined 2.5 mm thick coronal sections from the mid-point of the anterior and posterior half of the femoral head (Fig. 1), such that comparisons between groups were made from the same areas of the femoral head. This also gives a larger representative sample of bone extending from the outer margin of the epiphysis to inner margin of the head-neck junction.

One limitation of this study was the fact there was a mix of cemented and uncemented implants. In cemented specimens, the outer margin (cement-bone interphase) may be exposed to thermal necrosis,^{26,27} which may affect the number of empty lacunae. However, both groups of patients had the same number of cemented specimens (Table I). The total number of specimens was also relatively small. However, each specimen was analysed in great depth, including 24 cut sections and 47 histological slides. Finally, as the study involved an exhaustive manual counting process, error due to observer eccentricity or (unintentional) bias was a possibility. We addressed this by conducting an agreement study.

We analysed both anterior and posterior sections from each femoral head. The posterior part of the head is mainly supplied by retinacular branches of the medial circumflex femoral artery while the anterior part is supplied by retinacular branches from both the medial and lateral circumflex femoral arteries.^{28,29} In theory, we might therefore expect the posterior sections to show a significant difference in empty lacunae compared with the anterior sections. However, we did not find any statistically significant difference between the anterior and posterior sections (p = 0.319) (Fig. 3). This may suggest that the difference between the two groups is not directly associated with a reduction in the posterior blood supply caused by damage to medial circumflex femoral artery and there may be considerable overlap between areas of bone supplied by medial and lateral circumflex femoral artery.

In conclusion, we found a statistically significant difference in the percentage of empty lacunae in retrieval specimens from patients who had the posterior approach compared with other surgical approaches during resurfacing of the femoral head. This indicates that the vascular compromise that occurs during the posterior surgical approach does have long-term effects on the bone of the femoral head, even if it does not cause overt avascular necrosis.

References

- McMinn D, Daniel J. History and modern concepts in surface replacement. Proc Inst Mech Eng H 2006;220:239–251.
- Quesada MJ, Marker DR, Mont MA. Metal-on-metal hip resurfacing: advantages and disadvantages. J Arthroplasty 2008;23:69–73.
- Barrack RL. Metal-metal hip resurfacing offers advantages over traditional arthroplasty in selected patients. *Orthopedics* 2007;30:725–726.
- Ollivere B, Duckett S, August A, Porteous M. The Birmingham Hip Resurfacing: 5-year clinical and radiographic results from a District General Hospital. Int Orthop 2010;34:631–634.
- Shimmin AJ, Bare J, Back DL. Complications associated with hip resurfacing arthroplasty. Orthop Clin North Am 2005;36:187–193.
- Smith AJ, Dieppe P, Howard PW, Blom AW. Failure rates of metal-on-metal hip resurfacings: analysis of data from the National Joint Registry for England and Wales. *Lancet* 2012;380:1759–1766.
- Morlock MM, Bishop N, Zustin J, et al. Modes of implant failure after hip resurfacing: morphological and wear analysis of 267 retrieval specimens. J Bone Joint Surg [Am] 2008;90-A(Suppl 3):89–95.
- Steffen RT, Athanasou NA, Gill HS, Murray DW. Avascular necrosis associated with fracture of the femoral neck after hip resurfacing: histological assessment of femoral bone from retrieval specimens. J Bone Joint Surg [Br] 2010;92-B:787–793.
- Campbell P, Takamura K, Lundergan W, Esposito C, Amstutz HC. Cement technique changes improved hip resurfacing longevity: implant retrieval findings. *Bull NYU Hosp Jt Dis* 2009;67:146–153.
- Griffiths DE, Acton K, Hull JB. Hip resurfacing with preservation of femoral head blood supply. Surgeon 2008;6:115–119.
- Campbell P, Mirra J, Amstutz HC. Viability of femoral heads treated with resurfacing arthroplasty. J Arthroplasty 2000;15:120–122.
- Forrest N, Welch A, Murray AD, et al. Femoral head viability after Birmingham resurfacing hip arthroplasty: assessment with use of [18F] fluoride positron emission tomography. J Bone Joint Surg [Am] 2006;88-A(Suppl 3):84–89.
- Amarasekera HW, Costa ML, Foguet P, et al. The blood flow to the femoral head/neck junction during resurfacing arthroplasty: a comparison of two approaches using laser doppler flowmetry. J Bone Joint Surg [Br] 2008;90-B:442– 445.
- Amarasekera H, Roberts P, Costa M, et al. Scintigraphic assessment of bone status at one year following hip resurfacing: comparison of two surgical approaches using SPECT-CT scan. *Bone Joint Res* 2012;1:86–92.
- No authors listed. Human Tissue Act 2004. http://www.legislation.gov.uk/ukpga/ 2004/30/contents (date last accessed 10 July 2013).
- Catto M. A histological study of avascular necrosis of the femoral head after transcervical fracture. J Bone Joint Surg [Br] 1965;47-B:749–776.
- 17. No authors listed. R Documentation: Test of Equal or Given Proportions. http:// stat.ethz.ch/R-manual/R-patched/library/stats/html/prop.test.html (date last accessed 11 July 2013).
- Ficat RP, Arlet J. Treatment of bone ischemia and necrosis. In: Hungerford DS, ed. Ischemia and necrosis of bone. Baltimore: Williams & Wilkins, 1980:171–182.
- Arlet J, Ficat P. Non-traumatic avascular femur head necrosis: new methods of examination and new concepts. *Chir Narzadow Ruchu Ortop Pol* 1977;42:269–276 (in Polish).
- Gerdesmeyer L, Gollwitzer H, Bader R, Rudert M. Surgical approaches in hip resurfacing. Orthopade 2008;37:650–658 (in German).
- Steffen R, O'Rourke K, Gill HS, Murray DW. The anterolateral approach leads to less disruption of the femoral head-neck blood supply than the posterior approach during hip resurfacing. J Bone Joint Surg [Br] 2007;89-B:1293–1298.
- Steffen RT, Fern D, Norton M, Murray DW, Gill HS. Femoral oxygenation during hip resurfacing through the trochanteric flip approach. *Clin Orthop Relat Res* 2009;467:934–939.

- Steffen RT, Smith SR, Urban JP, et al. The effect of hip resurfacing on oxygen concentration in the femoral head. J Bone Joint Surg [Br] 2005;87-B:1468–1474.
- Zustin J, Sauter G, Morlock MM, Ruther W, Amling M. Association of osteonecrosis and failure of hip resurfacing arthroplasty. *Clin Orthop Relat Res* 2010;468:756–761.
- Howie DW, Cornish BL, Vernon-Roberts B. The viability of the femoral head after resurfacing hip arthroplasty in humans. *Clin Orthop Relat Res* 1993;291:171– 184.
- Gill HS, Campbell PA, Murray DW, De Smet KA. Reduction of the potential for thermal damage during hip resurfacing. J Bone Joint Surg [Br] 2007;89-B:16–20.
- Little JP, Gray HA, Murray DW, Beard DJ, Gill HS. Thermal effects of cement mantle thickness for hip resurfacing. J Arthroplasty 2008;23:454–458.
- Tucker FR. Arterial supply to the femoral head and its clinical importance. J Bone Joint Surg [Br] 1949;31-B:82–93.
- 29. Trueta J, Harrison MH. The normal vascular anatomy of the femoral head in adult man. J Bone Joint Surg [Br] 1953;35-B:442–461.

Funding statement:

 The costs of analysis of specimens were met by a research grant from Corin Group PLC, The Corinium Centre, Cirencester, United Kingdom.

Author contributions:

- H. W. Amarasekera: Project design, Collecting, preparing and analysis of specimens, Data collection and analysis, Manuscript writing
- P. C. Campbell: Project design and supervision, Data analysis, Manuscript assistance
- N. Parsons: Data analysis, Writing manuscript
- J. Achten: Project design, Manuscript writing
- J. Masters: Data collection, Cell count analysis
- D. R. Griffin: Supervision, Project design, Collection of specimens, Manuscript writing
- M. L. Costa: Project design, Collection of specimens, Analysis, Manuscript writing

ICMJE Conflict of Interest:

None declared

©2013 The British Editorial Society of Bone & Joint Surgery. This is an open-access article distributed under the terms of the Creative Commons Attributions licence, which permits unrestricted use, distribution, and reproduction in any medium, but not for commercial gain, provided the original author and source are credited.