



Zurich Open Repository and Archive University of Zurich Main Library Strickhofstrasse 39 CH-8057 Zurich www.zora.uzh.ch

Year: 2013

## Clinical and mutation analysis of 51 probands with an ophthalmia and/or severe microphthalmia from a single center

Gerth-Kahlert, C; Williamson, K; Ansari, M; Rainger, J K; Hingst, V; Zimmermann, T; Tech, S; Guthoff, R F; van Heyningen, V; FitzPatrick, D R

Abstract: Clinical evaluation and mutation analysis was performed in 51 consecutive probands with severe eye malformations – anophthalmia and/or severe microphthalmia – seen in a single specialist ophthalmology center. The mutation analysis consisted of bidirectional sequencing of the coding regions of SOX2, OTX2, PAX6 (paired domain), STRA6, BMP4, SMOC1, FOXE3, and RAX, and genome-wide array-based copy number assessment. Fifteen (29.4%) of the 51 probands had likely causative mutations affecting SOX2 (9/51), OTX2 (5/51), and STRA6 (1/51). Of the cases with bilateral anophthalmia, 9/12 (75%) were found to be mutation positive. Three of these mutations were large genomic deletions encompassing SOX2 (one case) or OTX2 (two cases). Familial inheritance of three intragenic, plausibly pathogenic, and heterozygous mutations was observed. An unaffected carrier parent of an affected child with an identified OTX2 mutation confirmed the previously reported nonpenetrance for this disorder. Two families with SOX2 mutations demonstrated a parent and child both with significant but highly variable eye malformations. Heterozygous loss-of-function mutations in SOX2 and OTX2 are the most common genetic pathology associated with severe eye malformations and bi-allelic loss-of-function in STRA6 is confirmed as an emerging cause of nonsyndromal eye malformations.

DOI: 10.1002/mgg3.2

Posted at the Zurich Open Repository and Archive, University of Zurich ZORA URL: http://doi.org/10.5167/uzh-79338 Published Version



Originally published at:

Gerth-Kahlert, C; Williamson, K; Ansari, M; Rainger, J K; Hingst, V; Zimmermann, T; Tech, S; Guthoff, R F; van Heyningen, V; FitzPatrick, D R (2013). Clinical and mutation analysis of 51 probands with anophthalmia and/or severe microphthalmia from a single center. Molecular Genetics Genomic Medicine, 1(1):15-31. DOI: 10.1002/mgg3.2

### Open Access

## Clinical and mutation analysis of 51 probands with anophthalmia and/or severe microphthalmia from a single center

Christina Gerth-Kahlert<sup>1</sup>, Kathleen Williamson<sup>2</sup>, Morad Ansari<sup>2</sup>, Jacqueline K. Rainger<sup>2</sup>, Volker Hingst<sup>3</sup>, Theodor Zimmermann<sup>4</sup>, Stefani Tech<sup>1</sup>, Rudolf F. Guthoff<sup>1</sup>, Veronica van Heyningen<sup>2</sup> & David R. FitzPatrick<sup>2</sup>

<sup>1</sup>Department of Ophthalmology, University of Rostock, Germany

<sup>2</sup>MRC Human Genetics Unit, MRC Institute of Genetics and Molecular Medicine at the University of Edinburgh, Western General Hospital, Edinburgh, EH4 2XU, United Kingdom

<sup>3</sup>Department of Radiology, University of Rostock, Germany

<sup>4</sup>Department of Pediatrics, University of Erlangen, Germany

#### Keywords

Anophthalmia, array CGH, BMP4, coloboma, de novo mutations, FOXE3, gene deletion, haploinsufficiency, microphthalmia, missense mutations, OTX2, PAX6, RAX, SMOC1, SOX2, STRA6, transcription factors.

#### Correspondence

David R. FitzPatrick, MRC Human Genetics Unit, MRC Institute of Genetics and Molecular Medicine at the University of Edinburgh, Western General Hospital, Edinburgh, EH4 2XU, United Kingdom. Tel: +44 131 467 8423; Fax: +44 131 467 8456; E-mail: david.fitzpatrick@ed.ac.uk

#### **Funding Information**

No funding information provided.

Received: 6 December 2012; Revised: 26 January 2013; Accepted: 29 January 2013

Molecular Genetics & Genomic Medicine 2013; 1(1): 15-31

doi: 10.1002/mgg3.2

#### Introduction

Severe eye malformations are a clinically important but rare group of developmental disorders with a combined live birth prevalence of 1 per 10,000 (Shah et al. 2011, 2012). Anophthalmia is the absence of the globe in presence of ocular adnexa. An extremely rare subgroup is termed true anophthalmia, which is associated with the complete absence of neuroectodermal tissue in the orbit. The more common presentation is termed "clinical anophthalmia." In this form, no ocular tissue is visible on examination (Duke-Elder 1964) but remnants of the optic vesicle, muscle or optic nerve tissue or cysts are detected by orbital

Abstract

Clinical evaluation and mutation analysis was performed in 51 consecutive probands with severe eve malformations - anophthalmia and/or severe microphthalmia - seen in a single specialist ophthalmology center. The mutation analysis consisted of bidirectional sequencing of the coding regions of SOX2, OTX2, PAX6 (paired domain), STRA6, BMP4, SMOC1, FOXE3, and RAX, and genome-wide array-based copy number assessment. Fifteen (29.4%) of the 51 probands had likely causative mutations affecting SOX2 (9/51), OTX2 (5/51), and STRA6 (1/51). Of the cases with bilateral anophthalmia, 9/12 (75%) were found to be mutation positive. Three of these mutations were large genomic deletions encompassing SOX2 (one case) or OTX2 (two cases). Familial inheritance of three intragenic, plausibly pathogenic, and heterozygous mutations was observed. An unaffected carrier parent of an affected child with an identified OTX2 mutation confirmed the previously reported nonpenetrance for this disorder. Two families with SOX2 mutations demonstrated a parent and child both with significant but highly variable eye malformations. Heterozygous lossof-function mutations in SOX2 and OTX2 are the most common genetic pathology associated with severe eye malformations and bi-allelic loss-offunction in STRA6 is confirmed as an emerging cause of nonsyndromal eye malformations.

> magnetic resonance imaging (MRI) or ultrasonography (for an example see Fig. 3). Microphthalmia can be defined as an eye with an axial length of <19 mm in a 1-year-old child or <21 mm in an adult (2 SD below normal; Weiss et al. 1989a,b). Microphthalmia can occur without (simple type) or with anterior and or posterior segment dysgenesis (complex type). Ocular coloboma, complex microphthalmia, and both clinical and true anophthalmia probably present a continuum of malformation severity.

> Anophthalmia and complex microphthalmia are etiologically heterogeneous. Causative mutations are identified in many different genes including SOX2 (Fantes et al. 2003),

© 2013 The Authors. Molecular Genetics & Genomic Medicine published by Wiley Periodicals, Inc. This is an open access article under the terms of the Creative Commons Attribution License, which permits use, distribution and reproduction in any medium, provided the original work is properly cited.

OTX2 (Ragge et al. 2005a), PAX6 (Glaser et al. 1994), STRA6 (Pasutto et al. 2007), FOXE3 (Reis et al. 2010), RAX (Voronina et al. 2004; Lequeux et al. 2008), SMOC1 (Abouzeid et al. 2011; Okada et al. 2011; Rainger et al. 2011), and BMP4 (Bakrania et al. 2008). Heterozygous loss-of-function mutations in either SOX2 account for about 15% of cases with severe bilateral eye developmental defects (Bardakjian et al. 1993; FitzPatrick 1993; Ragge et al. 2005b) or OTX2 mutations ranging between 2% and 8% of the investigated cohort (Ragge et al. 2005a; Wyatt et al. 2008; Schilter et al. 2011). Heterozygous, loss-offunction mutations in the OTX2 gene commonly occur de novo in affected children but in 35% of cases the mutation is inherited from a completely normal parent (Ragge et al. 2005a; Schilter et al. 2011). SOX2 mutations almost always occur de novo and appear to be fully penetrant with all reports of sibling recurrence associated with detectable mosaicism in the mother (Faivre et al. 2006; Chassaing et al. 2007; Schneider et al. 2008).

Here, we describe a clinical evaluation and comprehensive mutation analysis in 51 probands with microphthalmia and/or anophthalmia seen in a single specialist ophthalmology center. Genome-wide oligonucleotide array-based comparative genomic hybridization (aCGH) was performed on each proband together with sequencing of the coding regions of SOX2, OTX2, PAX6 (paired domain), STRA6, BMP4, SMOC1, FOXE3, and RAX. We identified different mutations in the 15/51 (29.4%) of the probands in SOX2 (9/51), OTX2 (5/51), and STRA6 (1/ 51). The mutation-positive individuals were more likely to have bilateral rather than unilateral eve disease (13:3). Indeed 9/12 (75%) of the cases with bilateral anophthalmia (BA) were found to be mutation positive. Familial inheritance of a plausibly pathogenic heterozygous mutation was seen for both SOX2 (two families) and OTX2 (one family). In the latter family, an unaffected carrier parent of an affected child with an identified OTX2 mutation was consistent with the previously reported nonpenetrance for this disorder. For SOX2, both families demonstrated full penetrance but variable expressivity with parents and children associated with SOX2 mutation each having significant eye malformations.

## Methods

## **Case ascertainment**

Patients and parents of children with unilateral anophtalmia (UA) or BA or microphthalmia referred to the Department of Ophthalmology at the University of Rostock for evaluation of surgical therapy with orbital or socket expander were invited to participate in this study. The study was approved by the Ethics board of the University of Rostock (reference A 2008-62) and the U.K. Multiregional Ethics Committee (Reference: 06/MRE00/76).

#### Phenotype assessment

All patients and available parents received a comprehensive eve examination including dilated fundus examination. Birth history, extraocular anomalies, and developmental data with emphasis on speech and motor development were extracted from medical reports and parent interview. Sleep abnormalities were evaluated using the sleep disturbance scale for children through parent interviewing (Eitner et al. 2007). Z-scores for height, weight, and head circumference were calculated using the LMS method based on data from U.K. children (Cole et al. 1998). Cerebral MRI was reassessed if available. The analysis of intracerebral abnormalities was focused on corpus callosum, hypothalamus, and hippocampus integrity based on published data of patients with microphthalmia or anophthalmia (Leichtman et al. 1994; Warburg et al. 1997; Arnold et al. 2003; Ragge et al. 2005a,b; Makhoul et al. 2007; Kelberman et al. 2008; Schneider et al. 2008; Tajima et al. 2009). Agenesis of the corpus callosum refers to complete absence whereas hypoplasia refers to a fully formed corpus callosum that is thinner than expected for age. Results of previous image evaluation were included in the study if original MRIs were not available.

## Intragenic mutation analysis

Genomic DNA was whole genome amplified using GenomiPhi V2 DNA Amplification Kit (GE Healthcare Life Sciences, Pittsburg, PA) prior to mutation screening. To ensure a complete dataset, all eight genes were screened in all affected individuals regardless of whether a plausibly pathogenic mutation had been detected. Identified mutations were validated using genomic DNA that had not been whole genome amplified. For each gene, the amplicons encompassing the coding exons and the intronic splice junctions were designed using ExonPrimer or by manual means. Full methods and oligonucleotide sequences are available on request. Each amplicon was sequenced on the ABI 3730 DNA Analyzer (Applied Biosystems, Foster City, CA) and the results were analyzed with Mutation Surveyor v3.30 (SoftGenetics, State College, PA). The genomic sequence identifiers for each gene analyzed are as follows: SOX2, NT\_005612.15 GI:88966845; OTX2, NT\_026437.11 GI:51493278; PAX6, NC\_000011.9 GI:224589802; STRA6, NG\_009207.1 GI:219275560; BMP4, NG\_009215.1 GI:219521814; SMOC1, NC\_000014.8 GI: 224589805; FOXE3, NG\_016192.1 GI:281182531; and RAX, NG\_013031.1 GI:260655998.

#### In silico analysis

Assessment of the pathogenic potential of the missense mutations used different bioinformatics approaches. Poly-Phen-2 (http://genetics.bwh.harvard.edu/pph2/), SIFT (http:// sift.jcvi.org), and ALIGN-GVGD (http://agvgd.iarc.fr/ agvgd\_input.php) use different algorithms to produce a combined score based on a multispecies alignment and the biophysical characteristics of the altered amino acids (Tavtigian et al. 2006; Kumar et al. 2009; Adzhubei et al. 2010). Mutation Taster (http://www.mutationtaster.org/) uses a Bayes Classifier that was trained on large sets of pathological and benign amino acid substitutions. The possible effect of one of the missense mutation on splice site function used different prediction algorithms on the mutant and wild-type allele implemented online using SSF (http://www.umd.be/searchSpliceSite.html), MaxEnt (Yeo and Burge 2004), and HSF (http://www.umd.be/ HSF/). These algorithms were implemented via the Alamut package (Interactive Biosoftware, San Diego, CA). The haploinsufficiency (HI) score was calculated manually using the BED format dataset from the original report (Huang et al. 2010) loaded as a custom track into the UCSC Genome Browser (http://genome.ucsc.edu/).

## Array-based comparative genomic hybridization

Genome-wide analysis of DNA copy number aberrations was carried out using the Roche Nimblegen 12X135k whole-genome array (median probe spacing of approximately 12 kb) according to the manufacturer's instructions, modified as follows: 250-800 ng of genomic DNA from patient and sex-matched control samples (pool of five male or female samples) was labeled overnight followed by hybridization for 72 h. After washing, slides were scanned using the Roche MS200 scanner, and analyzed using the software NimbleScan (Roche Nimblegen, Madison, WI). The CGH-segMNT module of NimbleScan was used for the analysis with a minimum segment length of five probes and an averaging window of 130 kb. Results were compared with the Database of Genomic Variants (http:// projects.tcag.ca/variations) and polymorphic copy number variation excluded. Deletions of the OTX2 gene were confirmed using the Roche Nimblegen 3X720k whole-genome array (median probe spacing of approximately 2.5 kb) as described above, with an averaging window of 20 kb.

#### Fluorescence in situ hybridization

Deletion of the *SOX2* gene was confirmed by fluorescence in situ hybridization (FISH). Metaphase chromosomes were prepared from the patient lymphocytes as described elsewhere (Weier et al. 1991). The BAC clone RP11-43F17, which spans *SOX2*, was selected from the UCSC Human Genome Browser (http://genome.ucsc.edu) and the probe was labeled with biotin-16-dUTP (Roche, Basel, Switzerland) by nick translation (Fantes et al., 2008). Following hybridization, slides were mounted with a drop of Vectorshield antifadent containing DAPI (Sigma Aldrich, St Louis, MO). Antibody detection was carried out by fluorescent microscopy using a Zeiss Axioscop microscope. Images were collected using a cooled CCD (charged coupled device) camera (Smart-Capture software).

## Results

# Summary of cohort and mutation analysis results

Fifty-one unrelated probands were enrolled in the study. Inclusion of mutation-positive parents gives a total of 54 individuals (Table 1). One of these carrier parents did not show any ocular abnormalities but is included as a "case." The male:female ratio was 24:30. Of the 53 affected cases, 42 had anophthalmia (unilateral:bilateral = 30:12), 10 had severe microphthalmia (unilateral: bilateral = 7:3), one (a mutation-positive parent) had bilateral coloboma.

No plausibly pathogenic mutations or copy number variants were identified in 36 cases. Of the 18 mutationpositive cases, one had bi-allelic intragenic compound heterozygous loss-of-function mutations in *STRA6*. Eleven cases from nine families had heterozygous loss-of-functions mutations affecting *SOX2*. Of these nine mutations, two were transmitted from mother to child. In both these families, analysis of the grandparental samples confirmed that the mutation had occurred de novo in the mother. Of the seven remaining *SOX2* mutations, three occurred de novo and four families did not have samples from both parents available for analysis (Table 2).

Six cases from five families had heterozygous lossof-function mutations affecting *OTX2*. One of these mutations was transmitted from mother to child. One mutation occurred de novo in the affected individual and in the remaining three families samples from both parents were not available to determine inherited status. None of the mutation-positive cases has associated facial clefts, heart, or kidney anomalies (Table 3).

#### Segmental aneuploidy cases

SOX2 HI in CaseID 2850 resulted from a de novo 1.6Mb genomic deletion (chr3:181,166,306–182,856,306; hg19) (Fig. 1). This deletion encompasses six genes in addition to SOX2 (including SOX2OT). This child has BA but sur-

| Table 1. Phenotype comparison of patients with and without identified mutation |
|--|
|--|

|   | No mutation<br>identified | OTX2 mutation  | SOX2 mutation  | STRA6 mutation | Total          | Molecular<br>diagnostic rate |
|---|---------------------------|----------------|----------------|----------------|----------------|------------------------------|
| Cases (families)                              | 36 (36)                   | 6 (5)          | 11 (9)         | 1 (1)          | 54 (51)        | 33.3 (29.4)                  |
| Male:Female                                   | 16:20                     | 2:4            | 5:6            | 1:0            | 24:30          | 33.3:33.3                    |
| Ocular phenotype                              |                           |                |                |                |                |                              |
| Bilateral anophthalmia                        | 3                         | 3              | 5              | 1              | 12             | 75.0                         |
| Unilateral anophthalmia                       | 23                        | 2              | 5 <sup>2</sup> | 0              | 30             | 23.3                         |
| Bilateral microphthalmia                      | 3                         | 0              | 0              | 0              | 3              | 0.0                          |
| Unilateral microphthalmia                     | 7                         | 0              | 0              | 0              | 7              | 0.0                          |
| Bilateral iris/chorio-retinal coloboma        | 0                         | 0              | 1 <sup>2</sup> | 0              | 1 <sup>2</sup> |                              |
| Unaffected                                    | 0                         | 1 <sup>2</sup> | 0              | 0              | 1 <sup>2</sup> |                              |
| No light perception in both eyes <sup>1</sup> | 6                         | 4              | 7              | 1              | 18             | 66.7                         |
| Extraocular abnormalities                     |                           |                |                |                |                |                              |
| Intracerebral MRI (excluding optic tract)     | 11/21 <sup>3</sup>        | 1/5            | 6/8            | 0/1            |                |                              |
| Facial clefts                                 | 6                         | 0              | 0              | 0              |                |                              |
| Extremities                                   | 3                         | 1              | 0              | 0              |                |                              |
| Ear abnormalities                             | 5                         | 1              | 0              | 0              |                |                              |
| Heart   | 5                         | 0              | 0              | 0              |                |                              |
| Kidney  | 3                         | 0              | 0              | 0              |                |                              |

MRI, magnetic resonance imaging.

<sup>1</sup>At most recent visit.

<sup>2</sup>One parent (mother) affected.

<sup>3</sup>Available data.

prisingly had normal development with no significant extraocular features apart from a pineal cyst detected on MRI at 4.5 years (Table 2). This suggests that the other deleted genes have little or no haploinsufficient effect. The HI score is designed to predict a haploinsufficient effect of an individual gene. It is a combined metric incorporating evolutionary conservation of the open reading frame (ORF) and promoter, embryonic expression and proximity to known haploinsufficient genes in protein–protein and probabilistic gene interaction networks (Huang et al. 2010). The mean HI score of the genes in the deletion in CaseID 2850 is 35.5% and ranges from 4.6%.(SOX2) to 69.7% (LAMP3).

This was due to a deletion in two other affected individuals with OTX2 heterozygous loss-of-function (Fig. 1). CaseID 3346 has a de novo 455Kb deletion (chr14:57, 154,247-57,609,247; hg19) which encompasses only OTX2 and the noncoding OTX2-AS1 gene. This child is developing well with normal speech (he started to speak at age 8 months, loves to sing) and motor development. Now at age 2.6 years, he walks in areas known to him without any problems, even up and down stairs. His otoacoustic emissions (OAEs) and auditory brainstem responses (ABR) at age 8 months indicate a normal hearing level in both ears (Table 3). CaseID 3000 has a 6.5 Mb deletion (chr14:57,024,247-63,524,247; hg19), however, both parental samples were not available to determine de novo status (Fig. 1). This deletion encompassed 36 genes in addition to OTX2, including the known disease genes SIX6 (MIM# 606326 Microphthalmia with cataract 2 – discussed below), *SIX1* (MIM# 601205 Brachiootic syndrome 3 and deafness, autosomal dominant 23), and *PRKCH* (MIM# 605437 susceptibility to cerebral infarction). The mean HI score of these genes is 40.5% and ranges from 0.5% (*PPM1A*) to 98.2% (*C14orf101*). This individual had BA with significant developmental delay (Table 3). Brainstem auditory evoked response (BAER) recording at age 2 weeks and 3 months revealed normal responses between 80 and 60 dB. No reliable response could be documented at 50 dB. She wore hearing aids till age 2 then she refused to wear them. Repeated BAER recordings at age 2.5 years showed good responses from 60 to 30 dB, which was confirmed at later age. The aCGH and FISH data for each of the whole gene deletion mutations are shown in Figure S1.

#### SOX2 mutation cases

#### **Consequence of mutations**

Of the eight intragenic mutations in *SOX2*, five would plausibly result in complete loss-of-function, four frameshift mutations, and one nonsense mutation (Tables 2 and 4). The remaining three mutations consisted of two missense changes, p.(His101Arg) and p.(Asp123Gly), and one in-frame duplication, p.(Ala47dup). Residues Ala47 and His101 lie within the HMG domain of *SOX2* and both are completely evolutionarily conserved to *Drosophila melanogaster* SoxNeuro protein. The HMG domain is known

to make direct contact with DNA, to bend the DNA strand, and to mediate protein-protein interactions with the cooperative binding partner transcription factor when both are bound to the target site. Residue Ala47 lies within the first alpha helix of the HMG domain. It is adjacent to Asn46 which directly contacts DNA (Remenyi et al. 2003) and is within a cluster of amino acids that mediate the bending of the DNA strand (Scaffidi and Bianchi 2001). Residue His101 lies immediately C-terminal of the third alpha helical region but no specific role in the known HMG functions has been defined for this residue. Aspartic acid 123 (Asp123) lies outside the HMG domain in a region of unknown function but this residue is completely conserved within sequences from vertebrate species. The identical nucleotide change causing the p.(Asp123Gly) mutation here has been previously reported in a four-generation family with variable eye malformation (Mihelec et al. 2009). These are clearly independent events as the mutation in FamID 3227 has occurred de novo in the affected mother. The chromatograms and pedigrees for each of the intragenic mutations are shown in Figure S2.

#### Ocular phenotype

Each of the 10 SOX2 intragenic mutation cases reported here is associated with severe ocular malformation affecting at least one eye (Fig. 2). BA or UA with nonfunctioning microphthalmia (UA-UM) was present in four and two children, respectively. One of the children with UA-UM (CaseID 3303) did fixate light and objects as a small child but lost her vision due to sclerocornea and severe microcornea. Two families with transmission of a mutation from an affected mother to an affected child (FamID 3432 and 3227) were identified. In FamID 3432, the mother and son both had UA, on the left and right side, respectively. No ocular anomalies were seen in the other eye. In FamID 3227, the mother had bilateral iris and chorio-retinal coloboma with microcornea in the more affected left eye. Her first daughter showed a normal eye examination. Her second daughter was born with right anophthalmia and microphthalmia with microcrornea and chorio-retinal coloboma without fixation.

#### Extraocular phenotype and developmental data

The mean Z-scores for birth weight and birth occipitofrontal circumference (OFC) were 0.12 and -1.03, respectively. None of the birth weights were >2 SD from the population mean. Two affected individuals (CaseID 2813 and 3303) had congenital microcephaly (birth OFC Z-score  $\leq -2$  SD). Postnatal head growth was significantly impaired with 6/8 cases having significant microcephaly. The mean Z-scores for postnatal OFC, height, and weight were -2.92, -0.85, and -1.16. Developmental follow-up information was available in 8/10 affected individuals: four and seven cases had delayed speech and motor development, respectively. None of the individuals with *SOX2* intragenic mutations show any significant extracranial malformations or abnormalities.

Brain MRI was available in 7/10 cases with intragenic mutations and one individual with a deletion. Of these eight cases, six had reported abnormalities on the scan. Four of eight cases had abnormal or dysmorphic midline structure such as hypoplasic posterior corpus callosum, septum pellucidum cyst, or cavum vergae. Fronto or fronto-temporal cerebral volume reduction but normally developed corpus callosum and midline structures were diagnosed in two of eight imaged children (Fig. 3).

#### **OTX2** mutation cases

#### **Consequence of mutations**

Of the three different intragenic mutations in *OTX2*, two were plausible loss-of-function mutations, both deletions resulting in a frameshift within the ORF. The remaining change is a missense mutation with the potential to alter splicing, p.(Gln83His). Residue Gln83 lies within the home-odomain of OTX2 between the second and third alpha helical regions. This residue is conserved in all available arthropod orthologs, the orthodenticle protein (Table 4).

#### **Ocular phenotype**

Three of the four individuals with intragenic mutations of OTX2 had severe malformations affecting at least one eye with two affected individuals showing complete blindness (Fig. 4). One of the affected children showed BA (CaseID 2896). CaseID 2867 has right anophthalmia and microphthalmia, microcornea and retinal coloboma in the left eye. The parents had observed some visual interaction in the first months of life, however, these were lost because of the severe ocular developmental anomalies. Her mother (CaseID 3362), who carries the same mutation, demonstrated a reduced vision due to amblyopia in the left eye but no coloboma or axial length abnormalities. Unfortunately, she did not consent for further investigations of retinal function (electroretinogram) or morphology (optical coherence tomography). CaseID 3197 had anophthalmia in the right but no ocular abnormalities in the left eye.

#### Extraocular phenotype and developmental data

There was significant postnatal failure of head growth. The mean Z-scores for birth weight and birth OFC were -0.56 and 0.02. The mean Z-scores for postnatal OFC, height,

Table 2. Phenotype in patients with mutation in SOX2 gene.

| FamID   | 3432            |   |                          |            | 3194   | 3194              |   | 2813                            |   |           |
|---|-----------------|---|--------------------------|------------|--|-------------------|---|---------------------------------|---|-----------|
| CaseID  | 3432            |   | 3433                     |            | 3194   |                   | 2813  |                                 | 3171  |           |
| Nucleotide change   | c.70_89         | del20   | c.70_89                  | del20      | c.138_14   | 0dupTGC           | c.244_245   | idelTT                          | c.302A>                                       | ⊳G        |
| Predicted<br>protein<br>change<br>or genomic  | p.(Asn24Arg     |   | rgfs*65)                 | ıfs*65)    |  | p.(Ala47dup)      |   | /alfs*13)                       | p.(His10                                      | )1Arg)    |
| coordinates<br>Paternal/maternal  | ?/het (a        | affected)                                       | wt/wt                    |            | wt/wt  |                   | ? (unavailable)/wt  |                                 | ? (unavailable)/\                             |           |
| genotype<br>Ancestral<br>background   | Germar          | n   | Germar                   | German     |  | German            |   | German                          |   | n         |
| Sex   | Male            |   | Female                   |            | Male   |                   | Male  |                                 | Male  |           |
| Gestational age   | 37              |   | 41                       |            | 42   |                   | 38 + 6  |                                 |   |           |
| (weeks+days)<br>Birth weight (g)<br>[Z-score]   | 3700 [0.3]      |   | 3830 [0                  | 0.91]      | 3440 [-0   | .32]              | 2950 [-1.2  | 27]                             |   |           |
| Birth<br>occipitofrontal<br>circumference<br>(cm) [Z-score]   | 34.5 [-0.55]    |   |                          |            | 33.7 [–1.  | 18]               | 31.5 [-2.9  | 9]                              |   |           |
| Height (cm) [Z-score]<br>Weight (kg) [Z-score]  | 18              |   | 178 [2.35]<br>57 [–1.97] |            | 110 [–1.2]<br>19 [–0.72]   |                   | 80 [–0.62]<br>10 [–1.27]                                      |                                 | 70 [1.93]<br>8.8 [1.43]<br>5 months           |           |
| Age at growth<br>measurement  | 4 years         |   | 28.5 ye                  | 28.5 years |  | 6 years           |   | 1.5 years                       |   | hs        |
| Occipitofrontal<br>circumference<br>(cm) at age<br>(years) [Z-score]  | 51 at 4         | [-0.083]  |                          |            | 45.5 at 4  | [-4.5]            | 47.8 at 3.8 [-2.9]  |                                 |   |           |
| Age at last<br>assessment   | 3.0 yea         | rs  | 27.5 ye                  | ears 2 ye  |  | 2 years           |   | 1.5 years                       |   | hs        |
| Ocular phenotype<br>Clinical<br>anophthalmia<br>Microphthalmia<br>(axial length, mm)<br>Microcornea<br>(diameter, mm)<br>Sclerocornea<br>Coloboma | RE<br>×         | LE  | RE                       | LE<br>X    | RE<br>x  | LE<br>×           | RE<br>X   | LE<br>x                         | RE<br>x                                       | LE<br>X   |
| No abnormalities<br>Vision (decimal)  | No              | x<br>Fixation                                   | x<br>0.7                 | No         | No   | No                | No  | No                              | No  | No        |
| Extraocular<br>abnormalities  | 6               |   |                          |            | Carelline.   |                   | Fuenda da   |                                 | Care all an                                   |           |
| Cerebral MRI<br>(at age)  | Cavum<br>(2.9 y |   | Not do                   | ne         | Small posterior<br>corpus callosum,<br>septum<br>pellucidum cyst |                   | Fronto-temporal<br>cerebral volume<br>reduction<br>(3 months) |                                 | Small septum<br>pellucidum cyst<br>(2 months) |           |
| Hearing   | at ag           | ? (OAEs<br>e 3 negative<br>ad Eustachian<br>rh) | No test<br>availa        |            | (3 months)<br>OAEs at 6 years<br>normal                          |                   | OAEs at birth and<br>age 4 years<br>normal                    |                                 | No test                                       | available |
| Speech<br>development   | Delayee         |   | Reduce                   | d          | Good   | Good              |   | Severe delayed<br>(baby babble) |   |           |
| Motor<br>development  | Delaye          | d   | Spastic                  | gait       | Walked a   | Walked at 2 years |   | Walks with support              |   |           |
| Sleep   | Normal          |   | Normal                   | l          | Normal   |                   | Wakes up<br>irregula  | 5                               |   |           |

The genomic sequence identifiers for SOX2 are NT\_005612.15 GI:88966845. het, heterozygous; LE, left eye; MRI, magnetic resonance imaging; OAEs, otoacustic emissions; RE, right eye; wt, wild-type; ?, unknown.

#### Table 2. (continued).

| 3227                             |                                 |                                      |                            | 3303                                    |  | 3370  |                | 2850                          |                            | 3797                            |            |  |
|----------------------------------|---------------------------------|--------------------------------------|----------------------------|---|--|---|----------------|-------------------------------|----------------------------|---------------------------------|------------|--|
| 3227                             |                                 | 3228                                 |                            | 3303                                    |  | 3370  |                | 2850                          | 2850                       |                                 | 3797       |  |
| c.368A>                          | 68A>G c.368A>G<br>p.(Asp123Gly) |                                      |                            | dupAC del11<br>p. (Ala161 p. (Ala       |  | 841_851 1.6 Mb del<br>del11insA<br>(Ala281 chr3:<br>Argfs*87) 182,649,000 |                |                               | c277G>T<br>p.(Glu93*)      |                                 |            |  |
| ut/bat /                         | (offected)                      |                                      |                            |   |  | 2 (un a   | unil.          | (hg18                         | 39,000<br>3)               | 24.4                            |            |  |
|                                  | (affected)                      | wt/wt                                |                            | wt/wt                                   |  | ? (unav<br>able)  | /wt            | wt/wt                         | -+(                        | ?/wt                            |            |  |
| Austriar                         | 1                               | Austrian<br>Female                   |                            | Germar<br>Female                        |  | Germa   | n              | Kirgigi<br>Sacha              | alin                       | Germar                          |            |  |
| Female<br>40                     |                                 | 40                                   |                            | 38                                      |  | Male<br>32 + 5  |                | Female<br>40 + 4              | :                          | Female<br>39 + 4                |            |  |
| 3250 [-(                         | 0.34]                           | 3050 [-0.79]                         |                            | 3090 [-                                 | 0.7]                                       | 2000 [-   | -0.18]         | 3840 [0                       | ).94]                      | 4210 [1                         | .7]        |  |
| 34 [-0.4                         | 14]                             |                                      |                            | 32 [-2.0                                | 06]  |   |                | 34 [–0.                       | 44]                        | 35 [0.37                        | 7]         |  |
| 85 [0.28<br>10.9 [–0<br>1.9 year | 0.58]                           | 167 [0.53]<br>59 [–1.64]<br>34 years |                            | 110 [–2<br>20 [–0.9<br>7 years          | 96]  | 80 [–4.<br>10 [–4.<br>3.4 yea   | 04]            | 120 [–1<br>23 [–1.<br>8.5 yea | 1]                         | 78 [–0.9<br>10 [–0.7<br>1.5 yea | 75]        |  |
| 48 at 3                          | -                               |                                      |                            | 45.6 at<br>[-2                          |  | 46.0 at 5<br>[-4.4]   |                | 49 at 8.9<br>[-3.4]           |                            | 44 at 1.5 [-3.36]               |            |  |
| 1.7 year                         | rs                              | 34 years                             |                            | 6 years                                 |  | 2.4 yea   | ars            | 8.5 yea                       | irs                        | 3 mont                          | hs         |  |
| RE<br>x                          | LE                              | RE                                   | LE                         | RE<br>x                                 | LE   | RE<br>x   | LE<br>x        | RE<br>x                       | LE<br>x                    | RE<br>x                         | LE         |  |
|                                  | x (18.5)                        |                                      |                            |   | x  |   |                |                               |                            |                                 | x (16.3 mr |  |
|                                  | x (8.5)                         |                                      | x                          |   | x  |   |                |                               |                            |                                 | x (4 × 7)  |  |
|                                  | Retinal/<br>choroidal           | Iris/retinal/<br>choroidal           | lris/retinal/<br>choroidal |   | x  |   |                |                               |                            |                                 | x          |  |
| No                               | No<br>fixation                  | 1.0                                  | 0.025                      | No                                      | No   | No  | No             | No                            | No                         | No                              | LP         |  |
| Normal<br>(10 days)              |                                 | Not done                             | Not done                   |   | Frontal<br>cerebral<br>volume<br>reduction |   | Not done       |                               | Pineal cyst<br>(4.5 years) |                                 | (1 month)  |  |
| Normal                           |                                 | Normal                               |                            | (5.8 y<br>OAEs a<br>birth<br>abno       | ears)<br>fter                              | OAEs a<br>norm  |                | OAEs a<br>norm                |                            | Normal                          |            |  |
| Normal                           |                                 | Normal                               |                            | Severe<br>delay<br>(only<br>mom<br>dadd | my,  | Severe<br>delay<br>(baby<br>babb  | yed<br>y       | Norma                         | I                          | Normal                          |            |  |
| Delayed                          | 1                               | Normal                               |                            | Severe<br>delay<br>canno<br>or wa       | ed/<br>ot sit                              | Severe<br>delay<br>cann<br>or w   | /ed/<br>ot sit | Norma                         | I                          | Normal                          |            |  |
| Normal                           |                                 | Normal                               |                            | Normal                                  |  | Norma   |                | Norma                         | I                          | Normal                          |            |  |

| FamID  | 2896                               |          | 3197                |           | 2867   |  |  |  |
|--|------------------------------------|----------|---------------------|-----------|--|--|--|--|
| CaselD   | 2896                               |          | 3197                |           | 2867   | 2867                                     |  |  |
| Nucleotide change  | c.234delC                          |          | c.249G>T            |           | c.276_294del19   |  |  |  |
| Predicted<br>protein change  | p.(Glu79S                          | erfs*30) | p.(Gln83His) or p.? |           | p.(Lys92Asnfs*11)  |  |  |  |
| Paternal/maternal genotype   | ?/wt                               |          | wt/?                |           | wt/het (unaffected)  |  |  |  |
| Ancestral background   | German                             |          | Arabic Emirates     |           | German   | ,  |  |  |
| Sex  | Male                               |          | Female              |           |  |  |  |  |
| Gestational age<br>(weeks + days)                                    | 41 + 5                             |          |                     | - Childre |  |  |  |  |
| Birth weight (g) [Z-score]<br>Birth occipitofrontal<br>circumference | 3870 [0.3<br>34 [–0.95]            |          |                     |           | 2400 [-0.5<br>33 [-1.2]  | 5]                                       |  |  |
| (cm) [Z-score]   |                                    |          |                     |           |  |  |  |  |
| Height (cm) [Z-score]  | 98 [-3.6]                          |          | 142 [2.19]          | l         | 113 [0.93]   |  |  |  |
| Weight (kg) [Z-score]  | 13 [-4.3]                          |          | 39 [1.8]            |           | 13 [-2.8]  |  |  |  |
| Age at growth  | 6<br>6                             |          | 8.6                 |           | 5  |  |  |  |
| measurement (years)  |                                    |          |                     |           |  | 1  |  |  |
| Occipitofrontal<br>circumference (cm)                                | 48.9 at 5.7 [-2.7]                 |          | No microcephaly     |           | 47.7 at 5 [-3.3]   |  |  |  |
| at age (years) [Z-score]   |                                    |          |                     |           |  |  |  |  |
| Age at last  | 6                                  |          | 8.6                 |           | 6  |  |  |  |
| assessment (years)   |                                    |          |                     |           |  |  |  |  |
| Ocular phenotype   | RE                                 | LE       | RE                  | LE        | RE   | LE                                       |  |  |
| Clinical anophthalmia  | х                                  | х        | х                   |           | х  |  |  |  |
| Microphthalmia   |                                    |          |                     |           |  | x (15.0)                                 |  |  |
| (axial length, mm)   |                                    |          |                     |           |  | ()                                       |  |  |
| Microcornea  |                                    |          |                     |           |  | x (8.0)                                  |  |  |
| (diameter, mm)<br>Sclerocornea                                       |                                    |          |                     |           |  |  |  |  |
| Coloboma   |                                    |          |                     |           |  | Retinal                                  |  |  |
| Other  |                                    |          |                     |           |  | No iris visible,<br>dysplastic<br>retina |  |  |
| No abnormalities   |                                    |          |                     | х         |  |  |  |  |
| Vision (decimal)   | No                                 | No       | No                  | 1.0       | No   | No                                       |  |  |
| Extraocular abnormalities  |                                    |          |                     |           |  |  |  |  |
| Cerebral MRI (at age)  | No tractus<br>(3 montl             | •        | Normal (6           | months)   | Normal (3 months)<br>Normal  |  |  |  |
| Hearing  | Right OAE<br>normal                |          | Normal              |           |  |  |  |  |
| Extremities  |                                    |          |                     |           | Talipes equ  | inovarus                                 |  |  |
| Ear malformation   | Left micro                         | tia ll°  |                     |           | Tulpes equ   | linovaras                                |  |  |
| Speech development   | Severe del                         | ayed     | Normal              |           | Delayed<br>Delayed (walks short distances<br>w/o support<br>Sleep disorders (abnormal SDS( |  |  |  |
| Motor development  | (baby ba<br>Severe del<br>does not | ayed,    | Normal              |           |  |  |  |  |
| Sleep  | walk<br>Sleep diso<br>(abnorm      |          | Normal              |           |  |  |  |  |

The genomic sequence identifiers for OTX2 are NT\_026437.11 GI:51493278. ABR, auditory brainstem response; BERA, brainstem evoked response audiometry; LE, left eye; MRI, magnetic resonance imaging; OAEs, otoacustic emissions; RE, right eye; SDSC, sleep disturbance scale for children.

#### Table 3. (continued).

|                |    | 3346            |      | 3000<br>3000          |    |  |  |  |
|----------------|----|-----------------|------|-----------------------|----|--|--|--|
| 3362           |    | 3346            |      |                       |    |  |  |  |
| c.276_294del19 |    | 455 kb deletion |      | 6.5 Mb deletion       |    |  |  |  |
|                |    | chr14:56,224,00 | 0-   | chr14:56,094,000-     |    |  |  |  |
|                |    | 56,679,000 (h   | g18) | 62,594,000 (hg18      | 3) |  |  |  |
| ?/?            |    | wt/wt           |      | ?/?                   |    |  |  |  |
| German         |    | Polish          |      | German                |    |  |  |  |
| Female         |    | Male            |      | Female                |    |  |  |  |
|                |    | 39 + 2          |      | 39                    |    |  |  |  |
|                |    | 2920 [-0.98]    |      | 2810 [-1.01]          |    |  |  |  |
|                |    | 38 [2.2]        |      |                       |    |  |  |  |
|                |    | 95 [0.9]        |      | 112 [-1.7]            |    |  |  |  |
|                |    | 12.5 [-0.88]    |      | 19 [-1.3]             |    |  |  |  |
|                |    | 2.6             |      | 7<br>47 at 8.8 [-5.1] |    |  |  |  |
|                |    | 49 at 3 [-1.7]  |      |                       |    |  |  |  |
| 34             |    | 1               |      | 8.7                   |    |  |  |  |
|                |    | ·               |      |                       |    |  |  |  |
| RE L           | .E | RE              | LE   | RE                    | LE |  |  |  |
|                |    | Х               | Х    | х                     | Х  |  |  |  |

#### Amblyopia

| x<br>1.0 | 0.2 | No            | No                   | No  | No             |
|----------|-----|---------------|----------------------|---|----------------|
| Not done |     | Normal (1 day | )                    | Small pituitary gla   | nd (4.7 years) |
|          |     | ABR and OAE   | s at 8 months normal | BERA at age<br>2.5 years: good<br>responses from<br>60 to 30 db |                |
| Normal   |     | Normal        |                      | Delayed   |                |
| Normal   |     | Normal        |                      | Delayed   |                |
| Normal   |     | Normal        |                      | Wakes up at nigh  | t              |



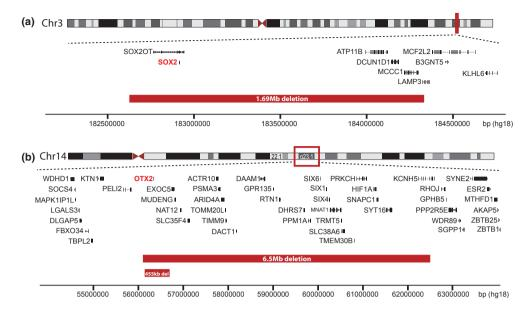

**Figure 1.** Schematic diagram showing three heterozygous deletions identified by array comparative genomic hybridization (CGH). (A) A de novo 1.69 Mb deletion in CaselD 2850 (chr3:182,649,000–184,339,000 equivalent to hg19 chr3:181,166,306–182,856,306) resulting in a loss of a single copy of *SOX2*, shown in red. Deletions are marked by red bars. Genomic coordinates are based on the March 2006 Human Genome Assembly (NCBI36/hg18). (B) A 6.5 Mb deletion in CaselD 3000 (chr14:56,094,000–62,594,000; equivalent to hg19 chr14:57,024,247–63,524-247) and a de novo 455 kb deletion in CaselD 3346 (chr14:56,224,000–56,679,000; equivalent to hg19 chr14:57,154,247–57,609,247). Both deletions resulted in a loss of a single copy of *OTX2*, shown in red.

and weight were -3.2, -0.26, and -1.5. Two extraocular malformations were observed: CaseID 2896 has unilateral microtia (Fig. 3) and talipes equinovarus was observed in CaseID 2867. Developmental assessment revealed delayed speech and motor development in two of four children. CaseID 2896 is the most severely affected as he does not walk or crawl and has no receptive or expressive language skills. He has been fed by gastrostomy tube since 4 years of age. He has a very irregular sleep pattern and was treated with melatonin as a baby without success. His height and weight is below the third percentile.

Cerebral MRIs were available in three of the four affected individuals with *OTX2* intragenic mutations, with two of these showing no reported brain abnormality. CaseID 2896 showed no optic tracks but the brain was otherwise normal.

#### STRA6 mutation case

#### **Consequence of mutation**

CaseID 3279 has compound heterozygous mutations in *STRA6*, with both mutations predicted to result in complete loss of protein function. The exon 3 frameshift mutation c.120dupG p.(Pro41Alafs\*39) is maternally inherited, and the exon 18 nonsense mutation c.1699C>T p.(Arg567\*) is paternally inherited.

#### **Ocular phenotype**

This boy is blind. He has bilateral apparent anophthalmia with no cornea or sclera visible on clinical examination. However, a small eye is visible on MRI.

#### Extraocular phenotype and developmental data

He has normal motor development and age-appropriate speech and language skills. He attends a normal school. From a cardiorespiratory perspective, he has no chronic symptomatology, indeed he can participate in physically demanding sports. Following an episode of reactive airway disorder, he had a intensive pulmonary work up and this revealed a restrictive respiratory disorder. The pulmonary function test revealed reduced values (compared with age-matched normative data pre- and postphysical activity, respectively): total lung capacity (53%/ 68%), inspiratory vital capacity (51%/50%), forced expiratory volume after 1 sec (62%/57%), and maximal expiratory flow after 75%, 50%, and 25% of forced vital capacity.

The chest X-ray and computerized axial tomography (CAT) scan revealed an asymmetric lung with reduced volume in the left lung resulting in a left cardial cardiac shift (Fig. 5).



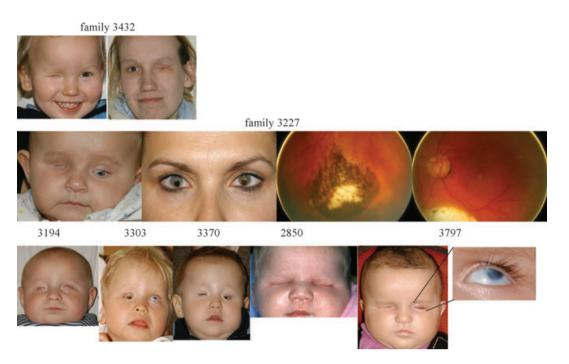

**Figure 2.** Portrait images of patients with a mutation in the *SOX2* gene. Affected son at age 3 years and his mother with unilateral anophthalmia at the right and left side (FamID 3432), respectively, are shown in the upper panel. The daughter with right anophthalmia, left microphthalmia, and microcornea at age 5 months and her mother with bilateral irido and left > right chorio-retinal coloboma are shown in the middle and fundus images in the left panel (CaseID 3327). Lower panel shows CaseID 3194 and CaseID 2850 at age 3 months and CaseID 3370 at 4 years (wears prosthetic shells) with bilateral anophthalmia, CaseID 3303 with right anophthalmia (wears prosthesis) and left microphthalmia, sclerocornea at age 4 years, CaseID 3797 with right anophthalmia and left microphthalmia, sclerocornea at age 3 months (small image).



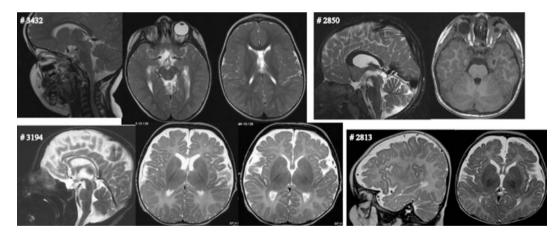

**Figure 3.** Cerebral abnormalities associated with a mutation in *SOX2* gene. Cavum vergae in a 3-year-old child with unilateral anophthalmia (CaseID 3432; proton-weighted sagittal and transversal spine echo 3 mm scan). Pineal cyst in a child with bilateral anophthalmia (note: orbital expander OU; CaseID 2850 at age 4.5 years; T2-weighted sagittal and T1-weighted transversal spine echo 3-mm scan). Small posterior part of the corpus callosum and septum pellucidum cyst in a child with bilateral anophthalmia (CaseID 3194 at age 3 months; T2-weighted sagittal and transversal spine echo 3-mm scan). Fronto-temporal cerebral volume reduction (T2-weighted native sagittal spine echo 2 mm and transversal 4-mm scan) in a 3-month-old boy with bilateral anophthalmia (CaseID 2813)

## Discussion

It has been recognized for several years that heterozygous loss-of-function mutations in SOX2 or OTX2, mostly

occurring de novo, are the major detectable genetic causes of severe human eye malformations. More recently biallelic mutations in *STRA6* have emerged as a rare but important cause of isolated anophthalmia in addition to



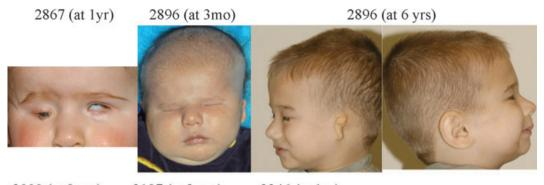

3000 (at 9 yrs) 3197 (at 3 mo) 3346 (at 1yr)



**Figure 4.** Portrait images of the children with mutations in the *OTX2* gene: CaseID 2867 at age 1 year with right anophthalmia (wears prosthetic shell) and left microphthalmia and microcornea. CaseID 2896 with bilateral anophthalmia and left microtia at age 3 months and age 6 years (wears prosthetic shells both sides; upper panel). CaseID 3000 at age 9 years with bilateral anophthalmia (wears prosthetic shell on the left side). CaseID 3197 with right anophthalmia at age 3 months. CaseID 3346 at age 1 year with bilateral anophthalmia (wears prosthetic shell on the right side).

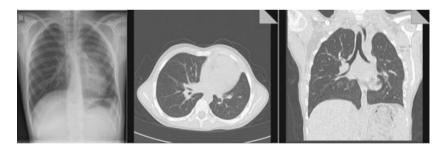

Figure 5. Chest X-ray (anterior–posterior scan) and chest CAT scan (axial and anterior–posterior scan) of CaseID 3279 with *STRA6* mutation show an elevated diaphragm, a right–left lung asymmetry with reduced lung volume in the left lung, and left-shifted heart.

the often lethal syndromal form. There have been many other studies that have analyzed single genes or combinations of genes in cohorts with various combinations of eye malformations (summarized in Table S1). In order to try to assess the relative contribution of each of the known anophthalmia/severe microphthalmia genes (listed in the Introduction), we analyzed a consecutive series of referrals to a single tertiary ophthalmology center. In this cohort, we have identified plausibly pathogenic mutations in the *SOX2*, *OTX2*, and *STRA6* genes which together account for 15/51 (29.4%) of the probands: 9/51 (17.6%), 5/51 (9.8%), and 1/51 (1.96%) for each gene, respectively. The proportions of affected individuals with *SOX2* or *OTX2* mutations are higher than those reported in previous studies (Wyatt et al. 2008; Schneider et al. 2009; Schilter et al. 2011), which probably reflects both the high percentage of patients at the most severe end of the ocular malformation spectrum in the present study and our inclusion of genome-wide aCGH to detect whole gene deletions as part of the mutation analysis. In total, 75% of bilateral and 20.7% of UA cases in our cohort are explained by mutations in these three genes.

Two examples of familial transmission of a SOX2 mutation were identified. A SOX2 missense mutation,

| Gene | Protein<br>change | Align-<br>GVGD<br>class | PolyPhen-2<br>(score)           | SIFT (score)          | Mutation<br>Taster ( <i>P</i> -value) | SSF<br>(scale 1–100,<br>wt:mut<br>[% diff]) | MaxEnt<br>(scale 1–12,<br>wt:mut<br>[% diff]) | NNSPLICE<br>(scale 0–1,<br>wt:mut<br>[% diff]) | HSF<br>(scale<br>1–100,<br>wt:mut<br>[% diff]) |
|------|-------------------|-------------------------|---------------------------------|-----------------------|---------------------------------------|---|---|--|--|
| SOX2 | p.(His101Arg)     | C25                     | Probably<br>damaging<br>(0.996) | Deleterious<br>(0.00) | Disease<br>causing (1.0)              |   |   |  |  |
| SOX2 | p.(Asp123Gly)     | C65                     | Possibly<br>damaging<br>(0.616) | Deleterious<br>(0.00) | Disease<br>causing (1.0)              |   |   |  |  |
| OTX2 | p.(Gln83His)      | C15                     | Probably<br>damaging<br>(1.000) | Deleterious<br>(0.00) | Disease<br>causing (1.0)              | 84.9:72.3<br>(-14.9%)                       | 9.5:2.2<br>(-77.2%)                           | 0.75:0   | 89.7:78.9<br>(-12.1%)                          |

Table 4. Predicted consequences of identified missense mutations.

wt:mut, the ratio of scores between wild-type and mutant alleles, respectively; % diff, the percentage difference between the wild-type and mutant allele score. Align-GVGD, align with Grantham variation (GV), Grantham deviation (GD); HSF, human splicing finder; MaxEnt, maximum entropy modeling of short sequence motifs; NNSPLICE, neural network splice site analysis; PolyPhen-2, polymorphism phenotyping v2; SIFT, sorting intolerant from tolerant; SSF, splicing sequences finder.

c.368A>G p.(Asp123Gly), in one child with anophthalmia/microphthalmia that was inherited from her mother, who has bilateral chorio-retinal coloboma and microcornea in one eye. This mutation has arisen de novo in the mother. The mutation appears to be nonmosaic in the mother based on the observation of an equal ratio of mutant to nonmutant sequence on the chromatogram from blood DNA. We have, however, not been able to assess this ratio in other tissues of different embryonic origin. Remarkably, exactly the same mutation has been shown to segregate in a four-generation family of Australian descent, with a wide phenotypic spectrum ranging from iris hypoplasia to BA (Mihelec et al. 2009). There is no known function for this residue although it is located in a region of the protein that has been termed the partner factor domain (Kamachi et al. 1999). The second family is remarkable; both the mother and son have UA with a normal contralateral eye and both carry a frameshift mutation in SOX2, c.70\_89del20 p.(Asn24Argfs\*65), occurring before the sequence encoding the HMG domain. This mutation is apparently nonmosaic based on the mutant:nonmutant allele ratio in the sequencing chromatogram from blood DNA. The mutation has occurred de novo in the mother. This appears to represent the first known transmission of a nonmosaic complete lossof-function allele in SOX2.

While familial recurrence of *SOX2* associated ocular malformation has been reported (Faivre et al. 2006; Schneider et al. 2008; Mihelec et al. 2009; Stark et al. 2011), these have been either missense mutations that may represent hypomorphic alleles or have been shown to be mosaic in the "carrier" mother. The first description

identified a SOX2 missense mutation in two children (anophthalmia/cryptophthalmos, severe hydrocephalus, and corpus callosum agenesis in a terminated fetus and BA in one sibling). Their unaffected mother was found to be mosaic for the same mutation resulting in this "pseudo recessive" pattern of inheritance (Faivre et al. 2006). Similarly, two daughters, anophthalmia and microphthalmia in one and BA in the other associated with partial agenesis of the corpus callosum, were born to a phenotypically normal mother who carries the same SOX2 deletion in a mosaic state (Schneider et al. 2008). It is interesting to note that all transmissions of mutant SOX2 alleles have been from the mother, which may suggest that female gametogenesis is more tolerant of reduced SOX2 dosage than is spermatogenesis. This notion is supported by the finding of a reduction in male but not female fertility in mice that carry a heterozygous loss-of-function SOX2 allele (Avilion et al. 2003).

Identifying nonocular malformations that are nonrandomly associated with mutations in "eye malformation" genes may give clues to the specific developmental mechanisms that are disrupted. In our study, we identified one individual with an *OTX2* mutation associated with unilateral microtia. Recently another unpublished child with bilateral microtia associated with BA has been identified in our laboratory (K. M. Girisha, unpubl. data), suggesting that this is a genuine association.

Intracerebral abnormalities are described in 30% of patients with anophthalmia-plus syndrome (reviewed in Makhoul et al. [2007]). *SOX2* expression plays a crucial role in brain development, in particular the pituitary gland and hippocampal formation (Sisodiya et al. 2006;

Kelberman et al. 2008; Alatzoglou et al. 2011). Sox2 expression was identified in the forebrain, within Rathke's pouch and throughout the anterior but not posterior pituitary development, in the hypothalamus, and within neural ectoderm during human embryonic development (Kelberman et al. 2008), which becomes more restricted to the ventricular zone cells at midgestation (Sisodiva et al. 2006). Individuals with SOX2 mutations are reported to have intracerebral anomalies including mesial-temporal malformation, hypoplasia or ectopia of the anterior pituitary gland or corpus callosum hypoplasia (Fantes et al. 2003; Ragge et al. 2005b; Sisodiya et al. 2006; Kelberman et al. 2008; Schneider et al. 2008). Alatzoglou et al. (2011) reported two children with SOX2 HI, who developed slowly progressing hypothalamo-pituitary tumors.

Mutations in *SOX2* were associated with central nervous system (CNS) abnormalities outside the optic tract in all but two of the affected individuals on whom neuroimaging was available. Cerebral MRI scans had not been performed on three of the affected individuals, two of these were affected mothers. Most of the affected children showed midline anomalies such as cysts in the septum pellucidum or pineal gland, small corpus callosum or cavum vergae. Pituitary functional testing is not available from the children with *SOX2* mutations. Several children have growth measurement that map below the third percentile for height and or weight, indicating possible hormonal deficiency.

Mutations in OTX2 are associated with pituitary structural abnormalities such as anterior hypoplastic and ectopic or absent posterior pituitary gland (Nolen et al. 2006; Diaczok et al. 2008; Tajima et al. 2009; Dateki et al. 2010; Schilter et al. 2011) and/or hormone deficiency (Nolen et al. 2006; Dateki et al. 2008, 2010; Diaczok et al. 2008; Tajima et al. 2009; Schilter et al. 2011). Partial or global growth hormone deficiency is the most common observed hormonal abnormality in patients with OTX2 mutations. Other cerebral abnormalities associated with OTX2 mutations are corpus callosum hypoplasia (Ragge et al. 2005a; Nolen et al. 2006), abnormal hippocampus (Ragge et al. 2005a; Dateki et al. 2008), ventriculomegaly (Ragge et al. 2005a; Nolen et al. 2006), or absent pineal gland (Henderson et al. 2007). One of the five children reported in our group showed a small pituitary gland. Cerebral MRI was performed in this child at age 4.7 years in comparison with the MRI scans performed between ages one day to 6 months in the other four children with OTX2 mutations. Structural pituitary abnormalities in those children cannot be entirely ruled out because of the early age of imaging. Pituitary function is not available in our patient group. However, one child is below the third percentile for growth and weight, and two other children are below

the third percentile weight. It is important that a high index of suspicion for functional pituitary anomalies is maintained for children with loss-of-function mutations in both *OTX2* and *SOX2*.

The absence of any intellectual disability and the relatively mild pulmonary phenotype in the boy with a compound heterozygous mutation in *STRA6* is interesting. This confirms that *STRA6* should be considered a rare but important cause of isolated ocular malformations in addition to the severe lethal multisystem disorders that were observed in the originally reported cases.

No mutations were identified in five of the eight genes screened: *PAX6* (paired domain), *BMP4*, *SMOC1*, *FOXE3*, and *RAX*. This may relate to the size of the cohort that was screened or, for the autosomal recessive loci (*SMOC1*, *FOXE3*, and *RAX*), population differences in disease allele frequencies and/or rates of consanguinity. While it is difficult to make firm conclusion, based on the published literature (summarized in Table S1) and our own unpublished data, *BMP4* and *RAX*, in particular, appear to be very rare causes of anophthalmia.

This study does have implications for the clinical molecular approach to the diagnosis of individuals with severe eye malformations. A screen for heterozygous loss-of-function mutations in either SOX2 or OTX2 should clearly be the first line test that will have a significant detection rate in cases of anophthalmia. It would also be reasonable to include STRA6 in the initial analysis. However, different eve malformations are likely to require specific mutation screening strategies. None of these genes screened here represent significant causative loci for ocular coloboma, the single most common major eve malformation (D. R. FitzPatrick, unpubl. data). This may reflect genuine differences of the developmental pathology between these apparently overlapping classes of eye malformation but useful analysis must await the identification of the major causative loci for coloboma.

There remain many individuals in this cohort for whom we have not been able to identify a specific genetic cause. Whole genome and exome sequencing will be an important next step to identify new genes and/or genetic mechanisms that may account for this very interesting and important group of malformations.

## **Author Contributions**

C. G.-K., V. V. H., and D. R. F. conceived and planned the project; C. G.-K. and D. R. F. wrote the manuscript with contributions from K. W. and M. A.; C. G.-K. and R. F. G. examined all the cases; C. G.-K. and S. T. collated and analyzed the clinical data; T. Z. provided clinical data; V. K. reassessed all MRI images; K. W. performed intragenic mutation analysis; M. A. performed genomic copy number analysis; J. K. R. performed FISH analysis; D. R. F., K. W., and M. A. collectively interpreted each mutation.

## **Conflict of Interest**

None declared.

#### References

- Abouzeid, H., G. Boisset, T. Favez, M. Youssef, I. Marzouk, N. Shakankiry, et al. 2011. Mutations in the SPARC-related modular calcium-binding protein 1 gene, *SMOC1*, cause Waardenburg anophthalmia syndrome. Am. J. Hum. Genet. 88:92–98.
- Adzhubei, I. A., S. Schmidt, L. Peshkin, V. E. Ramensky, A. Gerasimova, P. Bork, et al. 2010. A method and server for predicting damaging missense mutations. Nat. Methods 7:248–249.
- Alatzoglou, K. S., C. L. Andoniadou, D. Kelberman, C. R. Buchanan, J. Crolla, M. C. Arriazu, et al. 2011. SOX2 haploinsufficiency is associated with slow progressing hypothalamo-pituitary tumours. Hum. Mutat. 32:1376–1380.

Arnold, S. R., D. D. Debich-Spicer, J. M. Opitz, and E. Gilbert-Barness. 2003. Documentation of anomalies not previously described in Fryns syndrome. Am. J. Med. Genet. A 116A:179–182; discussion 183.

Avilion, A. A., S. K. Nicolis, L. H. Pevny, L. Perez, N. Vivian, and R. Lovell-Badge. 2003. Multipotent cell lineages in early mouse development depend on SOX2 function. Genes Dev. 17:126–140.

Bakrania, P., M. Efthymiou, J. C. Klein, A. Salt, D. J. Bunyan, A. Wyatt, et al. 2008. Mutations in *BMP4* cause eye, brain, and digit developmental anomalies: overlap between the *BMP4* and hedgehog signaling pathways. Am. J. Hum. Genet. 82:304–319.

Bardakjian, T., A. Weiss, and A. S. Schneider. 1993. Anophthalmia/Microphthalmia overview. GeneReviews [Internet].

Chassaing, N., B. Gilbert-Dussardier, F. Nicot, V. Fermeaux, F. Encha-Razavi, M. Fiorenza, et al. 2007. Germinal mosaicism and familial recurrence of a *SOX2* mutation with highly variable phenotypic expression extending from AEG syndrome to absence of ocular involvement. Am. J. Med. Genet. A 143:289–291.

Cole, T. J., J. V. Freeman, and M. A. Preece. 1998. British 1990 growth reference centiles for weight, height, body mass index and head circumference fitted by maximum penalized likelihood. Stat. Med. 17:407–429.

Dateki, S., M. Fukami, N. Sato, K. Muroya, M. Adachi, and T. Ogata. 2008. OTX2 mutation in a patient with anophthalmia, short stature, and partial growth hormone deficiency: functional studies using the IRBP, HESX1, and POU1F1 promoters. J. Clin. Endocrinol. Metab. 93:3697– 3702.

Dateki, S., K. Kosaka, K. Hasegawa, H. Tanaka, N. Azuma, S. Yokoya, et al. 2010. Heterozygous orthodenticle homeobox 2 mutations are associated with variable pituitary phenotype. J. Clin. Endocrinol. Metab. 95:756–764.

Diaczok, D., C. Romero, J. Zunich, I. Marshall, and S. Radovick. 2008. A novel dominant negative mutation of *OTX2* associated with combined pituitary hormone deficiency. J. Clin. Endocrinol. Metab. 93:4351–4359.

Duke-Elder, S. 1964. Anophthalmos and extreme microphthalmos. Pp. 416–423 *in* S. Duke-Elder, ed. System of ophthalmology. Mosby, St. Louis, MO.

Eitner, S., M. S. Urschitz, A. Guenther, P. M. Urschitz-Duprat, B. Bohnhorst, M. Schlaud, et al. 2007. Sleep problems and daytime somnolence in a German population-based sample of snoring school-aged children. J. Sleep Res. 16:96–101.

Faivre, L., K. A. Williamson, V. Faber, N. Laurent, M. Grimaldi, C. Thauvin-Robinet, et al. 2006. Recurrence of *SOX2* anophthalmia syndrome with gonosomal mosaicism in a phenotypically normal mother. Am. J. Med. Genet. A 140:636–639.

Fantes, J. A., E. Boland, J. Ramsay, D. Donnai, M. Splitt, J. A. Goodship, et al. 2008. FISH mapping of de novo apparently balanced chromosome rearrangements identifies characteristics associated with phenotypic abnormality. Am. J. Hum. Genet. 82:916–926.

FitzPatrick, D. R. 1993. SOX2-related eye disorders. GeneReviews [Internet].

Glaser, T., L. Jepeal, J. G. Edwards, S. R. Young, J. Favor, and R. L. Maas. 1994. *PAX6* gene dosage effect in a family with congenital cataracts, aniridia, anophthalmia and central nervous system defects. Nat. Genet. 7:463–471.

Henderson, R. A., K. Williamson, S. Cumming, M. P. Clarke, S. A. Lynch, I. M. Hanson, et al. 2007. Inherited *PAX6*, *NF1* and *OTX2* mutations in a child with microphthalmia and aniridia. Eur. J. Hum. Genet. 15:898–901.

Huang, N., I. Lee, E. M. Marcotte, and M. E. Hurles. 2010. Characterising and predicting haploinsufficiency in the human genome. PLoS Genet. 6:e1001154.

Kamachi, Y., K. S. Cheah, and H. Kondoh. 1999. Mechanism of regulatory target selection by the SOX high-mobilitygroup domain proteins as revealed by comparison of SOX1/ 2/3 and SOX9. Mol. Cell. Biol. 19:107–120.

Kelberman, D., S. C. de Castro, S. Huang, J. A. Crolla, R. Palmer, J. W. Gregory, et al. 2008. SOX2 plays a critical role in the pituitary, forebrain, and eye during human embryonic development. J. Clin. Endocrinol. Metab. 93:1865–1873.

Kumar, P., S. Henikoff, and P. C. Ng. 2009. Predicting the effects of coding non-synonymous variants on protein

Fantes, J., N. K. Ragge, S. A. Lynch, N. I. McGill, J. R. Collin, P. N. Howard-Peebles, et al. 2003. Mutations in SOX2 cause anophthalmia. Nat. Genet. 33:461–463.

function using the SIFT algorithm. Nat. Protoc. 4:1073–1081.

Leichtman, L. G., B. Wood, and R. Rohn. 1994. Anophthalmia, cleft lip/palate, facial anomalies, and CNS anomalies and hypothalamic disorder in a newborn: a midline developmental field defect. Am. J. Med. Genet. 50:39–41.

Lequeux, L., M. Rio, A. Vigouroux, M. Titeux, H. Etchevers, F. Malecaze, et al. 2008. Confirmation of *RAX* gene involvement in human anophthalmia. Clin. Genet. 74:392–395.

Makhoul, I. R., M. Soudack, O. Kochavi, J. N. Guilburd, S. Maimon, and R. Gershoni-Baruch. 2007. Anophthalmiaplus syndrome: a clinical report and review of the literature. Am. J. Med. Genet. A 143:64–68.

Mihelec, M., P. Abraham, K. Gibson, R. Krowka, R. Susman, R. Storen, et al. 2009. Novel SOX2 partner-factor domain mutation in a four-generation family. Eur. J. Hum. Genet. 17:1417–1422.

Nolen, L. D., D. Amor, A. Haywood, L. St Heaps, C. Willcock, M. Mihelec, et al. 2006. Deletion at 14q22-23 indicates a contiguous gene syndrome comprising anophthalmia, pituitary hypoplasia, and ear anomalies. Am. J. Med. Genet. A 140:1711–1718.

Okada, I., H. Hamanoue, K. Terada, T. Tohma, A. Megarbane, E. Chouery, et al. 2011. *SMOC1* is essential for ocular and limb development in humans and mice. Am. J. Hum. Genet. 88:30–41.

Pasutto, F., H. Sticht, G. Hammersen, G. Gillessen-Kaesbach, D. R. Fitzpatrick, G. Nurnberg, et al. 2007. Mutations in *STRA6* cause a broad spectrum of malformations including anophthalmia, congenital heart defects, diaphragmatic hernia, alveolar capillary dysplasia, lung hypoplasia, and mental retardation. Am. J. Hum. Genet. 80:550–560.

Ragge, N. K., A. G. Brown, C. M. Poloschek, B. Lorenz,R. A. Henderson, M. P. Clarke, et al. 2005a. Heterozygous mutations of *OTX2* cause severe ocular malformations. Am. J. Hum. Genet. 76:1008–1022.

Ragge, N. K., B. Lorenz, A. Schneider, K. Bushby, L. de Sanctis, U. de Sanctis, et al. 2005b. SOX2 anophthalmia syndrome. Am. J. Med. Genet. A 135:1–7; discussion 8.

Rainger, J., E. van Beusekom, J. K. Ramsay, L. McKie, L.
Al-Gazali, R. Pallotta, et al. 2011. Loss of the BMP antagonist, SMOC-1, causes ophthalmo-acromelic (Waardenburg Anophthalmia) syndrome in humans and mice. PLoS Genet. 7:e1002114.

Reis, L. M., R. C. Tyler, A. Schneider, T. Bardakjian, J. M. Stoler, S. B. Melancon, et al. 2010. *FOXE3* plays a significant role in autosomal recessive microphthalmia. Am. J. Med. Genet. A 152A:582–590.

Remenyi, A., K. Lins, L. J. Nissen, R. Reinbold, H. R. Scholer, and M. Wilmanns. 2003. Crystal structure of a POU/HMG/DNA ternary complex suggests differential assembly of Oct4 and Sox2 on two enhancers. Genes Dev. 17:2048–2059. Scaffidi, P., and M. E. Bianchi. 2001. Spatially precise DNA bending is an essential activity of the sox2 transcription factor. J. Biol. Chem. 276:47296–47302.

Schilter, K. F., A. Schneider, T. Bardakjian, J. F. Soucy, R. C. Tyler, L. M. Reis, et al. 2011. *OTX2* microphthalmia syndrome: four novel mutations and delineation of a phenotype. Clin. Genet. 79:158–168.

Schneider, A., T. M. Bardakjian, J. Zhou, N. Hughes, R. Keep, D. Dorsainville, et al. 2008. Familial recurrence of *SOX2* anophthalmia syndrome: phenotypically normal mother with two affected daughters. Am. J. Med. Genet. A 146A:2794–2798.

Schneider, A., T. Bardakjian, L. M. Reis, R. C. Tyler, and E. V. Semina. 2009. Novel SOX2 mutations and genotypephenotype correlation in anophthalmia and microphthalmia. Am. J. Med. Genet. A 149A:2706–2715.

Shah, S. P., A. E. Taylor, J. C. Sowden, N. K. Ragge, I. Russell-Eggitt, J. S. Rahi, et al. 2011. Anophthalmos, microphthalmos, and typical coloboma in the United Kingdom: a prospective study of incidence and risk. Invest. Ophthalmol. Vis. Sci. 52:558–564.

Shah, S. P., A. E. Taylor, J. C. Sowden, N. Ragge, I. Russell-Eggitt, J. S. Rahi, et al. 2012. Anophthalmos, microphthalmos, and coloboma in the United Kingdom: clinical features, results of investigations, and early management. Ophthalmology 119:362–368.

Sisodiya, S. M., N. K. Ragge, G. L. Cavalleri, A. Hever, B. Lorenz, A. Schneider, et al. 2006. Role of SOX2 mutations in human hippocampal malformations and epilepsy. Epilepsia 47:534–542.

Stark, Z., R. Storen, B. Bennetts, R. Savarirayan, and R. V. Jamieson. 2011. Isolated hypogonadotropic hypogonadism with SOX2 mutation and anophthalmia/ microphthalmia in offspring. Eur. J. Hum. Genet. 19:753– 756.

Tajima, T., A. Ohtake, M. Hoshino, S. Amemiya, N. Sasaki, K. Ishizu, et al. 2009. OTX2 loss of function mutation causes anophthalmia and combined pituitary hormone deficiency with a small anterior and ectopic posterior pituitary. J. Clin. Endocrinol. Metab. 94: 314–319.

Tavtigian, S. V., A. M. Deffenbaugh, L. Yin, T. Judkins,
T. Scholl, P. B. Samollow, et al. 2006. Comprehensive statistical study of 452 BRCA1 missense substitutions with classification of eight recurrent substitutions as neutral.
J. Med. Genet. 43:295–305.

Voronina, V. A., E. A. Kozhemyakina, C. M. O'Kernick, N. D. Kahn, S. L. Wenger, J. V. Linberg, et al. 2004. Mutations in the human *RAX* homeobox gene in a patient with anophthalmia and sclerocornea. Hum. Mol. Genet. 13:315–322.

Warburg, M., H. Jensen, J. U. Prause, S. Bolund, F. Skovby, and M. J. Miranda. 1997. Anophthalmia-microphthalmiaoblique clefting syndrome: confirmation of the Fryns anophthalmia syndrome. Am. J. Med. Genet. 73:36–40.

- Weier, H. U., J. N. Lucas, M. Poggensee, R. Segraves, D. Pinkel, and J. W. Gray. 1991. Two-color hybridization with high complexity chromosome-specific probes and a degenerate alpha satellite probe DNA allows unambiguous discrimination between symmetrical and asymmetrical translocations. Chromosoma 100:371–376.
- Weiss, A. H., B. G. Kousseff, E. A. Ross, and J. Longbottom. 1989a. Complex microphthalmos. Arch. Ophthalmol. 107:1619–1624.
- Weiss, A. H., B. G. Kousseff, E. A. Ross, and J. Longbottom. 1989b. Simple microphthalmos. Arch. Ophthalmol. 107:1625–1630.
- Wyatt, A., P. Bakrania, D. J. Bunyan, R. J. Osborne, J. A. Crolla, A. Salt, et al. 2008. Novel heterozygous *OTX2* mutations and whole gene deletions in anophthalmia, microphthalmia and coloboma. Hum. Mutat. 29:E278–83.
- Yeo, G., and C. B. Burge. 2004. Maximum entropy modeling of short sequence motifs with applications to RNA splicing signals. J. Comput. Biol. 11:377–394.

## **Supporting Information**

Additional Supporting Information may be found in the online version of this article:

**Figure S1.** Array CGH identified three heterozygous deletions encompassing the genes *OTX2* and *SOX2*. (A) Normalised log2 ratios indicating two deletions of *OTX2* in CaseID 3000 and CaseID 3346. (B) Normalised log2 ratios showing a deletion of *SOX2* in CaseID 2850.

Figure S2. Intragenic mutations identified in 12 families. A pedigree, mutation summary, and sequence chromatogram(s) are shown for each family with an identified intragenic mutation: eight SOX2 mutation families, three OTX2 mutation families and one STRA6 mutation family. Excepting the parents in the recessive STRA6 family, all individuals carrying a mutation are indicated by CaseID. For each pedigree all known affected individuals are shown, and all individuals shown were tested for the identified mutation. Unfilled symbols containing N represent unaffected individual with wild-type sequence; solid filled symbol, affected individual carrying mutation(s); dotted filled symbol, unaffected individual carrying mutation. All sequence chromatograms show the forward read, except for FamID 2867 where the reverse read is shown for clarity of data in a Gln (Q) repeat region. The wildtype reference sequence used for each gene is as follows: SOX2, NT\_005612.15 GI:88966845; OTX2, NT\_026437.11 GI:51493278; STRA6, NG\_009207.1 GI:219275560. Table S1. Reported studies.