

Open Access Maced J Med Sci electronic publication ahead of print,
published on January 10, 2018 as <https://doi.org/10.3889/oamjms.2018.028>

ID Design Press, Skopje, Republic of Macedonia
Open Access Macedonian Journal of Medical Sciences.
Special Issue: Global Dermatology-2
<https://doi.org/10.3889/oamjms.2018.028>
eISSN: 1857-9655
Case Report



Cutaneous Leishmaniasis – A Case Series from Dresden

Uwe Wollina^{1*}, André Koch¹, Claudio Guarneri², Georgi Tchernev^{3,4}, Torello Lotti⁵

¹*Städtisches Klinikum Dresden - Department of Dermatology and Allergology, Dresden, Germany;* ²*Department of Clinical Experimental Medicine, Unit of Dermatology, at the University of Messina (Italy), C/O A.O.U. "G. Martino", via Consolare Valeria, 1, 98125 Messina, Italy,* ³*Department of Dermatology, Venereology and Dermatologic Surgery, Medical Institute of Ministry of Interior, Sofia, Bulgaria;* ⁴*Onkoderma Polyclinic for Dermatology and Dermatologic Surgery, Sofia, Bulgaria;* ⁵*University of Rome G. Marconi, Institute of Dermatology, Rome 00186, Italy*

Abstract

Citation: Wollina U, Koch A, Guarneri C, Tchernev G, Lotti T. Cutaneous Leishmaniasis – A Case Series from Dresden Open Access Maced J Med Sci. <https://doi.org/10.3889/oamjms.2018.028>

Keywords: Leishmaniasis; Protozoa; Cutaneous infection; Traveler's diseases; Displaced people

***Correspondence:** Uwe Wollina, Städtisches Klinikum Dresden - Department of Dermatology and Allergology, Dresden, Sachsen, Germany. E-mail: wollina-uw@khdf.de

Received: 08-Aug-2017; **Revised:** 06-Sep-2017; **Accepted:** 07-Sep-2017; **Online first:** 10-Jan-2018

Copyright: © 2018 Uwe Wollina, André Koch, Claudio Guarneri, Georgi Tchernev, Torello Lotti. This is an open-access article distributed under the terms of the Creative Commons Attribution-NonCommercial 4.0 International License (CC BY-NC 4.0)

Funding: This research did not receive any financial support

Competing Interests: The authors have declared that no competing interests exist

Leishmaniasis is world-wide one of the most common infectious disorders caused by protozoa. Due to the climate change, there is a risk of further spread of the disease to central and northern Europe. Another important issue is the high number of refugees from Syria since Syria is one of the hot spots of Old World leishmaniasis. We report on single-centre experience with leishmaniasis in the capital of Saxony, Dresden, during the years 2001 to 2017. We noted a substantial increase in the last five years. Once a very rare exotic disorder in Germany, cutaneous leishmaniasis has become a reality and physicians should be aware of it. A significant number of cases are from Syrian refugees; other cases had been acquired by tourists in the Mediterranean region!

Introduction

The climate change has the potential for distribution and epidemiology of skin diseases. In case of infectious dermatoses, climate may modulate the distribution of both, pathogens and vectors [1].

Leishmaniasis is a protozoal disease with cutaneous, mucocutaneous and visceral subtypes. World-wide, about two million people are affected. Pathogens are Trypanosoma-like Leishmania with the major subgenera Leishmania and Viannia. Around 20 species have been identified so far.

Cutaneous leishmaniasis is classified into Old World- and New World- disease. Also, there is mucocutaneous and visceral leishmaniasis, also known as Kala-Azar [2].

The classical distribution of leishmaniasis is Central and South Americas, China, Sri Lanka, the

Indian subcontinent, North, East, West and Central Africa, Middle East, and the Mediterranean. Transmission occurs by blood-sucking female insects of the genus Phlebotomus (Old World) and Lutzomyia (New World). Pathogen reservoir includes rodents, canine, feline, and humans. The incubation period may vary between some weeks and several months. The protozoa are located intracellular and modify the host response reactions immunologically [3].

Entomological investigations suggest changes in the geographical distribution of Leishmania vectors. An increased risk for vectors has been calculated for the European Atlantic coast, Austria, Germany, and Switzerland [4]. In Germany, there are two possible mosquito vectors, i.e. Phlebotomus (P.) mascittii and P. perniciosus [5]. In Northern Italy, Ixodes ricinus had been identified as another possible vector since 7.5% of all tick bites had a positive polymerase chain reaction (PCR) for Leishmania (L.) infantum [6]. PCR plus sequencing and/ or multiple restriction enzyme

digestions (RFLP) is now considered as gold standard in diagnosis [7].

We report on cutaneous leishmaniasis cases, diagnosed and treated at our department during the years 2001 - July 2017.

Patients and Methods

This is a single-centre retrospective study using the patient files at the academic teaching hospital Dresden-Friedrichstadt from January 2001 to July 2017. All patients that could be identified by diagnosis of cutaneous leishmaniasis were included.

Results

We identified nine patients – 6 males and three females – with age between 1.5 years and 33 years. Five patients were refugees from Aleppo, Syria (Table 1).

Table 1: Cutaneous leishmaniasis 2001-17 (PR, partial remission; CR, complete remission)

No.	Age years	Sex	Infection from	Clinical presentation	Diagnosis	Treatment and outcome
1 [3]	18	m	Northern Italy tourist	verrucous plaque, nose	histology	fluconazole 2 x 200 mg/d, CR after 7 months
2 [3]	16	f	Syria tourist	papule, cheek	histology	intralesional injections of 20 mg/kg body weight meglumine stibnite every 3 days, CR after 1.5 months
3	33	m	Crete business trip	papule, cheek	histology	itraconazole 200 mg/d for 6 weeks, CR after 8 weeks
4	6	m	Syria refugee	nose, cheek, side brow		3 x glucantime 1.5 mg/ 5 ml every week, CR after 5 weeks
5	10	m	Syria refugee	partly verrucous plaques, corner of the mouth, ear, hand	clinical	3 x glucantime 1.5 mg/ 5 ml every week, CR after 5 weeks
6	9	m	Syria refugee	indurated plaques, eyebrow, cheek, ear	clinical	3 x glucantime 1.5 mg/ 5 ml every week, CR after 5 weeks
7	14	m	Syria refugee	partly ulcerated plaques, hands, lower arm	histology	3 x glucantime 1.5 mg/ 5 ml every week, CR after 5 weeks
8	2	f	Syria refugee	papules, cheek	clinical	3 x glucantime 1.5 mg/ 5 ml every week, PR after 5 weeks
9	1.5	f	Sicily tourist	ulceration cheek	PCR <i>L. infantum</i>	paromomycin ointment, CR after 8 weeks

All cases were identified since 2013; there was not a single case before. The lesions developed up to 6 months before a diagnosis was confirmed. Major differential diagnoses were pyoderma and infected insect bites. The diagnosis was confirmed by histologic proof of intracellular amastigotes in eosin-hematoxylin or Giemsa stains. Four cases occurred in a single family. Here, we decided to confirm clinical diagnosis in the oldest child only. In another infant, infected with Sicily, polymerase chain reaction (PCR) was performed at the Benhard-Nocht-Institute for Tropical Medicine, Hamburg. PCR was positive for *Leishmania* spp., sequencing excluded *L. braziliensis* and *L. major* complex but confirmed *L. donovani* complex. Eventually, *L. infantum* infection could be

belayed. Other infections were acquired during holidays in Northern Italy and Crete, Greece.



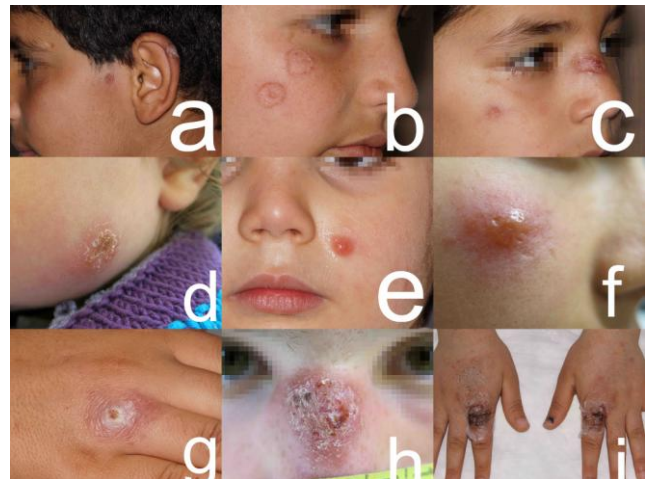

Figure 1: Clinical presentations of Old World cutaneous leishmaniasis. (a) Plaques; (b) Atrophic plaques; (c) Plaque with elevated borders; (d) Ulcerated plaque with eschar; (e) Firm nodule; (f) Abscess-like nodule; (g) Erosive plaques; (h) Verrucous plaque; (i) Eczematous lesions

We used pentavalent antimonials (Glucantime) (n = 5), meglumine stibnite (n = 1), azole derivatives (n = 2) or paromomycin ointment (n = 1) to treat our patients. Eight patients achieved a complete remission (CR), one achieved a partial remission (PR). In the latter two cases, treatment is continued. Treatment was well tolerated. To reduce the injection-associated pain, topical lidocaine/prilocaine ointment (EMLA® cream) was applied. We observed single delayed oedema after the second injection of glucantime on the cheek. With systemic corticosteroids, oedema disappeared within three days.

Cutaneous leishmaniasis healed leaving scars (n = 7) and/or post-inflammatory hyperpigmentation (n = 4).

Discussion

We identified nine cases of cutaneous leishmaniasis (Old World) in the last 16 years. All but one patient were infants, children and adolescents [8][9][10]. Five patients were from Aleppo, Syria, coming to Saxony as refugees. The most common sites affected, were head-and-neck region and hands not covered by clothes. In Aleppo and the surrounding northern area of Syria, *L. major* is the major pathogen [11]. *L. infantum* is the dominant species in Sicily [12].

In Germany 130 cases of leishmaniasis were registered from September 2000 and May 2007 with 96 cutaneous and mucocutaneous disorders. Tourists represented the greatest group [13]. In Europe

EuroTravNet identified three hot spots for Leishmania infections in Europe, i.e. Spain, Malta, and Italy [14]. The largest outbreak of European leishmaniasis occurred in 2009 in Fuenlabrada, Spain, with 90 adult patients with either localised Leishmania lymphadenopathy or visceral leishmaniasis (81%) [15].

In recent years, refugees and asylum seekers from the Middle East and North Africa have become more important in that manner. The official number of refugees registered in Saxony was 69,900 in 2015. In May 2017, around 25,000 refugees and asylum seekers officially lived in Saxony [16]. Outbreaks of cutaneous leishmaniasis have been reported from refugee camps in Lebanon and Turkey [17][18][19], but neither from Switzerland nor Germany [20][21][22].

Another important source of infections are pets serving as a pathogen reservoir. Canine and feline infections from animals taken by tourists to endemic regions of the Mediterranean, and dogs and cats imported from there represent a risk factor for leishmaniasis spread in Central Europe [23].

Treatment is dependent on clinical symptoms. Miltefosine, pentavalent antimonials, paromomycin and azole derivatives are treatment options. Recently, case reports about successful photodynamic therapy have appeared, but systematic trials are missing [7][9]. In general, the safety of drug therapy is good. The adverse effects associated with miltefosine were vomiting, nausea, kintosis, headache, diarrhea, and an increase in aminotransferases and creatinine. The most frequently reported clinical adverse effects of pentavalent antimonials and pentamidine were musculoskeletal pain, gastrointestinal problems, and headache. Electrocardiographic QTc interval prolongation and increase in liver and pancreatic enzymes were also seen [24]. We observed a facial edema after second injection with glucantime, that responded rapidly to systemic corticosteroids. The third injection was tolerated well.

References

- Andersen LK, Hercogová J, Wollina U, Davis MD. Climate change and skin disease: a review of the English-language literature. *Int J Dermatol.* 2012; 51: 656-61. <https://doi.org/10.1111/j.1365-4632.2011.05258.x> PMID:22607281
- Handler MZ, Patel PA, Kapila R, Al-Qubati Y, Schwartz RA. Cutaneous and mucocutaneous leishmaniasis. Clinical perspectives. *J Am Acad Dermatol.* 2015; 73: 897-908. <https://doi.org/10.1016/j.jaad.2014.08.051> PMID:26568335
- Savoia D. Recent updates and perspectives on leishmaniasis. *J Infect Dev Ctries.* 2015; 9: 588-96. <https://doi.org/10.3855/jidc.6833> PMID:26142667
- Medlock JM, Hansford KM, Van Bortel W, Zeller H, Alten B. A summary of the evidence for the change in European distribution of phlebotomine sand flies (Diptera: Psychodidae) of public health importance. *J Vector Ecol.* 2014; 39: 72-7. <https://doi.org/10.1111/j.1948-7134.2014.12072.x> PMID:24820558
- Mencke N. The importance of canine leishmaniosis in non-endemic areas, with special emphasis on the situation in Germany. *Berl Munch Tierarztl Wochenschr.* 2011; 124: 434-42. PMID:22191164
- Salvatore D, Aureli S, Baldelli R, Di Francesco A, Tampieri MP, Galuppi R. Molecular evidence of Leishmania infantum in Ixodes ricinus ticks from dogs and cats, in Italy. *Vet Ital.* 2014; 50: 307-12. PMID:25546069
- Boecken G, Sunderkötter C, Bogdan C, Weitzel T, Fischer M, Müller A, Löbermann M, Anders G, von Stebut E, Schunk M, Burchard G, Grobusch M, Bialek R, Harms-Zwischenberger G, Fleischer B, Pietras M, Faulde M, Erkens K; Germany Society of Dermatology; German Society of Tropical Medicine; German Society of Chemotherapy. Diagnosis and therapy of cutaneous and mucocutaneous leishmaniasis in Germany. *J Dtsch Dermatol Ges.* 2011; 9 (Suppl 8): 1-51. <https://doi.org/10.1111/j.1610-0379.2011.07820.x> PMID:22050890
- Raschke A, Wetzig T, Paasch U, Grunewald S, Simon JC. Firm blue-red solid nodules on the forehead of a 39-year-old patient. *J Dtsch Dermatol Ges.* 2005; 3: 919-20. <https://doi.org/10.1111/j.1610-0387.2005.05075.x> PMID:16232280
- Fink C, Toberer F, Enk A, Gholam P. Effective treatment of cutaneous leishmaniasis caused by Leishmania tropica with topical photodynamic therapy. *J Dtsch Dermatol Ges.* 2016; 14: 836-8. <https://doi.org/10.1111/ddg.13082> PMID:27509427
- Wollina U, Koch A, Schönlebe J, Tchernev G, Chokoeva AA, Lotti T. Non-healing facial lesions: cutaneous old world leishmaniasis in Dresden. *J Biol Regul Homeost Agents.* 2015; 29 (1 Suppl): 99-102. PMID:26016983
- Belazzoug S, Pralong F, Rioux JA. Un nouveau zymodeme de Leishmania tropica, agent du Bouton d'Alep (Syrie). *Archives de l'Institut Pasteur, Algérie.* 1988; 56: 95-9.
- Guarneri C, Wollina U, Chokoeva A, Lotti TM, Tchernev G. A strange infiltrative plaque on the face. *Braz J Infect Dis.* 2016; 20: 214-5. <https://doi.org/10.1016/j.bjid.2015.11.005> PMID:26748228
- Harms-Zwischenberger G, Bienzle U. Nach Deutschland importierte Leishmaniosen. *Dtsch Arztebl.* 2007; 104: A3108-13.
- Ehehalt U, Schunk M, Jensenius M, van Genderen PJ, Gkrania-Klotsas E, Chappuis F, Schlagenhauf P, Castelli F, Lopez-Velez R, Parola P, Burchard GD, Cramer JP. Leishmaniasis acquired by travellers to endemic regions in Europe: a EuroTravNet multi-centre study. *Travel Med Infect Dis.* 2014; 12: 167-72. <https://doi.org/10.1016/j.tmaid.2013.12.003> PMID:24388687
- Horrillo L, San Martín JV, Molina L, Madro-al E, Matía B, Castro A, García-Martínez J, Barrios A, Cabello N, Arata IG, Casas JM, Ruiz Giardin JM. Atypical presentation in adults in the largest community outbreak of leishmaniasis in Europe (Fuenlabrada, Spain). *Clin Microbiol Infect.* 2015; 21: 269-73. <https://doi.org/10.1016/j.cmi.2014.10.017> PMID:25658537
- Sächsische Staatskanzlei. <http://www.asylinfo.sachsen.de/>
- Saroufim M, Charafeddine K, Issa G, Khalifeh H, Habib RH, Berry A, Ghosn N, Rady A, Khalifeh I. Ongoing epidemic of cutaneous leishmaniasis among Syrian refugees, Lebanon. *Emerg Infect Dis.* 2014; 20: 1712-5. <https://doi.org/10.3201/eid2010.140288> PMID:25279543 PMID:PMC4193275
- Inci R, Ozturk P, Mulayim MK, Ozyurt K, Alatas ET, Inci MF. Effect of the Syrian civil war on prevalence of cutaneous leishmaniasis in southeastern Anatolia, Turkey. *Med Sci Monit.* 2015; 21: 2100-4. <https://doi.org/10.12659/MSM.893977> PMID:26190279 PMID:PMC4514268
- Koltas IS, Eroglu F, Alabaz D, Uzun S. The emergence of Leishmania major and Leishmania donovani in southern Turkey. *Trans R Soc Trop Med Hyg.* 2014; 108: 154-8. <https://doi.org/10.1093/trstmh/trt119> PMID:24449479
- Borelli S, Lautenschläger S. Hauterkrankungen bei Flüchtlingen. *Swiss Med Forum.* 2015; 50-51: 1174-5.

21. Alberer M, Wendeborn M, Löscher T, Seilmaier M. Spectrum of diseases occurring in refugees and asylum seekers: data from three different medical institutions in the Munich area from 2014 and 2015. *Dtsch Med Wochenschr.* 2016; 141: e8-e15. PMID:26710209
22. Wollina U, Gaber B, Mansour R, Langner D, Hansel G, Koch A. Dermatologic challenges of health care for displaced people. Lessons from a German emergency refugee camp. *Our Dermatol Online.* 2016; 7: 136-8. <https://doi.org/10.7241/ourd.20162.38>
23. Pennisi MG. Leishmaniosis of companion animals in Europe: an update. *Vet Parasitol.* 2015; 208: 35-47. <https://doi.org/10.1016/j.vetpar.2014.12.023> PMID:25573248
24. Oliveira LF, Schubach AO, Martins MM, Passos SL, Oliveira RV, Marzochi MC, Andrade CA. Systematic review of the adverse effects of cutaneous leishmaniasis treatment in the New World. *Acta Trop.* 2011; 118: 87-96. <https://doi.org/10.1016/j.actatropica.2011.02.007> PMID:21420925