

PDF hosted at the Radboud Repository of the Radboud University Nijmegen

The following full text is a postprint version which may differ from the publisher's version.

For additional information about this publication click this link.

<http://hdl.handle.net/2066/88437>

Please be advised that this information was generated on 2017-12-06 and may be subject to change.

Title Page

Type: Interesting Image

Title: Hardware Failure: a Potential Pitfall in Assessing Recurrent Ewing's Sarcoma on Bone Scintigraphy

Shortened title: Hardware failure or Recurrent Sarcoma

Authors: D. Vriens, MD*; A.I.J. Arens, MD*; J.W.J. de Rooy, MD†; H.W.B. Schreuder, MD, PhD‡; P.P.T. Brons, MD, PhD§; M. Gotthardt, MD, PhD*
Depts. of *Nuclear Medicine, †Radiology, ‡Orthopedic Surgery and §Pediatric Hemato-Oncology

Affiliation: Radboud University Nijmegen Medical Centre.
P.O. Box 9101, 6500 HB Nijmegen, the Netherlands

Correspondence: D. Vriens, MD

Department of Nuclear Medicine (internal postal code 444)

Radboud University Nijmegen Medical Centre

P.O. Box 9101, 6500 HB Nijmegen, the Netherlands

Phone: +31-24-3614048, Fax: +31-24-3618942

E-mail: D.Vriens@nucmed.umcn.nl

Disclosure: No funding was received for this work

Abstract:

A fourteen-year-old male was treated for non-metastasized femoral Ewing's Sarcoma with inductive and consolidation chemotherapy together with surgical resection of the diaphysis with interposition of an allograft. During follow-up, a remarkable increase in osteoblastic activity in the distal osteotomy plane was seen on ^{99m}Tc -HDP scintigraphy 29 months after surgery that was highly suspicious of recurrence. Revision of radiographs showed delayed consolidation, induced by failure of hardware as the cause of increased tracer uptake. This was confirmed 6 months later by scintigraphy. **Conclusion:** Bone scintigrams should be interpreted with available conventional X-rays to avoid false-positive results.

Keywords: Sarcoma, Ewing's; Radionuclide Imaging; Bony Callus; Pitfall

Legends:

Figure 1: Anterior planar bone scintigrams made 4h after injection of $\sim 500\text{Mbq}$ ^{99m}Tc -disodium hydroxymethylene diphosphonate (HDP) during follow-up of a patient with Ewing's sarcoma (ES). Images are resized to the same patient height.

A 14-year old boy initially presented with leg pain without trauma. Pre-treatment bone scintigraphy showed increased tracer concentration in the right femoral diaphysis on both early (not displayed) and late (A) series. In accordance with magnetic resonance imaging (MRI), which is suggested to be superior for local staging of ES due to its superior accuracy in assessing intramedullary and soft tissue extension^{1, 2}, this was most likely due to osteomyelitis. However, malignancy could not be excluded (differential diagnosis: ES and hematological malignancies). Histopathological examination proved ES. There was no evidence of metastases on chest CT³ and whole-body ^{18}F -FDG PET/CT⁴⁻⁸.

He was treated according to the EURO-E.W.I.N.G. protocol with a four-drug induction regimen, consisting of 6 cycles of vincristine, ifosfamide, doxorubicin and etoposide (VIDE) and a three-drug post-operative

regimen consisting of 8 cycles of vincristine, actinomycin D and ifosfamide (VAI).^{9, 10} In total 17cm of the femoral diaphysis was resected followed by reconstruction by an allograft femur shaft, a retrogradely placed intramedullary locked nail and a fixed angle femoral plate with screws. The resected diaphysis was without any sign of viable tumor cells. Since most relapses occur in the first three years (but can arise up to 19 years after surgical resection¹¹) careful follow-up for both recurrence and long-term sequelae of therapy, at least 4-6 times per year in the first three years, twice a year up to 5 years after treatment and at least once a year thereafter is warranted.¹⁰ This should include imaging for local recurrence by conventional X-ray, ^{99m}Tc diphosphonate bone scintigraphy and chest X-ray for pulmonary metastases.

Follow-up (B-D) by ^{99m}Tc-HDP bone scintigraphy showed decreasing osteoblastic activity at the proximal osteotomy plane corresponding to progressive fracture healing, but a stable and increased bone turnover up to 2 years postoperative (p.o.) in the distal anastomosis. Two and a half years p.o. (E), there was a sudden increase in osteoblastic activity which was highly suspicious of recurrent ES.

Figure 2: Anteroposterior conventional X-rays during postoperative surveillance of this patient scaled to the same femoral length. Progressive consolidation of the proximal osteotomy plane can be seen while healing of the distal anastomosis is delayed up to two years post-surgery (A-E) corresponding to the ^{99m}Tc-HDP scintigrams. First, the distal anti-rotation screw breaks (C) followed by failure of the femoral plate (F, figure 3), possibly due to extra stress on this piece of hardware. Fracture of hardware occurs in approximately 13% of the cases.¹² As a consequence, progressive consolidation and callus formation of the distal junction (F) is initiated, visible 29 months post-operatively. Union rate in these kind of allograft reconstructions is around 25%.¹² Interpretation of the bonescans without knowledge of time-dependent anatomical changes therefore may lead to the incorrect conclusion of recurrent ES instead of delayed union.

Figure 3: Lateral (left) and anteroposterior (right) detail of the distal osteotomy plane 29 months postoperative. The fracture of the femoral plate (arrows) causing the delayed consolidation can be seen.

Figure 4: Bone scintigram 4 hours after injection of ~500MBq of ^{99m}Tc-HDP (left) and plain anteroposterior conventional X-ray (right) 6 months later (35 months postoperative). The radiograph shows progressive healing of the distal osteotomy plane. Correspondingly the bone scan shows decreasing osteoblastic activity in comparison to the previous scan, confirming the diagnosis.

References

1. Bloem JL, Taminiau AH, Eulderink F, Hermans J, Pauwels EK. Radiologic staging of primary bone sarcoma: MR imaging, scintigraphy, angiography, and CT correlated with pathologic examination. *Radiology*. 1988;169:805-10.
2. Fletcher BD. Response of osteosarcoma and Ewing sarcoma to chemotherapy: imaging evaluation. *AJR Am J Roentgenol*. 1991;157:825-33.
3. Franzius C, Daldrup-Link HE, Sciuk J, Rummeny EJ, Bielack S, Jurgens H, et al. FDG-PET for detection of pulmonary metastases from malignant primary bone tumors: comparison with spiral CT. *Ann Oncol*. 2001;12:479-86.
4. Franzius C, Sciuk J, Daldrup-Link HE, Jurgens H, Schober O. FDG-PET for detection of osseous metastases from malignant primary bone tumours: comparison with bone scintigraphy. *Eur J Nucl Med*. 2000;27:1305-11.
5. Gyorke T, Zajic T, Lange A, Schafer O, Moser E, Mako E, et al. Impact of FDG PET for staging of Ewing sarcomas and primitive neuroectodermal tumours. *Nucl Med Commun*. 2006;27:17-24.
6. Kneisl JS, Patt JC, Johnson JC, Zuger JH. Is PET useful in detecting occult nonpulmonary metastases in pediatric bone sarcomas? *Clin Orthop Relat Res*. 2006;450:101-4.
7. Volker T, Denecke T, Steffen I, Misch D, Schonberger S, Plotkin M, et al. Positron emission tomography for staging of pediatric sarcoma patients: results of a prospective multicenter trial. *J Clin Oncol*. 2007;25:5435-41.
8. Gerth HU, Juergens KU, Dirksen U, Gerss J, Schober O, Franzius C. Significant benefit of multimodal imaging: PET/CT compared with PET alone in staging and follow-up of patients with Ewing tumors. *J Nucl Med*. 2007;48:1932-9.
9. Juergens C, Weston C, Lewis I, Whelan J, Paulussen M, Oberlin O, et al. Safety assessment of intensive induction with vincristine, ifosfamide, doxorubicin, and etoposide (VIDE) in the treatment of Ewing tumors in the EURO-E.W.I.N.G. 99 clinical trial. *Pediatr Blood Cancer*. 2006;47:22-9.
10. Paulussen M, Bielack S, Jurgens H, Casali PG. Ewing's sarcoma of the bone: ESMO clinical recommendations for diagnosis, treatment and follow-up. *Ann Oncol*. 2009;20 Suppl 4:140-2.

11. Hanna SA, David LA, Gikas PD, Tindall AJ, Cannon SR, Briggs TW. Very late local recurrence of Ewing's sarcoma--can you ever say 'cured'? A report of two cases and literature review. *Ann R Coll Surg Engl.* 2008;90:W12-5.
12. Bullens PH, Minderhoud NM, de Waal Malefijt MC, Veth RP, Buma P, Schreuder HW. Survival of massive allografts in segmental oncological bone defect reconstructions. *Int Orthop.* 2009;33:757-60.



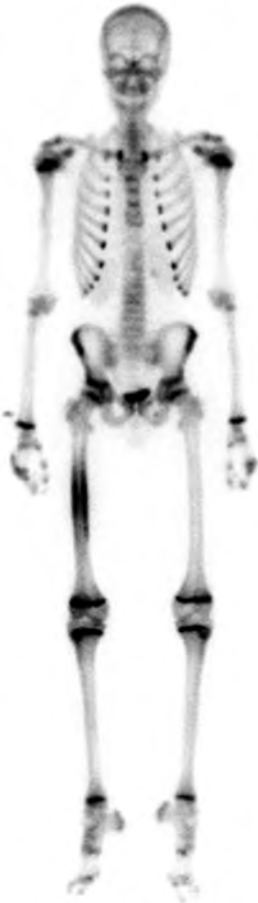

A – pre-operative



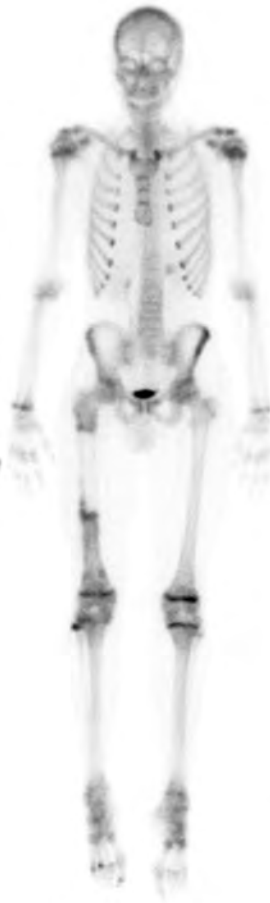

B – 11mo p.o.



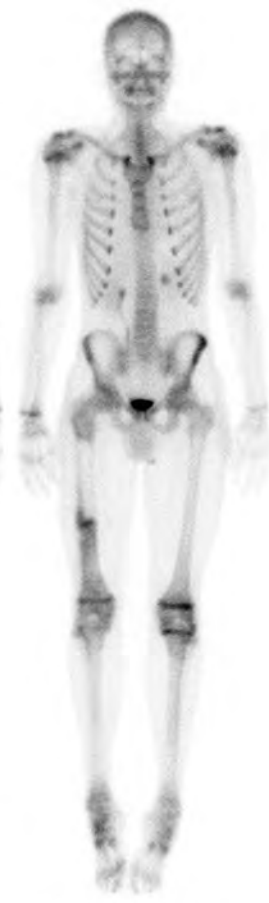

C – 17mo p.o.



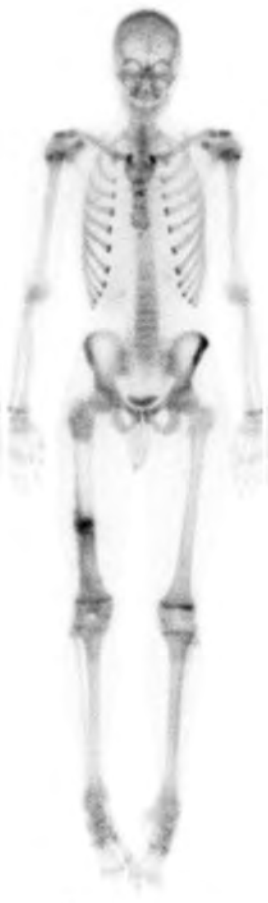

D – 23mo p.o.



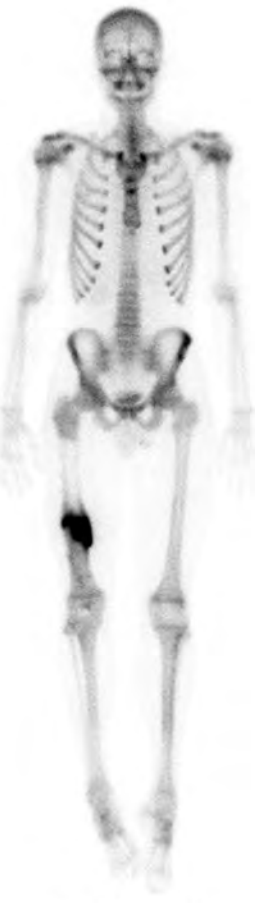

E – 29mo p.o.



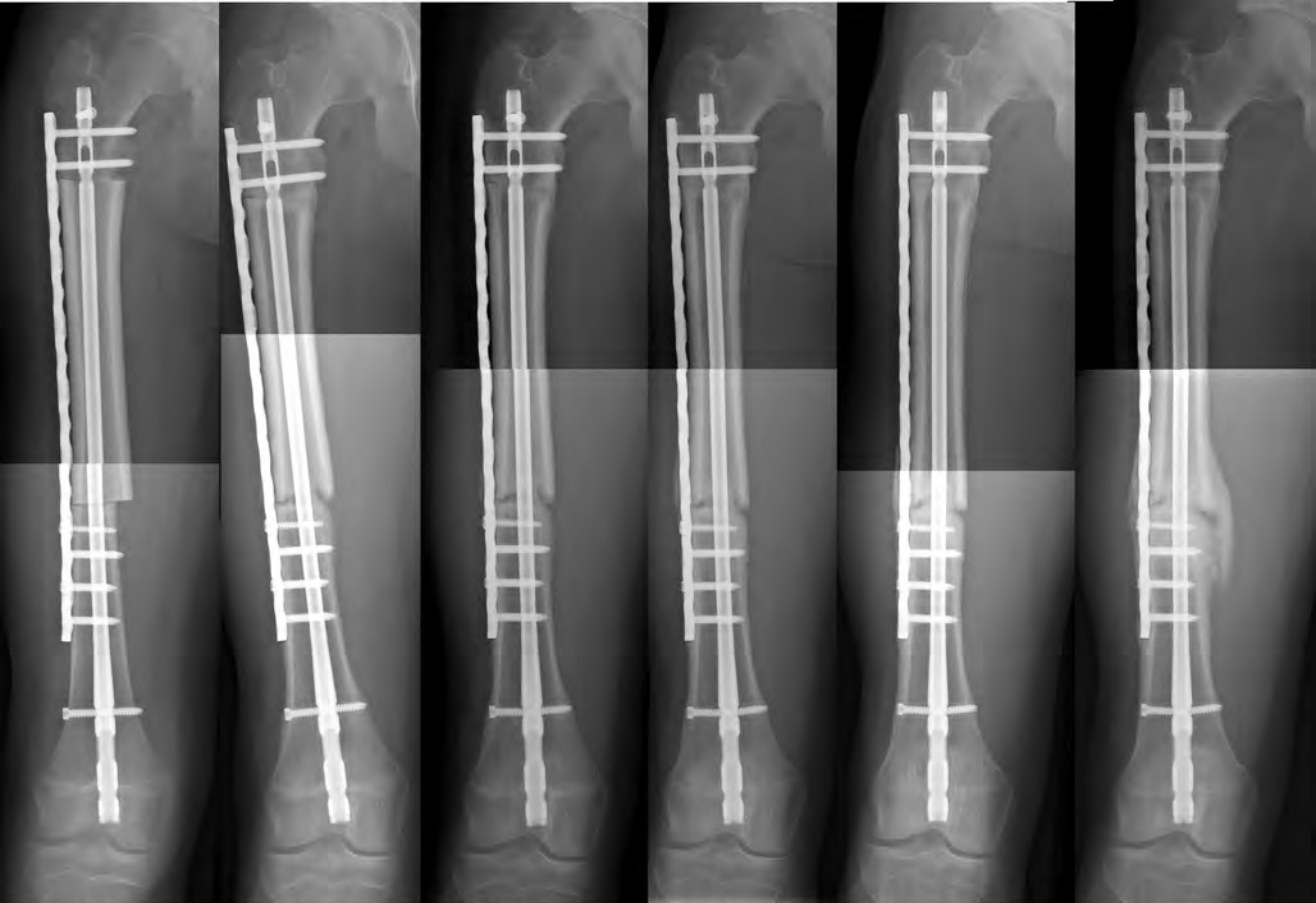

A – 1mo p.o. B – 11mo p.o. C – 13mo p.o. D – 17mo p.o. E – 23mo p.o. F – 29mo p.o.

