



Title	Palliative gastrostomy in the setting of voluminous ascites
Author(s)	O'Connor, Owen J.; Diver, Elizabeth; McDermott, Shaunagh; Covarrubias, Diego A.; Shelly, Martin J.; Growdon, Whitfield; Hahn, Peter F.; Mueller, Peter R.
Publication date	2014-07-03
Original citation	O'Connor, O. J., Diver, E., McDermott, S., Covarrubias, D. A., Shelly, M. J., Growdon, W., Hahn, P. F. and Mueller, P. R. (2014) 'Palliative Gastrostomy in the Setting of Voluminous Ascites', Journal of Palliative Medicine, 17(7), pp. 811-821. doi: 10.1089/jpm.2013.0397
Type of publication	Article (peer-reviewed)
Link to publisher's version	https://www.liebertpub.com/doi/abs/10.1089/jpm.2013.0397 http://dx.doi.org/10.1089/jpm.2013.0397 Access to the full text of the published version may require a subscription.
Rights	© 2014, Mary Ann Liebert, Inc. This the accepted manuscript of an article published in Journal of Palliative Medicine. Final publication is available from Mary Ann Liebert, Inc., publishers http://dx.doi.org/10.1089/jpm.2013.0397
Item downloaded from	http://hdl.handle.net/10468/6610

Downloaded on 2018-08-23T17:54:20Z

Palliative Gastrostomy in the Setting of Voluminous Ascites

Owen J. O'Connor, MD, FFR, RCSI,^{1,2} Elizabeth Diver, MD,² Shaunagh McDermott, MB, FFR, RCSI,¹
 Diego A. Covarrubias, MD,¹ Martin J. Shelly, MB, FFR, RCSI,¹ Whitfield Growdon, MD,²
 Peter F. Hahn, MD, PhD,¹ and Peter R. Mueller, MD¹

Abstract

Objective: We report the indications, methods, and complications of percutaneous gastrostomy/gastrojejunostomy (G/GJ) in patients with voluminous ascites.

Methods: Following institutional review board approval, 69 patients (14 male, 55 female, mean age 58 ± 12 years, range 32–89 years) who underwent percutaneous G/GJ with paracentesis were identified from a prospectively acquired database. Electronic medical record data extracted included diagnosis, method of G/GJ insertion, clinical course, and complications, which were graded by SIR criteria. Statistics were performed using Graphpad Instat.

AU1 ►

Results: Sixty-six G and three GJ catheters were placed in 62 patients with malignant and 7 patients with benign disease; 47 procedures were conducted using fluoroscopy and 22 using computed tomography (CT; 10 patients had failed fluoroscopy). Sixty-six patients had 1980 ± 1371 mL (range, 20–5000 mL) ascites drained (more in males, $p = 0.01$) 0.8 ± 1.6 days (range, 0–5 days) prior to placement. Forty-one patients had significantly less ascites (1895 ± 1426 mL; range, 100–5400 mL) drained after G/GJ ($p > 0.05$). Mean survival after insertion was 43 ± 57 days (range, 1–252 days) among 38 patients for whom data were available. Fifty-six patients had a mean postprocedure hospital stay of 8.6 ± 8.4 days (range, 0–45 days); 3 were outpatients and 10 patients died in the hospital. Successful gastropexy was confirmed on subsequent cross-sectional imaging in 22 of 25 patients. There were 25 tube maintenance issues that included catheter displacement and leakage, one patient experienced hemorrhage, and there were two deaths. All except one patient had satisfactory gastrostomy function.

AU2 ►

Conclusion: Effective G/GJ placement is possible in most patients with voluminous ascites provided ascites is drained and gastrocutaneous fistula formation occurs. Caution is advised; placement is generally for fragile terminal patients, and fluoroscopy or CT guidance is required.

Introduction

GASTROSTOMY/GASTROJEJUNOSTOMY (G/GJ) catheters are most commonly used to administer enteral feeding to patients with chronic malnutrition or an inability to eat or swallow, usually secondary to neurological impairment or head and neck pathology.¹ G/GJ catheters are also inserted for gastric decompression and palliation for terminal patients, allowing nasogastric tube removal.² Insertion may be performed endoscopically, surgically, or radiologically using fluoroscopic, computed tomography (CT), or ultrasonic guidance. Radiologic or endoscopic gastrostomy placement is favored over surgery due to higher success rates, reduced sedation requirements, fewer complications, and lower cost.³ Radiologically guided G tube insertion was first described in 1981.⁴ The technique has been subsequently modified by use

of gastropexy sutures and the administration of prophylactic antibiotics in patients with head and neck cancer.^{5,6} Technical modifications such as these have expanded the range of patients in whom G/GJ can be attempted and as a result, patients who would have previously been considered unsuitable such as those with ascites are now considered for G/GJ insertion.⁷

Although data are sparse, it appears that only a minority of patients presenting for G/GJ insertion have ascites. Percutaneous G/GJ requires development of a well-formed tissue tract to avoid leaks after insertion. This is usually accomplished by gastropexy, forming an adhesion of the anterior gastric wall to the anterior abdominal wall. In patients with ascites, however, development of adequate gastropexy requires special considerations, such as repeated periprocedural paracentesis. This topic has received little recent

¹Department of Radiology, ²Department of Obstetrics and Gynecology, Massachusetts General Hospital, Boston, Massachusetts.
 Accepted March 11, 2014.

TABLE 1. OVERVIEW OF PATIENTS, METHOD OF IMAGING GUIDANCE, AND ADEQUACY OF GASTROPEXY

Variable	Overall	Male	Female	P value
Number	69	14	55	
Mean age (years)	58.4 ± 11.9	59.8 ± 16.5	58.0 ± 10.7	NS
Malignant disease	62	10	52	
Benign disease	7	4	3	
Fluoroscopy guidance	47	12	35	
CT guidance	12	1	11	
Failed fluoroscopy then inserted by CT	10	1	9	
Number of gastropexy sutures	3.2 ± 1.2 (n=66)	3.8 ± 0.6 (n=14)	3.0 ± 1.3 (n=52)	0.04
Adequate gastropexy on CT	22 of 25	8 of 8	14 of 17	
Interval from G/GJ insertion to CT (days)	40.6 ± 57.8	39.9 ± 62.4	42.1 ± 51.1	NS

Values presented are means ± standard deviation where applicable.

NS, not significant; G/GJ, gastrostomy/gastrojejunostomy; CT, computed tomography.

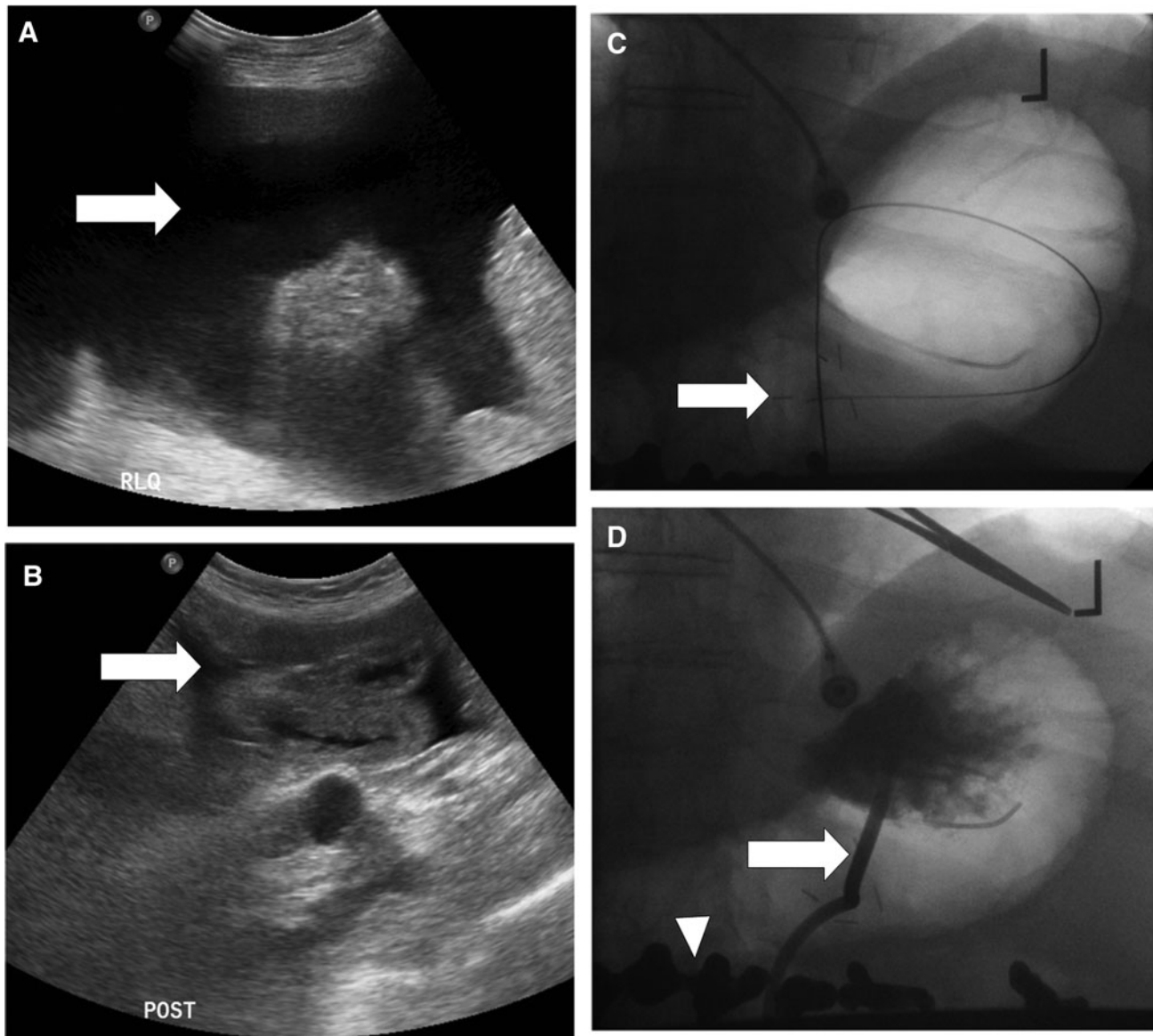

FIG. 1. G tube placement by fluoroscopy in a 60-year-old male with laryngeal carcinoma and cirrhotic liver disease with ascites. (A) On-table ultrasound prior to G insertion demonstrates ascites (arrow). Ultrasound guidance was used to perform paracentesis. (B) Ultrasound following aspiration of 3000 mL of fluid confirms satisfactory paracentesis (arrow). (C) The stomach was accessed with an 18-gauge needle and an 0.035-inch Amplatz guidewire placed through the center of four gastropexy sutures (arrow). (D) Satisfactory G placement (arrow) confirmed with contrast injection. Barium noted in the colon (arrowhead).

GASTROSTOMY FOR VOLUMINOUS ASCITES

3

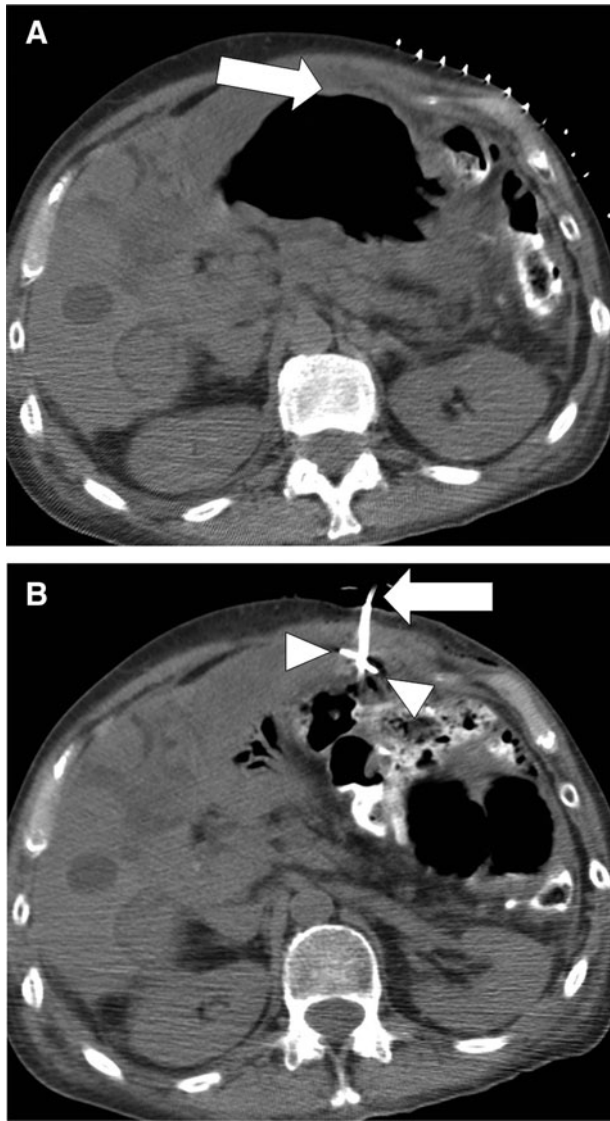

FIG. 2. CT-guided G insertion in a 55-year-old female with ovarian carcinoma and small bowel obstruction. (A) Gastric inflation with air following aspiration of 600 mL of ascites allowed the stomach to approach the anterior abdominal wall (arrow) facilitating safe insertion. (B) G tube after placement (arrow). There are two gastropexy sutures present (arrowheads). Although the stomach has deflated, it is still in contact with the anterior abdominal wall.

attention in the literature.⁸ We hypothesized that percutaneous G/GJ insertion can be performed safely in patients with ascites, permitting effective gastric access, for what are often very ill patients. The purposes of this study were to (1) describe our methods of G tube insertion in patients with

FIG. 3. G tube insertion by CT after failed attempt by fluoroscopy due to large left lobe of liver in a 64-year-old female with endometrial carcinoma, ascites, and small bowel obstruction. (A) Initial CT image after 800 mL ascites were aspirated demonstrates a potential intercostal window (arrow) to the stomach. (B) The stomach was accessed with a 5F ring needle (arrow) through which an 0.035-inch Amplatz guidewire was placed into the stomach. (C) A 12F G (arrow) was placed over the guidewire.

ascites; (2) report the demographics of the patient population that requires this procedure; and (3) document the complications encountered following G/GJ insertion in the presence of ascites. These were believed to be important for patient and physician education purposes.



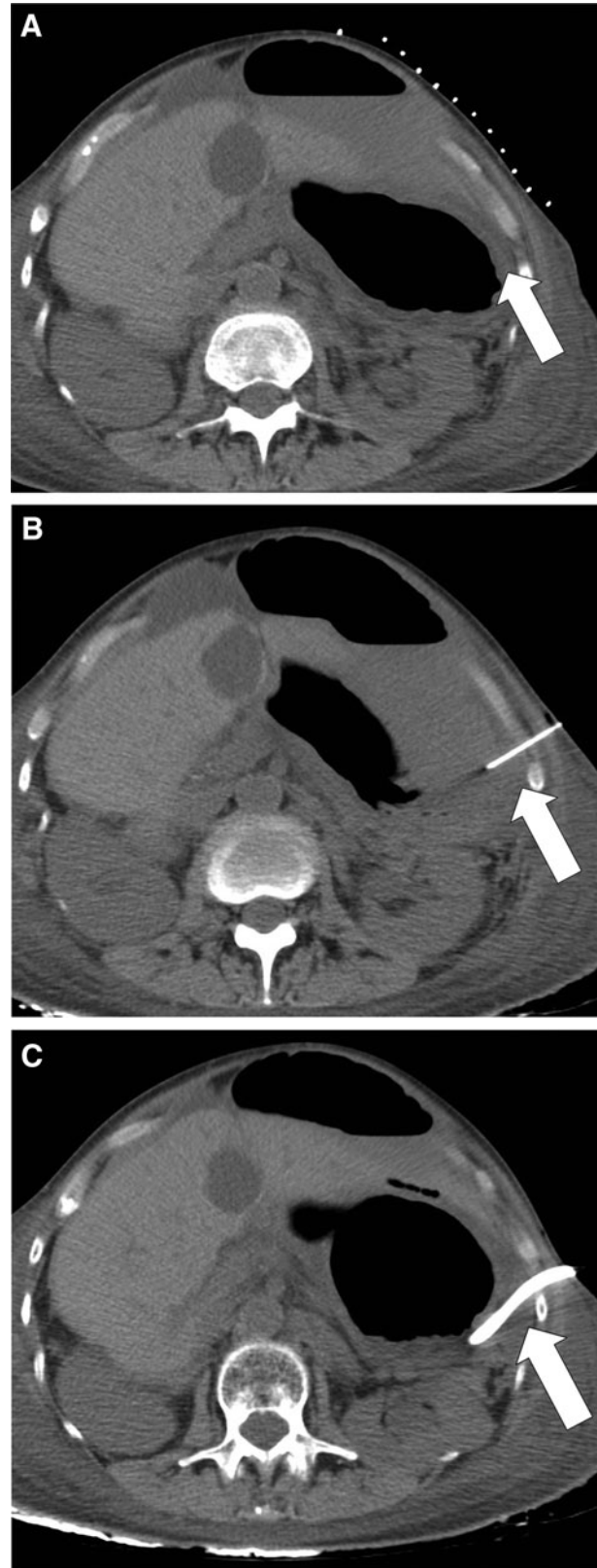

Methods

Institutional review board approval was obtained from the regional ethical committee. A retrospective review of electronic medical and imaging data was performed to identify patients who had G/GJ insertion and paracentesis > 300 mL within 5 days of insertion between June 2000 and June 2010. The following data were retrieved from medical records: patient demographics, indication for tube insertion, technique, pre- and postprocedural orders, time to patient discharge, complications, tube-related complications, and patient survival.

Oral antiplatelet agents or warfarin were stopped 5 to 7 days prior to G insertion and subcutaneous anticoagulants were held on the day of procedure. Preprocedural coagulopathy such as international normalized ratio > 1.6 or platelet count $< 50 \times 10^3$ μL were corrected. The colon was identified at fluoroscopy using either barium (E-Z EM, Westbury, NY) administered orally the night before the procedure, or using an on-table enema of either positive contrast or air. Patients fasted for a minimum of 8 hours prior to gastrostomy insertion and received conscious sedation or a general anesthetic depending on clinical need. Ascitic drainage was performed with ultrasound guidance using local anesthesia and a 7 French (7F) pigtail catheter inserted over a trochar. Antibiotic prophylaxis was administered only for patients with head and neck cancer. G/GJ insertion was performed with patients placed supine under fluoroscopic or CT guidance. The stomach was inflated with air using a nasogastric tube or following 5F Kumphe catheter (Cook, Bloomington, IN) placement under fluoroscopic guidance through the nose into the stomach. A safe access window to the stomach was identified, and in most cases, a section of the anterior gastric wall was fixed to the anterior abdominal wall using up to four gastropexy sutures. G catheters were placed in the stomach between the gastropexy sutures over a wire placed through an 18-gauge hollow needle. A 14F Dawson-Mueller (Cook, Bloomington, IN) G/GJ catheter with a locking loop was typically used.

Following G/GJ catheter insertion, crushed medications were permitted through the G/GJ from the time of insertion. Tube feedings were permitted from 24 hours after insertion. G/GJ catheters were flushed with 20 mL to 30 mL of normal saline after feeds or medications were administered to maintain tubal patency. Gastropexy sutures were removed 2 weeks following gastrostomy insertion.

Values were depicted as means and standard deviations. Data were compared using Student's *t* test. Statistical analyses were performed using Graphpad Prism version 5.00 (Graphpad Software, San Diego, CA). A *P* value < 0.05 was considered statistically significant.

AU3 ▶

Results

Sixty-six primary G and three primary GJ insertions were performed during the study period in 55 females and 14 males with an average age of 58 years (Table 1). Almost 90% of patients had G/GJ insertion performed in the presence of

◀ T1

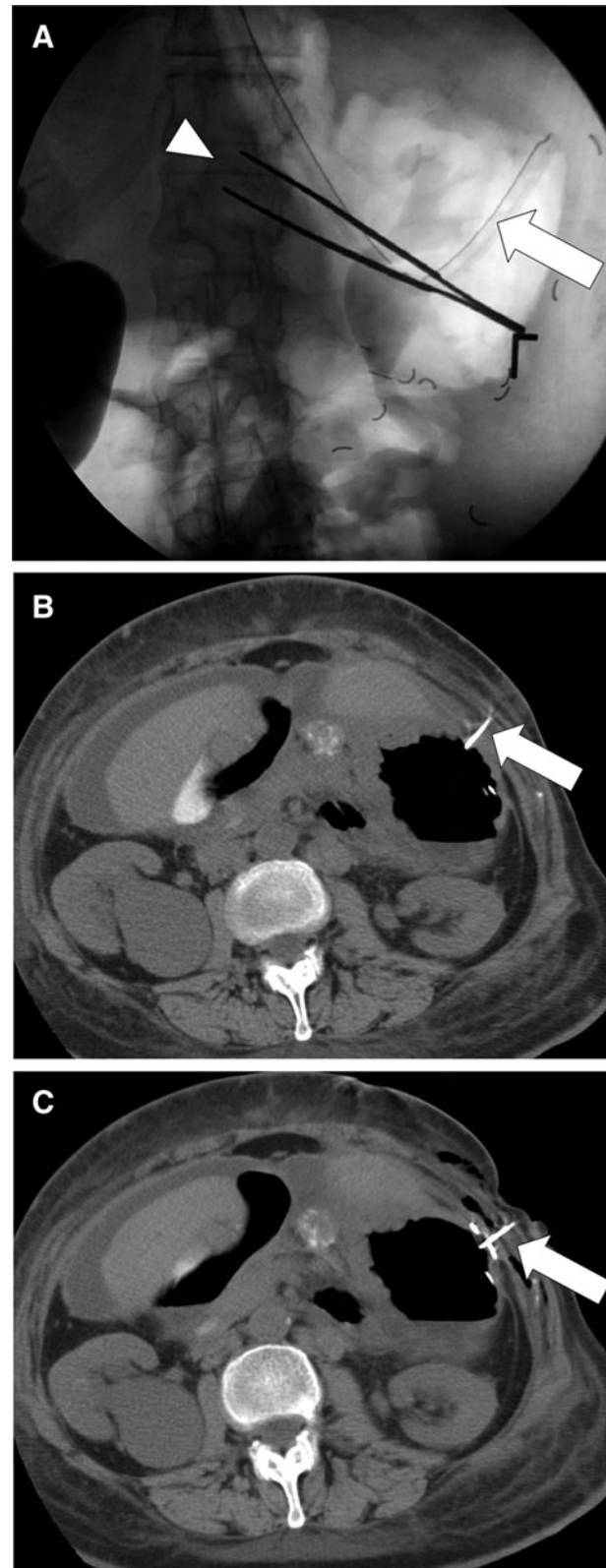

FIG. 4. G tube insertion by CT after failed attempt by fluoroscopy due to poor access in a 66-year-old female with peritoneal carcinomatosis, ascites, and small bowel obstruction due to ovarian carcinoma. (A) There was no window to the stomach at fluoroscopy. The inflated stomach with nasogastric tube has a subcostal location (arrow). The costal margin is demarcated by the forceps (arrowhead). (B) The stomach was accessed with a 5F ring needle (arrow) through which an 0.035-inch Amplatz guidewire was placed into the stomach. (C) A 14F G was placed over the guidewire between the gastropexy sutures (arrow). A small volume of subcutaneous emphysema is present.

GASTROSTOMY FOR VOLUMINOUS ASCITES

5

TABLE 2. HOSPITAL COURSE

Variable	Overall (n=69)	Male (n=14)	Female (n=55)	P value
Inpatient	66	13	53	
Number who died in the hospital	10	3	7	
Hospital stay (days)	9.2±8.8 (n=56)	12.5±11 (n=10)	8.4±8.1 (n=46)	NS
Outpatient	3	1	2	
Time from insertion to death (days)	42.5±57 (n=38)	65.2±62.8 (n=4)	42.1±58.1 (n=34)	NS
Number of radiologic studies one month prior to G/GJ	10.9±8.5 (n=69)	14.0±5.8 (n=14)	10.1±9.0 (n=55)	NS
Number of radiologic studies one month after G/GJ	5.9±6.1 (n=62) (p=0.0002)	7.1±4.8 (n=12) (p=0.003)	5.6±6.4 (n=50) (p<0.004)	NS

Values presented are means ± standard deviation where applicable.

NS, not significant; G/GJ, gastrostomy/gastrojejunostomy; CT, computed tomography.

ascites due to malignant disease. Insertion was performed for gastric decompression to relieve small bowel obstruction in the majority of these cases. Ovarian cancer was the most common malignancy associated with G/GJ; it was present in 36 of 62 patients with malignancy. Remaining patients with malignancy had gastrointestinal cancer (9), other gynecologic cancers (7), pancreatic cancer (6), hematologic malignancies (2), lung cancer (1), and breast cancer (1). G/GJ insertion was performed for feeding in all cases of benign disease. Cirrhosis combined with neurological impairment was the most common reason for G/GJ insertion in the presence of ascites in patients with benign disease (5), one patient had dialysis-related peritonitis, and one had pancreatitis. Fifty-seven G/GJ tubes were placed using fluoroscopic guidance (Fig. 1) and 22 using CT guidance (Fig. 2). Ten patients failed initial attempted fluoroscopic-guided insertion, and these patients had catheters placed using CT guidance (Figs. 3 and 4).

F1 ▶
F2 ▶
F3 ▶
F4 ▶
T2 ▶

Only three G/GJ catheters were placed on an outpatient basis (Table 2). Ten of the 66 inpatients who had insertion performed died in the hospital. The average time to discharge for the remaining 56 patients was 9 days. Data pertaining to

the time of insertion to time of death available for 38 patients showed an average survival of 43 days following insertion. Patients had an average of 11 imaging examinations performed within the month prior to G/GJ insertion and six imaging studies within a month after insertion.

Gastropepy sutures were used in almost all cases (67/69) with an average of three sutures being used. Evidence of adequate gastropepy was sought on CT performed after G/GJ insertion (Table 1). Review of relevant studies in 25 patients performed on average 41 days after insertion confirmed satisfactory adherence of the stomach to the anterior abdominal wall in 22 cases. The stomach was remote from the abdominal wall in three patients. In two cases this was due to unfavorable anatomy: the presence of loculated ascites and omental disease between the stomach and anterior abdominal wall in one case (Fig. 5) and prior gastric bypass that precluded traction of the stomach anteriorly in the second case (Fig. 6). These catheters functioned normally, however, and no complications occurred. One patient was found to have infected ascites 8 days after G insertion. A microbiology sample had confirmed absence of infection at the time of G insertion. When the gastropepy sutures were removed 14

◀F5
◀F6

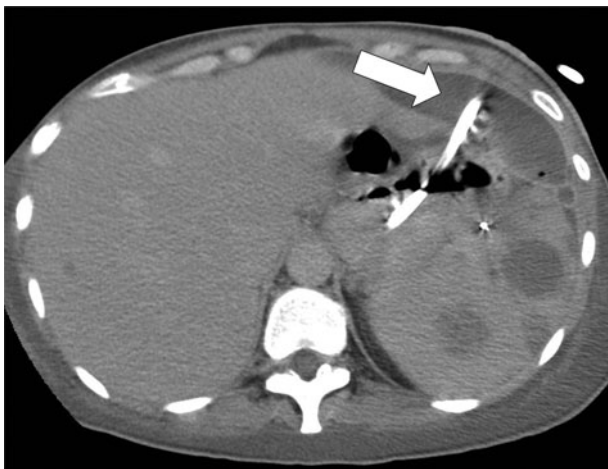

FIG. 5. A 41-year-old female with ovarian carcinoma. G tube was placed under CT guidance 5 days previously after failed fluoroscopic attempt at insertion. There is displacement of the stomach from the anterior abdominal wall by ascites (arrow). The ascites was drained and tube injection showed no leakage.



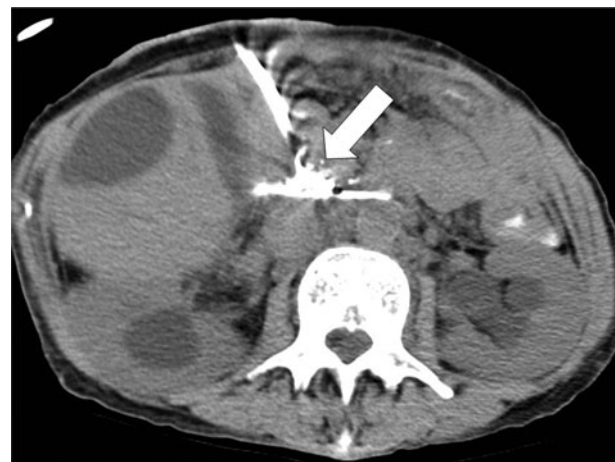

FIG. 6. A 55-year-old female with gastric cancer and status post Billroth II subtotal gastrectomy. G was placed into the afferent loop for decompression. CT 2 months after insertion shows that the stomach was not pulled up to the anterior abdominal wall (arrow). The tube functioned normally.

days after G tube placement, the stomach retracted from the anterior abdominal wall and peritoneal contamination occurred (Fig. 7). The patient subsequently succumbed to sepsis.

F7 ▶

Patients had a total of 192 ascitic drainages prior to G/GJ insertion, averaging 2.9 drainages per patient and 2649 mL per drainage (Table 3). Ascitic drainages for the purpose of G/GJ insertion were performed in 66 of 69 patients on average 0.8 days prior to G/GJ insertion, yielding an average of almost 2 L of ascites per patient. Patients who did not have drainage prior to insertion had early drainages after G/GJ insertion. Forty-one patients had 80 ascitic drainages performed on average 4.8 days after G/GJ insertion and an average volume of 1937 mL was taken (Table 4). The average volume of ascites drained on the first drainage after G/GJ insertion was 1895 mL. Twenty-eight patients did not have ascites drained after G/GJ insertion. Ten of these patients had ultrasound after insertion that showed insufficient ascites to justify drainage.

T3 ▶

T4 ▶

There were 28 major complications after G/GJ insertion. Twenty-five patients encountered tube maintenance issues (SIR grade C complications) after G/GJ insertion. These consisted of 13 tubes that fell out (Fig. 8), four tubes that required repositioning within the stomach (Fig. 9), six patients who experienced leakage, one tube that became blocked (Fig. 10), and one patient who developed skin excoriation that required direct treatment following leakage. There was one SIR grade D complication due to hematemesis from a small ischemic ulcer that occurred in a fold of mucosa that was trapped by the locking loop of a G tube and required endoscopy (Fig. 11). Two patients died as a result of SIR Grade F complications. One, described above, had failed gastropexy and peritoneal leakage (Fig. 8). The second patient had small bowel obstruction due to ovarian carcinoma and died as a result of aspiration that occurred during attempted re-insertion of a G tube that fell out the night after primary insertion.

F8 ▶

F9 ▶

F10 ▶

F11 ▶

Discussion

G/GJ placement in the presence of ascites is a challenging procedure. Surgical and endoscopic G placement in patients with ascites is associated with potential greater morbidity and mortality compared with radiologic insertion.^{9,10} Ascites potentially displaces the stomach away from the anterior abdominal wall, which renders percutaneous gastric puncture more difficult. Ascites accumulation after G placement can withdraw a G from the gastric lumen into the peritoneal cavity with detrimental consequences.¹¹ In addition, G placement in the presence of ascites is associated with an increased risk of infection and leakage of ascites or gastric contents, which can cause skin breakdown at the percutaneous puncture site.^{12,13} Therefore, ascites is currently considered a relative contraindication to G placement.

The present study is one of the largest studies conducted assessing G/GJ insertion in the presence of voluminous ascites. G/GJ insertion was performed in the same manner to that of a routine G/GJ except for the additional step of paracentesis. Paracentesis increases time and resources that are required for placement of G/GJ; however, this step is necessary to ensure adequate gastropexy, gastrocutaneous fistula formation, and prevent G leakage. Paracentesis helped



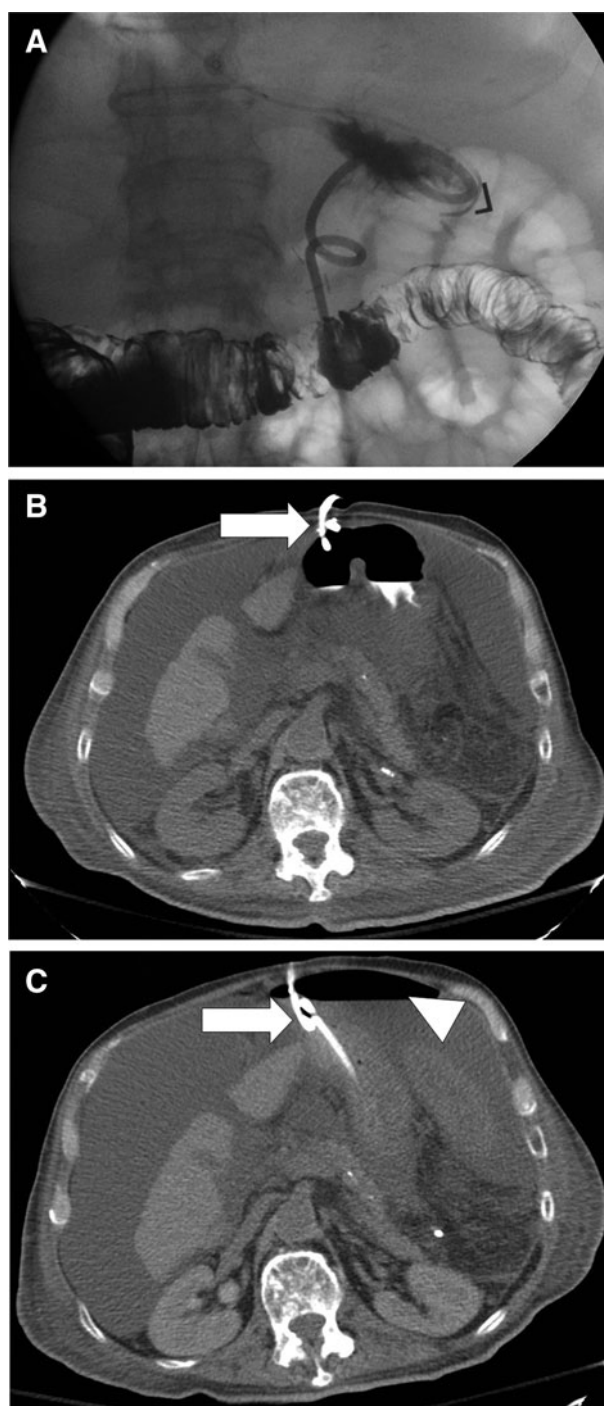

FIG. 7. A 78-year-old male with diffuse, large B-cell lymphoma, portal hypertension, acute renal insufficiency, watershed cerebral infarcts, and cirrhosis of unclear etiology. (A) Uneventful G insertion using fluoroscopic guidance and 3 L ascites drained. (B) CT demonstrated adequate position of stomach relative to the abdominal wall 5 days after G insertion and showed a large volume of ascites. (C) Two ascitic drainages were performed 4 and 8 days after G tube insertion yielding 4,000 mL ascites on both occasions. *Enterococcus coli* was present in the ascites at 8 days. The gastropexy sutures were removed at 14 days and CT at 16 days shows retraction of the stomach from the anterior abdominal wall with the locking loop of the G tube in the peritoneal space (arrow) and pneumoperitoneum (arrowhead).

GASTROSTOMY FOR VOLUMINOUS ASCITES

7

TABLE 3. ASCITES DRAINAGES BEFORE G/GJ INSERTION

Variable	Overall (n=69)	Male (n=14)	Female (n=55)	P value
Number of ascitic drainages prior to G/GJ	2.9 ± 3.5 (total = 192)	2.8 ± 3.8 (total = 39)	2.9 ± 3.8 (total = 153)	NS
Ascitic volume drained prior to G/GJ (mL)	2649 ± 1815	3468 ± 1978	2467 ± 1731	0.002
Ascitic volume drained contemporaneous to G/GJ (mL)	1980 ± 1371 (66 of 69)	2809 ± 1723 (14 of 14)	1757 ± 1182 (52 of 55)	0.01
Time between contemporaneous drainage and G/GJ (days)	0.8 ± 1.6	0.3 ± 0.6	1.0 ± 1.7	NS

Values presented are means ± standard deviation where applicable. NS, not significant; G/GJ, gastrostomy/gastrojejunostomy.

ensure adequate G/GJ function in all but one patient in our series. In that case, ascitic infection developed after G placement and inadequate gastrocutaneous fistula formation occurred after 14 days. We suspect that infection was responsible for suboptimal gastropexy, which resulted in retraction of the stomach from the anterior abdominal wall when the gastropexy sutures were removed, despite drainage of considerable volumes of ascites after G placement. This finding suggests that ascitic fluid drained in the perioperative period should be assessed for infection. Gastropexy sutures should remain in place for longer in the presence of infection because these patients are quite ill and probably require longer than normal for adequate gastropexy to occur.

Results from the present study indicate that the majority of patients requiring G placement in the presence of voluminous ascites suffer from stage IV cancer and chronic small bowel obstruction. These patients are usually in the late stages of disease and are quite ill and fragile. Therefore, intervention should be reserved for patients who do not respond or cope with nasogastric tube placement and where surgery is not feasible for relief of obstruction. First-line management for these patients should entail wide-bore nasogastric tube placement. G placement, if required in this setting, is for palliative purposes, to drain the stomach thereby relieving bowel obstruction and facilitating nasogastric tube removal. The second patient who died following G insertion did so after an episode of on-table aspiration during attempted G reinsertion the day after primary placement. In addition to fasting for a minimum of 8 hours prior to the procedure, it may be advantageous that patients with bowel obstruction have a wide-bore nasogastric tube placed overnight prior to

venting G placement to ensure that the stomach is empty in advance of supine placement and conscious sedation for G/GJ placement. Only five patients had benign disease with G/GJ placed for feeding purposes not possible for prolonged periods using a feeding tube placed via the nasal passages. Nonenteral (total parenteral nutrition [TPN]) feeding is an option for patients with bowel obstruction. TPN administration in tandem with G tube placement due to bowel obstruction (with or without ascites) from gynecologic cancer has a 5-week survival benefit.¹⁴ GJ tubes were placed for one patient with hepatic encephalopathy, and two patients with peritoneal carcinomatosis.

There were many tube maintenance issues. These are often considered separate from complications of G/GJ insertion, but for the purposes of the present study it was deemed appropriate that these be labeled as major complications. These issues resulted in additional procedures such as catheter replacement, or repositioning, and increased the level of care that the patients required, therefore meriting consideration as major complications (SIR grade C). The incidence of major and minor complications appears to be higher compared with that of patients without ascites. For example, a review of 254 new Gs and 275 replacement procedures in patients without ascites had a major complication rate of 1.3% (no deaths) and a minor complication rate (including tube blockages) of 4.5%.¹⁵ These differences are likely a reflection of the clinical condition of the patients requiring G/GJ placement in the presence of considerable ascites. The mean survival of 38 patients after G/GJ insertion in the present study was only 43 days. The tertiary and quaternary nature of our institution meant that many patients were discharged to another hospital

TABLE 4. ASCITES DRAINAGES AFTER G/GJ INSERTION

Variable	Overall (n=69)	Male (n=14)	Female (n=55)	P value
Number of ascitic drainages after G/GJ	1.1 ± 0.12 (total = 80) (<i>p</i> < 0.0001)	1.6 ± 1.3 (total = 23)	1.0 ± 1.1 (total = 57)	0.04
Ascitic volume drained after G/GJ (mL)	1937 ± 1483 (<i>p</i> = 0.002)	1392 ± 1049	1007 ± 1639	NS
Ascitic volume drained contemporaneous to G/GJ (mL)	1895 ± 1426 (41 of 69) NS	3000 ± 1794 (9 of 14)	1624 ± 1230 (33 of 55)	0.01
Time between contemporaneous drainage and G/GJ (days)	4.8 ± 4.1 (<i>p</i> < 0.0001)	0.3 ± 0.6	1.0 ± 1.7	NS

Values presented are means ± standard deviation where applicable. NS, not significant; G/GJ, gastrostomy/gastrojejunostomy.

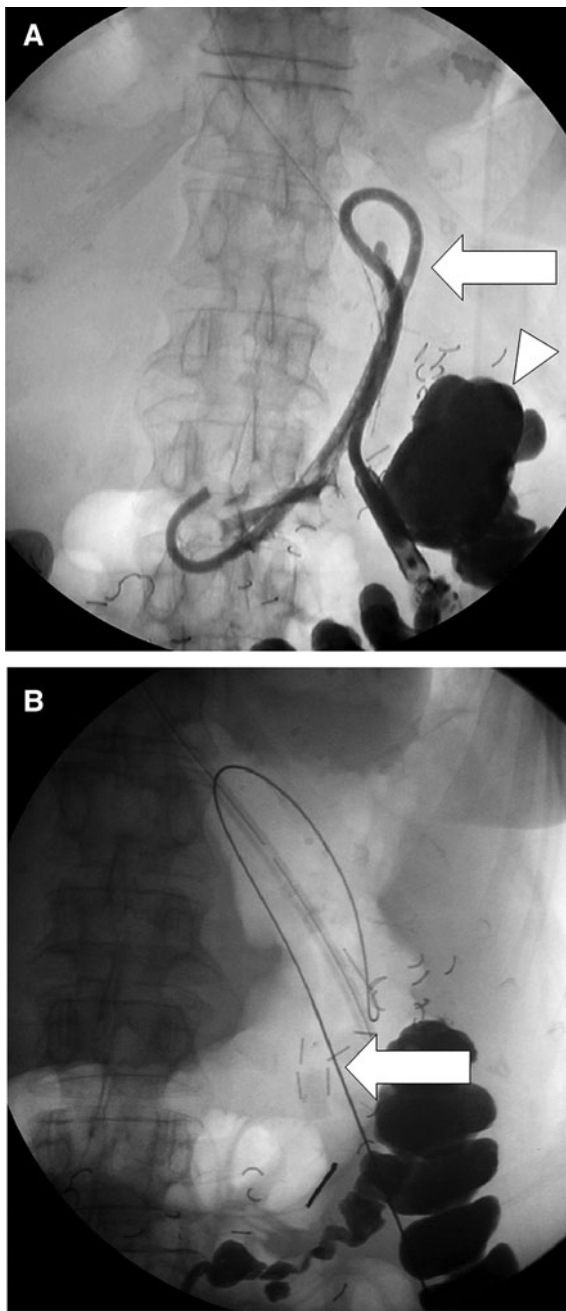

FIG. 8. G tube reinsertion following dislodgement in a 75-year-old female with ovarian carcinoma, ascites, and small bowel obstruction. (A) Contrast injection used to confirm final G tube (arrow) position at the time of initial insertion. This tube became dislodged the night after insertion. Colonic barium (arrowhead) is noted. (B) The gastropexy sutures were still present (arrow), and so the stomach was accessed with an 18-gauge needle over which a guidewire was placed allowing G reinsertion without complication.

or nursing or hospice facilities and although lost to follow-up, were likely to have a short survival after G/GJ placement due to underlying disease. Patient discharge and patient death due to underlying malignancy probably explain the reduced number of ascitic drainages and radiologic studies observed after G/GJ insertion. Once it was established that G/GJ function

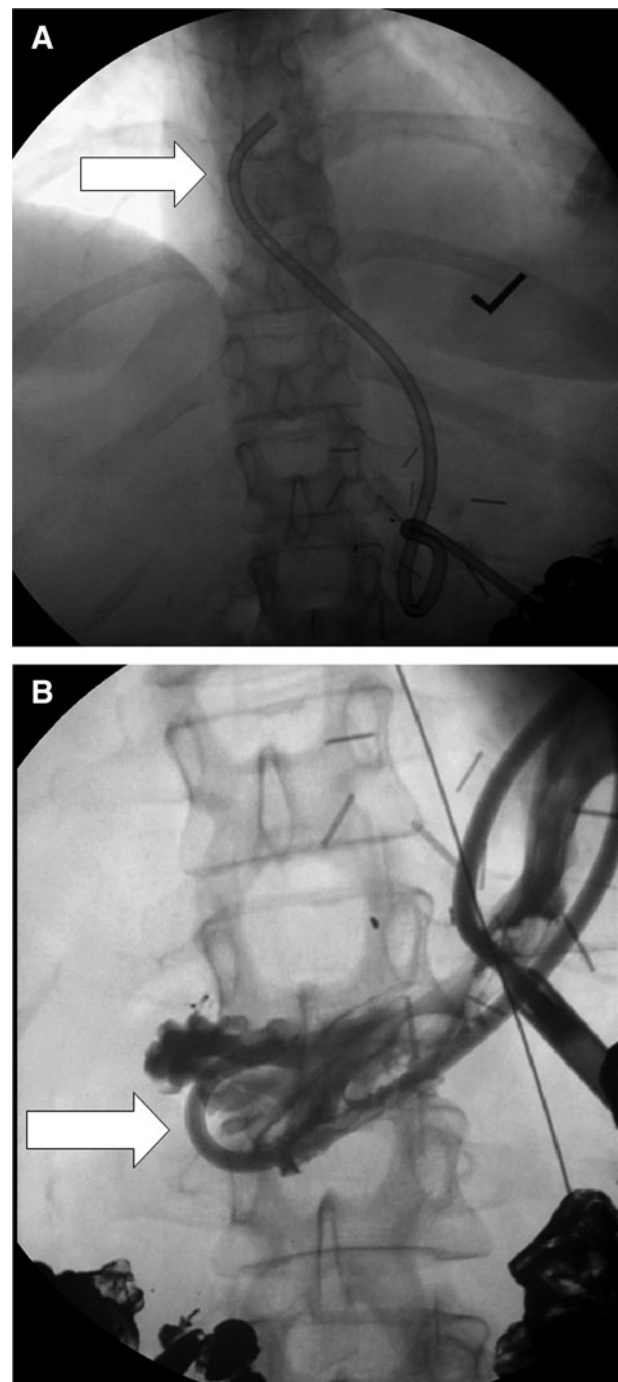

FIG. 9. G tube repositioning 12 days after insertion due to leakage in a 44-year-old woman with gastric obstruction and ascites due to pancreatic carcinoma. (A) Initial image demonstrates the tip of the G tube projected over the region of the distal esophagus (arrow). (B) The G was manipulated under fluoroscopic guidance and the tip repositioned to lie in the distal stomach (arrow).

was adequate and the gastropexy sutures were removed, paracentesis was only performed for symptomatic or diagnostic purposes.

The present study also highlights the need for radiologists to be prepared to use CT for G/GJ placement in patients with voluminous ascites if the majority of patients are to be treated

GASTROSTOMY FOR VOLUMINOUS ASCITES

9

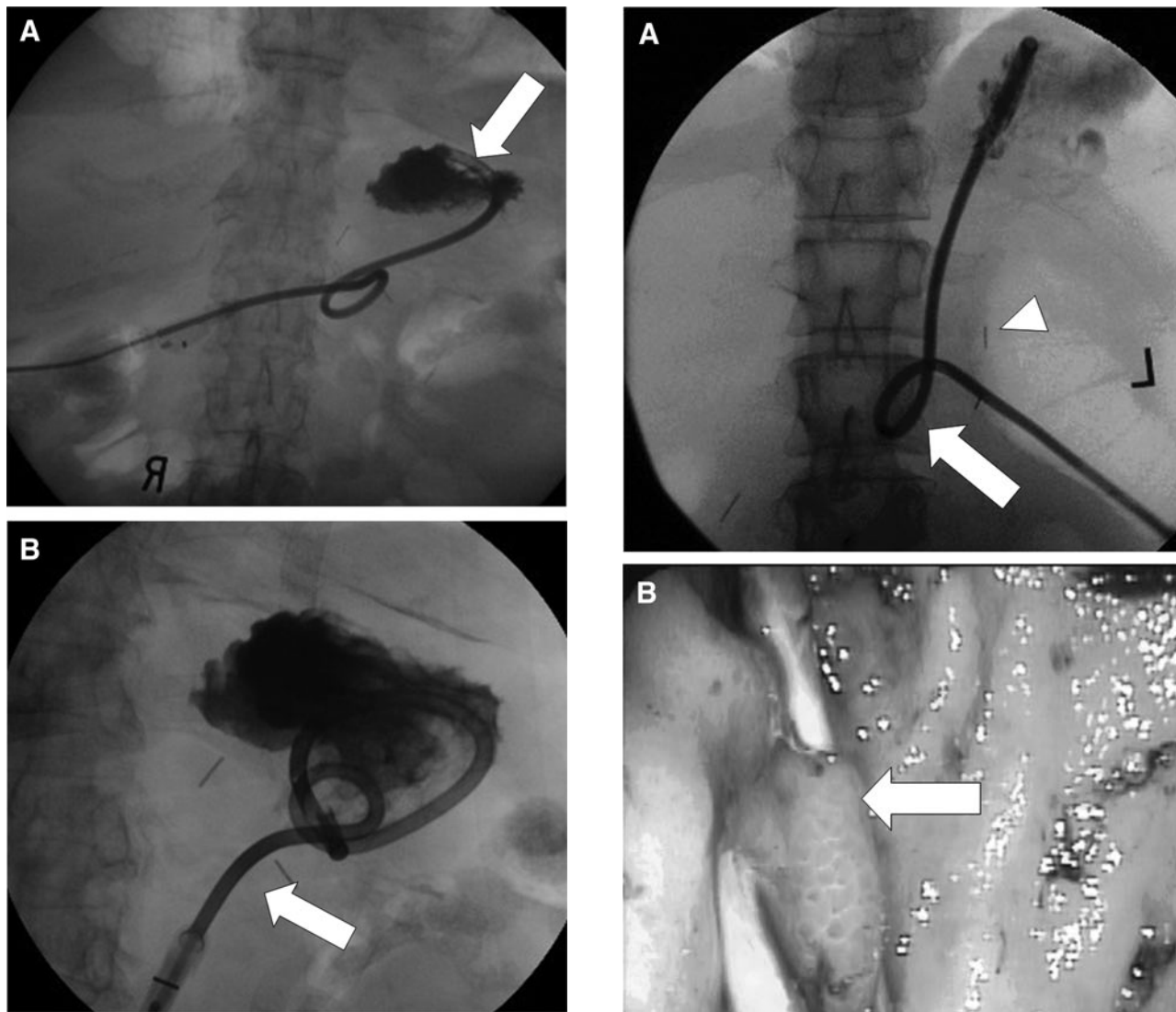

FIG. 10. G exchange in a 70-year-old female with ovarian carcinoma, 10 days after gastrostomy insertion. (A) Forceful contrast injection demonstrated obstruction of the distal catheter (arrow) and filling of stomach through proximal side holes. Gastropexy sutures were still present. (B) A 0.035-inch guidewire was placed through the catheter and the patent side holes. The catheter was exchanged for a new 14F G tube (arrow).

FIG. 11. Hematemesis in a 50-year-old female following G insertion for treatment of small bowel obstruction, ascites, and peritoneal carcinomatosis due to colon carcinoma. (A) Contrast injection was performed following hematemesis to confirm adequate G placement. Gastropexy sutures were still in place (arrowhead). Note the loop (arrow), which is used to prevent tube displacement from the stomach. (B) The locking loop was shown to have entrapped a fold of gastric mucosa on G (arrow) and there was an ischemic ulcer in the mucosal fold that was believed responsible for the hematemesis. The G tube was advanced and the mucosa released. (C) Subsequent CT confirms adequate G (arrow) placement.



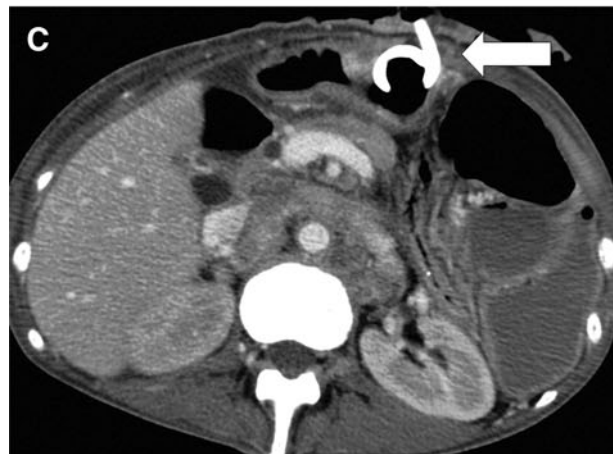

because there was an 18% failure rate of initial attempts of fluoroscopic insertion. This was due to unfavorable anatomy at fluoroscopic insertion such as subcostal gastric position. The presence of omental, peritoneal, and hepatic metastases can also render fluoroscopic insertion unsafe. Inspection of preprocedure CT imaging helped identify 12 of 22 patients unsuitable for fluoroscopic-guided insertion with a further 10 patients deemed unsuitable on the fluoroscopy table. The vast majority of patients with voluminous ascites requiring G/GJ will have cross-sectional imaging available, and we recommend close evaluation of this imaging to plan the procedure.

There are limitations to the present study including the absence of a control group for comparison and an objective assessment of quality of life following G/GJ placement, which would help confirm justification of the procedure over simply placement of a nasogastric decompression tube. This is a potential avenue of future research on this topic particularly because survival was very short and one has to question whether patients sufficiently benefit from a procedure with a high complication rate in their last remaining days (43 days on average). The tertiary nature of our hospital and the terminal state of so many of our patients resulted in many patients being lost to follow-up. G/GJ placement in the presence of voluminous ascites was performed roughly once every 2 months during the 10-year study period. During this time period we placed approximately 1600 routine G/GJ tubes. Therefore G/GJ placement in the presence of voluminous ascites is a relatively uncommon procedure and many different operators were involved in catheter placement. Eighteen patients had neither paracentesis nor ultrasound evaluation for ascites performed in our hospital after G/GJ placement. Many of these patients either died as a result of their disease or were transferred out of the hospital. Ten patients did have early postprocedure ultrasound that confirmed that there was insufficient ascites to merit paracentesis. Where possible, ultrasound was performed to assess for ascites following G/GJ placement. Outside care facilities to which patients were transferred soon after G/GJ insertion were instructed to monitor for ascites re-accumulation and to remove gastropexy sutures after 2 weeks. Compliance with these instructions cannot be assessed. Other authors advocate tunneled peritoneal catheter placement to ensure adequate ascitic drainage and obviate the need for surveillance ultrasound.¹⁵ We believe that this would add further to the complexity, although this may be useful for patients who are discharged home.

Conclusion

The findings of this study indicate that G/GJ placement can be performed safely in the majority of patients with voluminous ascites, but there is a high incidence of complications. Patients generally require G/GJ placement in this setting for palliative purposes; these patients are generally very ill and have terminal disease with short life expectancy. Compared with routine G/GJ placement, extra precautions are required to ensure adequate gastropexy and gastrocutaneous fistula formation. Based on the results of this study we recommend review of preprocedure cross-sectional imaging prior to G/GJ placement in the presence of voluminous ascites, gastric decompression if there is small bowel obstruction, drainage of ascites before and after catheter placement, assessment for

ascitic infection at the time of insertion, and a low threshold for the use of CT guidance. Justification, effects on quality of life, and risk-benefit ratio should be assessed in future research.

Acknowledgments

This research paper was presented as an oral presentation at the Society of Interventional Radiology Annual Meeting in San Francisco in March 2012.

Author Disclosure Statement

No competing financial interests exist.

References

1. Cantwell CP, Perumpillichira JJ, Maher MM, et al.: Antibiotic prophylaxis for percutaneous radiologic gastrostomy and gastrojejunostomy insertion in outpatients with head and neck cancer. *J Vasc Interv Radiol* 2008;19:571–575.
2. Silas AM, Pearce LF, Lestina LS, et al.: Percutaneous radiologic gastrostomy versus percutaneous endoscopic gastrostomy: A comparison of indications, complications and outcomes in 370 patients. *Eur J Rad* 2005;56:84–90.
3. Wollman B, D'Agostino HB: Percutaneous radiologic and endoscopic gastrostomy: A 3-year institutional analysis of procedure performance. *AJR Am J Roentgenol* 1997;169:1551–1553.
4. Preshaw RM: A percutaneous method for inserting a feeding gastrostomy tube. *Gynecol Obstet* 1982;152:658–660.
5. Brown AS, Mueller PR, Ferrucci JT: Controlled percutaneous gastrostomy: Nylon T-fastner for fixation of the anterior gastric wall. *Radiol* 1986;158:543–545.
6. Cantwell CP, Perumpillichira JJ, Maher MM, et al.: Antibiotic prophylaxis for percutaneous radiologic gastrostomy and gastrojejunostomy insertion in outpatients with head and neck cancer. *J Vasc Interv Radiol* 2008;19:571–575.
7. Oyogoa S, Schein M, Gardezi S, Wise L. Surgical feeding gastrostomy: Are we overdoing it? *J Gastrointest Surg* 1999;3:152–155.
8. Lee MJ, Saini S, Brink JA, Morrison MC, Hahn PF, Mueller PR: Malignant small bowel obstruction and ascites: Not a contraindication to percutaneous gastrostomy. *Clin Radiol* 1991;44:332–334.
9. van Ooijen B, van der Burg M, Planting A, Siersema P, Wiggers T: Surgical treatment of gastric drainage only for intestinal obstruction in patients with carcinoma of the ovary or peritoneal carcinomatosis of other origin. *Surg Gynecol Obstet* 1993;176:469–474.
10. Zera RT, Nava HR, Fischer JJ: Percutaneous endoscopic gastrostomy (PEG) in cancer patients. *Surg Endosc* 1993;7:304–307.
11. O'Keefe F, Carrasco CH, Charnsangavej C, Richli WR, Wallace S, Freedman RS: Percutaneous drainage and feeding gastrostomies in 100 patients. *Radiol* 1989;172:341–343.
12. Ho CS, Gray RR, Goldfinger M, Rosen IE, McPherson R: Percutaneous gastrostomy for enteral feeding. *Radiol* 1985;156:349–351.
13. McFarland EG, Lee MJ, Boland GW, Mueller PR: Gastropexy breakdown and peritonitis after percutaneous gastrojejunostomy in a patient with ascites. *AJR Am J Roentgenol* 1995;164:189–193.
14. Diver E, O'Connor O, Garrett L, et al.: Modest benefit of total parenteral nutrition and chemotherapy after venting

◀AU4

GASTROSTOMY FOR VOLUMINOUS ASCITES

11

gastrostomy tube placement. *Gynecol Oncol* 2013;129:332–335.

15. Perona F, Castellazzi G, De Iuliis A, Rizzo L: Percutaneous radiologic gastrostomy: A 12-year series. *Gut Liver* 2010; 1:S44–S49.
16. Shaw C, Bassett RL, Fox PS, et al.: Palliative venting gastrostomy in patients with malignant bowel obstruction and ascites. *Ann Surg Oncol* 2013;20:497–505.

AU5 ▶

Address correspondence to:
Owen J. O'Connor, MD
Department of Radiology
University College Cork
College Road
Cork, Ireland

E-mail: oj.oconnor@ucc.ie

AUTHOR QUERY FOR JPM-2013-0397-VER9-OACONNOR_1P

AU1: "SIR criteria" – do you mean systemic inflammatory response syndrome (SIRS) criteria (here and in main text)?

AU2: Unit of measure "cc" for cubic centimeter changed to milliliter (mL), which is preferred AMA style. Please check changes throughout.

AU3: Graphpad Prism – in abstract product name is Graphpad Instat. Please check/align.

AU4: Ref. 6 is the same as Ref. 1. If a different ref. is meant, please provide. Or delete duplicate ref. and re-number all refs in text and ref. list.

AU5: Ref. 16 is not cited in text; cite or delete.