

Journal section: Oral Medicine and Pathology
 Publication Types: Research

doi:10.4317/medoral.22106
<http://dx.doi.org/doi:10.4317/medoral.22106>

Clinicopathological analysis of head and neck rhabdomyosarcoma: A series of 10 cases and literature review

Flávia-Sirotheau-Correa Pontes ¹, Jonas-Ikikame de Oliveira ¹, Lucas-Lacerda de Souza ¹, Oslei-Paes de Almeida ², Eduardo-Rodrigues Fregnani ³, Rafael-Sarlo Vilela ⁴, Wanessa-Miranda Silva ³, Felipe-Paiva Fonseca ⁵, Hélder-Antônio-Rebello Pontes ¹

¹ Service of Oral Pathology, João de Barros Barreto University Hospital, Federal University of Pará (Belém/Brazil)

² Department of Oral Diagnosis (Pathology), Piracicaba Dental School, University of Campinas (Piracicaba/Brazil)

³ Department of Oral Medicine, Sirio-Libanês Hospital, São Paulo/Brazil

⁴ Department of Pathology, Sirio-Libanês Hospital, São Paulo/Brazil

⁵ Department of Oral Surgery and Pathology, School of Dentistry, Universidade Federal de Minas Gerais (Belo Horizonte/Brazil)

Correspondence:

Department of Oral Surgery and Pathology

School of Dentistry

Universidade Federal de Minas Gerais

Av. Antônio Carlos, 6627

31270-901, Pampulha, Belo Horizonte, MG, Brazil

felipefonseca@hotmail.com

Pontes FSC, de Oliveira JI, de Souza LL, de Almeida OP, Fregnani ER, Vilela RS, Silva WM, Fonseca FP, Pontes HAR. Clinicopathological analysis of head and neck rhabdomyosarcoma: A series of 10 cases and literature review. Med Oral Patol Oral Cir Bucal. 2018 Mar 1;23 (2):e188-97. <http://www.medicinaoral.com/medoralfree01/v23i2/medoralv23i2p188.pdf>

Received: 23/07/2017

Accepted: 23/12/2017

Article Number: 22106 <http://www.medicinaoral.com/>
 © Medicina Oral S. L. C.I.F. B 96689336 - pISSN 1698-4447 - eISSN: 1698-6946
 eMail: medicina@medicinaoral.com

Indexed in:

Science Citation Index Expanded
 Journal Citation Reports
 Index Medicus, MEDLINE, PubMed
 Scopus, Embase and Emcare
 Indíce Médico Español

Abstract

Background: To describe the clinicopathological characteristics of a series of head and neck rhabdomyosarcoma (RMS) and to review the literature.

Material and Methods: Cases diagnosed as RMS affecting the head and neck region were retrospectively retrieved from the files of two Brazilian institutions from January 2006 to January 2017. Data on clinical features (sex, age and affected site), microscopic subtype, immunohistochemical results, treatment employed and follow-up status were obtained from the patient's medical charts.

Results: During the period considered, 10 cases of RMS were identified. Females predominated (4M:6F), the mean age at diagnosis was 16.5 years-old and the orbit was the most affected site (4 cases). Microscopically, most cases were classified as embryonal RMS (6 cases) and the Desmin/Myogenin/Myo-D1 immunohistochemical positivity was useful to confirm the diagnosis. Chemotherapy and radiotherapy were applied to 9 and 8 patients respectively, whereas 2 patients were treated by surgery. Recurrences occurred in 3 patients and distant metastasis in 2 cases. Nine patients were alive in their last follow-up, 3 of them with disease, whereas 1 patient died due to the disease.

Conclusions: Head and neck RMS is an aggressive malignant neoplasm which demands especial concern to achieve early diagnosis and successful treatment.

Key words: Rhabdomyosarcoma, soft tissue tumors, head and neck, oral cavity, chemotherapy.

Introduction

Rhabdomyosarcoma (RMS) is classified by the World Health Organization as a skeletal muscle tumor arising from undifferentiated skeletal tissue (1,2), predominantly affecting the head and neck region, with approximately 40% of the cases involving this area (3-5). RMS is the most common soft tissue sarcoma in children, accounting for 4.5% of all pediatric malignant neoplasms and approximately 50% of the solid malignancies diagnosed in patients under 10 years old (6). On the other hand, adult RMS is more commonly observed in the extremities, rarely affecting the head and neck (7). RMS are highly sensitive to chemotherapy and radiotherapy, as a consequence, over the last 30 years pediatric patients had a significant improvement in their prognosis, with the 5-year survival rates achieving 80% to 85% in some series (4,8,9). Nevertheless, the outcome for adults is not as satisfactory as for the pediatric patients and both children and adults are currently treated by aggressive surgical resections followed by chemotherapy and radiotherapy (10). In this study we aim to describe the clinicopathological characteristics of a series of head and neck RMS.

Material and Methods

All cases diagnosed as RMS affecting the head and neck region were retrospectively retrieved from the files of the Oral Pathology Service of the João de Barros Barreto University Hospital (Belém/Brazil) and from the Pathology Department of the Sírío-Libanês Hospital (São Paulo/Brazil) from January 2006 to January 2017. Data on clinical features (sex, age and affected site), microscopic subtype, immunohistochemical results, treatment employed and follow-up status were obtained from the patient’s medical charts and descriptively presented. This study was approved by the local Ethical Committee.

Results

During the 11-year period investigated, 10 cases diagnosed as RMS were identified. The clinical and pathological data of these patients are summarized in Table 1. Briefly, there was a slight female predominance (4M:6F;) with a mean age at diagnosis of 16.5 years-old (range 6 to 38 years). The orbit was the most affected site (4 cases), followed by the oral cavity (3 cases) (Fig. 1). Microscopically, most of the cases presented as embryonal RMS (6 cases) characterized by small, round, hyperchromatic neoplastic cells with the so-called rhabdoid cells showing large eosinophilic cytoplasm and displaced nuclei. Two cases presented as undifferentiated high-grade sarcomas with severe cellular pleomorphism, frequent atypical mitoses and variable areas of necrosis. One case was classified as the spindle cell variant characterized by elongated neoplastic cells with

Cases	Sex/Age	Site	Microscopic Subtype	IHC features	Treatment	Status	Time of follow-up*
1	23/F	Oral cavity	Embryonal	AE1/AE3+, vimentin+, desmin+, myogenin+, MyoD1+, S100 - and Ki67~70%.	Vincristine + Irinotecan and Vincristine + Actinomycine-D + Cyclophosphamide schemes. Radiotherapy during 8 weeks (58Gy).	Alive FOD	69 months
2	10/M	Oral cavity	Embryonal	AE1/AE3+, vimentin+, desmin+, myogenin+, MyoD1+, α-SMA -, S100 - and Ki67~50%.	Vincristine + Irinotecan and Vincristine + Actinomycine-D + Cyclophosphamide schemes. Radiotherapy during 4 weeks (27Gy).	Alive FOD	13 months
3	10/F	Oral cavity	Spindle cell	Vimentin+, desmin+, αSMA+, Ki67~90%.	Chemotherapy and Radiotherapy.	Alive FOD	72 months
4	38/M	Orbit/maxillary sinus	Embryonal	Vimentin+, desmin+, HGF35+, CD56+, myogenin+, MyoD1+, AE1/AE3-, LCA-, CD138-, Ki67~40%	Chemotherapy	Alive with disease	4 months
5	14/M	Orbit	Embryonal	Desmin+, myogenin+, MyoD1+,	Surgery, chemotherapy, radiotherapy	Alive FOD	11 months
6	6/F	Orbit	Embryonal	Desmin+, myogenin+, MyoD1+,	Chemotherapy, radiotherapy (44Gy)	Alive with disease	1 month
7	16/F	Maxillary sinus	Embryonal	Desmin+, myogenin+, MyoD1+,	Chemotherapy	Alive with metastasis	17 months
8	6/F	Eye lid	Pleomorphic	Desmin+, myogenin+, MyoD1+, Myogenin +, MyoD1+, CD56+, CD45-, EMA-, S100-, AE1/AE3-, SMA-, Ki67~90%.	Surgery, chemotherapy, radiotherapy	Alive with a recurrent disease	60 months
9	23/M	Intra cranial	Pleomorphic	Myogenin +, MyoD1+, CD56+, CD45-, EMA-, S100-, AE1/AE3-, SMA-, Ki67~90%.	Radiotherapy	Alive FOD (recurrence during the follow-up)	36 months
10	19/F	Orbit	Alveolar	Myogenin +, MyoD1+, CD99+	Chemotherapy, Radiotherapy during 12 weeks (51Gy)	Dead. Presented local recurrence and metastases (pleura and bones)	29 months

Table 1. Clinicopathological and follow-up data of 10 cases of head and neck rhabdomyosarcoma.
* Time of follow-up comprises the time difference between the diagnosis and the date of last follow-up or the date of death.

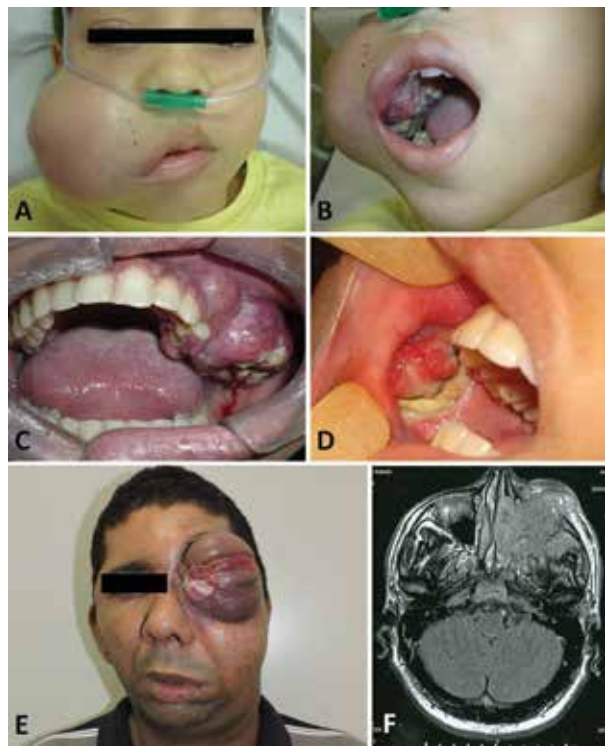

Fig. 1. Clinical presentation of the three cases of RMS affecting the oral cavity. A) Case 1. Embryonal RMS causing a significant facial asymmetry. B) Intra-oral exam revealed a diffuse ill-defined soft-tissue neoplasm with irregular surface and areas of necrosis. C) Case 2. Embryonal RMS affecting the maxillary mucosa of a 23 year-old female patient causing a painful swelling with ulcerative regions. D) Case 3. Embryonal RMS affecting the cheek mucosa of a 10-year old female patient. Areas of necrosis are easily seen. E) Clinical presentation of one case of RMS affecting the orbit and the maxillary sinus of a 38-year-old male patient. F) Computed tomography demonstrated that left maxillary sinus was completely obliterated by the neoplasm.

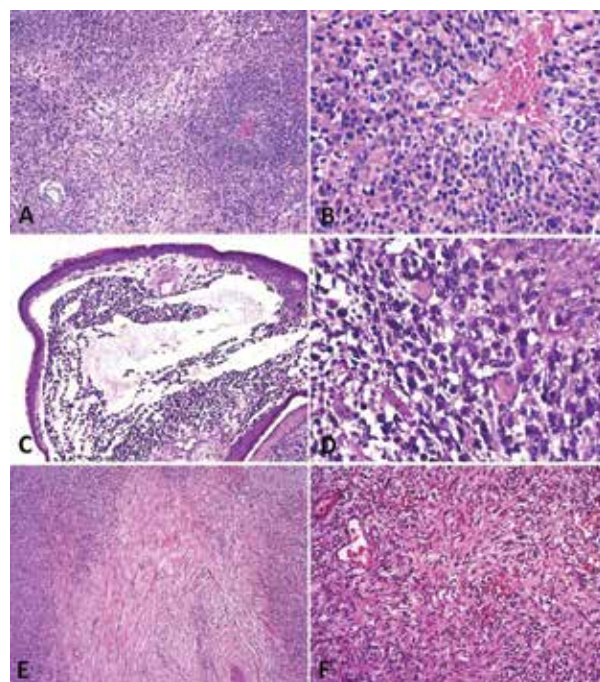

Fig. 2. Microscopic findings of RMS. A and B) Case 1 diagnosed as embryonal RMS consisting of undifferentiated neoplastic cells, with atypical mitosis and extensive areas of necrosis (H&E; 100X and 200X, respectively). C and D) Case 2 diagnosed as embryonal RMS with poorly differentiated small round cells, and scattered rhabdomyoblasts (H&E; 100X and 200X, respectively). E and F) Case 3 classified as spindle cell RMS predominantly composed of elongated malignant cells (H&E; 100X and 200X, respectively).

scarce eosinophilic cytoplasm and the presence of “herringbone” growth pattern in some areas, and one case of the alveolar variant with neoplastic nests presenting loosely arranged central cells and peripheral ones tightly attached to the surrounding connective tissue (Fig. 2).

All cases were positive for desmin, myogenin and MyoD1 antigens. Pan-cytokeratin (AE1/AE3) was expressed in two cases and Ki67 proliferative index was high in all tumors ranging from approximately 70 to over 90% (Fig. 3). Nine patients received chemotherapy, and radiotherapy was applied to 8 individuals. Only 2 patients were submitted to surgery. Nine patients were alive after a follow-up period that ranged from 1 to 72 months. However, recurrences were seen in 3 cases and distant metastases in 2 cases. Three patients remained alive with disease, and 1 patient died of disease.

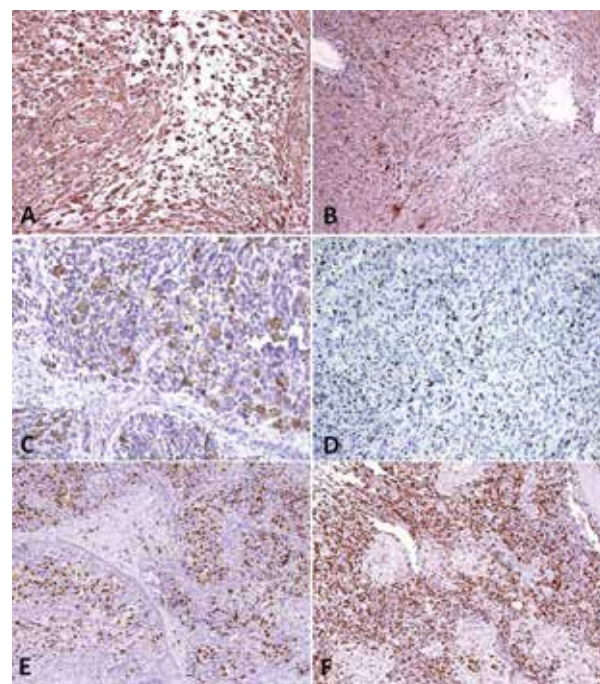

Fig. 3. Immunohistochemical features of RMS. A) Vimentin (DAB; 200X), B) Cytokeratin (DAB; 100X), C) Desmin (DAB; 200X), D) MyoD1 (DAB; 100X) and E) Myogenin (DAB; 100X). F) Ki67 proliferative index achieved 90% in some cases (DAB; 100X).

Discussion

RMS is a mesenchymal malignant neoplasm with skeletal muscle differentiation that represents the most common soft tissue sarcoma in the pediatric population. Approximately 40% of the cases develop in the head and neck region and the appropriate treatment demands a multi-modality approach (5,6,11-13). In this study we described a series of 10 cases of head and neck RMS and reviewed all published clinical series dealing with RMS of the head and neck with at least 3 cases reported to better understand the clinicopathological features of this aggressive malignancy (Table 2, 2 continue, 2 continue-1, 2 continue-2, 2 continue-3).

In contrast to our series where females predominated, in the literature RMS presents a slight male predilection, with a male:female ratio of 1.5:1 (5,6,11,12,14). Clinical signs and symptoms mainly depend on the affected site and may vary considerably. Some cases are asymptomatic, although a painful swelling is the most common clinical manifestation in the head and neck region, usually causing facial asymmetries(15-19). Other complains may also be observed, including proptosis, nasal stuffiness and nasal discharge(15,19-24). In addition, as observed in one case of our series where an infectious lesion was initially clinically considered, misdiagnosis may also occur, potentially leading to an incorrect therapeutic approach and significant delay to achieve the correct diagnosis (20,25).

Microscopically, RMS can be classified into different histologic subtypes, and as shown in our study, the most common is the embryonal subtype (EMB), accounting for 60% of all cases, characterized by undifferentiated, small, round and hyperchromatic cells with variable number of strap or tadpole-shaped, eosinophilic rhabdomyoblasts (11,20). Alveolar subtype (ALV) represents approximately 30% of the cases, and it is characterized by small round rhabdomyoblasts arranged in nests separated by connective tissue trabeculae and focal areas of alveolar architecture with hyperchromatic nuclei and eosinophilic cytoplasm (11,15,16). ALV RMS is more common in older patients than EMB, ranging between 10 and 25 years-old with no gender predilection and usually with a more unfavorable prognosis (8,11,16,26). Moreover, approximately 75% of ALV carry a chromosomal translocation that results in the fusion of two transcript factor-encoding genes, the PAX3 gene (or less commonly PAX7 gene) and the FOXO1 gene, resulting in the expression of the chimeric PAX3/7-FOXO1 protein (7).

Other less common variants include the pleomorphic RMS that only rarely occurs in the pediatric group and comprises about 5% of all cases diagnosed (11,17); the spindle cell subtype that has previously been consid-

ered a variant of the EMB, but it is now recognized as a separate subtype (1); and the botryoid variant that represents an EMB subtype with a grapelike macroscopic and histologic appearance caused by sub-epithelial tumor aggregates (21). More recently, a sclerosing RMS was also recognized (27). In our series, two cases were diagnosed as pleomorphic RMS, one case showed features consistent with the spindle cell variant and one was classified as ALV. Immunohistochemistry is very important to confirm the diagnosis, especially in undifferentiated cases, and to exclude other neoplasms with cells demonstrating rhabdomyoblast-like features. Positivity to desmin, myogenin and MyoD1, as demonstrated in this study, is the main profile currently used. Significant improvements were achieved in the treatment of RMS over the last decades and multimodality treatment has been established as the recommended therapy for these patients with a combination of chemotherapy, radiation, and surgery. In cases where anatomical location allows total tumor resection, surgery is indicated followed by radiotherapy and chemotherapy. Where free surgical margins are not possible to be obtained, chemotherapy and radiotherapy is applied(6,18). In our series, most cases were treated by chemotherapy combined with radiotherapy, whereas only two patients were submitted to surgical resection of their tumors; this finding is explained by the advanced tumor stages observed, some of them very close to vital structures, which impaired an adequate removal.

The most common cause of death is tumor progression and involvement of adjacent structures (8,10,12,19). Regarding distant metastases, the most commonly involved site is the lung (5,7,28,29), but other locations can also be affected (28). In our sample, three patients presented local recurrences, and two distant metastases. Primary location of the disease may significantly influence the patients' outcome, since parameningeal areas, paranasal sinus, nasal cavity, mastoid area and infratemporal fossa tends to present a poorer prognosis than non-parameningeal cases, which may be consequence of the impossibility to achieve total resection of the neoplasms and due to their proximity to intracranial area (7,10). The size of the tumor in the moment of the diagnosis may also represent an important factor, with lesions greater than 5cm presenting a worse prognosis; similarly, adult patients are also considered to carry lower survival rates than infants (6,10).

In conclusion, RMS is an aggressive malignant soft tissue neoplasm that usually affects the head and neck region, including the oral cavity. Recent improvements in the therapeutic approaches significantly increased survival rates, but an early diagnosis is mandatory to achieve the appropriate management of these patients.

Table 2. Clinicopathological features of head and neck RMS presented in the series (with at least 3 cases) previously published in literature.

Authors	Country	No.	Mean age	Sex (M/F)	Signs and Symptoms	Site	Microscopic subtype
Koop et al. (1964) ²⁵	U.S.A.	7	5	5/2	Bleeding (1); Swelling (4); Painless swelling (1); Proptosis (1)	Middle ear (1); Maxillary sinus (1); Parotid (1); Muscles of orbit (1); Pterigoid muscle (1); Upper lip (1)	Embryonal (4); Alveolar (2); Pleomorphic (1)
Masson et al. (1965) ³⁰	U.S.A.	88	18.25	5/3	Painless swelling (66); Nasal stuffiness (16); Pain (6)	Orbit (22); Nasopharynx (15); Nose (14); Antrum (7); Parotid Area (6); Mandible (5); Tongue (3); Palate (3); Tonsil (2); Larynx (2); Temple area (2); Extern auditory canal (2); Mastoid (2); Submaxillary area (1); Cheek (1); Forehead (1)	Embryonal (88)
O'Day et al. (1965) ³¹	U.S.A.	11	16.45	6/5	Painless swelling (9); Pain (1); Soreness of palate (1)	Soft palate (4); Buccal fold (4); Tongue (1); Labial fold (2)	Embryonal (11)
Donaldson et al. (1973) ³²	U.S.A.	19	7	8/11	NR	Orbit(2); Cheek(1); Temporal muscle(1); Scalp(2); Tonsils(1); Nasopharynx(6); Maxillary sinus(3); Nasal cavity(2); retromolar trigone(1)	Embryonal(13); Alveolar(4); Unclassified(2)
Sessions et al. (1973) ³³	U.S.A.	7	3,2	3/4	NR	Middle ear(2); Soft palate(1); Parotid(2); Pterygomaxillary space(1); Nasopharynx(1)	Embryonal(7)
Liebner et al. (1976) ²⁸	U.S.A.	19	6,7	10/9	NR	Orbit(6); superior eyelid(3); Cheek and submandibular node(1); Nasobuccal region(1); Larynx(1), nasopharynx(1); Petrous and middle ear(2); mastoid(1)	Embryonal(5); Undifferentiated(7); NR(5)
Newman et al. (1984) ¹⁹	U.S.A.	26	12.57	15/11	Swelling (12); Proptosis (11); Pain (1); Decreased hearing (2)	Nasopharynx (6); Oropharynx (1); Orbit (9); Posterior triangle (2); Postauricular (1); Angle of jaw (2); Maxillary sinus (4); Temporal bone (1)	Embryonal (21); Alveolar (2); Pleomorphic (1)
Dal Maso et al. (1986) ³⁴	U.S.A.	3	7.6	3/0	Swelling (3)	Palate (3)	Embryonal (2); Botryoid (1)
Peters et al. (1989) ³⁵	South Africa	8	19.62	5/3	NR	Mandible (4); Cheek (2); Maxilla (1); Buccal fold (1)	Embryonal (4); Alveolar (4)

Table 2 continue. Clinicopathological features of head and neck RMS presented in the series (with at least 3 cases) previously published in literature.

Healy et al. (1991) ³⁶	Australia	5	5	1/4	NR	Nasopharynx(5)	Embryonal(3); Botryoid(1); Undifferentiated(1)
Coene et al. (1992) ²³	Netherlands	22	5,8	9/13	Swelling(16); Pain(7); Nasal discharge(6); Nasal obstruction(5); Cranial nerve involvement(5); Otorrhoea(4); Proptosis(2)	Nasal cavity/paranasal sinus(5); oropharynx(5); soft tissues(5); nasopharynx(4); external ear(3)	Embryonal(14); Botryoid(4); Alveolar(2); not established(2)
Nayar et al. (1993) ³⁷	France	26	22,5	19/7	NR	Ethmoids (12); Maxillary sinus (3); Orbit (2); Nasopharynx (2); Mandible (1); Cheek (2); Oropharynx (1); Parotid (1); Masseter (1); Supraclavicular region (1)	Embryonal (13); Alveolar (10); Botryoid (2); Mixed (1)
Chen et al. (1995) ²⁴	U.S.A.	4	13,75	2/2	Painfull swelling (1); Swelling (2); Bleeding (1)	Palate (2); Maxillary gingiva (1); Cheek (1)	Embryonal (4)
Sercaiz et al. (1995) ³⁸	U.S.A.	32	7	16/16	NR	Órbit(14); Parameningis(0); Other site HN(8)	Embryonal(22); Alveolar(10)
Callender et al. (1995) ²²	U.S.A.	37	23	17/20	Nasal obstruction(22); Pain(15); Facial swelling(14); Proptosis(13); Epistaxis(10); Numbness(3); Serous otitis(3)	Nasal and paranasal sinus(37)	Embryonal(16); Alveolar(15); Unclassified(5); Undifferentiated(1)
Pavithran et al. (1997) ³⁹	India	8	22,5	5/3	NR	Tongue (2); Alveolus (3); Palate (2); Cheek (1)	Embryonal (5); Alveolar (3)
Kraus et al. (1997) ²⁹	U.S.A.	69	7,7	42/27	NR	Parameningis(31); Órbit(14); Others(24)	Embryonal(61); Alveolar(5); Other(3)
Salomão et al. (1998) ¹⁸	U.S.A.	3	5	2/1	Hard mass (2); Swelling (1)	Parotid gland (3)	Embryonal (1); Alveolar (1); NR (1)
Chigurupatia et al. (2002) ¹⁵	U.S.A.	4	4,5	1/3	Painfull swelling (3); Swelling (1)	Lateral nasal (1); Lower lip (1); Cheek (1); Palate (1)	Embryonal (1); Alveolar (3)

Table 2 continue-1. Clinicopathological features of head and neck RMS presented in the series (with at least 3 cases) previously published in literature.

Hicks et al. (2002) ⁴⁰	U.S.A.	50	48	32/18	NR	Face (9); Orbit (8); Nasal cavity (7); Lymph nodes (6); Paranasal sinuses (5); Parameningeal (5); Parotid gland (3); Neck (3); Infratemporal fossa/zygoma (1); Buccal mucosa (1); Palate (1) and Larynx (1)	Embryonal (30); Alveolar (14); Botryoid (2); Undifferentiated (4)
Herrmann et al. (2003) ¹⁷	U.S.A.	3	5,6	3/0	Nasal obstruction(2); Nasal discharge(1); headache(1); infraorbital nerve hyposthesia(1)	Nasal cavity(2); sphenoid sinus (1)	Botryoid(2); Undifferentiated(1)
Yamaguchi et al. (2004) ⁴¹	Japan	5	45,6	4/1	NR	Buccal mucosa (2); Maxilla (2); Mandible (1)	NR
Andrade et al. (2010) ²⁶	Brazil	29	14,3	17/12	Swelling (29) and Pain (13)	Buccal mucosa(4); Tongue(2); Palate(2); Superior lip(1); Nasal cavity(5); Orbit(2); Floor of the mouth(1) Others(12)	Embryonal(16); Alveolar(10); Botryoid(2); Pleomorphic(1)
Moretti et al. (2010) ¹⁶	Brazil	24	7,79	13/11	NR	Orbit (3); Face (9); Temporal (5); Rhinopharynx (4) Maxillary sinus (1); Parotid (1); Tongue (1)	Embryonal (16); Alveolar (3); Botryoid (1); No otherwise specified (4)
Mondal et al. (2010) ²⁰	India	6	NR	4/2	Nasal obstruction(6); Nasal discharge(6); Epistaxis(4); Swelling cheeks(6); Blurring of vision(3); Ear ache(1)	Maxillary sinus(6);	Embryonal(5); Alveolar(1)
Wagemans et al. (2010) ¹²	Belgium	7	27,57	7/0	Swelling (4); Proptosis (1); Pain (1); Headache (1)	Cheek (1); Maxillary sinus (1); Neck (2); Sphenoid sinus (1); Parapharyngeal (1); Orbit (1)	Embryonal (7)
Yang et al. (2013) ²	U.S.A.	47	9	20/27	NR	Nasal cavity(1); Paranasal sinus(21); Infratemporal fossa(13); Nasopharynx(10); Middle ear(2)	Alveolar (19); Embryonal(27); Pleomorphic(1)

Table 2 continue-2. Clinicopathological features of head and neck RMS presented in the series (with at least 3 cases) previously published in literature.

Rahman et al. (2013) ⁵	Egypt	42	6,9	25/17	NR	Nasopharynx=10; maxillary jaw(8); Parapharynx(7); Esfenoid(3); petrosus(3); Mastigator(3); middle ear(2); Etmoid(2); Infratemporal(1); Pterygopalatine(1); Paranasal(1); Zygomatic(1)	Embryonal(31); Alveolar(7); Anaplastic(4)
Zhang et al. (2013) ¹¹	China	41	6	24/17	NR	Nasal cavity and etmoid sinus(11); periorbital region(22); ear(3); Mandible(3)	Embryonal(35); Alveolar(2); Pleomorphic(1); Undifferentiated(1)
Reilly et al. (2015) ²¹	U.S.A.	17	6.3	7/10	Skull base erosion(6); Facial palsy (1); Trigeminal involvement (1); and hearing loss (1)	Nasal cavity (1); Nasopharynx (6); Paranasal cavity (1); Infratemporal fossa (2); Maxillary (2) and Middle ear (1); Nasal/cheek area (3); Submandibular region (1)	Embryonal (11); Alveolar (7)
Wu et al. (2015) ⁹	China	59	31	32/27	NR	Superficial (19); Parameningeal (40)	Embryonal (29); Others (30)
Zhou et al. (2015) ²³	China	4	20.5	2/2	Tinnitus (1); Nasal congestion (1); Painless swelling (2)	Nasopharynx (1) Parapharynx (1); Cheek (2)	Embryonal (4)
Clement et al. (2016) ⁴	United Kingdom and Netherlands	80	5.2	52/28	NR	Parameningeal (38); Orbit (28); Parameningeal and Orbit (4); HN non-parameningeal (10)	Embryonal (67); Alveolar (10); Not otherwise specified (3)
Orbach et al. (2016) ⁸	France	140	5	73/63	NR	Superficial face (64); Oral cavity (30); Cervical (27); Salivary glands (19)	Embryonal (100); Alveolar (40)
Owosho et al. (2016) ³	U.S.A.	13	5	5/8	NR	Infratemporal fossa (5); Nasopharynx (5); Parapharyngeal (1); Middle ear (1)	Embryonal (10); Spindle (2); Alveolar (1)

Table 2 continue-3. Clinicopathological features of head and neck RMS presented in the series (with at least 3 cases) previously published in literature.

Author	Country	Cases	Age (yr)	Sex	Site	Pathology	Notes
Radzikowska et al. (2016) ⁶	Poland	36	24/12	NR	Parameningeal (24); Orbit (3); HN regions (9)	Embryonal (28); Alveolar (5); Alveolar and embryonal (3)	
Chen et al. (2017) ⁷	U.S.A.	7	4/3	NR	Maxillary sinus (3); Cheek (1); Alveolar ridge (1); Palate (1)	Embryonal (2); Alveolar (3); Pleomorphic (2)	
Iatrou et al. (2017) ¹³	Greece	9	4/5	Asymptomatic or mildly painful extraoral swelling (8); intraoral swelling (1); Hypesthesia (4); exophthalmia (1); trismus (2)	Mandible (4); Maxilla (3); Zygomatic bone (1); Cheek (1); infratemporal space (1)	Embryonal (4); Alveolar (5)	
Lee et al. (2017) ¹⁴	U.S.A	503	258/245	NR	Oral cavity (67); Salivary Glands (20); Oropharynx (11); Nasopharynx (11); Hypopharynx (5); Pharynx (7); Nasal Cavity (80); Paranasal Sinus (192); Larynx (10)	NOS (84); Mixed type (11); Pleomorphic (5); Embryonal (219); Spindle Cell (7); Alveolar (176); with ganglionic differentiation (1)	
Smith et al (2017) ²⁷	U.S.A	3	3/0	Pain (1); Tenderness (1)	Cheek (1); Maxilla (2)	Spindle Cell (3)	

Abbreviations: No. – Number of patients; M – Male; F – Female; NR – Not reported.

References

- Doyle LA. Sarcoma classification: an update based on the 2013 World Health Organization classification of tumors of soft tissue and bone. *Cancer*. 2014;120:1763-74.
- Yang JC, Wexler LH, Meyers PA, Wolden SL. Parameningeal rhabdomyosarcoma: outcomes and opportunities. *Int J Rad Oncol Biol Phys*. 2013;85:e61-6.
- Owosho AA, Brady P, Wolden SL, Wexler LH, Antonescu CR, Huryn JM, et al. Long-term effect of chemotherapy–intensity-modulated radiation therapy (chemo-IMRT) on dentofacial development in head and neck rhabdomyosarcoma patients. *Ped Hematol Oncol*. 2016;33:383-92.
- Clement SC, Schoot RA, Slater O, Chisholm JC, Abela C, Balm AJM, et al. Endocrine disorders among long-term survivors of childhood head and neck rhabdomyosarcoma. *Eur J Cancer*. 2016;54:1-10.
- Hicks J, Flaitz C. Rhabdomyosarcoma of the head and neck in children. *Oral Oncol*. 2002;38:450-9.
- Radzikowska J, Kukwa W, Kukwa A, Czarnecka AM, Kawecki M, Lian F, et al. Management of pediatric head and neck rhabdomyosarcoma: A case-series of 36 patients. *Oncol Lett*. 2016;12:3555-62.
- Chen E, Ricciotti R, Futran N, Oda D. Head and Neck Rhabdomyosarcoma: Clinical and pathologic characterization of seven cases. *Head Neck Pathol*. 2017;11:321-326.
- Orbach D, Mosseri V, Gallego S, Kelsey A, Devalck C, Brenann B, et al. Nonparameningeal head and neck rhabdomyosarcoma in children and adolescents: Lessons from the consecutive International Society of Pediatric Oncology Malignant Mesenchymal Tumor studies. *Head Neck*. 2016;39:24-31.
- Wu Y, Li C, Zhong Y, Guo W, Ren G. Head and neck rhabdomyosarcoma in adults. *J Craniofac Surg*. 2015;25:922-5.
- Ahmad Z, Din NU, Ahmad A, Imran S, Pervez S, Ahmed R, et al. Rhabdomyosarcoma- an epidemiological and histopathologic study of 277 cases from a major tertiary care center in karachi, Pakistan. *Asian Pac J Cancer Prev*. 2015;16:757-60.
- Zhang WL, Zhang Y, Huang DS, Guo F, Han T, Hong L, et al. Clinical character of pediatric head and neck rhabdomyosarcomas: a 7-year retrospective study. *Asian Pac J Cancer Prev*. 2013;14:4089-93.
- Wagemans J, Beuselinc B, Nuyts S, Sciort R, Delaere P, Poorten V, et al. A case series of embryonal rhabdomyosarcoma of the head and neck in adults. *Acta Clin Bel*. 2010;65:404-10.
- Iatrou I, Theologie-Lygidakis N, Schoinohoriti O, Tzermpos F, Vessala AM. Rhabdomyosarcoma of the maxillofacial region in children and adolescents: Report of 9 cases and literature review. *J Craniomaxillofac Surg*. 2017;45:831-8.
- Lee RJ, Lee KK, Lin T, Arshi A, Lee SA, Christensen RE. Rhabdomyosarcoma of the head and neck: impact of demographic and clinicopathologic factors on survival. *Oral Surg Oral Med Oral Pathol Oral Radiol*. 2017;124:271-9.
- Chigurupati R, Alfatooni A, Myall RWT, Hawkins D, Oda D. Orofacial rhabdomyosarcoma in neonates and young children: a review of literature and management of four cases. *Oral Oncol*. 2002;38:508-15.
- Moretti G, Guimarães R, Oliveira KMD, Sanjar F, Voegels RL. Rhabdomyosarcoma of the head and neck: 24 cases and literature review. *Braz J Otorhinolaryngol*. 2010;76:533-7.
- Herrmann BW, Sotelo-Avila C, Eisenbeis JF. Pediatric sinonasal rhabdomyosarcoma: three cases and a review of the literature. *Am J Otolaryngol*. 2003;24:174-80.
- Salomao DR, Sigman JD, Greenebaum E, Cohen MB. Rhabdomyosarcoma presenting as a parotid gland mass in pediatric patients. *Cancer Cytopathol*. 1998;84:245-51.
- Newman AN, Rice DH. Rhabdomyosarcoma of the head and neck. *Laryngoscope*. 1984;94:234-9.
- Mondal PK, Pal I, Misra S, Biswas S, Bera SP. Rhabdomyosarcoma of nose, nasopharynx and paranasal sinuses. *Indian J Otolaryngol Head Neck Surg*. 2009;61:317-9.
- Reilly BK, Kim A, Pe-a MT, Dong TA, Rossi C, Murnick JG, et al. Rhabdomyosarcoma of the head and neck in children: Review and update. *Int J Pediatr Otorhinolaryngol*. 2015;79:1477-83.

22. Callender TA, Weber RS, Janjan N, Benjamin R, Zaher M, Wolf P, et al. Rhabdomyosarcoma of the nose and paranasal sinuses in adults and children. *Otolaryngol Head Neck Surg.* 1995;112:252-7.
23. Coene IM, Schouwenburg PF, Voute P, Burgers J, Hilgers FJ. Rhabdomyosarcoma of the head and neck in children. *Clin Otolaryngol.* 1992;17:291-6.
24. Chen SY, Thakur A, Miller AS, Harwick RD. Rhabdomyosarcoma of the oral cavity: Report of four cases. *Oral Surg Oral Med Oral Pathol Oral Radiol Endod.* 1995;80:192-201.
25. Koop CE, Tewarson IP. Rhabdomyosarcoma of the head and neck in children. *Ann Surg.* 1964;160:95-103.
26. Andrade CRD, Takahama Junior A, Nishimoto IN, Kowalski LP, Lopes MA. Rhabdomyosarcoma of the head and neck: a clinicopathological and immunohistochemical analysis of 29 cases. *Braz Dent J.* 2010;21:68-73.
27. Smith MH, Atherton D, Bhattacharyya I, Cohen DM. Rhabdomyosarcoma, spindle cell/sclerosing variant: a clinical and histopathological examination of this rare variant with three new cases from the oral cavity. 2017 Dec;11(4):494-500.
28. Liebner EJ. Embryonal rhabdomyosarcoma of head and neck in children. Correlation of stage, radiation dose, local control, and survival. *Cancer.* 1976;37:2777-86.
29. Kraus DH, Saenz NC, Gollamudi S, Heller G, Moustakis M, Gardiner S, et al. Pediatric rhabdomyosarcoma of the head and neck. *Am J Surg.* 1997;174:556-60.

Conflicts of interest

All authors disclose any financial and personal relationships with other people or organizations that could inappropriately influence (bias) this work.

Felipe Paiva Fonseca and Hélder Antônio Rebelo Pontes: Shared supervision of the current study.