

P. Pascale  
B. Quartenoud

## “Thrombolysis” by a neuromuscular blocking agent

A 72-year-old man was brought to our intensive care unit for a community-acquired pneumonia complicated by septic shock with multiple organ failure. Mechanical ventilation was initiated upon admission. Three days later, the patient developed striking ST segment elevation on electrocardiogram raising concern of an ongoing cardiac event (Fig. 1). However, no hemodynamic repercussion was present. Serum electrolytes were normal.

A further electrocardiogram provided evidence of a noncardiac electrical activity with a baseline undulation of the electrocardiogram asynchronous with

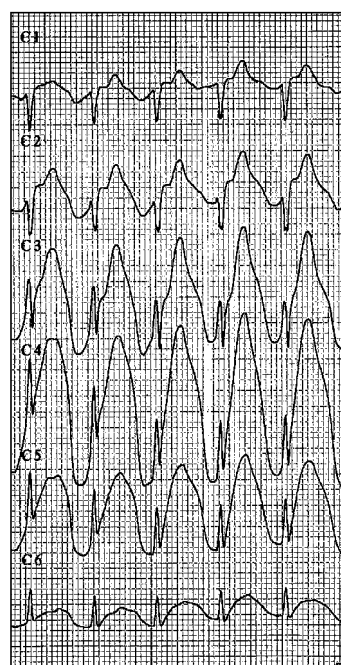

Fig. 1

the regular superimposed QRS complex (Fig. 2). The electrocardiogram normalized after administration of a neuromuscular blocking agent for the ventilatory management of the acute respiratory distress syndrome (Fig. 3). The echocardiogram performed subsequently showed diaphragmatic myoclonus at a frequency similar to the heart rate [1–3]. On the first electrocardiogram performed, the superimposed electromyographic activity of the diaphragmatic flutter was incidentally in phase with the QRS complex and had therefore been misinterpreted as cardiac electrical activity.

Received: 16 November 2005  
Accepted: 25 November 2005  
Published online: 27 February 2006

Patrizio Pascale, MD · B. Quartenoud, MD  
Division of Cardiology  
Department of Internal Medicine  
University Hospital Zurich  
8091 Zurich, Switzerland  
Tel.: +41-442 55 11 11  
Fax: +41-442 55 42 51  
E-Mail: patrizio.pascale@usz.ch

Authors' institutions:  
Intensive Care Unit  
Cantonal Hospital  
Fribourg, Switzerland

Fig. 2

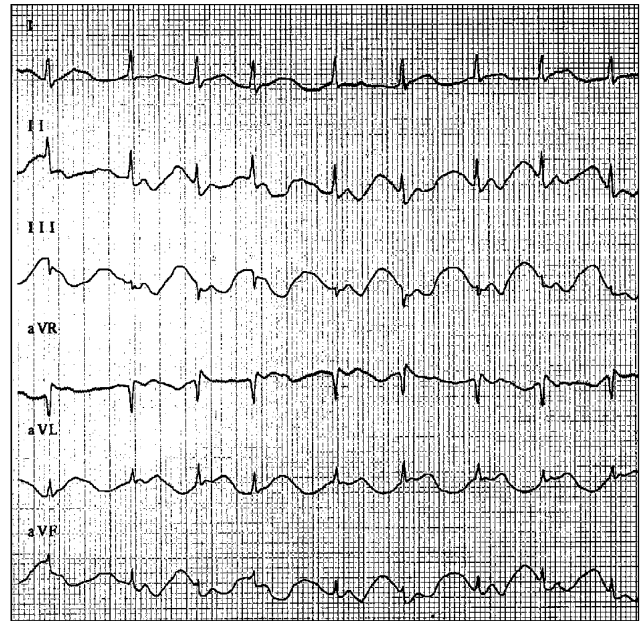

Fig. 3



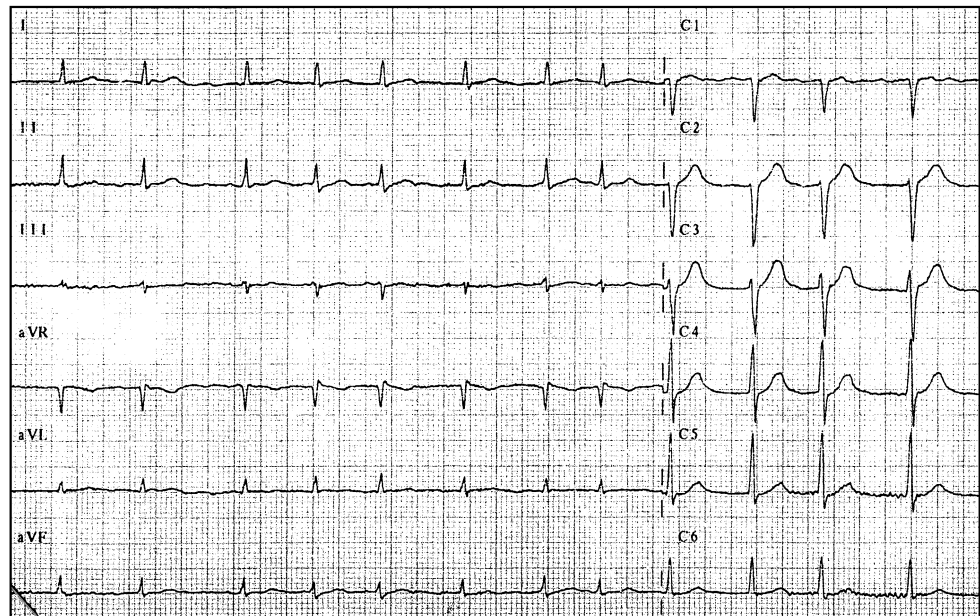

## References

1. Rigatto M, De Medeiros NP (1962) Diaphragmatic flutter: report of a case and review of the literature. *Am J Med* 32:103-109
2. Cvietusa PJ, Nimmagadda SR, Wood R, Liu AH (1995) Diaphragmatic flutter presenting as inspiratory stridor. *Chest* 107:872-875
3. Hoffman R, Yahr W, Krieger B (1990) Diaphragmatic flutter resulting on failure to wean from mechanical ventilator support after coronary artery bypass surgery. *Crit Care Med* 18:499-501