

DOTATOC: a powerful new tool for receptor-mediated radionuclide therapy

A. Otte¹, E. Jermann¹, M. Behe¹, M. Goetze¹, H.C. Bucher², H.W. Roser³, A. Heppeler¹, J. Mueller-Brand¹, H.R. Maecke¹

¹ Institute of Nuclear Medicine, University Hospital, School of Medicine, Basel, Switzerland

² Department of Internal Medicine, University Hospital, School of Medicine, Basel, Switzerland

³ Department of Radiological Physics, University Hospital, School of Medicine, Basel, Switzerland

Received 20 March and in revised form 4 April 1997

Abstract. This study presents the first successful use of a peptidic vector, DOTATOC, labelled with the β -emitting radioisotope yttrium-90, for the treatment of a patient with somatostatin receptor-positive abdominal metastases of a neuroendocrine carcinoma of unknown localization. Tumour response and symptomatic relief were achieved. In addition, the new substance DOTATOC was labelled with the diagnostic chemical analogue indium-111 and studied in three patients with histopathologically verified neuroendocrine abdominal tumours for its diagnostic sensitivity and compared with the commercially available OctreoScan. In all patients the kidney-to-tumour uptake ratio (in counts per pixel) was on average 1.9-fold lower with ¹¹¹In-DOTATOC than with OctreoScan. DOTATOC could be a potential new diagnostic and therapeutic agent in the management of neuroendocrine tumours.

Key words: Somatostatin receptor-mediated internal radiotherapy – DTPA-D-Phe¹-octreotide (OctreoScan) – DOTA-D-Phe¹-Tyr³-octreotide (DOTATOC) – Indium-111 – Yttrium-90

Eur J Nucl Med (1997) 24:792–795

Introduction

In recent years the use of the radiolabelled somatostatin analogue ¹¹¹In-DTPA-D-Phe¹-Octreotide (OctreoScan; DTPA: diethylene-triamine-penta-acetic acid) (Fig. 1) as a specific radiopharmaceutical for the in vivo detection of somatostatin receptor-positive tumours has been promulgated in clinical nuclear medicine, endocrinology and oncology [1, 2]. Despite convincing diagnostic results, this analogue cannot be used for labelling with a

Correspondence to: A. Otte, Institute of Nuclear Medicine, University Hospital, School of Medicine, Petersgraben 4, CH-4031 Basel, Switzerland

β -emitter such as yttrium-90 for therapy. Crucial for such a radiotracer is the development of a peptide chelator conjugate which can hold the radiometal with high stability in vivo in order to reduce haematopoietic toxicity due to bone marrow irradiation. Moreover, a hydrophilic conjugate with predominant kidney excretion has to be prepared. High kidney retention of the peptides and antibody fragments – labelled with a metallic radionuclide – appeared to be one of the main obstacles in the potential use of small molecules in internal radiotherapy [3]. Therefore, we have developed a new chelator somatostatin analogue which can be labelled stably with the diagnostic radionuclide ¹¹¹In and its therapeutic chemical analogue ⁹⁰Y. The new diagnostic radiotracer was studied in patients for its sensitivity and compared with the commercially available OctreoScan. In one patient, the somatostatin analogue labelled with the β -emitter ⁹⁰Y was tested for radionuclide therapy.

Part 1: Diagnostic studies

Materials, patients and methods

Radiotracer. We developed a new DOTA chelated somatostatin analogue, DOTA-D-Phe¹-Tyr³-Octreotide (DOTATOC; DOTA: 1,4,7,10-tetraazacyclododecane-*N,N',N'',N'''*-tetra-acetic acid) (Fig. 1), in a five-step synthetic procedure according to GMP

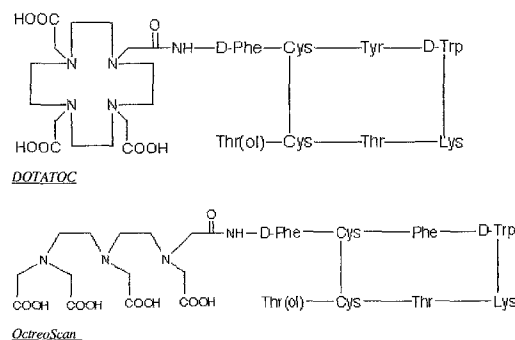

Fig. 1. Structure formulas of DOTATOC and OctreoScan

practice. ^{111}In -DOTATOC was prepared as follows: 8 μg of DOTATOC were dissolved in 190 μl 0.4 M sodium acetate buffer (pH 5.5) with 7 mg gentisic acid; after the addition of 6 mCi $^{111}\text{InCl}_3$ (0.05 M HCl, Mallinckrodt Med., Petten, The Netherlands), the solution was heated at 90°C for 25 min. Quality control was obtained with the use of a Sep-Pak C_{18} cartridge and high-performance liquid chromatography (HPLC), resulting in highly pure radioligands with preserved receptor binding affinity ($K_D = 2.2 \pm 0.5$ nM).

Patients. Three patients with histopathologically verified neuroendocrine abdominal tumours were investigated after intravenous injection of 5 mCi ^{111}In -OctreoScan and, 2 weeks later, 5 mCi ^{111}In -DOTATOC (specific activity: 1 Ci/ μmol). Patient 1 (male, aged 46 years) had a remaining local tumour and peritoneal carcinosis after hemicolectomy because of an obstructing carcinoid tumour of the terminal ileum with four of five ileocaecal nodular lymph node stations being affected with metastases. At the time of admission, 5-hydroxy-3-indolacetic acid and chromogranin-B were positive. Patient 2 (male, aged 63 years) had a remaining tumour of 3x2x2 cm after subtotal splenopancreatectomy because of a malignant insulin-producing pancreatic tumour in the corpus with an initial diameter of 13 cm. Patient 3 (male, aged 43 years) had metastatic spread of a neuroendocrine tumour of unknown origin with multiple liver, abdominal and skeletal metastases (Figs. 2, 3). The patient had received two unsuccessful cycles of chemotherapy according to the PEI scheme [cisplatin (Ebewe) 20 mg/m² i.v. days 1–5, etoposide (Vepesid) 75 mg/m² i.v. days 1–5, ifosfamide (Holoxan) 1.2 g/m² i.v. days 1–5; PEI: platin-etoposide-ifosfamide]. In his past, the patient had undergone surgery with a partial resection of the left kidney due to a haemorrhagic cyst. Conventional computer tomography (CT) of the abdomen and thorax on the day of admission showed cystic degeneration of the left kidney, two large liver metastases in the segments II (4.5x4 cm) and V (9x7.5 cm) and multiple abdominal metastases. CT did not reveal any intrapulmonary or mediastinal infiltrations. Skeletal scintigraphy on the day of admission detected multiple bone metastases in the first, second and fourth lumbar vertebrae, in the third, seventh and ninth thoracic vertebrae, in the sacrum, in the third rib on the left ventrolateral side and, additionally, in the posterior skull (Fig. 2). Neuron-specific enolase was positive (20 $\mu\text{g/l}$) on the day of admission.

Methods. Planar scintigraphic images were obtained with a large-field-of-view gamma camera (Siemens DIACAM), equipped with a medium-energy parallel-hole collimator (matrix 64x64, zoom 1). The pulse height analyser windows were centered over both ^{111}In photon peaks (172 and 246 keV) with a window width of 20%. Data from both windows were then added to the acquisition frames. For the first 60 min, dynamic images were acquired from posterior views of the abdominal region with 240 frames (15 s/frame); one image consisted of four summed dynamic frames. Static images (5 min/frame) were acquired from anterior and posterior views of the abdominal region 1, 3, 4.5, 6, 24 and 48 h p.i.; in addition, static images from anterior views of the thoracic region and skull were acquired 24 and 48 h p.i. in patient 3. One image consisted of one static frame. Between the 4- and 24-h imaging and between the 24- and 48-h imaging, all patients were treated with Prontolax (10 mg bisacodylum). Region of interest (ROI) analysis (in counts/pixel) of the background, kidneys, liver, tumour and/or metastases and spleen was obtained over the whole acquisition time. Within each patient, the ROI template was copied from one time frame to the next for intra-individual standardization. Each ROI was normalized to the uptake (in counts/pixel)

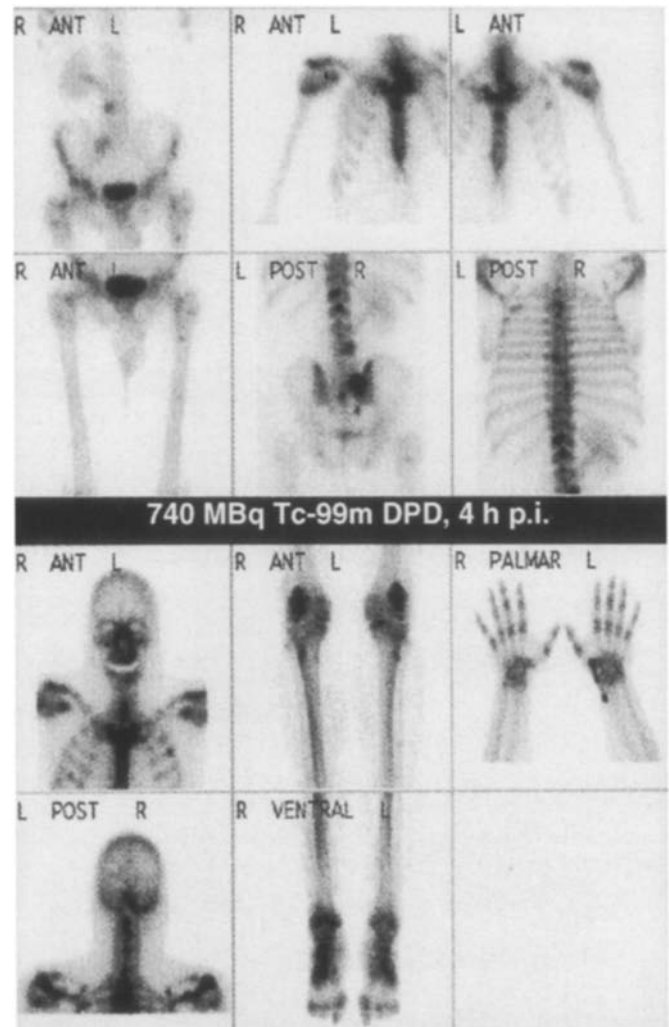

Fig. 2. Skeletal scintigraphy of patient 3 at the time of admission. 740 MBq $^{99\text{m}}\text{Tc}$ -dicarboxydiphosphonate (DPD) was administered. Note the bone metastases in the sacrum, spine, rib and skull

of the summed time frames over 5 min. All data were stored on a Siemens ICON computer system.

Radioactivity was measured in blood and urine over 48 h. Blood samples were obtained after 2, 5, 10, 20 and 40 min and 1, 2, 3, 6, 24 and 48 h. Urine was collected at 6-h intervals over 48 h. The chemical structure of the radioligand in blood and urine was determined by HPLC.

Results

Radioactivity cleared quickly from the blood. The blood clearance curve was fitted by two exponentials (α , β) obtaining half-times of $t_{1/2}(\alpha) = 5 \pm 1$ min (76% of radioactivity) and $t_{1/2}(\beta) = 110 \pm 30$ min (24% of radioactivity) (Fig. 4). The radiolabelled peptide showed high stability in vivo. No breakdown products were observed up to 6 h of observation. The radioactivity was mainly excreted via the kidney and found intact in the urine within the first 4 h (>96% intact, >50% of activity in the urine).

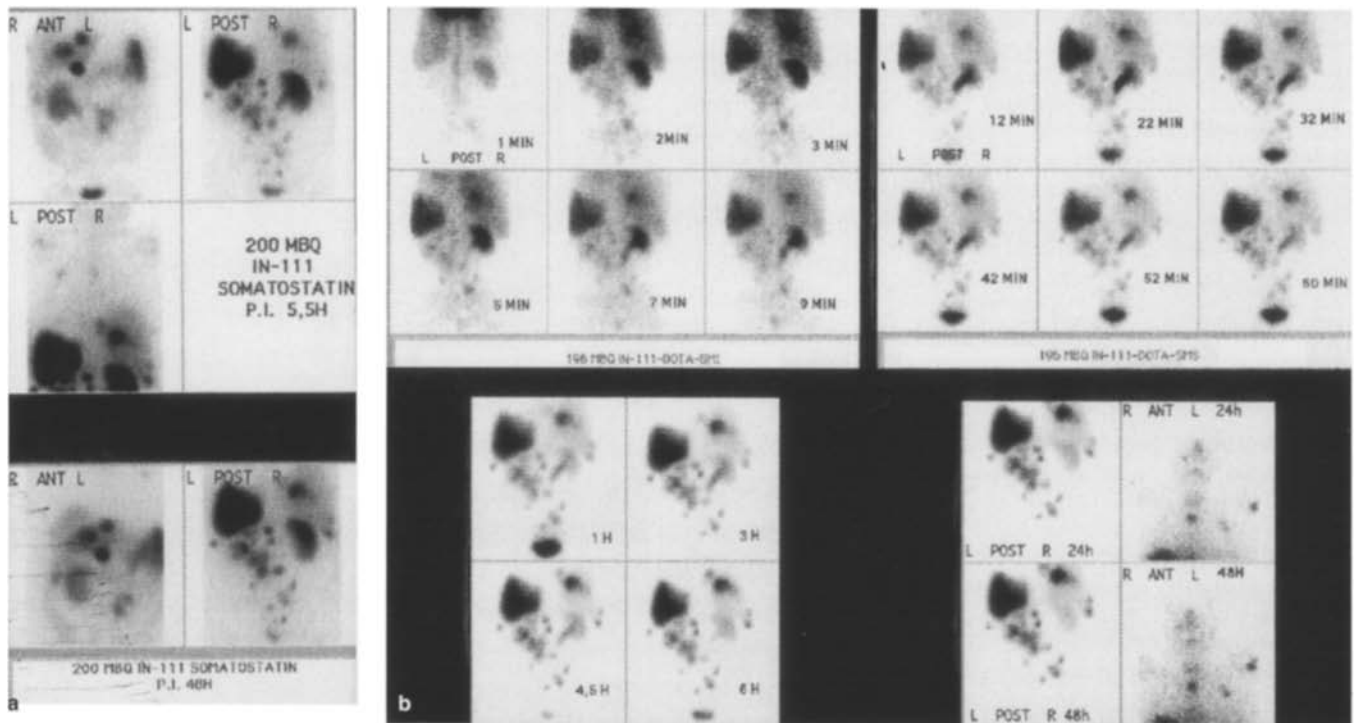

Fig. 3. a Scintiscans of patient 3 5.5 h and 48 h after intravenous injection of 200 MBq ¹¹¹In-DTPA-D-Phe¹-Octreotide (OctreoScan). Pre-treatment scan. Note the high kidney uptake over the entire investigated time. The left kidney is without function due to cystic degeneration. **b** Scintiscans of patient 3 1–60 min and 1, 3, 4.5, 6, 24 and 48 h after intravenous injection of 196 MBq of the newly developed substance ¹¹¹In-DOTA-D-Phe¹-Tyr³-Octreotide (DOTATOC). Pre-treatment scan 2 weeks later than the scan in **a**. Note the high kidney excretion within the first 12 min in contrast to the OctreoScan in **a**

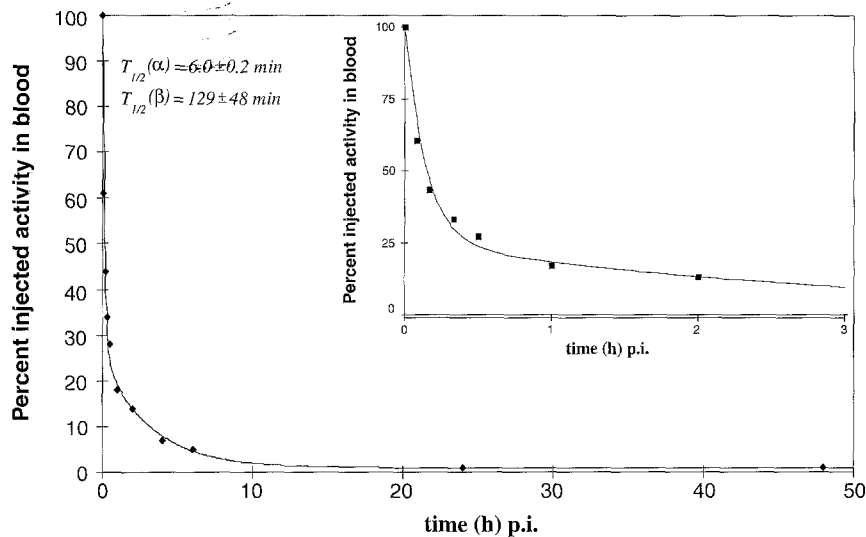

Fig. 4. Typical example of the blood clearance curve of ¹¹¹In-DOTATOC (patient 1). The curve was fitted by two exponentials (α , β)

Table 1. Uptake ratios 24 h after injection

Radiotracer	patient	k/t	k/a	t/a
DOTATOC	1	1.10	1.19	1.08
OctreoScan		2.00	1.28	0.64
DOTATOC	2	1.33	2.68	2.02
OctreoScan		2.54	5.80	2.28
DOTATOC	3	0.37	2.69	7.34
OctreoScan		0.70	5.11	7.30

k, Kidney; t, tumor; b, background; l, liver; a, injected activity (in MBq)/MBq

Two metabolites were detected in the urine at later times, the main one being [¹¹¹In](DOTA-D-Phe¹).

In all three patients, ¹¹¹In-DOTATOC showed the same diagnostic precision as OctreoScan, but superior biodistribution and faster blood and background clearance (Fig. 3). The kidney-to-tumour (k/t) uptake ratio (in counts per pixel) was on average 1.9-fold lower with ¹¹¹In-DOTATOC than with OctreoScan (Table 1).

Part 2: Treatment

Materials and methods

Radiotracer. As a therapeutic radionuclide the pure β -emitter ^{90}Y was chosen. The labelling protocol was as described for ^{111}In in Part 1 with the exception that different amounts of activity (25 mCi and 40 mCi, respectively) were used, resulting in a highly pure and stable radioligand with preserved receptor binding affinity ($K_D = 2.6 \pm 0.5 \text{ nM}$).

Patients. Due to the rapid progression of metastatic spread despite two courses of chemotherapy and persisting pain in the lower back and abdomen in patient 3 (for a detailed description of the patient's status, see Part 1), we decided to treat this patient experimentally by internal radiotherapy. Before treatment, tumour dosimetry was assessed. As the limiting factor for therapy was the kidney dose, the kidney retention was estimated by the use of a kidney phantom according to the patient's anatomical setting. Hereby, it was calculated that the kidney would receive a dose of 20 Gy if approximately 80 mCi ^{90}Y -DOTATOC were applied (detailed data on tumour dosimetry are not presented in this short communication, but can be provided by the author). Therefore, we started fractionated treatment with two small portions each of 25 mCi ^{90}Y -DOTATOC and one portion of 40 mCi ^{90}Y -DOTATOC within 4 months (first treatment session: 21 October 1996; second session: 10 December 1996; third session: 3 February 1997). The treatment was approved by the Ethical Committee of the University of Basel.

Methods. In each ^{90}Y -DOTATOC treatment session, 1 mCi of ^{111}In -DOTATOC was injected simultaneously in order to control the DOTATOC binding. Therefore, 1, 4.5, 24 and 48 h p.i. static images (5 min/image) were acquired. In addition, 4 months after the last internal radiotherapy a follow-up ^{111}In -DOTATOC scan was performed according to the protocol described in Part 1.

Results

During the 2 months following the last internal radiotherapy session in patient 3, rapid tumour progression

was stopped. This was verified by the follow-up ^{111}In -DOTATOC scan, which exhibited no further metastases and no growth of the known tumour masses. In addition, the tumour-to-background ratio of the metastases did not differ from that before treatment (data not presented). Furthermore, the only positive tumour marker, neuron-specific enolase, decreased from 20 $\mu\text{g/l}$ to $<10 \mu\text{g/l}$ during this time. The patient's clinical status revealed a clear subjective improvement after therapy; in particular, the pain in his lower back and abdomen disappeared.

Conclusion

DOTATOC, labelled with ^{111}In , is not only a possible new diagnostic agent but could, given its superior biokinetics and especially kidney-to-tumour uptake ratio, represent a new therapeutic alternative for somatostatin receptor-positive tumours and metastases when labelled with a β -emitter like ^{90}Y . Further studies in humans with ^{90}Y are in progress.

Acknowledgements. The study was partially supported by the Swiss National Science Foundation (31-42516/94) and the "Regionale Krebsliga". We are further indebted to the radiotechnicians B. Leu, L. Schwob, V. Tschanz, T. Böhler and G. Zeh for their kind help.

References

1. Krenning EP, Bakker WH, Breeman WAP, et al. Localisation of endocrine-related tumours with radioiodinated analogue of somatostatin. *Lancet* 1989; I: 242-244.
2. Lamberts SWJ, Bakker WH, Reubi JC, Krenning EP. Somatostatin-receptor imaging in the localization of endocrine tumours. *N Engl J Med* 1990; 323: 1246-1249.
3. Sivolapenko GB, Douli V, Pectasides D, et al. Breast cancer imaging with radiolabelled peptide from complementarity-determining region of antitumour antibody. *Lancet* 1995; 346: 1662-1666.