



Osteomalacia in a Case of Adult-Onset Bartter Syndrome

Rashid Naseem Khan^{1,2}, Farhana Saba¹

¹Internal Medicine, Liaquat College of Medicine and Dentistry and Darul Sehat Hospital, Karachi, Pakistan

²Patel Hospital, Karachi, Pakistan

Doi: 10.12890/2018_000764 - European Journal of Case Reports in Internal Medicine - © EFIM 2018

Received: 23/10/2017

Accepted: 12/11/2017

Published: 09/01/2017

How to cite this article: Khan RN, Saba F. Osteomalacia in a case of adult-onset Bartter Syndrome. *EJCRIM* 2018;5: doi:10.12890/2018_000764.

Conflicts of Interests: The Authors declare that there are no competing interests.

This article is licensed under a **Commons Attribution Non-Commercial 4.0 License**

ABSTRACT

Bartter syndrome is a rare heterogeneous disease characterised by a deficiency in sodium and chloride absorption. Gain-of-function mutations in the CASR gene have been described in some patients with Bartter syndrome associated with hypocalcaemia and hypercalciuria. We describe a case of adult-onset Bartter syndrome with hypocalcaemia severe enough to cause osteomalacia.

LEARNING POINTS

- Bartter syndrome is one of the rare heterogenous diseases that present with electrolyte disturbances.
- Bartter syndrome type 5 also causes hypercalciuria which is not severe enough to cause osteomalacia.
- Patients with adult-onset Bartter syndrome should be screened promptly for osteomalacia to prevent pathological fractures and consequent complications.

KEYWORDS

Bartter syndrome, metabolic alkalosis, hypokalemia, hypocalcemia, osteomalacia, CaSR

INTRODUCTION

Bartter syndrome, first described by Bartter in 1962, comprises a set of autosomal recessive renal tubular disorders characterized by hypokalaemia, hypochloreaemia, metabolic alkalosis and hyper-reninaemia with normal blood pressure^[1]. Symptoms and severity vary between individuals but affected individuals generally have a mild form of the condition. It usually presents in young adulthood and is characterized by polyuria, fatigue, muscle cramps, spasms and tetany. Individuals may have low levels of parathyroid hormone, seizures and paraesthesias^[2]. The calcium sensing receptor (CaSR) plays an important role in calcium homeostasis. Gain-of-function mutations in the CASR gene have been reported in some patients with Bartter syndrome associated with hypocalcaemia and hypercalciuria. Studies showed that these mutations result in receptor activation that is more severe than other gain-of-function mutations^[3]. We describe a case of adult-onset Bartter syndrome with hypocalcaemia severe enough to cause osteomalacia.

CASE REPORT

A 28-year-old woman was admitted to Darul Sehat Hospital with a 3-month history of generalized weakness and fatigue and severe left hip pain for 2 days.

The first episode of generalized physical aches, fatigue and left thigh pain had occurred 5 years previously when she was admitted to a different hospital and on laboratory work-up was found to have hypokalaemia.



X-rays revealed a fracture of superior ramus of the left pubic bone and proximal parts of the right and left femurs (Figs. 1 and 2). She was conservatively managed for her fractures and her weakness improved with potassium replacement.

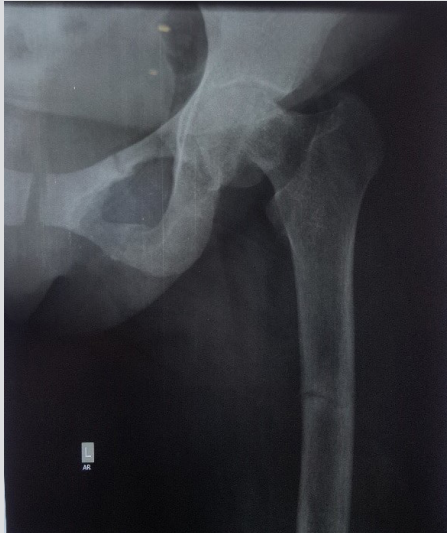

Figure 1. X-ray of the left femur and pelvis, February 2012



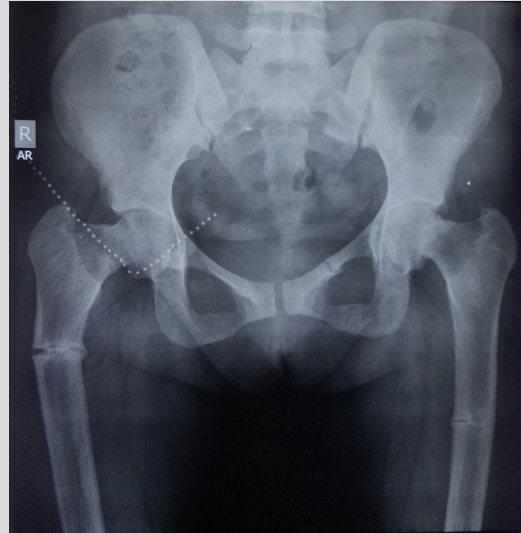

Figure 2. X-ray of the left femur and pelvis, September 2012

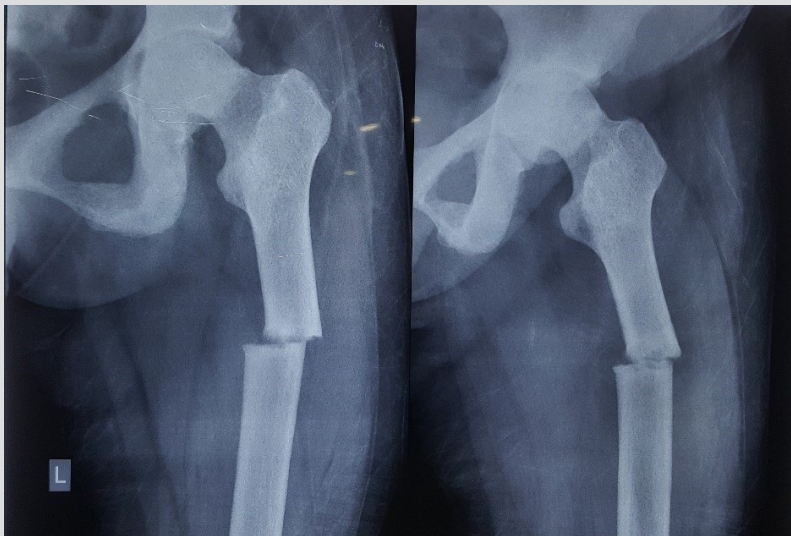

Figure 3. Fracture of the shaft of the left femur, April 2016

Thereafter she had been taking potassium supplements intermittently for her persistent hypokalaemia and calcium supplements but had never been thoroughly investigated. Now she had again developed the same but more severe symptoms. She denied taking laxatives and had no complaints of diarrhoea or vomiting. She had no significant family history and had normal dietary habits.

On examination, the patient appeared relatively well. She was 147 cm tall and weighed 50 kg. Her pulse rate was 98/min, blood pressure was 100/70 mmHg, and respiration rate was 16/min. Her left thigh was immobile and extremely tender, but there were no open wounds and no loss of sensation or vascular compromise. Examination of all other systems was unremarkable.

Laboratory findings included serum sodium of 136 mEq/l, serum potassium of 2.6 mEq/l, serum chloride of 108 mEq/l, serum bicarbonate of 24 mEq/l, serum calcium of 9.2 mg/dl, serum phosphate of 1.94 mg/dl and alkaline phosphatase of 169 U/l. Blood urea nitrogen was 16 mg/dl, serum creatinine was 0.9 mg/dl and serum magnesium was 2.3 mg/dl. Electrocardiography showed T wave flattening. An x-ray of the left hip joint showed a fracture of the shaft of the left femur (Figs. 1-3). A DXA scan showed osteopaenia with a T-score of -1.9 (Tables 1 and 2, Figs. 4 and 5).

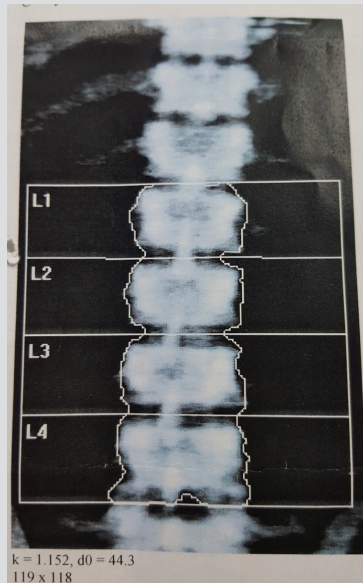

Figure 4. DXA scan, March 2016

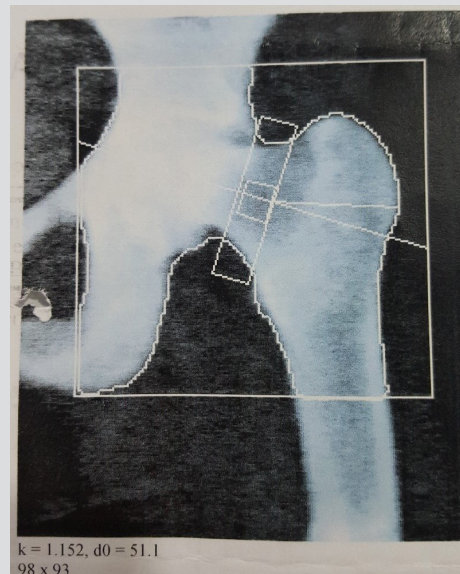

Figure 5. DXA scan, March 2016

Region	Area (cm ²)	BMC (g)	BMD (g/cm ²)	T-score	Z-score	AM (%)
L1	11.61	17.66	1.520	5.4	5.6	168
L2	11.56	19.84	1.716	6.3	6.5	171
L3	12.58	22.25	1.769	6.2	6.5	167
L4	14.67	24.26	1.667	5.0	5.2	153
Total	50.43	84.21	1.670	5.7	5.9	163

Table 1. DXA results for the lumbar spine

AM, age matched; BMC, bone mineral content; BMD, bone mineral density.

Region	Area (cm ²)	BMC (g)	BMD (g/cm ²)	T-score	Z-score	AM (%)
Neck	3.63	2.22	0.610	-2.2	-1.9	75
Troch	7.50	5.15	0.686	-0.2	-0.1	99
Inter	16.18	13.58	0.839	-1.7	-1.6	77
Total	27.31	20.95	0.767	-1.4	-1.3	83
Ward's	0.95	0.49	0.512	-1.9	-1.3	77

Table 2. DXA results summary

AM, age matched; BMC, bone mineral content; BMD, bone mineral density.

Serum vitamin D was 31 ng/ml (deficiency: <20 ng/ml). Serum PTH was 182.0 pg/ml (normal: 7–53 pg/ml), plasma renin was 148.0 μ IU/ml (normal: 4.4–46.1 μ IU/ml erect) and serum aldosterone was 20 ng/dl (normal: <15 ng/ml). The 24-hour urinary excretion of sodium was 182 mEq, potassium 68 mEq, chloride 240 mEq, calcium 120 mg, protein 150 mg and glucose 30 mg, and urine amount was 2,200 ml. The urinary specific gravity was 1.010 and osmolality was 320 mOsm/kg. The patient's previous laboratory findings when she first started having generalized physical aches and hypokalaemic episodes were serum calcium of 7.62 mg/dl, serum phosphate of 2.48 mg/dl, alkaline phosphatase of 166 U/l and serum potassium of 2.7 mEq/l. The patient was treated with potassium chloride, calcium and vitamin D supplements. Her serum potassium concentration improved from 2.6 mEq/l to 3.1 mEq/l, her muscle strength rapidly recovered and she did well. Her femur fracture was conservatively managed and also began to heal.

DISCUSSION

More than 230 different germline mutations of the CaSR, which is encoded by the CASR gene located on chromosome 3q21.1, have been reported. These mutations may cause severe loss of CaSR function associated with hypocalcaemic disorders such as Bartter syndrome type 5, which is characterised by renal salt wasting, hypokalaemic alkalosis and hyper-reninaemic hyperaldosteronism^[4].

Four genes have been identified which can cause Bartter syndrome: SLC12A2, encoding the sodium-potassium-chloride cotransporter NKCC2; KCNJ1, encoding the ROMK1 potassium ion channel; CLCNKB, encoding the ClC-Kb basolateral chloride ion channel; and BSND, encoding barttin, a regulatory subunit required for basolateral chloride channel targeting to the membrane. Bartter type 5 is distinguished from the other types by its autosomal dominant transmission and the presence of hypocalcaemic hypercalciuria^[5].

Several studies have described the pathophysiology of this syndrome (*Tables 3 and 4*). A few cases have been reported, but Bartter syndrome with hypocalcaemia severe enough to cause osteomalacia has not previously been reported.

Author	Year	Defect
Gardner et al. ^[6]	1970	Primary defect in membrane transport, based on studies of sodium content and outflux of erythrocytes
Ramos et al. ^[7]	1980	Defect in chloride reabsorption in the ascending thick limb of Henle's loop, leading to hypokalaemia
Baehler et al. ^[8]	1980	Primary defect in the reabsorption of sodium chloride in the ascending limb and not renal potassium wasting

Table 3. Pathophysiology

Author	Year	Case report
Vezzoli et al. ^[9]	2006	Case of twin sisters with autosomal dominant hypocalcaemia due to a K29E activating mutation of the CASR gene and Bartter syndrome. They had a mild phenotype
Choi et al. ^[10]	2015	Patient with autosomal dominant hypocalcaemia with Bartter syndrome

Table 4. Case reports

CONCLUSION

In this case, the patient was diagnosed with adult-onset Bartter syndrome because of hypokalaemia, relative hypotension, increased renin activity and increased aldosterone level. Following treatment, serum potassium concentration improved and the patient's muscle strength rapidly recovered. The osteomalacia caused by the disease and found at the same time was also treated and the patient was doing well by her next follow-up visit.

REFERENCES

1. FC Bartter, P Pronove, JR Gill Jr, RC MacCardle. Hyperplasia of the juxtaglomerular complex with hyperaldosteronism and hypokalemic alkalosis. A new syndrome. *Am J Med* 1962;**33**:811–828.
2. Bartter's syndrome. <https://rarediseases.org/rare-diseases/bartters-syndrome>. Accessed: 20 June 2017.
3. Vargas-Poussou R, Huang C, Hulin P, Houillier P, Jeunemaître X, Paillard M, et al. Functional characterization of a calcium-sensing receptor mutation in severe autosomal dominant hypocalcemia with a Bartter-like syndrome. *J Am Soc Nephrol* 2002;**13**:2259–2266.
4. Hannan FM, Babinsky, Thakker RV. Disorders of the calcium-sensing receptor and partner proteins: insights into the molecular basis of calcium homeostasis. *J Mol Endocrinol* 2016;**57**:R127–R142.
5. Guay-Woodford LM. Hereditary nephropathies and developmental abnormalities of the urinary tract. In: Cecil RLF, Goldman L, Schafer AI, editors. *Goldman's Cecil Medicine*. 25th ed. Elsevier Health Sciences; 2012, pp. 801–802.
6. Gardner J, Lapey A, Simopoulos AP, Bravo E. Evidence for a primary disturbance of membrane transport in Bartter's syndrome and Liddle's syndrome [Abstract]. *J Clin Invest* 1970;**49**:32.
7. Ramos E, Hall-Craggs M, Demer LM. Surreptitious habitual vomiting simulating Bartter's syndrome. *JAMA* 1980;**243**:1070–1072.
8. Baehler RW, Work J, Kotchen TA, McMorro G, Guthrie G. Studies on the pathogenesis of Bartter's syndrome. *Am J Med* 1980;**69**:933–938.
9. Vezzoli G, Arcidiacono T, Paloschi V, Terranegra A, Biasion R, Weber G, et al. Autosomal dominant hypocalcemia with mild type 5 Bartter syndrome. *J Nephrol* 2006;**19**:525–528.
10. Choi KH, Shin CH, Yang SW, Cheong H. Autosomal dominant hypocalcemia with Bartter syndrome due to a novel activating mutation of calcium sensing receptor, Y829C. *Korean J Pediatr* 2015;**58**:148–153.