Coccolini et al. World Journal of Emergency Surgery (2018) 13:7 DOI 10.1186/s13017-018-0167-4

REVIEW

World Journal of Emergency Surgery



The open abdomen in trauma and non-trauma patients: WSES guidelines

Federico Coccolini^{1*}, Derek Roberts², Luca Ansaloni¹, Rao Ivatury³, Emiliano Gamberini⁴, Yoram Kluger⁵, Ernest E. Moore⁶, Raul Coimbra⁷, Andrew W. Kirkpatrick², Bruno M. Pereira⁸, Giulia Montori¹, Marco Ceresoli¹, Fikri M. Abu-Zidan⁹, Massimo Sartelli¹⁰, George Velmahos¹¹, Gustavo Pereira Fraga⁸, Ari Leppaniemi¹², Matti Tolonen¹², Joseph Galante¹³, Tarek Razek¹⁴, Ron Maier¹⁵, Miklosh Bala¹⁶, Boris Sakakushev¹⁷, Vladimir Khokha¹⁸, Manu Malbrain¹⁹, Vanni Agnoletti⁴, Andrew Peitzman²⁰, Zaza Demetrashvili²¹, Michael Sugrue²², Salomone Di Saverio²³, Ingo Martzi²⁴, Kjetil Soreide^{25,26}, Walter Biffl²⁷, Paula Ferrada³, Neil Parry²⁸, Philippe Montravers²⁹, Rita Maria Melotti³⁰, Francesco Salvetti¹, Tino M. Valetti³¹, Thomas Scalea³², Osvaldo Chiara³³, Stefania Cimbanassi³³, Jeffry L. Kashuk³⁴, Martha Larrea³⁵, Juan Alberto Martinez Hernandez³⁶, Heng-Fu Lin³⁷, Mircea Chirica³⁸, Catherine Arvieux³⁸, Camilla Bing³⁹, Tal Horer⁴⁰, Belinda De Simone⁴¹, Peter Masiakos⁴², Viktor Reva⁴³, Nicola DeAngelis⁴⁴, Kaoru Kike⁴⁵, Zsolt J. Balogh⁴⁶, Paola Fugazzola¹, Matteo Tomasoni¹, Rifat Latifi⁴⁷, Noel Naidoo⁴⁸, Dieter Weber⁴⁹, Lauri Handolin⁵⁰, Kenji Inaba⁵¹, Andreas Hecker⁵², Yuan Kuo-Ching⁵³, Carlos A. Ordoñez⁵⁴, Sandro Rizoli⁵⁵, Carlos Augusto Gomes⁵⁶, Marc De Moya⁵⁷, Imtiaz Wani⁵⁸, Alain Chichom Mefire⁵⁹, Ken Boffard⁶⁰, Lena Napolitano⁶¹ and Fausto Catena⁶²

Abstract

Damage control resuscitation may lead to postoperative intra-abdominal hypertension or abdominal compartment syndrome. These conditions may result in a vicious, self-perpetuating cycle leading to severe physiologic derangements and multiorgan failure unless interrupted by abdominal (surgical or other) decompression. Further, in some clinical situations, the abdomen cannot be closed due to the visceral edema, the inability to control the compelling source of infection or the necessity to re-explore (as a "planned second-look" laparotomy) or complete previously initiated damage control procedures or in cases of abdominal wall disruption. The open abdomen in trauma and non-trauma patients has been proposed to be effective in preventing or treating deranged physiology in patients with severe injuries or critical illness when no other perceived options exist. Its use, however, remains controversial as it is resource consuming and represents a non-anatomic situation with the potential for severe adverse effects. Its use, therefore, should only be considered in patients who would most benefit from it. Abdominal fascia-to-fascia closure should be done as soon as the patient can physiologically tolerate it. All precautions to minimize complications should be implemented.

Keywords: Open abdomen, Laparostomy, Non-trauma, Trauma, Peritonitis, Pancreatitis, Vascular emergencies, Intra-abdominal infection, Fistula, Nutrition, Re-exploration, Reintervention, Closure, Biological, Synthetic, Mesh, Technique, Timing, Guidelines

* Correspondence: federico.coccolini@gmail.com

¹General Emergency and Trauma Surgery, Bufalini Hospital, Viale Giovanni Ghirotti, 286, 47521 Cesena, Italy

Full list of author information is available at the end of the article



© The Author(s). 2018 **Open Access** This article is distributed under the terms of the Creative Commons Attribution 4.0 International License (http://creativecommons.org/licenses/by/4.0/), which permits unrestricted use, distribution, and reproduction in any medium, provided you give appropriate credit to the original author(s) and the source, provide a link to the Creative Commons license, and indicate if changes were made. The Creative Commons Public Domain Dedication waiver (http://creativecommons.org/publicdomain/zero/1.0/) applies to the data made available in this article, unless otherwise stated.

Background

Damage control management (DCM) of severely injured or physiologically deranged patients is considered by many to consist of damage control resuscitation (DCR) and damage control surgery (DCS). Use of DCM in patients with deranged physiology may trigger intra-abdominal hypertension (IAH) or abdominal compartment syndrome (ACS) that may aggravate physiologic derangement or multiorgan failure (MOF) in a vicious circle unless interrupted by abdominal decompression (surgical or other) [1, 2]. Further, in other clinical situations, the abdomen cannot be closed due to visceral edema, the inability to completely control the compelling source of infection or to the necessity to re-explore (in a "planned re-look laparotomy") or to complete DCS procedures or in cases of abdominal wall damage. Although open abdomen (OA) has been proposed to be effective in preventing or treating deranged physiology in patients with severe injuries or critical illness, it must be recognized as a non-anatomic situation that has potential for severe side effects while increasing resource utilization [3].

The World Society for Emergency Surgery (WSES) accepted the definitions of IAH, ACS, and related conditions published by the World Society Abdominal Compartment Syndrome in 2013 (WSACS) [2–4] (Fig. 1).

OA management consists of intentionally leaving the abdominal fascial edges of the paired rectus abdominus muscles un-approximated (laparostomy) in order to truncate operation, prevent IAH/ACS, and facilitate re-exploration without damaging the abdominal fascia [3]. Temporary abdominal closure (TAC) refers to the method for providing protection to the abdominal viscera during the time the fascia remains open [2, 5]. Patients undergoing OA management are at risk of developing entero-atmospheric fistula (EAF) and a "frozen abdomen," intra-abdominal abscesses, and lower rates of definitive fascial closure [6, 7]. The risk-benefit ratio must be kept in mind in

IAH grade	IAP [mmHg]
Grade I	12 - 15
Grade II	16 - 20
Grade III	21 - 25
Grade IV	> 25
ACS > 20 with new organ disfunction/failure	

using OA. It should not be performed liberally. Measures to mitigate complications are necessary. In all patients with an OA, every effort should be exerted to achieve primary fascial closure (i.e., fascia-to-fascia closure of the abdominal wall within the index hospitalization) as soon as the patient can physiologically tolerate it [3].

Purpose and use of this guideline

The guidelines are evidence-based, with the grades of recommendation, based on the evidence. These guidelines present methods for optimal management of open abdomen in trauma and non-trauma patients. They do not represent a standard of practice. They are suggested plans of care, based on best available evidence and a consensus of experts. They, however, do not exclude other approaches as being within a standard of practice. For example, they should not be used to compel adherence to a given method of medical management, which should be finally determined after taking into account conditions at the relevant medical institution (staff levels, experience, equipment, etc.) and the characteristics of the individual patient. The responsibility for the results, however, rests with the engaging practitioners and not aged therein, and not the consensus group.

Methods

A computerized search was performed in MEDLINE, EMBASE, and Scopus by an information scientist/librarian for the time range of January 1980 to August 2017. The terms open abdomen, laparostomy, injuries, trauma, peritonitis, pancreatitis, vascular, ischemia, resuscitation, adult, management, infection, intensive care unit, anastomosis, vasopressors, and follow-up in various combinations with the use of the Boolean operators "AND" and "OR" were used. No search restrictions were imposed. The dates were selected to allow comprehensive published abstracts of clinical trials, consensus conferences, comparative studies, congresses, guidelines, government publications, multicenter studies, systematic reviews, meta-analyses, large case series, original articles, and randomized controlled trials. Case reports and small case series were excluded. We also analyzed the reference lists of relevant narrative review articles identified during the search to identify any studies that may have been missed.

For each article, we subsequently applied a level of evidence (LE) using the Grading of Recommendations, Assessment, Development, and Evaluation (GRADE) system [8] (Table 1). The full GRADE process was not used, as this system is difficult to apply when scant evidence exists. A group of experts in the field of OA management, coordinated by a central coordinator, were subsequently convened in order to elicit their evidence-based opinions on certain key clinical questions relating to the OA. Through a Delphi process, the clinical questions were discussed in rounds.

Grade of recommendation	Clarity of risk/benefit	Quality of supporting evidence	Implications
1A			
Strong recommendation, high-quality evidence	Benefits clearly outweigh risk and burdens, or vice versa	RCTs without important limitations or overwhelming evidence from observational studies	Strong recommendation, applies to most patients in most circumstances without reservation
1B			
Strong recommendation, moderate-quality evidence	Benefits clearly outweigh risk and burdens, or vice versa	RCTs with important limitations (inconsistent results, methodological flaws, indirect analyses, or imprecise conclusions) or exceptionally strong evidence from observational studies	Strong recommendation, applies to most patients in most circumstances without reservation
1C			
Strong recommendation, low-quality or very low-quality evidence	Benefits clearly outweigh risk and burdens, or vice versa	Observational studies or case series	Strong recommendation but subject to change when higher quality evidence becomes available
2A			
Weak recommendation, high-quality evidence	Benefits closely balanced with risks and burden	RCTs without important limitations or overwhelming evidence from observational studies	Weak recommendation, best action may differ depending on the patient, treatment circumstances, or social values
2B			
Weak recommendation, moderate-quality evidence	Benefits closely balanced with risks and burden	RCTs with important limitations (inconsistent results, methodological flaws, indirect, or imprecise) or exceptionally strong evidence from observational studies	Weak recommendation, best action may differ depending on the patient, treatment circumstances, or social values
2C			
Weak recommendation, low-quality or very low-quality evidence	Uncertainty in the estimates of benefits, risks, and burden; benefits, risk, and burden may be closely balanced	Observational studies or case series	Very weak recommendation; alternative treatments may be equally reasonable and merit consideration

 Table 1 GRADE system to evaluate the level of evidence and recommendation

The central coordinator assembled the different answers derived from each round. Each version was then revised and improved through iterative evaluation. The final version about which the agreement was reached resulted in the comments and recommendations made in the present guideline. Statements have been summarized in Table 2.

Indications Trauma patients

Persistent hypotension, acidosis (pH <7.2), hypothermia (temperature < 34° C) and coagulopathy are strong predictors of the need for abbreviated laparotomy and open abdomen in trauma patients (Grade 2A)

Risk factors for abdominal compartment syndrome such as damage control surgery, injuries requiring packing and planned reoperation, extreme visceral or retroperitoneal swelling, obesity, elevated bladder pressure when abdominal closure is attempted, abdominal wall tissue loss and aggressive resuscitation are predictors of the necessity for open abdomen in trauma patients (Grade 2B)

Decompressive laparotomy is indicated in abdominal compartment syndrome if medical treatment has failed after repeated and reliable IAP measurements (Grade 2B)

The inability to definitively control the source of contamination or the necessity to evaluate bowel perfusion may be an indicator to leave the abdomen open in post-traumatic bowel injuries (Grade 2B)

Severely injured patients with hemodynamic instability are at higher risk of ACS for several reasons (i.e., aggressive resuscitation, ischemia-reperfusion injury, visceral or retroperitoneal swelling, recurrent bleeding, and intraperitoneal packing) [9-12].

Table 2 Summary of statements

·	Statements
Indications	
Trauma patients	Persistent hypotension, acidosis (pH <7.2), hypothermia (temperature < 34°C) and coagulopathy are strong predictors of the need for abbreviated laparotomy and open abdomen in trauma patients (Grade 2A)
	Risk factors for abdominal compartment syndrome such as damage control surgery, injuries requiring packing and planned reoperation, extreme visceral or retroperitoneal swelling, obesity, elevated bladder pressure when abdominal closure is attempted, abdominal wall tissue loss and aggressive resuscitation are predictors of the necessity for open abdomen in trauma patients (Grade 2B)
	Decompressive laparotomy is indicated in abdominal compartment syndrome if medical treatment has failed after repeated and reliable IAP measurements (Grade 2B)
	The inability to definitively control the source of contamination or the necessity to evaluate the bowel perfusion may be an indicator to leave the abdomen open in post-traumatic bowel injuries (Grade 2B)
Non-trauma patients	Decompressive laparotomy is indicated in abdominal compartment syndrome if medical treatment has failed after repeated and reliable IAP measurements (Grade 2B)
➤ Peritonitis	The open abdomen is an option for emergency surgery patients with severe peritonitis and severe sepsis/septic shock under the following circumstances: abbreviated laparotomy due to the severe physiological derangement, the need for a deferred intestinal anastomosis, a planned second look for intestinal ischemia, persistent source of peritonitis (failure of source control), or extensive visceral oedema with the concern for development of abdominal compartment syndrome (Grade 2C).
➤ Vascular emergencies	The open abdomen should be considered following management of hemorrhagic vascular catastrophes such as ruptured abdominal aortic aneurysm (Grade 1C)
	The open abdomen should be considered following surgical management of acute mesenteric ischemic insults (Grade 2C).
➤ Pancreatitis	In patients with severe acute pancreatitis unresponsive to step-up conservative management surgical decompression and open abdomen open are effective in treating abdominal compartment syndrome (Grade 2C)
	Leaving the abdomen open after surgical necrosectomy for infected pancreatic necrosis is not recommended except in those situations with high risk factors to develop abdominal compartment syndrome (Grade 1C)
Management	
Trauma and non-trauma patients	The role of Damage Control Resuscitation in OA management is fundamental and may influence outcome (Grade 2A)
ICU management	A multidisciplinary approach is encouraged, especially during the patient's ICU admission (Grade 2A)
	Intra-abdominal pressure measurement is essential in critically ill patients at risk for IAH/ACS (Grade 1B)
	Physiologic optimization is one of the determinants of early abdominal closure (Grade 2A)
	Inotropes and vasopressors administration should be tailored according to patient condition and performed surgical interventions (Grade 1A)
	Fluid balance should be carefully scrutinized (Grade 2A)
	High attention to body temperature should be given, avoiding hypothermia (Grade 2A)
	In presence of coagulopathy or high risk of bleeding the negative pressure should be down regulated balancing the therapeutic necessity of negative pressure and the hemorrhage risk (Grade 2B).
Technique for temporary abdominal closure	Negative pressure wound therapy with continuous fascial traction should be suggested as the preferred technique for temporary abdominal closure (Grade 2B).
	Temporary abdominal closure without negative pressure (e.g. Bogota bag) can be applied in low resource settings accepting a lower delayed fascial closure rate and higher intestinal fistula rate (Grade 2A).
	No definitive recommendations can be given about temporary abdominal closure with NPWT in combination with fluid instillation even if it seems to improve results in trauma patients (Not grades).
Re-exploration before definitive closure	Open abdomen re-exploration should be conducted no later than 24-48 hours after the index and any subsequent operation, with the duration from the previous operation shortening with increasing degrees of patient non-improvement and hemodynamic instability (Grade 1C).
	The abdomen should be maintained open if requirements for on-going resuscitation and/or the source of contamination persists, if a deferred intestinal anastomosis is needed, if there is the necessity for a planned second look for ischemic intestine and lastly if there are concerns about abdominal compartment syndrome development (Grade 2B).
Nutritional support	Open abdomen patients are in a hyper-metabolic condition; immediate and adequate nutritional support is mandatory (Grade 1C).
	Open abdomen techniques result in a significant nitrogen loss that must be replaced with a balanced nutrition regimen (Grade 1C).

Table 2 Summary of statements (Continued)

	Statements
	Early enteral nutrition should be started as soon as possible in presence of viable and functional gastrointestinal tract (Grade 1C).
	Enteral nutrition should be delayed in patients with an intestinal tract in discontinuity (temporarily stapled stumps), or in situations of a high output fistula with no possibility to obtain feeding access distal to the fistula or with signs of intestinal obstruction (Grade 2C)
	Oral feeding is not contraindicated and should be used where possible (Grade 2C).
Patient mobilization	To date, no recommendations can be made about early mobilization of patients with open abdomen (Not graded)
Definitive closure	
Trauma and non-trauma patients	Fascia and/or abdomen should be definitively closed as soon as possible (Grade 1C).
Open abdomen definitive closure	Early fascial and/or abdominal definitive closure should be the strategy for management of the open abdome once any requirements for on-going resuscitation have ceased, the source control has been definitively reached, no concern regarding intestinal viability persist, no further surgical re-exploration is needed and there are no concerns for abdominal compartment syndrome (Grade 1B).
➤ Non-mesh-mediated techniques	Primary fascia closure is the ideal solution to restore the abdominal closure (2A).
	Component separation is an effective technique; however it should not be used for fascial temporary closure. should be considered only for definitive closure (Grade 2C).
	Planned ventral hernia (skin graft or skin closure only) remains an option for the complicated open abdomen (i.e. in the presence of entero-atmospheric fistula or in cases with a protracted open abdomen due to underlying diseases) or in those settings where no other alternatives are viable (Grade 2C)
➤ Mesh-mediated techniques	The use of synthetic mesh (polypropylene, polytetrafluoruroethylene (PTFE) and polyester products) as a fascia bridge should not be recommended in definitive closure interventions after open abdomen and should be placed only in patients without other alternatives (Grade 1B).
	Biologic meshes are reliable for definitive abdominal wall reconstruction in the presence of a large wall defect bacterial contamination, comorbidities and difficult wound healing (Grade 2B).
	Non–cross-linked biologic meshes seem to be preferred in sublay position when the linea alba can be reconstructed. (Grade 2B).
	Cross-linked biologic meshes in fascial-bridge position (no linea alba closure) maybe associated with less ventral hernia recurrence (Grade 2B).
	NPWT can be used in combination with biologic mesh to facilitate granulation and skin closure (Grade 2B).
Complications management	
Trauma and non-trauma patients	Preemptive measures to prevent entero-atmospheric fistula and frozen abdomen are imperative (i.e. early abdominal wall closure, bowel coverage with plastic sheets, omentum or skin, no direct application of synthet prosthesis over bowel loops, no direct application of NPWT on the viscera and deep burying of intestinal anastomoses under bowel loops) (Grade 1C).
	Entero-atmospheric fistula management should be tailored according to patient conditions, fistula output and position and anatomical features (Grade 1C)
	In the presence of entero-atmospheric fistula the caloric intake and protein demands are increased; the nitrogen balance should be evaluated and corrected and protein supplemented (Grade 1C).
	Nutrition should be reviewed and optimized upon recognition of entero-atmospheric fistula (Grade 1C)
	Entero-atmospheric fistula effluent isolation is essential for proper wound healing. Separating the wound into different compartments to facilitate the collection of fistula output is of paramount importance (Grade 2A).
	In the presence of entero-atmospheric fistula in open abdomen, negative pressure wound therapy makes effluent isolation feasible and wound healing achievable (Grade 2A).
	Definitive management of entero-atmospheric fistula should be delayed to after the patient has recovered and the wound completely healed (Grade 1C).

In fact, the post-traumatic physiological derangements and the consequent DCM expose patients at risk for increased intra-abdominal pressure. Risk factors associated with ACS requiring an OA after trauma, indicating a higher need for OA, are acidosis with $pH \le 7.2$, lactate levels $\ge 5 \text{ mmol/L}$, base deficit (BD) ≥ -6 in patients older than 55 years or ≥ -15 in patients younger than 55 years, core temperature ≤ 34 °C, systolic pressure \le

70 mmHg, estimated blood loss ≥ 4 L during the operation and/or transfusion requirement ≥ 10 U of packed red blood cells in the pre- or pre- and intraoperative settings, and severe coagulation derangements (INR/PT > 1.5 times normal, with or without a concomitant PTT > 1.5 times normal) [10, 13–17].

Other recognized risk factors for IAH should be kept into consideration: obesity, pancreatitis, hepatic failure/cirrhosis, positive end-expiratory pressure > 10 cm H_20 , respiratory failure, acute respiratory distress syndrome [18].

All non-surgical treatment should be implemented to prevent or reduce IAH before proceeding to surgical decompression (i.e., nasogastric and colonic decompression, prokinetic agents, adequate patient positioning and avoidance of constrictive dressings, eventual escharotomy and percutaneous decompression, adequate mechanical ventilation, analgesia, sedation and neuromuscular blockade, balanced fluid resuscitation, eventual diuretic therapy and continuous veno-venous hemofiltration/ultrafiltration, and vasoactive medications).

Moreover, failure to definitively control the source of infection at the index operation or the necessity to check bowel perfusion during DCM or abdominal wall tissue loss represents indications to OA management in traumatic abdominal injuries [3, 11].

Non-trauma patients

Decompressive laparotomy is indicated in abdominal compartment syndrome if medical treatment has failed after repeated and reliable IAP measurements (Grade 2B)

Peritonitis

The open abdomen is an option for emergency surgery patients with severe peritonitis and severe sepsis/septic shock under the following circumstances: abbreviated laparotomy due to severe physiological derangement, the need for a deferred intestinal anastomosis, a planned second look for intestinal ischemia, persistent source of peritonitis (failure of source control), or extensive visceral oedema with the concern for development of abdominal compartment syndrome (Grade 2C).

Some patients suffering from severe peritonitis may experience a disease progression to septic shock with no room for definitive surgical procedures [3, 19]. In these cases, surgical operation should be abbreviated even in advanced age [20]. In hypotensive patients requiring high-dose vasopressors or inotropes infusion intestinal continuity restoration may be deferred [21]. In incomplete source control or in the presence of visceral edema and/or decreased abdominal wall compliance primary

Vascular emergencies

when using OA in these circumstances.

The open abdomen should be considered following management of hemorrhagic vascular catastrophes such as ruptured abdominal aortic aneurysm (Grade 1C)

The open abdomen should be considered following surgical management of acute mesenteric ischemic insults (Grade 2C).

Up to 20% of patients experiencing a ruptured AAA repair develop ACS. Mortality is high (30–50%) and is almost doubled in presence of ACS [23, 24]. OA reduces the ACS incidence [25]. No definitive indications to OA exist; the relative indications to OA are massive resuscitation, deranged physiology, fascial tension at closure, use of balloon occlusion of the aorta, and blood loss > 5 L [25–27].

Advanced age is not a contraindication to DCM [20].

ACS can occur even after endovascular repair (EVAR), and the major risk factor appears to be massive resuscitation [23]. Risk of graft infection due to OA management has been demonstrated to be low [28].

The use of OA after perfusion restoration in a patient with acute mesenteric ischemia as in occlusive proximal or distal superior mesenteric artery emboli, watershed necrosis after AAA repairs (open or endovascular), and non-occlusive mesenteric ischemia (e.g., post-arrest or resuscitation from shock/arrest) should be considered in case of deranged physiology and bowel edema and necessity to perform a second look or delayed anastomosis [29–31].

Mesenteric venous thrombosis requiring laparotomy does not routinely mandate OA as often as mesenteric ischemia [32]; however, the risk of IAH/ACS imposes attention to IAP.

Pancreatitis

In patients with severe acute pancreatitis unresponsive to step-up conservative management surgical decompression and open abdomen open are effective in treating abdominal compartment syndrome (Grade 2C)

Leaving the abdomen open after surgical necrosectomy for infected pancreatic necrosis is not recommended except in those situations with high risk factors to develop abdominal compartment syndrome (Grade 1C) MOF is the factor mainly associated with mortality in acute pancreatitis (AP) especially when infected necrosis [33–37] is present. As in many other conditions, secondary IAH/ACS may aggravate MOF in a vicious circle [38]. IAH/ACS should be prevented and treated as far as it is possible with non-surgical measures. Surgical decompression is the last but effective tool; it should not be delayed in case of ACS [4, 39]. Pancreatic necrosis may become infected after the first week [40]. The presence of organ failure, early bacteremia, and the extent of pancreatic necrosis are factors associated with infection [40]. Surgical necrosectomy should be considered when more conservative management as percutaneous drainage fails [41]. In case of necrosectomy, OA may be considered, but it is not mandatory. It should be considered only if risks for IAH/ACS exist.

Management

Trauma and non-trauma patients

ICU management

The role of Damage Control Resuscitation in OA management is fundamental and may influence outcome (Grade 2A)

A multidisciplinary approach is encouraged, especially during the patient's ICU admission (Grade 2A)

Intra-abdominal pressure measurement is essential in critically ill patients at risk for IAH/ACS (Grade 1B)

Physiologic optimization is one of the determinants of early abdominal closure (Grade 2A)

Inotropes and vasopressors administration should be tailored to patient's condition and performed surgical interventions (Grade 1A)

Fluid balance should be carefully scrutinized (Grade 2A)

High attention to body temperature should be given, avoiding hypothermia (Grade 2A)

In presence of coagulopathy or high risk of bleeding the negative pressure should be down regulated balancing the therapeutic necessity of negative pressure and the hemorrhage risk (Grade 2B).

The initial management is fundamental. DCR is part of DCM utilized in treating severely injured and severely physiologically deranged patients. It passes through some cornerstone actions as volume resuscitation, reversal of coagulopathy, correction of acidosis, and all the other pertinent resuscitative measures aiming to restore the normal physiology. The fluid status, nutrition, and respiratory mechanics should also be kept into consideration in managing OA. In fact the possibility of recurrent ACS with its related high mortality is to be posed into consideration [42–44].

Abdominal pressure should be measured in all patients at risk of developing IAH/ACS; in fact, it has been demonstrated that clinical examination is inaccurate in diagnosing IAH/ACS [45]. As a general principle, it should be measured every 12 h and every 4–6 h once ACS/IAH has been detected or if organ failure happens.

Physiology optimization is necessary to allow early abdominal closure. In fact, prolonged OA may delay extubation, increase the risk for EAF and frozen abdomen, and increase complications [46].

Multidisciplinary collaboration with all teams managing the patient is required for optimal care of OA patients.

The real extent of heat loss in OA and a temporary abdominal dressing cannot be quantified. It is well known that patient physiology is impaired by hypothermia and its related hypo-perfusion effects such as heart function depression, reduced oxygen delivery, coagulation cascade alteration, and acidosis.

In trauma patients, the "lethal triad" should be rapidly interrupted [47–53].

It is well known that mortality increases in trauma patients with significant core-body temperature drop [54].

Commercial NPWT systems significantly reduce heat loss but the non-commercial ones still maintain a reduced heat isolation capacity. For this reason, the heat loss control is of paramount importance especially in those settings where non-commercial systems are utilized.

During ICU stay, it is important to ensure analgesia over hypnosis and consider multimodal analgesia to reduce opioid infusion, trying to keep the patient "awake" but well adapted to mechanical ventilation. Moreover, protective mechanical ventilation strategies should be adopted.

Fluid balance is important as well in OA management and should be carefully scrutinized to avoid over- or under- resuscitation. Careful monitoring and maintenance of adequate urinary output could help in evaluating adequacy of resuscitation effects. Continuous monitoring of cardiac output (CO), targeting at low/normal values, is essential to avoid fluid overload and vasopressor abuse. If increasing vasopressors induce low CO, and fluid responsiveness is transient, consider to target treatments (included inotropes) to the best compromise between MAP, CO, and fluid amount. High-rate maintenance fluid infusions should be avoided. As a counterpart, whenever possible, frequent, small-volume fluid boluses should be preferred. Hypertonic crystalloid and colloidbased resuscitation seem to decrease the risk of iatrogenic, induce resuscitation, and increase IAP [55]. Daily patient weights may help in evaluating fluid retention.

Inotrope infusion should be balanced keeping in mind the patients' condition, the performed surgical procedures, and the necessity to prevent further complications due to their overuse [56, 57].

Volumetric-based monitoring technologies can be very useful in hemodynamic evaluation during DCR phases in critically ill patients. In fact, the elevated intra-abdominal and intra-thoracic pressure can impair the real value of the measurements obtained with traditional pressure-based parameters such as pulmonary artery occlusion pressure and central venous pressure [58–60]. The alteration of these parameters can potentially lead to wrong decisions as regards the correct fluid status and as a consequence the necessary amount of fluid to be administered. This balance is essential also to optimize the surgical success of primary fascial closure [12, 61, 62].

Technique for temporary abdominal closure

Negative pressure wound therapy with continuous fascial traction should be suggested as the preferred technique for temporary abdominal closure (Grade 2B).

Temporary abdominal closure without negative pressure (e.g. Bogota bag) can be applied in low resource settings accepting a lower delayed fascial closure rate and higher intestinal fistula rate (Grade 2A).

No definitive recommendations can be given about temporary abdominal closure with NPWT in combination with fluid instillation even if it seems to improve results in trauma patients (Not graded).

Several strategies to maintain the OA have been described. They result in different delayed fascial closure rate and EAF risk. In general, negative pressure associated to a dynamic component (mesh-mediated fascial traction or dynamic sutures) allows to reach the best results in terms of delayed fascial closure, but dynamic sutures result more often in fistula [3]. Negative pressure without a dynamic component (Barker's VAC or commercial products) results in a moderate delayed fascial closure rate and a fistula rate similar to mesh closure without negative pressure [3].

Recent data from the International Register of Open Abdomen (IROA study) showed that different techniques of OA resulted in different results according to the treated disease [63] (trauma and severe peritonitis) and if treated with or without negative pressure in terms of abdominal closure and mortality rate. The results favored the nonnegative pressure systems in trauma and negative pressure temporary closure in severe peritonitis patients [46]. Also, recent contradictory data from a single-center RCT showed that NPWT and fluid instillation seemed to improve outcomes in trauma patients in terms of early and primary closure [64].

Another important issue in OA management is the necessity to balance the antimicrobial therapy in relation to positive cultures of intra-abdominal fluids. Two options are generally followed without any strong literature evidence: treating all the cultured organisms (with high proportions of staphylococci, candida, and MDR Gramnegative bacilli including *Pseudomonas*) or a "wait and see" strategy. WSES suggests to follow guidelines for intra-abdominal infections [65].

Re-exploration before definitive closure

Open abdomen re-exploration should be conducted no later than 24-48 hours after the index and any subsequent operation, with the duration from the previous operation shortening with increasing degrees of patient non--improvement and hemodynamic instability (Grade 1C).

The abdomen should be maintained open if requirements for on-going resuscitation and/or the source of contamination persists, if a deferred intestinal anastomosis is needed, if there is the necessity for a planned second look for ischemic intestine and lastly if there are concerns about abdominal compartment syndrome development (Grade 2B).

Indications to re-explore an OA may vary between trauma and non-trauma patients. In general, the patient's non-improvement possibly is due to an intra-abdominal reason. No definitive data regarding the timing of re-operation in OA patients exist [6, 66]. It is generally recommended that OA patients should be re-explored 24–72 h after the initial or any subsequent surgical intervention [2, 67, 68]. Some data regarding trauma patients showed that the time of re-exploration reduces the primary fascial closure rate of 1.1% for each hour after the first 24 h after the index operation [69]. Moreover, increased complication rate was observed in patients having the first re-operation after 48 h [3, 69].

In non-trauma patients, the indication to re-explore the abdominal cavity are less definite and usually are due to the necessity to continue DCM, to the impossibility to definitively control the source of infection or to the necessity to re-asses the bowel vascularization or lastly, to concerns regarding the possibility of ACS [2, 3, 20, 70]. Even though there is some evidence that OA may be justified in severely injured or physiologically deranged patients with the aim to manipulate the systemic immune response and ameliorate the bio mediator burden, no definitive statement can be made [3, 71–75].

Nutritional support

Open abdomen patients are in a hyper-metabolic condition; immediate and adequate nutritional support is mandatory (Grade 1C).

Open abdomen techniques result in a significant nitrogen loss that must be replaced with a balanced nutrition regimen (Grade 1C).

Early enteral nutrition should be started as soon as possible in the presence of viable and functional gastrointestinal tract (Grade 1C).

Enteral nutrition should be delayed in patients with an intestinal tract in discontinuity (temporarily closed loops), or in situations of a high output fistula with no possibility to obtain feeding access distal to the fistula or with signs of intestinal obstruction (Grade 2C)

Oral feeding is not contraindicated and should be used where possible (Grade 2C).

Malnutrition is a risk factor for poor outcomes [76]. Critically ill patients with OA are in a hyper-catabolic state with an estimated nitrogen loss of almost 2 g/L of abdominal fluid output. Abdominal fluid evacuation is to be measured in order to adjust nutritional integrations [77]. In case of EAF, nitrogen loss greatly increases. Parenteral nutrition should be started as soon as possible. Once the resuscitation is almost complete and the GI tract is viable, enteral nutrition (EN) should be started. Relative contraindication to EN is a viable bowel shorter than 75 cm [78].

Polymeric formula supplying a daily intake of 20- to 30-kcal/kg non-protein calories with 1.5- to 2.5-g/kg proteins is usually sufficient to maintain a positive nitrogen balance.

EN starting within the first 24–48 h improves wound healing and fascial closure rate, decreases catabolism, reduces pneumonia and fistula rate, preserves GI tract integrity, and finally reduces complications, length of hospital stay, and costs [79–81]. Compared to prolonged total parenteral nutrition, early EN decreases septic complications especially in abdominal trauma and traumatic brain injuries [3, 79, 82, 83].

Patient mobilization

No recommendations can be made about early mobilization of patients with open abdomen (Not graded).

No definite evidence exists regarding the optimal timing for mobilization of patients with OA [84]. Prolonged bed rest is associated with a significant increase in morbidity. Mobilization occurring within the first 2-5 days of ICU admission is defined "early" [85] and it is associated with positive effects on outcomes [86–90].

OA patients with NPWT may be "early" mobilized by active or passive transfer thanks to the provisional abdominal wall function supplied by NPWT systems [3].

Definitive closure Open abdomen definitive closure

Fascia and/or abdomen should be definitively closed as soon as possible (Grade 1C).

Early fascial and/or abdominal definitive closure should be the strategy for management of the open abdomen once any requirements for on-going resuscitation have ceased, the source control has been definitively reached, no concern regarding intestinal viability persist, no further surgical re-exploration is needed and there are no concerns for abdominal compartment syndrome (Grade 1B).

The priority in order to reduce mortality, complications, and length of stay linked to the OA should be the early definitive abdominal closure [10, 91, 92]. Major factors influencing early definitive closure are postoperative ICU management and the TAC technique [93]. Early fascial closure is commonly defined as occurring within 4–7 days from the index operation [21]. In contrast to trauma patients, those affected by abdominal sepsis usually experience a lower rate of early fascial closure [94] even though continuous fascial traction seems to increase this rate [95]. Fascial closure should be attempted as soon as the source of infection is controlled [96].

Solutions to definitively close an open abdomen

In case of prolonged OA, fascia retraction and large abdominal wall defects requiring complex abdominal wall reconstruction may occur. In contaminated fields, the complication risk in abdominal wall definitive closure is increased [92, 97–99]. Techniques used to definitively close the abdomen are principally divided into non-mesh and mesh mediated.

Non-mesh-mediated closure techniques

Primary fascia closure is the ideal solution to restore the abdominal closure (2A).

Component separation is an effective technique; however it should not be used for fascial temporary closure. It should be considered only for definitive closure (Grade 2C).

Planned ventral hernia (skin graft or skin closure only) remains an option for the complicated open abdomen (i.e. in the presence of entero-atmospheric fistula or in cases with a protracted open abdomen due to underlying diseases) or in those settings where no other alternatives are viable (Grade 2C)

Abdominal component separation should be considered an elective procedure for ventral hernia repair [100]. In fact, it should not be used during the OA management but reserved to the definitive closure interventions. At a delayed time point, very good results reaching up to 75% of fascial closure rate have been reported [101]. The separation of components can be approached anteriorly or posteriorly [102, 103].

Planned ventral hernia represents a valid alternative to cover abdominal viscera and to prevent EAF. In fact, in cases of persistent contamination, several comorbidities or in severely ill patients, with or without sufficient skin to cover the abdominal wall defect, delaying the eventual synthetic prosthetic reconstruction may be a safer option. The decision either to close the skin or to perform vascularized flaps, pedicled flaps in small-/mid-sized defects, or free flaps such as tensor fasciae latae for extensive thoraco-abdominal defects is usually taken, considering the wound conditions, the dimension of the skin defect, and the center facilities [13].

Mesh-mediated closure techniques

The use of synthetic mesh (polypropylene, polytetrafluoruroethylene (PTFE) and polyester products) as a fascial bridge should not be recommended in definitive closure interventions after open abdomen and should be placed only in patients without other alternatives (Grade 1B).

Biologic meshes are reliable for definitive abdominal wall reconstruction in the presence of a large wall

defect, bacterial contamination, comorbidities and difficult wound healing (Grade 2B).

Non-cross-linked biologic meshes seem to be preferred in sublay position when the linea alba can be reconstructed. (Grade 2B).

Cross-linked biologic meshes in fascial-bridge position (no linea alba closure) maybe associated with less ventral hernia recurrence (Grade 2B).

NPWT can be used in combination with biologic mesh to facilitate granulation and skin closure (Grade 2B).

Several data exist regarding the abdominal wall closure after OA [104, 105]. Non-absorbable synthetic materials (i.e., polypropylene mesh) in a bridging position (i.e., no linea alba closure), where no native tissue protect viscera, may induce several local side effects (adhesions, erosions, and fistula formation) [106–111]. Synthetic meshes in contaminated fields are not recommended by guidelines in emergency abdominal wall reconstruction [112].

Biological prostheses (BP) were designed to perform as permanent surgical prosthesis in abdominal wall repair, minimizing mesh-related complications. Non-cross-linked biologic mesh is easily integrated, with reduced fibrotic reaction and lesser infection and removal rate [113].

BP can be used as a bridge for large abdominal wall defects [114–127]; however, the long-term outcome of a bridging non-cross-linked BP is laxity of the abdominal wall and a high rate of recurrent ventral hernia [113]. As a consequence, non-cross-linked BP should be used in a sublay position (i.e., with linea alba closure) and cross-linked ones should be preferred when the fascial bridge is needed [128–130]. BP could also tolerate adjunctive NPWT to facilitate wound healing, granulation, and skin closure [131–133].

Complication management

Preemptive measures to prevent entero-atmospheric fistula and frozen abdomen are imperative (i.e. early abdominal wall closure, bowel coverage with plastic sheets, omentum or skin, no direct application of synthetic prosthesis over bowel loops, no direct application of NPWT on the viscera and deep burying of intestinal anastomoses under bowel loops) (Grade 1C).

Entero-atmospheric fistula management should be tailored according to patient condition, fistula output and position and anatomical features (Grade 1C). In the presence of entero-atmospheric fistula the caloric intake and protein demands are increased; the nitrogen balance should be evaluated and corrected and protein supplemented (Grade 1C).

Nutrition should be reviewed and optimized upon recognition of entero-atmospheric fistula (Grade 1C).

Entero-atmospheric fistula effluent isolation is essential for proper wound healing. Separating the wound into different compartments to facilitate the collection of fistula output is of paramount importance (Grade 2A).

In the presence of entero-atmospheric fistula in open abdomen, negative pressure wound therapy makes effluent isolation feasible and wound healing achievable (Grade 2A).

Definitive management of entero-atmospheric fistula should be delayed to after the patient has recovered and the wound completely healed (Grade 1C).

Risk factors for frozen abdomen and EAF in OA are delayed abdominal closure, non-protection of bowel loops during OA, presence of bowel injury and repairs or anastomosis, colon resection during DCS, the large fluid resuscitation volume (>5 L/24 h), the presence of intra-abdominal sepsis/abscess, and the use of polypropylene mesh directly over the bowel [66, 134–139]. All risk factors often linked as a "vicious cycle" may contribute to the development of frozen abdomen and EAF. Complications increase mortality, length of stays, and costs [140]. Some pre-emptive measures to prevent this complication are

early abdominal wall closure, bowel coverage with plastic sheets, omentum or skin, no direct application of synthetic prosthesis on bowel, no direct application of NPWT on the viscera, and intestinal anastomosis deep buring under bowel loops [73, 141, 142]. EAF can be classified based on the output: low (< 200 mL/ day), moderate (200-500 mL/day), and high (> 500 mL/day) [143]; usually, the greater the output, the higher the difficulty in managing the EAF [144, 145]. In EAF management, the definition of characteristics and anatomical features are extremely important in planning the best treatment [146]. The intra-abdominal situation can be classified according to the WSACS classification (Fig. 2) [147]. Nutrition plays a pivotal role in EAF management. While early EN improves outcomes [81, 148-151], it may increase EAF output even if it seems not to impair final outcomes [152, 153]. Spontaneous closure of an EAF is quite impossible; for this reason, the treatment should try to isolate the fistula effluent to allow granulation tissue formation around [3]. Many different effective techniques have been described with no definitive results [138, 144, 145, 154-157]. NPWT in all its variants is effective and the most accepted technique [3]. It often allows EAF isolation, adequate wound management, re-epithelization, and eventual subsequent skin graft with the final conversion of the EAF into a sort of enterostomy. EAF definitive treatment (i.e., fistula closure and abdominal wall reconstruction) should be postponed at least of 6 months and only after the patient and the wound healed completely [3].

Conclusions

Open abdomen in trauma and non-trauma patients is dramatically effective in facing the deranged

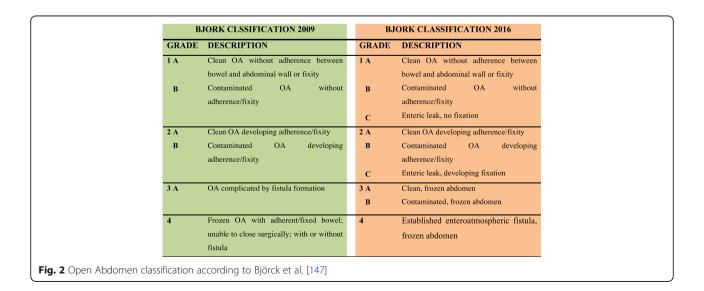

physiology of severe injuries or critical illness when no other perceived options exist. Its use remains very controversial and is a matter of great debate, as it is a non-anatomic situation with potential severe side effects and increased resource utilization. Moreover, the lack of definitive data demands carefully tailoring its use to each single patient, taking care to not overuse it. Abdominal closure attempt should be done as soon as the patient can physiologically tolerate it. All possible precautions should be implemented to minimize complications. Results improve proportionate to the clinicians' team's experience with the intricacies of open abdomen management.

Abbreviations

AAST: American Association for the Surgery of Trauma; ACS: Abdominal compartment syndrome; AP: Acute pancreatitis; CO: Cardiac output; DCM: Damage control management; DCR: Damage control resuscitation; DCS: Damage control surgery; EAF: Entero-atmospheric fistula; EN: Enteral nutrition; EVAR: Endovascular repair; GRADE: Grading of Recommendations Assessment, Development and Evaluation; IAH: Intra-abdominal hypertension; IAP: Intra-abdominal pressure; INR: International normalized ratio; MAP: Mean arterial pressure; MOF: Multiple organ failure; NPWT: Negative pressure wound therapy; OA: Open abdomen procedure; PTFE: Polytetrafluoruroethylene; rAAA: Ruptured abdominal aortic aneurysm; RCT: Randomized controlled trial; TAC: Temporal abdominal closure; TEG: Thromboelastography; TPN: Parenteral nutrition; WSACS: World Society Abdominal Compartment Syndrome; WSES: World Society of Emergency Surgery

Acknowledgements

Special thanks to Ms. Franca Boschini (Bibliographer, Medical Library, Papa Giovanni XXIII Hospital, Bergamo, Italy) for the precious bibliographical work.

Funding

None

Availability of data and materials

Not applicable

Authors' contributions

FCo, DR, LA, RI, EG, YK, EEM, RC, AWK, BMP, GM, MCe, FMA-Z, MSa, GV, GPF, AL, MTol, JG, TR, RM, MB, BS, VK, MM, VA, AP, ZD, MSu, SDS, IM, KS, WB, PFe, NP, PMo, RMM, FS, TMV, TS, OC, SC, JLK, ML, JAMH, HFL, MCh, CA, CB, TH, BDS, PMa, VR, NDA, KK, ZJB, PFu, MTom, RL, NN, DW, LH, KI, AH, YKC, CAO, SR, CAG, MDM, IW, ACM, KB, LN, and FCa contributed to the manuscript conception and draft, critically revised the manuscript, contributed with the important scientific knowledge, and gave final approval of the manuscript.

Ethics approval and consent to participate

Not applicable

Consent for publication

Not applicable

Competing interests

The authors declare that they have no competing interests.

Publisher's Note

Springer Nature remains neutral with regard to jurisdictional claims in published maps and institutional affiliations.

Author details

¹General Emergency and Trauma Surgery, Bufalini Hospital, Viale Giovanni Ghirotti, 286, 47521 Cesena, Italy. ²Department of Surgery, Foothills Medical Centre, Calgary, Canada. ³Virginia Commonwealth University, Richmond, VA, USA. ⁴ICU Department, Bufalini Hospital, Cesena, Italy. ⁵Division of General Surgery, Rambam Health Care Campus, Haifa, Israel. ⁶Trauma Surgery, Denver Health, Denver, CO, USA. ⁷Department of Surgery, UC San Diego Health System, San Diego, USA. ⁸Faculdade de Ciências Médicas (FCM)–Unicamp Campinas, Campinas, SP, Brazil. ⁹Department of Surgery, College of Medicine and Health Sciences, UAE University, Al-Ain, United Arab Emirates. ¹⁰Department of Surgery, Macerata Hospital, Macerata, Italy. ¹¹Department of Trauma, Emergency Surgery and Surgical Critical Care, Massachusetts General Hospital, Boston, MA, USA. ¹²Second Department of Surgery, Meilahti Hospital, Helsinki, Finland. ¹³Trauma and Acute Care Surgery and Surgical Critical Care Trauma, Department of Surgery, University of California, Davis, USA. ¹⁴General and Emergency Surgery, McGill University Health Centre, Montréal, QC, Canada. ¹⁵Department of Surgery, Harborview Medical Centre, Seattle, USA. ¹⁶General Surgery Department, Hadassah Medical Centre, Jerusalem, Israel. ¹⁷First Clinic of General Surgery, University Hospital/UMBAL/ St George Plovdiv, Plovdiv, Bulgaria. ¹⁸General Surgery, Mozir Hospital, Mozir City, Belarus. ¹⁹ICU and High Care Burn Unit, Ziekenhius Netwerk Antwerpen, Antwerpen, Belgium. ²⁰Department of Surgery, Trauma and Surgical Services, University of Pittsburgh School of Medicine, Pittsburgh, USA. ²¹Department of Surgery, Tbilisi State Medical University, Kipshidze Central University Hospital, Tbilisi, Georgia. ²²General Surgery Department, Letterkenny Hospital, Letterkenny, Ireland. ²³Addenbrooke's Hospital, Cambridge, UK. ²⁴Klinik für Unfall-, Hand- und Wiederherstellungschirurgie Universitätsklinikum Goethe-Universität Frankfurt, Frankfurt, Germany.²⁵Department of Clinical Medicine, University of Bergen, Bergen, Norway.²⁶Department of Gastrointestinal Surgery, Stavanger University Hospital, Stavanger, Norway. ²⁷Acute Care Surgery, The Queen's Medical Center, Honolulu, HI, USA. ²⁸General and Trauma Surgery Department, London Health Sciences Centre, Victoria Hospital, London, ON, Canada. ²⁹Département d'Anesthésie-Réanimation, CHU Bichat Claude-Bernard-HUPNVS, Assistance Publique-Hôpitaux de Paris, University Denis Diderot, Paris, France. ³⁰ICU Department, Sant'Orsola-Malpighi University Hospital, Bologna, Italy. ³¹ICU Department, Papa Giovanni XXIII Hospital, Bergamo, Italy. ³²Surgery Department, University of Maryland School of Medicine, Baltimore, MD, USA. ³³Emergency and Trauma Surgery Department, Niguarda Hospital, Milano, Italy. ³⁴General Surgery Department, Assuta Medical Centers, Tel Aviv, Israel. ³⁵General Surgery, "General Calixto García", Habana Medicine University, Havana, Cuba. ³⁶General Surgery, Medical Faculty "General Calixto Garcia", Habana Medicine University, Havana, Cuba. ³⁷Division of Trauma, Department of Surgery, Far-Eastern Memorial Hospital, New Taipei City, Taiwan, Republic of China. ³⁸Clin. Univ. de Chirurgie Digestive et de l'Urgence, CHUGA-CHU Grenoble Alpes UGA-Université Grenoble Alpes, Grenoble, France. ³⁹General and Emergency Surgery Department, Empoli Hospital, Empoli, Italy. ⁴⁰Department of Cardiothoracic and Vascular Surgery, Örebro University Hospital and Örebro University, Orebro, Sweden.⁴¹General Surgery, Perpignan Hospital, Perpignan, France.⁴²Pediatric Trauma Service, Massachusetts General Hospital, Boston, MA, USA. ⁴³General and Emergency Surgery, Sergei Kirov Military Academy, Saint Petersburg, Russia. 44Unit of Digestive Surgery, HPB Surgery and Liver Transplant, Henri Mondor Hospital, Créteil, France. ⁴⁵Department of Primary Care and Emergency Medicine, Kyoto University Graduate School of Medicine, Kyoto, Japan. ⁴⁶Department of Traumatology, John Hunter Hospital and University of Newcastle, Newcastle, NSW, Australia. ⁴⁷General Surgery Department, Westchester Medical Center, Westchester, NY, USA. ⁴⁸Department of Surgery, University of KwaZulu-Natal, Durban, South Africa. ⁴⁹Department of General Surgery, Royal Perth Hospital, The University of Western Australia & The University of Newcastle, Perth, Australia. ⁵⁰Trauma Unit, Helsinki University Hospital, Helsinki, Finland. ⁵¹Division of Trauma and Critical Care, LAC+USC Medical Center, University of Southern California, California, Los Angeles, USA. ⁵²General and Thoracic Surgery, Giessen Hospital, Giessen, Germany. ⁵³Acute Care Surgery and Traumatology, Taipei Medical University Hospital, Taipei City, Taiwan, Republic of China. ⁵⁴Trauma and Acute Care Surgery, Fundacion Valle del Lili, Cali, Colombia. ⁵⁵Trauma and Acute Care Service, St Michael's Hospital, Toronto, ON, Canada. ⁵⁶Hospital Universitário Terezinha de Jesus, Faculdade de Ciências Médicas e da Saúde de Juiz de Fora (SUPREMA), Juiz de Fora, Brazil. ⁵⁷Trauma, Acute Care Surgery, Medical College of Wisconsin/Froedtert Trauma Center, Milwaukee, WI, USA. ⁵⁸Department of Surgery, Sheri-Kashmir Institute of Medical Sciences, Srinagar, India. ⁵⁹Department of Surgery and Obs/Gyn, Faculty of Health Sciences, University of Buea, Buea, Cameroon. ⁶⁰Milpark Hospital Academic Trauma Center, University of the Witwatersrand, Johannesburg, South Africa. ⁶¹Acute Care Surgery, Department of Surgery, University of Michigan Health System, Ann Arbor, MI, USA. ⁶²Emergency and Trauma Surgery, Parma Maggiore Hospital, Parma, Italy.

Received: 4 January 2018 Accepted: 18 January 2018 Published online: 02 February 2018

References

- 1. Bailey J, Shapiro MJ. Abdominal compartment syndrome. Crit Care. 2000;4:23–9.
- Sartelli M, Abu-Zidan FM, Ansaloni L, Bala M, Beltrán MA, Biffl WL, et al. The role of the open abdomen procedure in managing severe abdominal sepsis: WSES position paper. World J Emerg Surg. 2015;10:35.
- Coccolini F, Montori G, Ceresoli M, Catena F, Moore EE, Ivatury R, et al. The role of open abdomen in non-trauma patient: WSES Consensus Paper. World J Emerg Surg. 2017;12:39.
- 4. Kirkpatrick AW, Roberts DJ, De Waele J, Jaeschke R, Malbrain MLNG, De Keulenaer B, et al. Intra-abdominal hypertension and the abdominal compartment syndrome: updated consensus definitions and clinical practice guidelines from the World Society of the Abdominal Compartment Syndrome. Intensive Care Med. 2013;39:1190–206.
- 5. Leppäniemi AK. Laparostomy: why and when? Crit Care. 2010;14:216.
- Coccolini F, Biffl W, Catena F, Ceresoli M, Chiara O, Cimbanassi S, et al. The open abdomen, indications, management and definitive closure. World J Emerg Surg. 2015;10:32.
- Sartelli M, Catena F, Ansaloni L, Coccolini F, Corbella D, Moore EE, et al. Complicated intra-abdominal infections worldwide: the definitive data of the CIAOW study. World J Emerg Surg. 2014;9:37.
- Oxford centre for evidence-based medicine levels of evidence (March 2009) - CEBM [Internet]. Available from: http://www.cebm.net/oxford-centreevidence-based-medicine-levels-evidence-march-2009/
- Dubose JJ, Scalea TM, Holcomb JB, Shrestha B, Okoye O, Inaba K, et al. Open abdominal management after damage-control laparotomy for trauma: a prospective observational American Association for the Surgery of Trauma multicenter study. J Trauma Acute Care Surg. 2013;74:113-20-2.
- Regner JL, Kobayashi L, Coimbra R. Surgical strategies for management of the open abdomen. World J Surg. 2012;36:497–510.
- Diaz JJ, Cullinane DC, Dutton WD, Jerome R, Bagdonas R, Bilaniuk JW, et al. The management of the open abdomen in trauma and emergency general surgery: part 1-damage control. J Trauma. 2010;68:1425–38.
- 12. Teixeira PGR, Salim A, Inaba K, Brown C, Browder T, Margulies D, et al. A prospective look at the current state of open abdomens. Am Surg. 2008;74:891–7.
- Chiara O, Cimbanassi S, Biffl W, Leppaniemi A, Henry S, Scalea TM, et al. International consensus conference on open abdomen in trauma. J Trauma Acute Care Surg. 2016;80:173–83.
- Girard E, Abba J, Boussat B, Trilling B, Mancini A, Bouzat P, Létoublon C, Chirica M, Arvieux C. Damage control surgery for non-traumatic abdominal emergencies. World J Surg. 2017 Sep 25. https://doi.org/10.1007/s00268-017-4262-6. [Epub ahead of print].
- Roberts DJ, Bobrovitz N, Zygun D a, Ball CG, Kirkpatrick a W, Faris PD, et al. Indications for use of damage control surgery and damage control interventions in civilian trauma patients: a scoping review. J Trauma Acute Care Surg. 2015;78:1187–96.
- Roberts DJ, Bobrovitz N, Zygun DA, Ball CG, Kirkpatrick AW, Faris PD, et al. Indications for use of damage control surgery in civilian trauma patients: a content analysis and expert appropriateness rating study. Ann Surg. 2016; 263:1018–27.
- Roberts DJ, Zygun DA, Faris PD, Ball CG, Kirkpatrick AW, Stelfox HT, et al. Opinions of practicing surgeons on the appropriateness of published indications for use of damage control surgery in trauma patients: an international cross-sectional survey. J Am Coll Surg. 2016;223:515–29.
- Holodinsky JK, Roberts DJ, Ball CG, Blaser AR, Starkopf J, Zygun DA, et al. Risk factors for intra-abdominal hypertension and abdominal compartment syndrome among adult intensive care unit patients: a systematic review and meta-analysis. Crit Care. 2013;17:R249.
- Moore LJ, Moore FA. Epidemiology of sepsis in surgical patients. Surg Clin North Am. 2012;92:1425–43.
- 20. Weber DG, Bendinelli C, Balogh ZJ. Damage control surgery for abdominal emergencies. Br J Surg. 2014;101:e109–18.
- Ordóñez CA, Sánchez Ál, Pineda JA, Badiel M, Mesa R, Cardona U, et al. Deferred primary anastomosis versus diversion in patients with severe secondary peritonitis managed with staged laparotomies. World J Surg. 2010;34:169–76.
- Plantefeve G, Hellmann R, Pajot O, Thirion M, Bleichner G, Mentec H. Abdominal compartment syndrome and intraabdominal sepsis: two of the same kind? Acta Clin Belg. 2007;62:162–7.

- Rubenstein C, Bietz G, Davenport DL, Winkler M, Endean ED. Abdominal compartment syndrome associated with endovascular and open repair of ruptured abdominal aortic aneurysms. J Vasc Surg. 2015;61:648–54.
- Reite A, Soreide K, Ellingsen CL, Kvaløy JT, Vetrhus M. Epidemiology of ruptured abdominal aortic aneurysms in a well-defined Norwegian population with trends in incidence, intervention rate, and mortality. J Vasc Surg. 2015;61:1168–74.
- Ersryd S, Djavani-Gidlund K, Wanhainen A, Björck M. Abdominal compartment syndrome after surgery for abdominal aortic aneurysm: a nationwide population based study. Eur J Vasc Endovasc Surg. 2016;52:158–65.
- Björck M. Management of the tense abdomen or difficult abdominal closure after operation for ruptured abdominal aortic aneurysms. Semin Vasc Surg. 2012;25:35–8.
- Bala M, Kashuk J, Moore EE, Kluger Y, Biffl W, Gomes CA, et al. Acute mesenteric ischemia: guidelines of the World Society of Emergency Surgery. World J Emerg Surg. 2017;12:38.
- Acosta S, Wanhainen A, Bjorck M. Temporary abdominal closure after abdominal aortic aneurysm repair: a systematic review of contemporary observational studies. Eur J Vasc Endovasc Surg. 2016;51:371–8.
- Kougias P, Lau D, El Sayed HF, Zhou W, Huynh TT, Lin PH. Determinants of mortality and treatment outcome following surgical interventions for acute mesenteric ischemia. J Vasc Surg Off Publ Soc Vasc Surg [and] Int Soc Cardiovasc Surgery, North Am Chapter. 2007;46: 467–74.
- Tilsed JVT, Casamassima A, Kurihara H, Mariani D, Martinez I, Pereira J, et al. ESTES guidelines: acute mesenteric ischaemia. Eur J Trauma Emerg Surg. 2016;42:253–70.
- Bruns BR, Ahmad SA, O'Meara L, Tesoriero R, Lauerman M, Klyushnenkova E, et al. Nontrauma open abdomens: a prospective observational study. J Trauma Acute Care Surg. 2016;80:631–6.
- Schermerhorn ML, Giles KA, Hamdan AD, Wyers MC, Pomposelli FB. Mesenteric revascularization: management and outcomes in the United States, 1988-2006. J Vasc Surg. NIH Public Access. 2009;50:341–348.e1.
- Banks PA, Bollen TL, Dervenis C, Gooszen HG, Johnson CD, Sarr MG, et al. Classification of acute pancreatitis—2012: revision of the Atlanta classification and definitions by international consensus. Gut. 2013;62:102–11.
- Halonen KI, Pettilä V, Leppäniemi AK, Kemppainen E a, Puolakkainen P a, Haapiainen RK. Multiple organ dysfunction associated with severe acute pancreatitis. Crit Care Med. 2002;30:1274–9.
- Buter A, Imrie CW, Carter CR, Evans S, McKay CJ. Dynamic nature of early organ dysfunction determines outcome in acute pancreatitis. Br J Surg. 2002;89:298–302.
- Mofidi R, Duff MD, Wigmore SJ, Madhavan KK, Garden OJ, Parks RW. Association between early systemic inflammatory response, severity of multiorgan dysfunction and death in acute pancreatitis. Br J Surg. 2006;93:738–44.
- Petrov MS, Shanbhag S, Chakraborty M, Phillips ARJ, Windsor JA. Organ failure and infection of pancreatic necrosis as determinants of mortality in patients with acute pancreatitis. Gastroenterology. 2010;139:813–20.
- De Waele JJ, Leppäniemi AK. Intra-abdominal hypertension in acute pancreatitis. World J Surg. 2009;33:1128–33.
- Mentula P, Hienonen P, Kemppainen E, Puolakkainen P, Leppäniemi A. Surgical decompression for abdominal compartment syndrome in severe acute pancreatitis. Arch Surg. 2010;145:764–9.
- Besselink MG, Van Santvoort HC, Boermeester MA, Nieuweohuijs VB, Van Goor H, Dejong CHC, et al. Timing and impact of infections in acute pancreatitis. Br J Surg. 2009;96:267–73.
- van Santvoort HC, Besselink MG, Bakker OJ, Hofker HS, Boermeester M a, Dejong CH, et al. A step-up approach or open necrosectomy for necrotizing pancreatitis. N Engl J Med. 2010;362:1491–502.
- Balogh Z, Moore FA, Moore EE, Biffl WL. Secondary abdominal compartment syndrome: a potential threat for all trauma clinicians. Injury. 2007;38:272–9.
- Biffl WL, Moore EE, Burch JM, Offner PJ, Franciose RJ, Johnson JL. Secondary abdominal compartment syndrome is a highly lethal event. Am J Surg. 2001;182:645–8.
- 44. Holcomb JB, Tilley BC, Baraniuk S, Fox EE, Wade CE, Podbielski JM, et al. Transfusion of plasma, platelets, and red blood cells in a 1:1:1 vs a 1:1:2 ration and mortality in patients with severe trauma. JAMA. 2015;313:471–82.
- Sugrue M, Bauman A, Jones F, Bishop G, Flabouris A, Parr M, et al. Clinical examination is an inaccurate predictor of intraabdominal pressure. World J Surg. 2002;26:1428–31.

- Coccolini F, Montori G, Ceresoli M, Catena F, Ivatury R, Sugrue M, et al. IROA: International Register of Open Abdomen, preliminary results. World J Emerg Surg. 2017;12:10.
- Rotondo MF, Zonies DH. The damage control sequence and underlying logic. Surg Clin North Am. 1997;77:761–77.
- Sagraves SG, Toschlog EA, Rotondo MF. Damage control surgery—the intensivist's role. J Intensive Care Med. 2006;21:5–16.
- Chabot E, Nirula R. Open abdomen critical care management principles: resuscitation, fluid balance, nutrition, and ventilator management. Trauma Surg Acute Care Open. BMJ Specialist Journals. 2017;2:e000063.
- Rohrer MJ, Natale AM. Effect of hypothermia on the coagulation cascade. Crit Care Med. 1992;20:1402–5.
- 51. Davenport R, Khan S. Management of major trauma haemorrhage: treatment priorities and controversies. Br J Haematol. 2011;155:537–48.
- Abramson D, Scalea TM, Hitchcock R, Trooskin SZ, Henry SM, Greenspan J. Lactate clearance and survival following injury. J Trauma. 1993;35:584-8-9.
- 53. Davenport R. Pathogenesis of acute traumatic coagulopathy. Transfusion. 2013;53:23S–7S.
- 54. Jurkovich GJ, Greiser WB, Luterman A, Curreri PW. Hypothermia in trauma victims: an ominous predictor of survival. J Trauma. 1987;27:1019–24.
- Harvin JA, Mims MM, Duchesne JC, Cox CS, Wade CE, Holcomb JB, et al. Chasing 100%: the use of hypertonic saline to improve early, primary fascial closure after damage control laparotomy. J Trauma Acute Care Surg. 2013;74:426-30-2.
- van Rooijen SJ, Huisman D, Stuijvenberg M, Stens J, Roumen RMH, Daams F, et al. Intraoperative modifiable risk factors of colorectal anastomotic leakage: why surgeons and anesthesiologists should act together. Int J Surg. 2016;36:183–200.
- Fischer PE, Nunn AM, Wormer BA, Christmas AB, Gibeault LA, Green JM, et al. Vasopressor use after initial damage control laparotomy increases risk for anastomotic disruption in the management of destructive colon injuries. Am J Surg. 2013;206:900–3.
- Cheatham ML, Safcsak K, Block EF, Nelson LD. Preload assessment in patients with an open abdomen. J Trauma. 1999;46:16–22.
- Ghneim MH, Regner JL, Jupiter DC, Kang F, Bonner GL, Bready MS, et al. Goal directed fluid resuscitation decreases time for lactate clearance and facilitates early fascial closure in damage control surgery. Am J Surg. 2013;206:995-9-1000.
- Finfer S, Bellomo R, Boyce N, French J, Myburgh J, Norton R, et al. A comparison of albumin and saline for fluid resuscitation in the intensive care unit. N Engl J Med. 2004;350:2247–56.
- Huang Q, Zhao R, Yue C, Wang W, Zhao Y, Ren J, et al. Fluid volume overload negatively influences delayed primary facial closure in open abdomen management. J Surg Res. 2014;187:122–7.
- 62. Patel NY, Cogbill TH, Kallies KJ, Mathiason MA. Temporary abdominal closure: long-term outcomes. J Trauma. 2011;70:769–74.
- Coccolini F, Catena F, Montori G, Ceresoli M, Manfredi R, Nita GE, et al. IROA: the International Register of Open Abdomen.: an international effort to better understand the open abdomen: call for participants. World J Emerg Surg. 2015;10:37.
- Smith JW, Matheson PJ, Franklin GA, Harbrecht BG, Richardson JD, Garrison RN. Randomized controlled trial evaluating the efficacy of peritoneal resuscitation in the management of trauma patients undergoing damage control surgery. J Am Coll Surg. 2017;224:396–404.
- Sartelli M, Chichom-Mefire A, Labricciosa FM, Hardcastle T, Abu-Zidan FM, Adesunkanmi AK, et al. The management of intra-abdominal infections from a global perspective: 2017 WSES guidelines for management of intraabdominal infections. World J Emerg Surg. 2017;12:29.
- Atema JJ, Gans SL, Boermeester MA. Systematic review and meta-analysis of the open abdomen and temporary abdominal closure techniques in nontrauma patients. World J Surg. 2015;39:912–25.
- Karmali S, Evans D, Laupland KB, Findlay C, Ball CG, Bergeron E, et al. To close or not to close, that is one of the questions? Perceptions of Trauma Association of Canada surgical members on the management of the open abdomen. J Trauma. 2006;60:287–93.
- Kirkpatrick AW, Laupland KB, Karmali S, Bergeron E, Stewart TC, Findlay C, et al. Spill your guts! Perceptions of Trauma Association of Canada member surgeons regarding the open abdomen and the abdominal compartment syndrome. J Trauma. 2006;60:279–86.
- Pommerening MJ, Dubose JJ, Zielinski MD, Phelan HA, Scalea TM, Inaba K, et al. Time to first take-back operation predicts successful primary fascial closure in patients undergoing damage control laparotomy. Surg (United States). 2014;156:431–8.

- Singer M, Deutschman CS, Seymour CW, Shankar-Hari M, Annane D, Bauer M, et al. The third international consensus definitions for sepsis and septic shock (sepsis-3). JAMA. 2016;315:801–10.
- Emr B, Sadowsky D, Azhar N, Gatto LA, An G, Nieman GF, et al. Removal of inflammatory ascites is associated with dynamic modification of local and systemic inflammation along with prevention of acute lung injury: in vivo and in silico studies. Shock. 2014;41:317–23.
- Kubiak BD, Albert SP, Gatto L a, Snyder KP, Maier KG, Vieau CJ, et al. Peritoneal negative pressure therapy prevents multiple organ injury in a chronic porcine sepsis and ischemia/reperfusion model. Shock. 2010;34:525–34.
- Cheatham ML, Demetriades D, Fabian TC, Kaplan MJ, Miles WS, Schreiber MA, et al. Prospective study examining clinical outcomes associated with a negative pressure wound therapy system and Barker's vacuum packing technique. World J Surg. 2013;37:2018–30.
- Kirkpatrick AW, Roberts DJ, Faris PD, Ball CG, Kubes P, Tiruta C, et al. Active negative pressure peritoneal therapy after abbreviated laparotomy: the intraperitoneal vacuum randomized controlled trial. Ann Surg. 2015;262:38–46.
- Wang J, Kubes P. A reservoir of mature cavity macrophages that can rapidly invade visceral organs to affect tissue repair. Cell. 2016;165:668–78.
- Giner M, Laviano A, Meguid MM, Gleason JR. In 1995 a correlation between malnutrition and poor outcome in critically ill patients still exists. Nutrition. 1996;12:23–9.
- 77. Cheatham ML, Safcsak K, Brzezinski SJ, Lube MW. Nitrogen balance, protein loss, and the open abdomen. Crit Care Med. 2007;35:127–31.
- Majercik S, Kinikini M, White T. Enteroatmospheric fistula: from soup to nuts. Nutr Clin Pract. 2012;27:507–12.
- Collier B, Guillamondegui O, Cotton B, Donahue R, Conrad A, Groh K, et al. Feeding the open abdomen. JPEN J Parenter Enteral Nutr. 2007;31:410–5.
- Cothren CC, Moore EE, Ciesla DJ, Johnson JL, Moore JB, Haenel JB, et al. Postinjury abdominal compartment syndrome does not preclude early enteral feeding after definitive closure. Am J Surg. 2004;188:653–8.
- Dissanaike S, Pham T, Shalhub S, Warner K, Hennessy L, Moore EE, et al. Effect of immediate enteral feeding on trauma patients with an open abdomen: protection from nosocomial infections. J Am Coll Surg. 2008; 207:690–7.
- 82. Marik PE, Zaloga GP. Meta-analysis of parenteral nutrition versus enteral nutrition in patients with acute pancreatitis. BMJ. 2004;328:1407–10.
- McClave SA, Heyland DK. The physiologic response and associated clinical benefits from provision of early enteral nutrition. Nutr Clin Pract. 2009;24:305–15.
- Open Abdomen Advisory Panel, Campbell A, Chang M, Fabian T, Franz M, Kaplan M, et al. Management of the open abdomen: from initial operation to definitive closure. Am Surg. 2009;75:S1–22.
- 85. Hodgson CL, Berney S, Harrold M, Saxena M. Clinical review: early patient mobilization in the ICU. Crit Care. 2013;17:207.
- Truong A, Fan E, Brower R, Needham D. Bench-to-bedside review: mobilizing patients in the intensive care unit—from pathophysiology to clinical trials. Crit Care. 2009;13:216.
- Pavy-Le Traon A, Heer M, Narici MV, Rittweger J, Vernikos J. From space to Earth: advances in human physiology from 20 years of bed rest studies (1986-2006). Eur J Appl Physiol. 2007;101:143–94.
- Herridge MS. Building consensus on ICU-acquired weakness. Intensive Care Med. 2009;35:1–3.
- Cuthbertson BH, Roughton S, Jenkinson D, Maclennan G, Vale L. Quality of life in the five years after intensive care: a cohort study. Crit Care. 2010;14:R6.
- Burtin C, Clerckx B, Robbeets C, Ferdinande P, Langer D, Troosters T, et al. Early exercise in critically ill patients enhances short-term functional recovery. Crit Care Med. 2009;37:2499–505.
- 91. Demetriades D, Salim A. Management of the open abdomen. Surg Clin North Am. 2014;94:131–53.
- Choi JJ, Palaniappa NC, Dallas KB, Rudich TB, Colon MJ, Divino CM. Use of mesh during ventral hernia repair in clean-contaminated and contaminated cases: outcomes of 33,832 cases. Ann Surg. 2012;255:176–80.
- Godat L, Kobayashi L, Costantini T, Coimbra R. Abdominal damage control surgery and reconstruction: world society of emergency surgery position paper. World J Emerg Surg. 2013;8:53.
- 94. Paul JS, Ridolfi TJ. A case study in intra-abdominal sepsis. Surg Clin North Am. 2012;92:1661–77.
- Tolonen M, Mentula P, Sallinen V, Rasilainen S, Bäcklund M, Leppäniemi A. Open abdomen with vacuum-assisted wound closure and mesh-mediated fascial traction in patients with complicated diffuse secondary peritonitis. J Trauma Acute Care Surg. 2017;82:1100–5.

- Lambertz A, Mihatsch C, Röth A, Kalverkamp S, Eickhoff R, Neumann UP, et al. Fascial closure after open abdomen: initial indication and early revisions are decisive factors—a retrospective cohort study. Int J Surg. 2015;13:12–6.
- 97. Rasilainen SK, Juhani MP, Kalevi LA. Microbial colonization of open abdomen in critically ill surgical patients. World J Emerg Surg. 2015;10:25.
- 98. Leber GE, Garb JL, Alexander a I, Reed WP. Long-term complications associated with prosthetic repair of incisional hernias. Arch Surg. 1998;133:378–82.
- 99. Mathes SJ, Steinwald PM, Foster RD, Hoffman WY, Anthony JP. Complex abdominal wall reconstruction: a comparison of flap and mesh closure. Ann Surg. 2000;232:586–96.
- Ramirez OM, Ruas E, Dellon AL. "Components separation" method for closure of abdominal-wall defects: an anatomic and clinical study. Plast Reconstr Surg. 1990;86:519–26.
- Rasilainen SK, Mentula PJ, Leppäniemi AK. Components separation technique is feasible for assisting delayed primary fascial closure of open abdomen. Scand J Surg. 2016;105:17–21.
- 102. de Vries Reilingh TS, van Goor H, Charbon JA, Rosman C, Hesselink EJ, van der Wilt GJ, et al. Repair of giant midline abdominal wall hernias: "components separation technique" versus prosthetic repair : interim analysis of a randomized controlled trial. World J Surg. Springer. 2007;31:756–63.
- Yegiyants S, Tam M, Lee DJ, Abbas MA. Outcome of components separation for contaminated complex abdominal wall defects. Hernia. 2012;16:41–5.
- Sharrock AE, Barker T, Yuen HM, Rickard R, Tai N. Management and closure of the open abdomen after damage control laparotomy for trauma. A systematic review and meta-analysis. Injury Elsevier Ltd. 2015;47:296–306.
- 105. Atema JJ, de Vries FEE, Boermeester MA. Systematic review and metaanalysis of the repair of potentially contaminated and contaminated abdominal wall defects. Am J Surg Elsevier Inc. 2016;212:982–95.
- Dinsmore RC, Calton WC, Harvey SB, Blaney MW. Prevention of adhesions to polypropylene mesh in a traumatized bowel model. J Am Coll Surg. 2000; 191:131–6.
- 107. van't Riet M, de Vos van Steenwijk PJ, Bonthuis F, Marquet RL, Steyerberg EW, Jeekel J, et al. Prevention of adhesion to prosthetic mesh: comparison of different barriers using an incisional hernia model. Ann Surg. 2003;237:123–8.
- Konstantinovic ML, Lagae P, Zheng F, Verbeken EK, De Ridder D, Deprest JA. Comparison of host response to polypropylene and non-cross-linked porcine small intestine serosal-derived collagen implants in a rat model. BJOG An Int J Obstet Gynaecol. 2005;112:1554–60.
- Fansler RF, Taheri P, Cullinane C, Sabates B, Flint LM. Polypropylene mesh closure of the complicated abdominal wound. Am J Surg. 1995;170:15–8.
- Voyles CR, Richardson JD, Bland KI, Tobin GR, Flint LM, Polk HC. Emergency abdominal wall reconstruction with polypropylene mesh: short-term benefits versus long-term complications. Ann Surg. 1981;194:219–23.
- 111. Brown GL, Richardson JD, Malangoni MA, Tobin GR, Ackerman D, Polk HC. Comparison of prosthetic materials for abdominal wall reconstruction in the presence of contamination and infection. Ann Surg. 1985;201:705–11.
- 112. Sartelli M, Coccolini F, van Ramshorst GH, Campanelli G, Mandalà V, Ansaloni L, et al. WSES guidelines for emergency repair of complicated abdominal wall hernias. World J Emerg Surg. 2013;8:50.
- Cornwell KG, Landsman A, James KS. Extracellular matrix biomaterials for soft tissue repair. Clin Podiatr Med Surg. 2009;26:507–23.
- 114. Badylak SF. Xenogeneic extracellular matrix as a scaffold for tissue reconstruction. Transpl Immunol. 2004;12:367–77.
- Winters JC. InteXen tissue processing and laboratory study. Int Urogynecol J Pelvic Floor Dysfunct. 2006;17:S34–8.
- 116. Petter-Puchner AH, Dietz UA. Biological implants in abdominal wall repair. Br J Surg. 2013;100:987–8.
- 117. Montori G, Coccolini F, Manfredi R, Ceresoli M, Campanati L, Magnone S, et al. One year experience of swine dermal non-crosslinked collagen prostheses for abdominal wall repairs in elective and emergency surgery. World J Emerg Surg. 2015;10:28–35.
- Primus FE, Harris HW. A critical review of biologic mesh use in ventral hernia repairs under contaminated conditions. Hernia. 2013;17:21–30.
- 119. Gurrado A, Franco IF, Lissidini G, Greco G, De Fazio M, Pasculli A, et al. Impact of pericardium bovine patch (Tutomesh®) on incisional hernia treatment in contaminated or potentially contaminated fields: retrospective comparative study. Hernia. 2015;19:259–66.
- 120. de Moya MA, Dunham M, Inaba K, Bahouth H, Alam HB, Sultan B, et al. Long-term outcome of acellular dermal matrix when used for large traumatic open abdomen. J Trauma Inj Infect Crit Care. 2008;65:349–53.

- Ginting N, Tremblay L, Kortbeek JB. Surgisis[®] in the management of the complex abdominal wall in trauma: a case series and review of the literature. Injury. 2010;41:970–3.
- Patton JH, Berry S, Kralovich KA. Use of human acellular dermal matrix in complex and contaminated abdominal wall reconstructions. Am J Surg. 2007;193:360–3.
- 123. Maurice SM, Skeete DA. Use of human acellular dermal matrix for abdominal wall reconstructions. Am J Surg. 2009;197:35–42.
- 124. Lin HJ, Spoerke N, Deveney C, Martindale R. Reconstruction of complex abdominal wall hernias using acellular human dermal matrix: a single institution experience. Am J Surg. 2009;197:599–603.
- Diaz JJ, Conquest AM, Ferzoco SJ, Vargo D, Miller P, Wu Y-C, et al. Multiinstitutional experience using human acellular dermal matrix for ventral hernia repair in a compromised surgical field. Arch Surg. 2009;144:209–15.
- 126. Lee El, Chike-Obi CJ, Gonzalez P, Garza R, Leong M, Subramanian A, et al. Abdominal wall repair using human acellular dermal matrix: a follow-up study. Am J Surg. 2009;198:650–7.
- 127. Pomahac B, Aflaki P. Use of a non-cross-linked porcine dermal scaffold in abdominal wall reconstruction. Am J Surg. Elsevier Inc. 2010;199:22–7.
- 128. Chand B, Indeck M, Needleman B, Finnegan M, Van Sickle KR, Ystgaard B, et al. A retrospective study evaluating the use of Permacol[™] surgical implant in incisional and ventral hernia repair. Int J Surg. Elsevier Ltd. 2014;12:296–303.
- Holihan JL, Nguyen DH, Nguyen MT, Mo J, Kao LS, Liang MK. Mesh location in open ventral hernia repair: a systematic review and network metaanalysis. World J Surg. 2016;40:89–99.
- 130. Eriksson A, Rosenberg J, Bisgaard T. Surgical treatment for giant incisional hernia: a qualitative systematic review. Hernia. 2014;18:31–8.
- 131. Caviggioli F, Klinger FM, Lisa A, Maione L, Forcellini D, Vinci V, et al. Matching biological mesh and negative pressure wound therapy in reconstructing an open abdomen defect. Case Rep Med. Hindawi Publishing Corporation. 2014;2014:235930.
- 132. Dietz UA, Wichelmann C, Wunder C, Kauczok J, Spor L, Strauß A, et al. Early repair of open abdomen with a tailored two-component mesh and conditioning vacuum packing: a safe alternative to the planned giant ventral hernia. Hernia. 2012;16:451–60.
- Rasilainen SK, Mentula PJ, Leppäniemi AK. Vacuum and mesh-mediated fascial traction for primary closure of the open abdomen in critically ill surgical patients. Br J Surg. 2012;99:1725–32.
- 134. Richter S, Dold S, Doberauer JP, Mai P, Schuld J. Negative pressure wound therapy for the treatment of the open abdomen and incidence of enteral fistulas: a retrospective bicentre analysis. Gastroenterol Res Pract. 2013;2013:6–11.
- 135. Bradley MJ, Dubose JJ, Scalea TM, Holcomb JB, Shrestha B, Okoye O, et al. Independent predictors of enteric fistula and abdominal sepsis after damage control laparotomy: results from the prospective AAST Open Abdomen registry. JAMA Surg. 2013;148:947–54.
- Martinez JL, Luque-De-Leon E, Mier J, Blanco-Benavides R, Robledo F. Systematic management of postoperative enterocutaneous fistulas: factors related to outcomes. World J Surg. 2008;32:436–43.
- 137. Tavusbay C, Genc H, Cin N, Kar H, Kamer E, Atahan K, et al. Use of a vacuum-assisted closure system for the management of enteroatmospheric fistulae. Surg Today. Springer Japan. 2015;45:1102–11.
- D'Hondt M, Devriendt D, Van Rooy F, Vansteenkiste F, D'Hoore A, Penninckx F, et al. Treatment of small-bowel fistulae in the open abdomen with topical negative-pressure therapy. Am J Surg. Elsevier Inc. 2011;202:e20–4.
- Marinis A, Gkiokas G, Argyra E, Fragulidis G, Polymeneas G, Voros D. "Enteroatmospheric fistulae"—gastrointestinal openings in the open abdomen: a review and recent proposal of a surgical technique. Scand J Surg. 2013;102:61–8.
- Teixeira PGR, Inaba K, Dubose J, Salim A, Brown C, Rhee P, et al. Enterocutaneous fistula complicating trauma laparotomy: a major resource burden. Am Surg. 2009;75:30–2.
- 141. Schecter WP, Ivatury RR, Rotondo MF, Hirshberg A. Open abdomen after trauma and abdominal sepsis: a strategy for management. J Am Coll Surg. 2006;203:390–6.
- 142. Carlson GL, Patrick H, Amin Al, McPherson G, MacLennan G, Afolabi E, et al. Management of the open abdomen. Ann Surg. 2013;257:1154–9.
- Schecter WP, Hirshberg A, Chang DS, Harris HW, Napolitano LM, Wexner SD, et al. Enteric fistulas: principles of management. J Am Coll Surg. Elsevier Inc. 2009;209:484–91.
- 144. Di Saverio S, Tarasconi A, Inaba K, Navsaria P, Coccolini F, Costa Navarro D, et al. Open abdomen with concomitant enteroatmospheric fistula: attempt

to rationalize the approach to a surgical nightmare and proposal of a clinical algorithm. J Am Coll Surg. 2015;220:e23–33.

- 145. Di Saverio S, Tarasconi A, Walczak DA, Cirocchi R, Mandrioli M, Birindelli A, et al. Classification, prevention and management of entero-atmospheric fistula: a state-of-the-art review. Langenbeck's Arch Surg. 2016;401:1–13.
- Polk TM, Schwab CW. Metabolic and nutritional support of the enterocutaneous fistula patient: a three-phase approach. World J Surg. 2012;36:524–33.
- Björck M, Kirkpatrick AW, Cheatham M, Kaplan M, Leppäniemi A, de Waele JJ. Amended classification of the open abdomen. Scand J Surg. 2016;105:5–10.
- 148. Moore FA, Feliciano DV, Andrassy RJ, McArdle AH, Booth FV, Morgenstein-Wagner TB, et al. Early enteral feeding, compared with parenteral, reduces postoperative septic complications. The results of a meta-analysis. Ann Surg. Lippincott, Williams, and Wilkins. 1992;216:172–83.
- Byrnes MC, Reicks P, Irwin E. Early enteral nutrition can be successfully implemented in trauma patients with an "open abdomen". Am J Surg. 2010; 199:359–63.
- Chung CK, Whitney R, Thompson CM, Pham TN, Maier RV, O'Keefe GE. Experience with an enteral-based nutritional support regimen in critically ill trauma patients. J Am Coll Surg. 2013;217:1108–17.
- Parent BA, Mandell SP, Maier RV, Minei J, Sperry J, Moore EE. Safety of minimizing preoperative starvation in critically ill and intubated trauma patients. J Trauma Acute Care Surg. 2016;80:957–63.
- 152. Reinisch A, Liese J, Woeste G, Bechstein W, Habbe N. A retrospective, observational study of enteral nutrition in patients with enteroatmospheric fistulas. Ostomy Wound Manage. 2016;62:36–47.
- 153. Yin J, Wang J, Yao D, Zhang S, Mao Q, Kong W, et al. Is it feasible to implement enteral nutrition in patients with enteroatmospheric fistulae? A single-center experience. Nutr Clin Pract. 2014;29:656–61.
- 154. Navsaria PH, Bunting M, Omoshoro-Jones J, Nicol AJ, Kahn D. Temporary closure of open abdominal wounds by the modified sandwich-vacuum pack technique. Br J Surg. 2003;90:718–22.
- 155. Al-Khoury G, Kaufman D, Hirshberg A. Improved control of exposed fistula in the open abdomen. J Am Coll Surg. 2008;206:397–8.
- Layton B, DuBose J, Nichols S, Connaughton J, Jones T, Pratt J. Pacifying the open abdomen with concomitant intestinal fistula: a novel approach. Am J Surg. Elsevier Inc. 2010;199:e48–50.
- 157. Rekstad LC, Wasmuth HH, Ystgaard B, Stornes T, Seternes A. Topical negative-pressure therapy for small bowel leakage in a frozen abdomen: a technical report. J Trauma Acute Care Surg. 2013;75:487–91.

Submit your next manuscript to BioMed Central and we will help you at every step:

- We accept pre-submission inquiries
- Our selector tool helps you to find the most relevant journal
- We provide round the clock customer support
- Convenient online submission
- Thorough peer review
- Inclusion in PubMed and all major indexing services
- Maximum visibility for your research

Submit your manuscript at www.biomedcentral.com/submit

