



**DIGITAL ACCESS TO  
SCHOLARSHIP AT HARVARD**  
DASH.HARVARD.EDU



**HARVARD LIBRARY**  
Office for Scholarly Communication

# Role of Dual Energy Computed Tomography Imaging in the Diagnosis of Gout

**The Harvard community has made this article openly available. [Please share](#) how this access benefits you. Your story matters**

Citation	Jayakumar, Divya, Shiv T Sehra, Suneesh Anand, Gary W. Stallings, and Abhijeet Danve. 2017. "Role of Dual Energy Computed Tomography Imaging in the Diagnosis of Gout." Cureus 9 (1): e985. doi:10.7759/cureus.985. <a href="http://dx.doi.org/10.7759/cureus.985">http://dx.doi.org/10.7759/cureus.985</a> .
Published Version	<a href="https://doi.org/10.7759/cureus.985">doi:10.7759/cureus.985</a>
Citable link	<a href="http://nrs.harvard.edu/urn-3:HUL.InstRepos:31731809">http://nrs.harvard.edu/urn-3:HUL.InstRepos:31731809</a>
Terms of Use	This article was downloaded from Harvard University's DASH repository, and is made available under the terms and conditions applicable to Other Posted Material, as set forth at <a href="http://nrs.harvard.edu/urn-3:HUL.InstRepos:dash.current.terms-of-use#LAA">http://nrs.harvard.edu/urn-3:HUL.InstRepos:dash.current.terms-of-use#LAA</a>

# Role of Dual Energy Computed Tomography Imaging in the Diagnosis of Gout

Divya Jayakumar<sup>1</sup>, Shiv T. Sehra<sup>2</sup>, Suneesh Anand<sup>3</sup>, Gary W. Stallings<sup>4</sup>, Abhijeet Danve<sup>5</sup>

1. Westchester Medical Center, New York Medical College 2. Mount Auburn Hospital, Harvard Medical School 3. Covenant Medical Center, Central Michigan University 4. New York Medical College 5. Yale New Haven Hospital, Yale University School of Medicine

✉ **Corresponding author:** Divya Jayakumar, divyaj87@gmail.com

Disclosures can be found in Additional Information at the end of the article

---

## Abstract

Gout is a well-known inflammatory arthritis and affects four percent of the United States population. It results from the deposition of uric acid crystals in joints, tendons, bursae, and other surrounding tissues. Prevalence of gout has increased in the recent decade. Gout is usually seen in conjunction with other chronic comorbid conditions like cardiac disease, metabolic syndrome, and renal disease. The diagnosis of this inflammatory arthritis is confirmed by visualization of monosodium urate (MSU) crystals in the synovial fluid. Though synovial fluid aspiration is the standard of care, it is often deferred because of inaccessibility of small joints, patient assessment during intercritical period, or procedural inexperience in a primary care office. Dual energy computed tomography (DECT) is a relatively new imaging modality which shows great promise in the diagnosis of gout. It is a good noninvasive alternative to synovial fluid aspiration. DECT is increasingly useful in diagnosing cases of gout where synovial fluid fails to demonstrate monosodium urate crystals. In this article, we will review the mechanism, types, advantages, and disadvantages of DECT.

---

**Categories:** Internal Medicine, Radiology, Rheumatology

**Keywords:** gout, monosodium urate crystals, dual energy ct, dect

## Introduction And Background

Gout is a crystal-induced inflammatory arthritis, which is one of the oldest and commonest rheumatic diseases [1-2]. The prevalence of gout is steadily increasing and it currently affects approximately 8.3 million individuals (3.9%) in the United States [2]. Deposition of monosodium urate (MSU) crystals in the joint spaces and tissues is the hallmark of gout. Gout is characterized clinically by acute onset of inflammatory mono-/ oligoarthritis and is often difficult to distinguish from other inflammatory arthritides without confirmation by synovial fluid analysis. Synovial fluid aspiration and visualization of MSU crystals has long been recognized as the gold standard for gout diagnosis. There are limited options to confirm the suspicion of gout when patients present during the intercritical phase. Asymptomatic hyperuricemia is common and only a few percent of those patients progress to develop gout. Recent advances in technology have led us to the use of energy rays to specifically detect MSU crystals in tendons, joints, bursae, and soft tissues. Dual energy computed tomography (DECT) is an upcoming imaging modality in rheumatology and shows great promise in diagnosing challenging cases of gout [3-5]. In this review, we will discuss the mechanism, types, advantages, and disadvantages of DECT.

## Review

### How to cite this article

Jayakumar D, Sehra S T, Anand S, et al. (January 20, 2017) Role of Dual Energy Computed Tomography Imaging in the Diagnosis of Gout. Cureus 9(1): e985. DOI 10.7759/cureus.985

Received 11/09/2016

Review began 11/29/2016

Review ended 01/18/2017

Published 01/20/2017

© Copyright 2017

Jayakumar et al. This is an open access article distributed under the terms of the Creative Commons Attribution License CC-BY 3.0., which permits unrestricted use, distribution, and reproduction in any medium, provided the original author and source are credited.

DECT is a modified computed tomography (CT) scan that utilizes two X-rays instead of one, as seen in a standard CT scan. It uses a regular X-ray and a lower energy X-ray at 140 kV and 80 kV to produce images of different types of tissues [6-7]. The difference in photoelectric absorption between calcium and urate allows measurable attenuation differences between urate and bone [8]. An image is thus created by distinctively separating and color coding calcium from monosodium urate. A DECT scan is considered positive by the presence of color-coded monosodium urate at joints and periarticular spaces [9]. In Figure 1, the MSU crystals are demonstrated in green while the calcium is demonstrated in purple. The color enhanced positivity reflects dense packaging of MSU crystals by extracellular neutrophil traps (NETs) [10]. DECT protocol is usually limited to the affected joint area. Comprehensive scanning for research purposes can include bilateral hands and wrists, elbows, knees, feet, and ankles [11-12]. This helps detect MSU deposits in multiple articular and periarticular sites by a single scan [13]. A DECT scan of joints like the spine and shoulders are rarely clinically indicated and therefore are not studied extensively.



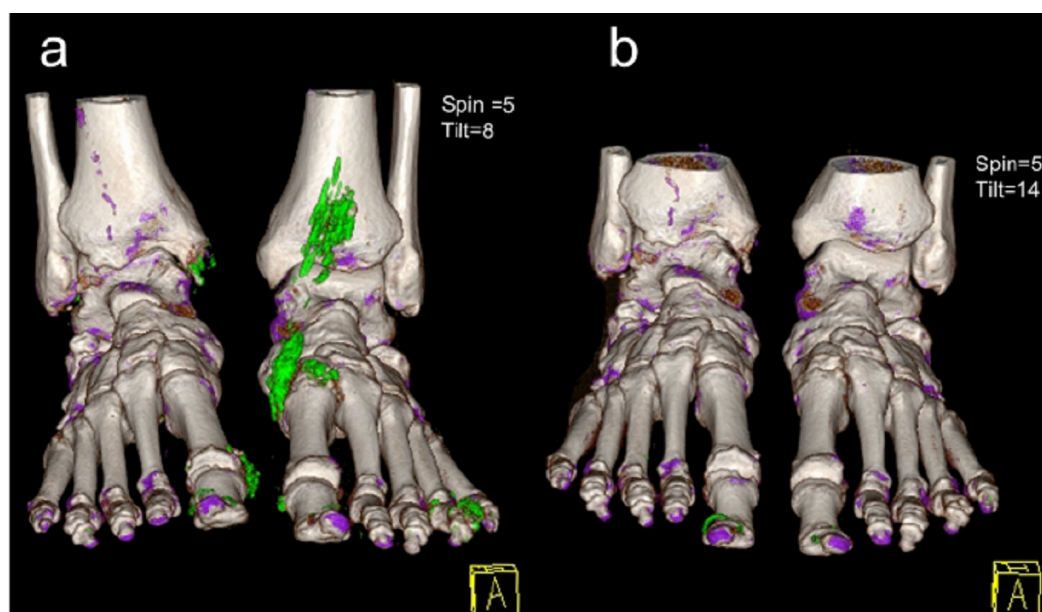

**FIGURE 1: 3D DECT reconstruction images**

Image showing a patient with tophaceous gout previous to (a) and 16 months after treatment with febuxostat (b). Image 1b shows complete resolution of the tophi (areas of green pixels around the nails represent typical artifacts); Purple: calcium; Green: MSU deposits; A: anterior (Reproduced with permission from journal-Gout and Hyperuricemia).

DECT is an innovative imaging technique with a reported sensitivity of 84%–90% and specificity of 83%–93% [14-15]. It has recently made its way to the 2015 American College of Rheumatology (ACR)/European League against Rheumatism (EULAR) diagnostic criteria for gout. The target population fulfilling the diagnostic criteria are those patients demonstrating at least one episode of swelling, pain or tenderness in a bursa or joint space [9]. The detection of MSU crystals in the symptomatic joints on DECT scan is sufficient for the diagnosis of gout [9]. This is based on the Study for Updated Gout Classification Criteria (SUGAR) and includes clinical, laboratory, and imaging characteristics of gout. The new ACR/EULAR classification criteria showed a sensitivity of 92% and specificity of 89% [9, 16]. A study by Petsch, et al. observed that a considerable number of seronegative rheumatoid arthritis (RA) patients with hyperuricemia had periarticular MSU crystal deposits in DECT scan. This finding suggested that some patients fulfilling ACR/EULAR criteria for RA may be suffering from polyarticular gout

rather than RA [13].

DECT has several advantages, it helps avoid an invasive procedure like synovial fluid aspiration, which carries the risk of bleeding, infection, and has low yield in small joints [17]. As demonstrated in Figure 2, gout in small joints like the metatarsophalangeal joints is easily revealed by DECT. Though synovial fluid aspiration is considered the gold standard, it is often deferred in the primary care or emergency care setting where a majority of patients are managed [18]. An accurate diagnosis will reduce inappropriate treatment and institute early interventions to prevent long term complications like joint destruction, and renal and cardiac manifestations.



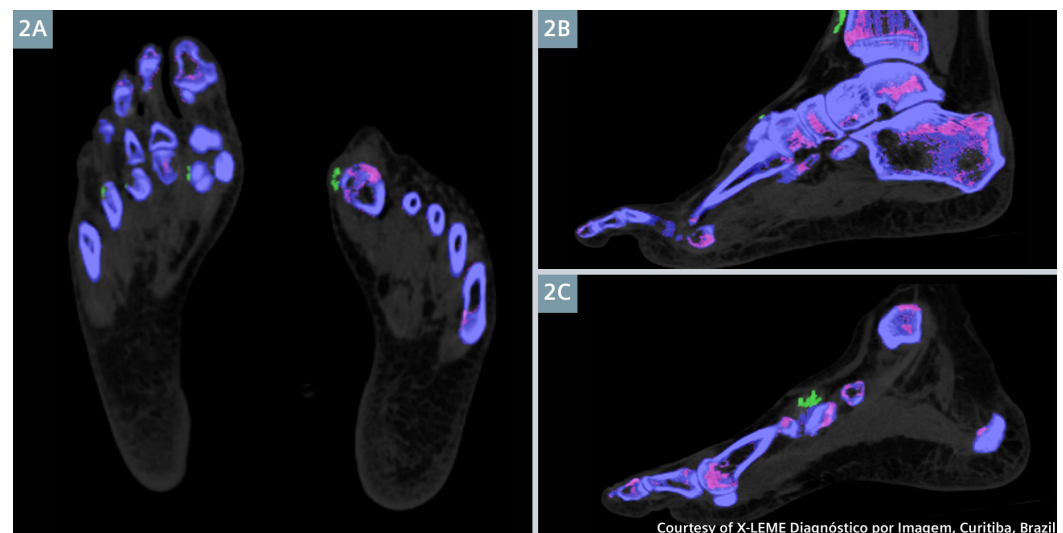

### FIGURE 2: DECT multiplanar reformation (MPR)

Images revealing multiple MSU tophi formations (in green) in the first left metatarsophalangeal joint (2a), in front of the right tibia (2b) and around the right medial cuneiform (2c). Smaller lesions were also seen in the right 1st and 4th metatarsophalangeal joints (2a). (Reproduced with permission from SOMATOM Sessions and X-LEME Diagnóstico por Imagem, Curitiba, Brazil).

Another useful characteristic of DECT is the quantification of tophi burden in a joint, which is a terminal manifestation of this disease. This will help monitor the efficacy of urate lowering therapy in addition to diagnosis. As seen in Figure 1, 3D demonstration of DECT illustrates complete resolution of tophi after adequate treatment with febuxostat [4, 15]. This allows quantitative monitoring of tophi and appropriate response to treatment. DECT is also particularly useful to diagnose gout in patients where synovial fluid does not demonstrate any MSU crystals [14]. In a study at Mayo clinic, 30% of patients who had gout diagnosed by DECT, did not have MSU crystals in synovial fluid analysis [14]. This is likely due to MSU crystals clustering around tendons and ligaments instead of the articular space.

Other imaging techniques available for gout are radiography, ultrasonography (USG), conventional CT, and magnetic resonance imaging (MRI). Erosive changes in radiography manifests late in disease, and conventional CT cannot distinguish MSU deposits. On the other hand, USG is an inexpensive and well-accepted diagnostic tool. The double contour sign in USG is characteristic, but there is lack of standardized methodology and sometimes exhaustive scanning is required [19]. These imaging tools therefore lack specificities for implementation on a larger scale [3, 12, 20].

At present, there are five different types of DECT scanners available: Dual source DECT, twin-beam single-source CT with gold filter, rapid kilovoltage-switching source with gemstone scintillator detector, dual-layer multidetector DECT, and dual-scan single source [8].

The amount of radiation involved in DECT ranges between 2 to 3 mSv, though it is dependent on the technology used [12, 21]. This low dose of radiation offers a satisfactory replacement of standard CT scans. Strategies that lead to dose reduction include tube current modulation, iterative reconstruction techniques, and new detector application-specific integrated circuits (ASICs) which integrate photodiode and analog digital converters [21]. DECT also limits radiation to extremities which are not typically radiosensitive regions. This may reduce radiation-related cancer risk, though there is paucity of literature in this area.

Though DECT shows great potential, it is not without limitations. It is user dependent and imaging results should be interpreted with caution by a professional who is well-trained to recognize artifacts. Locations notorious for artefacts were nose, skin, calluses, nail bed, flexor and peroneal tendons, and around arthroplasties [5, 21]. The most common of these is of the nail and nail bed, mainly in the feet, observed in 88% of patients. Figure 1b exhibits the commonly seen nail artifact, which is seen in green pixels [11]. Other artifacts encountered were submillimeter ones caused by noise and beam hardening, seen as an isolated linear pattern. Though common, artifacts are well recognized and easy to rectify for DECT-trained radiologists. False positives can be reduced with measures like physical patient adjustments, increasing gantry speeds for decreasing motion artifacts or adjustment of individual settings during interpretation [11].

False positive results are also observed in patients with high grade osteoarthritis. This may be theorized as either a representation of joint damage causing matrix exposure and MSU crystallization or an imaging artifact [14]. Though DECT scan has good accuracy in diagnosing gout in patients with established disease, it appears to have low sensitivity in the first episode of gout in patients with no prior history. This is detailed in a study by Bongartz, et al., where 20% of patients with no prior history of gout failed to demonstrate MSU crystals on DECT imaging. This was attributed to the increasingly small size of deposits in early disease [14]. In a more recent review presented by the US department of Health and Human Services, sensitivity of DECT in patients with initial gout episode was 85% or more, though strength of evidence was low.

## Conclusions

The increase in prevalence of gout in the past two decades may be attributed to lifestyle causing obesity, hyperlipidemia, hypertension, diabetes, and renal disease. This causes a burden on the ambulatory services and was estimated to be 2 million visits for acute attacks annually. Various inflammatory arthritides such as pseudogout, rheumatoid arthritis, psoriatic arthritis, septic arthritis can mimic gout. DECT offers great potential as a screening and diagnostic tool to detect MSU crystals accurately and should be implemented on a larger scale. DECT is a promising tool to diagnose gout reliably and also measure the total uric acid burden in the body.

## Additional Information

### Disclosures

**Conflicts of interest:** The authors have declared that no conflicts of interest exist.

### Acknowledgements



We thank Dr. Xiaoyan Chen, clinical editor of the SOMATOM Sessions, Dr. Heraldo O. Mello Neto, from X-LEME Diagnóstico por Imagem, Curitiba, Brazil, and Shun-Jen Chang, Associate Editor of Gout and Hyperuricemia for providing us with images.

## References

1. Nuki G, Simkin PA: A concise history of gout and hyperuricemia and their treatment . *Arthritis Res Ther.* 2006, 8:1. [10.1186/ar1906](#)
2. Zhu Y, Pandya BJ, Choi HK: Prevalence of gout and hyperuricemia in the US general population: the National Health and Nutrition Examination Survey 2007-2008. *Arthritis.* 2011, 63:3136–3141. [10.1002/art.30520](#)
3. McQueen FM, Doyle A, Dalbeth N: Imaging in gout--what can we learn from MRI . *Arthritis Res Ther.* 2011, 13:246. [10.1186/ar3489](#)
4. Nicolaou S, Liang T, Murphy DT, Korzan JR, Ouellette H, Munk P: Dual-energy CT: a promising new technique for assessment of the musculoskeletal system. *Am J Roentgenol.* 2012, 199:78–86. [10.2214/ajr.12.9117](#)
5. Glazebrook KN, Guimaraes LS, Murthy NS, Black DF, Bongartz T, Manek NJ, Leng S, Fletcher JG, McCollough CH: Identification of intraarticular and periarticular uric acid crystals with dual-energy CT: initial evaluation. *Radiology.* 2011, 261:516–524. [10.1148/radiol.11102485](#)
6. Fritz J, Henes JC, Fuld MK, Fishman EK, Horger MS: Dual-energy computed tomography of the knee, ankle, and foot: noninvasive diagnosis of gout and quantification of monosodium urate in tendons and ligaments. *Semin Musculoskelet Radiol.* 2016, 20:130–136. [10.1055/s-0036-1579709](#)
7. Hu HJ, Liao MY, Xu LY: Clinical utility of dual-energy CT for gout diagnosis . *Clin Imaging.* 2015, 39:880–885. [10.1016/j.clinimag.2014.12.015](#)
8. Coupal TM, Mallinson PI, Gershony SL, McLaughlin PD, Munk PL, Nicolaou S, Ouellette HA: Getting the most from your dual-energy scanner: recognizing, reducing, and eliminating artifacts. *Am J Roentgenol.* 2016, 206:119–128. [10.2214/ajr.14.13901](#)
9. Neogi T, Jansen TL, Dalbeth N, Fransen J, Schumacher HR, Berendsen D, Brown M, Choi H, Edwards NL, Janssens HJ, Liote F, Naden RP, Nuki G, Ogdie A, Perez-Ruiz F, Saag K, Singh JA, Sundy JS, Tausche AK, Vaquez-Mellado J, Yarows SA, Taylor WJ: 2015 Gout classification criteria: an American College of Rheumatology/European League Against Rheumatism collaborative initiative. *Ann Rheum Dis.* 2015, 74:1789–1798. [10.1136/annrheumdis-2015-208237](#)
10. Schauer C, Janko C, Munoz LE, Zhao Y, Kienhofer D, Frey B, Lell M, Manger B, Rech J, Naschberger E, Holmdahl R, Krenn V, Harrer T, Jeremic I, Bilyy R, Schett G, Hoffmann M, Herrmann M: Aggregated neutrophil extracellular traps limit inflammation by degrading cytokines and chemokines. *Nature medicine.* 2014, 20:511–517. [10.1038/nm.3547](#)
11. Mallinson PI, Coupal T, Reisinger C, Chou H, Munk PL, Nicolaou S, Ouellette H: Artifacts in dual-energy CT gout protocol: a review of 50 suspected cases with an artifact identification guide. *Am J Roentgenol.* 2014, 203:103–109. [10.2214/ajr.13.11396](#)
12. Nicolaou S, Yong-Hing CJ, Galea-Soler S, Hou DJ, Louis L, Munk P: Dual-energy CT as a potential new diagnostic tool in the management of gout in the acute setting. *Am J Roentgenol.* 2010, 194:1072–1078. [10.2214/ajr.09.2428](#)
13. Petsch C, Araujo EG, Englbrecht M, Bayat S, Cavallaro A, Hueber AJ, Lell M, Schett G, Manger B, Rech J: Prevalence of monosodium urate deposits in a population of rheumatoid arthritis patients with hyperuricemia. *Semin Arthritis Rheum.* 2016, 45:663–668. [10.1016/j.semarthrit.2015.11.014](#)
14. Bongartz T, Glazebrook KN, Kavros SJ, Murthy NS, Merry SP, Franz WB, 3rd, Michet CJ, Veetil BM, Davis JM, 3rd, Mason TG, 2nd, Warrington KJ, Ytterberg SR, Matteson EL, Crowson CS, Leng S, McCollough CH: Dual-energy CT for the diagnosis of gout: an accuracy and diagnostic yield study. *Ann Rheum Dis.* 2015, 74:1072–1077. [10.1136/annrheumdis-2015-205095](#)
15. Choi HK, Burns LC, Shojania K, Koenig N, Reid G, Abufayyah M, Law G, Kydd AS, Ouellette H, Nicolaou S: Dual energy CT in gout: a prospective validation study . *Ann Rheum Dis.* 2012, 71:1466–1471. [10.1136/annrheumdis-2011-200976](#)
16. Taylor WJ, Fransen J, Jansen TL, Dalbeth N, Schumacher HR, Brown M, Louthrenoo W, Vaquez-Mellado J, Eliseev M, McCarthy G, Stamp LK, Perez-Ruiz F, Sivera F, Ea HK, Gerritsen

- M, Scire C, Cavagna L, Lin C, Chou YY, Tausche AK, Vargas-Santos AB, Janssen M, Chen JH, Slot O, Cimmino MA, Uhlig T, Neogi T: Study for updated gout classification criteria: identification of features to classify gout. *Arthritis Care Res.* 2015, 67:1304–1315. [10.1002/acr.22585](https://doi.org/10.1002/acr.22585)
17. Monu JU, Pope TL Jr: Gout: a clinical and radiologic review . *Radiol Clin North Am.* 2004, 42:169–184. [10.1016/s0033-8389\(03\)00158-1](https://doi.org/10.1016/s0033-8389(03)00158-1)
  18. Owens D, Whelan B, McCarthy G: A survey of the management of gout in primary care . *Ir Med J.* 2008, 101:147–149.
  19. Lamers-Karnebeek FB, Van Riel PL, Jansen TL: Additive value for ultrasonographic signal in a screening algorithm for patients presenting with acute mono-/oligoarthritis in whom gout is suspected. *Clin Rheumatol.* 2014, 33:555–559. [10.1007/s10067-014-2505-6](https://doi.org/10.1007/s10067-014-2505-6)
  20. Dhanda S, Jagmohan P, Quek ST: A re-look at an old disease: a multimodality review on gout . *Clin Radiol.* 2011, 66:984–992. [10.1016/j.crad.2011.04.011](https://doi.org/10.1016/j.crad.2011.04.011)
  21. Johnson TR: Dual-energy CT: general principles. *Am J Roentgenol.* 2012, 199:3–8. [10.2214/ajr.12.9116](https://doi.org/10.2214/ajr.12.9116)