# Surgical Repair of Spontaneous Cerebrospinal Fluid (CSF) Leaks: A Systematic Review

Brian C. Lobo, MD; Maraya M. Baumanis, MD; Rick F. Nelson, MD, PhD 🕒

**Objectives:** To review the safety and efficacy of surgical management for spontaneous cerebrospinal fluid (CSF) leaks of the anterior and lateral skull base.

**Data Sources:** A systematic review of English articles using MEDLINE.

**Review Methods:** Search terms included spontaneous, CSF, cerebrospinal fluid, endoscopic, middle fossa, transmastoid, leak, rhinorrhea. Independent extraction of articles by 3 authors.

**Results:** Patients with spontaneous CSF leaks are often obese (average BMI of 38 kg/m<sup>2</sup>) and female (72%). Many patients also have obstructive sleep apnea (~45%) and many have elevated intracranial pressure when measured by lumbar puncture. In addition to thinning of the skull base, radiographic studies also demonstrate cortical bone thinning. Endoscopic surgical repair of anterior skull base leaks and middle cranial fossa (MCF) approach for repair of lateral skull base leaks are safe and effective with an average short-term failure rate of 9% and 6.5%, respectively. Long-term failure rates are low. One randomized trial failed to show improved success of anterior leak repairs with the use of a lumbar drain (LD) (95% with vs. 92% without; P = 0.2). In a large retrospective cohort of MCF lateral skull base repairs, perioperative LD use was not necessary in >94% of patients.

**Conclusions:** Spontaneous CSF leaks are associated with female gender, obesity, increased intracranial hypertension, and obstructive sleep apnea. Endoscopic repair of anterior skull base leaks and MCF or transmastoid approaches for lateral skull base leaks have a high success rate of repair. In most cases, intraoperative placement of lumbar drain did not appear to result in improved success rates for either anterior or lateral skull base leaks.

**Key Words:** Cerebrospinal fluid leak, CSF leak, spontaneous, endoscopic repair, MCF repair, anterior skull base, lateral skull base, obstructive sleep apnea, review.

Level of Evidence: 2a, Systematic Review.

#### **INTRODUCTION**

Spontaneous cerebrospinal fluid (sCSF) leaks occur in the absence of trauma, surgery, or another inciting event. Typically, in both the anterior and lateral skull base, these leaks occur in areas where the skull base and dura are breached in an area over a pneumatized space; anteriorly along the cribriform plate or over the paranasal sinuses (Fig. 1) and laterally in the area of the temporal bone (Fig. 2). Herniation of brain through

Editor's Note: This Manuscript was accepted for publication 21 February 2017.

Financial disclosures: none

Authors disclose no conflict of interest

This manuscript is an Independent Paper and has not been presented at a Triological Society meeting and is not a Triological Society Candidate Thesis.

Send correspondence to Rick F. Nelson, MD, PhD, Department of Otolaryngology—Head and Neck Surgery, Indiana University Health, 355 W. 16th St., Suite 3200, Indianapolis, IN 46202. E-mail: ricnelso@iupui.edu

DOI: 10.1002/lio2.75

the skull base defects, termed an encephalocele, can also occur (Fig. 2C).

The clinical presentation of sCSF leak should be recognized. Lateral sCSF leaks manifest with a clear middle ear effusion and aural fullness. Often patients will undergo myringotomy and tube placement resulting in continuous clear tube otorrhea that is pulsatile on otologic examination. Anterior sCSF leaks often present with clear rhinorrhea and headaches. Communication with the intracranial space increases the risk of meningitis and other cerebral complications. Intracranial complications may be the first presenting symptom of a sCSF leak. The average rate of preoperative meningitis in patients with a lateral skull base sCSF leaks is around 20%, with a reported range of  $6\%^1$  to 58%.<sup>2</sup> Others patients can present with pneumocephalus.<sup>3</sup>

The diagnosis of sCSF leak involves the combination of clinical history, a skull base defect on high resolution computed tomography (CT) and associated clear pulsatile otorrhea or clear rhinorrhea. Confirmatory testing of the fluid with  $\beta$ -2 transferrin can be performed although it is often not necessary if imaging findings and clinical history are consistent.

Unlike traumatic or iatrogenic leaks, sCSF leaks are highly associated with obesity and idiopathic intracranial hypertension (IIH). The obesity epidemic in the US started in the 1980s and after a 1–2 decade delay, there has been a corresponding rise in the number of patients

This is an open access article under the terms of the Creative Commons Attribution-NonCommercial-NoDerivs License, which permits use and distribution in any medium, provided the original work is properly cited, the use is non-commercial and no modifications or adaptations are made.

From the Head and Neck Institute (B.C.L.), Cleveland Clinic Foundation, Cleveland, Ohio, U.S.A.; and Department of Otolaryngology— Head and Neck Surgery (M.M.B., R.F.N.), Indiana University School of Medicine, Indianapolis, Indiana, U.S.A.

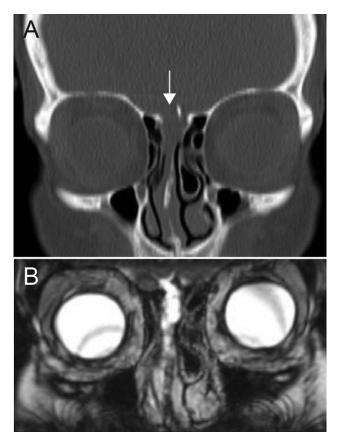

Fig. 1. Representative images from a patient with an anterior sCSF leak. (A) Coronal CT showing a defect in the right cribriform plate (arrow). (B) Coronal T2 MRI showing the resulting meningocele through the right cribriform plate into the nasal cavity.

with sCSF leaks.<sup>4</sup> Spontaneous CSF leaks do not typically self-resolve, and require surgical repair. For anterior skull base sCSF leaks, open repairs have largely been replaced by minimally invasive endoscopic repairs over the past 30 years, after Wigand reported the first endoscopic repair in the 1980s.<sup>5</sup> Controversy still exists between open craniotomy (MCF), transmastoid or combined approach for repair of lateral skull base sCSF leaks.

The safety and efficacy of surgical treatment of sCSF leaks has not been systematically evaluated. The use of intra-operative fluorescein and peri-operative CSF diversion are controversial, but both will be discussed. This new systematic review hopes to elucidate the optimal approach and perioperative care for repair of skull base spontaneous CSF leaks.

## MATERIALS AND METHODS

#### Study Method

Using a search methodology in accordance with PRISMA guidelines (Preferred Reporting Items for Systematic Reviews and Meta-Analyses),<sup>6</sup> a systematic review of the literature was performed for sCSF leaks of the anterior and lateral skull base.

The following PICOS (Participants, Interventions, Comparisons, Outcomes, and Study design) criteria were utilized. The patient population included patients with sCSF leaks of both the anterior and lateral skull base. The intervention

Laryngoscope Investigative Otolaryngology 2: October 2017

216

included those who underwent surgical repair of spontaneous CSF leaks. The comparison was between various approaches with and without lumbar drains in addition to performing a comparison of the anterior and lateral skull base cohorts. The outcomes included post-op CSF leak (i.e., success of repair) with various approaches for anterior skull base repair (i.e., endoscopic with and without septal flap) and lateral skull base repair (i.e., MCF vs. transmastoid vs. combined). In addition, we compared the postoperative CSF leak rates between anterior and lateral skull base cohorts. A secondary outcome evaluated was operative complications. The setting included one randomized controlled trial and all other studies were retrospective cohort studies.

#### Search Method

A search of all articles from January 1, 2000 until June 30, 2016 reporting outcomes after repair of sCSF leaks was performed using the Pubmed, Medline, and Cochrane Review Databases. This start date was chosen due to the previous meta-analysis of anterior sCSF leaks in 2000.<sup>7</sup> To our knowledge, there has not been a systematic review of lateral sCSF leaks. Using a keyword search strategy, studies were identified and verified independently by two

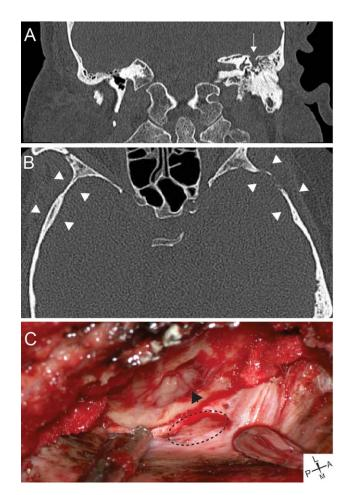

Fig. 2. Representative images from a patient with a lateral sCSF leak. (A) Representative coronal CT showing left tegmen mastoideum defect (arrow) with fluid in the middle ear and mastoid. (B) Axial CT demonstrating cortical skull thinning (arrowheads). (C) Intraoperative images showing tegmen defect with encephalocele (arrowhead) and dural defect (dotted line). L = Lateral, M = Medial, P = posterior, A = Anterior.

## Spontaneous CSF Leaks

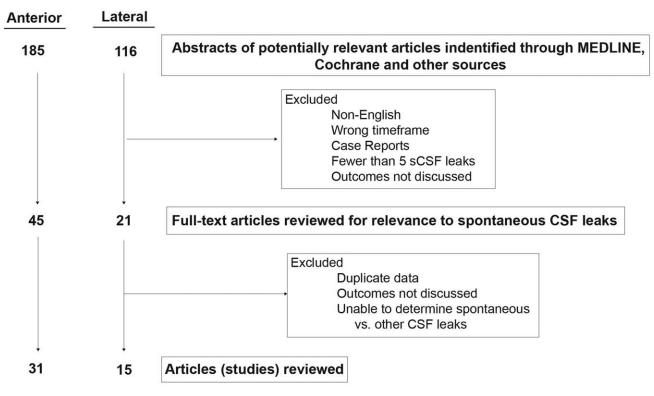

Fig. 3. Search methodology for anterior and lateral skull base sCSF leak repairs.

authors (BCL, MMB) for the anterior skull base CSF leaks and by one author (RFN) for the lateral skull base CSF leaks.

The detailed keywords used for the anterior skull base search were as follows: Spontaneous, Cerebrospinal Fluid Leak, CSF Leak, Rhinorrhea, Endoscopic, Endonasal. The detailed keywords used for the lateral skull base search were as follows: Spontaneous, Cerebrospinal Fluid Leak, CSF Leak, Temporal, Otorrhea

Sufficient number of patients ( $\geq$ 5), English language and ability to extract data were used as inclusion criteria. Data points extracted from each study included number of patients, patient demographics, leak location, types of repair (including layers, flap, and rigid repairs), surgical approach, rates of postoperative leak, average follow up duration, and adjunct use of CSF diversion, packing, fluorescein, or acetazolamide.

In studies where the relevant data points were not explicitly calculated and reported, but individual data points were presented, calculations were made in order to extrapolate the relevant data points. In cases where data could not be extracted, specifically gender breakdown or number of lumbar drains used, this was documented.

### RESULTS

The literature search (Fig. 3) began by broadly searching for any references of CSF or cerebrospinal fluid, ultimately coning down to identify citations relevant to endoscopic or endonasal management of spontaneous skull base CSF leaks. Articles not in English, or where fewer than 5 patients with spontaneous leaks were incorporated into analysis were immediately excluded. Once relevant citations had been identified and reviewed, articles in which relevant information could not be extracted or was not reported within the article were also excluded.

Literature searches identified 45 anterior and 21 lateral articles suitable for full text review. After review, 14 anterior and 6 lateral articles were excluded due to insufficient detail regarding spontaneous leaks or insufficient data for meaningful analysis. Thus, our search yielding 31 anterior and 15 lateral sCSF leak articles for analysis, which included a cumulative total of 646 anterior and 394 lateral sCSF leak patients across all studies (Tables I and II).

All studies utilized retrospective review, however, one article<sup>8</sup> was described as a prospective review due to prospective data collection. All studies had at least five patients with spontaneous CSF leaks. The average study cohort was 20.8 patients (range 5–77) for anterior sCSF leaks and 26.2 patients (range 9–60) for lateral sCSF leaks. Follow-up was variable and ranged from 1 to 124 months. A breakdown of analyzed studies can be seen in Tables I and II.

## **Demographics**

The patient population with sCSF leaks are often obese females of middle age. In our review 77% of anterior sCSF leaks and 65% of lateral sCSF leaks occurred females (Tables I and II). Studies have demonstrated that patients with sCSF leaks have an elevated body mass index (average approximately 35-38 kg/m<sup>2</sup>).<sup>9,10</sup> The

		Spon	TAF taneous CSF Leaks (	TABLE I. Spontaneous CSF Leaks (Anterior Skull Base Repairs)	airs).			
Study Name, Year	Study Type	Patients (#) (Gender)	Approach	Recon Layers	LD (#) Duration	Follow up (avg)	Post-op CSF leak (%)	Fluorescein
Lopatin et al, <sup>36</sup> 2003	Retro	21 (15F/6M)	Endonasal	3 layers	Yes (21/21) 5-8 d	9-42 mo	4.8%	N.R
Tosun et al, <sup>37</sup> 2003	Retro	(CND)	Endonasal	3 layers	Yes (CND) 1-5 d	36 mo	14%	N.R.
Schlosser et al, <sup>12</sup> 2003	Retro	16 (13F/3M)	Endonasal	1 or 2 layers	Yes (16/16) 2-3 d	14.1 mo	%0	Yes
Zuckerman et al, <sup>38</sup> 2005	Retro	(11 (8F/3M)	Endonasal	2 layers or 3 layers	Yes (11/11) CND	15 mo	18.2%	Yes
Silva et al, <sup>39</sup> 2006	Retro	6 (5F/1M)	Endonasal	3 layers or 4 layers	No	27.4 mo	%0	Yes
Basu et al, <sup>40</sup> 2006	Retro	8 (CND)	Endonasal	2 layers	N.R.	25 mo	12.5%	No
Woodworth et al, <sup>13</sup> 2008	Retro	56 (43F/13M)	Endonasal + Caldwell Luc	2 layers or 3 layers	Yes (56/56) 2-3 d	34 mo	5%	Yes
Purkey et al, <sup>14</sup> 2009	Retro	7 (5F/2M)	Endonasal + Trephine	2 layers	Yes (7/7) 2-3 d	27.8 mo	%0	Yes
Singh et al, <sup>41</sup> 2009	Retro	7 (5F/2M)	Endonasal	3 layers	No	N.R.	%0	No
Banks et al, <sup>42</sup> 2009	Retro	77 (57F/20M)	Endonasal	multiple	Yes (CND) CND	21 mo	%6	Yes
Alameda et al, <sup>43</sup> 2009	Retro	10 (CND)	Endonasal	2 layers or 3 layers	Yes (10/10) 4-5 d	23 mo	6%	Yes
Forer et al, <sup>16</sup> 2010	Retro	7 (5F/2M)	Endonasal	5 layers	No	33.7 mo	14%	No
Seth et al, <sup>44</sup> 2010	Retro	39 (33F/6M)	Endonasal	3 layers	Yes (38/39) CND	23 mo	12.8%	Yes
Giannetti et al, <sup>45</sup> 2011	Retro	26 (24F/2M)	Endonasal	unk	Yes (CND) CND	70 mo	38%	Yes
Caballero et al, <sup>46</sup> 2012	Retro	40 (CND)	Endonasal	unk	Yes (30/40) CND	13 mo	20%	Yes
Kirtane et al, <sup>47</sup> 2012	Retro	13 (7F/6M)	Endonasal	3 layers	No	6-40 mo	%0	No
Albu et al, <sup>21</sup> 2013	Retro	36 (CND)	Endonasal	2 layers	Yes (17/36) 3 d	48 mo	16%	Yes
Deenadayal et al, <sup>48</sup> 2013	Retro	7 (5F/2M)	Endonasal	2 layers	Yes (7/7) 2 d	5–40 mo (15)	%0	No

			(Continued)	Indeuj				
Study Name, Year	Study Type	Patients (#) (Gender)	Approach	Recon Layers	LD (#) Duration	Follow up (avg)	Post-op CSF leak (%)	Fluorescein
Virk et al, <sup>49</sup> 2013	Q	36 (27F/9M)	Endonasal	3 layers	Yes (22/36) CND	21 mo	11%	Yes
Chaaban et al, <sup>8</sup> 2014 Prosp	ds	, 46 (34F/12M)	Endonasal	3 layers	Yes (38/46) 3 d	22 mo	7.1%	Yes
Elmorsy et al, <sup>50</sup> 2014 Retro	2	31 (22F/9M)	Endonasal	4 layers	No	32.4 mo	12.9%	Yes
Fyrmpas et al, <sup>51</sup> 2014 Retro	2	11 (8F/3M)	Endonasal	3 layers	Yes (11/11) 2-4 d	37.1 mo	9.1%	No
Sannareddy et al, <sup>52</sup> 2014 Retro	2	11 (9F/2M)	Endonasal	2–3 layers	Yes (7/11) 3 d	15 mo.	18.2%	No
Lieberman et al, <sup>53</sup> 2015 Retro	2	(35F/9M)	Endonasal	3 layers	Yes (1/44) CND	9.2 mo	%0	Yes
Emanuelli et al, <sup>54</sup> 2015 Retro	2	10 (9F/1M)	Endonasal	3 layers	No CND	6–24 mo	%0	Yes
Martínez-Capoccioni et al, <sup>55</sup> 2015 Retro	2	25 (20F/5M)	Endonasal	3 layers or 2 layers	Yes (25/25) 3 d	1–72 mo	4%	No
Pagella et al, <sup>56</sup> 2016	Q	(6F/OM)	Endonasal	2 layers or NSF	No	34–124 mo (80.8)	16.7%	Yes
Ziade et al, <sup>23</sup> 2016 Retro	2	(8F/2M)	Endonasal	2 layers	No	6–38 mo	%0	Yes
Nix et al, <sup>57</sup> 2016 Retro	2	(CND)	Endonasal	2-4 Layers	No	N.R.	%0	N.R
Sarkar et al, <sup>17</sup> 2016 Retro	2	5 (3F/2M)	Endonasal	1 layer	Yes (5/5) 2 d	11.4 mo	%0	N.R.
Kljajic et al, <sup>58</sup> 2016 Retro	Q	10 (7F/3M)	Endonasal	3 layers	Yes (10/10) 5 d	N.R.	%0	Yes
Total		646 (414F/124M) (77%F/23% M)					0-38% Avg = 9%	19 Studies

Avg = average; CND; could not determine; F = Female; LD = lumbar drain; M = Male; N.R. = not reported; Prosp = prospective; Retro = retrospective study.

typical age at presentation is 45–65 years (average approximately 57–60 years).  $^{10,11}$ 

## Diagnosis and Location

Clear rhinorrhea or unilateral clear middle ear effusion/otorrhea were reported throughout most studies as the presenting symptoms, with the minority of studies mentioning meningitis or other intracranial complications as a precipitating symptom.

The most common diagnostic test is a high resolution CT scan of the skull base (anterior or lateral) to evaluate for a skull base defect. It is essential to obtain fine cut images with <1mm slice thickness. Multi-planar reformats can also be helpful. MRI studies are also used when differentiation of a skull base mass is required preoperatively. When there is collectable CSF rhinorrhea, a  $\beta$ -2 transferrin assay is performed to confirm that the drainage is CSF and not due to allergic or vasomotor rhinitis.

The most common locations for anterior sCSF leak were the cribriform plate and lateral sphenoid sinus. However, one study noted the posterior table of the frontal sinus as the most common site of sCSF leak.<sup>8</sup> Importantly, up to 31% of sCSF leaks have multiple defects in the anterior skull base.<sup>12</sup> Lateral sCSF leaks occur over the tegmen mastoideum or the tegmen tympani most commonly.<sup>11</sup> Posterior fossa defects are less common but have been reported.<sup>11</sup> Up to 45% of patients have multiple tegmen defects.<sup>11</sup>

## Surgical Approach and Repair Technique

Surgical repair of anterior sCSF leaks is almost exclusively through endoscopic endonasal approach (Table I). In all but 2 studies, treatment was approached in a purely endonasal fashion. One study<sup>13</sup> noted use of a Caldwell Luc approach to access the far lateral aspects of the sphenoid sinus. Purkey et al,<sup>14</sup> utilized trephination to access a far lateral supraorbital ethmoid leak. These approaches were ultimately used to facilitate endoscopic treatment. Additional use of the transethmoid, transphenoid, or transptergoid approach may be needed to access the leak site for repair.

Approaches to the lateral temporal bone sCSF leaks include middle cranial fossa (MCF), transmastoid (TM), or combined approach. The MCF or combined approach is the most common approach used (Table II). The advantages of MCF approach include the ability to see the entire skull base floor in the event of multiple defects, placement of large multilayer grafts and avoidance of removal of ossicles for repair of tegmen tympani defects. Subtotal petrousectomy with ear canal closure has also been performed in poor hearing ears with large meningoencephloceles.<sup>15</sup> It is recommended that MRI with HASTE imaging be performed at 18 months after repair to evaluate for residual epidermoid/cholesteatoma.

In the anterior skull base, multi-layer repairs are most commonly reported, with one study<sup>16</sup> reporting 5 layers used for repair of lateral sphenoid leaks, and one study<sup>17</sup> mentioned the use of single layer repairs. It is

Laryngoscope Investigative Otolaryngology 2: October 2017

essential to note that in practice the number of layers utilized for anterior repairs is heavily dependent on the size of the skull base defect. Small defects (<5 mm) are typically closed using free grafting. Typically, leaks in the cribiform region were repaired using 2-3 layers. Fibrin glue or tissue sealant use was variable and most studies reported the use of dissolvable packing. Less than half of studies reported utilizing nonabsorbable packing. Removal of the nonabsorbable packing ranged from 2-13 days post operatively. Pedicled posterior nasoseptal flaps can be utilized for cribiform and ethmoid defects, but typically smaller rotational or "trap door" flaps are used for spontaneous leaks. Bone grafting is useful in many locations along the anterior skull base, however along the cribiform this is technically very difficult and rarely used due to lack of circumferential bony edges for graft placement.

Multilayer closure also applies to lateral temporal bone sCSF leaks. Typical repair materials include autologous temporalis fascia, split calverial bone grafts, cellulose graft (Synthecel Dura Repair, DepuySynthes) and collagen graft (DuraGen, Integra). Additional reported materials used include vascularized flaps (temporal parietal flap) and bone cement. Hydroxyapatite cement (HAC) has been used to repair the skull base.<sup>18</sup> HAC is a calcium-phosphate cement that sets to hydroxyapatite (HA), the major component of human skeletal bone. This is advantageous because it can harden in a wet environment and it will osseointegrate into bone. The potential disadvantage is the risk of infection which has been report up to 5% of cases.

It should be noted that there is a strong association between tegmen dehiscence and superior semicircular canal dehiscence  $(SSCD)^{19}$  and up to 15.2% of patients with sCSF leaks will also have  $SSCD.^{20}$  While SSCD repair may not be required during sCSF leak repair, preoperative patient counseling about the risk of hearing loss and need for repair should be discussed.

# Lumbar Drain and Fluorescein

The use of a lumbar drain in the treatment of sCSF leaks is controversial. The proposed advantages of placement of a lumbar drain intraoperatively are measurement of the CSF opening pressure (although the pressure measurement during an active leak may underrepresent the true intracranial pressure), administration of localizing agents such as fluorescein, and decompression of the temporal lobe during middle fossa craniotomy. Postoperative use of a lumber drain may be used to decrease CSF pressure to facilitate arachnoid formation at the surgical site.

## Lumbar drain use

Many anterior skull base sCSF leak repair studies (21 of 31 studies) described the use of a lumbar drain (Table I). A distinct advantage of lumbar drain placement is the use of interoperative fluorescein to localize the site of the leak endoscopically. Drains were typically used post-operatively for 2–5 days. In contrast, most

		Spontaneous CSF L	TABLE II. .eaks (Lateral Skull Base	Repairs).		
Study Name, Year	Study Type	Patients (#) (Gender)	Approach (% of total)	LD (#)	Follow up (avg)	Post-op CSF leak (%)
Gacek et al, <sup>59</sup> 1999	Retro	21 (14E/7M)	MCF (89%)	N.R.	N.R.	0
Brown et al, <sup>60</sup> 2004	Retro	(14F/7M) 9 (3F/6M)	TM (11%) MCF (88%) TM (22%)	N.R.	14.8 mo	2 (22%)
Leonetti et al, <sup>15</sup> 2005	Retro	48 (28F/20M)	MCF (100%)	No	57 mo	2 (3.9%)
Gubbels et al, <sup>61</sup> 2007	Retro	15 (10F/5M)	MCF (100%)	Yes (14/15)	13 mo	1 (7%)
Kutz et al, <sup>11</sup> 2008	Retro	17 (12F/5M)	MCF (76%) Combined (12%) TM (12%)	No	11 mo	1 (5.9%)
LeVay et al, <sup>9</sup> 2008	Retro	14 (3F/11M)	TM (100%)	No	24-140 mo	0
Kari et al, <sup>62</sup> 2011	Retro	33 (CND)	TM (75%) MCF (9%) Combined (9%) Subtotal (5%)	Yes (33/33)	54 mo	1 (3%)
Oliaei et al, <sup>63</sup> 2012	Retro	15 (12F/3M)	TM (61%) MCF (23%) Combined (11%)	No	12.7 mo	1 (5.5%)
Kenning et al, <sup>27</sup> 2012	Retro	23 12F/11M)	Combined (100%)	Yes (23/23)	10.4 mo	1 (4%)
Stucken et al, <sup>64</sup> 2012	Retro	11 (8F/3M)	Combined (64%) MCF (36%)	Yes (4/20)	27.2 mo	1 (5%)
Son et al, <sup>1</sup> 2014	Retro	33 (CND)	Combined (53%) TM (41%) MCF (6%)	Yes (33/33)	17.5 mo	2 (6%)
Kim et al, <sup>65</sup> 2014	Retro	15 (9F/6M)	TM (100%)	No	9 mo	1 (7%)
Vivas et al, <sup>28</sup> 2014	Retro	32 (22F/10M)	MCF (84%) TM (16%)	Yes (32/32)	23 mo	3 (9.4%)
Stevens et al, <sup>66</sup> 2016	Retro	48 (38F/10M)	TM (73%) MCF (15%) Combined (12%)	N.R.	23.1 mo	7 (14.5%)
Nelson et al, <sup>10</sup> 2016	Retro	60 (41/19)	MCF (100%)	No	19.5 mo	3 (6.5%)
TOTAL		394 (212/116) (65% F/35% M)				0–22% Avg = 6.6%

Avg = Average; Combined = MCF + TM; F = Female; M = Male; MCF = Middle Cranial Fossa; LD = lumbar drain; mo = months; Retro = retrospective study; TM = Transmastoid.

lateral skull base repairs are done without the use of a lumbar drain (Table II). In addition, with direct visualization of the entire skull base floor through a middle fossa approach negates the need for fluorescein.

Ascribing drain use to success or failure is largely impossible due to limited data regarding individual patient lumbar drain use in each study. One randomized study of anterior skull base repairs has demonstrated that the use of LD for anterior skull base repairs does not significantly decrease the recurrence rate of CSF leak post-operatively.<sup>21</sup> A large retrospective review of MCF repair of lateral skull base repairs demonstrated that LD are not required for successful repair.<sup>10</sup>

The risk of a lumbar drain has been reported to be as high as 12.3% and the complications include persistent lumbar leakage after removal, over drainage, and retained catheters.<sup>22</sup> In addition, there is increased financial cost with placement and increased length of hospital stay.<sup>10</sup> Thus, judicious use of lumber drains is recommended.

#### Fluorescein use

It should be noted that intrathecal fluorescein is an off-label use of the medication. Fluorescein was used in patients in 19 studies of anterior sCSF leak repairs (Table I). In a single study,<sup>23</sup> fluorescein was used topically to help identify a leak. Typically, 10 mg of the substance is utilized, diluting 0.1 mL of 10% fluorescein in 10 mL of CSF or sterile preservative free saline and injected into the intrathecal space via a catheter or puncture over 10 minutes. Reported side effects include seizures, and with doses of 700 mg (70 times the recommended dose<sup>24</sup>) death. No seizures or deaths due to fluorescein was found to be used more frequently in the United States.

### **Success Rates**

The overall success rate for surgical repair of anterior and lateral sCSF leaks is high (Tables I and II). For anterior sCSF leaks, the average overall failure rate was 9%, with 12 studies noting 0% failure rates (Table I). It should be noted that these were primary failure rates. Several studies reported taking patients back to the operating room for second and third repairs. These secondary and tertiary repairs were not analyzed. Most surgeons used the endoscopic approach with multi-layer closure and a septal flap.

For lateral sCSF leaks, the average overall failure rate was 6.6% (Table II). The average follow-up was typically more than 12 months. Both transmastoid and middle fossa approaches appeared to have low failure rates. There is not sufficient data to determine which approach has a higher success rate.

#### **Treatment Adjuncts**

Spontaneous CSF leaks are consistently associated with obesity. Studies have demonstrated elevated ICP in patients with sCSF leaks of the anterior<sup>25</sup> and lateral<sup>26–28</sup> skull base. However, diurnal variation of ICP occurs normally<sup>29</sup> and not all patients with sCSF leaks have elevated ICP when measured.<sup>27,28</sup> Options for decreasing elevated ICP after surgical repair can include acetazolamide or ventriculoperitoneal (VP) shunt. Long-term recurrence of CSF leaks is believed to result from lack of management of ICP.<sup>8</sup> This management was advocated more in the anterior skull base SCSF leak literature compared to the lateral skull base literature.

## DISCUSSION

Evaluating and treating patients with sCSF leaks has typically been challenging due to the underappreciated association with IIH and limited data catered specifically to this type of leak. In reviewing the literature several trends became apparent.

The etiology of sCSF leaks is not completely understood, but there is a clear association of sCSF leaks with obesity ( $\sim 80\%$  of patients), elevated ICP ( $\sim 40\%$  of patients) and OSA ( $\sim 43\%$  of patients). Data from the National Health and Nutrition Examination Survey (NHANES) have demonstrated high rates of obesity in the United States beginning in the early 1980s.<sup>30</sup> It is currently estimated that 35.2% of males and 40.5% of females are obese.<sup>31</sup> Recent NHANES data demonstrate a stabilization of the obesity rate in the United States for men since 2005,<sup>31,32</sup> but a continued rise in the obesity rate for women.<sup>31</sup> Correlating with the rise in obesity rates, there has been a more than doubling of the number of lateral skull base sCSF leak repairs from 2002 to 2012.<sup>4</sup> Thus, sCSF leaks will likely continue to be prevalent for skull base surgeons.

Weight loss should be encouraged but currently there is no data showing that weight loss or bariatric surgery can alter ICP or the incidence of sCSF leaks.

IIH as determined by lumbar puncture is seen in  $\sim 40\%$  of patients with sCSF leaks. It is also important to note that when opening pressure is obtained in the operating room using general anesthetic, the measured pressure is often lower than that experienced by the patient when awake. Measurement of ICP with lumbar puncture at 4-6 weeks after repair should be considered. Elevated ICP can be management medically with acetazolamide, a carbonic anhydrase inhibitor that decreases CSF production. Some patients with significantly elevated ICP should be considered for VP shunting by a neurosurgeon. However, there are risks of these management strategies. While acetazolamide is a relatively low-risk medication, it does come with the risk of electrolyte and metabolic derangements. Delayed measurement of CSF opening pressure is invasive. VP shunt risks include surgical site infections, meningitis, low-pressure headaches, shunt revisions, shunt failure leading to repeat CSF leaks and death.

Because of elevated ICP, some authors advocate patients to be evaluated by an ophthalmologist to evaluate for papilledema. Interestingly, one prospective study demonstrated that papilledema was absent in patients with sCSF leaks.<sup>33</sup>

There is also a strong association with obstructive sleep apnea (OSA) in patients with sCSF leaks. As many as 43% of patients with sCSF presented with the diagnosis of OSA<sup>10</sup> and the incidence of OSA may be higher if all patients with sCSF leaks were prospectively tested for OSA. This association is important because it is know that ICP spike during apneic events<sup>34</sup> suggesting that episodic rises in ICP may also contribute to skull base erosion over time (Fig. 4). Thus, it is recommended that all patients with sCSF leaks undergo a polysomnogram to assess for OSA.<sup>10</sup> After surgical repair of lateral skull base sCSF leaks, it appears safe to resume CPAP treatment of OSA.<sup>3</sup> It is unknown if CPAP treatment of OSA can delay or prevent the occurrence of sCSF leaks.

Diagnosis of sCSF leaks follows a relatively straightforward paradigm, with initial testing of nasal secretions for  $\beta$ -2 transferrin and high resolution imaging able to detect the vast majority of skull base defects.

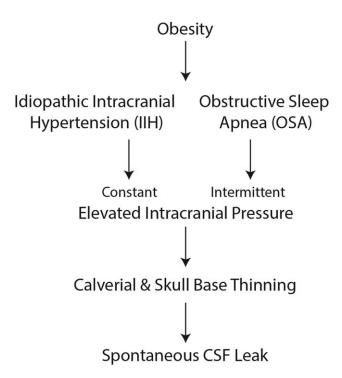

Fig. 4. Proposed etiology of sCSF Leaks. Obesity is associated with IIH and OSA. Both of these lead to constant or intermittent elevations of intracranial pressure which is believed to lead to calvarial and skull base thinning over time leading to spontaneous CSF leaks.

Cisternograms, myelograms, and radionucleide testing are also available adjuncts but should not be considered first line diagnostic modalities. Additional radiologic clues, such as empty sella, and calvarial thinning both anteriorly and laterally along the skull base should increase suspicion for IIH. If there is a concern for a significant meningocele or encephalocele neurosurgery consultation can also be considered. A note regarding lateral sphenoid sCSF leaks, Sternberg's canal has been proposed as a site of potential leak and encephalocele origin. More recent radiological analysis has demonstrated that leaks in the widely aerated sphenoid sinus tends to be lateral to this canal and not in fact associated.

Operative management of sCSF leaks for both the anterior and lateral skull base involves five key principles: 1) Identify the site of leak or leaks; 2) Determine the optimal surgical corridor; 3) Wide exposure including addressing the adjacent sinus (for anterior CSF leaks); 4) Meticulous preparation of the graft bed; and 5) Multilayer closure when possible. Regarding anterior skull base sCSF leaks, the endoscopic endonasal approach is considered the standard of care, but understanding both the necessity and anatomy of a pterygomaxillary fossa dissection to access far lateral recess sphenoid sinus sCSF leaks is essential. Meticulous wound bed preparation cannot be stressed enough as trapped sinus mucosa will impede graft healing and increase the long-term risk for a mucocele. While the number of layers required for successful repair appears variable, multi-layer repairs were consistently noted throughout the literature. It should also be noted that while pedicled tissue repair, namely the Hadad-Bassagasteguy flap,<sup>35</sup> is the workhorse of endoscopic skull base reconstruction, free mucosal grafting is typically suitable in sCSF leaks.

CSF diversion is still controversial in anterior CSF leak repairs. While there is data to suggest that in lateral leaks this is not necessary, such data is lacking for the anterior skull base. Anecdotally, it is argued that while positive pressure is helpful for graft healing and positioning in the lateral skull base, the same is not true of the anterior skull base where positive pressure will cause graft separation. Unfortunately, there is neither data to suggest or refute this.

In the very short-term after repair, persistent CSF rhinorrhea is not necessarily indicative of graft failure. In the longer term, this may in fact represent a secondary leak rather than failure of the primary repair.

## **CONCLUSION**

Spontaneous CSF leaks are associated with female gender, obesity, increased intracranial pressure, and obstructive sleep apnea. Diagnosis can often be achieved with testing by  $\beta$ -2 transferrin and high-resolution imaging. Endoscopic repair of anterior skull base leaks and MCF or transmastoid approaches for lateral skull base leaks have a high success rate of repair. In most cases, intraoperative placement of lumbar drain did not appear to result in improved success rates for either anterior or lateral skull base leaks.

#### BIBLIOGRAPHY

- Son HJ, Karkas A, Buchanan P, et al. Spontaneous cerebrospinal fluid effusion of the temporal bone: repair, audiological outcomes, and obesity. *Laryngoscope* 2014;124:1204–1208.
- Markou K, Goudakos J, Franco-Vidal V, et al. Spontaneous osteodural defects of the temporal bone: diagnosis and management of 12 cases. *Am J Otolaryngol* 2011;32:135-140.
- Wannemuehler TJ, Hubbell RD, Nelson RF. Tension pneumocephalus related to spontaneous skull base dehiscence in a patient on BiPAP. Otol Neurotol 2016;37:e322-e324.
- Nelson RF, Gantz BJ, Hansen MR. The rising incidence of spontaneous cerebrospinal fluid leaks in the United States and the association with obesity and obstructive sleep apnea. *Otol Neurotol* 2015;36:476-480.
- Wigand ME. Transnasal ethmoidectomy under endoscopical control. Rhinology 1981;19:7-15.
- Liberati A, Altman DG, Tetzlaff J, et al. The PRISMA statement for reporting systematic reviews and meta-analyses of studies that evaluate health care interventions: explanation and elaboration. *PLoS medicine* 2009;6:e1000100.
- Hegazy HM, Carrau RL, Snyderman CH, et al. Transnasal endoscopic repair of cerebrospinal fluid rhinorrhea: a meta-analysis. *Laryngoscope* 2000;110:1166-1172.
- Chaaban MR, Illing E, Riley KO, et al. Spontaneous cerebrospinal fluid leak repair: a five-year prospective evaluation. *Laryngoscope* 2014;124: 70-75.
- LeVay AJ, Kveton JF. Relationship between obesity, obstructive sleep apnea, and spontaneous cerebrospinal fluid otorrhea. *Laryngoscope* 2008;118:275-278.
- Nelson RF, Roche JP, Gantz BJ, et al. Middle Cranial Fossa (MCF) approach without the use of lumbar drain for the management of spontaneous cerebral spinal Fluid (CSF) Leaks. Otol Neurotol 2016;37: 1625-1629.
- Kutz JW, Jr, Husain IA, Isaacson B, et al. Management of spontaneous cerebrospinal fluid otorrhea. *Laryngoscope* 2008;118:2195–2199.
- Schlosser RJ, Bolger WE. Spontaneous nasal cerebrospinal fluid leaks and empty sella syndrome: a clinical association. Am J Rhinol 2003;17: 91-96.
- Woodworth BA, Prince A, Chiu AG, et al. Spontaneous CSF leaks: a paradigm for definitive repair and management of intracranial hypertension. *Otolaryngol Head Neck Surg* 2008;138:715-720.
- Purkey MT, Woodworth BA, Hahn S, et al. Endoscopic repair of supraorbital ethmoid cerebrospinal fluid leaks. ORL 2009;71:93–98.

- 15. Leonetti JP, Marzo S, Anderson D, et al. Spontaneous transtemporal CSF leakage: a study of 51 cases. Ear Nose Throat J 2005;84:700,702-704.706
- 16. Forer B, Sethi DS. Endoscopic repair of cerebrospinal fluid leaks in the lateral sphenoid sinus recess. J Neurosurg 2010;112:444-448
- 17. Sarkar A, Sharma N. Spontaneous CSF rhinorrhea our experience. Indian J Otolaryngol Head Neck Surg 2016;68:126–129.
- 18. Kveton JF, Coelho DH. Hydroxyapatite cement in temporal bone surgery: a 10 year experience. Laryngoscope 2004;114:33–37.
- 19. Nadaraja GS, Gurgel RK, Fischbein NJ, et al. Radiographic evaluation of the tegmen in patients with superior semicircular canal dehiscence. Otol Neurotol 2012;33:1245-1250.
- 20. Allen KP, Perez CL, Isaacson B, et al. Superior semicircular canal dehiscence in patients with spontaneous cerebrospinal fluid otorrhea. Otolar-yngol Head Neck Surg 2012;147:1120-1124.
- 21. Albu S, Emanuelli E, Trombitas V, et al. Effectiveness of lumbar drains on recurrence rates in endoscopic surgery of cerebrospinal fluid leaks. Am J Rhinol Allergy 2013;27:e190-e194.
- 22. Ransom ER, Palmer JN, Kennedy DW, et al. Assessing risk/benefit of lumbar drain use for endoscopic skull-base surgery. Int Forum Allergy Rhinol 2011;1:173-177
- 23. Ziade G, Hamdan AL, Homsi MT, et al. Spontaneous transethmoidal meningoceles in adults: case series with emphasis on surgical management. Scientific World J 2016;2016:3238297.
- 24. Keerl R, Weber RK, Draf W, et al. Use of sodium fluorescein solution for detection of cerebrospinal fluid fistulas: an analysis of 420 administrations and reported complications in Europe and the United States. Laryngoscope 2004;114:266–272.
  25. Schlosser RJ, Wilensky EM, Grady MS, et al. Cerebrospinal fluid pressure
- monitoring after repair of cerebrospinal fluid leaks. Otolaryngol Head Neck Surg 2004;130:443-448.
- 26. Brainard L, Chen DA, Aziz KM, et al. Association of benign intracranial hypertension and spontaneous encephalocele with cerebrospinal fluid leak. Otol Neurotol 2012;33:1621-1624.
- 27. Kenning TJ, Willcox TO, Artz GJ, et al. Surgical management of temporal meningoencephaloceles, cerebrospinal fluid leaks, and intracranial hypertension: treatment paradigm and outcomes. Neurosurg Focus 2012;32:E6.
- 28. Vivas EX, McCall A, Raz Y, et al. ICP, BMI, surgical repair, and CSF diversion in patients presenting with spontaneous CSF otorrhea. Otol Neurotol 2014;35:344-347.
- 29. Maira G, Anile C, Cioni B, et al. Relationships between intracranial pressure and diurnal prolactin secretion in primary empty sella. Neuroendo-
- crinology 1984;38:102–107.
  30. Flegal KM, Carroll MD, Ogden CL, et al. Prevalence and trends in obesity among US adults, 1999–2000. JAMA 2002;288:1723–1727.
- 31. Flegal KM, Kruszon-Moran D, Carroll MD, et al. Trends in obesity among adults in the United States, 2005 to 2014. JAMA 2016;315:2284-2291.
- Ogden CL, Carroll MD, Kit BK, et al. Prevalence of childhood and adult obesity in the United States, 2011-2012. JAMA 2014;311:806–814.
   Aaron G, Doyle J, Vaphiades MS, et al. Increased intracranial pressure in
- spontaneous CSF leak patients is not associated with papilledema. Oto-
- laryngol Head Neck Surg 2014;151:1061–1066. 34. Jennum P, Borgesen SE. Intracranial pressure and obstructive sleep apnea. Chest 1989;95:279–283.
- 35. Hadad G, Bassagasteguy L, Carrau RL, et al. A novel reconstructive technique after endoscopic expanded endonasal approaches: vascular pedicle nasoseptal flap. Laryngoscope 2006;116:1882-1886.
- 36. Lopatin AS, Kapitanov DN, Potapov AA. Endonasal endoscopic repair of spontaneous cerebrospinal fluid leaks. Arch Otolaryngol Head Neck Surg 2003;129:859-863.
- 37. Tosun F, Carrau RL, Snyderman CH, et al. Endonasal endoscopic repair of cerebrospinal fluid leaks of the sphenoid sinus. Arch Otolaryngol Head Neck Surg 2003;129:576-580.
- 38. Zuckerman J, Stankiewicz JA, Chow JM. Long-term outcomes of endoscopic repair of cerebrospinal fluid leaks and meningoencephaloceles. Am J Rhinol 2005;19:582-587.
- 39. Silva LR, Santos RP, Zymberg ST. Endoscopic endonasal approach for cerebrospinal fluid fistulae. MIN 2006;49:88-92.
- 40. Basu D, Haughey BH, Hartman JM. Determinants of success in endoscopic cerebrospinal fluid leak repair. Otolaryngol Head Neck Surg 2006;135: 769–773.

- 41. Singh R, Hazarika P, Nayak DR, et al. Endoscopic repair of cerebrospinal fluid rhinorrhea - Manipal experience. Indian J Otolaryngol Head Neck Surg 2009;61:14-18.
- 42. Banks CA, Palmer JN, Chiu AG, et al. Endoscopic closure of CSF rhinorrhea: 193 cases over 21 years. Otolaryngol Head Neck Surg 2009;140: 826-833.
- 43. Alameda YA, Busquets JM, Portela JC. Anterior skull base cerebrospinal fluid fistulas in Puerto Rico: treatment and outcome. Boletin de la Asociacion Medica de Puerto Rico 2009;101:29-33.
- 44. Seth R, Rajasekaran K, 3rd, Luong A, et al Spontaneous CSF leaks: factors predictive of additional interventions. Laryngoscope 2010;120:2141-2146.
- 45. Giannetti AV, de Morais Silva Santiago AP, Becker HM, et al. Comparative study between primary spontaneous cerebrospinal fluid fistula and late traumatic fistula. *Otolaryngol Head Neck Surg* 2011;144:463–468.
- 46. Caballero N, Bhalla V, Stankiewicz JA, et al. Effect of lumbar drain placement on recurrence of cerebrospinal rhinorrhea after endoscopic repair. Int Forum Allergy Rhinol 2012;2:222–226. 47. Kirtane MV, Lall A, Chavan K, et al. Endoscopic repair of lateral sphenoid
- recess cerebrospinal fluid leaks. Indian J Otolaryngol Head Neck Surg 2012;64:188-192.
- 48. Deenadayal DS, Vidyasagar D, Naveen Kumar M, et al Spontaneous CSF rhinorrhea our experience. Indian J Otolaryngol Head Neck Surg 2013; 65:271-275.
- 49. Virk JS, Elmiyeh B, Saleh HA. Endoscopic management of cerebrospinal fluid rhinorrhea: the charing cross experience. J Neurol Surg Part B Skull Base 2013;74:61-67
- 50. Elmorsy SM, Khafagy YW. Endoscopic management of spontaneous CSF rhinorrhea with septal graft and middle turbinate rotational flap technique: a review of 31 cases. Ear Nose Throat J 2014;93:E14–E19. 51. Fyrmpas G, Konstantinidis I, Selviaridis P, et al. Management of sponta-
- neous cerebrospinal fluid leaks of the sphenoid sinus: our experience. J Laryngol Otol 2014;128:797-802.
- 52. Sannareddy RR, Rambabu K, Kumar VE, et al. Endoscopic management of CSF rhinorrhea. *Neurology India* 2014;62:532–539. 53. Lieberman SM, Chen S, Jethanamest D, et al. Spontaneous CSF rhinor-
- rhea: prevalence of multiple simultaneous skull base defects. Am J Rhinol Allergy 2015;29:77-81.
- 54. Emanuelli E, Milanese L, Rossetto M, et al. The endoscopic endonasal approach for cerebrospinal fluid leak repair in the elderly. *Clin Neurol Neurosurg* 2015;132:21-25.
- 55. Martinez-Capoccioni G, Serramito-Garcia R, Huertas-Pardo B, et al. Spontaneous cerebrospinal fluid leaks in the anterior skull base: a surgical challenge. J Laryngol Otol 2015;129:358-364.
- 56. Pagella F, Pusateri A, Matti E, et al. Endoscopic management of spontane-ous clival cerebrospinal fluid leaks: case series and literature review. World Neurosurg 2016;86:470–477.
- 57. Nix P, Tyagi A, Phillips N. Retrospective analysis of anterior skull base CSF leaks and endoscopic repairs at Leeds. Br J Neurosurg 2016;30: 422-426
- Kljajic V.
   Kljajic V, Vulekovic P, Vlaski L, et al. Endoscopic repair of cerebrospinal fluid rhinorrhea. Braz J Otorhinolaryngol 2016.
- 59. Gacek RR, Gacek MR, Tart R. Adult spontaneous cerebrospinal fluid otorrhea: diagnosis and management. Am J Otology 1999;20:770-776.
- 60. Brown NE, Grundfast KM, Jabre A, et al. Diagnosis and management of spontaneous cerebrospinal fluid-middle ear effusion and otorrhea. Laryngoscope 2004;114:800-805.
- 61. Gubbels SP, Selden NR, Delashaw JB, Jr, et al. Spontaneous middle fossa encephalocele and cerebrospinal fluid leakage: diagnosis and manage ment. Otol Neurotol 2007;28:1131-1139.
- Kari E, Mattox DE. Transtemporal management of temporal bone ence-phaloceles and CSF leaks: review of 56 consecutive patients. Acta Otolaryngol 2011;131:391-394.
- 63. Oliaei S, Mahboubi H, Djalilian HR. Transmastoid approach to temporal bone cerebrospinal fluid leaks. Am J Otolaryngol 2012;33:556–561.
  64. Stucken EZ, Selesnick SH, Brown KD. The role of obesity in spontaneous tem-
- poral bone encephaloceles and CSF leak. Otol Neurotol 2012;33:1412-1417.
- 65. Kim L, Wisely CE, Dodson EE. Transmastoid approach to spontaneous temporal bone cerebrospinal fluid leaks: hearing improvement and success of repair. Otolaryngol Head Neck Surg 2014;150:472–478. 66. Stevens SM, Rizk HG, McIlwain WR, et al. Association between lateral
- skull base thickness and surgical outcomes in spontaneous CSF otor-rhea. Otolaryngol Head Neck Surg 2016;154:707-714.