



King's Research Portal

DOI:

[10.1007/s00259-017-3926-7](https://doi.org/10.1007/s00259-017-3926-7)

Document Version

Publisher's PDF, also known as Version of record

[Link to publication record in King's Research Portal](#)

Citation for published version (APA):

Cook, G. J. R., Azad, G. K., Taylor, B. P., Lee, E., Morrison, M. S., Hughes, S., ... Goh, V. (2018). Imaging v3 integrin expression in skeletal metastases with 99mTc-maraciclalide Single-Photon Emission Computed Tomography: Detection and therapy response assessment. *European journal of nuclear medicine and molecular imaging*. DOI: 10.1007/s00259-017-3926-7

Citing this paper

Please note that where the full-text provided on King's Research Portal is the Author Accepted Manuscript or Post-Print version this may differ from the final Published version. If citing, it is advised that you check and use the publisher's definitive version for pagination, volume/issue, and date of publication details. And where the final published version is provided on the Research Portal, if citing you are again advised to check the publisher's website for any subsequent corrections.

General rights

Copyright and moral rights for the publications made accessible in the Research Portal are retained by the authors and/or other copyright owners and it is a condition of accessing publications that users recognize and abide by the legal requirements associated with these rights.

- Users may download and print one copy of any publication from the Research Portal for the purpose of private study or research.
- You may not further distribute the material or use it for any profit-making activity or commercial gain
- You may freely distribute the URL identifying the publication in the Research Portal

Take down policy

If you believe that this document breaches copyright please contact librarypure@kcl.ac.uk providing details, and we will remove access to the work immediately and investigate your claim.



Imaging $\alpha_v\beta_3$ integrin expression in skeletal metastases with ^{99m}Tc -maraciclalide single-photon emission computed tomography: detection and therapy response assessment

Gary J. R. Cook^{1,2} · Gurdip K. Azad¹ · Benjamin P. Taylor³ · Eugene Lee² · Matthew S. Morrison⁴ · Simon Hughes³ · Stephen Morris³ · Sarah Rudman³ · Simon Chowdhury³ · Vicky Goh¹

Received: 10 October 2017 / Accepted: 27 December 2017
© The Author(s) 2018. This article is an open access publication

Abstract

Purpose Osteoclast activity is an important factor in the pathogenesis of skeletal metastases and is a potential therapeutic target. This study aimed to determine if selective uptake of ^{99m}Tc -maraciclalide, a radiopharmaceutical targeting $\alpha_v\beta_3$ integrin, occurs in prostate cancer (PCa) bone metastases and to observe the changes following systemic therapy.

Methods The study group comprised 17 men with bone-predominant metastatic PCa who underwent whole-body planar and single-photon emission computed tomography/computed tomography (SPECT/CT) imaging with ^{99m}Tc -maraciclalide before ($n = 17$) and 12 weeks after ($n = 11$) starting treatment with abiraterone. Tumour to normal bone (T:N) ratios, tumour to muscle (T:M) ratios and CT Hounsfield units (HU) were measured in up to five target metastases in each subject. An oncologist blinded to study scans assessed clinical responses up to 24 weeks using conventional criteria.

Results Before treatment, metastases showed specific ^{99m}Tc -maraciclalide accumulation (mean planar T:N and T:M ratios 1.43 and 3.06; SPECT T:N and T:M ratios 3.1 and 5.19, respectively). Baseline sclerotic lesions (389–740 HU) showed lower T:M ratios (4.22 vs. 7.04, $p = 0.02$) than less sclerotic/lytic lesions (46–381 HU). Patients with progressive disease (PD; $n = 5$) showed increased planar T:N and T:M ratios (0.29 and 12.1%, respectively) and SPECT T:N and T:M ratios (11.9 and 20.2%, respectively). Patients without progression showed decreased planar T:N and T:M ratios (0.27 and −8.0%, $p = 1.0$ and 0.044, respectively) and SPECT T:N and T:M ratios (−21.9, and −27.2%, $p = 0.3$ and 0.036, respectively). The percentage change in CT HU was inversely correlated with the percentage change in SPECT T:M ratios ($r = -0.59$, $p = 0.006$).

Conclusions ^{99m}Tc -maraciclalide accumulates in PCa bone metastases in keeping with increased $\alpha_v\beta_3$ integrin expression. Greater activity in metastases with lower CT density suggests that uptake is related to osteoclast activity. Changes in planar and SPECT T:M ratios after 12 weeks of treatment differed between patients with and without PD and ^{99m}Tc -maraciclalide imaging may be a potential method for assessing early response.

Keywords Prostate cancer · Bone metastases · ^{99m}Tc -Maraciclalide · Osteoclast

Introduction

Skeletal metastases are common in patients with prostate cancer (PCa) and are associated with significant morbidity and skeletal-related events [1]. However, effective systemic treatment is available leading to improvements in overall survival of several months to years [2]. This is longer than in most other types of cancer that have metastasized to the skeleton, and the management of PCa bone metastases therefore has a significant impact on healthcare resources [3]. It is recognized that conventional imaging, including ^{99m}Tc -diphosphonate bone scintigraphy or computed tomography (CT), is poor at determining treatment response

✉ Gary J. R. Cook
gary.cook@kcl.ac.uk

¹ Cancer Imaging Department, School of Biomedical Engineering and Imaging Sciences, King's College London, London, UK

² Nuclear Medicine Department, Guy's and St Thomas' Hospitals NHS Trust, London, UK

³ Uro-oncology Department, Guy's and St Thomas' Hospitals NHS Trust, London, UK

⁴ GE Healthcare, Medical Diagnostics, The Grove Centre, Amersham, UK

or nonresponse at an early time point when patients can undergo therapeutic transition to second-line therapy that may be more effective, and can be saved from side effects of ineffective treatments [4, 5].

Whilst bone metastases from PCa are predominantly osteoblastic in nature, leading to sclerotic radiological morphology, it is known that they also demonstrate increased osteoclast activity that may be a major contributor to morbidity (e.g. pathological fracture) and which may be a therapeutic target for drugs including RANK ligand inhibitors (e.g. denosumab) and osteoclast inhibitors (e.g. bisphosphonates), that can decrease skeletal-related events [2]. Osteoclast activity is therefore a relevant process in the pathophysiology of bone metastases and may provide a useful target for detection and response assessment by imaging probes. Osteoclasts express higher levels of the $\alpha_v\beta_3$ integrin than any other cell types in the body [6] and this integrin heterodimer is involved in the adhesion of osteoclasts to the bone matrix [7]. It strongly binds the Arg-Gly-Asp (RGD) motif, which when radiolabelled, has been used to successfully image $\alpha_v\beta_3$ integrin expression related to osteoclast activity in animal models [8, 9]. ^{99m}Tc -Maraciclalide (^{99m}Tc -NC100692) is a cyclic peptide with a RGD binding site with high affinity for the $\alpha_v\beta_3$ integrin in vitro and in vivo, and has been investigated for detection of $\alpha_v\beta_3$ integrin overexpression in angiogenesis [10, 11].

In this study our hypotheses were that ^{99m}Tc -maraciclalide specifically accumulates in PCa bone metastases and that changes in uptake correlate with treatment response to systemic therapy. Our aims were to measure uptake of ^{99m}Tc -maraciclalide in patients with de-novo or progressive bone metastases from PCa, to correlate uptake and changes in uptake with CT density (Hounsfield units, HU), as a surrogate for the underlying osteoblastic and osteoclastic activity, and to determine if changes in uptake at 12 weeks could act as a marker of treatment response.

Materials and methods

The study group comprised 17 consecutive men (mean age 73.4 years) with de-novo or progressive bone-predominant metastatic PCa scheduled for treatment with abiraterone. Informed consent was obtained from all individual participants included in the study. Ethical and radiation committee (ARSAC) approvals were obtained for the study. Six patients did not undergo 12-week imaging, in two due to patient choice and in four due to lack of tracer availability. In 11 patients who had follow-up ^{99m}Tc -maraciclalide imaging at 12 weeks, a clinical oncologist blinded to the ^{99m}Tc -maraciclalide imaging defined the clinical response to abiraterone using conventional clinical (including pain score), biochemical (prostate-specific antigen, alkaline phosphatase) and imaging results (CT and

bone scan) up to 24 weeks after the start of therapy. Clinical response was recorded as progressive disease (PD) or non-PD, i.e. stable disease, partial response or complete response.

Patients underwent whole-body planar scintigraphy 45 min after injection of 740 MBq ^{99m}Tc -maraciclalide using a dual-headed gamma camera (Philips, Cleveland, OH) with low-energy high-resolution collimators and a 20% energy window centred on 140 keV, before and 12 weeks after starting abiraterone. An additional single-photon emission CT/CT (SPECT/CT) scan of a target lesion was then acquired. The acquisition parameters for the SPECT component were 20 s/frame and 128 projections over 360° and the images were reconstructed with an ordered subsets expectation maximization algorithm with five iterations over eight subsets. The acquisition parameters for the CT component were 100 mAs/slice, 120 kV, pitch 1.188 and rotation time 0.75 s.

Regions of interest (ROI) were drawn manually around up to five target lesions per patient on anterior and posterior planar scans to calculate the geometric mean activity. If a lesion could only be visualized on either the anterior or the posterior view, then only this ROI was used for subsequent analysis. A contralateral ROI of the same area was placed over a normal area of bone and if the lesion was in the midline, e.g. the spine, then the nearest normal midline vertebra was used to define an area of normal skeletal uptake. A tumour to normal bone (T:N) ratio was calculated for each metastasis. ROIs were also placed over muscle in the right lateral thigh to calculate a geometric mean muscle activity and hence a tumour to muscle (T:M) ratio. For SPECT imaging T:N and T:M ratios were calculated for each of the five lesions within the field of view with counts averaged for all the slices in which tumour activity was visible. For muscle activity the erector spinae muscle was used when the lateral thigh was not in the field of view. The same lesions were analysed in the 11 patients who had 12-week scans and the mean percentage change in each ^{99m}Tc -maraciclalide uptake ratio was also recorded. Mean CT HU were recorded for each lesion on the corresponding CT component of the SPECT/CT acquisition on pretreatment and 12-week scans. No attempt was made to measure an index of global skeletal involvement as previously reported for bone scintigraphy [12], as planar T:N ratios and normal skeletal uptake are lower than those from standard bone scintigraphy, precluding this approach.

Changes in uptake ratios were compared between patients with clinical PD and those with non-PD and the significance of differences in uptake ratios and in percentage change in uptake ratios between those below and above the median baseline CT HU value and between those below and above the median percentage change in CT HU, respectively, were evaluated using Student's *t* test or the Mann-Whitney *U* test depending on whether or not the data were normally distributed as tested by the Shapiro-Wilk test. Spearman's test was used to determine correlations between percentage change in CT HU and percentage change in ^{99m}Tc -maraciclalide uptake.

Statistical tests were performed with IBM SPSS Statistics, version 24.

Results

In the 11 patients who underwent baseline and 12-week imaging, the clinical reference standard indicated PD in five patients and non-PD in six patients (stable disease in five, treatment response in one). There was no significant difference in percentage change in serum calcium or alkaline phosphatase levels between those with PD (2.4% and 23.6%, respectively) and those with non-PD (−0.7% and 10.4%, respectively). Metastatic bone lesions showed accumulation of ^{99m}Tc -maraciclalide with mean planar

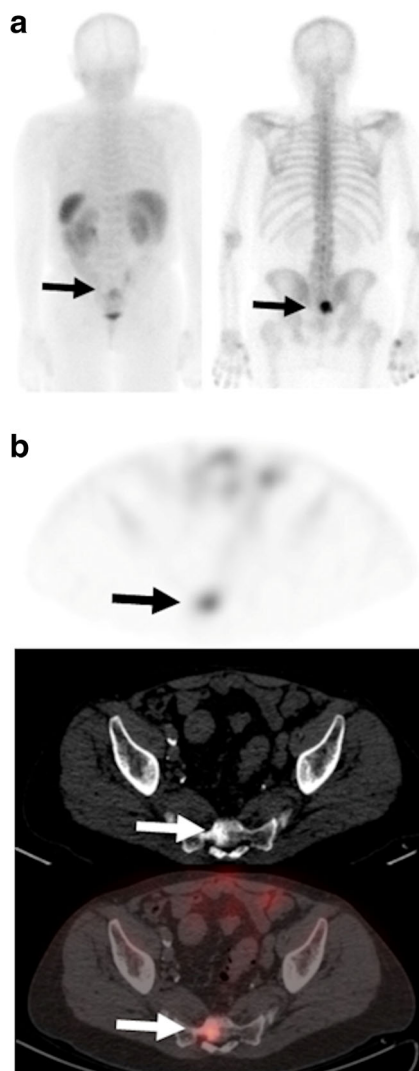

Fig. 1 **a** ^{99m}Tc -maraciclalide posterior planar image (left) shows uptake in a sacral metastasis (arrows; T:N ratio 1.81, T:M ratio 4.79) that is also demonstrated on the ^{99m}Tc -methylene diphosphonate bone scan (right). **b** ^{99m}Tc -maraciclalide uptake is visible on the axial SPECT image (top) and the fused SPECT/CT image (bottom; T:N ratio 8.0, T:M ratio 10.0), and is visible on the CT bone windows (centre; HU = 381)

T:N and T:M ratios of 1.43 (± 0.27) and 3.06 (± 0.83), respectively, and SPECT T:N and T:M ratios of 3.1 (± 1.7) and 5.19 (± 2.77), respectively, before treatment in the 17 patients (Fig. 1). In these scans, the most sclerotic lesions (389–740 HU, mean 583 HU) showed lower ^{99m}Tc -maraciclalide T:M ratios (4.22 vs. 7.04, $p = 0.02$) than the less sclerotic or lytic lesions (46–381 HU, mean 223 HU; Fig. 2).

Five patients with PD showed a mean percentage increase in planar T:N and T:M ratios and SPECT T:N and T:M ratios (0.29, 12.1, 11.9 and 20.2%, respectively) whereas six patients with non-PD showed no change or a reduction in T:M ratios (0.27, −8.0, −21.9, −27.2%, respectively; Fig. 3). Changes in planar and SPECT T:M ratios were significantly different between patients with PD and those with non-PD ($p = 0.044$ and 0.036, respectively) whereas changes in T:N ratios were not significantly different ($p = 1.0$ and 0.3, respectively). Percentage change in CT HU in individual lesions between baseline and 12 weeks showed an inverse correlation with percentage change in SPECT T:M ratios ($r = -0.59$, $p = 0.006$). Percentage change in SPECT T:M ratios in lesions with an increase in CT HU (5.8% to 290.9%) were significantly different from those with a decrease in CT HU (−7.9 to −67.1%) with median percentage changes of −30.9% and 3.9%, respectively ($p = 0.016$).

Discussion

This study showed that ^{99m}Tc -maraciclalide, a tracer that is known to target the $\alpha_v\beta_3$ integrin [10], specifically

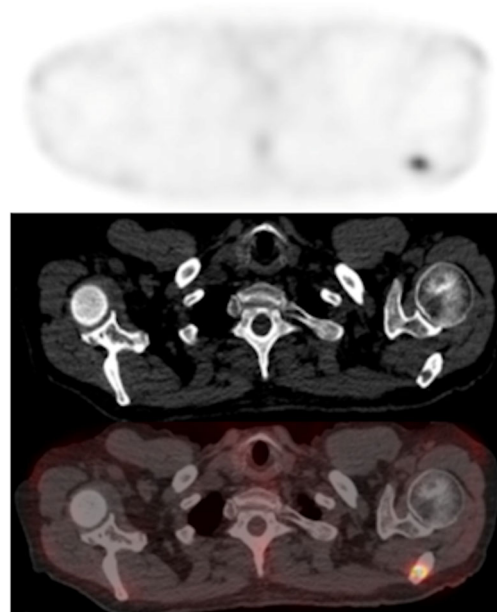

Fig. 2 Axial SPECT image (top) and axial fused SPECT/CT image (bottom) show ^{99m}Tc -maraciclalide uptake in a left scapula metastasis (T:N ratio 8.25, T:M ratio 5.91) that appears lytic on the CT image (centre; HU = 46)

Fig. 3 Fused axial SPECT/CT image (*top left*), CT image (*bottom left*), axial SPECT image (*top right*) and coronal maximum intensity image (*bottom right*) show a sternal lesion in a patient with a treatment response: **a** before treatment (T:N ratio 8.66, T:M ratio 11.97, HU = 155), **b** 12 weeks after starting treatment (T:N ratio 4.42, T:M ratio 5.18, HU = 413)



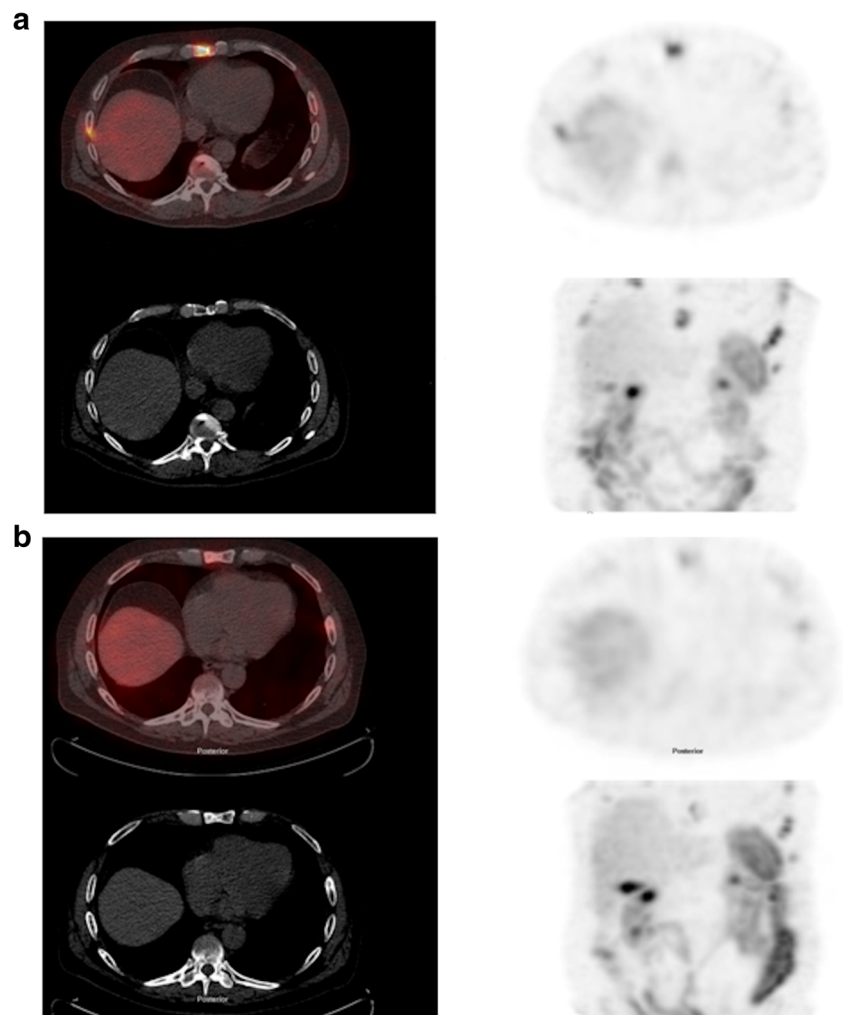

accumulates in metastatic bone lesions in patients with PCa. The uptake of ^{99m}Tc -maraciclalide (SPECT T:M ratio) was higher in the untreated lowest density bone metastases than in those with higher density, as measured by CT HU, suggesting that uptake is related to the degree of osteoclast activity. Previous in vitro experiments with an alternative positron emission tomography (PET) $\alpha_v\beta_3$ integrin targeting tracer, ^{64}Cu -CB-TE2A-c(RGDyK), have shown specific uptake in osteoclasts and a correlation with osteoclast numbers in a mouse model of parathyroid hormone-induced osteolysis in the calvaria [8]. Similarly, the same PET tracer has shown specific uptake in a mouse model of osteolytic bone metastases [9], and a different PET tracer, ^{68}Ga -DOTA-E-[c(RGDfK)]₂, has shown specific accumulation in a rat model of breast cancer bone metastasis [13]. In humans, a different ^{99m}Tc -RGD tracer (^{99m}Tc -3PRGD2) has been shown to detect bone metastases from lung cancer with high sensitivity and with better specificity than ^{99m}Tc -methylene diphosphonate scintigraphy [14]. A PET tracer, ^{18}F -galacto-RGD, has been found to accumulate in metastatic PCa with a T:M ratio of 2.8 ± 1.3 leading to the detection of 58 out of 74 metastases in 12 patients [15].

In our study, patients who had clinical PD by 24 weeks showed significantly different percentage changes in planar and SPECT T:M ratios at 12 weeks (12.1% and 20.2% increases, respectively) compared with those with non-PD (−8.0% and −27.2% decreases, $p = 0.044$ and 0.036, respectively) suggesting that ^{99m}Tc -maraciclalide may be useful for determining early treatment response. A difference in percentage change in ^{99m}Tc -maraciclalide uptake (SPECT T:M ratio) was also seen between lesions that showed an increase in CT HU and those that showed a decrease ($p = 0.016$), and the inverse correlation also suggests that ^{99m}Tc -maraciclalide activity may be related to underlying changes in the bone microenvironment following treatment, including changes in osteoclast activity. These data are supported by the previously mentioned preclinical study of osteolytic metastases in a transgenic mouse model that showed reductions in uptake of ^{64}Cu -CB-TE2A-c(RGDyK) following treatment with an osteoclast inhibitor, the bisphosphonate zoledronate [9]. Human skeletal diseases that are known to exhibit greater osteoclast activity than PCa, such as multiple

myeloma [16] or periprosthetic osteolysis [17], would provide relevant clinical models to further test this hypothesis.

The main limitation of this study is that we had no direct measurement of the proportion of uptake of ^{99m}Tc -maraciclalide that was specific to osteoclast activity or what degree of uptake may have been tumour-specific or endothelial/angiogenesis-specific. Indeed it is known that PCa cell lines derived from bone metastases express the $\alpha_v\beta_3$ integrin [18] and we cannot exclude an effect on baseline measurements from previous therapy in the subset of our patients recruited with PD following previous treatment. Nevertheless, the inverse correlations we observed with CT density measured in HUs that is known to be related to osteoclastic and osteoblastic phenotypes before treatment and, in particular, the changes with treatment, support the hypothesis that ^{99m}Tc -maraciclalide uptake is related to osteoclast activity through targeting the $\alpha_v\beta_3$ integrin. Planar T:N and T:M ratios are prone to greater measurement error than SPECT ratios but the planar ratios are nevertheless of interest in this first study of ^{99m}Tc -maraciclalide imaging of skeletal metastases in PCa in providing a quantitative description of uptake and a comparator for future studies. Secondly, abiraterone is not known to have a direct anti-osteoclastic effect and it is likely that the changes in ^{99m}Tc -maraciclalide uptake we observed in bone metastases were in part the result of a secondary downstream reduction in osteoclast activity following the antitumour action of abiraterone caused by inhibition of androgen synthesis [19].

Conclusions

^{99m}Tc -maraciclalide accumulates in bone metastases from PCa in keeping with increased expression of $\alpha_v\beta_3$ integrin, and shows an inverse correlation with CT density, suggesting a relationship with osteoclast activity. In addition, changes in ^{99m}Tc -maraciclalide uptake after 12 weeks of systemic therapy with abiraterone differ between patients with subsequent PD and non-PD and this may therefore be a potential method for predicting clinical response that deserves further study.

Acknowledgements The authors acknowledge financial support from the King's College London/University College London Comprehensive Cancer Imaging Centres funded by Cancer Research UK and the Engineering and Physical Sciences Research Council in association with the Medical Research Council and the Department of Health, the Wellcome Trust EPSRC Centre for Medical Engineering at King's College London and Prostate Cancer UK, and the support of the National Institute of Health Research Clinical Research Network. The tracer was supplied by GE Healthcare Ltd. (UK).

Funding This study was financially supported by the King's College London/University College London Comprehensive Cancer Imaging Centres funded by Cancer Research UK and the Engineering and Physical Sciences Research Council in association with the Medical

Research Council and the Department of Health (C1519/A16463) and Prostate Cancer UK (PA12-04) and was supported by the National Institute of Health Research Clinical Research Network (NIHR CRN).

Compliance with ethical standards

Conflicts of interest None.

Ethical approval All procedures performed in studies involving human participants were in accordance with the ethical standards of the institutional and/or national research committee and with the principles of the 1964 Declaration of Helsinki and its later amendments or comparable ethical standards.

Informed consent Informed consent was obtained from all individual participants included in the study.

Open Access This article is distributed under the terms of the Creative Commons Attribution 4.0 International License (<http://creativecommons.org/licenses/by/4.0/>), which permits unrestricted use, distribution, and reproduction in any medium, provided you give appropriate credit to the original author(s) and the source, provide a link to the Creative Commons license, and indicate if changes were made.

References

- Halabi S, Kelly WK, Ma H, Zhou H, Solomon NC, et al. Meta-analysis evaluating the impact of site of metastasis on overall survival in men with castration-resistant prostate cancer. *J Clin Oncol*. 2016;34:1652–9.
- Coleman RE. Bone cancer in 2011: prevention and treatment of bone metastases. *Nat Rev Clin Oncol*. 2011;9:76–8.
- Hoefeler H, Duran I, Hechmati G, Garzon Rodriguez C, Lüftner D, et al. Health resource utilization associated with skeletal-related events in patients with bone metastases: results from a multinational retrospective – prospective observational study – a cohort from 4 European countries. *J Bone Oncol*. 2014;3:40–8.
- Clamp A, Danson S, Nguyen H, Cole D, Clemons M. Assessment of therapeutic response in patients with metastatic bone disease. *Lancet Oncol*. 2004;5:607–16.
- Scher HI, Morris MJ, Stadler WM, Higano C, Basch E, Fizazi K, et al. Trial design and objectives for castration-resistant prostate cancer: updated recommendations from the Prostate Cancer Clinical Trials Working Group 3. *J Clin Oncol*. 2016;34:1402–18.
- Teitelbaum SL. Osteoclasts and integrins. *Ann N Y Acad Sci*. 2006;1068:95–9.
- Ross FP, Chappel J, Alvarez JI, Sander D, Butler WT, Farach-Carson MC, et al. Interactions between the bone matrix proteins osteopontin and bone sialoprotein and the osteoclast integrin $\alpha_v\beta_3$ potentiate bone resorption. *J Biol Chem*. 1993;268:9901–7.
- Sprague JE, Kitaura H, Zou W, Ye Y, Achilefu S, Weilbaecher KN, et al. Noninvasive imaging of osteoclasts in parathyroid hormone-induced osteolysis using a ^{64}Cu -labeled RGD peptide. *J Nucl Med*. 2007;48:311–8.
- Wadas TJ, Deng H, Sprague JE, Zheleznyak A, Weilbaecher KN, Anderson CJ. Targeting the $\alpha_v\beta_3$ integrin for small-animal PET/CT of osteolytic bone metastases. *J Nucl Med*. 2009;50:1873–80.
- Bach-Gansmo T, Danielsson R, Saracco A, Wilczek B, Bogsrud TV, Fangberget A, et al. Integrin receptor imaging of breast cancer: a proof-of-concept study to evaluate ^{99m}Tc -NC100692. *J Nucl Med*. 2006;47:1434–9.

11. Hua J, Dobrucki LW, Sadeghi MM, Zhang J, Bourke BN, Cavaliere P, et al. Noninvasive imaging of angiogenesis with a ^{99m}Tc -labeled peptide targeted at $\alpha v\beta 3$ integrin after murine hindlimb ischemia. *Circulation*. 2005;111:3255–60.
12. Imbriaco M, Larson SM, Yeung HW, Mawlawi OR, Erdi Y, Venkatraman ES, et al. A new parameter for measuring metastatic bone involvement by prostate cancer: the bone scan index. *Clin Cancer Res*. 1998;4:1765–72.
13. Mühlhausen U, Komljenovic D, Bretsch M, Leotta K, Eisenhut M, Semmler W, et al. A novel PET tracer for the imaging of $\alpha v\beta 3$ and $\alpha v\beta 5$ integrins in experimental breast cancer bone metastases. *Contrast Media Mol Imaging*. 2011;6:413–20.
14. Miao W, Zheng S, Dai H, Wang F, Jin X, Zhu Z, et al. Comparison of ^{99m}Tc -3PRGD2 integrin receptor imaging with ^{99m}Tc -MDP bone scan in diagnosis of bone metastasis in patients with lung cancer: a multicenter study. *PLoS One*. 2014;9:e111221.
15. Beer AJ, Schwarzenböck SM, Zantl N, Souvatzoglou M, Maurer T, Watzlowik P, et al. Non-invasive assessment of inter- and inpatient variability of integrin expression in metastasized prostate cancer by PET. *Oncotarget*. 2016;7:28151–9.
16. Galson DL, Silberman R, Roodman GD. Mechanisms of multiple myeloma bone disease. *Bonekey Rep*. 2012;1:135.
17. Purdue PE, Koulouvaris P, Potter HG, Nestor BJ, Sculco TP. The cellular and molecular biology of periprosthetic osteolysis. *Clin Orthop Relat Res*. 2007;454:251–61.
18. Putz E, Witter K, Offner S, Stosiek P, Zippelius A, Johnson J, et al. Phenotypic characteristics of cell lines derived from disseminated cancer cells in bone marrow of patients with solid epithelial tumors: establishment of working models for human micrometastases. *Cancer Res*. 1999;59:241–8.
19. Rehman Y, Rosenberg JE. Abiraterone acetate: oral androgen biosynthesis inhibitor for treatment of castration-resistant prostate cancer. *Drug Des Devel Ther*. 2012;6:13–8.