



## REVIEW ARTICLE Movement disorders with neuronal antibodies: syndromic approach, genetic parallels and pathophysiology

Bettina Balint,<sup>1,2,3</sup> Angela Vincent,<sup>3</sup> Hans-Michael Meinck,<sup>2</sup> Sarosh R. Irani<sup>3,\*</sup> and Kailash P. Bhatia<sup>1,\*</sup>

\*These authors contributed equally to this work.

Movement disorders are a prominent and common feature in many autoantibody-associated neurological diseases, a group of potentially treatable conditions that can mimic infectious, metabolic or neurodegenerative disease. Certain movement disorders are likely to associate with certain autoantibodies; for example, the characteristic dyskinesias, chorea and dystonia associated with NMDAR antibodies, stiff person spectrum disorders with GAD, glycine receptor, amphiphysin or DPPX antibodies, specific paroxysmal dystonias with LGI1 antibodies, and cerebellar ataxia with various anti-neuronal antibodies. There are also lessrecognized movement disorder presentations of antibody-related disease, and a considerable overlap between the clinical phenotypes and the associated antibody spectra. In this review, we first describe the antibodies associated with each syndrome, highlight distinctive clinical or radiological 'red flags', and suggest a syndromic approach based on the predominant movement disorder presentation, age, and associated features. We then examine the underlying immunopathophysiology, which may guide treatment decisions in these neuroimmunological disorders, and highlight the exceptional interface between neuronal antibodies and neurodegeneration, such as the tauopathy associated with IgLON5 antibodies. Moreover, we elaborate the emerging pathophysiological parallels between genetic movement disorders and immunological conditions, with proteins being either affected by mutations or targeted by autoantibodies. Hereditary hyperekplexia, for example, is caused by mutations of the alpha subunit of the glycine receptor leading to an infantile-onset disorder with exaggerated startle and stiffness, whereas antibodies targeting glycine receptors can induce acquired hyperekplexia. The spectrum of such immunological and genetic analogies also includes cerebellar ataxias and some encephalopathies. Lastly, we discuss how these pathophysiological considerations could reflect on possible future directions regarding antigen-specific immunotherapies or targeting the pathophysiological cascades downstream of the antibody effects.

- 1 Sobell Department of Motor Neuroscience and Movement Disorders UCL Institute of Neurology, Queen Square, London WC1N 3BG, UK
- 2 Department of Neurology, University Hospital, Heidelberg, Germany
- 3 Neuroimmunology Group, Nuffield Department of Clinical Neurosciences, John Radcliffe Hospital, Oxford, UK

Correspondence to: Bettina Balint, MD Sobell Department of Motor Neuroscience and Movement Disorders UCL Institute of Neurology Queen Square London WC1N 3BG UK E-mail: b.balint@ucl.ac.uk

Keywords: neuronal antibodies; movement disorders; chorea; parkinsonism; ataxia

Received March 1, 2017. Revised May 10, 2017. Accepted June 13, 2017. Advance Access publication September 25, 2017

© The Author (2017). Published by Oxford University Press on behalf of the Guarantors of Brain.

This is an Open Access article distributed under the terms of the Creative Commons Attribution License (http://creativecommons.org/licenses/by/4.0/), which permits unrestricted reuse, distribution, and reproduction in any medium, provided the original work is properly cited.

**Abbreviations:** OMS = opsoclonus-myoclonus syndrome; PANDAS = paediatric autoimmune neuropsychiatric disorders associated with streptococcal infections; RBD = REM sleep behaviour disorder; SPSD = stiff person spectrum disorders

### Introduction

Neuroimmunology is a rapidly evolving field, fuelled by the discovery of new autoantibodies and syndromes (Lancaster and Dalmau, 2012; Irani *et al.*, 2014). Movement disorders are a prominent and common feature in many autoantibody-mediated neurological diseases, with an expanding spectrum of autoantibodies, but there is a need to establish a phenomenological approach to guide categorization and diagnosis in clinical practice. Although these disorders were generally considered rare and precise prevalences are unknown, it has emerged that, for example, NMDAR antibodies are the most frequent single cause of encephalitis under the age of 30 years (Gable *et al.*, 2012).

These disorders can be encountered by general neurologists or movement disorders specialists alike and it is imperative not to miss these potentially treatable disorders, which can also be an alert to an occult neoplasia. An early diagnosis is important for the prognosis, yet many patients are misdiagnosed, or diagnosed late (Irani et al., 2013; Titulaer et al., 2013). With adequate treatment (immunosuppression or immunomodulation, tumour treatment as appropriate), many patients show a good recovery, although lasting deficits may occur (McKeon et al., 2013; Titulaer et al., 2013; Balint et al., 2014a). Often, prolonged and aggressive immunotherapies are required, which carry a risk of serious adverse effects (e.g. toxicity, infections) and significant expenditure to health systems. Hence, rapid recognition and improved therapies are urgently required.

In this review, we outline the spectrum of movement disorders related to neuronal autoantibodies, highlight useful pointers to these conditions, and present a syndromic approach to guide antibody testing. We also discuss the underlying pathophysiological mechanisms, the emerging parallels to genetic movement disorders, the interface between neuroimmunology and neurodegeneration, and conclude on future therapeutic perspectives.

### The clinical spectrum of movement disorders and neuronal antibodies

In movement disorders, the recognition of a characteristic clinical presentation, its phenomenological categorization, and syndromic associations guide the diagnostic work-up. In genetic movement disorders, for example, the plethora of new genes has prompted a phenotype-oriented algorithmic approach (Stamelou *et al.*, 2013; Balint and Bhatia, 2015).

A syndromic approach in this context has been to define movement disorders as either 'isolated', when occurring alone, or as 'combined' when there are associated features (Balint and Bhatia, 2015; Edwards *et al.*, 2016). This allows one to narrow down the differential diagnosis of a particular syndrome, and is necessary because one gene can cause different phenotypes and one phenotype may be caused by different genes.

The situation is similar in the growing number of neuronal autoantibody-associated diseases, where movement disorder may occur in isolation, or, more frequently, combined with other signs, ranging from gross encephalopathy with altered consciousness to more subtle findings like a neuropathy.

We propose an approach for immune-mediated disorders related to neuronal, glial, or ganglioside antibodies, based on the main movement disorder presentations and the concept of isolated versus combined presentations. First, we discuss the phenotypes and point out red flags for the differential diagnosis in order to distinguish them from degenerative, genetic or infectious diseases. Table 1 provides a summary and a reference for clinical practice to guide antibody testing: it allows one to select an antibody panel based on a movement disorder phenotype, age of onset, and the presence or absence of other neurological signs. Table 2 lists the antibodies together with their associated clinical spectra, and, where appropriate, tumour association. It also indicates relative frequencies, to allow assessments of relative pretest probabilities. The section 'Approach to antibody testing' highlights some considerations related to test methodology.

#### Chorea and dyskinesias

Chorea is characterized by brief, irregular, purposeless movements that unpredictably flit from one body part to another (Edwards *et al.*, 2016). Chorea occurs as the sole or main feature of various conditions, which may broadly be divided into inherited (most commonly Huntington's disease), and acquired causes, including autoimmune chorea. Sydenham's chorea and chorea in antiphospholipid syndrome or systemic lupus erythematosus are prime examples of the latter, but autoimmune chorea and dyskinesias also occur with a number of neuronal antibodies in children and adults (Table 1).

Distinct dyskinesias, which affect mainly the mouth and the limbs and persist in states of decreased responsiveness, are characteristic for the encephalitis associated with NMDAR antibodies (Dalmau *et al.*, 2008; Titulaer *et al.*, 2013). Of note, a similar picture with a prodromal phase with fever and headache, and evolution to neuropsychiatric disturbance with subsequent dysautonomia, mild orofacial

## Table I From syndrome to serology: different movement disorder presentations with the main associated neuronal, glial and ganglioside antibodies

Antibody target	Onset		Features		Clinical details
	Childhood	Adulthood	Isolated	Combined	
Chorea and dysk	inesia				
CV2/CRMP5		+		+	Typically combined with cognitive decline, neuropathy, optic neuritis, mye- litis; MRI: often FLAIR hyperintensities (white matter, basal ganglia, temporomesial)
Hu		+		+	Typically combined with gastrointestinal pseudoobstruction, sensorineuro- nal hearing loss; MRI: often FLAIR hyperintensities (white matter, basal ganglia, temporomesial)
CASPR2		+	+	+	Chorea preceding or combined with behavioural changes
LGII	+	+	+	+	Chorea preceding or combined with cognitive impairment and encephalo- pathy; typically in (later) adulthood
NMDAR	+	+	+	+	Chorea or characteristic orofacial and limb dyskinesias; truly isolated pre- sentations are rare, mostly combined with ataxia (in children), neurop-
Neurexin-3 $\alpha$		+		+	sychiatric symptoms, epilepsy, or other signs of encephalopathy Mild orofacial dyskinesia combined with encephalopathy with epilepsy, altered consciousness, memory deficits, psychomotor agitation
GABA <sub>A</sub> R	+	+	+	+	Chorea as part of an encephalopathic syndrome with epilepsy, behavioural or cognitive problems or reduced consciousness, can be combined with
D2R	+		+	+	ataxia or dystonia; MRI: frequent $T_2$ -weighted hyperintensities As part of encephalitis in children, or in 'Sydenham's chorea'
IgLON5	·	+	·	+	Combined with prominent sleep behaviour disorder and bulbar symptoms; possible additional features: cognitive decline, ataxia, dysautonomia, cen- tral hypoventilation, oculomotor disturbance
Dystonia					
CV2/CRMP5		+		+	Combined with other signs of encephalopathy
Ma2		+		+	Combined with other signs of encephalopathy
NMDAR	+	+	+	+	Combined with other signs of encephalopathy (e.g. behavioural changes, epilepsy); rarely, hemidystonia or dystonia of neck and larynx as the most prominent symptom in children and young adults
GABA <sub>A</sub> R	+	+		+	Dystonia as part of an encephalopathic syndrome with epilepsy, beha- vioural or cognitive problems or reduced consciousness, can be com- bined with ataxia or chorea; MRI: frequent T <sub>2</sub> -weighted hyperintensities
D2R Myoclonus	+			+	Combined with other signs of encephalopathy in children
LGII CASPR2		+ +		+	Combined with other signs of encephalopathy, important mimic of Creutzfeldt-Jakob disease Myoclonus affecting stance and gait, mainly in elderly males, combined with
DPPX	+	+		+	neuropsychiatric, cognitive or neuropathic symptoms Combined in a multifocal encephalopathy, red flag: gastrointestinal symp-
Neurexin-3α		+		+	toms (particularly diarrhoea) Combined with other signs of encephalopathy, resembling encephalitis with
Ri		+		+	NMDAR antibodies Adult paraneoplastic OMS <sup>a</sup>
Ma2		+		+	Adult paraneoplastic OMS <sup>a</sup>
Zic4		+		+	Adult paraneoplastic OMS <sup>a</sup>
Hu		+		+	Adult paraneoplastic OMS <sup>a</sup>
Yo		+		+	Adult paraneoplastic OMS <sup>a</sup>
CV2/CRMP5		+		+	Adult paraneoplastic OMS <sup>a</sup>
VGCC		+		+	Adult paraneoplastic OMS <sup>a</sup>
GAD		+		+	OMS <sup>a</sup> without underlying malignancy
		+		+	OMS <sup>a</sup> without underlying malignancy
GQIB	4	+			
NMDAR GABA <sub>A</sub> R	+ +	++		+ +	OMS <sup>a</sup> without underlying malignancy
					OMS <sup>a</sup> without underlying malignancy
DPPX	+	+		+	OMS <sup>a</sup> without underlying malignancy
GABA <sub>B</sub> R	+	+		+	Paediatric and adult cases of OMS
GlyR Barkinsonism	+	+		+	Myoclonus typically as part of $\rightarrow$ combined SPSD, rarely in $OMS^a$
Parkinsonism					Vany many combined with other sime of successful and the shift
D2R	+	+		+	Vary rare: combined with other signs of encephalopathy, in children
NMDAR	+	+		+	Combined with other signs of encephalopathy
LGII		+		+	Combined with other signs of encephalopathy

(continued)

#### Table | Continued

Antibody target	Onset		Features		Clinical details
	Childhood	Adulthood	Isolated	Combined	
CRMP5		+		+	Combined with other signs of encephalopathy
Ri		+		+	Combined with other signs of encephalopathy
DPPX		+		+	Combined with other signs of encephalopathy
Ma2		+		+	Subacute parkinsonism / PSP phenotype with supranuclear gaze palsy (vertical > horizontal) and constant eye closure resembling apraxia of lid opening, combined with additional signs of limbic, diencephalic or brainstem encephalitis, myelopathy or radiculoplexopathy; red flags: hypothalamic-pituitary endocrine dysfunction, weight gain, prominent sleep disorders; MRI: $T_2$ hyperintensities of pons, midbrain, thalamus, basal ganglia, cerebellar peduncles, hypothalamus, amygdala, or temporal lobe; sometimes only atrophy or no abnormalities
IgLON5		+		+	Combined with prominent sleep behaviour disorder and bulbar symptoms; possible additional features: gait instability and supranuclear gaze palsy (PSP phenotype); other oculomotor disturbance, cognitive decline, dys- autonomia, central
Ataxia					
GAD	+	+	+	+	Isolated or combined with SPSD, focal epilepsy, limbic encephalitis; often preceding episodes of brainstem or cerebellar dysfunction; often organ- specific autoimmunity (diabetes, thyroiditis, vitiligo, pernicious anaemia)
CASPR2		+	+	+	Isolated ataxia or combined with encephalopathy with seizures and cogni- tive impairment
DPPX	+	+		+	Combined with encephalopathy; red flag: gastrointestinal symptoms (parti- cularly diarrhoea)
NMDAR	+	+		+	Combined with other signs of encephalopathy; ataxia is more frequent in children
lgLON5		+		+	Combined with prominent sleep behaviour disorder and bulbar symptoms; possible other features: chorea, cognitive decline, dysautonomia, central
VGCC		+	+	+	hypoventilation, oculomotor disturbance Paraneoplastic cerebellar degeneration (mostly lung cancer), isolated or
Yo/CDR2		+	+	+	combined with Lambert-Eaton syndrome or limbic encephalitis Paraneoplastic cerebellar degeneration (gynaecological tumours), isolated or combined e.g. with brainstem encephalitis, neuropathy
Hu/ANNA-I		+	+	+	Paraneoplastic cerebellar degeneration (mostly lung cancer) combined with limbic or brainstem encephalitis, myelitis or neuropathy
Ri/ANNA-2		+	+	+	Paraneoplastic cerebellar degeneration combined with limbic or brainstem encephalitis, myelitis,
PCA2		+	+	+	Paraneoplastic cerebellar degeneration combined with limbic or brainstem
ANNA3		+	+	+	encephalitis, myelitis, neuropathy, Lambert-Eaton Syndrome Paraneoplastic cerebellar degeneration combined with limbic or brainstem encephalitis, myelitis, neuropathy
Zic4		+	+	+	Paraneoplastic cerebellar degeneration (mostly lung cancer), mostly iso- lated, very rarely combined with Lambert-Eaton myasthenic syndrome
SoxI		+	+	+	Paraneoplastic cerebellar degeneration, isolated or combined with brain- stem encephalitis neuropathy, Lambert-Eaton syndrome
DNER		+	+	+	Isolated ataxia or combined with encephalopathy or neuropathy
mGluRI		+	+	+	Isolated or combined with dysgeusia, memory or attention deficits, psy-
GABA <sub>B</sub> R	+	+		+	chiatric problems Isolated or combined with brainstem encephalitis or in encephalitis with
GQIb	+	+		+	opsoclonus, chorea and seizures Miller-Fisher syndrome with ophthalmoplegia, mydriasis and areflexia
GFAP	+	+		+	Combined in meningoencephalomyelitis (or limited forms) with encephalopa- thy with epilepsy, cognitive or psychiatric problems, myelopathy (longitudinal or transversal); red flags: meningeal symptoms (headache, photophobia, neck stiffness), optic disk oedema, myelopathy; MRI: frequently character-
Ca/ARHGAP26		+	+	+	istic radial linear periventricular or cerebellar gadolinium enhancement Rare; isolated or combined with hyperekplexia or cognitive decline
Homer-3		+	+	+	Rare; isolated or combined with encephalopathy
ITPRI		+	+		Rare; clinical data scarce
CARP VIII		+	+		Rare; rapidly progressive paraneoplastic cerebellar ataxia
ΡΚΟ-γ		+	+		Rare; two patients with paraneoplastic cerebellar ataxia
GluR-δ2	+	+	+	+	Rare; isolated or combined with encephalopathy
Nb/AP3B2 ATP1A3		+ +		+ +	Rare; combined with pyramidal involvement
AITIAJ		т		Ŧ	Rare; combined with vertical gaze palsy, spastic tetraparesis, deterioration of visual acuity

#### Table | Continued

Antibody target	Onset		Features		Clinical details
	Childhood	Adulthood	Isolated	Combined	
Stiff person spect	trum disorde	ers			
GAD	+	+	+	+	Isolated or combined SPSD e.g. with ataxia, epilepsy, oculomotor distur- bance, dysautonomia, pyramidal signs, sensory symptoms or encephalo- pathy; often associated with organ-specific autoimmunity, e.g. diabetes type I, vitiligo, thyroiditis, pernicious anaemia
GlyR	+	+	+	+	Isolated or combined SPSD e.g. oculomotor disturbance, bulbar symptoms, dysautonomia, pyramidal signs, sensory symptoms, encephalopathy
Amphiphysin		+	+	+	Isolated or combined with with sensory ganglionopathy, myelopathy Paraneoplastic SPSD with breast or small cell lung cancer
GABA <sub>A</sub> R	+	+	+	+	Isolated or combined with epilepsy; partly co-occurring with $\rightarrow \mbox{ GAD}$ antibodies
DPPX	+	+		+	Combined SPSD with prominent hyperekplexia and myoclonus, cerebellar ataxia, dysautonomia, pyramidal signs, sensory symptoms, cognitive pro- blems; red flags: prolonged diarrhoea, other gastrointestinal symptoms Single case, combined SPSD with dysarthria and dysphagia
GlyT2		+	+	+	Preliminary report of two cases, patients were also positive for $\rightarrowGAD$
GABARAP		+	+	+	antibodies All reported patients were also positive for $\rightarrow$ GAD antibodies
Ri		+		+	Combined SPSD as part of brainstem encephalitis
Paroxysmal dyski	nesias				
LGII		+	+	+	Characteristic FBDS, isolated or combined with other signs of limbic ence-
					phalitis; red flags: hyponatraemia, bradycardia as neurocardiac prodrome
NMDAR	+	+	+	+	Paroxysmal dystonic posturing preceding encephalitis
AQP4	+	+	+	+	Painful tonic spasms in neuromyelitis optica, often combined with sensory, motor, visual or sphincter disturbance
Neuromyotonia a	іпа туокут				Main and a firmum madical and a side and a survey by a survey by the side of the
CASPR2		+	+	+	Main cause of immune-mediated peripheral nerve hyperexcitability, either in isolation or combined with pain, neuropathy or as part of Morvan syndrome
LGII		+	+	+	Rarely in CASPR2 antibody-negative cases
Tics					
D2R Tremor	+		+		Very rare; reported in 4/44 children with Tourette's syndrome, relevance in clinical practice still to be established
MAG		+		+	In chronic inflammatory demyelinating neuropathy
LGII		+		+	As part of more widespread involvement in encephalitis
CASPR2		·			As part of more widespread involvement in encephalitis
DPPX	+	+		+	As part of more widespread involvement in encephalitis
NMDAR	+	+		+	As part of more widespread involvement in encephalitis
Yo		+		+	Holmes tremor in cerebellar ataxia
GFAP	+	+		+	Combined in meningoencephalomyelitis (or limited forms) with encephalo- pathy with epilepsy, cognitive or psychiatric problems, myelopathy (long- itudinal or transversal), or ataxia; red flags: meningeal symptoms (headache, photophobia, neck stiffness), optic disk oedema, myelopathy; MRI: frequently characteristic radial linear periventricular or cerebellar gadolinium enhancement
Sleep movement					
NMDAR	+	+		+	Status dissociatus and agrypnia excitata in encephalopathic syndrome
CASPR2		+		+	Status dissociatus and agrypnia excitata in Morvan syndrome
GABA <sub>B</sub> R		+		+	Agrypnia excitata in encephalopathic syndrome
Ma2		+		+	RBD in characteristic $\rightarrow$ parkinsonism syndrome
LGII		+		+	RBD in limbic encephalitis
DPPX		+		+	Periodic limb movements of sleep
lgLON5		+		+	RBD and non-RBD and parasomnias

We suggest a phenomenological approach that takes into account the main movement disorder presentation, age (childhood versus adulthood) and the occurrence of other symptoms. 'Isolated' refers to where the respective movement disorder is the only symptom, whereas 'combined' denotes additional signs. For example, in SPSD, stiffness, spasms and hyperekplexia are considered as the core features and would be expected in 'isolated' forms. Additional signs like ataxia or epilepsy would be indicated as 'combined'. Such designations may warrant revision in the future as the spectrum keeps expanding. The right column provides more details about the clinical or radiological phenotype. This table is aimed as a reference and includes all antibodies for the sake of completeness. However, some antibodies are more frequent than others. Please refer to Table 2 for relative frequency of antibodies in clinical practice.

<sup>a</sup>Frequently no antibody found, and antibodies not syndrome-specific.

ANNA1/2 = anti-neuronal nuclear autoantibody 1/2; CARP VIII = carbonic anhydrase-related protein VIII; CASPR2 = contactin associated protein 2; CRMP5 = collapsin response mediator protein 5; DPPX = dipeptidyl peptidase-like protein 6; D2R = dopamine 2 receptor; FBDS = faciobrachial dystonic seizures; GABA<sub>A</sub>R and GABA<sub>B</sub>R =  $\gamma$ -aminobutyric acid type A and type B receptors; GAD = glutamic acid decarboxylase; GluR- $\delta$ 2 = glutamate receptor delta 2; GlyR = glycine receptor; GlyT2 = glycine transporter 2; GQ1b = ganglioside Q1b; IgLON5 = IgLON family member 5; mGluR1 = metabotropic glumatate receptor type 1; NMDAR = *N*-methyl-D-aspartate receptor; PKC- $\gamma$  = protein kinase C gamma; Sox1 = Sry-like high mobility group box protein 1; SPSD = stiff person spectrum disorders; VGCC = voltage gated calcium channel; Zic4 = Zic family member 4.

Antibody target	t Relative frequency in clinical practice	Tumour association	Movement disorder presentation	Other clinical features
Neuronal surface antibodies AQP4 + +	ce antibodies + +	(+)/- Rarely; lung or breast cancer,	Painful tonic spasms	Neuromyelitis optica spectrum disorders, typically with optic neuritis, pyramidal weakness, sensory symptoms, bladder dieuritishonco
ATPIA3	Not yet clear (single case report in 2015)	ter atorna 	Cerebellar ataxia	usuru dance Vertical gaze palsy, spastic tetraparesis, deterioration of visual acuity
CASPR2	(1007 H 2004 1 000 + +	+/- In ~20%: thymoma ≫lung, prostate, sigmoid or thyroid cancer, mveloma	Cerebellar ataxia, chorea, neuromyotonia, myokymia	Morvan syndrome, limbic encephalitis, neuropathy (rarely Guillain-Barré-like syndrome), neuropathic pain
DNER	+	+ + +  n~ 90%: Hodgkin lymphoma≫ lung carcinoma	Cerebellar ataxia	Encephalitis, neuropathy
ZPPX	+++	+/- In $\sim$ 7%: B-cell neoplasms	SPSD, myoclonus, startle, ataxia, tremor, parkinsonism, opsoclonus myoclonus	Multifocal encephalitis or brainstern encephalitis with prominent gastrointestinal symptoms (prolonged diarrhoea, constipa- tion), other dysautonomic signs (urinary or erectile dys- function, cardiac arrhythmia, thermodysregulation, Raynaud's phonomenon), sensory disturbance (allodwnia, parasethesia)
D2R	Very rare	1	Basal ganglia encephalitis in children with dystonia, chorea or parkinsonism; Svdenham's chorea	Psychiatric and sleep disturbance
GABA <sub>A</sub> R	++++	+ / – In $\sim$ 40%: thymoma, lung carcinoma, rectal cancer, myeloma	Chorea, dystonia or taxia (as part of a more widespread encephalopathy), opsoclonus myoclonus syndrome; possible association with SPSD	Encephalopathy with epilepsy, behavioural or cognitive problems or reduced consciousness; frequent multifocal T <sub>2</sub> hyperin- tensities on MRI; tendency to autoimmune predisposition (coexisting antibodies, e.g. GAD or NMDAR antibodies, thyroid autoimmunity, idiopathic thrombocytopenic purpura, aluton constrivity or mosthania)
GABA <sub>B</sub> R	++++	+/- In $\sim 60\%$ : small cell lung cancer $\gg$ breast cancer multiple myeloma, rectal carcinoma, oesophageal carcinoma	Opsoclonus myoclonus ataxia syndrome, cerebellar ataxia	Limbic enceptairies with prominent seizures
GluR 82	Very rare; case reports from lapen only	Para/post-infectious	Cerebellar ataxia	(Limbic) encephalitis, epilepsy
GlyR	+ + +	+/- In ~9%: thymoma > small cell lung cancer, breast cancer, Hodgkin lymphoma, chronic lymphocytic leukaemia	SPSD, myoclonus, hyperekplexia, ataxia	Brainstem encephalitis; reported also in: optic neuritis; limbic / epileptic encephalopathy, epilepsy, steroid-responsive deaf- ness (clinical relevance less clear)
GlyT2	Not yet clear; preliminary report of two patients		SPSD	Co-occurring with $ ightarrow$ GAD antibodies
IgLON5	+		Gait instability, cerebellar ataxia, chorea in patients with tau brain pathology	REM and Non-REM sleep behaviour disorder; sleep apnoea, stridor, dysphagia, oculomotor disturbance, cognitive decline, dysautonomia

	2			
Antibody targe	Antibody target Relative frequency in clinical practice	Tumour association	Movement disorder presentation	Other clinical features
rgil	+ + +	(+)/- In $\sim$ 7%: liver carcinoid, neuroendo- crine pancreas tumour, mesothe- lioma, rectal carcinoma	Faciobrachial dystonic seizures, chorea, parkinsonism	Limbic encephalitis; hyponatraemia, bradycardia
mGluRI	+	+/- In ~ 43%: Hodgkin lympho- ma ≫ prostate adenocarcinoma	Cerebellar ataxia	Memory or attention deficits, dysgeusia, psychiatric problems (auditory hallucinations, paranoia)
NMDAR	+ + + +	+/- ln $\sim$ 40%: ovarian teratoma $\gg$ extra- ovarian teratomas, ovarian carci- nomas; lung, breast, testicular and pancreatic tumours	Orofacial and limb dyskinesia, chorea, dystonia, myoclonus, ataxia, parkinsonism, paroxysmal dyskinesias	Prodromal infectious-like symptoms, neuropsychiatric distur- bance, encephalopathy with epilepsy cognitive deficits, reduced consciousness, dysautonomia, central hypoventilation
Neurexin- $3\alpha$	+		Mild orofacial dyskinesias	Encephalopathy with epilepsy, reduced consciousness, memory deficits, psychomotor agitation
VGCC	++++	<ul> <li>+ + Tumour association varies in different studies between 20 and 90%, mostly small cell lung cancer</li> </ul>	Cerebellar ataxia	Lambert-Eaton myasthenic syndrome, encephalopathy, neuropathy
VGKC <sub>complex</sub> <sup>a</sup> ; <b>Antibodies targ</b>	VGKC <sub>complex</sub> <sup>a</sup> ; N/A N/A Antibodies targeting intracellular, synaptic proteins	N/A cic proteins	N/A	N/A
Amphiphysin	++++	+ + + Breast cancer, small cell lung cancer	SPSD	Sensory ganglionopathy, myeolpathy
GAD	+ + + +		SPSD, cerebellar ataxia	Limbic encephalitis; focal epilepsy: often concomitant autoim- munity (e.g. diabetes type 1, thyroid disease, vitiligo, perni- cious anaemia)
Gephyrin	Single case	(+) Mediastinal carcinoma	SPSD	
GABARAP Antihodios four	+ Atime extendermic and m	- 	SPSD	Only in association with $\rightarrow$ GAD antibodies
ANNA3 <sup>b</sup>	ANNA3 <sup>b</sup> + + + + + + + + + + + + + + + + + + +	+ + + Small cell lung cancer, lung or oeso- phageal adenocarcinoma	Cerebellar ataxia	Sensory/sensorimotor neuropathy, myelopathy, brainstem or limbic encephalitis
AP3B2/Nb ARHGAP26/ Ca	Single case Very rare; six cases	- +/- Ovarian carcinoma	Cerebellar ataxia Cerebellar ataxia	Pyramidal tract involvement Limbic encephalitis
CARP VIII	Very rare; two cases	+ + Ovarian carcinoma, melanoma	Cerebellar ataxia	1
CRMP5/CV2	+++	+ + + Small cell lung cancer, thymoma	Chorea	Optic neuritis, myelitis (can mimic neuromyelitis optica), cog- nitive decline, neuropathy
GFAP	+	<ul> <li>+ / –</li> <li>b) ~34%: prostate and gastroesophageal adenocarcinomas, myeloma, mela- noma, colonic carcinoid, parotid pleomorphic adenoma, teratoma</li> </ul>	Cerbebellar ataxia, tremor, undefined I movement disorders	Menigeoencephalomyelitis or limited forms, with headache, cognitive problems, optic papillitis, sensory disturbance, gastrointestinal and urogenital dysautonomia, neuropathy; often concomitant autoimmunity (e.g. diabetes type 1, thyr- oid disease, myasthenia, rheumatoid arthritis, alopecia)
				(continued)

Table 2 Continued

Table 2 Continued	pər			
Antibody target	Antibody target Relative frequency in clinical practice	Turnour association	Movement disorder presentation	Other clinical features
Homer-3	Very rare; four cases	I	Cerebellar ataxia	Epilepsy, confusion
Hu / ANNA-I	+++++	+++++	Chorea, cerebellar ataxia, opsoclonus myoclonus	Chorea, cerebellar ataxia, opsoclonus myoclonus Encephalomyelitis, limbic encephalitis, brainstem encephalitis,
			ataxia syndrome	sensory neuropathy, gastrointestinal pseudoobstruction
		toma or intestinal, prostate, breast, bladder, and ovary carcinoma		
ITPRI	+		Cerebellar ataxia	Peripheral neuropathy
		Breast cancer associated with BRCAI		-
Ma2/Ta	+++	++++	Parkinsonism	Limbic, diencephalic or brainstem encephalitis, myelopathy or
		Testis » lung cancer; rarely no neonlasia		radiculoplexopathy, with encephalopathy, hypothalamic-pitui-
				disorders, eye movement abnormalities (opsoclonus, supra-
				nuclear gaze palsy), dysphagia, muscular atrophy, fasciculations
Ri / ANNA-2	++++	++++	Dystonia (jaw closing dystonia, laryngospasms),	Brainstem encephalitis with cranial nerve palsies, nystagmus,
		Gynaecological tumours, mainly breast cancer, and lung cancer	opsoclonus myoclonus ataxia syndrome, oculo- palatal myoclonus, cerebellar ataxia, SPSD	· dysarthria, ataxia, rigidity, trismus, pyramidal signs
SoxI	++++	++++	Cerebellar ataxia	Lambert-Eaton myasthenic syndrome, sensory/sensorimotor
		Lung cancer		neuropathy, brainstem encephalitis
Yo/PCA1	++++	++++	Cerebellar ataxia	Rhombencephalitis, peripheral neuropathy
		Gynaecological tumours		
PKCY	Very rare; two cases	++	Cerebellar ataxia	1
		Non-small cell lung cancer, hepato- biliary adenocarcinoma		
Zic4	++++++	、 + + + +	Cerebellar ataxia	
		Small cell lung cancer $\gg$ ovarian		
		adenocarcinoma		
Of note, exact prevalen <sup>a</sup> Antibodies against the <sup>1</sup> contactin-2, or possibly <sup>5</sup> proportion of sera posii <sup>b</sup> Antigen unknown.	Of note, exact prevalences are unknown, and relative frequencies are based on the <sup>A</sup> Antibodies against the voltage gated potassium channel complex (VGKC <sub>complex</sub> ) we contactin-2, or possibly some yet uncharacterized antigens). To test specifically for CA proportion of sera positive in the VGKC <sub>complex</sub> -RIA that do not harbour antibodies <sup>b</sup> Antigen unknown.	frequencies are based on the literature and own el complex (VGKC <sub>complex</sub> ) were previously detec ens). To test specifically for CASPR2 or LGI1 antib at do not harbour antibodies that recognize LGI	literature and own experience only, but given to indicate their relevance in clinical practice. re previously detected by radioimmunoassay (RIA), which does not allow distinction of the later identified, specifi SPR2 or LGII antibodies, cell-based assays are applied, and this may yield positive results even if the VGKC <sub>complex</sub> ·RIA that recognize LGII and/or CASPR2, and it has been argued this is unlikely to indicate true autoimmune disease.	Of note, exact prevalences are unknown, and relative frequencies are based on the literature and own experience only, but given to indicate their relevance in clinical practice. Antibodies against the voltage gated potassium channel complex (VGKC <sub>complex</sub> ) were previously detected by radioimmunoassay (RIA), which does not allow distinction of the later identified, specific targets (LGII, CASPR2, or very rarely contactin-2, or possibly some yet uncharacterized antigens). To test specifically for CASPR2 or LGII antibodies, cell-based assays are applied, and this may yield positive results even if the VGKC <sub>complex</sub> -RIA has been negative. Conversely, there is a proportion of sera positive in the VGKC <sub>complex</sub> -RIA has been negative. Conversely, there is a Proportion of sera positive in the VGKC <sub>complex</sub> -RIA that do not harbour antibodies that recognize LGII and/or CASPR2, and it has been argued this is unlikely to indicate true autoimmune disease.
+ = rare; + + = occasi DPPX = dipeptidyl pepti	+ = rare; + + = occasional; + + + = frequent; + + + + = very frequent; CARP VII PPX = dipeptidyl peptidase-like protein 6; GABAAR = γ-aminobutyric acid A recep	+ = very frequent; CARP VIII = carbonic anhydr = $\gamma$ -aminobutyric acid A receptor; GABABR = $\gamma$ -	ase VIII; CASPR2 = contactin-associated protein 2; CRMP5/C/ aminobutyric acid B receptor; GAD = glutamic acid decarboxy	+ = rare; + + = occasional; + + + = frequent; + + + = very frequent; CARP VIII = carbonic anlydrase VIII; CASPR2 = contactin-associated protein 2; CRMP5/CV2 = collapsin response mediator protein 5; D2R = dopamine 2 receptor; DPX = dipeptidy1 peptidase-like protein 6; GABAAR = $\gamma$ -aminobutyric acid A receptor; GABABR = $\gamma$ -aminobutyric acid B receptor; GAD = glutamic acid decarboxylase; GluRô2 = glutamate receptor delta 2; GlyR = glycine receptor;

GlyT2 = glycine transporter 2; Hu/ANNA-1 = Hu proteins (HuC), HuC)/anti-neuronal nuclear autoantibody 1; IgLON5 = IgLON family member 5; Ma2/Ta = PNMA2; mGluR1 = metabotropic glutamate receptor 1; NMDAR = N-methyl-D-aspartate receptor; PKC7 = protein kinase C gamma; Ri/ANNA-2 = Nova-1, Nova-2/anti-neuronal nuclear autoantibody 2; Sox1 = Sry-like high mobility group box protein 1; SPSD = stiff person spectrum disorders; VGCC = P/Q-type voltage gated calcium channel; VGKC<sub>complex</sub> = voltage gated potassium channel complex a; Yo/PCA1 = CDR62/ CDR2, CDR34, CDR1; Zic4 = Zinc finger protein 4.

dyskinesias, decreased consciousness, and seizures can occur also with the newly discovered neurexin-3a antibodies (Gresa-Arribas et al., 2016). NMDAR-antibody encephalitis typically manifests in an age-dependent manner: adults tend to present with neuropsychiatric disturbance and behavioural problems initially, while in children, epilepsy and movement disorders, such as chorea, are more prominent. Children with NMDAR-antibody encephalitis may be misdiagnosed as having Sydenham's chorea, particularly in early stages of the disease, as both disorders feature a subacute onset and prominent behavioural/neuropsychiatric disturbances (Hacohen et al., 2014; Udani et al., 2016). Overall, isolated movement disorder presentations are, however, extremely rare in NMDAR-antibody-related encephalitis, and typically, the presence of seizures, dysautonomia, or ataxia should alert the neurologist to request testing for NMDAR antibodies (Titulaer et al., 2013). Another red flag is preceding herpes simplex virus encephalitis (HSVE). HSVE can trigger CNS autoimmunity, and the well-recognized choreic, ballistic or athetoid relapses that sometimes follow HSVE by 2-6 weeks are associated with NMDAR antibodies (Armangue et al., 2014a). Furthermore, chorea is seen also with antibodies against the striatal dopamine receptor 2 (D2R antibodies). D2R antibodies have only been reported in children, either with basal ganglia encephalitis, Sydenham's chorea or in choreoathetoid relapses after HSVE (Dale et al., 2012; Mohammad et al., 2014b). They are very rare in routine clinical testing (personal experience, Irani, Vincent and Waters).

Later in adulthood, paraneoplastic chorea comes into the differential diagnosis. It occurs mainly in association with CRMP5 or Hu antibodies, typically combined with other neurological signs, and features on MRI characteristic fluid-attenuated inversion recovery (FLAIR) hyperintensities in the white matter, basal ganglia, and medial temporal lobes (Vigliani *et al.*, 2011). Sometimes, however, these red flags are lacking and paraneoplastic chorea may resemble Huntington's disease, including caudate atrophy on MRI (Vigliani *et al.*, 2011).

Finally, LGI1 or CASPR2 antibodies can also cause isolated or combined chorea/hemichorea, with or without neuropsychiatric symptoms, but typically without any underlying malignancy (Tofaris *et al.*, 2012; O'Toole *et al.*, 2013). Akin to the patients with NMDAR antibodies, over time these patients often develop a more typical encephalopathy with multiple clinical features.

#### Dystonia

Dystonia (sustained or intermittent muscle contractions causing abnormal movements or postures) is the only sign in primary/isolated dystonias, but associated with other symptoms in a variety of conditions such as heredodegenerative, metabolic, infectious, and autoimmune disorders (Edwards *et al.*, 2016). Antibody-related dystonia does not mimic primary dystonia, which follows a characteristic

pattern in its anatomical distribution and age at onset (Edwards et al., 2016). For example, young-onset primary dystonia features typically limb onset with subsquent generalization. In contrast, there are a few reports of children and young adults, who harboured NMDAR antibodies and had hemidystonia or craniocervical dystonia as the most prominent feature (Rubio-Agusti et al., 2011; Mohammad et al., 2014a). More often, antibody-related dystonia is one symptom in an encephalopathic syndrome associated with various antibodies (Table 1) (Dalmau et al., 2004; Dale et al., 2012). Thus, autoimmune encephalitis, particularly in children, comes into the differential diagnosis of encephalopathies with dystonia, such as mitochondrial or neurometabolic disease, and potentially treatable disorders like biotin-responsive dystonia or DOPA synthesis pathway disorders (Edwards et al., 2016). Of note, patients with NMDAR-antibodies often have oculogyric crises akin to children with dopamine-synthesis disorders. In adults, jaw-closing dystonia with recurrent episodes of laryngospasm is an important syndrome and pathognomonic for paraneoplastic brainstem encephalitis with Ri antibodies (Pittock et al., 2010). The symptoms can be severe enough to impair nutrition or require prophylactic tracheostomy. The MRI may be unrevealing in some cases, or display T<sub>2</sub> hyperintensities mainly in the pons and temporal lobes (Pittock et al., 2010). An important differential diagnosis is 'lockjaw', resembling tetanus, as seen in stiff person spectrum disorders (SPSD) with glycine receptor antibodies (Doppler et al., 2016).

#### **Myoclonus**

Myoclonus (very brief, shock-like jerks) can be a feature of many underlying aetiologies. Subacute-onset of myoclonus with encephalopathy will invoke a wide differential diagnosis including metabolic (e.g. renal, liver failure), toxic (e.g. lead, lithium) and infectious (e.g. prion disease, Whipple's disease) processes, and autoimmune encephalitis. However, isolated myoclonus is rarely seen with neuronal autoantibodies (McKeon et al., 2007). Myoclonus is a striking feature in patients with encephalitis with DPPX antibodies, who often have prodromal, prolonged diarrhoea with weight loss and other signs of dysautonomia (Boronat et al., 2013; Tobin et al., 2014). More frequently, however, myoclonus has been reported in LGI1- and CASPR2antibody-associated encephalitis, an important mimic of Creutzfeldt-Jakob disease (CJD) (Geschwind et al., 2008; Tan et al., 2008). The MRI with FLAIR/diffusion-weighted imaging hyperintensities of the basal ganglia and the cortical ribbon sign as seen in CID can also be present in some patients with LGI1 antibodies, and in both conditions, the basic CSF parameters are often normal (Geschwind et al., 2008; Vitali et al., 2011). Red flags pointing towards LGI1 antibodies are seizures, including faciobrachial-dystonic seizures (see below, may themselves account for many descriptions of myoclonus), episodic bradycardia, and serum hyponatremia (Naasan et al., 2014).

Predominant myoclonus of the legs, affecting stance and gait, is an emerging phenotype associated with CASPR2 antibodies and may have been noted in previous reports, which lacked antibody subtyping (Hegde *et al.*, 2011; Krogias *et al.*, 2013; Govert *et al.*, 2016). The patients were middle-aged or elderly males, with additional neuropathic pain, fasciculations or cognitive impairment, who responded promptly to immunotherapy.

Myoclonus is a major feature in progressive encephalomyelitis with rigidity and myoclonus (see below), and one of the defining characteristic of opsoclonus-myoclonus syndrome (OMS). Neuronal antibodies are identified only in approximately a third of patients with OMS (Armangue et al., 2016) and their variety (Table 1) and lack of syndrome-specificity indicate that they are probably only an epiphenomenon of a wider autoimmune process, which may be postinfectious (e.g. seroconversion of HIV) (Klaas et al., 2012), or paraneoplastic. In children, OMS is frequently associated with neuroblastoma and typically presents in the first 3 years of life. In adolescents, there is a subgroup of patients with additional brainstem signs, who have ovarian teratomas (without NMDAR antibodies), and who respond well to immunotherapy (Armangue et al., 2014b). Older age and encephalopathy associate with paraneoplastic OMS (cancer of lung and breast prevailing) with a poorer outcome (Armangue et al., 2016).

Myoclonus can also be a feature of 'steroid responsive encephalopathy with thyroid antibodies' (SREAT) and gluten sensitivity-related neurological disease (Edwards et al., 2016). The associated thyroid, gliadin or tissue transglutaminase antibodies indicate an autoimmune predisposition but are unlikely to themselves cause the neurological manifestation, as they do not target the extracellular domain of neuronal proteins. However, GABAAR antibodies characterize an encephalitis with prominent epilepsy, cortical and subcortical hyperintensities on T<sub>2</sub>-weighted MRI, and a strong association with thyroid autoimmunity: thus, some of these patients were likely previously termed SREAT (Petit-Pedrol et al., 2014). Indeed, other SREAT cases have co-existent neuronal surface antibodies and likely will benefit from more careful future classifications (Tuzun et al., 2011). Similarly, neuronal antibodies co-occurring in gluten-related disease with myoclonus and ataxia may account for some of the associated neurological manifestations (McKeon et al., 2014; Petit-Pedrol et al., 2014).

#### Paroxysmal dyskinesias

The primary paroxysmal dyskinesias are a group of rare, genetically determined inherited disorders typified by brief self-limiting attacks of involuntary movements (Edwards *et al.*, 2016). There is frequently a positive family history of autosomal dominant inheritance, and, most importantly, they all manifest early in life, typically in adolescence. Three phenotypes are defined by the duration of attacks and particular triggers: paroxysmal kinesigenic (attacks lasting seconds to minutes, precipitated by sudden

movement; mostly caused by PRRT2 mutations), non-kinesigenic (attacks lasting minutes to hours, triggered by alcohol, coffee or fatigue; mostly caused by myofibrillogenesis regulator 1 mutations), and exercise-induced dyskinesias (gradual onset of dystonia after prolonged exercise; mostly caused by SLC2A1 mutations).

By contrast, the prototypical antibody-associated paroxysmal dyskinesias are faciobrachial dystonic seizures (FBDS) and usually manifest late in life (median around 66 years, range 28-92) (Irani et al., 2011, 2013). Their phenotype is distinctive, with brief (typically <3 s), and frequent episodes (up to several hundred per day) of stereotypical dystonic posturing (Supplementary Video 1). These mainly involve face, arm or leg, or combinations of these, and usually involve one side at a time, although the affected side might alternate in an individual. FBDS occur spontaneously or may be triggered by high emotions, auditory stimuli or movement (Irani et al., 2011, 2013). A longer duration, simultaneous bilateral involvement, and FBDS as a cause of drop attacks are other recognized clinical manifestations (Irani et al., 2011, 2013). FBDS are consistently associated with LGI1 antibodies. In the primary paroxysmal dyskinesias, there has been historical debate as to whether they represent a movement disorder or epilepsy, and similar arguments can be applied to FBDS. Signs indicative of an epilepsy include prominent automatisms, sensory aura, and post-ictal fear and speech arrest, but only few patients show clear ictal epileptiform discharges on EEG (Irani et al., 2011). On the other hand, ~40% of patients' MRIs show basal ganglia hyperintensities on T<sub>1</sub>- or T<sub>2</sub>-weighted sequences (Irani et al., 2013; Flanagan et al., 2015). FBDS appear to respond preferentially to immunotherapy, and it is hypothesized that timely treatment prevents the development of cognitive impairment associated with limbic encephalitis (Irani et al., 2013).

Brief dystonic episodes without EEG correlate and paroxysmal exercise-induced foot weakness were also reported in single cases with NMDAR antibodies (Xia and Dubeau, 2011; Labate *et al.*, 2013). Prominent pain is not a feature of primary paroxysmal dyskinesias, but typical for the tonic spasms associated with demyelinating disease, and interestingly these occur more commonly with AQP4 antibodies than in multiple sclerosis (Kim *et al.*, 2012).

#### **Parkinsonism**

Parkinsonism, defined by bradykinesia, is of course the hallmark feature of idiopathic Parkinson's disease, which often also shows unilateral onset and persistent asymmetry, rest tremor (typically 'pill-rolling'), and an excellent response to L-DOPA. In contrast, 'atypical parkinsonism' is defined by features not in keeping with idiopathic Parkinson's disease and typically by a poor response to L-DOPA. It has various aetiologies, mostly neurodegenerative diseases including progressive supranuclear palsy (PSP), corticobasal degeneration, or multisystem atrophy, and, less frequently, infectious (flavivirus, HIV, Whipple's disease, prion disease), toxic or metabolic causes. Paraneoplastic parkinsonism is another rare, but important differential diagnosis and has been described in association with CRMP5, Ri, and Ma2-antibodies (Yu et al., 2001; Pittock et al., 2003; Dalmau et al., 2004). A rapidly progressive, disabling disease course is a red flag, but not always present (Yap et al., 2017). Parkinsonism with Ma2 antibodies has a characteristic PSP-like phenotype with supranuclear gaze palsy (vertical > horizontal) and eve closure resembling apraxia of lid opening (Dalmau et al., 2004). Distinctive features are hypothalamic-pituitary dysfunction, weight gain, and prominent sleep disorders including excessive daytime sleepiness, rapid eye movement (REM) sleep behaviour disorder (RBD), and narcolepsycataplexy (Dalmau et al., 2004; Compta et al., 2007). Ma2 antibodies associate with limbic, diencephalic and brainstem encephalitis, myelopathy and radiculoplexopathy, thus providing further clinical signs that are suggestive of this entity (Dalmau et al., 2004). The typical MRI pattern of Ma2-antibody encephalitis are thalamic and hypothalamic  $T_2$  hyperintensities, whereas basal ganglia involvement is more often seen with CRMP5 antibodies (Dalmau et al., 2004). Paraneoplastic parkinsonism can also manifest as corticobasal syndrome, sometimes without an identifiable antibody but with striking hyperintensities on T<sub>2</sub>-weighted MRI (McKeon et al., 2009). However, non-paraneoplastic encephalitides also can manifest with parkinsonism: indeed, patients with LGI1, DPPX and GAD antibodies have been misdiagnosed with Parkinson's disease, PSP or multisystem atrophy (Pittock et al., 2006; Tobin et al., 2014; Kurtis et al., 2015). In children with acquired parkinsonism, the work-up should also include testing for NMDAR and D2R antibodies (Dale et al., 2012; Mohammad et al., 2014a).

#### Cerebellar ataxia

Idiopathic or paraneoplastic autoimmunity is an important aetiology of ataxia, where age, tempo of disease progression, and associated signs dictate the differential diagnosis. The most frequently identified autoimmune ataxia is associated with GAD antibodies and is often accompanied by other autoimmune disorders (diabetes, thyroid disease, pernicious anaemia, vitiligo) (Arino *et al.*, 2014). It can present with a slowly progressive course or subacutely, with either isolated cerebellar signs or additional signs such as pyramidal tract involvement or features of stiff person syndrome. Often, there is up- or downbeat nystagmus. Episodes of brainstem or cerebellar dysfunction are a red flag, as they precede the chronic course in one-third of patients, and enter the differential diagnosis of episodic ataxia type 2 (Arino *et al.*, 2014).

A similar phenotype, with early vertigo or ataxia episodes and concomitant autoimmunity, can also be seen in ataxia with coeliac disease or gluten-related ataxia, often with additional pyramidal signs or neuropathy. The pathophysiology and the role of neuronal autoantibodies in this entity are unclear (McKeon *et al.*, 2014), but DPPX antibodies would clearly come into the differential diagnosis of ataxia and prolonged diarrhoea (Boronat *et al.*, 2013; Balint *et al.*, 2014*a*; Tobin *et al.*, 2014).

A subacute onset of ataxia with progression over weeks to months and severe disability is often seen with paraneoplastic cerebellar degeneration (PCD). PCD associates with almost all of the classical onconeuronal antibodies (Table 1) (Shams'ili *et al.*, 2003). A pure cerebellar syndrome occurs classically in females with gynaecological tumours and Yo antibodies, or in males with Hodgkin lymphoma and DNER antibodies (Shams'ili *et al.*, 2003; de Graaff *et al.*, 2012). Further neurological signs in addition to the ataxia (Table 2) are, however, frequent, and may guide a syndromic diagnosis: for example, ataxia and proximal muscle weakness is seen in Lambert Eaton myasthenic syndrome with VGCC antibodies, typically with lung cancer.

Combined phenotypes of cerebellar ataxia with encephalopathy and/or brainstem dysfunction are also seen with several of the newer antibodies, e.g. against GABA<sub>B</sub>R, CASPR2 and GFAP (Becker *et al.*, 2012; Jarius *et al.*, 2013; Balint *et al.*, 2014*a*; Fang *et al.*, 2016; Flanagan *et al.*, 2017). Ataxia occurs also in NMDAR-antibody encephalitis in children, but only rarely in adults (Titulaer *et al.*, 2013). Neuropathy, areflexia and ophthalmoplegia are the characteristic accompaniments of cerebellar-like ataxia in Miller-Fisher syndrome with GQ1b antibodies (Yuki *et al.*, 1993). Lastly, a group of rarer autoantibodies, which target proteins also affected by mutations in genetic ataxias, are discussed below ('Pathophysiology and genetic parallels' section).

# Stiff person spectrum disorders and acquired hyperekplexia

SPSD are characterized by the core symptoms of fluctuating muscle stiffness with superimposed spasms, and an exaggerated startle response (hyperekplexia). The manifestations include classical stiff person syndrome, stiff limb syndrome, and variants combined with additional neurological symptoms (stiff person plus) or with a potentially fatal disease course in progressive encephalomyelitis with rigidity and myoclonus (PERM). Acquired hyperekplexia also enters this spectrum of disorders. In practice, SPSDs are still often misdiagnosed and symptoms mistaken for psychogenic, dystonic posturing, or related to parkinsonism (Balint *et al.*, 2014*b*). Nevertheless, stiffness and spasms can cause significant morbidity with falls, fractures, or even death due to respiratory failure.

The most frequent antibodies remain those against GAD and the glycine receptor (GlyR), and less frequently, amphiphysin (Balint *et al.*, 2015; Martinez-Hernandez *et al.*, 2016). The antibody spectrum associated with SPSD has expanded with recent reports of DPPX, GABA<sub>A</sub>R and GlyT2 antibodies, but further work is needed to elucidate each of their roles in SPSD (Balint and Bhatia, 2016). Overall, it is difficult to predict the antibody specificity based on clinical grounds, as there is significant overlap between the various antibodies with regard phenotype and disease course. However, patients with GAD antibodies often also have cerebellar ataxia and, less frequently, temporal lobe epilepsy (Balint and Bhatia, 2016; Martinez-Hernandez *et al.*, 2016). Myelopathy and sensory neuropathy, in association with SPSD strongly indicate a paraneoplastic syndrome with amphiphysin antibodies (Murinson and Guarnaccia, 2008).

GlyR antibodies associate with prominent brainstem involvement including oculomotor or bulbar disturbance, myoclonus and hyperekplexia, and often sensory and autonomic symptoms (Martinez-Hernandez *et al.*, 2016). Patients with DPPX antibodies tend to have trunk stiffness, prominent cerebellar ataxia and striking hyperekplexia, together with various degrees of dysautonomia, somatosensory disturbances, and cognitive decline (Balint *et al.*, 2014*a*). Gastrointestinal hyper- or hypomobility and marked weight loss are strong indicators of DPPX antibodies (Tobin *et al.*, 2014).

#### Tics

Tics are rapid, brief, stereotyped movements or vocalizations. Eye blinking, shoulder shrugging, grimacing, sniffing or grunting are examples of 'simple motor or vocal tics', whereas 'complex tics' designate sequences of stereotyped movements, or words or phrases (Edwards et al., 2016). Typically, tics wax and wane, and are (temporarily) suppressible, but patients will describe an inner rising tension or anxiety to allow the tics to emerge (premonitory urge). Tics mostly occur as primary disorders during childhood, without associated neurological features. They are also seen as part of the spectrum of paediatric autoimmune neuropsychiatric disorders associated with streptococcal infections (PANDAS). Although it has been speculated that neuronal antibodies may play a role in PANDAS, reproducible evidence for this is lacking. So far, one group has found D2R antibodies in 4 of 44 children with Tourette's syndrome but not in PANDAS (Dale et al., 2012). Other reports of D2R antibodies in PANDAS are based on methods that are less suitable to detect potentially pathogenic antibodies against native neuronal surface antigens (Morris-Berry et al., 2013). Overall, it appears that D2R antibodies are very rare and not mandatory for the routine diagnostic work-up of tic disorders.

#### Tremor

Tremor is defined as a rhythmic, oscillatory movement, usually due to alternate activation of agonist and antagonist muscles (Edwards *et al.*, 2016). Tremor has not been described as an isolated manifestation in antibody-mediated disorders, but can be part of a wider encephalopathic picture in association with LGI1/CASPR2, NMDAR and DPPX antibodies (Tan *et al.*, 2008; Boronat *et al.*, 2013; Mohammad *et al.*, 2014*a*, *b*; Tobin *et al.*, 2014) Similarly, tremor is often part of the presentation of meningoencephalomyelitis (or limited forms) with GFAP antibodies, frequently featuring a characteristic MRI with radial linear periventricular or cerebellar gadolinium enhancement (Fang *et al.*, 2016; Flanagan *et al.*, 2017).

Intention and action tremor or titubation can occur as part of an antibody-related cerebellar syndrome, and Holmes tremor has been described in patients with cerebellar degeneration and Yo antibodies (Peterson *et al.*, 1992). Although Holmes tremor is classically associated with Wilson's disease and with midbrain lesions, the salient cerebellar ataxia and the atrophy on imaging would argue against such differential diagnoses. Although beyond the scope of this review, tremor may be prominent in chronic inflammatory demyelinating neuropathies, such as those with antibodies against myelin-associated glycoprotein (Edwards *et al.*, 2016).

#### Peripheral nerve hyperexcitability: neuromyotonia and myokymia

Peripheral nerve hyperexcitability comprises a spectrum of disorders, such as neuromyotonia, myokymia, or fasciculations, characterized by spontaneous muscle activity and hyperexcitability of motor nerves (Edwards *et al.*, 2016). They are included in this review as they may be confused with movement disorders and are therefore worth keeping in mind in the differential diagnosis. CASPR2 antibodies associate with peripheral nerve hyperexcitability either in isolated neuromyotonia (Isaac's syndrome) or as part of Morvan's fibrillary chorea; neuropathic pain is less well recognized but may also be responsive to immunotherapies (Irani *et al.*, 2010, 2012; Klein *et al.*, 2012). LGI1 antibodies are infrequently identified in patients with peripheral nerve hyperexcitability (Irani *et al.*, 2010; Klein *et al.*, 2013).

#### Sleep behaviour disorders

RBD is classically seen in *a*-synuclein-related parkinsonian conditions, and may precede the motor symptoms. The mechanisms of RBD itself remain unclear, but it seems to be caused by dysfunction of certain brainstem structures like the subceruleus and magnocellularis nuclei and their connections, including the amygdala (Iranzo et al., 2016). This may explain RBD as a feature of Ma2 encephalitis, which affects limbic, diencephalic and brainstem structures, or in LGI1-antibody-associated limbic encephalitis (Iranzo et al., 2006; Compta et al., 2007; Irani et al., 2010). Both RBD and non-RBD can be seen in IgLON5-antibody linked neurodegeneration (see below) (Sabater et al., 2014). Status dissociatus (breakdown of the boundaries of the different states of being, which are wakefulness, REM sleep, and non-REM sleep, with motor hyperactivity), and agrypnia excitata (insomnia, motor and autonomic hyperactivation) are a hallmark feature of Morvan syndrome (with CASPR2 antibodies, and less commonly, LGI1 antibodies), but can also be present in encephalitis with NMDAR antibodies or  $GABA_BR$  antibodies (Frisullo *et al.*, 2007; Provini *et al.*, 2011; Stamelou *et al.*, 2012; Abgrall *et al.*, 2015). Finally, a variety of sleep disorders including periodic limb movement and ambiguous sleep are observed with DPPX antibodies (Tobin *et al.*, 2014)

#### Approach to antibody testing

Suspicion of an autoantibody-associated disorder may arise because of rapid syndrome evolution, the detailed clinical characteristics, a propensity to autoimmunity in the patient or their family, or a history of a neoplastic process. Further clues may come from inflammatory CSF or MRI findings in the absence of infection. However, autoantibodies may be present even without evidence of inflammation.

When testing for neuronal autoantibodies, we suggest panels based on the predominant movement disorder presentation, age of onset, and the presence or absence of other neurological signs as listed in Table 1. Relative frequencies of autoantibodies as well as further clinical details and possible tumour associations are found in Table 2.

Various assays are used to detect antibodies, with different advantages and shortcomings (Fig. 1). Screening procedures include indirect immunofluorescence immunohistochemistry, based on slices of rodent brain tissue and western blot, where separated denatured proteins are detected. Often, these require confirmation in more specific test systems like cell-based assays, which overexpress the antigen of interest. The *in vivo* situation, however, is only mimicked by cell-based assays using live cells; in contrast, cell-based assays applying permeabilized or fixed cells may also detect antibodies that are directed against intracellular antigens or non-pathogenic epitopes modified by fixation. Currently, practice varies significantly between laboratories, partly as costs play an inevitable role. Ideally, multi-laboratory assay comparisons are required to understand the relative merits of these tests in different hands.

Similarly, the specimen used may play a role. Some antibodies are primarily detected in the serum, as for example AQP4 antibodies (Jarius *et al.*, 2010), whereas other antibodies may be positive in CSF only, as for example GlyR or NMDAR antibodies (Carvajal-Gonzalez *et al.*, 2014; Gresa-Arribas *et al.*, 2014). This may be due to the lower background interference of CSF compared to serum or due to a predominance of intrathecal antibody synthesis in some disorders. Overall, sensitivity and specificity are highest when both serum and CSF are tested.

## Pathophysiological considerations and the emerging overlap with genetic and degenerative movement disorders

#### Pathophysiological considerations and genetic parallels

Neuronal autoantibodies are neither perfectly specific biomarkers (Box 1) nor necessarily pathogenic, and the exact pathomechanisms leading to specific movement disorder presentations are largely unknown. However, they may be categorized into three groups based on the location of their antigen and its accessibility *in vivo*, and their presumed pathogenic relevance (Fig. 2) (Lancaster and Dalmau, 2012). Evidence for pathogenic relevance comes from observations such as tight correlations between serum or CSF antibody titres and the disease course, pathological studies, and from *in vitro* or *in vivo* experiments. Likewise,

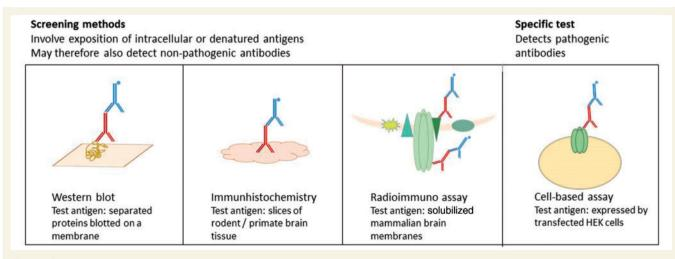

Figure 1 The different test systems for antibody detection. HEK = human embryonic kidney cell.

#### Box | Antibodies as biomarkers: current problems and future directions

Current problems	Possible solutions			
Antibodies as diagnostic biomarkers are not entirely specific				
Rarely, low positive antibody titres can occur where the primary aeti- ology is not autoimmune. For example, GlyR antibodies were detected in Creutzfeldt-Jakob disease or genetic dystonia (Angus-Leppan <i>et al.</i> , 2013; Carvajal-Gonzalez <i>et al.</i> , 2014); NMDAR antibodies in serum or CSF of patients with Creutzfeld-Jakob disease (Fujita <i>et al.</i> , 2012; Mackay <i>et al.</i> , 2012); or MELAS syndrome (Finke <i>et al.</i> , 2012); and GABA <sub>A</sub> R-antibodies in genetically proven Huntington's disease (Pettingill <i>et al.</i> , 2015). Similarly, neuronal antibodies without any clinical correlate have been found in healthy controls (Meinck <i>et al.</i> , 2001; Dahm <i>et al.</i> , 2014).	These findings highlight that antibody test results need to be interpreted with caution and clinical judgement. Methodological issues of antibody testing might be overcome by standar- dized tests and by international multicentre trials to establish the assays with the highest sensitivity and specificity. Diagnostic specificity can be increased e.g. by taking antibody titres into consideration, and by testing serum and CSF, and calculating intrathecal synthesis (particularly for GAD antibodies). It remains to be investigated if these antibodies could exert pathogenic effects in addition to the primary pathology.			
The controversial role of IgA and IgM antibodies				
Pathogenic relevance was hitherto assigned only to antibodies of IgG subclass. NMDAR-antibodies of IgA-subtype were detected in patients with slow cognitive impairment in absence of inflammatory signs in MRI or CSF. Some patients responded to immunotherapy (Pruss et al., 2012b).	There is emerging evidence of downregulation of NMDA receptors also by $IgA$ and $IgM$ antibodies in neuronal cell cultures (Pruss <i>et al.</i> , 2012 <i>a</i> , <i>b</i> ). However, their role remains controversial (Lancaster <i>et al.</i> , 2015) and further studies are warranted to determine if such patients should receive immunomodifying treatment.			
A need for predictive biomarkers to better guide therapeutic d	ecisions			
Antibody titres and clinical course correlate only in some (typically neuronal surface) antibodies. The correlation with serum antibody titres will possibly be poorer in diseases with predominant intrathecal synthesis (e.g. NMDAR, DPPX antibodies) than in disorders where the antibody is mainly generated in the serum (e.g. LGII antibodies).	In NMDAR-antibody encephalitis, the B-cell-attracting chemokine CXCL13 correlated with treatment responses and relapses (Leypoldt <i>et al.</i> , 2015). Another avenue to explore is FDG-PET imaging, which can show abnormalities even when the MRI is normal, and which often correspond to the clinical course (Kunze <i>et al.</i> , 2014).			
Commonly used treatment approaches are mainly empirical or				
There is a lack of evidence-based guidelines, mainly due to the relative rarity of these diseases.	Joint forces like international multicentre studies and registries with closely characterized patients would be desirable to investigate systematically the best treatment rationale.			

MELAS = mitochondrial encephalomyopathy, lactic acidosis, and stroke-like episodes.

phenotypic overlaps with pharmacological modulation or genetic disruption of the antigen can support autoantibody pathogenicity. In the following section, we will discuss the pathogenic role of some of the most relevant neuronal autoantibodies with a focus on parallels between genetic and autoimmune conditions, and the existing evidence for antibody-pathogenicity (Table 3).

#### **Neuronal surface antibodies**

Antibodies against neuronal surface proteins might exert various effects upon binding, including complement activation and inflammatory cytotoxicity, antigenic modulation leading to receptor loss by internalization, or receptor blockade (Jain and Balice-Gordon, 2016). NMDAR antibodies are neuronal surface antibodies with *in vitro* and *in vivo* data supporting pathogenicity. NMDAR is an ionotropic glutamate receptor widely expressed in the brain and pivotal for long-term synaptic plasticity (Standaert *et al.*, 1994). *In vitro* and *in vivo* experiments have shown that NMDAR antibodies target the NR1 subunit of the receptor, causing receptor internalization by cross-linking and thereby a reduction of surface NMDAR density (Moscato *et al.*, 2014; Planaguma

lensity (Moscato *et al.*, 2014; Planaguma ceptor internalization vi

*et al.*, 2015). Upon removal of the antibodies, the receptor internalization is reversible, and residual deficits may be the result of glutamate excitotoxicity (Manto *et al.*, 2010). The distinct movement disorder associated with NMDAR antibodies, chorea and dyskinesias persisting in states of reduced consciousness, is also seen with 'dissociative' anaesthetics. Interestingly, these are NMDAR antagonists like ketamine or phencyclidine (Stamelou *et al.*, 2012). Furthermore, a genetic phenocopy of NMDAR-antibody encephalitis with mixed hyperkinetic movement disorders (chorea, dystonia, stereotypies, dystonia, oculogyric crises), seizures, and sleep cycle dysregulation is seen with mutations of *GRIN1*, the gene encoding the NR1 subunit of the NMDAR (Lemke *et al.*, 2016).

SPSD have also a genetic analogue in hereditary hyperekplexia, with which they share the clinical hallmark features of stiffness, spasms and exaggerated startle. Indeed, this clinical parallel inspired the discovery of GlyR antibodies and antibodies against the glycine transporter 2 (encoded by *SLC6A5*) (Hutchinson *et al.*, 2008; Balint *et al.*, 2015). GlyR antibodies specifically target the  $\alpha$ 1 glycine receptor subunit expressed on brainstem and spinal cord neurons, and both activate complement and cause receptor internalization via lysosomal pathways *in vitro* 

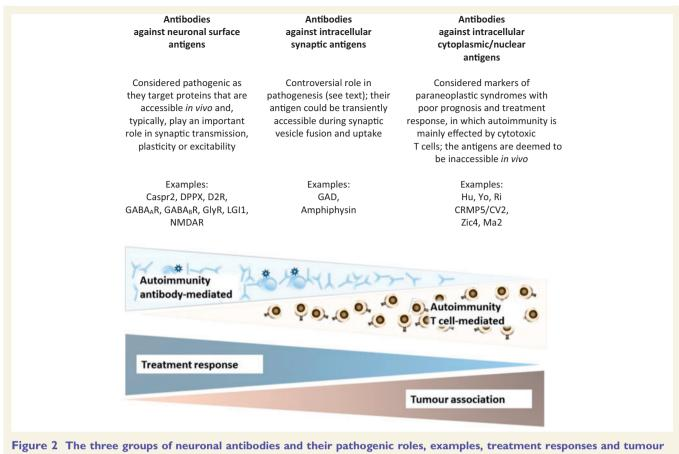

associations. AMPAR =  $\alpha$ -amino-3-hydroxy-5-methyl-4-isoxazolepropionic acid receptor; CASPR2 = contactin associated protein like 2; D2R = dopamine 2 receptor; DPPX = dipeptidyl peptidase like protein 6; GABA<sub>A</sub>R and GABA<sub>B</sub>R = gamma aminobutyric acid type A and type B receptors; GlyR = glycine receptor; LGII = leucine rich glioma inactivated protein I; NMDAR = *N*-methyl-D-aspartate receptor.

(Carvajal-Gonzalez *et al.*, 2014). The latter effect would be compatible with the clinical signs of decreased glycinergic neurotransmission and a loss of brainstem and spinal inhibition.

In contrast, the presumed pathophysiological mechanisms of DPPX antibodies, which also associate with SPSD, relate to increased CNS hyperexcitability mediated by downregulation of DPPX and  $K_v4.2$  in neuronal membranes as shown *in vitro* (Piepgras *et al.*, 2015). The antigen is widely expressed in the CNS and on the myenteric plexus, which matches the typically multifocal, combined presentations and chronic diarrhoea as hallmark features in DPPX-antibody-related disease.

Existing evidence for the pathogenic relevance of other neuronal surface antibodies and comparison with their respective genetic counterparts is summarized in Table 3.

# Antibodies against intracellular synaptic antigens

GAD antibodies also target a protein of inhibitory synapses, but their role in disease pathophysiology is more controversial. The antigenic target, glutamic acid decarboxylase-65 (GAD65), is the cytoplasmic, rate-limiting enzyme in the synthesis of GABA, a major inhibitory neurotransmitter in the CNS. GAD antibodies are the most frequent antibody in SPSD and cerebellar ataxia, but they also associate with temporal lobe epilepsy, limbic encephalitis, and type 1 diabetes (Gresa-Arribas et al., 2015). Although a difference between epitopes associated with type 1 diabetes and SPSD/cerebellar ataxia was suggested, epitope mapping did not consistently reveal relevant differences between the antibodies pertinent to such different neurological phenotypes (Manto et al., 2011; Fouka et al., 2015; Gresa-Arribas et al., 2015). The GAD antibody titres usually do not correlate with the clinical course, and the response to immunotherapy is highly variable. These observations have questioned their pathogenicity. Some studies have identified co-occurring, potentially pathogenic neuronal surface antibodies in patients with GAD antibodies, but it is questionable if this is sufficient to explain the varied neurological manifestations (Chang et al., 2013; Petit-Pedrol et al., 2014; Gresa-Arribas et al., 2015). Pathological findings from patients with SPSD or encephalitis with GAD antibodies substantiate a T-cell involvement, and suggest that GAD-antibody-related disease

Protein (encoding gene)	Function	Location	Genetic manifestation	Antibody manifestation	Evidence for antibody pathogenicity
Mixed movement disorders	disorders				
NMDA receptor subunit GluNI	Critical subunit of NMDARs, key role in the plasticity of	Ubiquitously on surface of neu- rons in the CNS	Early onset epileptic encephalo- pathy with dyskinesias.	NMDAR antibody encephalitis with epilepsy. dyskinesias.	Antibody titres correlate with clinical course: in vitro and in vivo evidence
(GRINI)	synapses		stereotypies, chorea, dysto- nia, myoclonus	stereotypies, chorea, dysto- nia, myoclonus	of antibodies causing receptor internalization (see text).
Folate receptor (FOLR1)	Folate uptake and supply	Expressed in several cell lines on the cell membrane; in the brain highly expressed in the	Early onset progressive move- ment disturbance, psychomo- tor decline, and epilepsy	Ataxia, myoclonus, epilepsy, psy- chomotor retardation, autism; children only	Antibodies block binding and uptake of folic acid (Ramaekers <i>et al.</i> , 2005).
SPSD					
Glycine receptor alpha 1 subunit (GlyRa1, GLRA)	Mediates postsynaptic inhibition	Surface of neurons in brainstem, spinal cord	Hereditary hyperekplexia	SPSD	Titres correlate with disease course; GlyR antibodies can activate com- plement and cause receptor inter- nalization via lysosomal pathways <i>in vitro</i> (Carvajal-Gonzalez <i>et al.</i> ,
Glycine transporter 2 (GlyT2; 5LC6A5)	Maintains a high presynaptic pool of glycine	Surface of neurons in brainstem, spinal cord	Hereditary hyperekplexia	SPSD	2014). n.d.
Cerebellar ataxia					
Alpha-3 catalytic subunit of the Na + /K( + )- ATPase (ATP1A3)	Catalyses ATP-driven exchange of intracellular Na <sup>+</sup> for extracellular K <sup>+</sup> across the plasma membrane	Neuronal surface, various brain regions, including the basal ganglia, hippocampus, and cerebellum	RODP; AHC; rapid onset cere- bellar ataxia; CAPOS	Cerebellar ataxia, gaze palsy, tetraparesis, gaze palsy, dete- rioration of visual acuity	Antibodies target a transmembrane domain which queries a direct pathogenic relevance; no experi- mental data (Scharf et <i>al.</i> , 2015).
Potassium channel, voltage-gated (VGKC, K, I. I, KCNA1) and CASPR2	CASPR2 associates with $K_{\nu}I_{\nu}I_{\nu}$ and is important for its jux- taparanodal clustering. $K_{\nu}I_{\nu}I_{\nu}I_{\nu}I_{\nu}I_{\nu}I_{\nu}I_{\nu}I$	Highly expressed in cortex and cerebellum, and at Ranvier's nodes in peripheral nerves	EAI and myokymia	Peripheral nerve hyperexcitabil- ity, cerebellar ataxia, Morvan's fibrillary chorea, limbic encephalitis	In vitro experiments with sera from patients with peripheral nerve hyperexcitability suggest that cross-linking of the channels by antibodies is likely to reduce $K^+$ currents (Tomimitsu <i>et al.</i> , 2004).
Calcium channel, voltage-depen- dent, P/Q type (VGCC P/Q type, CACNA1)	Mediates ratio and unter systaming neuronal survival, excitability, plasticity and genetic expres- sion, and mediate fast neuro- transmitter release at synapses and neuromuscular junctions	Surface of Purkinje cells	SCA6; EA2; familial hemiplegic migraine	Cerebellar ataxia, Lambert-Eaton syndrome	Response to immunotherapy is poor, in line with patient IgG causing Purkinje cell death <i>in vitro</i> (McKasson <i>et al.</i> , 2016). Intrathecal injection of patient IgG induces cerebellar ataxia in mice. Antibodies of patients with ataxia target possibly other epitopes those in Lambert-Eaton myasthenic syn- drome (Martin-Garcia <i>et al.</i> , 2013). VGCC antibodies are determined with a method liable to detect also intracellular antigens; it may be that the exact target(s) are still to be identified.

Table 3 Parallels between autoimmune and genetic conditions: common proteins either affected by gene mutations or targeted by autoantibodies, associated

28

(continued)

Evidence for antibody pathogenicity	Correlation of antibody titres with symptoms (Sillevis Smitt <i>et al.</i> , 2000). Patient IgG block mGluRI <i>in vitro</i> and cause ataxia in transfer experiments with rodents (Sillevis Smitt <i>et al.</i> , 2000). Brain pathology shows no CD8 + T cells	ert disorders et di, 2003). n.d.	ъч	·р·ц	.p.u	. p.u	<ul> <li>LGII antibodies interfere <i>in vitro</i> and in vivo with LGII binding to ADAM22 and ADAM23, causing a reversible reduction of synaptic AMPA receptors resulting in neuro-nal hyperexcitability (Ohkawa <i>et al.</i>, 2013)</li> </ul>
Antibody manifestation	Cerebellar ataxia	Cerebellar ataxia	Cerebellar ataxia	Cerebellar ataxia	Cerebellar ataxia	Autoimmune GFAP astrocytopa- thy (meningoencephalomye- litis with encephalopathy, epilepsy, psychiatric symp- toms, cerebellar ataxia, mvelonathyl	Faciobrachial dystonic seizures, other forms of epilepsy, limbic encephalitis; chorea, parkinsonism
Genetic manifestation	SCA13	SCA18	SCA14	SCAI5; SCA29	Cerebellar ataxia and mental retardation with or without quadrupedal locomotion 3	Alexander disease (leukody- strophy with psychomotor retardation, epilepsy, ataxia and spasticity)	Familial temporal lobe epilepsy
Location	Neuronal surface, highest expression in cerebellum, followed by cerebral cortex, thalamus, subthalamic nucleus, and amygdala	Surface of Purkinje cells	Intracellular cytosolic, Purkinje cells, cerebral cortex, hippocampus	Intracellular, (mainly endoplasmic reticulum, cell body to den- dritic spines); cerebellum, particularly Purkinje cells, hippocampus, caudate, puta-	men, and cerebral cortex Cytoplasma of cerebellar Purkinje cells	Cytoplasma of astrocytes	Secreted from neurons, mainly in the hippocampus and neocortex
Function	Important role in cerebellar development and synaptic plasticity, coupled to inositol phospholipid metabolism	Associates with PKCY and mGluRI; generates the appropriate time course of synaptic mGluRI signalling: relevant for synaptogenesis in developing cerebellum; AMPA	receptor trafficking Modulation of synaptic long- term potentiation and long- term depression, desensitizes mGlurl by phosphorylation, induces AMPA receptor	Internalization Intracellular IP <sub>3</sub> -gated channel that mediates calcium release from the endoplasmic reticulum	ITPR1-binding protein that reduces the affinity of ITPR1 for IP3	Intermediate filament proteins, with cyto-architectural func- tions and relevance for cell- cell communication	sias Forms with ADAM22 and ADAM23 a trans-synaptic complex, which interacts with K,I potassium channels, PSD95 and AMPA receptors; role in regulating postnatal glu- tamatergic synapse develop- ment. AMPA receptor
Protein (encoding gene)	Metabotropic gluta- mate receptor type I (mGluR1; GRM1)	Glutamate receptor delta 2; (GluRð2, GRID2)	Protein kinase C gamma (PKC $\gamma$ , <i>P</i> RKCG)	Inositol 1,4,5-tripho- sphate receptor type I (ITPRI)	Carbonic anhydrase VIII (CARP, CA8)	Glial fibrillary acidic protein (GFAP)	Paroxysmal dyskinesias Leucine-rich glioma- For inactivated 1 A (LGII) c c (LGII) c r r

ADAM = a disintegrin and metalloproteinase domain-containing protein; AHC = alternating hemiplegia of childhood; AMPA = α-amino-3-hydroxy-5-methyl-4-isoxazolepropionic; CAPOS = cerebellar ataxia, areflexia, pes cavus, optic atrophy, and sensorineural hearing loss; EAI/2 = episodic ataxia type 1/2; NMDAR = N-methyl-D-aspartic acid receptor; PSD95 = post-synaptic density protein 95; RODP = rapid onset dystonia parkinsonism; SCA = spinocerebellar ataxia,

represents an intermediate between neuronal surface antibodies and those directed against cytoplasmic/nuclear antigens (Witherick *et al.*, 2011; Bien *et al.*, 2012). Whereas *in vitro* experiments yielded contradictory evidence regarding the possible internalization of GAD-antibodies (Hampe *et al.*, 2013; Gresa-Arribas *et al.*, 2015), transfer experiments in rodents were able reproduce some evidence of pathogenicity (Geis *et al.*, 2011).

Similar transfer experiments of purified IgG have shed a new light on amphiphysin antibodies. The antigen has a pivotal role for clathrin-mediated endocytosis, a mechanism to compensate for the fast exocytosis of neurotransmitters by recycling synaptic vesicles, which is particularly important in GABAergic interneurons. Amphiphysin-IgG reduced presynaptic GABAergic inhibition, leading to stiffness and spasms in rodents (Sommer *et al.*, 2005; Geis *et al.*, 2010). Neurons internalized the antibodies and reduced the presynaptic vesicle pool (Werner *et al.*, 2016). Further studies will have to elucidate if the transient presentation of the 'surface-moonlighting' synaptic antigens during endocytosis suffices to generate pathology (Irani, 2016).

# Antibodies against intracellular cytoplasmic/nuclear antigens

Autoantibodies against intracellular antigens are not considered pathogenic, as their target is inaccessible *in vivo*. Existing evidence suggests that autoreactive T cells are mediating the disease process, characterized by lymphocytic infiltration and damage of neuronal structures (Lancaster and Dalmau, 2012). This group of antibodies includes those against nuclear or nucleolar antigens, like Hu or Ma, which have a diffuse expression in the CNS and various associated syndromes.

A subgroup of these antibodies, however, target cytoplasmic antigens and specifically associate with cerebellar ataxia with Purkinje cell degeneration. Indeed, these conditions have genetic counterparts involving a functional network of calcium homeostasis and signalling in Purkinje cells, and therefore demonstrate molecular parallels between genetic conditions and autoantibodies considered as non-pathogenic (Table 3 and Fig. 3). Although IgG uptake by Purkinje cells has been reported (Hill *et al.*, 2009; Greenlee *et al.*, 2010), further experiments substantiating a possible pathophysiological role of these antibodies are lacking.

Similarly, antibodies against transglutaminase 6 (TG6), which is *inter alia* expressed in the cytoplasm of Purkinje cells, have a genetic counterpart in SCA35 (Wang *et al.*, 2010). TG6 antibodies have been described in patients with gluten sensitivity, but their sensitivity, specificity and diagnostic utility as well as their pathophysiological role remain very controversial (Hadjivassiliou *et al.*, 2008; Boscolo *et al.*, 2010; Lindfors *et al.*, 2011; Hadjivassiliou *et al.*, 2013; McKeon *et al.*, 2014; Stenberg *et al.*, 2014).

#### The role of neuronal antibodies in neurodegeneration: player, bystander or biomarker?

The recent discovery of neuronal surface antibodies against IgLON5 in defining a novel tauopathy has more closely apposed the boundaries between neurodegeneration and neuroimmunology (Sabater *et al.*, 2014).

The IgLON5-antibody-linked tauopathy is characterized by prominent sleep movement disorders, first and foremost by a non-REM sleep parasomnia with simple or finalistic movements, resembling daytime activities such as eating, drinking or manipulating objects. Other sleep abnormalities included RBD, and periodic limb movements of sleep.

Breathing difficulties like sleep approved or stridor, leading to respiratory insufficiency and often severe enough to require a tracheostomy, appear to be another hallmark feature of this disease. Bulbar symptoms, namely dysarthria, dysphagia and vocal cord paresis, are common findings. Patients may be disabled by a progressive and disabling gait instability with postural reflex loss, which together with a vertical supranuclear gaze palsy give rise to a PSPlike presentation (Gaig et al., 2017; Hoglinger et al., 2017). The range of abnormal eve movements extends however to horizontal gaze paresis, saccadic intrusions, and nystagmus (Sabater et al., 2014; Gelpi et al., 2016). On the other hand, ocular or appendicular cerebellar signs, nocturnal stridor and dysautonomia including orthostatic hypotension, can resemble multiple system atrophy. Possible signs of dysautonomia comprise also urinary symptoms, episodic intense transpiration, cardiac arrhythmias and central hypoventilation. The phenotypic spectrum is indeed broad, and includes also a Huntington's disease lookalike with chorea, myoclonus and cognitive decline.

Disease onset ranged between 48-77 years, and disease duration spanned from 2 months to 12 years. The causes of death were respiratory failure or sudden death during sleep or wakefulness. Notably, brain pathology showed an absence of inflammatory infiltrates but widespread accumulation of hyperphosphorylated three and four repeat tau aggregates in neurons, and neuronal loss predominantly in the hypothalamus and the brainstem tegmentum (Sabater et al., 2014; Gelpi et al., 2016). There was a cranio-caudal gradient of severity until the upper cervical cord. These findings suggest neurodegeneration as the primary disease mechanism, which would fit with the observed absence of a significant response to immunotherapy. However, all genotyped patients had HLA-DQB1\*0501 and HLA-DRB1\*1001 alleles, suggesting a genetic susceptibility for autoimmunity (Sabater et al., 2014, 2016).

How can these seemingly contradictory and puzzling findings be reconciled? Little is known about the physiological function of IgLON5, a cell adhesion molecule on the neuronal surface. It belongs to the immunoglobulin superfamily and functions in neuronal path-finding and synaptic formation during brain development (Sanz *et al.*, 2015).

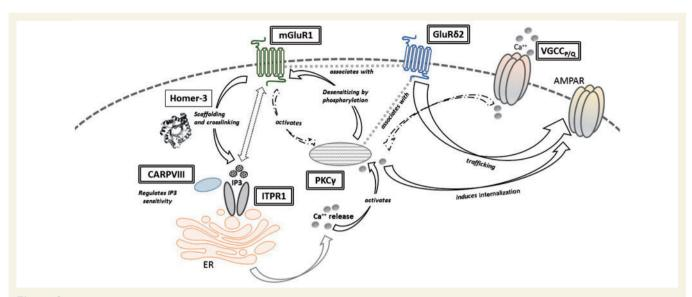

Figure 3 Proteins of the calcium homeostasis and signalling network in Purkinje cells: parallels of genetic cerebellar ataxias and antibody-related autoimmunity. Upon parallel fibre stimulation, glutamate is released and binds to mGlur I, a G-protein-coupled surface receptor highly expressed at the perisynaptic site of Purkinje cells and involved in mediation of slow excitatory potentials and long-term depression. Its intracellular domain in turn interacts with Homer-3, which is a scaffolding protein relevant for mGlur I clustering, and which crosslinks mGluR1 with ITPR1 in the smooth endoplasmic reticulum. Upon glutamate binding, mGluR1 activates of phospholipase C, an enzyme that cleaves phosphatidylinositol 4,5-bisphosphate in the plasma membrane to produce diacylglycerol and inositol trisphosphate (IP3). IP3 binds to ITPR1 and thereby induces calcium release from the endoplasmatic reticulum, which in turn activates protein kinase C  $\gamma$  (PKC $\gamma$ ) that desensitizes mGluR1 by phosphorylation and induces internalization of AMPA receptors (AMPAR). GluR $\delta$ 2 is a key binding partner for mGluR1 and PKC $\gamma$ , relevant for synaptic mGluR1 signalling and also involved in AMPAR trafficking. Similarly, activation of climbing fibres opens voltage gated calcium channels (VGCC) which mediate calcium influx and contribute to the signalling cascade, which results in reduction of AMPAR sensitivity at the synapse. Proteins that are targets of antibodies associated with cerebellar ataxia are in single-lined boxes, proteins that are also affected by mutations in genetic ataxias (Table 3) are highlighted in double-lined boxes, and existing evidence with regards to their pathogenic role is discussed in Table 3. AMPAR =  $\alpha$ -amino-3-hydroxy-5-methyl-4-isoxazolepropionic acid receptor; CARP VIII = carbonic anhydrase VIII; ER = endoplasmic reticulum; GluRd2 = glutamate receptor delta 2; PKCg = protein kinase C gamma.

The IgLON5 antibodies target the extracellular domain of the protein and are predominantly of the IgG4 subtype, which is assigned anti-inflammatory properties. To a lesser extent, patient sera contained co-existent IgG1 antibodies, which caused internalization of IgLON5 in neuronal cultures (Sabater et al., 2016). This effect was not seen with IgG4-subtype antibodies. Thus, the role of the IgLON5 antibodies is still unclear. Perhaps antibodymediated downregulation of IgLON5 could disrupt its interaction with the internal cytoskeletal network and induce tau accumulation and hyperphoshphorylation, leading to neurodegeneration, which at the time of manifestation may no longer be amenable to immunotherapy (Gelpi et al., 2016). On the other hand, the tau accumulation may indirectly lead to neuronal autoimmunity in susceptible individuals, and have broader implications as a paradigm for the role of inflammation in neurodegeneration.

# Conclusions and future directives

The ever-expanding, partly overlapping, spectrum of antibodies in movement disorders, and knowledge about the clinical phenotypes is key to identify patients who may benefit from therapy. Current challenges (Box 1) relate to the use of antibodies as biomarkers. Presently, treatment approaches of immuno-suppression or -modulation are empirical or based on expert consensus, as there is a lack of randomized controlled trials and available evidence is limited to a few observational studies (Graus et al., 2016). The underlying immunopathophysiology can inform treatment decisions and prognosis (Fig. 2). In disorders where neuronal surface antibodies are the main players, overall response to immunotherapy is usually good, albeit varied. For example, usually, patients with LGI1 antibodies show an exquisite response to corticosteroids, whereas approximately half of the patients with NMDAR antibodies respond insufficiently to 'first line' immunotherapy (corticosteroids, plasma exchange, intravenous immunoglobulins) (Irani et al., 2013; Titulaer et al., 2013), which may be partly related to extra- versus intrathecal antibody synthesis. Regarding intracellular synaptic antibodies, there has been one placebo-controlled cross-over trial showing beneficial effects of intravenous immunoglobulin in patients with stiff person syndrome and GAD antibodies (Dalakas et al., 2001) but, overall, treatment response in GAD-antibody-related disease is mixed and unpredictable (Arino et al., 2014; Martinez-Hernandez et al., 2016).

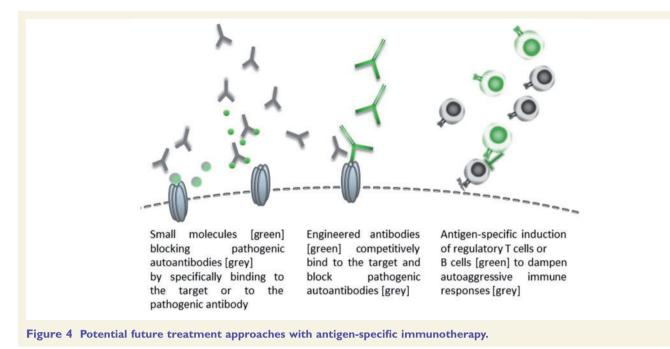

The main drawback of the present immunotherapies is that they are potentially toxic: they widely suppress the immune system and lead to a higher risk of infections, possibly with fatal outcomes. A future, improved treatment option may be more tailored, antigen-specific immunotherapy (Fig. 4). In primarily antibody-mediated disease, targeted blocking of the patients' autoantibodies with small molecules could attenuate the effect of the autoantibodies. Another possibility is engineering a non-pathogenic, monoclonal antibody that binds to the same target and competitively displaces the autoantibodies, thereby preventing cytotoxicity. Persuasive precedents exist in neuromyelitis optica caused by AQP4 autoantibodies, where the antiviral agent arbidol can serve as such a small blocking molecule, or 'aquaporumab' as a competitive and protective antibody (Verkman et al., 2013).

In T-cell-mediated disease, this may involve expanding the antigen-specific regulatory networks, in particularly regulatory T cells (Clemente-Casares *et al.*, 2016). Autoimmune disease-relevant peptides can induce antigenspecific regulatory T cells and reverse autoimmune inflammation, as shown in mice humanized with lymphocytes from type 1 diabetes and treated with nanoparticles coated with human GAD65 (Clemente-Casares *et al.*, 2016).

A different approach is to target the pathophysiological cascades downstream from the antibody-antigen interaction. A molecular understanding, which has been developed through genetic diseases over the past decades, could now be used to think about new therapeutic approaches for antibody-related disease. Such a molecular, pathway-specific approach seems feasible in NMDAR-antibody encephalitis: NMDAR antibodies disrupt the interaction between NMDAR and ephrin-B2 receptor, which eventually leads to displacement of NMDAR to extrasynaptic sites before they are internalized. Ephrin-B2 is the ligand of the ephrin-B2 receptor, which stabilizes and retains NMDAR at the synapse. Administration of ephrin-B2 counteracts this loss of extrasynaptic and synaptic NMDAR both in vitro and in vivo in the NMDAR-antibody transfer mouse model (Mikasova et al., 2012; Planagumà et al., 2016). Notably, aberrant NMDAR trafficking is also pivotal in the pathophysiology of Huntington's disease (Daggett and Yang, 2013), and reagents that regulate human ephrin-like receptors are under investigation for treatment of Huntington's disease (Ramakrishnan, 2003). Clinical practice offers another paradigm of a similar treatment approach in genetic and autoimmune neurology where 4-aminopyridine has proved beneficial in two disorders affecting P/Q type voltage-dependent calcium channels: episodic ataxia type 2 due to P/Q calcium channel gene mutations and Lambert-Eaton syndrome due to P/Q calcium channel autoantibodies (Strupp et al., 2011). There are a number of antibodies associated with cerebellar ataxia that target proteins, which are functionally relevant parts of a calcium signalling network in Purkinje cells, and also affected by mutations causing genetic ataxias (Table 3 and Fig. 3). Thus, an interdisciplinary approach with focus on similar pathophysiological pathways in immunological, genetic or degenerative disorders will cross-fertilize our endeavours to better understand and treat neurological diseases.

### Funding

B.B. is supported by the EAN research fellowship programme. S.R.I. is supported by a Wellcome Trust Intermediate Clinical fellowship, the British Medical Association - Vera Down Research Grant, the UCB-Oxford Alliance, and is part of the Oxford Epilepsy Research Group. SRI is a coapplicant and receives royalties WO/2010/046716 on patent application entitled 'Neurological Autoimmune Disorders'. The patent has been licensed to Euroimmun AG for the development of assays for LGI1 and other VGKC-complex antibodies. A.V. received grant support from GlaxoSmithKline, and royalties from patents related to MuSK antibodies for diagnosis of myasthenia gravis (U.K. patent no., PCT/GB01/02661; licensed to Athena Diagnostics) and LGI1 and CASPR2 antibodies for autoimmune encephalitis (U.K. patent no., PCT/ GB2009/051441; licensed to Euroimmun). K.P.B. holds research grants from NIHR RfPB, MRC Wellcome Strategic grant (Ref. no.: WT089698) and PD UK (Ref. no.: G-1009), and has received honoraria/financial support to speak/attend meetings from GSK, Boehringer-Ingelheim, Ipsen, Merz, Sun Pharma, Allergan, Teva Lundbeck and Orion pharmaceutical companies. K.B. receives royalties from Oxford University press and a stipend for MDCP editorship. H.M.M. reports no disclosures.

### Supplementary material

Supplementary material is available at Brain online.

### References

- Abgrall G, Demeret S, Rohaut B, Leu-Semenescu S, Arnulf I. Status dissociatus and disturbed dreaming in a patient with Morvan syndrome plus Myasthenia Gravis. Sleep Med 2015; 16: 894–6.
- Angus-Leppan H, Rudge P, Mead S, Collinge J, Vincent A. Autoantibodies in sporadic Creutzfeldt-Jakob disease. JAMA Neurol 2013; 70: 919–22.
- Arino H, Gresa-Arribas N, Blanco Y, Martinez-Hernandez E, Sabater L, Petit-Pedrol M, et al. Cerebellar ataxia and glutamic acid decarboxylase antibodies: immunologic profile and long-term effect of immunotherapy. JAMA Neurol 2014; 71: 1009–16.
- Armangue T, Leypoldt F, Malaga I, Raspall-Chaure M, Marti I, Nichter C, et al. Herpes simplex virus encephalitis is a trigger of brain autoimmunity. Ann Neurol 2014a; 75: 317–23.
- Armangue T, Sabater L, Torres-Vega E, Martinez-Hernandez E, Arino H, Petit-Pedrol M, et al. Clinical and immunological features of opsoclonus-myoclonus syndrome in the era of neuronal cell surface antibodies. JAMA Neurol 2016; 73: 417–24.
- Armangue T, Titulaer MJ, Sabater L, Pardo-Moreno J, Gresa-Arribas N, Barbero-Bordallo N, et al. A novel treatment-responsive encephalitis with frequent opsoclonus and teratoma. Ann Neurol 2014b; 75: 435–41.
- Balint B, Bhatia KP. Isolated and combined dystonia syndromes—an update on new genes and their phenotypes. Eur J Neurol 2015; 22: 610–17.
- Balint B, Bhatia KP. Stiff person syndrome and other immunemediated movement disorders—new insights. Curr Opin Neurol 2016; 29: 496–506.
- Balint B, Blöcker I, Unger M, Stoecker W, Probst C, Komorowski L, et al. Antibody spectrum in stiff person syndrome and related disorders. In: 19th International Congress of Parkinson's Disease and

Movement Disorders, 2015. Wiley-Blackwell 111 River St, Hoboken 07030-5774, NJ USA; 2015. p. S263–S.

- Balint B, Jarius S, Nagel S, Haberkorn U, Probst C, Blocker IM, et al. Progressive encephalomyelitis with rigidity and myoclonus: a new variant with DPPX antibodies. Neurology 2014a; 82: 1521–8.
- Balint B, Mahant N, Meinck HM, Fung V. Stiff limb syndrome mimicking corticobasal syndrome. Mov Disord Clin Pract 2014b; 1: 354–6.
- Becker EB, Zuliani L, Pettingill R, Lang B, Waters P, Dulneva A, et al. Contactin-associated protein-2 antibodies in non-paraneoplastic cerebellar ataxia. J Neurol Neurosurg Psychiatry 2012; 83: 437–40.
- Bien CG, Vincent A, Barnett MH, Becker AJ, Blumcke I, Graus F, et al. Immunopathology of autoantibody-associated encephalitides: clues for pathogenesis. Brain 2012; 135 (Pt 5): 1622–38.
- Boronat A, Gelfand JM, Gresa-Arribas N, Jeong HY, Walsh M, Roberts K, et al. Encephalitis and antibodies to dipeptidyl-peptidase-like protein-6, a subunit of Kv4.2 potassium channels. Ann Neurol 2013; 73: 120–8.
- Boscolo S, Lorenzon A, Sblattero D, Florian F, Stebel M, Marzari R, et al. Anti transglutaminase antibodies cause ataxia in mice. PLoS One 2010; 5: e9698.
- Carvajal-Gonzalez A, Leite MI, Waters P, Woodhall M, Coutinho E, Balint B, et al. Glycine receptor antibodies in PERM and related syndromes: characteristics, clinical features and outcomes. Brain 2014; 137 (Pt 8): 2178–92.
- Chang T, Alexopoulos H, McMenamin M, Carvajal-Gonzalez A, Alexander SK, Deacon R, et al. Neuronal surface and glutamic acid decarboxylase autoantibodies in Nonparaneoplastic stiff person syndrome. JAMA Neurol 2013; 70: 1140–9.
- Clemente-Casares X, Blanco J, Ambalavanan P, Yamanouchi J, Singha S, Fandos C, et al. Expanding antigen-specific regulatory networks to treat autoimmunity. Nature 2016; 530: 434–40.
- Coesmans M, Smitt PA, Linden DJ, Shigemoto R, Hirano T, Yamakawa Y, et al. Mechanisms underlying cerebellar motor deficits due to mGluR1-autoantibodies. Ann Neurol 2003; 53: 325–36.
- Compta Y, Iranzo A, Santamaria J, Casamitjana R, Graus F. REM sleep behavior disorder and narcoleptic features in anti-Ma2-associated encephalitis. Sleep 2007; 30: 767–9.
- Daggett A, Yang XW. Huntington's disease: easing the NMDAR traffic jam. Nat Med 2013; 19: 971–3.
- Dahm L, Ott C, Steiner J, Stepniak B, Teegen B, Saschenbrecker S, et al. Seroprevalence of autoantibodies against brain antigens in health and disease. Ann Neurol 2014; 76: 82–94.
- Dalakas MC, Fujii M, Li M, Lutfi B, Kyhos J, McElroy B. High-dose intravenous immune globulin for stiff-person syndrome. N Eng J Med 2001; 345: 1870–6.
- Dale RC, Merheb V, Pillai S, Wang D, Cantrill L, Murphy TK, et al. Antibodies to surface dopamine-2 receptor in autoimmune movement and psychiatric disorders. Brain 2012; 135 (Pt 11): 3453–68.
- Dalmau J, Gleichman AJ, Hughes EG, Rossi JE, Peng X, Lai M, et al. Anti-NMDA-receptor encephalitis: case series and analysis of the effects of antibodies. Lancet Neurol 2008; 7: 1091–8.
- Dalmau J, Graus F, Villarejo A, Posner JB, Blumenthal D, Thiessen B, et al. Clinical analysis of anti-Ma2-associated encephalitis. Brain 2004; 127 (Pt 8): 1831–44.
- de Graaff E, Maat P, Hulsenboom E, van den Berg R, van den Bent M, Demmers J, et al. Identification of delta/notch-like epidermal growth factor-related receptor as the Tr antigen in paraneoplastic cerebellar degeneration. Ann Neurol 2012; 71: 815–24.
- Doppler K, Schleyer B, Geis C, Grunewald B, Putz E, Villmann C, et al. Lockjaw in stiff-person syndrome with autoantibodies against glycine receptors. Neurol Neuroimmunol Neuroinflamm 2016; 3: e186.
- Edwards MJ, Stamelou M, Quinn N, Bhatia KP. Parkinson's disease and other movement disorders. Oxford, UK: Oxford University Press; 2016.

- Fang B, McKeon A, Hinson SR, Kryzer TJ, Pittock SJ, Aksamit AJ, et al. Autoimmune glial fibrillary acidic protein astrocytopathy: a novel meningoencephalomyelitis. JAMA Neurol 2016; 73: 1297–307.
- Finke C, Pruss H, Scheel M, Ostendorf F, Harms L, Borowski K, et al. Anti-NMDA receptor antibodies in a case of MELAS syndrome. J Neurol 2012; 259: 582–4.
- Flanagan EP, Hinson SR, Lennon VA, Fang B, Aksamit AJ, Morris PP, et al. Glial fibrillary acidic protein immunoglobulin G as biomarker of autoimmune astrocytopathy: analysis of 102 patients. Ann Neurol 2017; 81: 298–309.
- Flanagan EP, Kotsenas AL, Britton JW, McKeon A, Watson RE, Klein CJ, et al. Basal ganglia T1 hyperintensity in LGI1-autoantibody faciobrachial dystonic seizures. Neurol Neuroimmunol Neuro inflamm 2015; 2: e161.
- Fouka P, Alexopoulos H, Akrivou S, Trohatou O, Politis PK, Dalakas MC. GAD65 epitope mapping and search for novel autoantibodies in GAD-associated neurological disorders. J Neuroimmunol 2015; 281: 73–7.
- Frisullo G, Della Marca G, Mirabella M, Caggiula M, Broccolini A, Rubino M, et al. A human anti-neuronal autoantibody against GABA B receptor induces experimental autoimmune agrypnia. Exp Neurol 2007; 204: 808–18.
- Fujita K, Yuasa T, Takahashi Y, Tanaka K, Sako W, Koizumi H, et al. Antibodies to N-methyl-D-aspartate glutamate receptors in Creutzfeldt-Jakob disease patients. J Neuroimmunol 2012; 251: 90–3.
- Gable MS, Sheriff H, Dalmau J, Tilley DH, Glaser CA. The frequency of autoimmune N-methyl-D-aspartate receptor encephalitis surpasses that of individual viral etiologies in young individuals enrolled in the California Encephalitis Project. Clin Infect Dis 2012; 54: 899–904.
- Gaig C, Graus F, Compta Y, Hogl B, Bataller L, Bruggemann N, et al. Clinical manifestations of the anti-IgLON5 disease. Neurology 2017; 88: 1736–43.
- Geis C, Weishaupt A, Grunewald B, Wultsch T, Reif A, Gerlach M, et al. Human stiff-person syndrome IgG induces anxious behavior in rats. PLoS One 2011; 6: e16775.
- Geis C, Weishaupt A, Hallermann S, Grunewald B, Wessig C, Wultsch T, et al. Stiff person syndrome-associated autoantibodies to amphiphysin mediate reduced GABAergic inhibition. Brain 2010; 133: 3166–80.
- Gelpi E, Hoftberger R, Graus F, Ling H, Holton JL, Dawson T, et al. Neuropathological criteria of anti-IgLON5-related tauopathy. Acta Neuropathol 2016; 132: 531–43.
- Geschwind MD, Tan KM, Lennon VA, Barajas RF Jr, Haman A, Klein CJ, et al. Voltage-gated potassium channel autoimmunity mimicking creutzfeldt-jakob disease. Arch Neurol 2008; 65: 1341–6.
- Govert F, Witt K, Erro R, Hellriegel H, Paschen S, Martinez-Hernandez E, et al. Orthostatic myoclonus associated with Caspr2 antibodies. Neurology 2016; 86: 1353–5.
- Graus F, Titulaer MJ, Balu R, Benseler S, Bien CG, Cellucci T, et al. A clinical approach to diagnosis of autoimmune encephalitis. Lancet Neurol 2016; 15: 391–404.
- Greenlee JE, Clawson SA, Hill KE, Wood BL, Tsunoda I, Carlson NG. Purkinje cell death after uptake of anti-Yo antibodies in cerebellar slice cultures. J Neuropathol Exp Neurol 2010; 69: 997–1007.
- Gresa-Arribas N, Arino H, Martinez-Hernandez E, Petit-Pedrol M, Sabater L, Saiz A, et al. Antibodies to inhibitory synaptic proteins in neurological syndromes associated with glutamic acid decarboxylase autoimmunity. PLoS One 2015; 10: e0121364.
- Gresa-Arribas N, Planaguma J, Petit-Pedrol M, Kawachi I, Katada S, Glaser CA, et al. Human neurexin-3alpha antibodies associate with encephalitis and alter synapse development. Neurology 2016; 86: 2235–42.
- Gresa-Arribas N, Titulaer MJ, Torrents A, Aguilar E, McCracken L, Leypoldt F, et al. Antibody titres at diagnosis and during follow-up of anti-NMDA receptor encephalitis: a retrospective study. Lancet Neurol 2014; 13: 167–77.

- Hacohen Y, Dlamini N, Hedderly T, Hughes E, Woods M, Vincent A, et al. N-methyl-D-aspartate receptor antibody-associated movement disorder without encephalopathy. Dev Med Child Neurol 2014; 56: 190–3.
- Hadjivassiliou M, Aeschlimann P, Sanders DS, Maki M, Kaukinen K, Grunewald RA, et al. Transglutaminase 6 antibodies in the diagnosis of gluten ataxia. Neurology 2013; 80: 1740–5.
- Hadjivassiliou M, Aeschlimann P, Strigun A, Sanders DS, Woodroofe N, Aeschlimann D. Autoantibodies in gluten ataxia recognize a novel neuronal transglutaminase. Ann Neurol 2008; 64: 332–43.
- Hampe CS, Petrosini L, De Bartolo P, Caporali P, Cutuli D, Laricchiuta D, et al. Monoclonal antibodies to 65kDa glutamate decarboxylase induce epitope specific effects on motor and cognitive functions in rats. Orphanet J Rare Dis 2013; 8: 82.
- Hegde M, Glass GA, Dalmau J, Christine CW. A case of slow orthostatic tremor, responsive to intravenous immunoglobulin. Mov Disord 2011; 26: 1563–5.
- Hill KE, Clawson SA, Rose JW, Carlson NG, Greenlee JE. Cerebellar Purkinje cells incorporate immunoglobulins and immunotoxins in vitro: implications for human neurological disease and immunotherapeutics. J Neuroinflammation 2009; 6: 31.
- Hoglinger GU, Respondek G, Stamelou M, Kurz C, Josephs KA, Lang AE, et al. Clinical diagnosis of progressive supranuclear palsy: the movement disorder society criteria. Mov Disord 2017; 32: 853–64.
- Hutchinson M, Waters P, McHugh J, Gorman G, O'Riordan S, Connolly S, et al. Progressive encephalomyelitis, rigidity, and myoclonus: a novel glycine receptor antibody. Neurology 2008; 71: 1291–2.
- Irani SR. 'Moonlighting' surface antigens: a paradigm for autoantibody pathogenicity in neurology? Brain 2016; 139 (Pt 2): 304-6.
- Irani SR, Alexander S, Waters P, Kleopa KA, Pettingill P, Zuliani L, et al. Antibodies to Kv1 potassium channel-complex proteins leucine-rich, glioma inactivated 1 protein and contactin-associated protein-2 in limbic encephalitis, Morvan's syndrome and acquired neuromyotonia. Brain 2010; 133: 2734–48.
- Irani SR, Gelfand JM, Al-Diwani A, Vincent A. Cell-surface central nervous system autoantibodies: clinical relevance and emerging paradigms. Ann Neurol 2014; 76: 168–84.
- Irani SR, Michell AW, Lang B, Pettingill P, Waters P, Johnson MR, et al. Faciobrachial dystonic seizures precede Lgi1 antibody limbic encephalitis. Ann Neurol 2011; 69: 892–900.
- Irani SR, Pettingill P, Kleopa KA, Schiza N, Waters P, Mazia C, et al. Morvan syndrome: clinical and serological observations in 29 cases. Ann Neurol 2012; 72: 241–55.
- Irani SR, Stagg CJ, Schott JM, Rosenthal CR, Schneider SA, Pettingill P, et al. Faciobrachial dystonic seizures: the influence of immunotherapy on seizure control and prevention of cognitive impairment in a broadening phenotype. Brain 2013; 136 (Pt 10): 3151–62.
- Iranzo A, Graus F, Clover L, Morera J, Bruna J, Vilar C, et al. Rapid eye movement sleep behavior disorder and potassium channel antibody-associated limbic encephalitis. Ann Neurol 2006; 59: 178–81.
- Iranzo A, Santamaria J, Tolosa E. Idiopathic rapid eye movement sleep behaviour disorder: diagnosis, management, and the need for neuroprotective interventions. Lancet Neurol 2016; 15: 405–19.
- Jain A, Balice-Gordon R. Cellular, synaptic, and circuit effects of antibodies in autoimmune CNS synaptopathies. Handb Clin Neurol 2016; 133: 77–93.
- Jarius S, Franciotta D, Paul F, Ruprecht K, Bergamaschi R, Rommer PS, et al. Cerebrospinal fluid antibodies to aquaporin-4 in neuromyelitis optica and related disorders: frequency, origin, and diagnostic relevance. J Neuroinflammation 2010; 7: 52.
- Jarius S, Steinmeyer F, Knobel A, Streitberger K, Hotter B, Horn S, et al. GABAB receptor antibodies in paraneoplastic cerebellar ataxia. J Neuroimmunol 2013; 256: 94–6.

- Kim SM, Go MJ, Sung JJ, Park KS, Lee KW. Painful tonic spasm in neuromyelitis optica: incidence, diagnostic utility, and clinical characteristics. Arch Neurol 2012; 69: 1026–31.
- Klaas JP, Ahlskog JE, Pittock SJ, Matsumoto JY, Aksamit AJ, Bartleson JD, et al. Adult-onset opsoclonus-myoclonus syndrome. Arch Neurol 2012; 69: 1598–607.
- Klein CJ, Lennon VA, Aston PA, McKeon A, O'Toole O, Quek A, et al. Insights from LGI1 and CASPR2 potassium channel complex autoantibody subtyping. JAMA Neurol 2013; 70: 229–34.
- Klein CJ, Lennon VA, Aston PA, McKeon A, Pittock SJ. Chronic pain as a manifestation of potassium channel-complex autoimmunity. Neurology 2012; 79: 1136–44.
- Krogias C, Hoepner R, Muller A, Schneider-Gold C, Schroder A, Gold R. Successful treatment of anti-Caspr2 syndrome by interleukin 6 receptor blockade through tocilizumab. JAMA Neurol 2013; 70: 1056–9.
- Kunze A, Drescher R, Kaiser K, Freesmeyer M, Witte OW, Axer H. Serial FDG PET/CT in autoimmune encephalitis with faciobrachial dystonic seizures. Clin Nucl Med 2014; 39: e436–8.
- Kurtis MM, Toledano R, Garcia-Morales I, Gil-Nagel A. Immunomodulated parkinsonism as a presenting symptom of LGI1 antibody encephalitis. Parkinsonism Relat Disord 2015; 21: 1286–7.
- Labate A, Quattrone A, Dalmau J, Gambardella A. Anti-N-methyl-Daspartate-glutamic-receptor encephalitis presenting as paroxysmal exercise-induced foot weakness. Mov Disord 2013; 28: 820–2.
- Lancaster E, Dalmau J. Neuronal autoantigens-pathogenesis, associated disorders and antibody testing. Nat Rev Neurol 2012; 8: 380-90.
- Lancaster E, Leypoldt F, Titulaer MJ, Honnorat J, Waters PJ, Reindl M, et al. Immunoglobulin G antibodies to the N-Methyl-D-aspartate receptor are distinct from immunoglobulin A and immunoglobulin M responses. Ann Neurol 2015; 77: 183.
- Lemke JR, Geider K, Helbig KL, Heyne HO, Schutz H, Hentschel J, et al. Delineating the GRIN1 phenotypic spectrum: a distinct genetic NMDA receptor encephalopathy. Neurology 2016; 86: 2171–8.
- Leypoldt F, Hoftberger R, Titulaer MJ, Armangue T, Gresa-Arribas N, Jahn H, et al. Investigations on CXCL13 in anti-N-methyl-D-aspartate receptor encephalitis: a potential biomarker of treatment response. JAMA Neurol 2015; 72: 180–6.
- Lindfors K, Koskinen O, Laurila K, Collin P, Saavalainen P, Haimila K, et al. IgA-class autoantibodies against neuronal transglutaminase, TG6 in celiac disease: no evidence for gluten dependency. Clin Chim Acta 2011; 412: 1187–90.
- Mackay G, Ahmad K, Stone J, Sudlow C, Summers D, Knight R, et al. NMDA receptor autoantibodies in sporadic Creutzfeldt-Jakob disease. J Neurol 2012; 259: 1979–81.
- Manto M, Dalmau J, Didelot A, Rogemond V, Honnorat J. *In vivo* effects of antibodies from patients with anti-NMDA receptor encephalitis: further evidence of synaptic glutamatergic dysfunction. Orphanet J Rare Dis 2010; 5: 31.
- Martin-Garcia E, Mannara F, Gutierrez-Cuesta J, Sabater L, Dalmau J, Maldonado R, et al. Intrathecal injection of P/Q type voltagegated calcium channel antibodies from paraneoplastic cerebellar degeneration cause ataxia in mice. J Neuroimmunol 2013; 261: 53–9.
- Manto MU, Hampe CS, Rogemond V, Honnorat J. Respective implications of glutamate decarboxylase antibodies in stiff person syndrome and cerebellar ataxia. Orphanet J Rare Dis 2011; 6: 3.
- Martinez-Hernandez E, Arino H, McKeon A, Iizuka T, Titulaer MJ, Simabukuro MM, et al. Clinical and immunologic investigations in patients with stiff-person spectrum disorder. JAMA Neurol 2016; 73: 714–20.
- McKasson M, Clardy SL, Clawson SA, Hill KE, Wood B, Carlson N, et al. Voltage-gated calcium channel autoimmune cerebellar degeneration: Case and study of cytotoxicity. Neurol Neuroimmunol Neuroinflamm 2016; 3: e222.
- McKeon A, Ahlskog JE, Britton JW, Lennon VA, Pittock SJ. Reversible extralimbic paraneoplastic encephalopathies with large

abnormalities on magnetic resonance images. Arch Neurol 2009; 66: 268-71.

- McKeon A, Lennon VA, Pittock SJ, Kryzer TJ, Murray J. The neurologic significance of celiac disease biomarkers. Neurology 2014; 83: 1789–96.
- McKeon A, Martinez-Hernandez E, Lancaster E, Matsumoto JY, Harvey RJ, McEvoy KM, et al. Glycine receptor autoimmune spectrum with stiff-man syndrome phenotype. JAMA Neurol 2013; 70: 44–50.
- McKeon A, Pittock SJ, Glass GA, Josephs KA, Bower JH, Lennon VA, et al. Whole-body tremulousness: isolated generalized polymyoclonus. Arch Neurol 2007; 64: 1318–22.
- Meinck HM, Faber L, Morgenthaler N, Seissler J, Maile S, Butler M, et al. Antibodies against glutamic acid decarboxylase: prevalence in neurological diseases. J Neurol Neurosurg Psychiatry 2001; 71: 100–3.
- Mikasova L, De Rossi P, Bouchet D, Georges F, Rogemond V, Didelot A, et al. Disrupted surface cross-talk between NMDA and Ephrin-B2 receptors in anti-NMDA encephalitis. Brain 2012; 135 (Pt 5): 1606–21.
- Mohammad SS, Fung VS, Grattan-Smith P, Gill D, Pillai S, Ramanathan S, et al. Movement disorders in children with anti-NMDAR encephalitis and other autoimmune encephalopathies. Mov Disord 2014a; 29: 1539–42.
- Mohammad SS, Sinclair K, Pillai S, Merheb V, Aumann TD, Gill D, et al. Herpes simplex encephalitis relapse with chorea is associated with autoantibodies to N-Methyl-D-aspartate receptor or dopamine-2 receptor. Mov Disord 2014b; 29: 117–22.
- Morris-Berry CM, Pollard M, Gao S, Thompson C, Singer HS. Antistreptococcal, tubulin, and dopamine receptor 2 antibodies in children with PANDAS and Tourette syndrome: single-point and longitudinal assessments. J Neuroimmunol 2013; 264: 106–13.
- Moscato EH, Peng X, Jain A, Parsons TD, Dalmau J, Balice-Gordon RJ. Acute mechanisms underlying antibody effects in anti-N-methyl-D-aspartate receptor encephalitis. Ann Neurol 2014; 76: 108–19.
- Murinson BB, Guarnaccia JB. Stiff-person syndrome with amphiphysin antibodies: distinctive features of a rare disease. Neurology 2008; 71: 1955–8.
- Naasan G, Irani SR, Bettcher BM, Geschwind MD, Gelfand JM. Episodic bradycardia as neurocardiac prodrome to voltage-gated potassium channel complex/leucine-rich, glioma inactivated 1 antibody encephalitis. JAMA Neurol 2014; 71: 1300–4.
- Ohkawa T, Fukata Y, Yamasaki M, Miyazaki T, Yokoi N, Takashima H, et al. Autoantibodies to epilepsy-related LGI1 in limbic encephalitis neutralize LGI1-ADAM22 interaction and reduce synaptic AMPA receptors. J Neurosci 2013; 33: 18161–74.
- O'Toole O, Lennon VA, Ahlskog JE, Matsumoto JY, Pittock SJ, Bower J, et al. Autoimmune chorea in adults. Neurology 2013; 80: 1133–44.
- Peterson K, Rosenblum MK, Kotanides H, Posner JB. Paraneoplastic cerebellar degeneration. I. A clinical analysis of 55 anti-Yo antibodypositive patients. Neurology 1992; 42: 1931–7.
- Petit-Pedrol M, Armangue T, Peng X, Bataller L, Cellucci T, Davis R, et al. Encephalitis with refractory seizures, status epilepticus, and antibodies to the GABAA receptor: a case series, characterisation of the antigen, and analysis of the effects of antibodies. Lancet Neurol 2014; 13: 276–86.
- Pettingill P, Kramer HB, Coebergh JA, Pettingill R, Maxwell S, Nibber A, et al. Antibodies to GABAA receptor alpha1 and gamma2 subunits: clinical and serologic characterization. Neurology 2015; 84: 1233–41.
- Piepgras J, Holtje M, Michel K, Li Q, Otto C, Drenckhahn C, et al. Anti-DPPX encephalitis: pathogenic effects of antibodies on gut and brain neurons. Neurology 2015; 85: 890–7.
- Pittock SJ, Lucchinetti CF, Lennon VA. Anti-neuronal nuclear autoantibody type 2: paraneoplastic accompaniments. Ann Neurol 2003; 53: 580–7.

- Pittock SJ, Parisi JE, McKeon A, Roemer SF, Lucchinetti CF, Tan KM, et al. Paraneoplastic jaw dystonia and laryngospasm with antineuronal nuclear autoantibody type 2 (anti-Ri). Arch Neurol 2010; 67: 1109–15.
- Pittock SJ, Yoshikawa H, Ahlskog JE, Tisch SH, Benarroch EE, Kryzer TJ, et al. Glutamic acid decarboxylase autoimmunity with brainstem, extrapyramidal, and spinal cord dysfunction. Mayo Clin Proc 2006; 81: 1207–14.
- Planagumà J, Haselmann H, Mannara F, Petit-Pedrol M, Grünewald B, Aguilar E, et al. Ephrin-B2 prevents N-methyl-D-aspartate receptor antibody effects on memory and neuroplasticity. Ann Neurol 2016; 80: 388–400.
- Planaguma J, Leypoldt F, Mannara F, Gutierrez-Cuesta J, Martin-Garcia E, Aguilar E, et al. Human N-methyl D-aspartate receptor antibodies alter memory and behaviour in mice. Brain 2015; 138 (Pt 1): 94–109.
- Provini F, Marconi S, Amadori M, Guaraldi P, Pierangeli G, Cortelli P, et al. Morvan chorea and agrypnia excitata: when video-polysomnographic recording guides the diagnosis. Sleep Med 2011; 12: 1041–3.
- Pruss H, Finke C, Holtje M, Hofmann J, Klingbeil C, Probst C, et al. N-methyl-D-aspartate receptor antibodies in herpes simplex encephalitis. Ann Neurol 2012a; 72: 902–11.
- Pruss H, Holtje M, Maier N, Gomez A, Buchert R, Harms L, et al. IgA NMDA receptor antibodies are markers of synaptic immunity in slow cognitive impairment. Neurology 2012b; 78: 1743–53.
- Ramaekers VT, Rothenberg SP, Sequeira JM, Opladen T, Blau N, Quadros EV, et al. Autoantibodies to folate receptors in the cerebral folate deficiency syndrome. N Engl J Med 2005; 352: 1985–91.
- Ramakrishnan S. Human ephrin-like receptor. Google Patents, 2003. http://google.com/patents/WO2001072833A3?cl=en
- Rubio-Agusti I, Dalmau J, Sevilla T, Burgal M, Beltran E, Bataller L. Isolated hemidystonia associated with NMDA receptor antibodies. Mov Disord 2011; 26: 351–2.
- Sabater L, Gaig C, Gelpi E, Bataller L, Lewerenz J, Torres-Vega E, et al. A novel non-rapid-eye movement and rapid-eye-movement parasomnia with sleep breathing disorder associated with antibodies to IgLON5: a case series, characterisation of the antigen, and postmortem study. Lancet Neurol 2014; 13: 575–86.
- Sabater L, Planaguma J, Dalmau J, Graus F. Cellular investigations with human antibodies associated with the anti-IgLON5 syndrome. J Neuroinflammation 2016; 13: 226.
- Sanz R, Ferraro GB, Fournier AE. IgLON cell adhesion molecules are shed from the cell surface of cortical neurons to promote neuronal growth. J Biol Chem 2015; 290: 4330–42.
- Scharf M, Miske R, Heidenreich F, Giess R, Landwehr P, Blocker IM, et al. Neuronal Na<sup>+</sup>/K<sup>+</sup> ATPase is an autoantibody target in paraneoplastic neurologic syndrome. Neurology 2015; 84: 1673–9.
- Shams'ili S, Grefkens J, de Leeuw B, van den Bent M, Hooijkaas H, van der Holt B, et al. Paraneoplastic cerebellar degeneration associated with antineuronal antibodies: analysis of 50 patients. Brain 2003; 126 (Pt 6): 1409–18.
- Sillevis Smitt P, Kinoshita A, De Leeuw B, Moll W, Coesmans M, Jaarsma D, et al. Paraneoplastic cerebellar ataxia due to autoantibodies against a glutamate receptor. N Engl J Med 2000; 342: 21–7.
- Sommer C, Weishaupt A, Brinkhoff J, Biko L, Wessig C, Gold R, et al. Paraneoplastic stiff-person syndrome: passive transfer to rats by means of IgG antibodies to amphiphysin. Lancet 2005; 365: 1406–11.
- Stamelou M, Plazzi G, Lugaresi E, Edwards MJ, Bhatia KP. The distinct movement disorder in anti-NMDA receptor encephalitis may be related to status dissociatus: a hypothesis. Mov Disord 2012; 27: 1360–3.
- Stamelou M, Quinn NP, Bhatia KP. "Atypical" atypical parkinsonism: new genetic conditions presenting with features of progressive supranuclear palsy, corticobasal degeneration, or multiple system atrophya diagnostic guide. Mov Disord 2013; 28: 1184–99.

- Standaert DG, Testa CM, Young AB, Penney JB Jr. Organization of N-methyl-D-aspartate glutamate receptor gene expression in the basal ganglia of the rat. J Comp Neurol 1994; 343: 1–16.
- Stenberg R, Hadjivassiliou M, Aeschlimann P, Hoggard N, Aeschlimann D. Anti-transglutaminase 6 antibodies in children and young adults with cerebral palsy. Autoimmune Dis 2014; 2014: 237107.
- Strupp M, Kalla R, Claassen J, Adrion C, Mansmann U, Klopstock T, et al. A randomized trial of 4-aminopyridine in EA2 and related familial episodic ataxias. Neurology 2011; 77: 269–75.
- Tan KM, Lennon VA, Klein CJ, Boeve BF, Pittock SJ. Clinical spectrum of voltage-gated potassium channel autoimmunity. Neurology 2008; 70: 1883–90.
- Titulaer MJ, McCracken L, Gabilondo I, Armangue T, Glaser C, Iizuka T, et al. Treatment and prognostic factors for long-term outcome in patients with anti-NMDA receptor encephalitis: an observational cohort study. Lancet Neurol 2013; 12: 157–65.
- Tobin WO, Lennon VA, Komorowski L, Probst C, Clardy SL, Aksamit AJ, et al. DPPX potassium channel antibody: frequency, clinical accompaniments, and outcomes in 20 patients. Neurology 2014; 83: 1797–803.
- Tofaris GK, Irani SR, Cheeran BJ, Baker IW, Cader ZM, Vincent A. Immunotherapy-responsive chorea as the presenting feature of LGI1antibody encephalitis. Neurology 2012; 79: 195–6.
- Tomimitsu H, Arimura K, Nagado T, Watanabe O, Otsuka R, Kurono A, et al. Mechanism of action of voltage-gated K+ channel antibodies in acquired neuromyotonia. Ann Neurol 2004; 56: 440–4.
- Tuzun E, Erdag E, Durmus H, Brenner T, Turkoglu R, Kurtuncu M, et al. Autoantibodies to neuronal surface antigens in thyroid antibody-positive and -negative limbic encephalitis. Neurol India 2011; 59: 47–50.
- Udani V, Desai N, Botre A. Partial manifestation of anti-NMDA-R encephalitis with predominant movement disorder. Mov Disord Clin Pract 2016; 3: 80–2.
- Verkman AS, Phuan PW, Asavapanumas N, Tradtrantip L. Biology of AQP4 and anti-AQP4 antibody: therapeutic implications for NMO. Brain Pathol 2013; 23: 684–95.
- Vigliani MC, Honnorat J, Antoine JC, Vitaliani R, Giometto B, Psimaras D, et al. Chorea and related movement disorders of paraneoplastic origin: the PNS EuroNetwork experience. J Neurol 2011; 258: 2058–68.
- Vitali P, Maccagnano E, Caverzasi E, Henry RG, Haman A, Torres-Chae C, et al. Diffusion-weighted MRI hyperintensity patterns differentiate CJD from other rapid dementias. Neurology 2011; 76: 1711–19.
- Wang JL, Yang X, Xia K, Hu ZM, Weng L, Jin X, et al. TGM6 identified as a novel causative gene of spinocerebellar ataxias using exome sequencing. Brain 2010; 133 (Pt 12): 3510–18.
- Werner C, Pauli M, Doose S, Weishaupt A, Haselmann H, Grunewald B, et al. Human autoantibodies to amphiphysin induce defective presynaptic vesicle dynamics and composition. Brain 2016; 139 (Pt 2): 365–79.
- Witherick J, Highley JR, Hadjivassiliou M. Pathological findings in a case of stiff person syndrome with anti-GAD antibodies. Mov Disord 2011; 26: 2138–9.
- Xia C, Dubeau F. Teaching video NeuroImages: dystonic posturing in anti-NMDA receptor encephalitis. Neurology 2011; 76: e80.
- Yap SM, Lynch T, MacMahon P, Murray B. Paraneoplastic atypical parkinsonism with anti-CRMP5 antibodies and severe caudate and putaminal hypometabolism on 18-fluorodeoxyglucose positron emission tomography of the brain. Mov Disord Clin Pract 2017; 4: 263–5.
- Yu Z, Kryzer TJ, Griesmann GE, Kim K, Benarroch EE, Lennon VA. CRMP-5 neuronal autoantibody: marker of lung cancer and thymoma-related autoimmunity. Ann Neurol 2001; 49: 146–54.
- Yuki N, Sato S, Tsuji S, Ohsawa T, Miyatake T. Frequent presence of anti-GQ1b antibody in Fisher's syndrome. Neurology 1993; 43: 414–17.