Chlorhexidine-induced anaphylaxis occurring in the workplace in a health-care worker: case report and review of the literature

Alessandra Toletone¹, Guglielmo Dini^{1,2}, Emanuela Massa¹, Nicola Luigi Bragazzi¹, Patrizia Pignatti³, Susanna Voltolini⁴, Paolo Durando^{1,2}

¹ Department of Health Sciences (DISSAL), Occupational Medicine, University of Genoa, Italy

² Occupational Medicine Unit, Policlinic Hospital San Martino, Genoa, Italy

³Allergy and Immunology Unit, Istituti Clinici Scientifici Maugeri, IRCCS, Pavia, Italy

⁴ Allergy Unit, Policlinic Hospital San Martino, Genoa, Italy

KEY WORDS: Chlorhexidine; occupational anaphylaxis; health-care worker; disinfectant; sensitizers

PAROLE CHIAVE: Clorexidina; anafilassi occupazionale; operatore sanitario; disinfettante; sensibilizzanti

SUMMARY

Background: Chlorhexidine has been widely used in the occupational field as an effective antiseptic and disinfectant, especially in the health-care services. Several cases of allergic reactions to chlorhexidine have been reported, both in the general population and in workers. Objectives: To describe a case of occupational chlorhexidine-induced severe anaphylaxis that occurred in the workplace in a health-care worker (HCW) and to update the literature on chlorhexidine as a possible occupational allergen. Methods: We report a case of a severe anaphylactic reaction that occurred in the workplace in a 63-year-old man, who had worked as a dentist for over 20 years. We also carried out a systematic review of the literature according to the PRISMA guidelines. No time or language filters were applied. Only occupational case-reports and case-series were included. Results: The causative role of chlorhexidine was suspected owing to the presence of chlorhexidine-containing products in the workplace. Positive results on the Basophil Activation Test confirmed the diagnosis of immediate chlorhexidine-induced hypersensitivity reaction and excluded a role of other disinfectants. No other causes of anaphylaxis were suspected. Our systematic literature review identified 14 cases of occupational chlorhexidine-induced allergy among HCWs; in these cases, the clinical presentation was mild and the symptoms resolved. No cases of systemic reactions in the workplace were reported. Conclusions: This is the first report of chlorhexidine-induced severe anaphylaxis occurring in the workplace. This case report underlines the importance of investigating and being aware of individual and environmental risk factors in the occupational field, which can cause, albeit infrequently, severe reactions with serious consequences.

Riassunto

«Anafilassi da clorexidina sul luogo di lavoro in un operatore sanitario: case report e revisione della letteratura». Introduzione: La clorexidina è ampiamente utilizzata in ambito occupazionale come efficace prodotto antisettico e

Pervenuto il 17.7.2017 - Revisione pervenuta il 18.12.2017 - Accettato il 22.12.2017

Massa E, Toletone A, Dini G, Durando P, Voltolini S. Anafilassi occupazionale da disinfettanti: case report. Published in Giornale Italiano di Medicina del Lavoro ed Ergonomia, Vol. XXXVIII – Suppl. N. 3 July-September 2016 – Communications and Posters. Presented as oral communication at the 79th Congresso Nazionale Società Italiana di Medicina del Lavoro ed Igiene Industriale (SIMLII), Rome, 21st-23nd September 2016.

open access www.lamedicinadellavoro.it

Corrispondenza: Dr. Alessandra Toletone, Department of Health Sciences (DISSAL), Postgraduate School in Occupational Medicine, University of Genoa, L.go R. Benzi, 10 (Building 3), 16132 Genoa, Italy - E-mail: alessandra.toletone@edu.unige.it

disinfettante, specialmente nei servizi sanitari. Sono noti numerosi casi di reazioni allergiche a clorexidina sia nella popolazione generale sia nei lavoratori. Obiettivi: Descrivere un caso di anafilassi occupazionale da clorexidina avvenuta sul posto di lavoro in un operatore sanitario, e aggiornare la letteratura sulla clorexidina come possibile allergene professionale. Metodi: Riportiamo un caso di reazione anafilattica grave avvenuta sul posto di lavoro in un uomo di 63 anni, odontoiatra da oltre vent'anni. Abbiamo inoltre effettuato una revisione sistematica della letteratura secondo le linee guida PRISMA, senza filtri temporali o linguistici, includendo solo case report e case-series di tipo occupazionale. Risultati: Il ruolo causale della clorexidina è stato sospettato per via della presenza di prodotti contenenti clorexidina sul posto di lavoro. I risultati postivi del Test di Attivazione dei Basofili hanno confermato la diagnosi di ipersensibilità immediata a clorexidina, e hanno escluso il ruolo di altri disinfettanti. Nessun'altra causa di anafilassi è stata sospettata. La nostra revisione sistematica della letteratura ha identificato 14 casi di allergia occupazionale a clorexidina in operatori sanitari; in tali casi le manifestazioni cliniche erano lievi e con risoluzione dei sintomi. Non è stato riportato nessun caso di reazione sistemica sul posto di lavoro. Conclusioni: Questo è il primo caso di reazione anafilattica grave da clorexidina avvenuta sul posto di lavoro. Questo caso clinico sottolinea l'importanza di indagare e conoscere i fattori di rischio individuali e ambientali in ambito occupazionale, potenziali cause, anche se non frequentemente, di reazioni severe con gravi conseguenze.

INTRODUCTION

Since its introduction in 1954, chlorhexidine, a synthetic bis-biguanide, has been widely used in the occupational field as an effective antiseptic and disinfectant, especially in the health-care services (e.g., peri-operative medicine and anesthesiology), for skin preparation, coating central venous lines and urinary catheters, and so on. Furthermore, chlorhexidine is one of the most commonly prescribed antimicrobial agents in the dental field (28), and can be found in a variety of therapeutics, including over-the-counter products (26). An increasing number of cases of delayed (type – IV, mediated by the cells of the immune system) and immediate (type I, IgE-mediated) hypersensitivity to chlorhexidine, including anaphylaxis, have been reported in the general population, particularly among surgical patients (e.g., in urology and gynecology). Chlorhexidine has been recognized as a cause of type – IV reactions such as allergic contact dermatitis, urticaria, photodermatitis and drug-related skin eruptions (5, 10, 12, 15, 17, 18, 20). Chlorhexidine IgE-mediated reactions can be very severe, with facial flushing, swelling and paresthesia, generalized urticaria or itching, difficulty in breathing and reduced blood pressure, and can require aggressive treatment with adrenaline. Rare anaphylactic reactions to chlorhexidine, first reported in 1984, are potentially life-threatening (20). The phenomenon

has been more frequently described in the occupational field, especially among Health-care Workers (HCWs), and may impair their occupational activity (1, 8, 14, 16).

Here, we report a case of occupational chlorhexidine-induced severe anaphylaxis that occurred in the workplace in a HCW. We also update the literature on chlorhexidine as a possible occupational allergen.

METHODS

This case is reported in accordance with the CARE checklist (4).

Moreover, our systematic review of the literature was carried out in accordance with the Preferred Reporting Items for Systematic reviews and Meta-analyses (PRISMA) guidelines (11); we used a string of appropriate keywords, including "allergy", "chlorhexidine" and "workers", connected with ad hoc Boolean operators. Medical subject headings (MeSH) and wild-card options were utilized when appropriate. No time or language filters were applied. Only occupational case-reports and case-series were included. One study was excluded. All references cited in the studies included were searched in an iterative way, until no new study could be found. Target journals were extensively hand-searched. Further details of the search strategy used in the systematic review are shown in table 1.

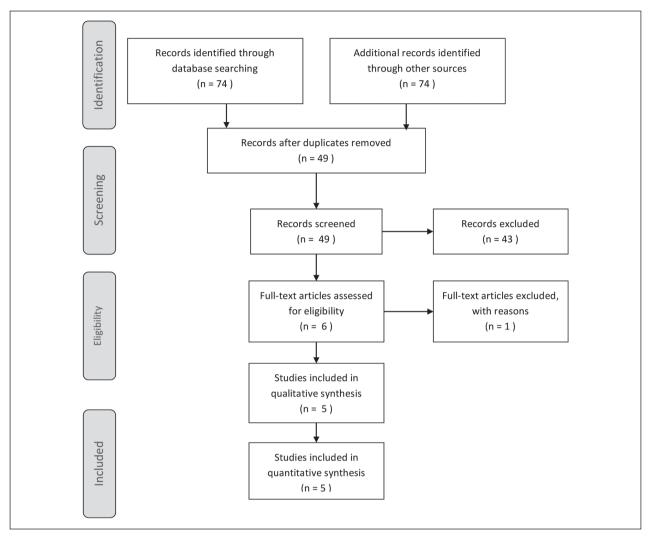

Figure 1 - PRISMA 2009 Flow Diagram

For each study included, the following data were extracted: surname of first author, year of publication, country, age, gender, occupational activity of the patient(s), allergic history, type of exposure, clinical pictures, diagnosis, management/treatment and health outcome of the case.

RESULTS

This case of anaphylaxis involved a 63-year-old non-atopic man who had been employed as a dentist for over 20 years in outpatient dental clinics.

In August 2015, while at work, he experienced a systemic reaction characterized by the rapid on-

set of acute and diffuse urticaria and recurrent loss of consciousness; he was immediately treated with steroids and epinephrine in the workplace. At the Emergency Department, anaphylactic shock was suspected. More than one year earlier, he had referred two episodes of transitory loss of consciousness at work, without other typical characteristics of anaphylaxis; these episodes were attributed to laryngeal hyper-reactivity. Skin Prick Tests (SPTs) for common inhalant and latex allergens were negative.

Three months later the man was evaluated at the Allergy Unit of the San Martino Teaching Hospital in Genoa. Determination of Immuno-CAP (Thermo Fisher Scientific) for chlorhexidine-specific IgE

Search strategy item	Details
Keywords	Chlorhexidine AND (anaphylaxis OR allergy OR allergic OR hypersensitization) AND (worker OR work-related OR workplace OR occupational)
Databases/ <i>thesauri</i> searched	PubMed/MEDLINE, Scopus, Web of Science, Google Scholar
Inclusion criteria	P: workers I: occupational exposure to chlorhexidine Study design: case-report, case-series
Exclusion criteria	Studies not dealing with occupational population Study design: cross-sectional studies, reviews (including systematic reviews and meta-analy- ses), Letters to editor, commentaries, expert opinions
Time filter	None applied
Language filter	None applied
Target journals	Allergo journal international; Allergologia et immunopathologia; Allergy; Annals of allergy, asthma and immunology; Australasian Journal of Dermatology, Chemical immunology and allergy; Clinical and experimental allergy; Clinical and experimental immunology; Contact dermatitis; Current opinion in allergy and clinical immunology; Dermatitis; European annals of allergy and clinical immunology; International archives of allergy and immunology; International Review of Allergology and Clinical Immunology; Journal of investigational allergology and clinical immunology; Journal of occupational health; Occupational medicine; Skinmed; The journal of allergy and clinical immunology

Table 1 - Details of search strategy used in the systematic review

P: Participants

I: Interventions

(sIgE) was prescribed. The result was 0.04 kU/L, together with a value of 46.7 kU/L of total IgE. A Basophil Activation Test (BAT) was also performed for all the products used in the workplace before the onset of anaphylaxis: indeed, the man's working environment had previously been sanitized by means of an aerosol spray of various products containing phenol, ortho-phthalaldehyde and chlorhexidine. As the man had not worn any facial protection, he had been exposed via inhalation. BAT evaluates the expression of the activation marker CD63 on the membrane of basophils. The test is considered positive when CD63 on basophils incubated with the suspected agent is higher than 5.0% and when this expression is twice as high as that obtained with the wash buffer (stimulation index SI >2.0) (7). A clearly positive CD63 expression (14.5%) and SI=6.0 were recorded for chlorhexidine. This result was confirmed by testing a mouthwash containing chlorhexidine (CD63=9.6% and SI=4.0). All the other disinfectants tested proved negative (CD63 <5.0%

and SI<2.0). The same disinfectant containing chlorhexidine proved negative in other sera, which were used as a negative control, as per usual laboratory procedures. The product that triggered the immediate systemic hypersensitivity reaction was a 2.0% solution chlorhexidine digluconate, mixed with other components (tetradecyltrimethylammonium bromide, dodecyltrimethylammonium bromide, isopropanol).

The systematic literature review retrieved and included 14 cases of chlorhexidine-induced allergy in HCWs. The characteristics of these cases are outlined in table 2. Exposure was mainly due to handwashing with products containing chlorhexidine. In most cases, the clinical presentation was characterized by itching, redness and urticaria. Two cases of occupational asthma were also reported. Symptoms were generally mild and not persistent. The only anaphylactic reaction occurred in a nurse. In this case, some mild symptoms (i.e., urticaria and mild dyspnea) had occurred outside the workplace, dur-

Table 2 - G	eneral charae	cteristic	cs of 14 ca	Table 2 - General characteristics of 14 cases of occupational allergic reactions to chlorhexidine	l allergic re	actions to chlorhe	xidine			
Reference	Country	Age	Gender	Occupational activity	Allergic history	Type of exposure	Clinical picture	Diagnosis	Management/Treatment	Health outcome
Nagendran et al., 2009	UK	31	Female	Oncology- nurse	No	Chlorhexidine hand-washes	Itching and redness of wrists and forearms, urticaria	Clinical, SPT sIgE	3 months after switching to non-chlorhexidine hand washes	Resolution of symptoms
Nagendran et al., 2009	UK	51	Female	Theatre-nurse	No	Chlorhexidine hand-washes	Itching and urticarial rash	Clinical sIgE	Switching to non- chlorhexidine hand washes	Resolution of symptoms
Nagendran et al., 2009	UK	35	Female	Endoscopy nurse	No	Powdered latex gloves + chlorhexidine hand-washes	Itching, redness of hands, rhinitis	Clinical, SPT slgE	Avoiding wearing powdered latex gloves	Persistence of symptoms
Nagendran et al., 2009	UK	43	Female	Domestic nurse	No	Chlorhexidine hand-washes	Hand dermatitis with secondary infection, urticaria of forearms	Clinical, SPT sIgE	Flucloxacillin and Dermovate, avoiding wearing powdered latex gloves	Resolution of symptoms
Toholka and Nixon, 2013	Australia	21	Female	Graduate nurse	No	Chlorhexidine- based skin cleansers	Facial erythematous, pruritic eruption with localized edema	Clinical Patch tests	Oral corticosteroids, avoiding chlorhexidine- based skin cleansers	Resolution of symptoms
Toholka and Nixon, 2013	Australia	20	Female	Nursing student	No	Chlorhexidine- based hand rub	Papular eruption	Clinical Patch tests	Avoiding chlorhexidine- based hand rub and other products	Resolution of symptoms
Toholka and Nixon, 2013	Australia	21	Female	Nursing student	Yes (atopic eczema)	Chlorhexidine- based skin cleansers	Recurrent episodes of dermatitis	Clinical Patch tests	Avoiding chlorhexidine- based other products	Resolution of symptoms
Toholka and Nixon, 2013	Australia	28	Female	Intensive care nurse	No	Chlorhexidine- based skin cleansers	Recurrent episodes of dermatitis	Clinical Patch tests	Avoiding chlorhexidine- based products	Resolution of symptoms
										(continued)

72

lable 2 (con	ר - (panuti	eneral	character	istics of 14 cases o	f occupation	al allergic reaction	1able 2 (continued) - General characteristics of 14 cases of occupational allergic reactions to chlorhexidine			
Reference	Country	Age	Gender	Occupational activity	Allergic history	Type of exposure	Clinical picture	Diagnosis	Management/Treatment	Health outcome
Waclawaski et al., 1989	UK	54	Female	Nursing auxiliary	No	Chlorhexidine aerosols	Asthma	Clinical Spirometry	Not available	Not available
Waclawaski et al., 1989	UK	43	Female	Midwife	No	Chlorhexidine aerosols	Asthma	Clinical Spirometry	Not available	Not available
Wittczak et al., 2013	Poland	46	Female	Nurse in the internal medicine ward	No.	Use of chlorhexidine as disinfectant in different medical procedures	Non-productive cough and dyspnea with wheezing	Clinical SPT slgE Specific challenge tests	Not available	Not available
Wittczak et al., 2013	Poland	34	Female	Nurse in the pediatric nephrology ward	Ŷ	Use of chlorhexidine as disinfectant in different medical procedures	Recurrent non- productive cough, dyspnea with wheczing, rhinorrhea and paroxysmal sneezing	Clinical, SPT slgE Specific challenge tests	Not available	Not available
Wittczak et Poland al., 2013	Poland	45	Female	Nurse in the cardiology ward	Ŷ	Tooth brushing with chlorhexidine- containing toothpaste	Dyspnea and urticaria	Clinical, SPT SIgE Specific challenge tests (stopped due to anaphylactic reaction)	Not available	Not available
Vu et al., 2017	Australia	49	Female	Endoscopy technician	Yes (contact dermatitis, allergy to aspirin)	Chlorhexidine- based hand rub	Urticaria on the hands and arms, chest tightness, dyspnea	Clinical, SPT, Patch tests	Avoiding chlorhexidine- based products	Resolution of symptoms

Table 2 (continued) - General characteristics of 14 cases of occupational allergic reactions to chlorhexidine

OCCUPATIONAL CHLORHEXIDINE-INDUCED ANAPHYLAXIS

73

sIgE: Specific IgE; SPT: Skin Prick Test

ing tooth brushing with chlorhexidine-containing toothpaste, and the anaphylactic reaction arose subsequently, during a specific inhalation challenge test with chlorhexidine (31).

DISCUSSION

To the best of our knowledge, this is the first report of occupational chlorhexidine-induced severe anaphylaxis occurring in the workplace.

Our results show that chlorhexidine, a wellknown allergen in non-professional settings (19), should be considered a possible occupational allergen able to cause, albeit infrequently, severe reactions with serious consequences (13, 24).

Allergic sensitization to antiseptics/disinfectants containing chlorhexidine could be frequent and is likely to increase given the widespread utilization of these products in health-care settings, and hence the chronic exposure of workers. In our case, the sanitation procedures carried out in the dental clinics included daily cleaning and disinfection of environmental surfaces with aerosol products containing antiseptic/disinfectant.

The first two cases of asthma, which were confirmed by means of occupational challenge, were reported in 1989 by Waclawaski et al. (30), and revealed the risk of using chlorhexidine aerosol in health-care settings.

In 2003 a Danish cross-sectional study failed to ascertain any laboratory-confirmed allergy to chlorhexidine among 104 HCWs recruited (physicians, nurses, auxiliary staff); the authors concluded that IgE sensitization was a very rare event in the occupational field, despite considerable exposure (6).

In 2009, Nagendran et al. identified the first confirmed occupational IgE-mediated chlorhexidine allergy among HCW with itching, urticarial rash and rhinitis, confirming the diagnosis in 4 (7.7%) of the 52 patients investigated (14).

The three cases described in 2013 by Wittczak et al. demonstrated that occupational allergy to chlorhexidine could be characterized by several clinical forms, such as cutaneous, respiratory or even systemic manifestations (31).

Occupational cases of cutaneous symptoms had already been described elsewhere (23), but only in 2013 did Toholka et al. report a case of contact allergy sensitization, confirmed by Patch Tests, in 10 (2%) out of 541 HCWs, a higher rate than previously documented (27).

In 2016, Ibler et al. studied a sample of 120 HCWs by performing allergy tests; chlorhexidinemediated delayed-type and immediate-type hypersensitivity was found in 1 participant (<1%). However, they concluded that, owing to widespread exposure, chlorhexidine should be included in occupational allergy investigations in HCWs (8).

Recently, Vu et al. described a case of immediate hypersensitivity to chlorhexidine in an endoscopy technician, with a history of urticaria and respiratory symptoms, which was confirmed by means of SPTs (29).

The literature reports very few cases of allergic reactions in professional categories other than HCWs, such as agricultural workers (9).

Diagnosis is usually based on the subject's clinical history, SPTs and serum-specific IgE in cases of clinical immediate-type manifestations (14). However, in cases of severe reaction, skin tests are deemed unethical and BAT may be carried out: this is another reliable in vitro diagnostic tool, though not usually available (2, 3).

In our case report, diagnostic procedures did not include SPTs for antiseptics because of the severity of the reaction and the fact that sIgE, measured three months after the reaction, showed low values. By contrast, positive BAT results confirmed the suspicion of an immediate chlorhexidine-induced hypersensitivity reaction and excluded a role of other disinfectants, which proved negative. The contradictory results yielded by BAT and sIgE for chlorhexidine may have been due to the different sensitivity of the two tests; indeed, basophil activation is triggered by the cross-linking of membrane IgE even when total and sIgE are low, while sIgE are detected in serum with a great dilution factor.

CONCLUSIONS

Hypersensitivity to chlorhexidine appears to be a rare phenomenon, though it may be overlooked and hence under-reported. In view of the widespread use of chlorhexidine to control infections in healthcare settings, and the consequent high exposure of HCWs, the present case report underlines the importance of better investigating individual and environmental risk factors that may lead to chlorhexidine sensitization among employees.

As anaphylaxis and other severe systemic allergic reactions have serious consequences for both the health and productivity of workers, this issue needs to be more thoroughly investigated in order to acquire further knowledge for use in planning proper prevention strategies.

Appropriate health surveillance programs in these occupational settings should consider the implications of exposure to chlorhexidine in order to prevent life-threatening events. In this regard, it is noteworthy that workers who are sensitized to specific allergens in the workplace may also develop anaphylaxis outside (22, 31), creating further difficulties for the proper management of this severe clinical picture. Adequate information should be made available to the medical community, which generally has scant knowledge of the side effects of chlorhexidine and its potential severe adverse reactions (25).

No potential conflict of interest relevant to this article was reported by the authors

REFERENCES

- Chaari N, Sakly A, Amri C, et al: Occupational allergy in healthcare workers. Recent Pat Inflamm Allergy Drug Discov 2010; 4: 65-74
- 2. Ebo DG, Bridts CH, Stevens WJ: Anaphylaxis to an urethral lubricant: chlorhexidine as the "hidden" allergen. Acta Clin Belg 2004; 59: 358-360
- Ebo DG, Bridts CH, Stevens WJ: IgE-mediated anaphylaxis from chlorhexidine: diagnostic possibilities. Contact Dermatitis 2006; 55: 301-302
- 4. Gagnier JJ, Kienle G, Altman DG, et al: The CARE guidelines: consensus-based clinical case report guideline development. J Clin Epidemiol 2014; 67: 46-51
- Garvey LH, Roed-Petersen J, Husum B: Anaphylactic reactions in anaesthetised patients - four cases of chlorhexidine allergy. Acta Anaesthesiol Scand 2001; 45: 1290-1294
- 6. Garvey LH, Roed-Petersen J, Husum B: Is there a risk of sensitization and allergy to chlorhexidine in health care workers? Acta Anaesthesiol Scand 2003; 47: 720-724

- Hausmann OV, Gentinetta T, Bridts CH, et al: The basophil activation test in immediate-type drug allergy. Immunol Allergy Clin North Am 2009; 29: 555-566
- 8. Ibler KS, Jemec GB, Garvey LH, et al: Prevalence of delayed-type and immediate-type hypersensitivity in healthcare workers with hand eczema. Contact Dermatitis 2016; 75: 223-229
- 9. Kiec-Swierczynska M, Krecisz B, Swierczynska-Machura D: Contact allergy in agricultural workers. Exogenous Dermatology 2003; 2: 246-251
- Krautheim AB, Jermann TH, Bircher AJ: Chlorhexidine anaphylaxis: case report and review of the literature. Contact Dermatitis 2004; 50: 113-116
- Liberati A, Altman D Tetzlaff J et al: The PRISMA statement for reporting systematic reviews and meta-analyses of studies that evaluate healthcare interventions: explanation and elaboration. BMJ 2009; 339: b2700
- Liippo J, Kousa P, Lalmmintausta K: The relevance of chlorhexidine contact allergy. Contact Dermatitis 2011; 64: 229-234
- Moscato G, Pala G, Crivellaro M, et al: Anaphylaxis as occupational risk. Curr Opin Allergy Clin Immunol 2014; 14: 328-333
- Nagendran V, Wicking J, Ekbote A, et al: IgE-mediated chlorhexidine allergy: a new occupational hazard? Occup Med (Lond) 2009; 59: 270-272
- 15. Nakonechna A, Dore P, Dixon T, et al: Immediate hypersensitivity to chlorhexidine is increasingly recognised in the United Kingdom. Allergol Immunopathol (Madr) 2014; 42: 44-49
- Ngajilo D: Occupational contact dermatitis among nurses: A report of two cases. Current Allergy and Clinical Immunology 2014; 27: 42-46
- Odedra KM, Farooque S: Chlorhexidine: an unrecognised cause of anaphylaxis. Postgrad Med J 2014; 90: 709-714
- Opstrup MS, Malling HJ, Krøigaard M, et al: Standardized testing with chlorhexidine in perioperative allergy– a large single-centre evaluation. Allergy 2014; 69: 1390-1396
- Opstrup MS, Johansen JD, Garvey LH: Chlorhexidine allergy: sources of exposure in the health-care setting. Br J Anaesth 2015; 114: 704-705
- Pemberton MN, Gibson J: Chlorhexidine and hypersensitivity reactions in dentistry. Br Dent J 2012; 213: 547-550
- Pemberton MN: Allergy to Chlorhexidine. Dent Update 2016; 43: 272-274
- 22. Quirce S, Fiandor A: How should occupational anaphylaxis be investigated and managed? Curr Opin Allergy Clin Immunol 2016; 16: 86-92. Review
- 23. Sato K, Kusaka Y, Suganuma N, et al: Occupational al-

lergy in medical doctors. J Occup Health 2004; 46: 165-170

- Siracusa A, Folletti I, Gerth van Wijk R, et al: Occupational anaphylaxis--an EAACI task force consensus statement. Allergy 2015; 70: 141-152
- 25. Sivathasan N, Goodfellow PB: Skin cleansers: the risks of chlorhexidine. J Clin Pharmacol 2011; 51: 785-786
- 26. Stewart M, Lenaghan D: The danger of chlorhexidine in lignocaine gel: A case report of anaphylaxis during urinary catheterisation. Australas Med J 2015; 8: 304-306
- 27. Toholka R, Nixon R: Allergic contact dermatitis to chlorhexidine. Australas J Dermatol 2013; 54: 303-306
- 28. Varoni E, Tarce M, Lodi G, et al: Chlorhexidine (CHX)

in dentistry: state of the art. Minerva Stomatol 2012; 61: 399-419

- Vu M, Rajgopal Bala H, Cahill J, et al: Immediate hypersensitivity to chlorhexidine. Australas J Dermatol 2017. Doi: 10.1111/ajd.12674. [Epub ahead of print]
- Waclawski ER, McAlpine LG, Thomson NC: Occupational asthma in nurses caused by chlorhexidine and alcohol aerosols. BMJ 1989; 298: 929-930
- Wittczak T, Dudek W, Walusiak-Skorupa J, et al: Chlorhexidine--still an underestimated allergic hazard for health care professionals. Occup Med (Lond) 2013; 63: 301-305

ACKNOWLEDGMENT: We thank Dr. Bernard Patrick for correcting the English manuscript.