Journal of Mind and Medical Sciences

Volume 2 | Issue 1

Article 5

2015

Clinical Data Related to Breast Reconstruction; Looking Back on the 21th Century and Forward to the Next Steps

Jecan Cristian Radu Carol Davila University of Medicine and Pharmacy, radujecan@yahoo.com

Hernic Alexandru Daniel Clinical Emergency Hospital `Prof. Dr. Agrippa Ionescu`

Filip Iulia Cristina Clinical Emergency Hospital `Prof. Dr. Agrippa Ionescu`

Răducu Laura Carol Davila University of Medicine and Pharmacy

Follow this and additional works at: http://scholar.valpo.edu/jmms Part of the <u>Medicine and Health Sciences Commons</u>

Recommended Citation

Radu, Jecan Cristian; Daniel, Hernic Alexandru; Cristina, Filip Iulia; and Laura, Răducu (2015) "Clinical Data Related to Breast Reconstruction; Looking Back on the 21th Century and Forward to the Next Steps," *Journal of Mind and Medical Sciences*: Vol. 2 : Iss. 1, Article 5.

Available at: http://scholar.valpo.edu/jmms/vol2/iss1/5

This Research Article is brought to you for free and open access by ValpoScholar. It has been accepted for inclusion in Journal of Mind and Medical Sciences by an authorized administrator of ValpoScholar. For more information, please contact a ValpoScholar staff member at scholar@valpo.edu.

Clinical data related to breast reconstruction; looking back on the 21th century and forward to the next steps

<u>Jecan Cristian Radu</u>¹, Hernic Alexandru Daniel², Filip Iulia Cristina², Răducu Laura¹ ¹Carol Davila University of Medicine and Pharmacy, Department of Plastic and Reconstructive Surgery ²Clinical Emergency Hospital `Prof. Dr. Agrippa Ionescu`, Department of Plastic and Reconstructive Surgery Corresponding author: Cristian Radu Jecan, e-mail: <u>radujecan@yahoo.com</u>

Running title: Breast reconstruction following mastectomy **Keywords**: breast reconstruction, alloplastic materials, autologous tissue, mastectomy, breast cancer

www.jmms.ro 2015, Vol. II (issue 1): 34- 42. Date of submission: 2014-12-11; Date of acceptance: 2015-02-05

Abstract

Breast reconstruction after breast cancer surgery represents a positive step in restoring a women's idea of self by reestablishing her feminine features and confidence, thus improving essential aesthetic and emotional aspects. Regarded as the cornerstone in breast cancer management, the surgical treatment has come a long way since 1884 when W.S. Halsted performed the first radical mastectomy- a disfiguring procedure which was conducted until the late 70s when owing to contemporary advancements it was surpassed by modified radical mastectomies and other far less invasive approaches.

Either performed in an immediate or a delayed fashion breast reconstruction can be achieved not only through alloplastic procedures using expander/ implant prosthesis but also through autologous tissue transfers wisely harvested from different parts of the body or through methods that combine the two. When planning a breast reconstruction, after the oncologist formally rules out any form of residual cancer, one must take into consideration several critical factors that will eventually condition the technique election process for example the possible local or systemic adjuvant therapy.

Although a "one size fits all" breast reconstruction procedure has yet to prevail, the extensive volume of published literature regarding this matter enables a well-experienced plastic surgeon to proceed with careful procedural selection allowing for the best possible results.

Introduction

Alongside the introduction of national breast cancer screening programs of the female population in well-developed countries, breast malignancies are currently considered to have the highest rate of diagnosis among all types of neoplasia encountered in women. Regarded as the main cancer-related cause of death for this particular group, breast cancer has constantly determined doctors worldwide to elaborate and improve on its management algorithm, thereby presently allowing not only for a complete disease free status after its completion,but also for the possibility of breast reconstruction in an immediate or later state (1).

Cancer has a huge psychological impact on the newly diagnosed patientsby itself, let alone the mutilating mandatory surgical treatment, which comprises partial or total removal of the mammary gland, likely accompanied by radio-, chemo-, hormonal or immunotherapy, which further alters both self-confidence and mental health (2)

Breast reconstruction after breast cancer surgery represents a positive step in restoring a women's idea of self by reestablishing her feminine features and confidence, thus improving essential aesthetic and emotional aspects.

Discussion

Acknowledged as the keystone in breast cancer management, the surgical treatment has come a long way since 1884 when W.S. Halsted performed the first radical mastectomy, removing both the pectoralis major and minor along with the entire mammary gland and axillary lymph nodes, in order to fully eradicate a breast tumor (3). This disfiguring procedure was routinely conducted on women presenting with various breast masses that were deemed malignant in nature until the late 70s, when owing to contemporary advancements in tumor histology and grading systems, it was surpassed by modified radical mastectomies described by Madden or Patey and other far less invasive approaches, adapted in accordance with tumor characteristics (4).

Today's recent introduction of gene mapping as part of the breast cancer protocol for high-risk patients has set the stage for an innovative means of handling some specific situations (5). The positive BRCA1/ BRCA2 gene status, encountered in female patients with a personal or a strong family history of breast or ovarianneoplasia, will significantly increase their lifetime risk of developing breast cancer, determining most of them to undergo prophylactic mastectomies, therefore lowering the incidence of future cancer below 10% (6, 7).

Either performed in an immediate or a delayed fashion, according to possible necessary adjuvant local or systemic therapies, breast reconstruction can be achievednot only through alloplastic procedures using expander/implant prosthesis but also through autologous tissue transfers wisely harvested from different parts of the body or through methods that combine the two (8).

Irrespective of the method of choice, the main goal of breast reconstruction is restoring proper shape and size to the breast mound, aiming forthe most natural aspect that can be achieved when nude and a normally appearing breast when clothed (2, 9).

Although no single procedure outshines the others, careful patient selection plays a key role in obtaining the best possible relative outcome. When planning a breast reconstruction, after the oncologist formally rules out any form of residual cancer, one must take into consideration several critical factors that will eventually condition the technique election process (9). Radiotherapy, if employed, exerts a cruel effect on the post-mastectomy skin flaps,

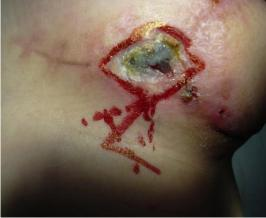

Fig. 1 – Radiation therapy complications Isle of skin necrosis managed by means of local skin flaps.

rendering them prone to developing local necrosis (Fig. 1), hyperpigmentation (Fig. 2), increased

fibrosis or important edema. This guides the plastic surgeon towards an autologous breast reconstruction procedure rather than the use expander/ implants, hence eluding dreaded complications such as implant

extrusion or delayed wound healing with possible infection. The shortcomings of radiotherapy are evident even if radiation is applied after breast reconstruction is performed, taking into account capsular contracture and less favorable aesthetic results for alloplastic procedures, and significant fat necrosis or seroma when usingone's own tissue (10).

Recent oncoplastic surgical trends advocate for immediate breast reconstruction following mastectomy (*Fig. 3*) rather than reconstruction performed in a delayed manner,

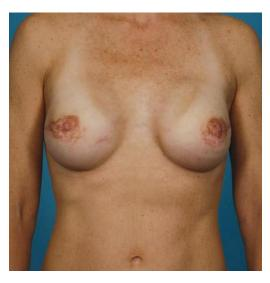

Fig. 2 – Radiotherapy complications -Periareolar incision hyperpigmentation

obviously should be situation permit it. Advantages such as having a pre-established inframammary fold, a generous skin envelope over the former breast tissue and more importantly it being a one-stage procedure, therefore undergoing general anesthesia only once, has turned this type of reconstruction technique into a method of choice (2).

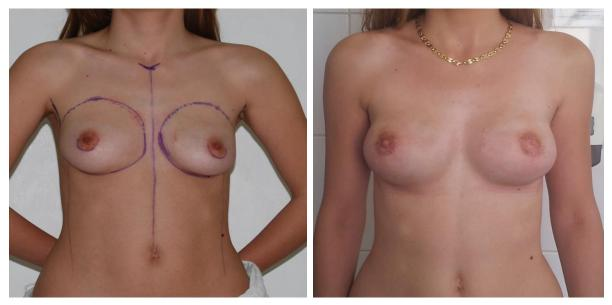

Fig. 3- Immediate breast reconstruction using breast implants following a prophylacticnipple sparring mastectomy – before and after aspects

Given the more than reasonable results, especially when aiming to achieve breast symmetry in bilateral breast reconstructions, all this with less time spent in the operating room and without having to worry about any donor site comorbidities, breast reconstruction using alloplastic materials (*Fig. 4*) benefits from a far greater popularity than its counterpart in both Europe and the US (11).

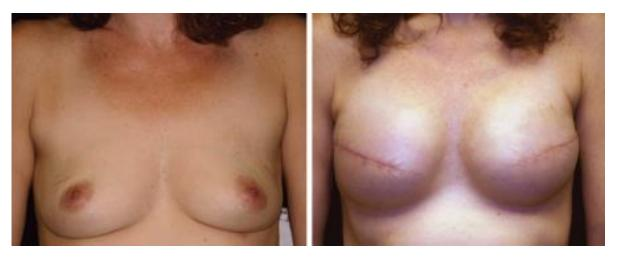

Fig. 4 - Immediate breast reconstruction using breast implants/expanders following a skin-sparing mastectomy

Setting aside the obviously necessarybreast prosthetics, which can either be saline or silicone-

filled, other recently introduced alloplastic materials that are vastly gaining recognition are the acellular

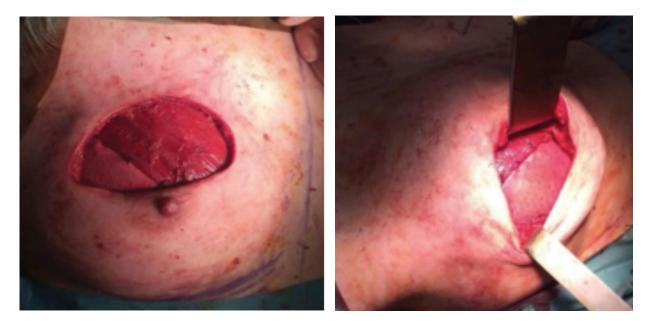

Fig. 5- Acellular dermal matrix used for soft tissue replacement in breast reconstruction procedures.

dermal matrix products (ADM) (*Fig. 5*). Designed as additional coverage between the lower part of the implant and the subcutaneous tissue, where muscle coverage alone would not suffice, ADMs prove themselves reliable in such situations, thus replacing the use of muscle flap transpositions or free flap transfers in the attempt of proper implant shielding (12).

Breast reconstruction using autologous tissue, though less popular, certainly comes with its own advantages. Regardless of the timing, replacing "self with self" gives both a more natural feel and the possibility of becoming whole again without using any foreign materials, therefore having a hugely positive psychological effect (2).

Presently considered the standard of care in autologous breast reconstruction, the transverse rectus abdominis muscle flap (TRAM) was introduced in 1982 by Hartrampf et al. Based on the superior epigastric vessels, the TRAM flap (Fig. 6) provides adequate soft tissue, harvested on muscular perforators arising from the underlying rectus abdominis muscle, for creating a suitable breast mound, whilst simultaneously making the lower abdominal fat disappear, feature that most women find very

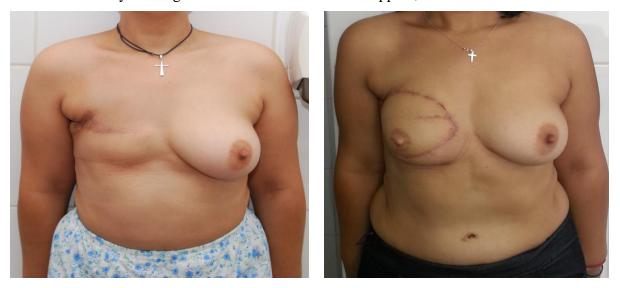

Fig. 6 – Right breast reconstruction using a pedicled TRAM flap

tempting (13). This specific aspectimplies certain drawbacks, such as the possibility of developing abdominal wall weaknesses, hernias or unaesthetic asymmetries, thus urging for the correct positioning

of a prolene mesh to be considered in order to prevent these unwanted outcomes (14). Another, almost equally important pedicled flap is the latissimusdorsimyocutaneous flap. Based on the thoracodorsal vascular pedicle, this type of flap may be used either alone, in its extended version, with additional adipose tissue being harvested with the typical skin island or for implant coverage in hybrid procedures that use both autologous tissue and alloplastic materials (15).

Recent advances in the microsurgical field have provided additional meansfor the surgeon when autologous breast reconstruction is envisaged. The free TRAM flap, the deep inferior epigastric perforator flap (DIEP) and the superficial inferior epigastric artery flap (SIEA) are harvested on the inferior epigastric vessels, whichever deep or superficial, and transferred as free flaps to be anastomosed to the internal mammary artery or thoracodorsal artery. Other less popular free flaps used in breast reconstruction such as the superior and the inferior gluteal artery perforator flaps or the profundafemorisartery perforator flap harvest tissue from the hip, buttocks or thigh regions (16).

Breast reconstruction can sometimes be achieved through autologous fat tissue grafting procedures, where fat may be harvested from various parts of the bodyby means of liposuction (17).

Conclusion

Although a "one size fits all" breast reconstruction procedure has yet to prevail, the extensive volume of published literature regarding this matter enables a well-experienced plastic surgeon to proceed with careful procedural selection allowing for the best possible results (2). However, despite the advances in the reconstruction technique, care should be taken to guide the patients into developing realistic expectations, taking into account the unavoidable visible incision lines on the reconstructed breast and on the donor site should the procedure require one, the different sensation of the reconstructed breast and the imperfect symmetry, especially when unilateral breast reconstruction is performed (9).

Disclosure

No authors involved in the production of this article have any commercial associations that might pose or create a conflict of interest with information presented herein.

References.

- Lucas DJ, Sabino J, Shriver CD, Pawlik TM, Singh DP, Vertrees AE. Doing More: Trends in Breast Cancer Surgery, 2005 to 2011. 2015, 81(1): 74-80.
- Serletti JM, Fosnot J, Nelson JA, Disa JJ, Bucky LP. Breast reconstruction after breast cancer, *Plast. Reconstr. Surg.* 2011, 127(6): 124e-135e.
- Ghossain A, GhossainMA. History of mastectomy before and after Halsted, *J Med Liban*. 2009, 57(2): 65-71.
- 4. Young RE. The history of breast cancer surgery: Halsted's radical mastectomy and beyond, *Australian Medical Student Journal* 2013, 4(1): 53.
- 5. Soltanian H, Okada H. Understanding genetic analysis for breast cancer and its implications for plastic surgery. *Aesthet. Surg. J.* 2008, 28(1): 85-91.
- 6. Antoniou A, Pharoah PD, Narod S, Risch HA, Eyfjord JE, Hopper JL, Loman N, Olsson H, Johannsson O, Borg A, Pasini B, Radice P, Manoukian S, Eccles DM, Tang N, Olah E, Anton-Culver H, Warner E, Lubinski J, Gronwald J, Gorski B, Tulinius H, Thorlacius S, Eerola H, Nevanlinna H, Syrjäkoski K, Kallioniemi OP, Thompson D, Evans C, Peto J, Lalloo F, Evans DG, Easton DF. Average risks of breast and ovarian cancer associated with BRCA1 or BRCA2 mutations detected in case Series unselected for family history: a combined analysis of 22 studies. *Am J Hum Genet*. 2003; 72(5): 1117–1130.
- Hartmann LC, Sellers TA, Schaid DJ, Frank TS, Soderberg CL, Sitta DL, Frost MH, Grant CS, Donohue JH, Woods JE, McDonnell SK, Vockley CW, Deffenbaugh A, Couch FJ, Jenkins RB. Efficacy of bilateral prophylactic mastectomy in BRCA1 and BRCA2 gene mutation carriers. *J Natl Cancer Inst.* 2001; 93(21):1633–1637.

- Nahabedian MY. Breast reconstruction: A review and rationale for patient selection. *Plast Reconstr* Surg. 2009; 124(1): 55-62.
- 9. Guyomard V, Leinster S, Wilkinson M. Systematic review of studies of patients' satisfaction with breast reconstruction after mastectomy. *Breast* 2007, 16: 547-567.
- 10. Kronowitz SJ, Robb GL. Radiation therapy and breast reconstruction with postmastectomy radiation therapy: Current issues. *Plast Reconstr Surg*. 2004, 114: 395-408.
- Collis N, Sharpe DT. Breast reconstruction by tissue expansion: A retrospective technical review of 197 two-stage delayed reconstructions following mastectomy for malignant breast disease in 189 patients. *Br J Plast Surg.* 2000, 53(1): 37-41.
- Sbitany H, Sandee SN, Amalfi AN, Davenport MS, Langstein HN. Acellular dermis-assisted prosthetic breast reconstruction versus complete submuscular coverage: A head-to-head comparison of outcomes. *Plast Reconstr Surg.* 2009, 124(6): 1735-1740.
- DeBono R, Stevenson JH, Thompson A. Immediate versus delayed free TRAM breast reconstruction: an analysis of perioperative factors and complications. British Journal of Plastic Surgery 2002, 55(2): 111-116.
- 14. Man LX, Selber JC, Serletti JM. Abdominal wall following free TRAM or DIEP flap reconstruction: A meta-analysis and critical review. *Plast Reconstr Surg.* 2009, 124(3): 752-764.
- Hammond DC. Latissimus Dorsi Flap Breast Reconstruction. *Plast Reconstr Surg.* 2009, 124(4): 1055-1063.
- Avraham T, Clavin N, Mehrara BJ. Microsurgical Breast Reconstruction. Cancer Journal 2008, 14(4): 241-247.
- Missana MC, Laurent I, Barreau L, Balleyguier C. Autologous fat transfer in reconstructive breast surgery: Indications, technique and results. *European journal of surgical oncology* 2007, 33(6): 685–690.