

LETTERS

**Adriana V. Diaz,
Christopher L. Netherton,
Linda K. Dixon,
and Anthony J. Wilson**

Author affiliations: The Royal Veterinary College, London, United Kingdom (A.V. Diaz); and Institute for Animal Health, Pirbright, Surrey, United Kingdom (A.V. Diaz, C.L. Netherton, L.K. Dixon, A.J. Wilson)

DOI: <http://dx.doi.org/10.3201/eid1806.111728>

References

1. European Food Safety Authority. EFSA Panel on Animal Health and Welfare; scientific opinion on African swine fever. EFSA Journal. 2010;8:1556. <http://dx.doi.org/10.2903/j.efsa.20101556>
2. Sanchez-Botija C. Reservoirs of ASFV: a study of the ASFV in arthropods by means of the haemadsorption test. Bull Off Int Epizoot. 1963;60:895–9.
3. Boinas FS, Wilson AJ, Hutchings GH, Martins C, Dixon LJ. The persistence of African swine fever virus in field-infected *Ornithodoros erraticus* during the ASF endemic period in Portugal. PLoS ONE. 2011;6:e20383. <http://dx.doi.org/10.1371/journal.pone.0020383>
4. Rowlands RJ, Michaud V, Heath L, Hutchings G, Oura C, Vosloo W, et al. African swine fever virus isolate, Georgia, 2007. Emerg Infect Dis. 2008;14:1870–4. <http://dx.doi.org/10.3201/eid1412.080591>
5. Rowlands RJ, Duarte MM, Boinas F, Hutchings G, Dixon LK. The CD2v protein enhances African swine fever virus replication in the tick vector, *Ornithodoros erraticus*. Virology. 2009;393:319–28. <http://dx.doi.org/10.1016/j.virol.2009.07.040>
6. Basto AP, Nix RJ, Boinas F, Mencles S, Silva MJ, Cartaxo C, et al. Kinetics of African swine fever virus infection in *Ornithodoros erraticus* ticks. J Gen Virol. 2006;87:1863–71. <http://dx.doi.org/10.1099/vir.0.81765-0>
7. Malmquist WA, Hay D. Hemadsorption and cytopathic effect produced by ASFV in swine bone marrow and buffy coat cultures. Am J Vet Res. 1960;21:104–8.
8. Kleiboeker SB, Burrage TG, Scoles GA, Fish D, Rock DL. African swine fever virus infection in the argasid host, *Ornithodoros porcinus*. J Virol. 1998;72:1711–24.
9. Kleiboeker SB, Scoles GA, Burrage TG, Sur JH. African swine fever virus replication in the midgut epithelium is required for infection of *Ornithodoros* ticks. J Virol. 1999;73:8587–98.
10. Basto AP, Portugal RS, Nix RJ, Cartaxo C, Boinas F, Dixon LK, et al. Development of a nested PCR and its internal control for the detection of African swine fever virus (ASFV) in *Ornithodoros erraticus*. Arch Virol. 2006;151:819–26. <http://dx.doi.org/10.1007/s00705-005-0654-2>

Address for correspondence: Anthony J. Wilson, Institute for Animal Health, Pirbright Laboratory, Ash Rd, Pirbright, Surrey GU24 0NF, UK; email: anthony.wilson@iah.ac.uk

Apparent Triclabendazole- Resistant Human *Fasciola hepatica* Infection, the Netherlands

To the Editor: In December 2007, a 71-year-old sheep farmer sought care with a 4-month history of intermittent right upper quadrant pain, night sweats, anorexia, and a 5-kg weight loss. His medical history was unremarkable, and he had not traveled outside the Netherlands for ≈30 years. Physical examination revealed no abnormalities.

Blood tests showed an elevated erythrocyte sedimentation rate of 35 mm/h (reference 1–15 mm/h), normocytic anemia (hemoglobin 7.0 mmol/L [reference 8.5–11 mmol/L]), and eosinophilia (2.5×10^9 cells/L [reference $0.0\text{--}0.5 \times 10^9$ cells/L]). Levels of alkaline phosphatase, γ -glutamyl transferase, and alanine aminotransferase were elevated (146 U/L [reference 10–120 U/L], 143 U/L [reference 5–50 IU/L], and 54 U/L [reference 0–45 U/L], respectively). Levels of bilirubin and aspartate aminotransferase were normal. Computed tomography of the liver showed several irregularly shaped

low-attenuating lesions ranging in size from 1 to 4 cm. High titers of IgG (640 [cutoff 40], determined by enzyme immunoassay) against *Fasciola hepatica* were detected. Subsequently, *F. hepatica* eggs were detected in fecal samples.

The patient, who spontaneously had become asymptomatic shortly after seeking care, was treated unsuccessfully with the benzimidazole derivative triclabendazole (TCBZ) on 3 separate occasions during the next 2 years. He was first treated with a single dose of 10 mg/kg TCBZ (Fasinex suspension; Novartis Animal Health Ltd., Surrey, UK), then with 2 doses 24 hours apart, and on the last occasion with 2 doses of TCBZ (Egaten; Sipharm Sisseln AG, Sisseln, Switzerland) 10 mg/kg 12 hours apart; the last 4 treatments were taken with food. Feces remained positive for *F. hepatica* eggs after each treatment. IgG titers remained positive (320, by enzyme immunoassay), and flukes could be visualized by ultrasound in the gallbladder and common bile duct (Figure). Thereafter, the patient was treated with nitazoxanide (500 mg 2×/d for 7 days); however, fecal samples remained positive for *F. hepatica* eggs. Lastly, after recent experiments of a combination therapy in a rat model (1), we treated the patient with TCBZ (Egaten, 10 mg/kg) combined with ketoconazole 10 mg/kg taken with food. Still, his feces remained positive for *F. hepatica* eggs.

Fascioliasis is a zoonotic disease caused by the foodborne trematode *F. hepatica* or *F. gigantica*, which has a complex life cycle and mainly affects sheep and cattle (2). Eggs of the adult worms (2–4 cm) that live in the bile ducts of the final host are excreted in the feces and develop into larvae (miracidia) in water. The miracidia then penetrate, and further develop in, snails of the family Lymnaeidae. Free-swimming cercariae exit the snail and attach to aquatic vegetation, where they encyst as metacercariae. After

ingestion by the host, they excyst in the intestine and migrate through the intestinal wall to the liver, where they mature into adult flatworms that reside in the bile ducts (2).

Fascioliasis affects millions of humans worldwide (3); however, fascioliasis acquired in the Netherlands has been reported only sporadically (4), even though *F. hepatica* infection in sheep and cattle is prevalent there (5). The patient in this report had not eaten watercress or other aquatic plants and had not ingested ditchwater. However, he had worked in and around ditches on farms in the area, admitted chewing grass sporadically, and might have occasionally ingested vegetables previously fertilized with livestock manure. The patient remains asymptomatic but infected.

TCBZ is the treatment of choice for fascioliasis. In a review by Keiser et al. (6), the efficacy of treatment with TCBZ was shown to yield egg clearance in 78%–100% of patients after 1 dose of 10 mg/kg and in 92%–100% after 2 doses of 10 mg/kg each 12 or 24 hours apart. In livestock, TCBZ resistance is being reported increasingly (7). Mass treatment of sheep and cattle with TCBZ (Fasinex) or in combination with other anthelmintic drugs is common in the Netherlands (L. Moll, pers. comm.), and the first cases of resistance were described in 1998 in sheep and cattle in the province of North Holland, the area of residence of the patient reported

in this study (8,9). During 1998–2004, resistance to TCBZ, proven by fecal egg count reduction tests, was found on 14 farms in the same area (5).

The findings in this case are most likely explained by TCBZ resistance, although we note that repeated TCBZ courses are not 100% effective against fascioliasis (6). Re-infection can be excluded because fecal samples were tested for eggs 1–3 months after each treatment. This description of apparent TCBZ-resistant fascioliasis in a human highlights the human health implications of (massive) anthelmintic use in livestock.

Further studies on TCBZ resistance and on therapeutics for fascioliasis need to be conducted. In addition, the role of antimicrobial drugs in the treatment of livestock needs to be more rigorously evaluated.

Acknowledgments

We thank R.H. Kruijff for providing the ultrasound image and the department of parasitology, Leiden University Medical Center, for conducting the serologic tests.

**Annemarie J.S. Winkelhagen,
Theo Mank, Peter J. de Vries,
and Robin Soetekouw**

Author affiliations: Kennemer Gasthuis, Haarlem, the Netherlands (A.J.S. Winkelhagen, R. Soetekouw); Streeklaboratorium voor de Volksgezondheid, Haarlem (T. Mank); and Academic Medical Center, Amsterdam, the Netherlands (P.J. de Vries)

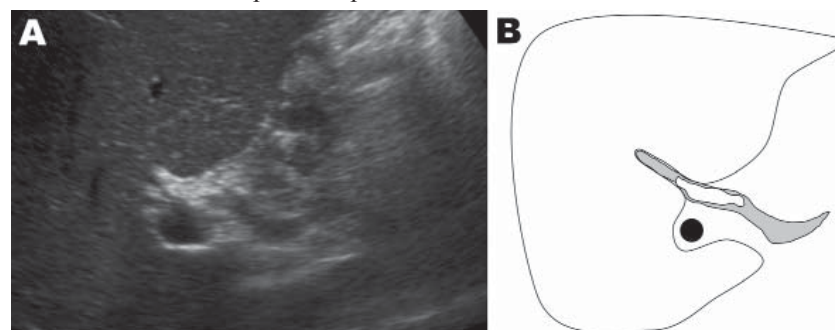

Figure. A) Ultrasound of the liver of a patient with *Fasciola hepatica* infection, the Netherlands. B) Drawing of A; depicted are the liver (white), the common bile duct (gray), and the portal vein (black). A fluke (white), measuring 2.5–3 cm long, is identified in the common bile duct.

DOI: <http://dx.doi.org/10.3201/eid1806.111038>

References

- Devine C, Brennan GP, Lanusse CE, Alvarez LI, Trudgett A, Hoey E, et al. Potentiation of triclabendazole action in vivo against a triclabendazole-resistant isolate of *Fasciola hepatica* following its co-administration with the metabolic inhibitor, ketoconazole. *Vet Parasitol.* 2012;184:37–47. <http://dx.doi.org/10.1016/j.vetpar.2011.08.006>
- Eberhard M, Engels D. Fascioliasis. In: Heymann DL, editor. *Control of communicable diseases manual*, 19th ed. Washington (DC): American Public Health Association; 2008. p. 230–1.
- Mas-Coma S, Valero MA, Bargues MD. *Fasciola*, lymphatic and human fascioliasis, with a global overview on disease transmission, epidemiology, evolutionary genetics, molecular epidemiology and control. *Adv Parasitol.* 2009;69:41–146. [http://dx.doi.org/10.1016/S0065-308X\(09\)69002-3](http://dx.doi.org/10.1016/S0065-308X(09)69002-3)
- Wagener DJT, van Tongeren JHM, Meuwissen JHET. *Fasciola hepatica* infection; an unusual cause of severe anemia [in Dutch]. *Ned Tijdschr Geneesk.* 1972;116:431–5.
- Borgsteede FHM, Moll L, Vellema P, Gaasenbeek CPH. Lack of reversion in triclabendazole-resistant *Fasciola hepatica*. *Vet Rec.* 2005;156:350–1.
- Keiser J, Engels D, Buscher G, Utzinger J. Triclabendazole for the treatment of fascioliasis and paragonimiasis. *Expert Opin Investig Drugs.* 2005;14:1513–26. <http://dx.doi.org/10.1517/13543784.14.12.1513>
- Fairweather I. Reducing the future threat from (liver) fluke: realistic prospect or quixotic fantasy? *Vet Parasitol.* 2011;180:133–43. <http://dx.doi.org/10.1016/j.vetpar.2011.05.034>
- Moll L, Gaasenbeek CPH, Vellema P, Borgsteede FHM. Resistance of *Fasciola hepatica* against triclabendazole in cattle and sheep in the Netherlands. *Vet Parasitol.* 2000;91:153–8. [http://dx.doi.org/10.1016/S0304-4017\(00\)00267-3](http://dx.doi.org/10.1016/S0304-4017(00)00267-3)
- Gaasenbeek CPH, Moll L, Cornelissen JBWJ, Vellema P, Borgsteede FHM. An experimental study on triclabendazole resistance of *Fasciola hepatica* in sheep. *Vet Parasitol.* 2001;95:37–43. [http://dx.doi.org/10.1016/S0304-4017\(00\)00413-1](http://dx.doi.org/10.1016/S0304-4017(00)00413-1)

Address for correspondence: Annemarie J.S. Winkelhagen, Boerhaavelaan 22, 2035 RC, Haarlem, the Netherlands; email: awinkelhagen@hotmail.com