

OSTEOGENESIS IMPERFECTA: A CURRENT OVERVIEW OF MUSCULOSKELETAL RADIOLOGY AND NEW GENETIC CONCEPTS

Darko Antičević¹, Ljiljana Zergollern-Čupak², S Janković³, K Potočki⁴, I Barišić⁵, N Huzjak⁵, A Bosnar⁶, Š Anđelinović⁷, A Ivkošić⁷, D Primorac⁷

¹Department of Orthopedics, ²Department of Pediatrics, Zagreb University Hospital Center, Zagreb; ³Department of Radiology, Split University Hospital, Split; ⁴Department of Radiology, Zagreb University Hospital Center; ⁵Department of Medical Genetics, Zagreb Children's Hospital, Zagreb; ⁶Department of Pathology and Forensic Medicine, Rijeka University Hospital, Rijeka; ⁷Laboratory for Clinical and Forensic Genetics, Split University Hospital, Split, Croatia

SUMMARY – Osteogenesis imperfecta is a genetically and clinically heterogeneous disorder of bone and connective tissue characterized by osteoporosis, fragile bones, hyperextensible joints, dentinogenesis imperfecta, bluish coloration of the sclerae, and adult-onset hearing loss. Medical history, careful physical examination, radiographic features of fractures, and biochemical analysis of skin collagen are the four cornerstones of accurate diagnosis. As osteogenesis imperfecta affects the whole skeleton, radiologic diagnostic features could be seen on any bone at any age of the patient. A radiology specialist should be aware of subtle changes seen on radiographs of axial skeleton (i.e. skull, spine and pelvic bones) and appendicular skeleton (i.e. long and short bones of extremities) as well as of specific osteogenesis features (i.e. “popcorn” calcifications) and difficult differential diagnosis (i.e. hypertrophic callus formation *versus* osteosarcoma; child abuse fractures *versus* true osteogenesis imperfecta). About 300 different mutations have been identified within COL1A1 and COL1A2 genes that encode the chains of type I collagen. More than 90% of these are heterozygous single base pair mutations unique to the affected individuals within families. Depending on the location of the mutation within the collagen gene, these produce a variety of clinical pictures which range from mild (OI type 1), lethal (OI type 2) to severely deforming (OI type 3) and mildly deforming (OI type 4). Each of the four types has a common radiologic appearance that helps in establishing the diagnosis. However, recent findings have confirmed that new genes other than type I collagen could be responsible for three new types of OI (OI type 5; OI type 6 and rhizomelic OI). Here we describe the complexity of the phenotype-genotype correlation in OI, and the recently proposed new classification.

Introduction

Osteogenesis imperfecta (OI) or brittle bone disease represents a wide spectrum of genetically and clinically heterogeneous disorder of bone and connective tissue.

Clinical expression of OI varies with age of the patient and is characterized by osteoporosis, bone fragility, hyperextensible joints, dentinogenesis imperfecta, blue sclerae and adult-onset hearing loss. OI is one of the most common skeletal dysplasias, with the incidence of one patient *per* 25,000 to 40,000 live births¹.

For a radiology specialist, OI may have peculiar features as its radiologic signs can be seen on the whole skeleton, and occasionally these signs may have unusual appearance and have hidden significance². The purpose of this article is to give an as comprehensive as possible re-

Correspondence to: Darko Antičević, M.D., Ph.D., arment of Orthopedic Surgery, School of Medicine, University of Zagreb, Šalata 6, HR-10000 Zagreb, Croatia

E-mail: darko.anticivic@zg.hinet.hr

view of the radiological picture of OI in pediatric and adult patients. Special emphasis will be given to specific radiological prognostic features as well as to the differential diagnosis.

Axial skeleton

In the natural history of OI, a few subtle anatomical changes can occur on axial skeleton, e.g., skull, spine, pelvis. Radiology specialists should look for them and be very cautious not to oversee those changes that could have a significant impact on the health status of the individual with OI.

Skull

Basilar impression (BI) is a progressive and serious complication in OI patients, with an overall frequency of 25%³. Patients with OI type III and type IVB have an even higher frequency of BI of up to 71%³⁻⁵. BI denotes elevation of the floor of the posterior cranial fossa as well as medial migration of occipital condyles and infolding of the foramen magnum margins⁶. The catastrophic sequels of BI include brain stem compression, tetraplegia, respiratory arrest and sudden death⁷. The diagnosis of BI is a radiographic one⁶. In radiological evaluation of BI, the initial step is plain lateral cervical spine and cranial radiograph. Translation of the upper cervical vertebral column into the posterior fossa could be noticed on the radiogram. Lateral craniometry by drawing lines is a conventional way to measure the degree of BI. There are three lines that are used, i.e. McRea's, Chamberlain's, and McGregor's^{6,8}. McGregor's line, which is the most useful one, is drawn from the upper surface of the posterior edge of the hard palate to the lowest point of the occipital curve of the skull. The measurement is considered pathological when the tip of the dens projects by more than 7 millimeters above McGregor's line^{3,6}.

In the infant age group, there is an important radiological feature seen on anteroposterior and lateral skull radiographs, which is of value in confirmation of the clinical diagnosis of OI. wormian bones named after the Danish anatomist Olaus Wormius, who described them as small, irregular bones, are found in the cranial sutures⁹. These bones are found in all patients with OI in a significant proportion, i.e. their number was greater than 10, they measured more than 6 x 4 millimeters, and were arranged in a mosaic pattern⁹. Although wormian bones have a diagnostic significance for OI, they could also be seen in other skeletal dysplasias^{9,10}.

Spine

Severe scoliotic deformity of the thoracic and lumbar spine is a difficult problem to be effectively treated, and the patient's respiratory function is usually seriously compromised¹¹ (Fig. 1 a,b). In children with OI, the incidence and severity of scoliosis is increasing with the type and severity of disease as well as with age¹². The prevalence of scoliosis in the OI population was found to be as high as 75% in 102 patients; 56 patients had scoliosis of less than 40 degrees and 20 patients had scoliosis of more than 40 degrees¹³. On lateral radiographs of the spine, four types of the vertebral body shape were identified as a predictor of progressive scoliotic spinal deformity¹⁴. The vertebral body shape could be considered biconcave, flattened, wedged, or unclassifiable. In the presence of six or more biconcave vertebrae before puberty, severe scoliosis, i.e. more than 50 degrees, is very likely to develop¹⁴. As a general rule, the natural history of scoliosis in patients with OI is curve progression. Hanscom *et al.* used radiographic criteria to identify six grades (A-F) of the disease that would indicate scoliosis progression¹⁵. They have concluded that patients with type A disease have a mild form of OI and could benefit from arthrodesis of the spine if indicated by the disease severity and progression. Patients with grade F disease have a severe form of OI that is incompatible with survival. Patients with B,C, D and E type disease have progressive scoliosis but with variable results of spine arthrodesis¹⁵.

Patients with OI type III could show particular deformities of axial skeleton, which were not seen in other types of the disease. Vertebrae with marked elongation of the pedicles and posterior rib angulation were not seen in other types of the disease¹⁶.

Spondylolisthesis of fifth lumbar vertebra in an adult patient could result from OI due to osteofragility in pars interarticularis and subsequent fracture¹⁷.

Vertebral fracture of the lumbar spine following minor trauma in apparently healthy individuals could be the first sign of type I OI. In atypical osteoporosis and circumstances of relatively minor trauma, the diagnosis of OI type I should be considered with help of detailed family history and invasive diagnostic procedures, i. e. skin fibroblast analysis and bone biopsy^{18,19}.

Pelvis

The prevalence of acetabulum protrusion in patients with OI is approximately 30% in patients with type III and type IV of disease in particular²⁰. Severe bilateral protrusion of the acetabulum can cause distal obstruction

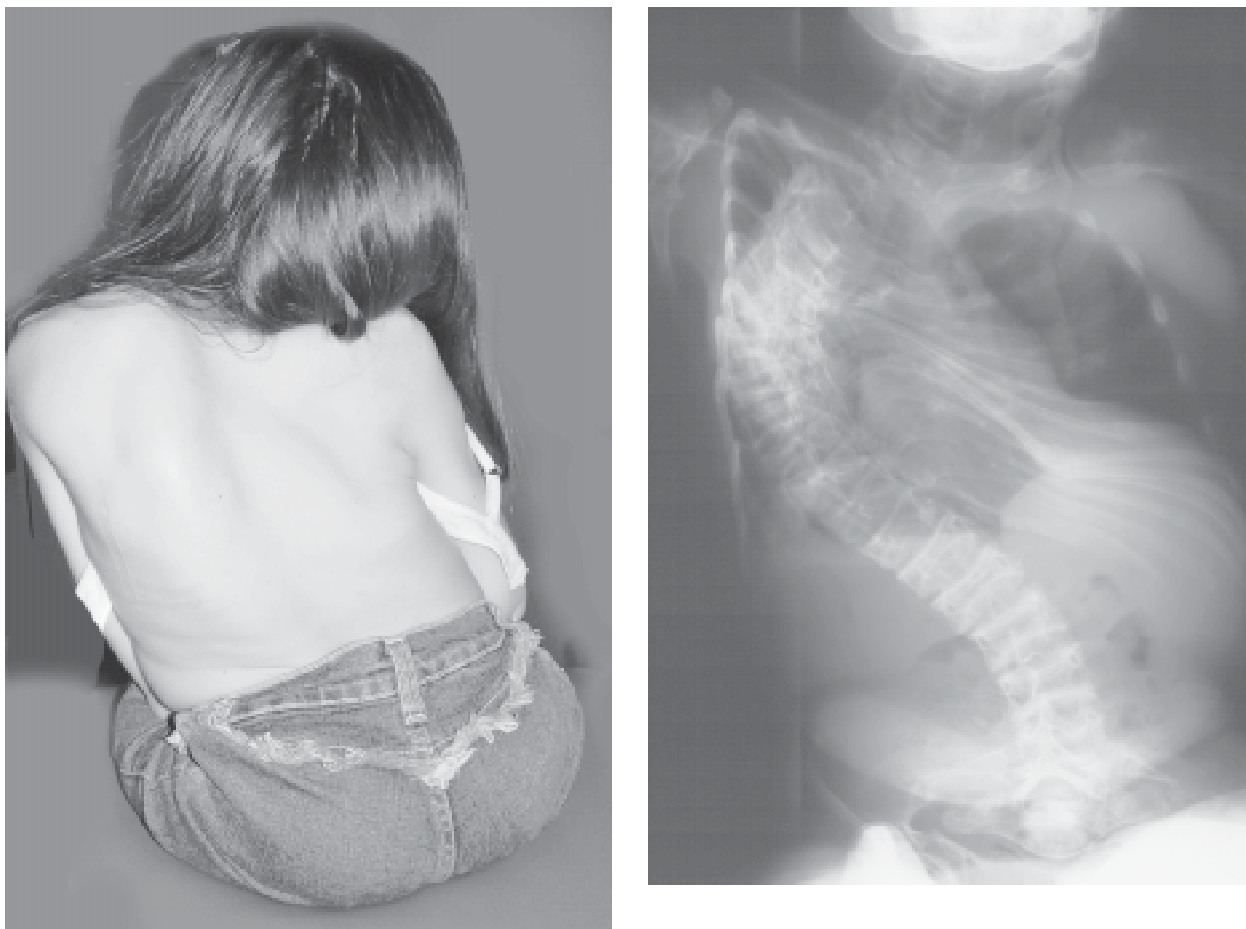

Fig. 1 (a,b): Clinical view (a) and anteroposterior X-ray (b) of the spine in a 16-year-old girl with type III osteogenesis imperfecta. Severe scoliotic deformation compromises pulmonary function.

of the colon due to the narrowed pelvis impinging on the sacrum²¹. Chronic constipation and abdominal pain were more common in patients with OI who had protrusion of the acetabulum. In these patients, gastrointestinal specialist consultation is advised to prevent the potential problems²². The supra-acetabular region of the ilium could have been the site of expansible lytic bone cyst in a six-year-old boy with OI. This could be a potential diagnostic problem because one should consider osteomyelitis or more aggressive bone changes²³.

Appendicular skeleton

In patients with OI, due to more mechanical stress, the occurrence of fractures, pseudarthrosis, deformities and osteoarthritis are more common in lower extremities.

Consequently, medical literature on the issue of upper extremity problems in patients with OI is quite scanty^{24,25}.

Upper extremity

Upper limb problems, e.g., humerus and forearm fractures and deformities, are more often seen in patients with severe forms of OI. However, there is a specific fracture of the forearm that is highly suspected of OI. Bilateral isolated olecranon fracture after trivial or minor trauma indicates that the diagnosis of OI is very likely^{26,27} (Fig. 2 a,b,c,d). Radial head dislocation is another unusual problem on the upper limb, which may show the possibility of the new type of OI (type V). Aneurysmal bone cyst of the radius in a patient with OI three years after fracture has been described²⁸. When the hand function is severely compromised due to forearm deformity, surgical treatment should be considered.

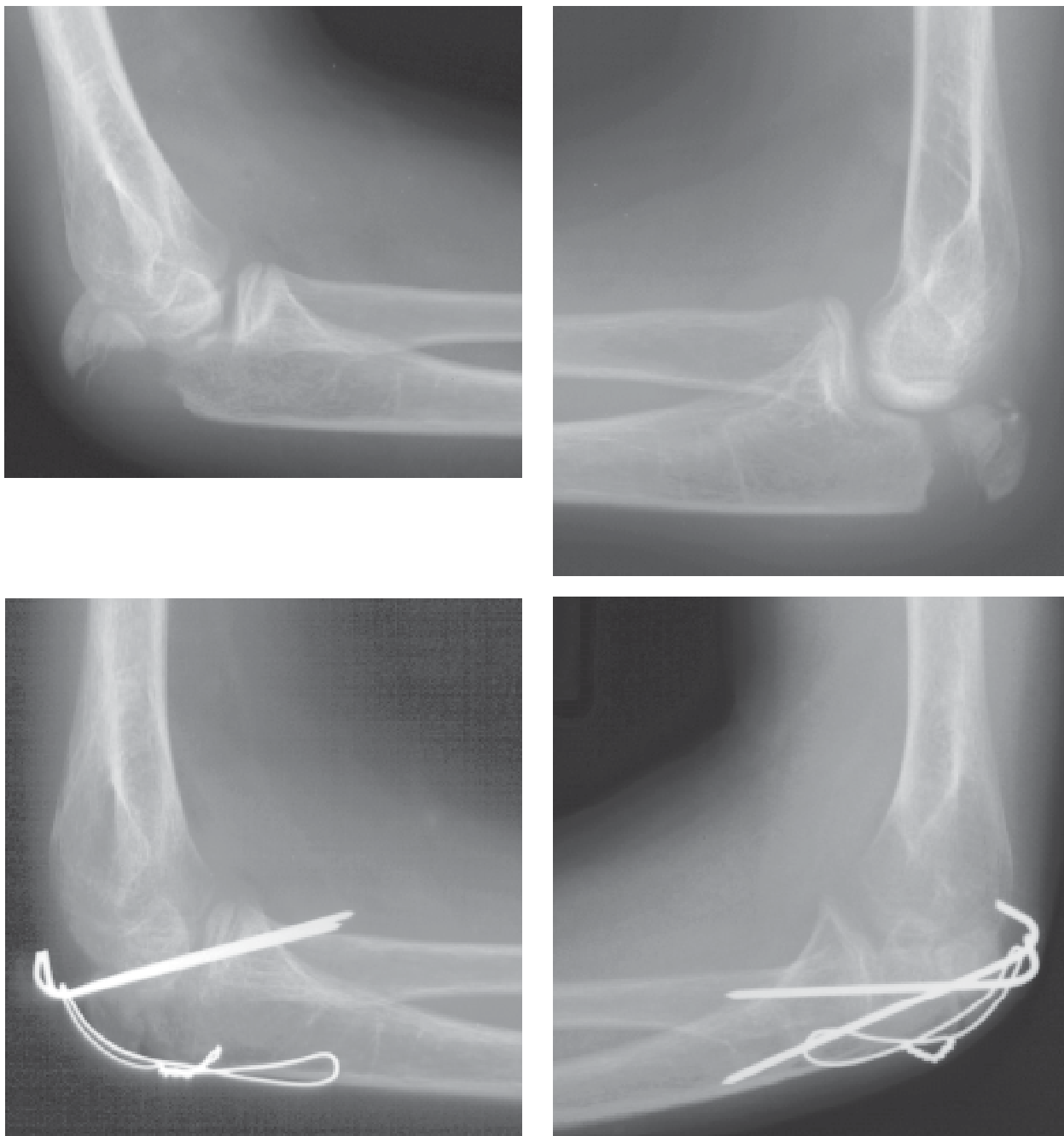

Fig. 2 (a,b,c,d): Bilateral isolated olecranon fracture after minor trauma in a 10-year-old boy is suggestive of the osteogenesis imperfecta (a,b). Postoperative X-ray after fracture fixation with K-wires (c,d).

Lower extremity

Fractures of long bones on lower extremity can occur in two patterns. In the first group are those patients who sustained fractures after fall or similar injury. Fracture is easily diagnosed and managed by standard procedures. Second group of patients feel pain or discomfort after

sudden muscle contraction. Patients suffer from pain that is not of long duration and dislocation of the fragments is small or there is no dislocation. This makes the diagnosis of avulsion fracture difficult. For the diagnosis of avulsion fracture, one needs a high rate of suspicion and diagnosis confirmation is made with radiographs (Fig. 3).

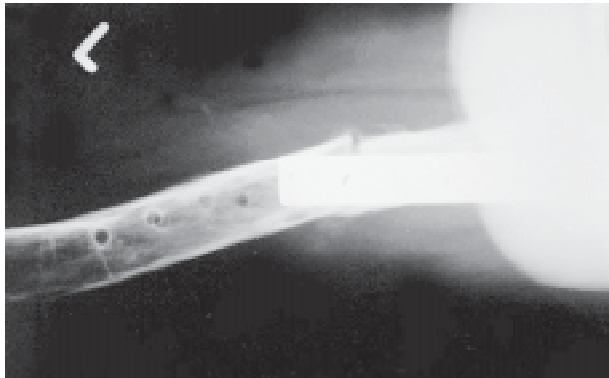

Fig. 3. Lateral X-ray view of fracture with no dislocation at the lowest point of the osteosynthesis plate, due to sudden muscular contraction in a patient with type I osteogenesis imperfecta.

This type of fracture can in general be treated with light-weight cast immobilization and early mobilization to minimize disuse osteoporosis. When avulsion fracture is late or misdiagnosed, slowly progressive bowing is likely to occur (Fig. 4 a,b). Current management of typical long bone fracture and bowed long bone deformity in children is the application of an elongating intramedullary nail with simultaneous correction of pre-existing deformity²⁹. A modern radiology technique facilitates to perform surgery with minimal trauma, good rod diameter prediction, and easy exchange of telescoping rod system when the rod is about to disengage³⁰⁻³².

If long bone is not protected by intramedullary rodding, limb shortening, deformity and non-union may develop following fracture in some patients with OI^{33,34} (Fig. 5 a,b,c,d). In adult patients with OI who can walk, osteoarthritis of the hip and knee may be an additional orthopedic problem³⁵. These patients can be treated with total joint replacement with special care to avoid acetabu-

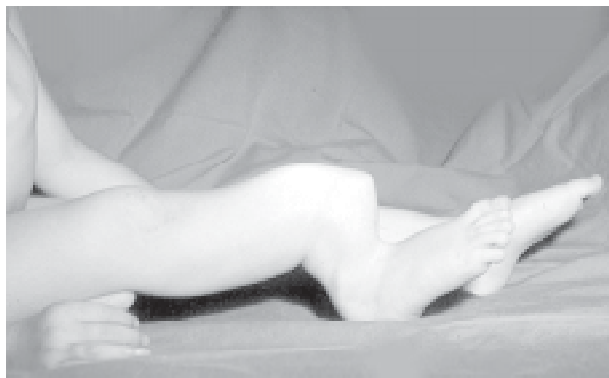

Fig. 4 (a,b) Clinical (a) and X-ray lateral (b) view to show present condition after progressive bowing of lower leg due to poorly managed tibial avulsion fracture.

lar protrusion on hip joint replacement. Further, in some rare circumstances, in adults with OI reflex sympathetic dystrophy syndrome and transient osteoporosis may develop^{36,37}. Magnetic resonance imaging (MRI), computed tomography (CT), bone scan, and bone biopsy can be helpful on assessing these conditions.

Bone mineral density (BMD) is generally decreased in patients with OI^{38,39}. Assessment of BMD from plain radiographs is not very accurate. Dual-energy X-ray absorptiometry (DEXA) is a reproducible and objective method of BMD measurement in children, who may have approximately 75% BMD of normal³⁸. In post-menopausal women, decreased BMD reflects superimposition of the age related bone loss with OI related osteopenia.

Epiphysis and metaphysis

In a growing child with OI, peculiar changes may be observed in the region of metaphysis and epiphysis. So-called “popcorn” calcifications appear on radiographs as clusters of low radiolucencies with sclerotic margins. They were found in 87% of cases in the lower extremity, predominantly around the knees and ankles^{40,41} (Fig. 6). These “popcorn” calcifications can result from fragmentation and disordered maturation of the physis. Their presence may be a sign of disturbances in enchondral ossification with contribution to the severe growth retardation observed in OI⁴⁰.

Prognosis and differential diagnosis

It is well known that OI has a great spectrum of variety of skeletal changes that can be seen in neonates and



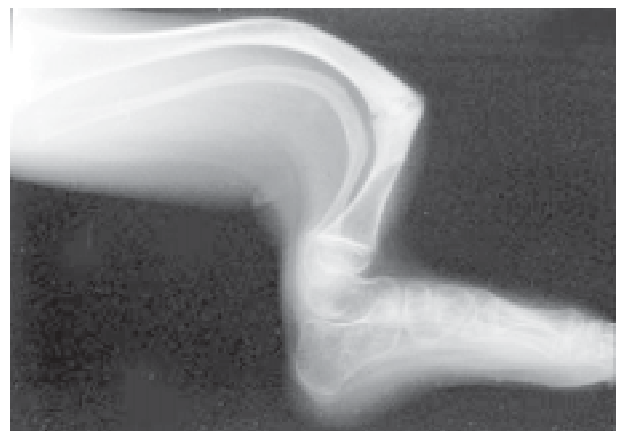

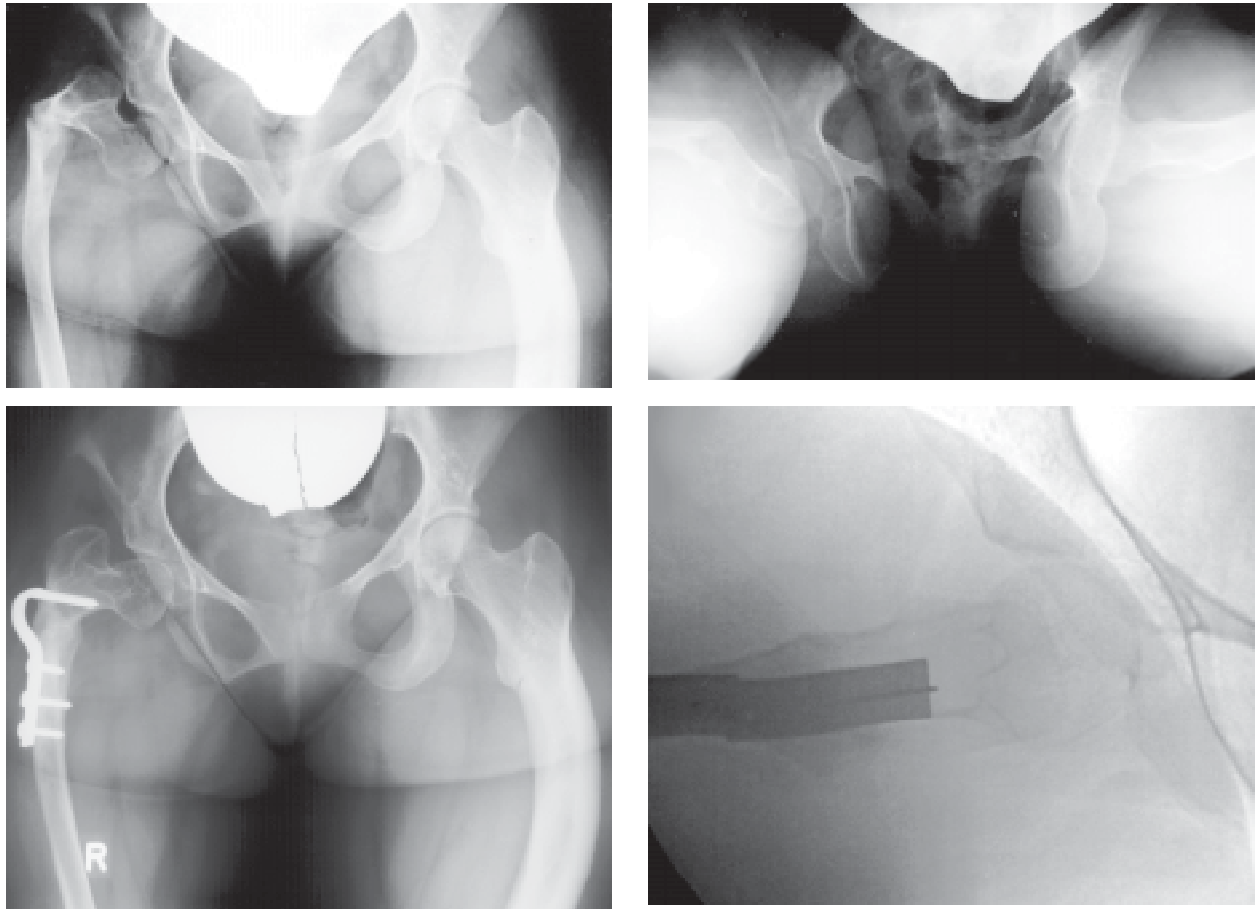

Fig. 5 (a,b,c,d) X-ray anteroposterior (a) and lateral (b) view of proximal femur to show pseudarthrosis after non-treatment of fracture in a 16-year-old girl with type I osteogenesis imperfecta. After surgical correction of malposition and fixation with plate and screws, pseudarthrosis healed (c,d).

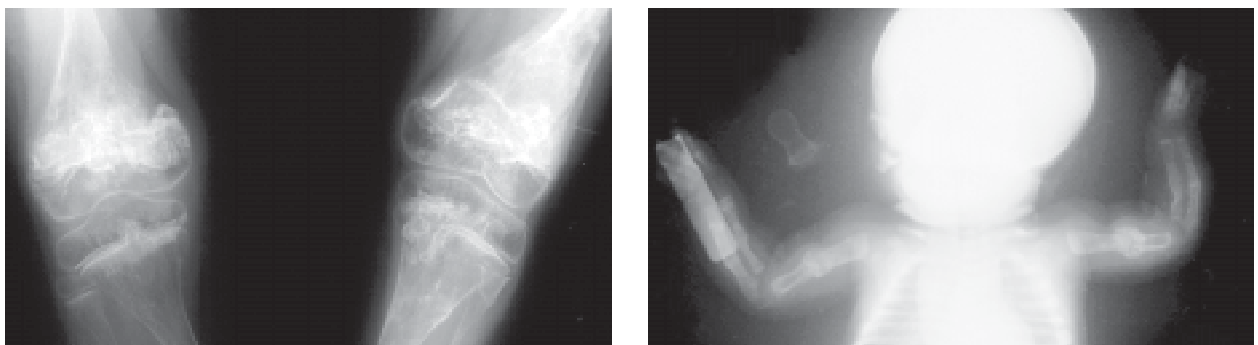

Fig. 6 Anteroposterior X-ray of both knees of a 6-year-old girl with type III osteogenesis imperfecta. Typical "popcorn" calcifications in the region of epiphysis and metaphysis.



Fig. 7 Bilateral fractures of humerus in a neonatus could raise suspicion of non-accidental trauma. In this case, other typical findings are missing.

during the first ten years of life^{42,43}. Spranger and co-workers have devised a scoring system of radiographic features to help predicting favorable prognosis⁴². They

have concluded that a subgroup of patients with marked bowing of lower extremities, mild involvement of the rest of the skeleton, and white sclerae have a particularly fa-

avorable prognosis. A longitudinal study in 127 children with OI during the first ten years of life showed that skeletal changes at birth were significantly more severe in type III than in type IV patients⁴³.

In young children, one should consider hypophosphatasia, rickets, idiopathic juvenile osteoporosis, and rarely leukemia as a differential diagnosis^{44,45}. Two points are especially important in the differential diagnosis of OI: in pediatric age group, non-accidental injury *versus* OI⁴⁶⁻⁵⁰; and in adults, osteosarcoma *versus* hyperplastic callus formation in OI⁵¹⁻⁵⁶.

Although OI is much less common than child abuse (non-accidental injury), one should keep in mind that children with OI are not immune to non-accidental injury. There are some skeletal fractures in children younger than three years of age that are highly associated with non-accidental injury. These are multiple fractures at different stages of healing, posterior rib fractures, metaphyseal corner fracture, fractures of scapulae, vertebrae and clavicles, spiral fractures of femur and humerus, and bilateral fractures⁴⁶. When the diagnosis of OI or non-accidental trauma is unclear, medico-legal implications could be serious⁴⁷ (Fig. 7). Therefore, in such circumstances, a number of specialists in various disciplines (radiology, orthopedics, genetics and pediatrics) must coordinately work together to arrive at the proper diagnosis⁵⁰. The existence of a temporary brittle bone disease (TBBD) is suggested by Paterson *et al.*⁴⁸. Joint laxity was frequent in families of patients with TBBD; infants were usually borne preterm and in twins; multiple fractures, especially in the ribs, occur without evidence of trauma in the first six months of life⁴⁸. Child abuse can be excluded by confidence in these patients because, when children are returned to their parents, no subsequent evidence of fracture is found⁴⁸. Other authors could demonstrate association of decreased fetal movement and osteopenia in patients with TBBD, but still its existence is more a matter of clinical opinion than high science⁴⁹.

Serious diagnostic difficulties could be encountered when it is necessary to differentiate osteosarcoma, which is rarely associated with OI, and hyperplastic callus formation, which is also an unusual but benign complication of OI^{51,52} (Fig. 8 a,b,c). MRI and CT studies are recommended for better imaging of the multiplanar nature of the lesion and identification of the fracture line^{55,56}. However, a debate of pro-biopsy and no-biopsy proponents is still going on^{53,54}. In conclusion, careful synthesis and interpretation of clinical, laboratory and imaging data is essential for correct and timely diagnosis⁵⁷.

Molecular basis of osteogenesis imperfecta

More than 300 different mutations have been identified within COL1A1 and COL1A2 genes. It is estimated that these mutations are present in at least 90% of all patients with OI. However, most of these mutations are single base pair mutations unique to all affected individuals within families.

Generally speaking, there are two main types of mutations involving the COL1A1 and COL1A2 genes in patients with OI: dominant negative mutations and null allelic mutations⁵⁸.

Dominant negative mutations produce abnormalities in the sequence of different regions of the type I collagen gene, and result in expression of a mutant protein that severely affects the normal triple-helix formation (responsible for deforming forms of OI: types II, III, IV, V, VI and rhizomelic OI). The most common dominant negative mutations are glycine substitution mutations in the helical domain of the collagen chain. Further, a different mutation at the donor or acceptor site of collagen gene can cause exon skipping, which eventually results in shortened collagen mRNA and shortened pro alpha chains that drastically affect the normal triple helix configuration. An exception to the statement that severe disease results from a dominant negative mutation in either type collagen gene is null mutation of the COL1A2 gene.

On the other hand, null allelic mutations reduce total collagen by approximately 50%, since a half of the COL1A1 mRNA is retained within nuclear compartment (responsible for nondeforming form of OI; type I OI). Several studies in patients with type I OI who had a substitution at the +1 position of donor splice-site, which caused total intron, confirmed retention of the mutated mRNA within nuclear compartment⁵⁹. More precisely, mutant mRNA with retained intron enter a specific region within the nucleus, SC-35 domain, but their exit is impeded⁶⁰. Therefore, it appears that SC-35 domain in certain cases has an important role in screening and entrapping mutant COL1A1 RNA. The final result is a reduced production of type I collagen but complete organization of the collagen molecule is preserved. In some additional cases, the underproduction of collagen chains can be either transcriptional (mutations reduce transcripts of the gene), posttranscriptional (intron retention, frame shift mutations or stop codon mutations produce a non-functional RNA), translational (mutations occur within the region of polyadenylation sequence and other sequences important for transcriptional termination cleav-

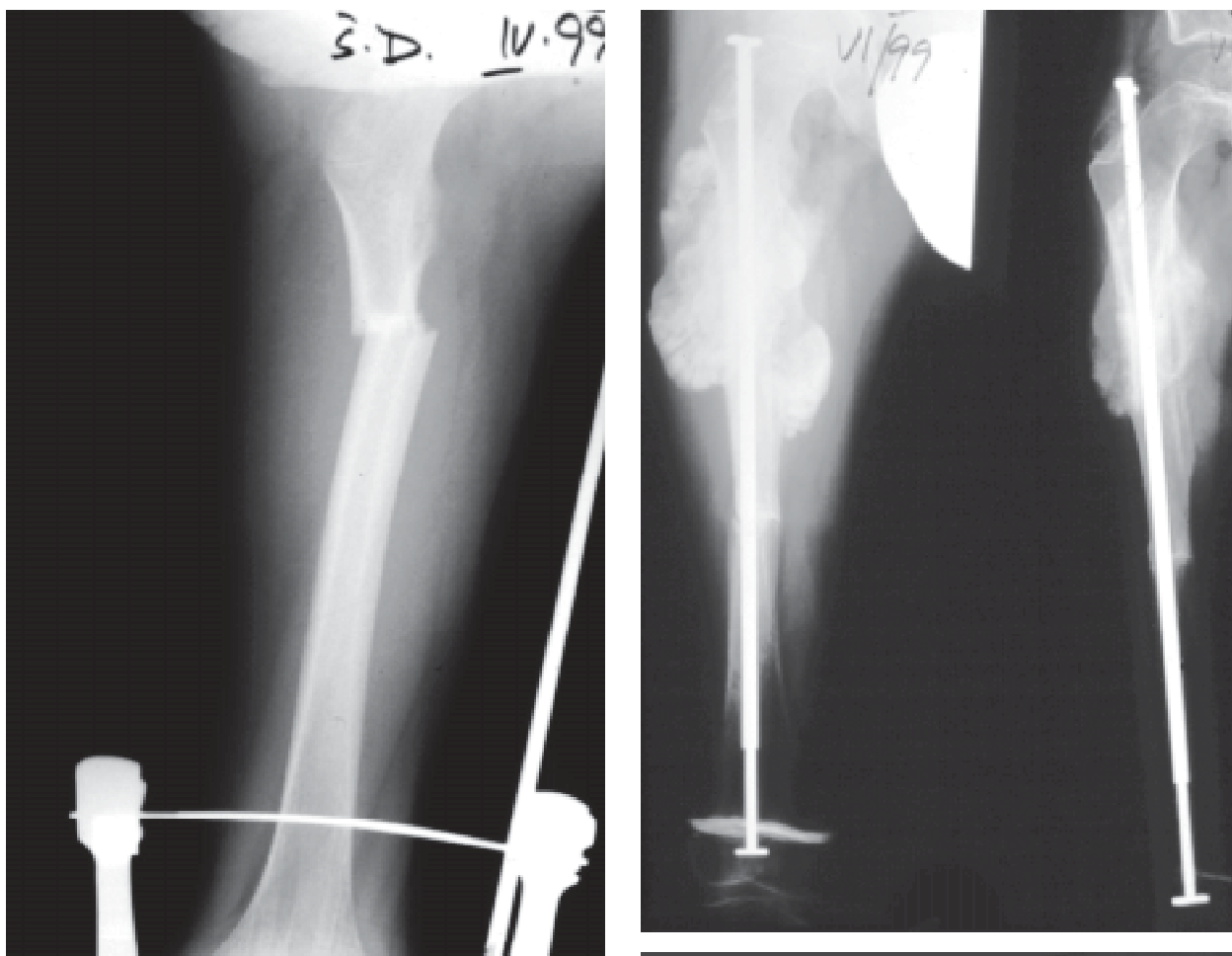

Fig 8 (a,b,c) Fracture of the femur conservatively treated (a); development of hyperplastic callus formation gives rise to the question of possible osteosarcoma (b); CT imaging could help establish correct diagnosis (see text). (Courtesy Head Doctor Boštjan Baebler, Ljubljana).

age and polyadenylation) or posttranslational (mutations alter the amino acid composition of the C-terminal propeptide necessary for chain assembly).

Glorieux and his group have recently described novel forms of OI where no alterations in the structure of two

genes encoding the type I collagen molecule could be found⁶¹⁻⁶³. Therefore, a new molecular and clinical classification of osteogenesis imperfecta has been recently proposed⁶⁴ (Table 1).

Table 1. Clinical and molecular classification of osteogenesis imperfecta (OI)

Molecular clasification	Clinical clasification	Clinical severity	Molecular mechanism
Dominant	Type II	Perinatal lethal	Glycine substitutions preferentially located in C terminal helical domain of either collagen chain
	Type III	Progressive deforming	Glycine substitutions preferentially located in mid helical domain of either collagen chain
	Type IV	Moderately deforming	Glycine substitutions preferentially located in mid helical domain of the $\alpha 2$ collagen chain
	Type V	Moderately Deforming	Non type I collagen gene mutation
	Type VI	Moderate to severe deforming	Non type I collagen gene mutation
	Rhizomelic OI	Moderate to severe deforming	Non type I collagen gene mutation
Haploid	Type I	Classical mild OI	Complete non-functional Col1A1 allele usually due to premature stop codon

From Primorac D, Rowe WD, Mottes M, Barisic I, Mirandola S, Gomez-Lira M, Kalajzic I, Kusec V, Anticevic D, Glorieux HF, Osteogenesis imperfecta current concepts. *Croatian Med J* 2001;42:260-6.

References

- SMITH R. The brittle bone syndrome: an update. *Curr Orthop* 1999;13:218-22.
- OZONOFF MB. Generalized orthopedic diseases in childhood (osteogenesis imperfecta). In: *Pediatric orthopedic radiology*. Philadelphia: WB Saunders, 1979: 325-35.
- SILLENCE DO. Craniocervical abnormalities in osteogenesis imperfecta: genetic and molecular correlation. *Pediatr Radiol* 1994;24:427-30.
- HAYES M, PARKER G, ELL J, SILLENCE D. Basilar impression complicating osteogenesis imperfecta type IV: the clinical and neuroradiological findings in four cases. *J Neurol Neurosurg Psychiatry* 1999;66:357-6
- SAWIN PD, MENEZES AH. Basilar invagination in osteogenesis imperfecta and related osteochondrodysplasias: medical and surgical management. *J Neurosurg* 1997;86:950-60.
- LUBICKY JP. The spine in osteogenesis imperfecta. In: Weinstein SL, ed. *The pediatric spine: principles and practice*. 2nd Ed. Philadelphia: Lippincott Williams & Wilkins, 2001:753-69.
- TOSI L L. Osteogenesis imperfecta. *Curr Opin Pediatr* 1997;9:94-9.
- COPLEY LA, DORMANS JP. Cervical spine disorders in infants and children. *J Am Acad Orthop Surg* 1998;6:204-14.
- CREMIN B, GOODMAN H, SPRANGER J, BEIGHTON P. Wormian bones in osteogenesis imperfecta and other disorders. *Skeletal Radiol* 1982;8:35-8.
- SMITH R. Osteogenesis imperfecta: the brittle bone syndrome. *Curr Orthop* 1995;9:28-33.
- WIDMANN RF, BITAN FD, LAPLAZA J, BURKE SW, DI-MAIO M, SCHNEIDER R. Spinal deformity, pulmonary compromise and quality of life in osteogenesis imperfecta. *Spine* 1999;24:1673-8.
- KOCHER MS, SHAPIRO F. Osteogenesis imperfecta. *J Am Acad Orthop Surg* 1998;6:225-36.
- KARBOWSKI A, SCHWITALLE M, ECKARDT A. Skoliose bei Patienten mit Osteogenesis imperfecta: Eine bundesweite Querschnittstudie. *Z Orthop* 1999;137:219-22.
- ISHIKAWA S, KUMAR SJ, TAKAHASHI HE, HOMMA M. Vertebral body shape as a predictor of spinal deformity in osteogenesis imperfecta. *J Bone Joint Surg (Am)* 1996;78:212-9.
- HANSCOM DA, WINTER RB, LUTTER L, LONSTEIN JE, BLOOM B-A, BRADFORD DS. Osteogenesis imperfecta. Radiographic classification, natural history and treatment of spinal deformities. *J Bone Joint Surg (Am)* 1992;74:598-616.
- VERSFELD GA, BEIGHTON PH, KATZ K, SOLOMON A. Costovertebral anomalies in osteogenesis imperfecta. *J Bone Joint Surg (Br)* 1985;67:602-4.
- RASK MR. Spondylolisthesis resulting from osteogenesis imperfecta. Report of a case. *Clin Orthop* 1979;139:164-6.
- RAO S, PATEL A, SCHILDHAUER T. Osteogenesis imperfecta as a differential diagnosis of pathologic burst fractures of the spine. A case report. *Clin Orthop* 1993;289:113-7.
- BISCHOFF H, FREITAG P, JUNDT G, STEINMANN B, TYNDALL A, THEILER R. Type I osteogenesis imperfecta: diagnostic difficulties. *Clin Rheumatol* 1999;18:48-51.
- KING JD, BOBECHKO WP. Osteogenesis imperfecta. An orthopaedic description and surgical review. *J Bone Joint Surg (Br)* 1971;53:72-89.
- WENGER DR, ABRAMS RA, YARU N, LEACH J. Obstruction of the colon due to protrusio acetabuli in osteogenesis imperfecta: treatment by pelvic osteotomy. *J Bone Joint Surg (Am)* 1988;70:1103-7.
- LEE JH, GAMBLE JG, MOORE RE, RINSKY LA. Gastrointestinal problems in patients who have type III osteogenesis imperfecta. *J Bone Joint Surg (Am)* 1995;77:1352-6.

23. GOODMAN P, DOMINIGUEZ R, WOOD BP. Radiological cases of the month. Expansile bone cyst in osteogenesis imperfecta. *Am J Dis Child* 1990;144:933-4.
24. GARGAN MF, WISBEACH A, FIXEN JA. Humeral rodding in osteogenesis imperfecta. *J Pediatr Orthop* 1996;16:719-22.
25. KHOSHHAL KI, ELLIS RD. Functional outcome of Sofield procedure in the upper limb in osteogenesis imperfecta. *J Pediatr Orthop* 2001;21:236-7.
26. DiCESARE PE, SEW-HOY A, KROM W. Bilateral isolated olecranon fractures in an infant as presentation of osteogenesis imperfecta. *Orthopedics* 1992;15:741-3.
27. STOTT NS, ZIONTS LE. Displaced fractures of the apophysis of the olecranon in children who have osteogenesis imperfecta. *J Bone Joint Surg (Am)* 1993;75:1026-33.
28. JACOBSEN FS. Aneurysmal bone cyst in a patient with osteogenesis imperfecta. *J Pediatr Orthop Part B* 1997;6:225-7.
29. LUHMANN SJ, SHERIDAN JJ, CAPELLI RN, SCHONECKER PL. Management of lower-extremity deformities in osteogenesis imperfecta with extensible intramedullary rod technique: a 20-year experience. *J Pediatr Orthop* 1998;18:88-94.
30. LI YH, CHOW W, LEONG JCY. The Sofield-Millar operation in osteogenesis imperfecta. A modified technique. *J Bone Joint Surg (Br)* 2000;82:11-6.
31. CHOTIGAVANICHAYA C, JADHAV A, BERNSTEIN RM, WATTS HG. Rod diameter prediction in patients with osteogenesis imperfecta undergoing primary osteotomy. *J Pediatr Orthop* 2001;21:515-8.
32. CHOCKALINGAM S, BELL MJ. Technique of exchange of Sheffield telescopic rod system. *J Pediatr Orthop* 2002;22:117-9.
33. GAMBLE JG, RINSKY LA, STRUDWICK J, BLECK EE. Non-union of fractures in children who have osteogenesis imperfecta. *J Bone Joint Surg (Am)* 1988;70:439-43.
34. RING D, JUPITER JB, LABROPOULOS PK, GUGGENHEIM JJ, STANITSKY DF, SPENCER DM. Treatment of deformity of the lower limb in adults who have osteogenesis imperfecta. *J Bone Joint Surg (Am)* 1996;78:220-5.
35. PAPAGELOPOULOS PJ, MORREY BF. Hip and knee replacement in osteogenesis imperfecta. *J Bone Joint Surg (Am)* 1993;75:572-80.
36. NERI R, MARTINI A, TRIPPI D, ZAMPA V, PASERO G. Reflex sympathetic dystrophy syndrome with microtrabecular fracture in a patient with osteogenesis imperfecta. *Clin Rheumatol* 1997;16:363-6.
37. KARAGKEVREKIS CB, AINSCOW DAP. Transient osteoporosis of the hip associated with osteogenesis imperfecta. *J Bone Joint Surg (Br)* 1998;80:54-5.
38. ZIONTS LE, NASH JP, RUDE R, ROSS T, STOTT SN. Bone mineral density in children with mild osteogenesis imperfecta. *J Bone Joint Surg (Br)* 1995;77:143-7.
39. ANTONIAZZI F, MOTTES M, FRASCHINI P, BRUNELLI PC, TATÙ L. Osteogenesis imperfecta. Practical treatment guidelines. *Pediatric Drugs* 2000;2:465-88.
40. GOLDMAN AB, DAVIDSON D, PAVLOV H, BULLOUGH PG. "Popcorn" calcifications: a prognostic sign in osteogenesis imperfecta. *Radiology* 1980;136:351-8.
41. GUEMBECKER DE C, GUEMBECKER DE W, DELFORGE PM, DURIEZ R. Étude radiologique des anomalies mé-taphyso-épiphyssaires dans l'ostéogénèse imparfaite. A propos de 61 observations. *J Radiol* 1983;64:249-53.
42. SPRANGER J, CREMIN B, BEIGHTON P. Osteogenesis imperfecta congenita. Features and prognosis of a heterogeneous condition. *Pediatr Radiol* 1982;12:21-7.
43. VETTER U, PONTZ B, ZAUNER E, BRENNER RE, SPAN-GER J. Osteogenesis imperfecta: a clinical study of the first ten years of life. *Calcif Tissue Int* 1992;50:36-41.
44. ORZINCOLO C, CASTALDI G, SCUTELLARI PN, GHE-DINI M, FRANCESCHINI F, BAGNI B. La radiologia dell'osteogenesi imperfetta. *Radiol Med* 1992;84:557-66.
45. DUFFRIN H, SUNDARAM M. Radiological case study: osteo-genesis imperfecta. *Orthopedics* 1987;10:1304, 1307-10.
46. GAHAGAN S, RIMSZA ME. Child abuse or osteogenesis imper-fecta: how can we tell? *Pediatrics* 1991;88:987-92.
47. SMITH R. Non-accidental injury. *Curr Orthop* 2000;14:193-6.
48. Paterson CR, Burns J, McAllion SJ. Osteogenesis imperfecta: the distinction from child abuse and the recognition of a variant form. *Am J Med Genet* 1993;45:187-92.
49. MILLER ME, HANGARTNER TN. Temporary brittle bone disease: association with decreased fetal movement and osteopenia. *Calcif Tissue Int* 1999;64:137-43.
50. ABLIN DS, GREENSPAN A, REINHART M, GRIX A. Dif-ferentiation of child abuse from osteogenesis imperfecta. *AJR Am J Roentgenol* 1990;154:1035-46.
51. RUTKOWSKI R, RESNICK R, MCMASTER JH. Osteosar-coma occurring in osteogenesis imperfecta. *J Bone Joint Surg (Am)* 1979;61:606-8.
52. GAGLIARDI JA, EVANS EM, CHANDNANI VP, MYERS JB, PACHECO CM. Osteogenesis imperfecta complicated by os-teosarcoma. *Skeletal Radiol* 1995;24:308-10.
53. SMITH R. Hyperplastic callus and osteogenesis imperfecta. *Lan-cet* 2001;357:248-9.
54. KUTSUMI K, NOJIMA T, YAMASHIRO K, *et al.* Hyperplas-tic callus formation in both femurs in osteogenesis imperfecta. *Skeletal Radiol* 1996;25:384-7.
55. AZOUZ EM, FASSIER F. Hyperplastic callus formation in OI (letter). *Skeletal Radiol* 1997;26:744-5.
56. DOBROCKY I, SEIDL G, GRILL F. MRI and CT features of hyperplastic callus in osteogenesis imperfecta tarda. *Eur Radiol* 1999;9:665-8.
57. ABLIN DS. Osteogenesis imperfecta: a review. *Can Assoc Radiol J* 1998;49:110-23.
58. SHAPIRO J, PRIMORAC D, ROWE DW. Mutations in type I osteogenesis imperfecta. In: Bilezikian J, Raisz L, Rodan G, eds. Principles of bone biology. New York: Academic Press, 1996:889-902.
59. STOVER ML, PRIMORAC D, LIU SC, MCKINSTRY MB, ROWE DW. Defective splicing of mRNA from one COL1A allele of type I collagen in nondefining (type I) osteogenesis imperfecta. *J Clin Invest* 1993;92:1994-2002.
60. JOHNSON CV, PRIMORAC D, MCKINSTRY MB, ROWE DW, LAWRENCE JB. Tracking the fate of normal and splice defective Col1A1 RNA in osteogenesis imperfecta. *J Cell Biol* 2000;150:417-32.
61. GLORIEUX FH, RANCH F, POLTROON H, WARD LM, TRAVERSE R, ROUGHLEY PJ, *et al.* Type V osteogenesis imperfecta: a new form of brittle bone disease. *J Bone Miner Res* 2000;15:1650-8.
62. GLORIEUX FH, WARD LM, LALIĆ L, ROUGHLEY PJ, TRAVERS R. Osteogenesis imperfecta type VI: form of brittle bone disease with a mineralization defect. *J Bone Miner Res* 2002;17:30-8.

63. WARD LM, RAUCH F, TRAVERS R, CHABOT G, AZOUZ EM, LALIĆ L, *et al.* Rhizomelic osteogenesis imperfecta: an autosomal recessive form of brittle bone disease in a native American community. *Bone* (in press).
64. PRIMORAC D, ROWE WD, MOTTES M, BARISIC I, MIRANDOLA S, GOMEZ-LIRA M, KALAJZIC I, KUŠEC V, ANTICEVIC D, GLORIEUX HF. Osteogenesis imperfecta: current concepts. *Croatian Med J* 2001;42:260-6.

Sažetak

OSTEOGENESIS IMPERFECTA: PREGLED SUVREMENIH SPOZNAJA O RADIOLOGIJI KOŠTANOGA SUSTAVA I NOVE GENETSKE SPOZNAJE

D. Antičević, Lj. Zergollern-Čupak, S. Janković, K. Potočki, I. Barišić, N. Huzjak, A. Bosnar, Š. Anđelković, A. Ivkošić, D. Pomorac

Osteogenesis imperfecta (OI) je genetski i klinički heterogena bolest kosti i vezivnoga tkiva s odrednicama: osteoporoza; lomljivost kostiju; labavost zglobova, dentinogenesis imperfecta; plavičaste bjeloočnice i naglušost u odrasloj dobi. Ključ točne dijagnoze su četiri bitna postupka: precizna anamneza; pažljiv fizikalni pregled; uočavanje radioloških značajka prijeloma i promjena kostiju i biokemijska analiza kolagena kože. Uobičajena je podjela na četiri tipa OI: od blagog (tip 1), letalnog (tip 2) do teško deformirajućeg (tip 3) i umjereno deformirajućeg oblika (tip 4). Svaki od četiri tipa ima zasebne radiološke značajke koje pomažu kod postavljanja točne dijagnoze i klasificiranja. Dijagnostičko-radiološki znaci postoje na cijelom mišično-kostanom sustavu od novorođenačke do kasne životne dobi. Za radiologa je važno prepoznati brojne sićušne i specifične promjene na rendgenogramima aksijalnog (lubanja, kralježnica, zdjelica) i apendikularnog (kosti udova) skeleta. Znaci korisni u diferenciranju osteosarkoma prema stvaranju hipertrofičnog kostanog kalusa kod OI i drugi posebni znaci bolesti, primjerice metafizne "popcorn" kalcifikacije, prepoznaju se dobrom radiološkom obradom. Dosad je otkriveno oko 300 različitih mutacija na COL1A1 i COL1A2 genima odgovornima za oblikovanje lanaca kolagena tip I. Klinička slika OI razlikuje se prema mjestu mutacije na genu za kolagen. Nedavni nalazi su potvrdili da i drugi geni, uz kolagen tip 1, mogu biti odgovorni za nastanak tri nova tipa OI: tip 5; tip 6 i rizomelični tip OI. Nadalje, u tekstu je opisana složenost fenotipske i genotipske korelacije, kao i nedavno predložena nova klasifikacija OI.