

Pituitary hyperplasia mimicking macroadenoma associated with primary hypothyroidism in a patient with selective L-thyroxine malabsorption

Andrea SANSONE¹, Massimiliano SANSONE¹, Walter VENA²,
Radha TEDONE³, Francesco ROMANELLI¹

¹ Department of Experimental Medicine, "Sapienza" University of Rome, Viale Regina Elena 324, Rome 00161, Italy

² Department of Biomedical Sciences for Health, Università degli Studi di Milano, Milano, Italy

³ Pediatric Surgery Unit, Department of Pediatrics and Infantile Neuropsychiatry, Azienda Policlinico Umberto I, Sapienza University of Rome, Rome, Italy

Correspondence to: Massimiliano Sansone, MD.
Department of Experimental Medicine, "Sapienza" University of Rome
Viale Regina Elena 324, Rome 00161, Italy.
TEL: +39-06-49970724; FAX: +39-06-490530
E-MAIL: massimiliano.sansone@fastwebnet.it

Submitted: 2017-02-28 *Accepted:* 2017-05-02 *Published online:* 2017-08-28

Key words: **L-Thyroxine; malabsorption; hyperplasia; adenoma; thyroid gland; pituitary gland**

Neuroendocrinol Lett 2017; **38**(4):243–247 PMID: 28871708 NEL380417C01 © 2017 Neuroendocrinology Letters • www.nel.edu

Abstract

We present the case of a 29-year-old woman who developed a severe hypothyroidism induced by a thyroxine malabsorption and a secondary pituitary hyperplasia. We performed thyroxine absorption tests to diagnose the malabsorption and to evaluate the best therapeutic intervention. Once assessed a correct therapy lowering TSH, we observed the regression of pituitary mass confirming our diagnosis of secondary pituitary hyperplasia. We suggest to evaluate any possible reason for thyroxine malabsorption and to consider the hypothesis of pituitary hyperplasia in the presence of pituitary mass together with overt hypothyroidism.

Abbreviations:

TRT	- thyroid hormone therapy
TSH	- thyroid stimulating gland
TRH	- thyroid releasing hormone
FT4	- free L-thyroxine
FT3	- free L-triiodothyronine
MRI	- magnetic resonance imaging
L-T4	- L-thyroxine
L-T3	- L-triiodothyronine
EGDS	- esophagogastroduodenoscopy

INTRODUCTION

In the endocrine practice hypothyroidism resulting from different pathological conditions is highly prevalent (Jonklaas *et al.* 2014). In most patients, administration of thyroid hormone therapy (TRT) completely resolves hypothyroidism in few weeks. Replacement dose of 1.6 µg/kg/die L-T4 represents an adequate replacement for most adults, whereas higher dose are necessary in newborns and in children (Vaidya & Pearce 2008; Leger *et al.* 2014; Wiersinga 2001). Recent guidelines recommend the use of L-T4 for TRT, even if combination of L-T4 and L-T3 represents an option in patients who remain symptomatic despite the normalization of TSH, FT4 and FT3 and in those patients

with metabolic dysfunction, such as impaired function of deiodinase 1 and 2 (Okosieme *et al.* 2016). Rarely, physicians may have to face the failure of TRT due to a malabsorption leading to overt hypothyroidism. A severe hypothyroidism may cause a marked TSH elevation due to an increase in TRH secretion. The absence of thyroxine feedback inhibition on hypothalamus and on pituitary gland may induce a process of pituitary hyperplasia mimicking macroadenoma (Namburi *et al.* 2014; Agrawal & Diwan 2011; Rajput *et al.* 2012). Even the most advanced imaging techniques (i.e. CT and MR scan) may not distinguish between adenoma and hyperplasia of pituitary thyrotrophic cells; definitive diagnosis is established following TRT, as pituitary hyperplasia responds to TRT whereas adenoma does not.

CASE REPORT

A 29-year-old woman presented to our attention with complaint of severe asthenia, weight gain, hypercholesterolemia and oligoamenorrhea.

Her medical history was unremarkable except for chronic autoimmune thyroiditis (TPO Ab 334 IU/ml, normal 0–50 IU/ml) and hypothyroidism (FT4 0.32 ng/dL, normal 0.61–1.12 ng/dL; TSH 150 μ IU/mL, normal 0.34–5.6 μ IU/mL) diagnosed at age of 19. The patient was then started on 50 μ g/d of L-T4 in tablet form, on empty stomach in the morning. On follow up after 12 weeks, TSH was not yet in normal range and L-T4 was gradually raised to 150 μ g/d (2.9 μ g/kg/die) over the course of 20 weeks. After 5 weeks of treat-

ment with 150 μ g/d, thyroid function test revealed TSH 0.65 mU/ml (normal 0.5–4.0 mU/ml), FT3 4.14 pg/ml (normal 1.5–4.5 pg/ml) FT4 1.7 ng/dl (normal 0.75–1.95 ng/dl). Her weight was stable at 50 kg and a regular menstrual cycle was observed. Yearly follow-up was then performed.

Ten years later an increase in body weight of eight kilograms was observed despite no change in lifestyle; a blood test revealed TSH 665.5 mU/ml (normal 0.5–4.0 mU/ml), FT3 1.0 pg/ml (normal 1.5–4.5 pg/ml) and FT4 0.1 ng/dl (normal 0.75–1.95 ng/dl). L-T4 therapy was substituted with combination therapy consisting in L-T4 50 μ g/die in liquid form and L-T3 20 μ g bid in liquid form (Biondi & Wartofsky 2012). At the same time, eye fundus examination and brain MRI were performed at the request of a neurologist following a perceived loss of peripheral vision and frequent headaches, unresponsive to pharmacological treatment. Eye fundus examination showed papilledema and a significant impairment of visual field limited to the left eye. MRI showed a pituitary enlargement and revealed in left pituitary lobe 11 \times 8 \times 7 mm mass, intensely enhanced following gadolinium injection, without any elevation of the optic chiasm and of the pituitary stalk. This mass was reported to be suggestive of a pituitary macroadenoma by radiologists (Figure 1).

In the suspect of a pituitary adenoma we performed further blood analysis of pituitary function including: prolactin, GH, IGF-1, FSH, LH, ACTH and cortisol. Blood test results showed a slight increase of prolactin (30.0 ng/ml, normal 5–27 ng/ml) ascribed to either TRH increase or to stress reaction to blood draw. On the

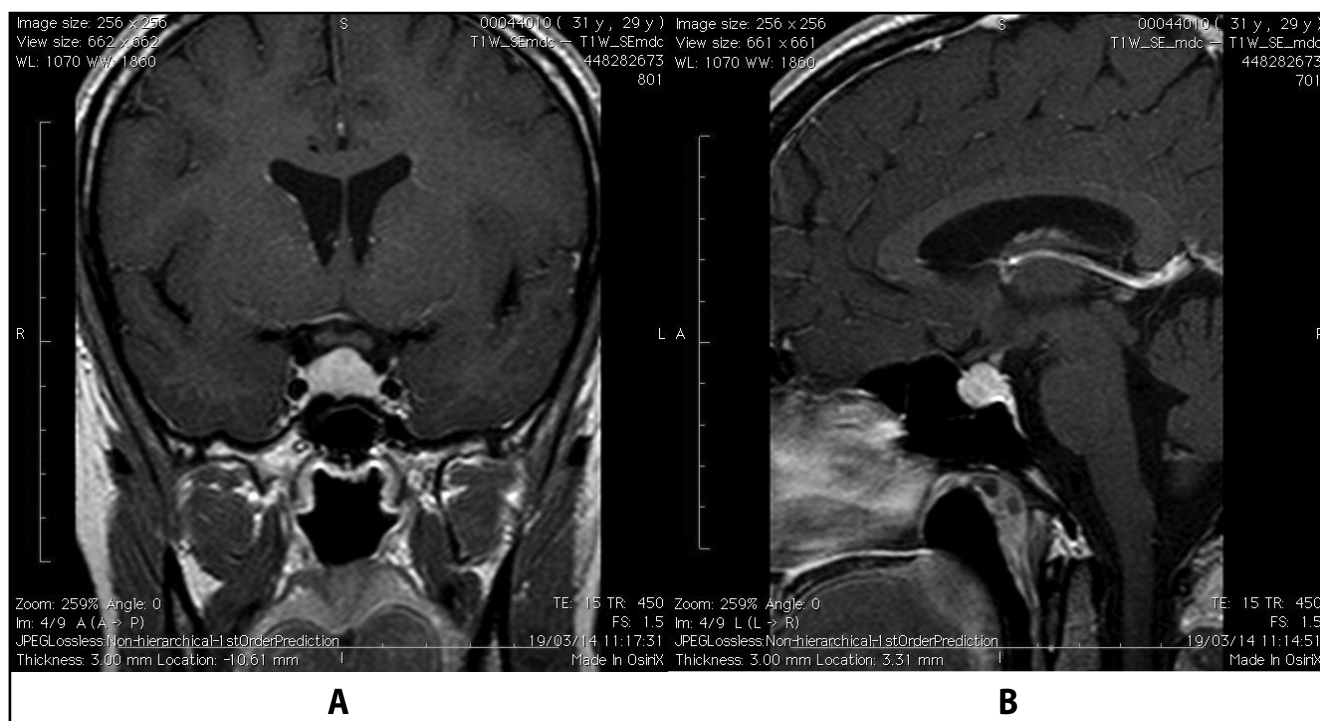

Fig. 1. Initial pituitary Gd-DTPA enhanced MRI revealing pituitary left lobe enlargement. (A) Enhanced coronal image. (B) Enhanced sagittal image.

base of the clinical features and of the blood test results it was possible to rule out the pituitary TSH adenoma, suggesting a case of thyrotropic cell hyperplasia as the secondary etiology of the pituitary mass. Meanwhile oligoamenorrhea occurred, and complete recovery of menstrual function was observed in about six months with menstrual cycle length of about 32 days.

Since the patient was not responsive to a high dosage combination therapy, a gastrointestinal origin of malabsorption was suspected. An EGDS with multiple biopsies, a fecal parasitological test and urea breath test for lactose intolerance were performed with negative results. Urea breath test for helicobacter pylori was positive and triple therapy was started. Two months later the follow-up urea breath test was negative. On follow up after 8 weeks, the blood test showed overt hypothyroidism (TSH 542.83 mU/ml, FT3 1.28 pg/ml and FT4 0.1 ng/dl).

Being a selective L-T4 malabsorption suspected, a three hours LT4 oral loading test was performed, showing a continuous increase of FT4 in the bloodstream (Figure 2). A six hours L-T4 oral load was subsequently performed, revealing a peak absorption time at fourth hour (Figure 3).

Both oral L-T4 load tests revealed a low and delayed serum peak concentration of free thyroid hormones. Consequently therapy was gradually raised to L-T4 400 µg/die in soft gel capsule administered five hours before any food intake and thyroid test showed TSH 2.53 mU/ml (0.35–4.95 mU/ml), FT4 1.19 ng/dl (0.70–1.50 ng/dl), FT3 3.03 pg/ml (1.7–3.7 pg/ml).

A follow-up MRI scan was performed revealing a significant shrinkage of pituitary gland to 6 mm, homogeneously enhanced without any circumscribed lesion, confirming our diagnostic hypothesis of thyrotropic pituitary hyperplasia (Figure 4).

DISCUSSION

The majority of hypothyroid patients responds well to TRT; nevertheless, malabsorption of L-thyroxine is one of the most common issue during TRT, as many drugs may interfere with its absorption such as: calcium carbonate, cholestyramine, colestevlam, ferrous sulfate, proton pump inhibitors, aluminum-containing antacid, cation-exchange resin, sucralfate, raloxifene, orlistat, phosphate binders, coffee, soy, dietary fiber, grapefruit juice (Singh *et al.* 2000; Liwanpo & Hershman 2009; Campbell *et al.* 1992; Sachmechi *et al.* 2007; McLean *et al.* 1993; Campbell *et al.* 1994; Siraj *et al.* 2003; Madhava & Hartley 2005; Benvenga *et al.* 2008; Bell & Ovalle 2001; McMillan *et al.* 2016; Lilja *et al.* 2005).

Furthermore, adequate gastric acid secretion is required for tablet TRT. Indeed, tablet L-T4 is administered on empty stomach, 30–60 minutes before any food, as assumption of food increases gastric pH decreasing L-T4 tablet dissolution (Sachmechi *et al.* 2007). Absorption of L-T4 may be negatively affected

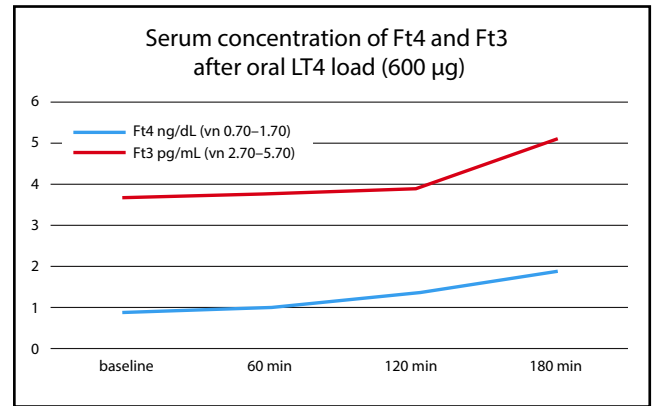

Fig. 2. Graph shows a delayed but continuous increase of both serum Ft4 and Ft3 after 180 minutes.

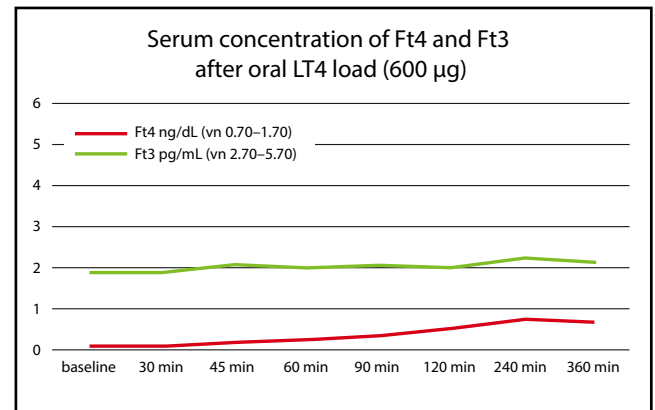

Fig. 3. Graph shows a limited and delayed absorption of L-T4, with a peak serum concentrations of both FT3 and FT4 at 240 minutes after the oral load.

by different pathological conditions such as autoimmune atrophic gastritis, Helicobacter pylori infection, lactose intolerance, celiac disease, inflammatory bowel disease, bowel resection, Giardia infection (McMillan *et al.* 2016; Centanni *et al.* 2006; Cellini *et al.* 2014; Zubarik *et al.* 2015; Seppel *et al.* 1996; Vinagre & Souza 2011).

Recently, the introduction of L-T4 in liquid form and in soft gel decreased the cases of L-T4 malabsorption as these pharmacological preparations do not require an acidic gastric environment and do not contain lactose (Virili *et al.* 2016; Vita *et al.* 2013).

However, despite using high doses of L-T4 in soft gel, our patient remained hypothyroid with high levels of TSH. We excluded poor adherence to therapy, all the pathological causes of LT-4 malabsorption and all the possible drug interactions. Oral L-T4 load test performed twice showed a delayed and reduced increase in serum FT4 and FT3 levels, suggesting a selective malabsorption. We opted for increasing daily dose of L-T4 in soft gel till 400 µg/die administered on empty stomach at 6.00 a.m. five hours before consuming the first meal. In such a way, we observed a gradual rise in

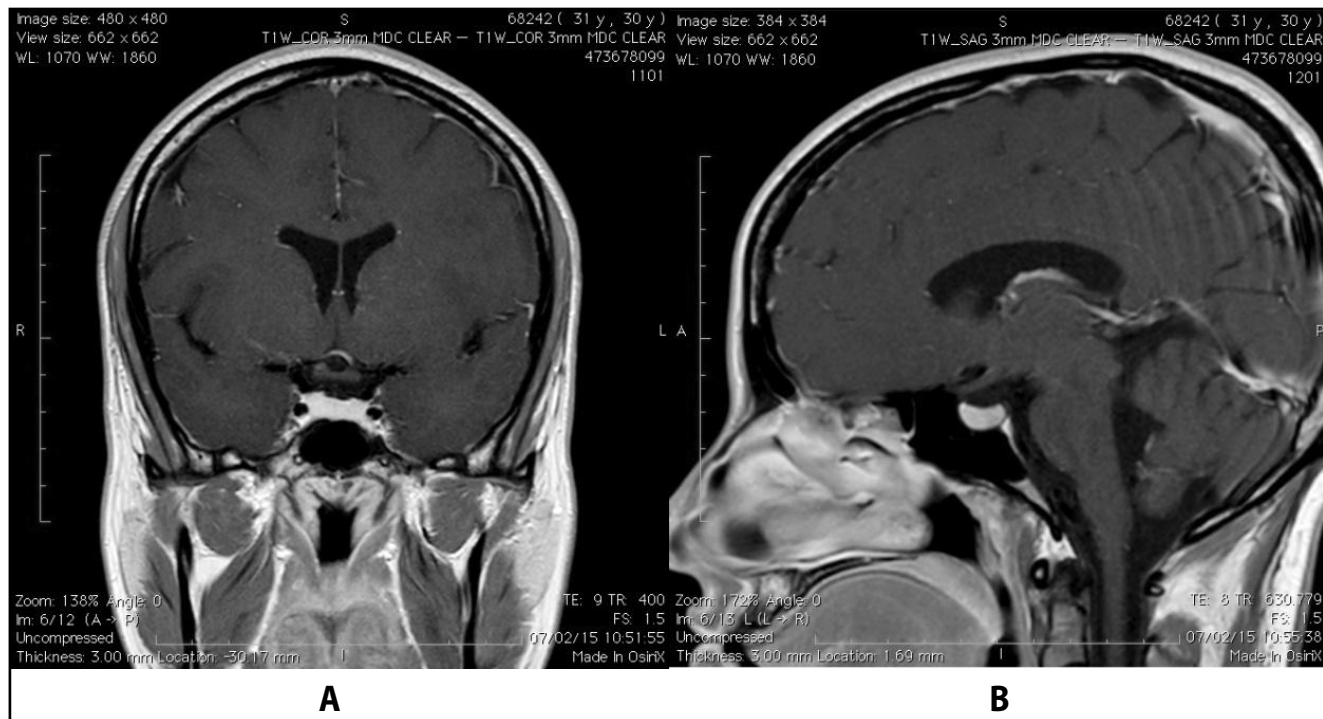

Fig. 4. Pituitary Gd-DTPA enhanced MRI 6 months after the modification of thyroid hormone replacement showing significant reduction of pituitary size. **(A)** enhanced coronal image. **(B)** enhanced sagittal image.

serum level FT4 and FT3 and a decrease in TSH levels till the definitive normalization of each parameter.

In our patient severe hypothyroidism resulted in hyperplasia of thyrotroph cells due to the lack of negative feedback of thyroid hormones on hypothalamus with subsequent increase of TRH and of TSH values. Hyperplasia represents a reversible process occurring in response to a physiological increase in pituitary stimulation (Ashley *et al.* 2005; Lee *et al.* 2008). However, despite the significant improvements in cerebral imaging it's not possible to distinguish pituitary macroadenoma from hyperplasia; nevertheless, we excluded the hypothesis of TSH-adenoma considering the clinical and biochemical signs of hypothyroidism. The diagnosis of secondary pituitary hyperplasia was then confirmed by the regression of the pituitary mass after the normalization of TSH values.

The normalization of TSH caused also a decrease of serum prolactin level and in few months normal menstrual cycle occurred.

CONCLUSION

We advised to evaluate any pituitary mass accompanied by high serum TSH values and low thyroid hormones considering the diagnosis of thyrotrophic pituitary hyperplasia. Adequate TRT may solve the problem even in the case of selective L-T4 malabsorption. In such a case a L-T4 absorption test is recommended to evaluate the pathology leading to the best treatment option.

Informed consent: Informed consent was obtained from the patient included in the study

Conflict of Interest: The authors declare that they have no conflict of interest.

REFERENCES

- 1 Agrawal A, Diwan SK (2011). Pituitary hyperplasia resulting from primary hypothyroidism. *Asian J Neurosurg* **6**: 99–100.
- 2 Ashley WW, Jr., Ojemann JG, Park TS, Wippold FJ, 2nd (2005). Primary hypothyroidism in a 12-year-old girl with a suprasellar pituitary mass: rapid regression after thyroid replacement therapy: case report. *J Neurosurg* **102**: 413–416.
- 3 Bell DS, Ovalle F (2001). Use of soy protein supplement and resultant need for increased dose of levothyroxine. *Endocr Pract* **7**: 193–194.
- 4 Benvenga S, Bartolone L, Pappalardo MA, Russo A, Lapa D, Giorgianni G, Saraceno G, Trimarchi F (2008). Altered intestinal absorption of L-thyroxine caused by coffee. *Thyroid* **18**: 293–301.
- 5 Biondi B, Wartofsky L (2012). Combination treatment with T4 and T3: toward personalized replacement therapy in hypothyroidism? *J Clin Endocrinol Metab* **97**: 2256–2271.
- 6 Campbell JA, Schmidt BA, Bantle JP (1994). Sucralfate and the absorption of L-thyroxine. *Ann Intern Med* **121**: 152.
- 7 Campbell NR, Hasinoff BB, Stalts H, Rao B, Wong NC (1992). Ferrous sulfate reduces thyroxine efficacy in patients with hypothyroidism. *Ann Intern Med* **117**: 1010–1013.
- 8 Cellini M, Santaguida MG, Gatto I, Virili C, Del Duca SC, Brusca N, Capriello S, Gargano L, et al. (2014). Systematic appraisal of lactose intolerance as cause of increased need for oral thyroxine. *J Clin Endocrinol Metab* **99**: E1454–1458.
- 9 Centanni M, Gargano L, Canettieri G, Viceconti N, Franchi A, Delle Fave G, Annibale B (2006). Thyroxine in goiter, *Helicobacter pylori* infection, and chronic gastritis. *N Engl J Med* **354**: 1787–1795.

- 10 Jonklaas J, Bianco AC, Bauer AJ, Burman KD, Cappola AR, Celi FS, Cooper DS, Kim BW, et al. (2014). Guidelines for the treatment of hypothyroidism: prepared by the american thyroid association task force on thyroid hormone replacement. *Thyroid* **24**: 1670–1751.
- 11 Lee CY, Hsu HH, Lai HY, Lee ST (2008). Rapid progression of hypothyroidism-related pituitary hyperplasia. *J Neurosurg Pediatr* **2**: 212–214.
- 12 Leger J, Olivieri A, Donaldson M, Torresani T, Krude H, Van Vliet G, Polak M, Butler G, et al. (2014). European Society for Paediatric Endocrinology consensus guidelines on screening, diagnosis, and management of congenital hypothyroidism. *Horm Res Paediatr* **81**: 80–103.
- 13 Lilja JJ, Laitinen K, Neuvonen PJ (2005). Effects of grapefruit juice on the absorption of levothyroxine. *Br J Clin Pharmacol* **60**: 337–341.
- 14 Liwanpo L, Hershman JM (2009). Conditions and drugs interfering with thyroxine absorption. *Best Pract Res Clin Endocrinol Metab* **23**: 781–792.
- 15 Madhava K, Hartley A (2005). Hypothyroidism in thyroid carcinoma follow-up: orlistat may inhibit the absorption of thyroxine. *Clin Oncol (R Coll Radiol)* **17**: 492.
- 16 Mclean M, Kirkwood I, Epstein M, Jones B, Hall C (1993). Cation-exchange resin and inhibition of intestinal absorption of thyroxine. *Lancet* **341**: 1286.
- 17 Mcmillan M, Rotenberg KS, Vora K, Sterman AB, Thevathasan L, Ryan MF, Mehra M, Sandulli W (2016). Comorbidities, Concomitant Medications, and Diet as Factors Affecting Levothyroxine Therapy: Results of the CONTROL Surveillance Project. *Drugs R D* **16**: 53–68.
- 18 Namburi RP, Karthik TS, Ponnala AR (2014). Autoimmune hypothyroidism presenting as pituitary hyperplasia. *Indian J Pediatr* **81**: 937–939.
- 19 Okosieme O, Gilbert J, Abraham P, Boelaert K, Dayan C, Gurnell M, Leese G, McCabe C, et al. (2016). Management of primary hypothyroidism: statement by the British Thyroid Association Executive Committee. *Clin Endocrinol (Oxf)* **84**: 799–808.
- 20 Rajput R, Sehgal A, Gahlan D (2012). Reversible thyrotroph hyperplasia with hyperprolactinemia: A rare presenting manifestation of primary hypothyroidism. *Indian J Endocrinol Metab* **16**: 1037–1039.
- 21 Sachmechi I, Reich DM, Aninyei M, Wibowo F, Gupta G, Kim PJ (2007). Effect of proton pump inhibitors on serum thyroid-stimulating hormone level in euthyroid patients treated with levothyroxine for hypothyroidism. *Endocr Pract* **13**: 345–349.
- 22 Seppel T, Rose F, Schlaghecke R (1996). Chronic intestinal giardiasis with isolated levothyroxine malabsorption as reason for severe hypothyroidism--implications for localization of thyroid hormone absorption in the gut. *Exp Clin Endocrinol Diabetes* **104**: 180–182.
- 23 Singh N, Singh PN, Hershman JM (2000). Effect of calcium carbonate on the absorption of levothyroxine. *Jama* **283**: 2822–2825.
- 24 Siraj ES, Gupta MK, Reddy SS (2003). Raloxifene causing malabsorption of levothyroxine. *Arch Intern Med* **163**: 1367–1370.
- 25 Vaidya B, Pearce SH (2008). Management of hypothyroidism in adults. *Bmj* **337**: a801.
- 26 Vinagre AL, Souza MV (2011). Levothyroxine absorption and difficult management of hypothyroid patients in the intensive care unit: two case reports and a literature review. *Rev Bras Ter Intensiva* **23**: 242–248.
- 27 Virili C, Trimboli P, Romanelli F, Centanni M (2016). Liquid and softgel levothyroxine use in clinical practice: state of the art. *Endocrine* **54**(1): 3–14.
- 28 Vita R, Saraceno G, Trimarchi F, Benavenga S (2013). A novel formulation of L-thyroxine (L-T4) reduces the problem of L-T4 malabsorption by coffee observed with traditional tablet formulations. *Endocrine* **43**: 154–160.
- 29 Wiersinga WM (2001). Thyroid hormone replacement therapy. *Horm Res* **56** Suppl 1: 74–81.
- 30 Zubarik R, Ganguly E, Nathan M, Vecchio J (2015). Celiac disease detection in hypothyroid patients requiring elevated thyroid supplementation: A prospective cohort study. *Eur J Intern Med* **26**: 825–829.