



THE AGA KHAN UNIVERSITY

eCommons@AKU

Department of Pathology and Laboratory Medicine

Medical College, Pakistan

January 2015

Cryptococcus neoformans and streptococcus pneumoniae co-infection in post-traumatic meningitis in a patient with unknown HIV status

Faryal Saleem
Aga Khan University

Naima Fasih
Aga Khan University

Afia Zafar
Aga Khan University, afia.zafar@aku.edu

Follow this and additional works at: http://ecommons.aku.edu/pakistan_fhs_mc_pathol_microbiol

 Part of the [Pathology Commons](#)

Recommended Citation

Saleem, F., Fasih, N., Zafar, A. (2015). Cryptococcus neoformans and streptococcus pneumoniae co-infection in post-traumatic meningitis in a patient with unknown HIV status. *Journal of Pakistan Medical Association*, 65(10), 1122-1124.

Available at: http://ecommons.aku.edu/pakistan_fhs_mc_pathol_microbiol/598

***Cryptococcus neoformans* and *Streptococcus pneumoniae* co-infection in post-traumatic meningitis in a patient with unknown HIV status**

Faryal Saleem, Naima Fasih, Afia Zafar

Abstract

Meningitis is a serious disease associated with considerable morbidity and mortality. Mixed meningeal infections due to bacteria and fungi are exceptionally rare. Here we report a case of meningeal co-infection with *Cryptococcus neoformans* and *Streptococcus pneumoniae* in a patient with unknown human immunodeficiency virus status. Because of the rarity of such cases, stringent screening of every cerebrospinal fluid specimen to exclude the presence of multiple pathogens is imperative. Assessment of patients for immunodeficiencies in case of isolation of an opportunistic organism like *Cryptococcus* is also needed.

Keywords: Cryptococcosis, Meningeal co-infections, Cryptococcal meningitis, Post-traumatic meningitis.

Introduction

Meningitis is a serious disease associated with considerable morbidity and mortality. Mixed meningeal

infections due to bacteria and fungi are exceptionally rare and not commonly seen in infectious disease practice. However, immunosuppression, intra-ventricular shunt, surgical intervention, head or spinal injury may lead to central nervous system (CNS) infections with more than one organisms.^{1,2}

Here, we are reporting the case of a patient with unknown human immunodeficiency virus (HIV) status, who developed meningitis after trauma, and CSF yielded growth of two pathogens; *Streptococcus pneumoniae* and *Cryptococcus neoformans*.

Case Report

A 30-year-old Afghan male resident of Quetta, Pakistan, with no known comorbidities suffered a road traffic accident which caused depressed, compound fracture of the skull. On radiological examination X-ray skull also revealed pneumocephalus. Nine days later, the patient visited the general physician with complaints of fever,

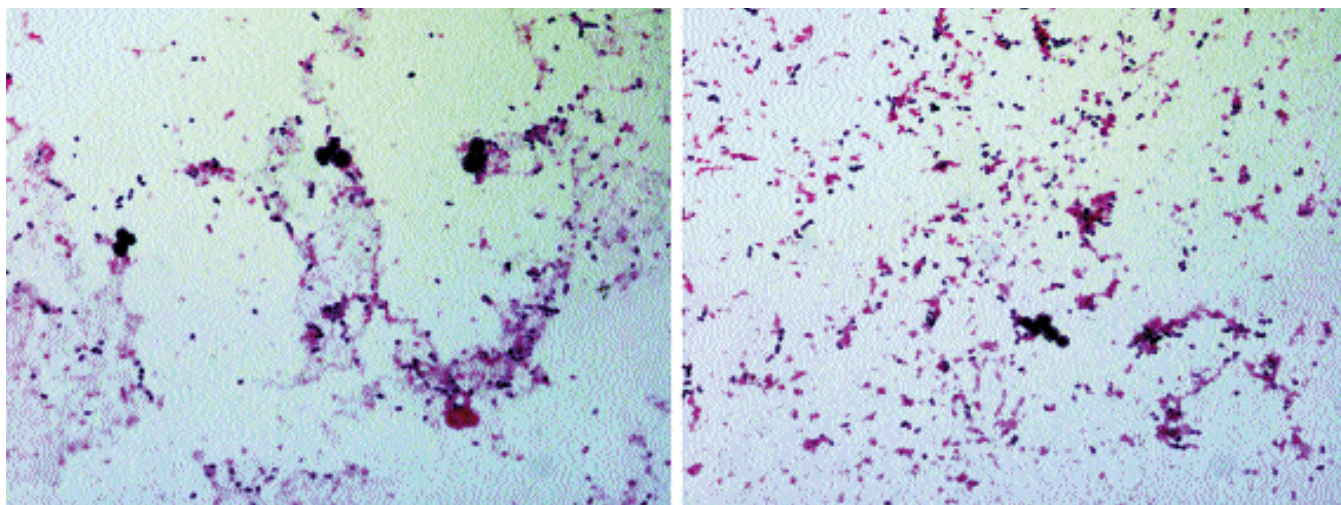

Figure: Photomicrograph of gram stain showing presence of numerous gram-positive diplococci and rare to few yeast cells in the cerebrospinal fluid (CSF) in the absence of inflammatory cells.

.....
Department of Pathology and Microbiology, Aga Khan University Hospital,
Karachi, Pakistan.

Correspondence: Faryal Saleem. Email: faryal.sk@gmail.com

headache, neck stiffness and clear, watery discharge from the nose. A lumbar puncture was performed and CSF was submitted to the laboratory for necessary examinations. Gram stain of the CSF revealed no

inflammatory cells with numerous gram-positive diplococci and rare to few round yeast cells. India ink staining was positive for encapsulated yeast cells. Due to financial constraints cryptococcal antigen test could not be performed. Culture revealed growth of β -haemolytic colonies identified as *S. pneumoniae* based on colony morphology, gram stain and sensitivity to optochin. *S. pneumoniae* was found susceptible to chloramphenicol, erythromycin, tetracycline, ofloxacin, vancomycin and resistant to penicillin with minimum inhibitory concentrations (MIC) of 0.25 $\mu\text{g/ml}$. Along with *S. pneumoniae*, few creamy white colonies were grown on sheep blood and chocolate agar. These colonies were isolated and inoculated on Sabouraud's Dextrose (SDA) agar and Corn Meal Tween (CMT) agar. At 48 hours, it was identified as *Cryptococcus neoformans* based on urea positivity, rounded budding yeast cells on CMT agar. Commercially available biochemical system API 20 AUX further verified the identification of *C. neoformans* (API #2107133-98%). This isolate was found to be susceptible to amphotericin (MIC <0.12 $\mu\text{g/ml}$), fluconazole (MIC 0.25 $\mu\text{g/ml}$) and voriconazole (<0.015 $\mu\text{g/ml}$).^{3,4}

The primary physician was contacted. It was found that empirical treatment with ceftriaxone and metronidazole had already been initiated. Addition of amphotericin B to the treatment regimen was advised along with discontinuation of metronidazole. However, due to financial constraints, the patient could not take antifungal therapy and due to the same reason his immune status could not be evaluated. He had responded to the initial therapy and had left for his home country. Further progress of the patient could not be assessed as he was lost to follow-up.

Discussion

Isolation of a fungus along with other pathogens in the CSF is a rare finding and only a few cases have been reported so far. Literature search showed meningeal co-infections with *C. neoformans* include toxoplasma, *Mycobacterium tuberculosis*, *Taenia solium* and *Plasmodium falciparum*.⁵⁻⁸ However, we found only two case reports of meningitis with co-infection of *C. neoformans* and *S. pneumoniae*. The first case with such findings was reported in 1997 in a patient with acquired immune deficiency syndrome (AIDS).⁹ The second case was reported in 2005, yet again in a HIV-infected patient. This patient was admitted in the intensive care unit (ICU) for bacterial meningitis due to *S. pneumoniae*, but a co-infection with *C. neoformans* was diagnosed later.¹⁰ One common factor in all these cases was immunosuppression, with majority of subjects having AIDS.¹¹

We hypothesised that our patient might have had some underlying immunodeficiency which led to cryptococcal meningitis. This was probably an incidental finding when he presented with post-traumatic acute bacterial meningitis due to *S. pneumoniae*. Unfortunately, this patient's immune status was never assessed. This case points towards an important clue that in population where financial issues pose hindrance in risk assessment of immunodeficiencies, finding of opportunistic infections can guide physicians to evaluate patients on these lines.

Additional evidence that raised suspicion of immunodeficiency in our case was the absence of inflammatory cells on gram stain. Similar finding was also reported in a case report.⁹ It is known that in advanced HIV infections, along with impaired cell mediated immunity, humoral immune response is also compromised.¹²

Conclusion

Careful screening of all CSF samples, especially in the absence of adequate clinical information provided to the laboratory, is essential. Presence of a bacterial aetiology does not exclude the possibility of the presence of another pathogenic organism. It is important to exclude the presence of multiple pathogens, especially in resource-limited settings. The assessment of patients must be done for immunodeficiencies in case of isolation of an opportunistic organism like *Cryptococcus*.

References

1. Lai WA, Chen SF, Tsai NW, Chang CC, Chang WN, Lu CH, et al. Mixed Infection in adult post-neurosurgical Bacterial Meningitis: A Hospital-based Study. *Biomed J* 2013; 36: 295-303.
2. Wan-Chen T, Shu-Fang C, Wen-Neng C, Cheng-Hsien L, Yao-Chung C, Nai-Wen T, et al. Clinical characteristics, pathogens implicated and therapeutic outcomes of mixed infection in adult bacterial meningitis. *Kaohsiung J Med Sci* 2012; 28: 531-7.
3. Espinel-Ingroff A, Aller AI, Canton E, Castanon-Olivares LR, Chowdhary A, Cordoba S, et al. *Cryptococcus neoformans*-*Cryptococcus gattii* species complex: an international study of wild-type susceptibility endpoint distributions and epidemiological cutoff values for fluconazole, itraconazole, posaconazole, and voriconazole. *Antimicrob Agents Chemother* 2012; 56: 5898-906.
4. Espinel-Ingroff A, Chowdhary A, Cuenca-Estrella M, Fothergill A, Fuller J, Hagen F, et al. *Cryptococcus neoformans*-*Cryptococcus gattii* species complex: an international study of wild-type susceptibility endpoint distributions and epidemiological cutoff values for amphotericin B and flucytosine. *Antimicrob Agents Chemother* 2012; 56: 3107-13.
5. Lucht F, Jaubert J, Huppert J, Tran Mahn Sung R, Lepetit JC, Rousset H. Cryptococcal meningitis and cerebral toxoplasmosis in a patient with acquired immunodeficiency syndrome. *J Neurol Neurosurg Psychiatr* 1987; 50: 116.
6. Catania S, Nobili C, Trinchieri M, Mascellino MT, Cirelli A. Cryptococcal meningitis and toxoplasma encephalitis in an AIDS

- patient. *Acta Neurolog* 1990; 12: 82-4
7. Gomez-Aranda F, Lopez-Dominguez JM, Munoz Malaga A, Blanco Ollero A. Meningitis simultaneously due to *Cryptococcus neoformans* and *Mycobacterium tuberculosis*. *Clin Infect Dis* 1993; 16: 588-9.
 8. Ahmad I, Sharma OP. Sarcoidosis, cysticercosis and *cryptococcus*: an unusual association. *Sarcoidoses* 1989; 6: 57-9.
 9. John MA, Coovadia Y. Meningitis due to a combined infection with *Cryptococcus neoformans* and *Streptococcus pneumoniae* in an AIDS patient. *J Infect* 1998; 36: 231-2.
 10. Nadaud J, Villeveille T, Boulland P, Allanic L, Plancade D, Steiner T, et al. Bacterial meningitis in HIV patient: think about co-infections. *Ann Fr Anesth Reanim* 2007; 26: 85-7.
 11. Silber E, Sonnenberg P, Koornhof HJ, Morris L, Saffer D. Dual infective pathology in patients with cryptococcal meningitis. *Neurology* 1998; 51: 1213-5.
 12. Brugnani D, Soaresina A, Airo P, Ugazio AG, Notarangelo LD, Cattaneo R, et al. Effect of HIV vertical transmission on the ontogeny of T cell antigen involved in the regulation of the humoral immune response. *Clin Exp Immunol* 1995; 102: 238-42.
-