

Original Article

Visual outcomes of bilateral congenital and developmental cataracts in young children in south India and causes of poor outcome

Rohit C Khanna, Allen Foster¹, Sannapaneni Krishnaiah, Manohar K Mehta, Parikshit M Gogate^{2,3}

Context: Bilateral pediatric cataracts are important cause of visual impairment in children. **Aim:** To study the outcome of bilateral pediatric cataract surgery in young children. **Setting and Design:** Retrospective case series in a tertiary center. **Materials and Methods:** Records of pediatric cataracts operated between January 2001 and December 2003, with a minimum follow-up of 3 months, were reviewed retrospectively. **Statistical Methods:** Independent sample *t*-test, Fisher's exact test, and logistic regression using SPSS (Statistical Package for Social Science, Chicago, USA) version 12. **Results:** 215/257 (83.7%) patients had a minimum follow-up of 3 months. The mean age of presentation to the hospital was 53 months (range: 0-168 months). Congenital cataract was present in 107 patients (58.2%) and developmental cataract in 77 patients (41.8%). The mean age at surgery was 55.2 months (range: 1-168 months). Out of 430 eyes, 269 (62.6%) had an intraocular lens implanted. The mean duration of follow-up was 13.1 months (range: 3-38 months). Pre-operatively, 102 patients (47.3%) had visual acuity <6/60, in the better eye, compared to 37 patients (17.2%) post-operatively ($P < 0.001$). Eighty-five patients (39.5%) had visual acuity >6/18. The most common early post-operative complication was fibrinous uveitis in 57 eyes (13.3%) and the most common delayed post-operative complication was posterior capsular opacification in 118 eyes (27.4%). The most important prognostic factor for poor outcome was congenital cataract (odds ratio [OR]: 26.3; 95% confidence interval [CI], 4.4-158.5) and total cataract (OR: 4.8; 95% CI, 1.3-17). **Conclusion:** Nearly half of the eyes had visual acuity >6/18. The outcome was poorer in congenital cataracts, especially those operated after >1 year of age.

Access this article online

Website:
www.ijo.in

DOI:
10.4103/0301-4738.107194

Quick Response Code:



Key words: Childhood blindness, complications, outcome, pediatric cataract, risk factors

Childhood cataract blindness is one of the major avoidable causes of blindness in both developed and developing countries and it is a priority for VISION 2020: The right to sight initiative.^[1] The epidemiology of childhood cataract is complicated by the fact that it is not a single disease entity, as it represents a group of etiologies defined by age. Of the 1.4 million blind children, globally, the number due to lens-related conditions is estimated to 190,000 (14%), with proportion varying in different countries.^[2-4] Over the past decade, various studies have looked at the outcome of bilateral pediatric cataract,^[5-15] but only a few have looked at the outcome of both congenital and developmental cataracts and most of them were small specific series.^[6,7,9,12] This study looks at the outcome of bilateral pediatric cataract from a tertiary eye care center in Andhra Pradesh with the objective to document visual outcome and complications of cataract surgery and to analyze the risk factors for poor outcome.

Materials and Methods

Medical records of 257 bilateral pediatric cataracts operated at the Pediatric Ophthalmology Service in the institute over

a 3-year period, from 1st January 2001 to 31st December 2003, were reviewed retrospectively. Approval of the Ethics Committee of the Institute was obtained for the data collection. Two hundred and fifteen children (83.7%) with age range from birth to 16 years and having a minimum follow-up of 3 months, after the first eye surgery, were included in the study. Patients with unilateral cataract, traumatic cataract, and having follow-up of less than 3 months were excluded. Medical records were reviewed for demographic, pre-operative, intra-operative, and post-operative information and recorded on the forms using a coding system designed for the study.

Demographic information and history included age at diagnosis, presence or absence of consanguinity, and family history of cataract. Consanguinity was defined as marriage between first, second, or third cousins. Cataract was classified as congenital, if the age of diagnosis was within 1 year of birth and developmental if the age of diagnosis was later.

The method of recording visual acuity varied, depending on the age and cooperation of the child. If optotype methods such as Allen pictures, Teller acuity, or Snellen's chart were unsuccessful, fixation pattern was determined. Other features recorded were intraocular pressure (IOP), presence or absence of nystagmus, squint, morphology of cataract, and other anomalies. Presence or absence of other pathologies responsible for loss of vision was also recorded, either by fundus examination or by a B-scan.

Pre-operative information included the type of surgery, presence or absence of primary posterior capsulotomy (PPC), anterior vitrectomy (AV), intraocular lens (IOL) type and size, method of IOL placement, surgeon profile, and complications.

Allen Foster Community Eye Health Research Centre, International Centre for Advancement of Rural Eyecare, L.V. Prasad Eye Institute, Hyderabad, India, ¹International Centre for Eye Health, London School of Hygiene and Tropical Medicine, London, U.K., ²Dr. Gogate's Eye Clinic, Pune, ³Lions NAB Eye Hospital, Miraj, Sangli, India

Correspondence to: Dr. Rohit C. Khanna, L.V. Prasad Eye Institute, Kallam Anji Reddy Campus, Banjara Hills, Hyderabad, India. E-mail: rohit@lvpei.org

Manuscript received: 14.10.11; **Revision accepted:** 23.09.12

IOL power calculation was done on the basis of keratometry and axial length using the SRK II formula.

Post-operatively, patients routinely received topical steroids, antibiotics, and cycloplegics. Patients were usually seen on day 1, at the first week and after 5-6 weeks. Post-operative complications, method of optical correction, and presence of amblyopia were documented.

Complications were defined as early, if they occurred within 3 months of surgery and delayed if they occurred later. Posterior capsule (PC) rent was deemed to have occurred if it happened prior to the planned commencement of PPC. If the pupillary area showed dull reflex on distant direct ophthalmoscopy and/or on the slit lamp, or examination under anesthesia showed an obvious opacity in central 2 mm of visual area, it was diagnosed as central posterior capsular opacification (PCO). In eyes that developed significant PCO, YAG (yttrium-aluminum-garnet) laser capsulotomy was performed, but in eyes with thick fibrotic capsules or uncooperative children, surgical membranectomy and AV were performed. Glaucoma was confirmed if IOP was more than 20 mm of Hg recorded on three different occasions.

Final outcome was assessed in terms of visual acuity in the better eye at the last post-operative follow-up. For statistical analysis, SPSS version 12 was used. In univariate analysis, for a continuous variable, independent sample *t*-test was used and for analysis of two categorical variables, the Fisher's exact test or a Chi-square test was used. For multivariate analysis and for odds ratio, logistic regression was used.

Results

Out of 215, 131 (60.9%) patients were boys. The mean age of presentation was 53 months (median, 48 months; range, 0-168 months) and 81 children (37.7%) were within 1 year of age. The mean duration of follow-up was 13.1 months (median, 11 months; range, 3-38 months).

The age of diagnosis could be established in 184 (85.6%) patients; out of which, 58 (31.5%) patients had since birth. The mean age of diagnosis was two and half years (median, 3.5 months; range, 0-167 months). One hundred and seven patients (58.2%) were classified to have congenital cataract and 77 (41.8%) have developmental cataract. History of consanguinity among parents was present in 81 (37.7%) patients. Consanguinity among parents was more common in patients with congenital cataract when compared to developmental cataract (50.5% vs. 30.6%, *P* = 0.01).

Pre-operative visual acuity was most commonly recorded by the fixation pattern (59.5%) and Snellen's chart (35.3%) [Table 1]. One hundred and two patients (47.4%) had visual acuity less than 6/60 in the better eye (defined as poor fixation or visual acuity less than 6/60) [Fig. 1]. The visual acuity of children having congenital cataract was more likely to be less than 6/60 than those with developmental cataract (69.1% vs. 36.4%, *P* < 0.001). The mean IOP was 14 mm of Hg (SD = 4.7) in the right eye and 13.8 mm of Hg (SD = 4.2) in the left eye. Three patients had IOP more than 20 mm of Hg. In two of them, it was due to the use of topical steroids and one had associated glaucoma due to congenital rubella syndrome. Nystagmus was present in 77 (35.8%) patients. It was more common in children with congenital cataract than with developmental cataract (74.7%

Table 1: Pre-operative and post-operative method of recording visual acuity

| Method of examination of visual acuity | Pre-op (%) | Post-op (%) |
|--|------------|-------------|
| Snellen | 76 (35.3) | 96 (44.7) |
| Teller acuity | 1 (0.5) | 43 (20) |
| Allen pictures | 2 (0.9) | 9 (4.2) |
| Fixation pattern | 128 (59.5) | 63 (29.3) |
| Others | 8 (3.8) | 4 (1.8) |
| Total | 215 (100) | 215 (100) |

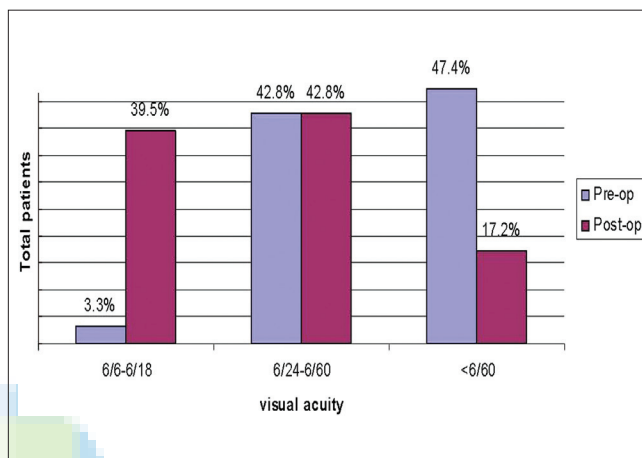

Figure 1: Comparison of pre-operative and post-operative visual acuity

vs. 2.6%, *P* < 0.001). Squint was present in 31 (14.4%) patients. It was alternating in 19 patients (10 exotropia and 9 esotropia) and unilateral in 12 eyes (11 exotropia and 1 esotropia). Associated anomalies were present in 17 (7.9%) patients: Microphthalmos (nine patients) followed by microcornea (five patients), microphthalmos with coloboma (two patients) and associated congenital glaucoma (one patient). Lens morphology was symmetrical in 140 (65.1%) patients. In patients with symmetrical morphology, the most common was total cataract (57 patients) followed by zonular cataract (28 patients), nuclear cataract (18 patients), posterior sub-capsular cataract (14 patients), posterior lenticonus (six patients), anterior polar (three patients), and membranous (two patients). Further, 12 patients had mixed type of morphology. Children in the congenital group were more likely to have total cataract than children in the developmental group (65.4% vs. 15.8%, *P* < 0.001).

The mean age of surgery was 55.2 months (median, 48 months; range, 1-168 months). The surgical procedure was the same in both eyes in 205 (95.3%) patients [Table 2]. The most common surgical procedure was extra-capsular cataract extraction (ECCE) with PPC with AV (70 patients), followed by ECCE with posterior chamber IOL implantation (55 patients), phacoemulsification with posterior chamber IOL implantation (47 patients), ECCE with PPC with AV with posterior chamber IOL implantation (23 patients), and lensectomy (eight patients). One patient underwent phacoemulsification with PPC with AV with posterior chamber IOL implantation and one underwent phacoemulsification with trabeculectomy posterior chamber IOL implantation. In

10 patients, the surgical procedures performed were different in both eyes.

One hundred and thirty-four (62.3%) patients had bilateral IOL implantation. The most common type of IOL implanted was polymethacrylate in 218 eyes (81%) with an overall size of 12 mm (79.2%) and in-the-bag implantation (90.7%). The majority of patients (70.2%) were operated by a consultant. IOL implantation was mainly done for children aged more than 24 months. Only three children had IOL implanted at the age of 1 year.

Post-operatively, visual acuity was most commonly recorded by the Snellen's chart (44.7%) and fixation pattern (29.3%) [Table 1]. 17.2% patients had visual acuity less than 6/60 in the better eye, compared to 46.3% pre-operatively [Fig. 1]. Patients with congenital cataract were more likely to have visual acuity less than 3/60 than patients with developmental cataract (7.6% vs. 0.5%, $P < 0.001$), especially the ones operated after 1 year of age. The mean IOP was 11.8 mm of Hg (SD = 2.3) in the right eye and 12.1 mm of Hg in the left eye (SD = 2.7). None of the patients had IOP more than 20 mm of Hg. Most common method of optical correction was spectacles (90.7%). Contact lenses were used infrequently due to difficulty with compliance and cost. Amblyopia was present in 133 (262 eyes) patients and was the most common cause for visual impairment or blindness. One hundred and twenty-nine children had bilateral amblyopia and four had unilateral amblyopia. In the bilateral group, 108 were equally amblyopic in the 2 eyes. Amblyopia was significantly more common in cases of congenital cataract than developmental cataract (93% vs. 14.9%, $P < 0.001$).

Table 3 shows the list of complications. The most common intra-operative complication was posterior capsular rent seen in 33 eyes (7.6%). The most common early post-operative complication was fibrinous uveitis in 57 eyes (13.3%) and the most common delayed post-operative complication seen was PCO seen in 118 eyes (27.4%).

Endophthalmitis occurred in two eyes on the 2nd and 11th post-operative days. Immediate surgical intervention in the form of pars plana vitrectomy with intraocular antibiotics was performed in both cases. One recovered visual acuity of 6/18 and the other had central steady and maintained fixation (CSMF). No organism was detected in both cases.

Of 199 eyes that underwent PPC, PCO occurred in 14 eyes (7%), whereas in 215 eyes without PPC, PCO was seen in 104 eyes (48.4%; $P < 0.001$). Sixty-nine eyes were treated with YAG laser capsulotomy, six eyes underwent membranectomy and in two eyes, PC polishing was done.

Risk factors for poor outcomes were analyzed. Subjects having follow-up of 6 months or more were included in analysis. Poor outcome was defined as less than 6/60 acuity or poor fixation. Patients having glaucoma pre-operatively were excluded from analysis. Out of 430, 284 (66%) eyes were included for analysis. Two hundred and nineteen (50.9%) eyes had good outcome and 65 eyes (15.1%) had poor outcome. The variables that were analyzed are shown in Table 4. Factors that were significant in univariate analysis were modeled for multivariate analysis. Table 4 shows the crude and the adjusted odds ratio along with the significance level for the variables analyzed. In univariate analysis, presence of nystagmus,

Table 2: Surgical procedures in 205 patients

| Surgical procedure | Number of patients (%) |
|--|------------------------|
| Phacoemulsification+PCIOL | 47 (21.9) |
| ECCE+PCIOL | 55 (25.6) |
| ECCE+PPC+AV+IOL | 23 (10.7) |
| ECCE+PPC+AV | 70 (32.6) |
| Lensectomy | 8 (3.7) |
| Phacoemulsification+PPC+AV+IOL | 1 (0.5) |
| Phacoemulsification+Trabeculectomy+PCIOL | 1 (0.5) |
| Total | 205 (95.3) |

PCIOL: Posterior chamber intraocular lens implantation, ECCE: Extra-capsular cataract extraction, PPC: Primary posterior capsulotomy, AV: Anterior vitrectomy

Table 3: Intra- and Post-operative complications in 430 eyes undergoing cataract surgery

| | No. of eyes (%) N = 430 |
|---|-------------------------|
| Intra-operative complications | |
| PC tear without vitreous loss | 26 (6) |
| PC tear with vitreous loss | 7 (1.6) |
| Retained lens matter | 3 (0.7) |
| Zonular dialysis | 1 (0.2) |
| Descemet's detachment | 1 (0.2) |
| Hyphema | 1 (0.2) |
| Early Post-operative complications | |
| Fibrin reaction (seen only with IOL implantation) | 57 (13.3) |
| Transient corneal edema | 5 (1.2) |
| Iris prolapsed | 2 (0.5) |
| Wound leak | 1 (0.2) |
| Superficial punctuate keratitis | 1 (0.2) |
| Epithelial defect | 2 (0.5) |
| Pupillary capture of IOL | 1 (0.2) |
| Corneal ulcer | 1 (0.2) |
| Endophthalmitis | 2 (0.5) |
| Late Post-operative complications | |
| Posterior capsular opacification | 118 (27.4) |
| Pupillary capture | 1 (0.2) |
| Decentered IOL | 1 (0.2) |
| Chronic uveitis | 5 (1.2) |
| Capsule contracture | 3 (0.7) |
| Persistent corneal edema | 2 (0.5) |
| Contact lens induced ulcer | 3 (0.7) |
| Pupillary block glaucoma | 1 (0.2) |
| Retinal detachment | 1 (0.2) |

PC: Posterior capsule, IOL: Intraocular lens

squint, total cataract, aphakia, and congenital cataract were significantly associated with poor outcome. In the multivariate analysis, congenital cataract and total cataract remained significant risk factors for poor outcome.

Congenital cataract patients, who were operated after first birthday, had significantly more poor outcome than those operated within 1st year of life (44.8% vs. 28.8%, $P = 0.02$) but, for

Table 4: Univariate and multivariate analyses of poor outcome in 284 eyes having surgery for pediatric cataract

| Variables | Good outcome | Poor outcome | Crude OR (95% CI) | P value | Adjusted OR (95% CI) | P value |
|--------------------------------------|--------------|--------------|-------------------|---------|----------------------|---------|
| Gender | | | | | | |
| Male (178) | 139 | 39 | 0.86 (0.5-1.52) | 0.6 | – | – |
| Female (106) | 80 | 26 | | | | |
| Consanguinity | | | | | | |
| Yes (122) | 88 | 34 | 1.39 (0.78-2.48) | 0.27 | – | – |
| No (162) | 127 | 35 | | | | |
| Classification | | | | | | |
| Congenital (181) | 125 | 56 | 5.27 (2.27-12.2) | <0.001 | 26.3 (4.37-158.46) | <0.001 |
| Developmental (103) | 94 | 9 | | | | |
| Nystagmus | | | | | | |
| Present (129) | 86 | 43 | 3.30 (1.76-6.2) | <0.001 | 0.5 (0.14-1.72) | 0.27 |
| Absent (155) | 133 | 22 | | | | |
| Morphology | | | | | | |
| Total (134) | 89 | 45 | 4.02 (1.88-8.63) | <0.001 | 4.77 (1.34-16.96) | 0.02 |
| Partial (150) | 130 | 20 | | | | |
| Post-op squint | | | | | | |
| Present (41) | 26 | 15 | 2.25 (1.09-4.66) | 0.03 | 2.02 (0.55-7.48) | 0.3 |
| Absent (243) | 193 | 50 | | | | |
| Surgeon | | | | | | |
| Consultant (231) | 175 | 56 | 1.56 (0.72-3.41) | 0.26 | – | – |
| Others (53) | 44 | 9 | | | | |
| IOL | | | | | | |
| No (129) | 91 | 38 | 1.98 (1.13-3.47) | 0.02 | 0.44 (0.2-1.11) | 0.08 |
| Yes (155) | 128 | 27 | | | | |
| Intra-operative complications | | | | | | |
| Yes (26) | 20 | 6 | 1.01 (0.39-2.64) | 0.98 | – | – |
| No (258) | 199 | 59 | | | | |
| Post-operative complications | | | | | | |
| Yes (111) | 90 | 21 | 0.68 (0.38-1.23) | 0.2 | – | – |
| No (173) | 129 | 44 | | | | |

CI: Confidence interval, OR: Odds ratio, IOL: Intraocular lens

patients operated within 3 months of birth and those between 3 and 12 months, there was no significant difference in good outcome (73.5% vs. 65.4% $P = 0.4$).

Surgical intervention on congenital and total cataracts before their first birthday had a better outcome compared to those operated after 1 year (72.2% vs. 38.9%, $P = 0.008$).

Discussion

Management of childhood cataract remains a challenge and is complicated by the fact that it requires special surgical skills, tends to have more inflammation, and over a period of time has a risk of amblyopia along with change in refractive state of the eye. But in our series, all the children had a significant improvement over their pre-operative visual acuity, included those who were operated late.

In this study, the visual outcome of 39.5% having post-operative visual acuity $\geq 6/18$ is comparable to a study from central India that reported 16.4% having post-operative vision $\geq 6/18$,^[16] whereas a study from Pune had 35.5% eyes having post-operative vision $\geq 6/18$,^[17] and a series from Nepal that

had 36.6% eyes having post-operative vision $\geq 6/18$,^[18] but these series included some traumatic cataracts too. We defined CSMF as equivalent to 6/60 or better.^[19,20] Post-operatively, there was significant improvement in visual acuity [Fig. 1]. Overall, 17.2% patients had visual acuity less than 6/60 of which 8.9% had visual acuity less than 3/60 in the better eye. This outcome is comparable to results from Nepal^[18] and India,^[17,16] but poorer than reports from the developed world.^[7,10,12,14,15] This could be due to the duration of follow-up being only 11 months or the large proportion of congenital cataracts in our group. It has been shown that in congenital cataracts, operated earlier in life (within 1 year), the visual development continues till the age of 10-12 years.^[10] Hence, with a long-term follow-up, these children will, expectedly, have further improvement in their visual acuity. Overall, 39.5% patients achieved visual acuity 6/18 or better in the better eye.

The risk of poor outcome in congenital cataract was nearly 20 times more than for developmental cataract, especially if operated after the age of 1 year. The visual system got the opportunity to develop and mature in the latter before its progress was halted by the development of cataract while the

visual system could not develop at all in a dense congenital cataract. Hence, early surgery is important in congenital cataract. Various authors have addressed the issue of timing in case of surgery for bilateral congenital cataract, but controversy persists as early surgery increases the risk of developing subsequent glaucoma and late surgery is associated with deprivation of visual development. In contrast to other authors,^[5,8,10,14] we were unable to document any difference in outcome for patients operated within 3 months and those operated between 3 and 12 months. It could be due to the shorter follow-up of patients. But even those who were operated late, nonetheless, improved over their pre-operative visual acuity.

As in other studies,^[8,14,15,21] we found that the prognosis was poorer in cases of total cataract with the risk of poor outcome being 4-5 times higher.

The most common early post-operative complication encountered was presence of fibrin reaction (13.3%). It was seen only in eyes that had IOL implantation (20.8%) and occurred within 1-2 weeks of surgery. Similar findings are reported by other authors.^[6,9,15] Complications related to IOL implantation were few, possibly due to the use of biocompatible IOLs and in-the-bag implantation in most cases.

Numerous authors have reported PCO rates ranging from 50%^[9,22] to nearly 100%,^[6,23] if the posterior capsule is left intact. In our series, 48.4% eyes that did not have PPC developed PCO. Only 7% of eyes that had PPC developed opacification of visual axis. Hence, we agree with other authors^[24,25] that PPC with AV should be mandatorily done in all children till 6-7 years of age.

Retinal detachment is reported nowadays to be rare with the advances in microsurgical technique and proper management of vitreous loss. We had one case of retinal detachment in a patient who had got YAG laser capsulotomy done.

Though glaucoma is one of the frequent serious complications,^[26-28] there were no cases of new glaucoma in our series; however, follow-up was short. A long-term follow-up of these cases will help to establish the incidence of glaucoma.

Amblyopia was the most common cause of visual deprivation, and it was symmetrical in most of the cases. Follow-up at 6 months was available for only 66% of our patients and among those lost to follow-up, 24.3% had poor outcome when seen at 3 months; therefore, there is a need to determine the reasons for failure to attend follow-up and improve future attendance.

Conclusion

Most cases of poor outcome occurred in the congenital cataract group, especially those operated later in life and are attributed to early visual deprivation and attending amblyopia. Early detection and surgery, optical rehabilitation, and close follow-up are essential for good outcome. This is especially crucial in those aged less than 1 year.

Acknowledgments

Dr. Usha Raman for language editing; Sabera Banu for library assistance; and all the children whose records were reviewed in this study.

References

- Thylefors B. A global initiative for the elimination of avoidable blindness. *Community Eye Health* 1998;11:1-3.
- WHO. Preventing blindness in children: report of WHO/IAPB scientific meeting. Programme for prevention of blindness and deafness and International Agency for prevention of blindness. Geneva: WHO; 2000.
- Elder MJ, De Cock R. Childhood blindness in the West Bank and Gaza Strip: Prevalence, aetiology and hereditary factors. *Eye (Lond)* 1993;7:580-3.
- Rogers NK, Gilbert CE, Foster A, Zakhidov BO, McCollum CJ. Childhood blindness in Uzbekistan. *Eye (Lond)* 1999;13:65-70.
- Bradford GM, Keech RV, Scott WE. Factors affecting visual outcome after surgery for bilateral congenital cataracts. *Am J Ophthalmol* 1994;117:58-64.
- Cassidy L, Rahi J, Nischal K, Russell-Eggitt I, Taylor D. Outcome of lens aspiration and intraocular lens implantation in children aged 5 years and under. *Br J Ophthalmol* 2001;85:540-2.
- Eckstein M, Vijayalakshmi P, Gilbert C, Foster A. Randomised clinical trial of lensectomy versus lens aspiration and primary capsulotomy for children with bilateral cataract in south India. *Br J Ophthalmol* 1999;83:524-9.
- Gelbart SS, Hoyt CS, Jastrebski G, Marg E. Long-term visual results in bilateral congenital cataracts. *Am J Ophthalmol* 1982;93:615-21.
- Gimbel HV, Basti S, Ferensowicz M, DeBroff BM. Results of bilateral cataract extraction with posterior chamber intraocular lens implantation in children. *Ophthalmology* 1997;104:1737-43.
- Magnusson G, Abrahamsson M, Sjöstrand J. Changes in visual acuity from 4 to 12 years of age in children operated for bilateral congenital cataracts. *Br J Ophthalmol* 2002;86:1385-9.
- O'Keefe M, Mulvihill A, Yeoh PL. Visual outcome and complications of bilateral intraocular lens implantation in children. *J Cataract Refract Surg* 2000;26:1758-64.
- Peterseim MW, Wilson ME. Bilateral intraocular lens implantation in the pediatric population. *Ophthalmology* 2000;107:1261-6.
- Rabiah PK, Smith SD, Awad AH, Al-garni A, Al-mesfer SA, Al-turkmani S. Results of surgery for bilateral cataract associated with sensory nystagmus in children. *Am J Ophthalmol* 2002;134:586-91.
- Wright KW, Christensen LE, Noguchi BA. Results of late surgery for presumed congenital cataracts. *Am J Ophthalmol* 1992;114:409-15.
- Yorston D, Wood M, Foster A. Results of cataract surgery in young children in east Africa. *Br J Ophthalmol* 2001;85:267-71.
- Khandekar R, Sudhan A, Jain BK, Shrivastav K, Sachan R. Pediatric cataract and surgery outcomes in Central India: A hospital based study. *Indian J Med Sci* 2007;61:15-22.
- Gogate P, Khandekar R, Shrishrimal M, Dole K, Taras S, Kulkarni S, *et al.* Delayed presentation of cataracts in children: Are they worth operating upon? *Ophthalmic Epidemiol* 2010;17:25-33.
- Thakur J, Reddy H, Wilson ME Jr, Paudyal G, Gurung R, Thapa S, *et al.* Pediatric cataract surgery in Nepal. *J Cataract Refract Surg* 2004;30:1629-35.
- Derick RJ, Leguire LE, Rogers GL, Bremer DL. The predictability of infant visual-evoked response testing on future visual acuity. *Ann Ophthalmol* 1990;22:432-8.
- Laws D, Noonan CP, Ward A, Chandna A. Binocular fixation pattern and visual acuity in children with strabismic amblyopia. *J Pediatr Ophthalmol Strabismus* 2000;37:24-8.
- Parks MM. Visual results in aphakic children. *Am J Ophthalmol* 1982;94:441-9.

22. Brady KM, Atkinson CS, Kilty LA, Hiles DA. Glaucoma after cataract extraction and posterior chamber lens implantation in children. *J Cataract Refract Surg* 1997;23:669-74.
23. Knight-Nanan D, O'Keefe M, Bowell R. Outcome and complications of intraocular lenses in children with cataract. *J Cataract Refract Surg* 1996;22:730-6.
24. Basti S, Ravishankar U, Gupta S. Results of a prospective evaluation of three methods of management of pediatric cataracts. *Ophthalmology* 1996;103:713-20.
25. Wilson ME, Pandey SK, Thakur J. Paediatric cataract blindness in the developing world: Surgical techniques and intraocular lenses in the new millennium. *Br J Ophthalmol* 2003;87:14-9.
26. Egbert JE, Wright MM, Dahlhauser KF, Keithahn MA, Letson RD, Summers CG. A prospective study of ocular hypertension and glaucoma after pediatric cataract surgery. *Ophthalmology* 1995;102:1098-101.
27. Mills MD, Robb RM. Glaucoma following childhood cataract surgery. *J Pediatr Ophthalmol Strabismus* 1994;31:355-60.
28. Parks MM, Johnson DA, Reed GW. Long-term visual results and complications in children with aphakia. A function of cataract type. *Ophthalmology* 1993;100:826-40.

Cite this article as: Khanna RC, Foster A, Krishnaiah S, Mehta MK, Gogate PM. Visual outcomes of bilateral congenital and developmental cataracts in young children in south India and causes of poor outcome. *Indian J Ophthalmol* 2013;61:65-70.

Source of Support: Nil. **Conflict of Interest:** None declared.



Author Help: Reference checking facility

The manuscript system (www.journalonweb.com) allows the authors to check and verify the accuracy and style of references. The tool checks the references with PubMed as per a predefined style. Authors are encouraged to use this facility before submitting articles to the journal.

- The style as well as bibliographic elements should be 100% accurate to get the references verified from the system. A single spelling error or addition of issue number / month of publication will lead to error to verifying the reference.
- Example of a correct style
Sheahan P, O'leary G, Lee G, Fitzgibbon J. Cystic cervical metastases: Incidence and diagnosis using fine needle aspiration biopsy. *Otolaryngol Head Neck Surg* 2002;127:294-8.
- Only the references from journals indexed in PubMed would be checked.
- Enter each reference in new line, without a serial number.
- Add up to a maximum 15 reference at time.
- If the reference is correct for its bibliographic elements and punctuations, it will be shown as CORRECT and a link to the correct article in PubMed will be given.
- If any of the bibliographic elements are missing, incorrect or extra (such as issue number), it will be shown as INCORRECT and link to possible articles in PubMed will be given.