PUBLISHED VERSION

Wee, Desmond Tiong Hien; Carney, A. Simon; Thorpe, Mark; Wormald, Peter-John <u>Endoscopic orbital decompression for Graves' ophthalmopathy</u> Journal of Laryngology and Otology, 2002; 116(1):6-9

Copyright © Royal Society of Medicine Press Limited 2002

Originally Published at: http://journals.cambridge.org/action/displayJournal?jid=ISH

PERMISSIONS

http://journals.cambridge.org/action/displaySpecialPage?pageId=4676

Institutional repositories

2.4. The author may post the VoR version of the article (in PDF or HTML form) in the Institutional Repository of the institution in which the author worked at the time the article was first submitted, or (for appropriate journals) in PubMed Central or UK PubMed Central or arXiv, no sooner than **one year** after first publication of the article in the Journal, subject to file availability and provided the posting includes a prominent statement of the full bibliographical details, a copyright notice in the name of the copyright holder (Cambridge University Press or the sponsoring Society, as appropriate), and a link to the online edition of the Journal at Cambridge Journals Online.

23 April 2014

http://hdl.handle.net/2440/10418

Endoscopic orbital decompression for Graves' ophthalmopathy

Desmond T. H. Wee, M.B., B.S., A. Simon Carney, F.R.C.S., Mark Thorpe, F.C.S. (sa), Peter J. Wormald, M.D.

Abstract

Graves' disease may occasionally result in significant proptosis that is either cosmetically unacceptable or causes visual loss. This has traditionally been managed surgically by external decompression of the orbital bony skeleton. Trans-nasal endoscopic orbital decompression is emerging as a new minimally-invasive technique, that avoids the need for cutaneous or gingival incisions. Decompression of the medial orbital wall can be performed up to the anterior wall of the sphenoid sinus. This can be combined with resection of the medial and posterior portion of the orbital floor (preserving the infra-orbital nerve). This technique produces decompression which is comparable to external techniques.

We present a series of 10 endoscopic orbital decompressions with an average improvement of 4.4 mm in orbital proptosis. There was an improvement in visual acuity in all patients with visual impairment. Endoscopic orbital decompression is recommended as an alternative to traditional decompression techniques.

Key words: Graves' Disease; Endoscopy; Paranasal Sinuses, surgery

Introduction

Graves' disease is an autoimmune disease with complex pathophysiology. It is believed that orbital involvement in Graves' disease results from the deposition of immune complexes that in turn cause oedema and fibrosis of the extraocular muscles and fat.¹ This increase in the retro-orbital pressure causes proptosis or exophthalmos. As well as being cosmetically disfiguring, this raised pressure can threaten the vision if the pressure causes vascular compromise and/or stretches the optic nerve. This visual loss occurs in two to seven per cent of patients with Graves' disease.^{2,3} Medical arrangement, with high dose corticosteroids is considered first-line management, but if this fails or if repeated treatments are required then surgical decompression is indicated.⁴

Traditionally, orbital decompression has been performed with external approaches via the antrum (Caldwell-Luc approach), external ethmoid or anterior cranial fossa.⁵ Such techniques are now known to reduce proptosis by a mean of between 4.0 and 6.0 mm but have the disadvantage of cosmetic morbidity in terms of a cutaneous scar and a high incidence of post-operative complications.⁶

Following the advent of the Hopkins' rod and the technique of nasal endoscopy, visualization of the nasal cavity and paranasal sinuses has improved significantly.⁷ This has led to the adoption of endoscopic sinus surgery for the treatment of nasal conditions by the majority of otolaryngologists. As the surgeons' endoscopic experience has improved, the spectrum of minimally invasive trans-nasal procedures has extended to include dacryocystorhinostomy, CSF leak repairs, hypophysectomy and major arterial ligation.⁸ The progression to surgery on the medial and inferior orbital skeleton was logical and has allowed access to the entire medial orbital wall and the floor of the orbit medial to the infra-orbital nerve.⁹ To date, endoscopic approaches for orbital decompression have been shown to reduce proptosis by up to a mean of 4.7 mm.^{5,7}

We report a series of cases where an endoscopic approach was utilized to decompress the orbit in patients with Graves' ophthalmopathy.

Materials and methods

Seven patients underwent orbital decompression with three having bilateral decompressions. This resulted in 10 orbits undergoing decompression. There were four men and three women with a mean age of 48 years. The three patients who underwent bilateral decompressions did so for cosmetic reasons. Of these patients, two had only the medial orbital wall removed and one patient had a three-wall decompression. Of the remaining four

From the Department of Surgery – Otolaryngology Head and Neck Surgery, Adelaide and Flinders Universities, South Australia. Accepted for publication: 25 July 2001.

orbits, three were decompressed for failing vision. In all these patients there was significant unilateral proptosis with the other eye having only mild proptosis not sufficient to warrant decompression. One of the three patients underwent decompression for failing vision in an only-seeing eye as the other eye had suffered a retinal detachment. One patient had a blind eye and significant proptosis following orbital surgery by the ophthalmologists. These four patients had both the medial orbital wall and floor removed as part of their decompression.

Surgical technique

The first step is to perform a complete uncinectomy and to enlarge the maxillary sinus ostium from the natural ostium until the posterior wall of the maxillary sinus is exposed (Figure 1). It is important to establish a large ostium as fat prolapse may block the ostium and result in sinusitis. The agger nasi cells are removed and the frontal sinus ostium exposed. The bulla ethmoidalis is removed and the posterior ethmoids entered through the basal lamella. All posterior ethmoid cells are cleared and the skull base clearly identified so that the junction of the lamina papyracea and skull base is clear. The anterior face of the sphenoid is identified and exposed. If there is any doubt as to whether the anterior face of the sphenoid has been reached, the sphenoid should be opened through the natural ostium and its anterior face confirmed. Next the thin lacrimal bone immediately behind the thick bone of the frontal process of the maxilla is exposed and the lacrimal sac identified. A blunt-tipped Freer elevator is used to penetrate the lamina papyracea directly posterior to the thin lacrimal bone and then to gently flake off the lamina papyracea from the underlying periosteum. The periosteum is kept intact at all times as rupture of the periosteum would lead to prolapse of orbital

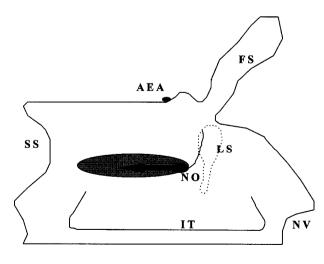



Uncinectomy is performed and the natural sinus ostium is enlarged posteriorly and inferiorly until a large ostium is created

NO = Natural ostium; SS = Sphenoid sinus; LS = Lacrimal sac; AEA = Anterior ethmoidal artery; IT = Inferior turbinate; FS = Frontal sinus; NV = Nasal vestibule.

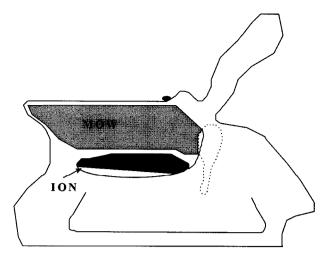

Fig. 2

The extent of endoscopic orbital decompression is illustrated. The medial orbital wall (MOW) and orbital floor (OF) are removed with preservation of the underlying orbital periosteum. Lamina papyracea in the frontal recess is preserved to prevent blockage of the frontal ostium.

OF = Orbital floor; ION = Infra-orbital nerve; MOW = Medial orbital wall.

fat and obscure further dissection of the lamina papyracea. The lamina papyracea is removed up until the junction of the lamina with the skull base and up to the anterior face of the sphenoid (Figure 2). It is important to keep the lamina papyracea bone intact in the region of the frontal recess to prevent prolapsed fat from blocking the frontal sinus drainage pathway. As the maxillary antrostomy is approached, the thin lamina papyracea thickens to form a strut between the medial orbital wall and floor. After removal of the medial lamina papyracea the orbital periosteum can either be incised at 3 mm intervals or excised in one piece (Figure 3). All of the

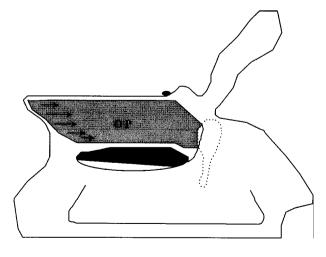

Fig. 3

The exposed orbital periosteum (OP) is incised with small incisions 3 mm apart starting at the orbital apex and bringing all incisions forward together to ensure maximal removal of orbital periosteum.

 TABLE I

 REPORTED SERIES OF A PURELY ENDOSCOPIC APPROACH FOR ORBITAL DECOMPRESSION

Series	Ν	Mean reduction	Range (mm)	Complications
Kennedy <i>et al.</i> ⁷	5	4.7 mm	3–5	Nil
Michel <i>et al.</i> ¹⁶	12	3.3 mm	3–4	Nil
Mann <i>et al.</i> , ¹⁷	14	4.0 mm	_	Sinusitis
Metson <i>et al.</i> , $^{18}_{10}$	6	3.2 mm	2-4.5	Nil
Metson <i>et al.</i> ¹⁹	8	3.5 mm	2-5.5	Nil
Neugebauer et al., ²⁰	42	3.0 mm	1-6.5	Nil
Neugebauer <i>et al.</i> , ²⁰ Koay <i>et al.</i> , ²¹	15	3.9 mm	2-8	Nil
Lund <i>et al.</i> , ⁵	24	4.4 mm	1–10	Epiphora (1)
Asaria <i>et al.</i> , ¹	14	3.8 mm	2-7	Nil
Wee et al., present study	10	4.4 mm	1–12	Nil

N = Number of orbits.

orbital periosteum must be removed to achieve maximal prolapse of orbital fat. Small septae in the fat can be gently incised under direct vision always keeping in mind that the medial rectus muscle lies a millimetre or two under the prolapsed fat. If the orbital floor is to be removed, curved instruments are placed through the maxillary ostium and the orbital floor can be removed up to the infra-orbital nerve (Figure 3). Again the periosteum is either excised or incised to allow maximal fat prolapse into the maxillary sinus (Figure 3).

Results

The average regression of proptosis in the 10 orbits decompressed was 4.4 mm (Standard deviation (STD) = 3.37; 95 per cent Confidence Interval (CI) $= \pm 2.3$). In the four orbits that had the medial wall and floor of the orbit removed, the average regression of proptosis was 5.75 mm (STD = 3.6; 95 per cent CI = \pm 3.6). In the four orbits which had the medial orbital wall only removed, the average regression of proptosis was 1.75 mm (STD = 1.0; 95 per cent CI = \pm 1.1). In the two orbits that had the three wall decompression the average regression of proptosis was 7 mm (STD = 2.8; 95 per cent CI = \pm 2.8). Table II details the amount of orbital retrogression with the corresponding improvement in visual acuity in the patients who underwent both medial orbital wall and floor decompression. It can be seen that one patient had an orbital decompression for a blind eye that followed a bleed into the orbital apex which occurred at a previous operation. Although there was a large orbital retrogression, there was no visual improvement in this eye as the eye had lost vision some weeks prior to the decompression. In two patients there was a transient diplopia which resolved within a month of surgery. The patient that underwent three-wall decompres-

TABLE II

CORRELATION BETWEEN ORBITAL RETROGRESSION AND VISUAL IMPROVEMENT AFTER MEDIAL ORBITAL WALL AND FLOOR REMOVAL

Patient	Pre-operative vision	Retrogression (mm)	Post-operative vision
1	6/12	3.5	6/9
2	3/200	3.5	9/200
3	320/200	4	20/40
4	NLP	12	NLP

NLP = no light perception.

sion had significant pre-operative diplopia, that remained after surgery. She is currently having surgical correction. No other complications occurred.

Discussion

Surgical orbital decompression for Graves' ophthalmopathy has traditionally been performed via the transantral approach (The Walsh-Ogura decompression).¹⁰ This technique employs a two-wall removal in which both medial and inferior orbital walls are removed. However, this technique provides poor access to the posterior lamina papyracea and this may be inadequately removed with this technique.¹ In addition the fovea ethmoidalis is also approached obliquely, making it vulnerable to injury.⁴ This approach also requires a generous Caldwell-Luc antrostromy and hence complications are not infrequent.^{3,12} These include antral pain, facial swelling, painful gingival scars, paraesthesia from damage to the infra-orbital nerve, damage to the nasolacrimal duct, dental problems and oro-antral fistulas.^{3,13,14} Hypoglobus (inferior displacement of the globe) is also a well-recognized phenomenon if the entire orbital floor is removed. Endoscopic decompression of the medial wall and floor results in removal of the posterior half of the floor medial to infra-orbital nerve. The anterior portion of the orbital floor is inaccessible through the maxillary ostium. Thus a significant anterior buttress of orbital floor remains, that supports the globe and it is unusual to see any significant inferior orbital displacement. Further decompression can be achieved by adding a subconjuctivial incision and decompressing the anterior orbital floor, the floor lateral to the infra-orbital nerve and the lateral orbital wall. This three-wall decompression may also balance the decompression by allowing lateral as well as medial prolapse of orbital fat. Although additional recession of the globe is usual with the three-wall decompression, there is a greater risk of inferior orbital displacement with the loss of the anterior orbital floor and support of the globe.⁷ Two large recent series have reported mean ocular recession of 4 mm and 5.5 mm in patients undergoing the standard Walsh-Ogura transantral decompression.^{3,12} However, up to 20 per cent of patients suffered from post-operative complications with five per cent having permanent anaesthesia in the distribution of the inferior orbital nerve and 3.5 per cent suffering oro-antral fistulae.^{3,12} A recent review of 75 patients undergoing trans-antral decompression found that only 65 per cent of patients found the procedure beneficial.¹⁵

Endoscopic orbital decompression was first reported in 1990 with axial proptosis being reduced by a mean of 5.7 mm when combined with lateral orbitotomy and 4.7 mm when decompressed by an endoscopic approach alone.7 As other surgeons have developed the technique, reported mean reductions in proptosis now range from 3.0 to $4.7 \text{ mm}^{1,5,7,16-21}$ (Table I). These figures are similar to the endoscopic decompression achieved in this series with a mean retrogression of 4.4 mm. This varied from 1.75 mm inpatients who had only their medial orbital wall removed to 5.75 mm in patients who had both medial wall and floor removed. In this series there were no complications while in other series complications have been few. These have included a less than five per cent incidence of epiphora and sinusitis.^{5,17}

Despite having many advantages, a purely endoscopic approach does have some limitations. It is difficult to remove bone lateral to the inferior orbital nerve or anterior to the middle meatal antrostomy.²¹ Decompression of the medial wall and floor only may result in significant medial orbital prolapse. This imbalance may cause diplopia and patients should be counselled about this risk. In this series two patients suffered transient diploplia failed to improve postoperatively. There may be rare occasions where the severity of the disease is such that the inferior orbital wall and lateral orbital wall need to be completely resected and in such cases, it is well recognized that a combination of an endoscopic and trans-conjunctival approach may be necessary.^{11,22}

As techniques for orbital decompression have advanced, the minimal morbidity from surgery has meant that an increasing number of patients are now requesting intervention for purely cosmetic reasons.^{1,23,24} In this series and others endoscopic decompression of the medial orbital wall and floor gives reasonable proptosis reduction with minimal morbidity and, therefore, should be considered as a treatment option.

References

- 1 Konishi J, Herman MM, Kriss JP. Binding of the thyroglobulin and thyroglobulin-antithyroglobulin immune complex to extraocular muscle membrane. *Endocrinology* 1974;95:434-66
- 2 Warren JD, Spector JG, Burde R. Long term follow-up and recent observations on 305 cases of orbital decompression for dysthyroid orbitopathy. *Laryngoscope* 1989;**99**:33–40
- 3 Garrity JA, Fatourechi V, Bergstralh EJ, Bartley GB, Beatty CW, De Santo LW, *et al.* Results of transantral orbital decompression in 428 patients with severe Graves' ophthalmopathy. *Am J Ophthalmol* 1993;**116**:533–47
- 4 Asaria RHY, Koay B, Elston JS, Bates GEM. Endoscopic orbital decompression for thyroid eye disease. *Eye* 1998;**12**:990–5

- 5 Lund VJ, Larkin G, Fells P, Adams G. Orbital decompression for thyroid eye disease: a comparison of external and endoscopic techniques. J Laryngol Otol 1997;111:1051-5
- 6 Jorissen M, Feenstra L. Dysthyroid orbitopathy and orbital decompression – a review (1992). Acta Oto-Rhino-Laryngol Belg 1992;46:303–9
- 7 Kennedy DW, Goodstein ML, Miller NR, Zinreich SJ. Endoscopic transnasal orbital decompression. Arch Otolaryngol Head Neck Surg 1992;116:275–82
- 8 Lund VJ. Extended applications of endoscopic sinus surgery – the territorial imperative. J Laryngol Otol 1997;**111**:313–5
- 9 Gormley PD, Bowyer J, Jones NS, Downes RN. The sphenoidal sinus in optic nerve decompression. *Eye* 1997;**11**:723–6
- 10 Walsh TE, Ogura JH. Transantral orbital decompression for malignant exophthalmos. *Laryngoscope* 1957;67:544–8
- 11 Pratt MF, Khetia PA. Combined endoscopic transnasal and transantral orbital decompression. *Am J Laryngol* 1997;**18**:159–64
- 12 De Santo LW. The total rehabilitation of Graves' ophthalmopathy. *Laryngoscope* 1980;**90**:1652–78
- 13 Murray JP. Complications after treatment of chronic maxillary sinus disease with Caldwell-Luc procedure. *Laryngoscope* 1983;93:282–4
- 14 DeFreitas J, Lucente FE. The Caldwell-Luc procedure: institutional review of 670 cases: 1975-1985. *Laryngoscope* 1988;**98**:1297–300
- 15 Tjon F, Sang M, Knegt P, Wijngaarde R, Poublon R, van der Schans E, et al. Transantral orbital decompression for Graves' disease. Clin Otolaryngol Allied Sci 1994;19:290–4
- 16 Michel O, Bresgen K, Russman W, Thumfart WF, Stennert E. Endoskopish kontrollierte endonasale Orbitadekompression beim malignen Opthalmus. Laryngo-Rhino-Otol 1991;70:656–63
- 17 Mann W, Kahaly G, Lieb W, Rothoff T, Springborn S. Orbital decompression for endocrine ophthalmopathy. The endonasal approach. *Dev Ophthalmol* 1993;25:142–50
- 18 Metson R, Dallow RL, Shore JW. Endoscopic orbital decompression. *Laryngoscope* 1994;104:950-7
- 19 Metson R, Shore JW, Gliklich RE, Dallow RL. Endoscopic orbital decompression under local anesthesia. Otolaryngol Head Neck Surg 1995;113:661-7
- 20 Neugebauer A, Nishino K, Neugebauer P, Konen W, Michel O. Effects of bilateral orbital decompression by an endoscopic endonasal approach in dysthyroid orbitopathy. *Br J Ophthalmol* 1995;80:58–62
- 21 Koay B, Bates G, Elston J. Endoscopic orbital decompression for dysthyroid eye disease. J Laryngol Otol 1997;111:946–9
- 22 Chow JM, Stankiewicz JA. Powered instrumentation in orbital and optic nerve decompression. *Otolaryngol Clin North Am* 1997;**3**:467–78
- 23 Shepard K, Levin PS, Terris DJ. Balanced orbital decompression for Graves' ophthalmopathy. *Laryngo-scope* 1993;108:1648–53
- 24 Goldberg RA. Editorial: The evolving paradigm of orbital decompression surgery. *Arch Ophthalmol* 1998;**116**:95–6

Address for correspondence: Professor P. J. Wormald, Otolaryngology – Head and Neck Surgery, Queen Elizabeth Hospital, Woodville South 5011, South Australia.

Fax: (+61)-8-8222-7419 E-mail: peterj.wormald@adelaide.edu.au

Professor P. J. Wormald takes responsibility for the integrity of the content of the paper. Competing interests: None declared