

Very Late Antigen-4 ($\alpha_4\beta_1$ Integrin) Targeted PET Imaging of Multiple Myeloma

Deepti Soodgupta¹, Michelle A. Hurchla¹, Majiong Jiang^{2,3}, Alexander Zheleznyak³, Katherine N. Weilbaecher¹, Carolyn J. Anderson^{3,4}, Michael H. Tomasson^{1*}, Monica Shokeen^{3*}

1 Department of Medicine, Washington University, St. Louis, Missouri, United States of America, 2 Department of Chemistry, Washington University, St. Louis, Missouri, United States of America, 3 Mallinckrodt Institute of Radiology, Washington University, St. Louis, Missouri, United States of America, 4 Department of Pharmacology & Chemical Biology, University of Pittsburgh, Pennsylvania, United States of America

Abstract

Biomedical imaging techniques such as skeletal survey and ¹⁸F-fluorodeoxyglucose (FDG)/Positron Emission Tomography (PET) are frequently used to diagnose and stage multiple myeloma (MM) patients. However, skeletal survey has limited sensitivity as it can detect osteolytic lesions only after 30-50% cortical bone destruction, and FDG is a marker of cell metabolism that has limited sensitivity for intramedullary lesions in MM. Targeted, and non-invasive novel probes are needed to sensitively and selectively image the unique molecular signatures and cellular processes associated with MM. Very late antigen-4 (VLA-4; also called $\alpha_4\beta_1$ integrin) is over-expressed on MM cells, and is one of the key mediators of myeloma cell adhesion to the bone marrow (BM) that promotes MM cell trafficking and drug resistance. Here we describe a proof-of-principle, novel molecular imaging strategy for MM tumors using a VLA-4 targeted PET radiopharmaceutical, ⁶⁴Cu-CB-TE1A1P-LLP2A. Cell uptake studies in a VLA-4-positive murine MM cell line, 5TGM1, demonstrated receptor specific uptake (P<0.0001, block vs. non-block). Tissue biodistribution at 2 h of ⁶⁴Cu-CB-TE1A1P-LLP2A in 5TGM1 tumor bearing syngeneic KaLwRij mice demonstrated high radiotracer uptake in the tumor (12±4.5%ID/q), and in the VLA-4 rich organs, spleen (8.8±1.0%ID/g) and marrow (11.6±2.0%ID/g). Small animal PET/CT imaging with ⁶⁴Cu-CB-TE1A1P-LLP2A demonstrated high uptake in the 5TGM1 tumors (SUV 6.6±1.1). There was a 3-fold reduction in the in vivo tumor uptake in the presence of blocking agent (2.3 \pm 0.4). Additionally, ⁶⁴Cu-CB-TE1A1P-LLP2A demonstrated high binding to the human MM cell line RPMI-8226 that was significantly reduced in the presence of the cold targeting agent. These results provide preclinical evidence that VLA-4-targeted imaging using ⁶⁴Cu-CB-TE1A1P-LLP2A is a novel approach to imaging MM tumors.

Citation: Soodgupta D, Hurchla MA, Jiang M, Zheleznyak A, Weilbaecher KN, et al. (2013) Very Late Antigen-4 ($\alpha_4\beta_1$ Integrin) Targeted PET Imaging of Multiple Myeloma. PLoS ONE 8(2): e55841. doi:10.1371/journal.pone.0055841

Editor: Xiaoyuan Chen, NIH, United States of America

Received October 12, 2012; Accepted January 2, 2013; Published February 8, 2013

Copyright: © 2013 Soodgupta et al. This is an open-access article distributed under the terms of the Creative Commons Attribution License, which permits unrestricted use, distribution, and reproduction in any medium, provided the original author and source are credited.

Funding: The research was supported in part by funds from the Mallinckrodt Institute of Radiology Imaging grant # 10-015 (MS). KNW and MH were supported by P01-CA100730-06 and R01-CA097250. MHT is also supported by a Senior Research Award from the Multiple Myeloma Research Foundation (MMRF). The funders had no role in study design, data collection and analysis, decision to publish, or preparation of the manuscript. No additional external funding received for this study

Competing Interests: Monica Shokeen has served as a guest editor for PLOS ONE. This does not alter the authors' adherence to all the PLOS ONE policies on sharing data and materials.

1

* E-mail: Tomasson@dom.wustl.edu (MHT); mshokeen@wustl.edu (MS)

Introduction

Multiple myeloma (MM) is the second most commonly diagnosed hematologic cancer characterized by immunoglobulin secreting malignant plasma B-cells [1]. Over the past decade significant advances in our understanding of the biology of MM has led to the development of better therapeutic options and improved disease management [2]. Myeloma arises from postgerminal center B-cells and its pathogenesis involves both acquired intrinsic genetic abnormalities as well as changes to the bone marrow (BM) microenvironment [1,3]. Interactions between myeloma cells and BM stroma enhance tumor survival [4]. Clinical and pre-clinical data have demonstrated that changes in the expression of adhesion molecules facilitate the dissemination of plasma cells out of the BM, leading to malignant transformation, tumor spreading and immortalization [5]. MM cells thrive on strong cell-receptor mediated interactions with the BM microenvironment [3]_ENREF_10. Consequently, therapeutics targeting

tumor-microenvironment interactions are currently being evaluated clinically and pre-clinically [6,7].

Very late antigen-4 (VLA-4; also called $\alpha_4\beta_1$ integrin) is one of the critical mediators of myeloma cell adhesion to the BM stroma (Figure 1A) [8–15]. VLA-4 is a non-covalent, heterodimeric, transmembrane receptor that recognizes the QIDS (Gln-Ile-Asp-Ser) and ILDV (Ile-leu-Asp-Val) motifs of two widely known ligands, the vascular cell adhesion molecule-1 (VCAM-1) and fibronection, respectively. It has been demonstrated that in human MM samples, highest detection of plasma cell adhesion molecules was found in patients with active MM [16].

VLA-4 has also been implicated in promoting the activity of bone-resorbing osteoclasts in MM by up-regulating secretion of osteoclast activating factors such as macrophage inflammatory protein (MIP)-1 α and MIP-1 β [10]. These findings suggest that VLA-4 is a MM marker that is associated with myeloma cell trafficking. Michigami *et al.* used the $\alpha_4\beta_1$ (VLA-4) positive murine myeloma cell line 5TGM1 and mouse marrow stromal cell line ST2, which expresses VCAM-1, to show that the interaction of

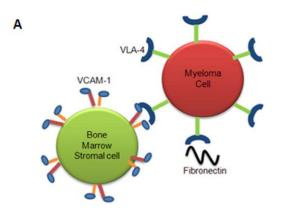

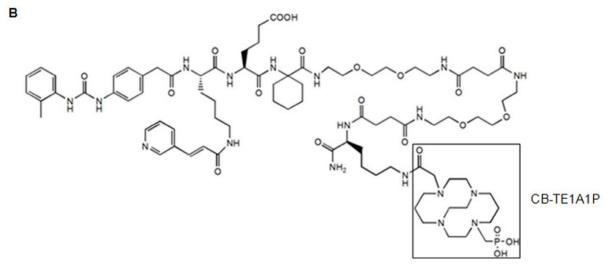

Figure 1. Schematic diagram depicting the interaction of multiple myeloma (MM) and stromal cells. A. Very late antigen-4 (VLA-4, also known as integrin $\alpha_4\beta_1$) is over expressed on MM cells. VLA-4 mediates myeloma cell adhesion to the bone marrow (BM) stroma through interactions with fibronectin, a glycoprotein of extracellular matrix (ECM) protein and vascular cell adhesion molecule-1 (VCAM-1) protein expressed on bone marrow (BM) stromal cells. B. Structure of CB-TE1A1P-LLP2A. doi:10.1371/journal.pone.0055841.g001

myeloma cells with stromal cells via $\alpha_4\beta_1$ -integrin/VCAM-1 produces osteoclastogenic activity, suggesting that the presence of stromal cells provide a microenvironment for exclusive colonization of myeloma cells in the BM [12].

VLA-4 also plays an important role in the development of chemotherapy resistance. Noborio-Hatano *et al.* reported that high expression of VLA-4 on the cell surface leads to acquisition of chemotherapy resistance in MM [8]. VLA-4 mediated adhesion and an up-regulated VLA-4 axis is also observed in MM patients who demonstrate chemotherapeutic resistance [17–19]. VLA-4, therefore, is a useful marker of tumor cell trafficking, osteoclast stimulation and drug resistance in MM.

Biomedical imaging techniques such as FDG/PET, skeletal survey, bone scintigraphy and MRI are routinely used for staging and post-treatment follow up in MM patients [20]. More importantly, imaging of the skeleton with the aim of detecting lytic bone lesions is needed to discriminate MM from its precursor states such as smoldering MM (sMM) and monoclonal gammopathy of undetermined significance (MGUS) [21]. Radiographic skeletal survey can detect osteolytic lesions only after 30%–50% cortical bone destruction, limiting its sensitivity for imaging early stage myeloma bone lesions. MRI and FDG-PET/CT are comparatively better at detecting bone marrow plasma cell infiltration than conventional radiographs

[22]. However, MRI has limitations such as prolonged acquisition time (45–60 min), limiting patient factors such as claustrophobia or metal devices in the body, and particularly, the limited field of view of MRI is not reliable for investigating bones such as skull, clavicle or ribs, and causes frequent understaging. FDG is a marker of cell metabolism that has limited sensitivity (61%) for intramedullary lesions in MM [23]. Additionally, FDG/PET scan is not recommended within two months following therapy due to high likelihood of healing related (flare phenomenon) false positives. Currently, there are no specific MM imaging agents used clinically. VLA-4 targeted novel molecular imaging of MM has the potential to improve early-stage diagnosis and the management of patients receiving compounds that affect the tumor cells as well as the microenvironment.

Here, we evaluated a VLA-4 targeted PET radiopharmaceutical, ⁶⁴Cu-CB-TE1A1P-LLP2A, (Figure 1B) for PET imaging of VLA-4 positive murine myeloma 5TGM1 MM tumors. For the proof-of-principle imaging studies, we used the 5TGM1 mouse model of bone marrow disseminated mouse MM. The 5TGM1-into-KaLwRij model originates from spontaneously developed MM in aged C57BL/KalwRij mice and has since been propagated by intravenous injection of BM cells from MM bearing mice, into young naive syngeneic recipients [24]. Cell

uptake and binding assays performed with 5TGM1 cells demonstrated receptor specific binding of the imaging probe. Tissue biodistribution and small animal PET/CT imaging studies demonstrated highly sensitive and specific uptake of the imaging probe by the subcutaneous (s.c.) and intra-peritoneal (i.p.) 5TGM1 tumors, and suspected tumor cells and associated inflammatory cells in the BM. Additionally, the imaging probe demonstrated high binding to the human MM cells RPMI-8226 *in vitro* that was significantly blocked (P<0.0001) in the presence of the cold targeting ligand. Pilot imaging studies in the orthotopic (intravenous, i.v.) mouse models of mouse (5TGM1) and human (RPMI-8226) MM are ongoing.

Materials and Methods

Ethics Statement

All experiments involving the use of radioactive materials at Washington University were conducted under the authorization of the Radiation Safety Committee in accordance with the University's Nuclear Regulatory Commission license. All animal studies were performed under the Guide for the Care and Use of Laboratory Animals under the auspices of the Washington University Animal Studies Committee. This study was approved by the Washington University Animal Studies Committee (Animal protocol # 20090058).

Materials

Copper-64 ($t_{1/2} = 12.7 \text{ h}, \beta^+$; 17.8%, $E_{\beta+\text{max}} = 656 \text{ KeV}, \beta^-$, 38.4%, $E_{\beta \text{-max}} = 573 \text{ KeV}$) was produced on a CS-15 biomedical cyclotron at Washington University School of Medicine [25]. All chemicals were purchased from Sigma-Aldrich (St. Louis, MO), unless otherwise specified, and solutions were prepared using ultrapure water (18 MΩ-cm resistivity). Radiochemistry reaction progress and purity were monitored by analytical reversed-phase high performance liquid chromatography (HPLC), which was performed on a Waters 600E chromatography system (Milford, MA) with a Waters 991 photodiode array detector and an Ortec Model 661 radioactivity detector (EG&G Instruments, Oak Ridge, TN). An Altima C18 Rocket® column was employed with a gradient that changes from 0.1% TFA in water to 30:70 0.1%TFA/Water:0.1%TFA/CH₃CN over the course of 5 min. Radioactive samples were counted using a Beckman 8000 (Franklin Lakes, NJ) automated well-type gamma-counter. PET and CT data were acquired using an Inveon Pre-clinical Imaging Station.

Synthesis and ⁶⁴Cu Radiolabeling of CB-TE1A1P-LLP2A

CB-TE1A1P was prepared as previously described [26]. Briefly, CB-TE1A1P-LLP2A was designed to have CB-TE1A1P attached to the side chain of Lys and 2 hydrophilic linkers between LLP2A and Lys(CB-TE1A1P). The detailed synthesis of CB-TE1A1P-LLP2A was previously reported [27]. For radiolabeling, Cu-64 chloride ($^{64}\mathrm{CuCl}_2$) (5–10 $\mu\mathrm{L}$ in 0.5 M HCl) was diluted with 0.1 M ammonium acetate buffer (pH 8, 50–100 $\mu\mathrm{L}$). The CB-TE1A1P-LLP2A solution (5 $\mu\mathrm{g}$) was diluted with acetate buffer, $^{64}\mathrm{Cu}$ -acetate (185 MBq (5 mCi)) was added, and the mixture was incubated at 80–95°C for 5 min or at room temperature for 45–60 minutes. After purification, the radiochemical purity (RCP) of the $^{64}\mathrm{Cu}$ -labeled CB-TE1A1P-LLP2A was monitored by radio-HPLC.

Cell Lines

The human myeloma cell line RPMI-8226 was obtained from the American Type Culture Collection (ATCC). The previously published mouse MM cell line 5TGM1 [28] (a gift from Dr. G. Mundy, Vanderbilt University, Nashville, Tennessee) was grown in DMEM supplemented with 10% fetal bovine serum, penicillin (100 U/ml) and streptomycin (50 mg/ml). Long term culture of the cells occurred in a water jacketed incubator at 37°C and 5% CO₂. Assays were also carried out under these respective conditions.

Flow Cytometry

PE-conjugated mAb to mouse CD49d (Integrin alpha 4) was purchased from eBioscience. 5TGM1 cells were prepared for flow cytometry by incubating cells with mAb followed by PBS washes. Data collection and analyses were performed on a FACScalibur flow cytometer (Becton Dickinson Immunocytometry Systems, Mountain View, California, USA).

In Vitro Cell Uptake Assay

Cell uptake assays were performed in murine 5TGM1 and human RPMI-8226 myeloma cells using ⁶⁴Cu-CB-TE1A1P-LLP2A to determine the sum of cell internalized and surfacebound fractions. Cells were grown in Iscoves MDM until 60-75%confluent, harvested by mechanical dissociation, and re-suspended in the binding medium (phosphate buffered saline [PBS], 0.1% bovine serum albumin [BSA] and 1 mM Mn²⁺) in 1.5 mL microfuge tubes. A solution of ⁶⁴Cu-CB-TE1A1P-LLP2A (0.1 nM) was added to the cell suspension. The samples were incubated for 60 min in a cell incubator (37°C, 5% CO₂). To determine the in vitro VLA-4 binding specificity of ⁶⁴Cu-CB-TE1A1P-LLP2A, samples were co-incubated with ~200-fold excess of the unlabeled ligand, LLP2A. After incubation, the samples were centrifuged at 1,500 rpm for 5 min, and the radioactive medium was removed. Cell pellets were rinsed with ice cold binding buffer (500 µL) and centrifuged at 1,500 rpm for 3 min (2 X). The radioactivity in cell pellets was measured in a well counter (Packard II gamma counter).

In Vitro Saturation Binding Assay

For saturation binding experiments, $^{64}\mathrm{Cu}\text{-}\mathrm{CB}\text{-}\mathrm{TE1A1P}\text{-}\mathrm{LLP2A}$ (0.5-15.5 nM) was incubated with $\sim 250,000 \text{ 5TGM1}$ ($\sim 0.41 \text{ mg}$ protein) whole cells in 1.5 mL microfuge tubes for 2 h at 4°C in a total volume of 500 µL of binding medium (phosphate buffered saline [PBS], 0.1% bovine serum albumin [BSA] and 1 mM Mn²⁺). The reaction tubes were put on a slow moving rotor during the 4°C incubation. After the incubation, samples were centrifuged at 1,500 rpm for 5 min, reaction buffer was removed by vacuum aspiration and the cells were washed two times with ice cold PBS. Non-specific binding was determined by conducting the assay in the presence of an excess (~200 fold) unlabeled LLP2A. The radioactivity in the cell pellets was measured in a well counter (Packard II gamma counter). The specific binding was obtained by the subtraction of non-specific binding from total binding. The dissociation constant (K_d) and receptor density (B_{max}) were estimated from the non-linear fitting of the specific binding versus the concentration of ⁶⁴Cu-CB-TE1A1P-LLP2A using Prism software (GraphPad, San Diego, CA).

Mouse Models of MM

KaLwRij mice (from Dr. Claire M. Edwards, Vanderbilt University Medical Center Cancer Biology, Nashville, TN) were housed in ventilated cage racks and allowed food and water. 5TGM1 cells in log phase growth were prepared for injection by precipitation in a centrifuge followed by a wash step with sterile endotoxin-free PBS. Finally, the cells were re-suspended in

endotoxin-free PBS at a concentration of 1×10^6 cells/mL and injected with or without matrigel, respectively, in the nape of the neck subcutaneously (s.c.) or intraperitoneally (i.p.) in a 100 μL volume in 3–5 week old mice. The tumors were allowed to grow for an average of 10 d.

Serum Protein Electrophoresis (SPEP) Analysis

Mice were bled by tail grazing at the desired time point. Blood was collected into Microtainer tubes (Becton Dickinson) and was centrifuged for 10 min at 2,300 g. Sera were diluted 1:2 in normal saline buffer and analyzed by serum protein electrophoresis (SPEP) on a QuickGel Chamber apparatus using pre-casted QuickGels (Helena Laboratories) according to manufacturer's instruction. Densitometric analysis of the SPEP traces was performed using the clinically certified Helena QuickScan 2000 workstation, allowing a precise quantification of the various serum fractions, including the measurements of gamma/albumin ratio.

Histological Analysis

After sacrifice from the biodistribution and the small animal imaging studies, the tumor sections were stained with hematoxylin and eosin (H&E) and visualized under a Nikon Eclipse TE300 microscope equipped with a Plan Fluor 20/0.45 objective lens (Nikon) and a Magnafire digital charge-coupled device camera.

Biodistribution Studies in 5TGM1 Tumor-bearing Mice

5TGM1 tumor bearing mice were sacrificed at 2 or 24 h after the injection of the radiopharmaceutical, $^{64}\text{Cu-CB-TE1A1P-LLP2A}$. Blood, marrow, fat, heart, stomach, intestines, lungs, liver, spleen, kidneys, muscle, bone, pancreas, and tumor were harvested, weighed, and counted in the γ -counter. For the *in vivo* blocking studies, an additional group of mice was injected with the radiopharmaceutical premixed with $\sim\!200\text{-fold}$ excess of LLP2A to serve as a blocking agent and sacrificed at the respective time point. The percent injected dose per gram of tissue (%ID/g) was determined by decay correction of the radiopharmaceutical for each sample normalized to a standard of known weight, which was representative of the injected dose.

Small Animal Imaging Experiments

Prior to small animal PET/CT imaging, mice were injected intravenously (tail vein) with ⁶⁴Cu-CB-TE1A1P-LLP2A (0.9 MBq (SA: 37 MBq/µg)). At 2 h post injection, mice were anaesthetized with 1-2% isoflurane and imaged with small animal PET (Focus 220 or Inveon (Siemens Medical Solutions, Knoxville, TN)), while the CT images were acquired with the Inveon. Static images were collected for 30 min and co-registered using the Inveon Research Workstation (IRW) software (Siemens Medical Solutions, Knoxville,TN). PET images were re-constructed with the maximum a posteriori (MAP) algorithm [29]. The analysis of the small animal PET images was done using the IRW software. Regions of interest (ROI) were selected from PET images using CT anatomical guidelines and the activity associated with them was measured with IRW software. Maximum standard uptake values (SUVs) for both experiments were calculated using SUV = ([nCi/mL]x[animal weight (g)]/[injected dose (nCi)]). A set of mice was also imaged at 24 h post injection.

Data Analysis and Statistics

All data are presented as mean±SD. For statistical classification, a Student's t test (two-tailed, unpaired) was used to compare individual datasets. All statistical analyses were

performed using Prism software. P values less than 0.05 were considered significant.

Results

Radiochemistry and In Vitro Studies

Radiochemical purity for $^{64}\mathrm{Cu\text{-}CB\text{-}TE1A1P\text{-}LLP2A}$ was >95% as determined by radio-high performance liquid chromatography (radio-HPLC). The specific radioactivity for $^{64}\mathrm{Cu\text{-}CB\text{-}TE1A1P\text{-}LLP2A}$ was 37 MBq/µg.

⁶⁴Cu-CB-TE1A1P-LLP2A Binding to VLA-4 in 5TGM1 Murine Myeloma Cells

5TGM1 cells demonstrated high expression (>85% of cells staining positive) of α -4 by flow cytometry when normalized to the isotype control (Figure 2A). The cellular uptake (sum of the cell-internalized and cell surface-bound fractions) at 37°C of ⁶⁴Cu-CB-TE1A1P-LLP2A in 5TGM1 cells in the presence and absence of the blocking agent (non-radiolabeled ligand, LLP2A) was significantly different (p<0.0001, Figure 2B).

The *in vitro* binding affinity of 64 Cu-CB-TE1A1P-LLP2A was investigated by determining the equilibrium dissociation constant (K_d) and the maximum specific binding (B_{max}) of the radiolabeled conjugate to 5TGM1 cells in saturation binding assays. A large excess (200-fold excess) of unlabeled LLP2A was added to a parallel set of cells to saturate receptor binding sites and account for non-specific binding. A representative saturation binding curve and Scatchard transformation of 64 Cu-CB-TE1A1P-LLP2A to 5TGM1 cells is shown in Figure 2C. The data show that in the concentration range of 0.5–15.5 nM, 64 Cu-CB-TE1A1P-LLP2A is bound to a single class of binding sites with a K_d of 2.2 nM (±0.9) and B_{max} of 136 pmol/mg (±19).

Biodistribution of ⁶⁴Cu-CB-TE1A1P-LLP2A in 5TGM1 Tumor Bearing Immunocompetent/KaLwRij Mice

In vivo biodistribution of ⁶⁴Cu-CB-TE1A1P-LLP2A was evaluated in KaLwRij mice bearing subcutaneous 5TGM1 tumors (Figure 3). Uptake of the radiotracer was high in the 5TGM1 tumors (12.04±4.50%ID/gram). As expected, tracer uptake was highest in the VLA-4 rich hematopoietic organs, spleen (8.8±1.0%ID/gram) and marrow (11.6±2.1% ID/g). In a separate cohort of tumor-bearing mice, excess of cold LLP2A ligand was co-administered with ⁶⁴Cu-CB-TE1A1P-LLP2A. In the presence of the blocking agent, the radiotracer uptake was significantly reduced in the tumor, spleen and bone (p<0.05), demonstrating the in vivo binding specificity of ⁶⁴Cu-CB-TE1A1P-LLP2A (Figure 3, open bars). Biodistribution of ⁶⁴Cu-CB-TE1A1P-LLP2A in non-tumor bearing KaLwRij mice was similar to tumor-bearing mice, with spleen and BM being the key uptake organs (data not shown).

Small Animal Imaging Experiments

To test the ability of $^{64}\text{Cu-CB-TE1A1P-LLP2A}$ to image MM, small animal PET/CT imaging was conducted in KaLwRij mice bearing 5TGM1 murine myeloma tumors. The following i.p. and s.c. 5TGM1 models were used for the proof-of-principle imaging studies: 1) a non-matrigel assisted s.c. (plasmacytoma) tumor in the flank of the mouse (Figure 4B); 2) a matrigel assisted s.c. tumor in the flank of the mouse (Figure 4C); and 3) tumor cells injected in the peritoneal (i.p.) cavity (Figure 4D). Figure 4 contains four (B-D) representative maximum intensity projection (MIP) small animal PET images using $^{64}\text{Cu-CB-TE1A1P-LLP2A}$ (0.9 MBq, 0.05 μg , 27 pmol, SA: 37 MBq/ μg) at 2 h post injection in the various

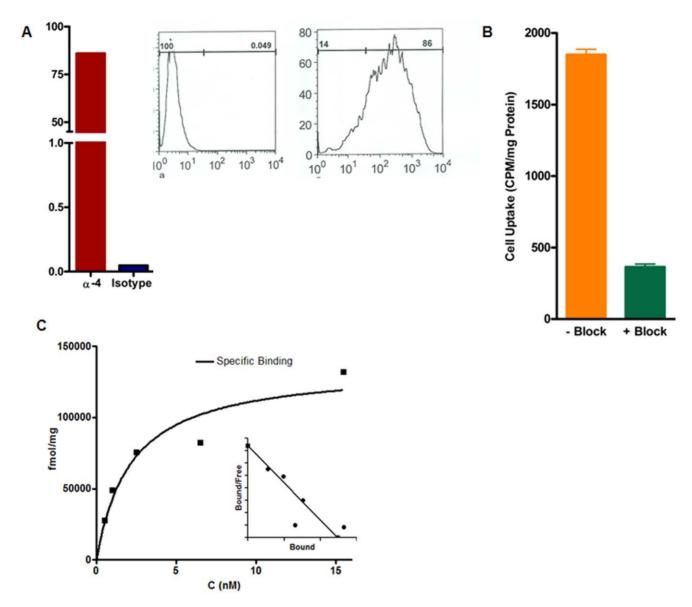

Figure 2. Flow cytometry, cell uptake and saturation binding data. A. Greater than 85% of α_4 (VLA-4)-positive cells in total 5TGM1 tumor cell population as determined by flow cytometry (Anti-Mouse CD49d (integrin α -4). B. Cell uptake of 64 Cu-CB-TE1A1P-LLP2A (0.1 nM), in 5TGM1 cells at 37°C (p<0.0001). C. Saturation binding curve for 64 Cu-CB-TE1A1P-LLP2A gave a K_d of 2.2 nM (\pm 1.0) and B_{max} of 136 pmol/mg (\pm 19). N = 3 (Inset: Scatchard transformation of saturation binding data). doi:10.1371/journal.pone.0055841.g002

models compared to a non-tumor-bearing control mouse (Figure 4A). The small animal PET images with ⁶⁴Cu-CB-TE1A1P-LLP2A demonstrate that the VLA-4 targeted radiopharmaceutical has high sensitivity for detecting myeloma tumors of different sizes and heterogeneity, as even early stage, non-palpable, millimeter sized tumor lesions were clearly imaged (Figure 4B). The SUV of the tumor shown in Figure 4D was not determined due to the large tumor size and overlap with the spleen and bladder. The heterogeneous distribution of the imaging agent in Figure 4D likely corresponds with the heterogeneity of the tumor mass. The uptake of ⁶⁴Cu-CB-TE1A1P-LLP2A in i.p. tumors was determined to be 14.9±2.6% ID/g by post PET biodistribution (2 h post injection). Images collected at 24 h demonstrated significantly improved tumor to background ratios as compared to 2 h (Figure 5). Supplemental image 1 shows a representative small animal PET/CT MIP image of a mouse bearing s.c.

5TGM1 tumor at 2 h and 24 h respectively. The *in vivo* targeting specificity was demonstrated by blocking with excess LLP2A (~200 fold), which led to reduced uptake in the 5TGM1 MM tumors. As shown in Figure 6, there was a 3-fold (P<0.05) reduction in cumulative tumor SUVs in the presence of the blocking agent (6.2±1.1 vs. 2.3±0.4). A representative MIP image of the reduced tumor uptake is shown in Figure 6 inset. Together, these data demonstrate that ⁶⁴Cu-CB-TE1A1P-LLP2A can be used to image murine MM tumors in a variety of anatomic sites. All the images are scaled the same, demonstrating that although there is uptake in the spleen of a non-tumor bearing mouse (SUV: 2.2), the uptake is higher in the spleens of tumor bearing mice (SUV: 3.3). We are currently investigating the imaging of myeloma induced spleen pathology (splenomegaly) in orthotopic (i.v.) 5TGM1 mouse models of MM.

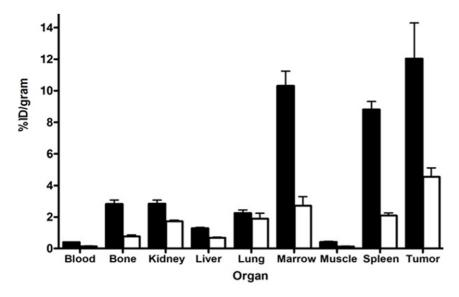

Figure 3. Tissue biodistribution of 64 Cu-CB-TE1A1P-LLP2A in 5TGM1 s.c. tumor mice. Biodistribution of 64 Cu-CB-TE1A1P-LLP2A in 5TGM1 s.c. tumor mice (black bars). The open bars represent biodistribution in the presence of non-radioactive blocking agent (\sim 200 fold excess LLP2A). Mice were injected with 64 Cu-CB-TE1A1P-LLP2A (0.01 μ g, 0.2 MBq, SA: 37 MBq/ μ g) and sacrificed at 2 h post injection. N = 4 mice/group. doi:10.1371/journal.pone.0055841.g003

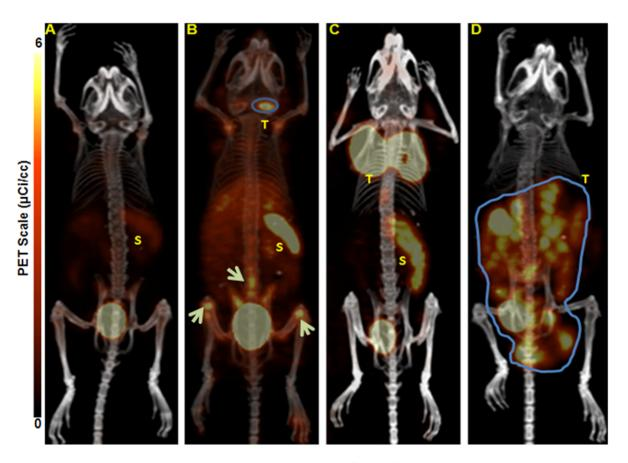

Figure 4. Representative maximum intensity projection (MIP) small animal PET/CT images. A. non-tumor KaLwRij control mouse. B. a small sized, non-palpable, early stage subcutaneous (s.c.) 5TGM1 murine tumor in the nape of the neck inoculated without the use of matrigel (tumor SUV 2.24). White arrows point to suspected tumor cells and associated tumor supporting cells in the BM of the long bones and spine. C. matrigel assisted s.c. 5TGM1 tumor in the nape of the neck (tumor SUV 6.2). D. mouse injected intraperitoneally (i.p.) with 5TGM1 murine myeloma cells. All the mice were injected with ⁶⁴Cu-CB-TE1A1P-LLP2A (0.9 MBq, 0.05 μg, 27 pmol) and were imaged by small animal PET/CT at 2 h post-injection. *All tumor bearing animals were SPEP (Serum Protein Electrophoresis) positive. T=Tumor; S=Spleen. N=4/group. doi:10.1371/journal.pone.0055841.g004

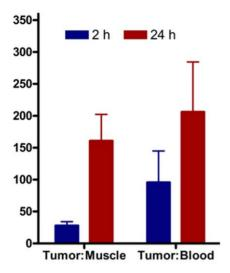

Figure 5. Graph representing tumor to muscle and blood respectively at early and late time-points. The Tumor/Muscle and Tumor/Blood ratios at 2 h and 24 h respectively calculated from the MIP images (SUVs). The ratios were higher at 24 h indicating improved contrast after clearance of the radioactive probe from the background tissues over time.

doi:10.1371/journal.pone.0055841.g005

Confirmation of 5TGM1 Tumor Burden by Histological and Serum Protein Electrophoresis (SPEP) Analysis

A representative hematoxylin and eosin (H&E) slide of a 5TGM1 s.c. tumor tissue from those imaged in Figure 4 is shown in Figure 7A. The tumor cells show irregularly shaped nuclei and increased mitosis consistent with myeloma pathogenic features. The SPEP test is used clinically to measure clonal γ -globulin (M protein) in the blood to quantify disease burden in MM. SPEP analysis was performed on all tumor-bearing mice. Qualitative and quantitative analyses of the SPEP gels indicated increased M-protein (gamma protein band) in tumor bearing mice as compared to non-tumor control mice.

Binding of ⁶⁴Cu-CB-TE1A1P-LLP2A to Human RPMI-8226 Myeloma Cells

Binding of ⁶⁴Cu-CB-TE1A1P-LLP2A was evaluated in human MM cell line RPMI-8226 *in vitro*. RPMI-8226 cell uptake experiments demonstrated high uptake of ⁶⁴Cu-CB-TE1A1P-LLP2A that was significantly blocked in the presence of excess LLP2A (P<0.0001) (Figure 8).

Discussion

This study demonstrates novel imaging of MM tumors using a high-affinity, VLA-4 (integrin $\alpha_4\beta_1$) targeted PET probe, in a s.c. and i.p. (extra-osseous) immunocompetent mouse model of MM.

Clinically, MM is characterized by the presence of end-organ damage such as lytic bone disease, anemia, hypercalcemia, and renal insufficiency [30]. While laboratory tests such as serum protein electrophoresis (SPEP), urine protein electrophoresis, bone marrow evaluation, and serum free light chains are key to making a preliminary diagnosis, molecular imaging assists in locating the tumor lesion within the bone and outside the bone. Imaging of the skeleton, with the aim to rule out lytic bone lesions, is important to discriminate MM from its precursor states. FDG-PET/CT fusion imaging has the ability to detect diffuse or focal lesions in the bone marrow prior to destruction of mineralized bone as well as

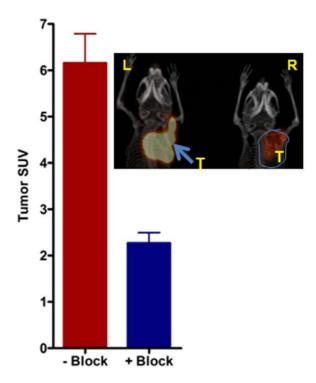

Figure 6. Graph representing *in vivo* **blocking of** ⁶⁴**Cu-CB-TE1A1P-LLP2A.** Averaged tumor MIP SUV's (N=4) calculated from small animal PET images in the presence and absence of the blocking agent, LLP2A. **Inset-**Representative MIP image showing mice with similar tumors in the nape of the neck imaged in the absence **(L)** and presence **(R)** of the blocking agent (LLP2A). Mice were imaged with small animal PET and ⁶⁴Cu-CB-TE1A1P-LLP2A at 2 h post-injection (0.9 MBq, 0.05 μg, 27 pmol, (SA: 37 MBq/μg). Blocking dose: ~200 fold excess than the tracer amount. P<0.05. doi:10.1371/journal.pone.0055841.g006

extramedullary disease in patients [31,32]. However, FDG-PET/CT is often not effective at imaging subsets of myeloma patients presenting drug resistant (DR) tumors due to intrinsically limited metabolic rates of the DR tumors [33–35]. Moreover, FDG-PET/CT also has limitations in the diagnosis or staging of clinically organ-confined or locally recurrent disease since FDG uptake is increased in cells and tissues undergoing rapid division, growth, and inflammatory response. These processes are transient and are not necessarily tumor-specific [36,37]. VLA-4 based molecular imaging could effectively address these limitations by providing tumor specific information based on receptor status.

In the current study, we evaluated a newly developed monoacid, mono-phosphonate chelator, CB-TE1A1P, conjugated with a high VLA-4 affinity ($IC_{50} = 2 \text{ pM}$) peptidomimetic ligand, LLP2A for PET imaging of MM [27]. LLP2A is comprised of D- and unnatural amino acids which makes it resistant to proteases in human plasma, and has been evaluated as a promising VLA-4 specific therapeutic agent that possesses safety features for potential human use [38]. The conjugate, CB-TE1A1P-LLP2A, can be labeled with Cu-64 in high specific activity under mild conditions [39]. The VLA-4 positive 5TGM1 murine myeloma cells, used for the in vitro and in vivo studies were an ideal selection for the described proof-of-principle imaging studies [28,40]. For the animal experiments described in this study, i.p. or s.c. injections of 5TGM1 cells in syngeneic KaLwRij mice led to reproducible extra-osseous tumors. Small animal PET/CT with ⁶⁴Cu-CB-TE1A1P-LLP2A was supported by cell binding studies,

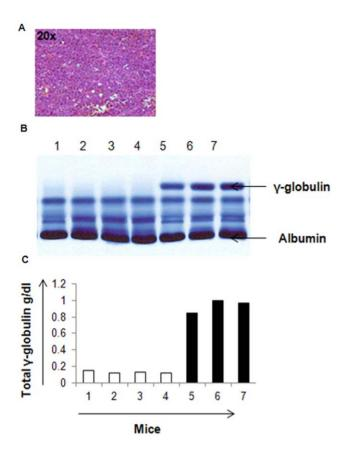

Figure 7. Tumor histology and SPEP (Serum Protein Electrophoresis) analysis on the serum of KaLwRij mice. A. Hematoxylin and eosin (H&E) stained slide of a representative 5TGM1 s.c. tumor tissue. The tumor cells show irregularly shaped nuclei and increased mitosis consistent with myeloma pathogenic features. B. SPEP gel showing qualitatively the γ -globulin (M protein) in tumor bearing (lanes 5, 6 & 7) and non-tumor bearing (lanes 1, 2, 3 & 4) mice. The 5TGM1 tumor bearing mice (lanes 5, 6 & 7) were analyzed two weeks post tumor cell inoculation. The top arrow represents the M Protein band and the lanes represent serum SPEP for each mouse. C) Quantitative representation of the total γ -globulin g/dl in the mice (1–7). doi:10.1371/journal.pone.0055841.g007

SPEP analysis, and ex-vivo tissue biodistribution and tumor histology.

The 5TGM1 cell binding of 64Cu-CB-TE1A1P-LLP2A was significantly reduced in the presence of excess LLP2A at 37°C and 4°C respectively, signifying receptor mediated endocytosis. The saturation binding assays were performed in the presence of Mn²⁺ ions and produced high B_{max} values (136 pmol/mg (\pm 19)), which is key to a desirable imaging outcome resulting from the high binding potential (B_{max}/K_d) ratio [41]. Cell uptake studies performed in the absence of receptor activating cations, in this case, Mn²⁺, resulted in much lower binding (data not shown). Lam and co-workers have also shown independently that LLP2A binds to the activated form of $\alpha_4\beta_1$ integrin [38,42]. Additional studies will be needed to describe the changes in VLA-4 activation status in response to different stimuli [43]. Binding of ⁶⁴Cu-CB-TE1A1P-LLP2A was evaluated in the human MM cell line, RPMI-8226. ⁶⁴Cu-CB-TE1A1P-LLP2A demonstrated high binding to RPMI-8226 cells, which was significantly blocked in the presence of excess LLP2A (Figure 8).

The $ex\ vivo$ biodistribution and $in\ vivo$ imaging studies in the 5TGM1 mouse models of MM support the fact that 64 Cu-CB-TE1A1P-LLP2A has desirable $in\ vivo$ pharmacokinetics for

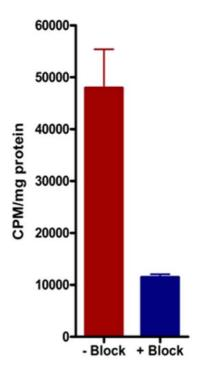

Figure 8. Cellular uptake of ⁶⁴Cu-CB-TE1A1P-LLP2A in human myeloma RPMI-8226 cells. Cell uptake of ⁶⁴Cu-CB-TE1A1P-LLP2A (0.1 nM), in human RPMI-8226 cells at 37°C in the absence (red bar) and presence (blue bar) of excess LLP2A (P<0.0001). doi:10.1371/journal.pone.0055841.g008

achieving excellent tumor to background ratios. Three 5TGM1 tumor models were evaluated in this study to demonstrate the versatility of the PET imaging probe. In the mouse bearing s.c. tumor cells without matrigel, PET imagining readily detected the presence of VLA-4 expressing cells localized to the femur, tibia, and spine (Figure 4B, arrows). While this signal is presumed to indicate dissemination of myeloma cells to the bone, further ex vivo analyses will be required to characterize the extent that inflammatory or stromal cells may also be imaged as components of the pre-metastatic niche. Regardless, this data demonstrates that VLA-4-targeted PET imaging has the ability to image cells within mineralized bone. In vivo tumor blocking of ⁶⁴Cu-CB-TE1A1P-LLP2A was observed in both the biodistribution and small animal PET imaging studies. Small animal PET images collected at 2 h post-injection had high tumor to muscle ratios (28±6) (Figure 5 and supplemental image 1), with improved ratios observed at 24 h time point due to the clearance from non-targetorgans (161±41).

In summary, here we have described for the first time use of a VLA-4 targeted PET imaging probe, ⁶⁴Cu-CB-TE1A1P-LLP2A, to image extra-osseous MM tumors in animal models using small animal PET/CT and tissue biodistribution. Future work will expand the approach to perform longitudinal imaging studies focused on intra-medullary tumor lesions in mouse models of mouse and human MM. Additionally, we will evaluate VLA-4 expression as a marker of effective therapy by molecular imaging, and the results will be compared with the existing imaging standards such as FDG-PET/CT and MRI.

Supporting Information

Figure S1 Small animal PET/CT images showing high tumor uptake at early and late time points. Representative maximum intensity projection (MIP) images of the same mouse bearing matrigel assisted s.c. 5TGM1 tumor in the nape of the neck at $2\,h$ and $24\,h$ post injection. Over time, the tumor to background ratios are improved as the radioactive probe clears out from non-target organs.

(TIF)

Acknowledgments

We thank Washington University's small animal imaging facility personnel for assistance with animal biodistribution and imaging experiments. We thank Prof. Deborah Novak and Ms. Crystal Idleburg for assistance with

References

- Palumbo A, Anderson K (2011) Multiple myeloma. N Engl J Med 364: 1046– 1060.
- Kumar SK, Rajkumar SV, Dispenzieri A, Lacy MQ, Hayman SR, et al. (2008) Improved survival in multiple myeloma and the impact of novel therapies. Blood 111: 2516–2520.
- Raje N, Roodman GD (2011) Advances in the biology and treatment of bone disease in multiple myeloma. Clin Cancer Res 17: 1278–1286.
- Katz BZ (2010) Adhesion molecules—The lifelines of multiple myeloma cells. Semin Cancer Biol 20: 186–195.
- Pellat-Deceunynck C, Barille S, Puthier D, Rapp MJ, Harousseau JL, et al. (1995) Adhesion molecules on human myeloma cells: significant changes in expression related to malignancy, tumor spreading, and immortalization. Cancer Res 55: 3647–3653.
- Palumbo A, Larocca A, Genuardi M, Kotwica K, Gay F, et al. (2010) Melphalan, prednisone, thalidomide and defibrotide in relapsed/refractory multiple myeloma: results of a multicenter phase I/II trial. Haematologica 95: 1144–1149.
- Hurchla MA, Garcia-Gomez A, Hornick MC, Ocio EM, Li A, et al. (2012) The epoxyketone-based proteasome inhibitors carfilzomib and orally bioavailable oprozomib have anti-resorptive and bone-anabolic activity in addition to antimycloma effects. Leukemia.
- Noborio-Hatano K, Kikuchi J, Takatoku M, Shimizu R, Wada T, et al. (2009) Bortezomib overcomes cell-adhesion-mediated drug resistance through downregulation of VLA-4 expression in multiple myeloma. Oncogene 28: 231–242.
- Sanz-Rodriguez F, Teixido J (2001) VLA-4-dependent myeloma cell adhesion. Leuk Lymphoma 41: 239–245.
- Abe M, Hiura K, Ozaki S, Kido S, Matsumoto T (2009) Vicious cycle between myeloma cell binding to bone marrow stromal cells via VLA-4-VCAM-1 adhesion and macrophage inflammatory protein-1alpha and MIP-1beta production. J Bone Miner Metab 27: 16–23.
- Olson DL, Burkly LC, Leone DR, Dolinski BM, Lobb RR (2005) Anti-alpha4
 integrin monoclonal antibody inhibits multiple myeloma growth in a murine
 model. Mol Cancer Ther 4: 91–99.
- Michigami T, Shimizu N, Williams PJ, Niewolna M, Dallas SL, et al. (2000) Cell-cell contact between marrow stromal cells and mycloma cells via VCAM-1 and alpha(4)beta(1)-integrin enhances production of osteoclast-stimulating activity. Blood 96: 1953–1960.
- 13. Imai Y, Shimaoka M, Kurokawa M (2010) Essential roles of VLA-4 in the hematopoietic system. Int J Hematol 91: 569–575.
- Osborn L, Vassallo C, Browning BG, Tizard R, Haskard DO, et al. (1994) Arrangement of domains, and amino acid residues required for binding of vascular cell adhesion molecule-1 to its counter-receptor VLA-4 (alpha 4 beta 1). J Cell Biol 124: 601–608.
- 15. Komoriya A, Green LJ, Mervic M, Yamada SS, Yamada KM, et al. (1991) The minimal essential sequence for a major cell type-specific adhesion site (CS1) within the alternatively spliced type III connecting segment domain of fibronectin is leucine-aspartic acid-valine. J Biol Chem 266: 15075–15079.
- Vacca A, Di Loreto M, Ribatti D, Di Stefano R, Gadaleta-Caldarola G, et al. (1995) Bone marrow of patients with active multiple myeloma: angiogenesis and plasma cell adhesion molecules LFA-1, VLA-4, LAM-1, and CD44. Am J Hematol 50: 9–14.
- Damiano JS, Dalton WS (2000) Integrin-mediated drug resistance in multiple myeloma. Leuk Lymphoma 38: 71–81.
- Schmidmaier R, Morsdorf K, Baumann P, Emmerich B, Meinhardt G (2006) Evidence for cell adhesion-mediated drug resistance of multiple myeloma cells in vivo. Int J Biol Markers 21: 218–222.
- Damiano JS, Cress AE, Hazlehurst LA, Shtil AA, Dalton WS (1999) Cell adhesion mediated drug resistance (CAM-DR): role of integrins and resistance to apoptosis in human myeloma cell lines. Blood 93: 1658–1667.
- Zamagni E, Cavo M (2012) The role of imaging techniques in the management of multiple myeloma. Br J Haematol 159: 499–513.
- Kristinsson SY, Minter AR, Korde N, Tan E, Landgren O (2011) Bone disease in multiple myeloma and precursor disease: novel diagnostic approaches and implications on clinical management. Expert Rev Mol Diagn 11: 593

 –603.

histology. We thank Professors Samuel Achilefu (Director, Optical Radiology Laboratory) and Ravi Vij (Vice Chair, Multiple Myeloma Research Consortium) for helpful discussions.

Author Contributions

Conceived and designed the experiments: MS DS MJ CJA MHT. Performed the experiments: MS DS MJ. Analyzed the data: MS DS MJ MH AZ KNW CJA MHT. Contributed reagents/materials/analysis tools: MS DS MH KNW CJA MHT. Wrote the paper: MS DS.

- 22. Durie BG (2006) The role of anatomic and functional staging in myeloma: description of Durie/Salmon plus staging system. Eur J Cancer 42: 1539–1543.
- Lu YY, Chen JH, Lin WY, Liang JA, Wang HY, et al. (2012) FDG PET or PET/CT for Detecting Intramedullary and Extramedullary Lesions in Multiple Myeloma: A Systematic Review and Meta-analysis. Clin Nucl Med 37: 833–837.
- Asosingh K, Radl J, Van Riet I, Van Camp B, Vanderkerken K (2000) The 5TMM series: a useful in vivo mouse model of human multiple myeloma. Hematol J 1: 351–356.
- McCarthy DW, Shefer RE, Klinkowstein RE, Bass LA, Margeneau WH, et al. (1997) Efficient production of high specific activity 64Cu using a biomedical cyclotron. Nucl Med Biol 24: 35–43.
- Ferdani R, Stigers DJ, Fiamengo AL, Wei L, Li BT, et al. (2012) Synthesis, Cu(II) complexation, 64Cu-labeling and biological evaluation of cross-bridged cyclam chelators with phosphonate pendant arms. Dalton Trans 41: 1938–1950.
- Jiang M, Ferdani R, Shokeen M, Anderson CJ Comparison of two cross-bridged macrocyclic chelators for the evaluation of 64Cu-labeled-LLP2A, a peptidomimetic ligand targeting VLA-4-positive tumors. Nucl Med Biol.
- Garrett IR, Dallas S, Radl J, Mundy GR (1997) A murine model of human myeloma bone disease. Bone 20: 515–520.
- Qi J, Leahy RM (2000) Resolution and noise properties of MAP reconstruction for fully 3-D PET. IEEE Trans Med Imaging 19: 493–506.
- Wagner LI, Robinson D, Weiss M, Katz M, Greipp P, et al. Content Development for the Functional Assessment of Cancer Therapy-Multiple Myeloma (FACT-MM): Use of Qualitative and Quantitative Methods for Scale Construction. J Pain Symptom Manage 43: 1094—1104.
- Orchard K, Barrington S, Buscombe J, Hilson A, Prentice HG, et al. (2002) Fluoro-deoxyglucose positron emission tomography imaging for the detection of occult disease in multiple myeloma. Br J Haematol 117: 133–135.
- Breyer RJ, 3rd, Mulligan ME, Smith SE, Line BR, Badros AZ (2006) Comparison of imaging with FDG PET/CT with other imaging modalities in myeloma. Skeletal Radiol 35: 632–640.
- Fonti R, Salvatore B, Quarantelli M, Sirignano C, Segreto S, et al. (2008) 18F-FDG PET/CT, 99mTc-MIBI, and MRI in evaluation of patients with multiple myeloma. J Nucl Med 49: 195–200.
- Mulligan ME, Badros AZ (2007) PET/CT and MR imaging in myeloma. Skeletal Radiol 36: 5–16.
- Durie BG, Waxman AD, D'Agnolo A, Williams CM (2002) Whole-body (18)F-FDG PET identifies high-risk myeloma. J Nucl Med 43: 1457–1463.
- 36. Collins CD Multiple myeloma. Cancer Imaging 10: 20–31.
- Mortimer JE, Dehdashti F, Siegel BA, Trinkaus K, Katzenellenbogen JA, et al. (2001) Metabolic flare: indicator of hormone responsiveness in advanced breast cancer. J Clin Oncol 19: 2797–2803.
- Zwingenberger AL, Kent MS, Shi C, Taylor SL, Chen X, et al. (2012) Affinity
 of the alpha4-beta1 integrin-targeting peptide LLP2A to canine lymphoma.
 Veterinary Immunology and Immunopathology 145: 298–304.
- Ferdani R, Stigers DJ, Fiamengo AL, Wei L, Li BT, et al. Synthesis, Cu(II) complexation, 64Cu-labeling and biological evaluation of cross-bridged cyclam chelators with phosphonate pendant arms. Dalton Trans 41: 1938–1950.
- Radl J, De Glopper ED, Schuit HR, Zurcher C (1979) Idiopathic paraproteinemia. II. Transplantation of the paraprotein-producing clone from old to young C57BL/KaLwRij mice. J Immunol 122: 609–613.
- Eckelman WC, Kilbourn MR, Mathis CA (2009) Specific to nonspecific binding in radiopharmaceutical studies: it's not so simple as it seems! Nucl Med Biol 36: 225 227
- Peng L, Liu R, Marik J, Wang X, Takada Y, et al. (2006) Combinatorial chemistry identifies high-affinity peptidomimetics against alpha4beta1 integrin for in vivo tumor imaging. Nat Chem Biol 2: 381–389.
- Hyun YM, Chung HL, McGrath JL, Waugh RE, Kim M (2009) Activated integrin VLA-4 localizes to the lamellipodia and mediates T cell migration on VCAM-1. J Immunol 183: 359–369.
- 44. Garrett IR, Dallas S, Radl J, Mundy GR (1997) A murine model of human myeloma bone disease. Bone 20: 515-520.
- Dallas SL, Garrett IR, Oyajobi BO, Dallas MR, Boyce BF, et al. (1999) Ibandronate reduces osteolyticlesions but not tumor burden in a murine model of myeloma bone disease. Blood 93: 1697–1706.