

# Palliative Medicine

<http://pmj.sagepub.com/>

---

## Carbamazepine-responsive paroxysmal nausea and vomiting in a patient with meningeal carcinomatosis

Imke Strohscheer and Gian Domenico Borasio

*Palliat Med* 2006 20: 549

DOI: 10.1191/0269216306pm1161xx

The online version of this article can be found at:

<http://pmj.sagepub.com/content/20/5/549>

---

Published by:



<http://www.sagepublications.com>

**Additional services and information for *Palliative Medicine* can be found at:**

**Email Alerts:** <http://pmj.sagepub.com/cgi/alerts>

**Subscriptions:** <http://pmj.sagepub.com/subscriptions>

**Reprints:** <http://www.sagepub.com/journalsReprints.nav>

**Permissions:** <http://www.sagepub.com/journalsPermissions.nav>

**Citations:** <http://pmj.sagepub.com/content/20/5/549.refs.html>

>> [Version of Record](#) - Jul 1, 2006

[What is This?](#)

## Case Report

# Carbamazepine-responsive paroxysmal nausea and vomiting in a patient with meningeal carcinomatosis

**Imke Strohscheer** Section of Palliative Care, Medical University, Graz and **Gian Domenico Borasio** Interdisciplinary Center for Palliative Medicine, Ludwig-Maximilians-University, Munich

In neurology, paroxysmal syndromes are well-known, eg, as manifestations of multiple sclerosis. We report a patient with meningeal carcinomatosis, who presented with therapy-refractory nausea and vomiting. The clinical suspicion of a paroxysmal syndrome prompted a trial of carbamazepine, which resulted in complete cessation of the symptoms. In cancer patients with central nervous system (CNS) involvement and therapy-refractory symptoms with sudden onset, carbamazepine treatment should be considered. *Palliative Medicine* 2006; 20: 549–550

### Introduction

Therapy-refractory nausea and vomiting may result in unacceptable suffering in patients with advanced cancer. We report an unusual case of paroxysmal nausea and vomiting responding to anti-convulsant treatment in a patient with breast cancer. Paroxysmal syndromes are well-known in neurology, eg, as manifestations of multiple sclerosis. These syndromes present as sudden, short bouts of a specific symptom (eg, pain, vertigo), usually triggered by movement or external stimuli. The best known example is trigeminal neuralgia.<sup>1</sup> The literature reports a few cases of paroxysmal nausea and vomiting.<sup>2–4</sup> To our knowledge, this is the first reported case of a paroxysmal syndrome in a patient with meningeal carcinomatosis.

### Case history

A 39-year-old patient with metastatic breast cancer presented with nausea and vomiting, headache, photophobia and painful neck stiffness. A NMR of the brain showed diffuse dural enhancements and plaques (Figure 1). A spinal tap revealed malignant cells and increased protein levels. The diagnosis of meningeal carcinomatosis was made and intrathecal chemotherapy was started.

Address for correspondence: Dr Imke Strohscheer, Universitäre Palliativmedizinische Einrichtung, LKH-Universitätsklinikum Graz, Aunebruggerplatz 20, A-8036 Graz, Germany.  
E-mail: imke.strohscheer@klinikum-graz.at

Pain medication controlled the headache, but the patient still suffered from sudden, visually and movement-induced bouts of nausea and vomiting, which caused her to lie in bed with closed eyes for most of the time. These episodes were induced by almost every movement of the patient. Treatment with metoclopramide, 5-HT<sub>3</sub>-receptor-antagonists, dexamethasone and levopromazine failed completely. The diagnosis of a postural vertigo was excluded. The clinical suspicion of a paroxysmal syndrome prompted a trial of carbamazepine. Nausea and vomiting stopped immediately after a first dosage of 100 mg. Interruption of medication resulted in symptom recurrence on the next day. An electroencephalogram (EEG) showed intermittent paroxysmal excitations. We re-started the medication with carbamazepine 400 mg/day. This allowed the patient to leave the bed and eat without nausea and vomiting. Despite intrathecal chemotherapy, the patient's condition worsened and death ensued three weeks later, without recurrence of the paroxysmal syndrome.

### Discussion

We report an unusual, well-treatable clinical manifestation of meningeal carcinomatosis – paroxysmal nausea and vomiting. The level of suffering was high, because the patient had to lie immobile and close her eyes to suppress the symptoms.

Nausea and vomiting are associated with a chemoreceptor trigger zone in the area postrema and a vomiting centre, both located in the medulla oblongata. Common antiemetics, including serotonin antagonists, are usually



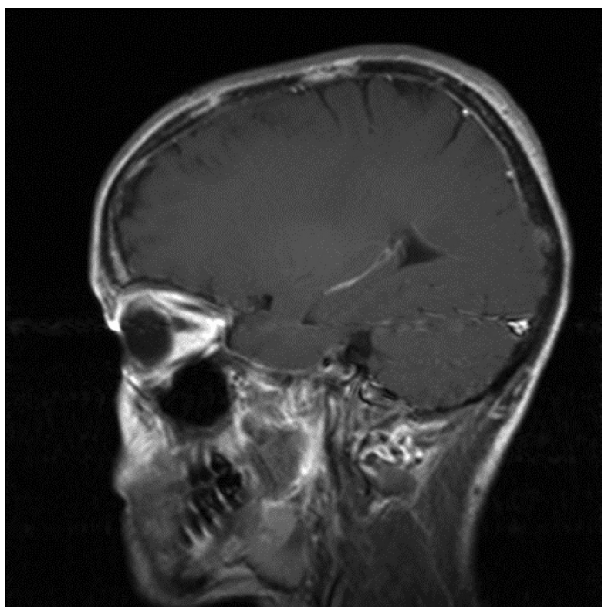

**Figure 1**

able to control nausea and vomiting in incurable cancer patients, but did not show any effect in our patient. The dramatic effect of the first application of carbamazepine, the recurrence of the symptoms after treatment interruption and the reproducible effect after re-administration of the drug confirmed the clinical diagnosis of a paroxysmal syndrome.

In central demyelinating disorders, paroxysmal syndromes are thought to be due to ephaptic (ie, non-synaptic) transmission of discharges between neighbouring axons within areas of demyelination. Brainstem-related paroxysms may present as paroxysmal dysarthria, ataxia, diplopia, tonic seizures, akinesia, sensory distur-

bances, or pains.<sup>4</sup> Visually-induced paroxysmal vomiting has been reported in multiple sclerosis.<sup>2</sup> Paroxysmal vomiting has also been described as a manifestation of temporal lobe epilepsy.<sup>5</sup> The exact pathophysiological mechanism leading to the paroxysmal syndrome in our patient is unclear, but was likely related to the meningeal carcinomatosis, which possibly caused local demyelination in the brainstem.

Carbamazepine is the drug of choice to suppress paroxysms and the response is usually dramatic.<sup>4</sup> Given the high frequency of central nervous system (CNS) involvement in tumour patients, currently, paroxysmal symptoms may be under-diagnosed. In this group of patients, therapy-refractory symptoms with sudden onset (pain, vomiting, vertigo and other unclear neurological symptoms) should prompt a treatment trial with carbamazepine.

## References

- 1 Love S, Coakham HB. Trigeminal neuralgia: pathology and pathogenesis. *Brain* 2001; **124**: 2347–60.
- 2 Khan OA, Sandoz GM, Olek MJ, Kuta AJ. Visually induced paroxysmal nausea and vomiting as presenting manifestation of multiple sclerosis. *J Neurol Neurosurg Psychiatry* 1995; **59**: 342–43.
- 3 Osterman PO, Westerberg CE. Paroxysmal attacks in multiple sclerosis. *Brain* 1975; **98**: 189–202.
- 4 Twomey JA, Espir LE. Paroxysmal symptoms as the first manifestations of multiple sclerosis. *J Neurol Neurosurg Psychiatry* 1980; **40**: 296–304.
- 5 Shukla GD, Mishra DN. Paroxysmal vomiting: an unusual manifestation of temporal lobe epilepsy. *J Ass Phys Ind* 1981; **29**: 669–70.