



Murdoch
UNIVERSITY

MURDOCH RESEARCH REPOSITORY

This is the author's final version of the work, as accepted for publication following peer review but without the publisher's layout or pagination.

The definitive version is available at

<http://dx.doi.org/10.1016/j.meegid.2012.04.022>

Hyndman, T., Marschang, R.E., Wellehan, J.F.X. and Nicholls, P.K. (2012) *Isolation and molecular identification of Sunshine virus, a novel paramyxovirus found in Australian snakes.* Infection, Genetics and Evolution, 12 (7). pp. 1436-1446.

<http://researchrepository.murdoch.edu.au/10552/>

Copyright: © 2012 Elsevier B.V.

It is posted here for your personal use. No further distribution is permitted.

Accepted Manuscript

Title: Sunshine virus in Australian pythons

Authors: Timothy H Hyndman, Cathy M Shilton, Robert J.T. Doneley, Philip K Nicholls

PII: S0378-1135(12)00415-4
DOI: doi:10.1016/j.vetmic.2012.07.030
Reference: VETMIC 5857

To appear in: *VETMIC*

Received date: 23-11-2011
Revised date: 12-7-2012
Accepted date: 19-7-2012



Please cite this article as: Hyndman, T.H., Shilton, C.M., Doneley, R.J.T., Nicholls, P.K., Sunshine virus in Australian pythons, *Veterinary Microbiology* (2010), doi:10.1016/j.vetmic.2012.07.030

This is a PDF file of an unedited manuscript that has been accepted for publication. As a service to our customers we are providing this early version of the manuscript. The manuscript will undergo copyediting, typesetting, and review of the resulting proof before it is published in its final form. Please note that during the production process errors may be discovered which could affect the content, and all legal disclaimers that apply to the journal pertain.

1 **Sunshine virus in Australian pythons**

2 Timothy H Hyndman^a, Cathy M Shilton^{b*}, Robert JT Doneley^c & Philip K
3 Nicholls^a

4 ^aSchool of Veterinary and Biomedical Sciences, Murdoch University,
5 Murdoch, Western Australia, 6150, Australia

6 ^bBerrimah Veterinary Laboratories, Northern Territory Government, GPO
7 Box 3000, Darwin, Northern Territory, 0801, Australia

8 ^cUQ Veterinary Medical Centre, School of Veterinary Science, University
9 of Queensland, Gatton, Queensland, 4343, Australia

10

11 *Corresponding author. Phone: +61 88 9992122. Fax: XXXXXXXX.

12 Email: cathy.shilton@nt.gov.au

13

14 Complete correspondence address: Berrimah Veterinary Laboratories,
15 Northern Territory Government, GPO Box 3000, Darwin, Northern
16 Territory, 0801, Australia

17

18 **Abstract**

19 Sunshine virus is a recently discovered novel paramyxovirus that is

20 associated with illness in snakes. It does not phylogenetically cluster

21 within either of the two currently-accepted paramyxoviral

22 subfamilies. It is therefore only distantly related to the only other

23 known genus of reptilian paramyxoviruses, *Ferlavirus*, which clusters

24 within the *Paramyxovirinae* subfamily. Clinical and diagnostic

25 aspects associated with Sunshine virus are as yet undescribed. The

26 objective of this paper was to report the clinical presentation, virus

27 isolation, PCR testing and pathology associated with Sunshine virus

28 infection. Clinical records and samples from naturally occurring

29 cases were obtained from two captive snake collections and the

30 archives of a veterinary diagnostic laboratory. The clinical signs that

31 are associated with Sunshine virus infection are localised to the

32 neurorespiratory systems or are non-specific (e.g. lethargy,

33 inappetence). Out of 15 snakes that were infected with Sunshine

34 virus (detected in any organ by either virus isolation or PCR), the

35 virus was isolated from four out of ten (4/10) sampled brains, 3/10
 36 sampled lungs and 2/7 pooled samples of kidney and liver. In these
 37 same 15 snakes, PCR was able to successfully detect Sunshine virus
 38 in fresh-frozen brain (11/11), kidney (7/8), lung (8/11) and liver
 39 (5/8); and various formalin-fixed paraffin-embedded tissues (7/8).
 40 During a natural outbreak of Sunshine virus in a collection of 32
 41 snakes, the virus could be detected in five out of 39 combined oral-
 42 cloacal swabs that were collected from 23 of these snakes over a
 43 105 day period. All snakes that were infected with Sunshine virus
 44 were negative for reovirus and ferlavirus by PCR. Snakes infected
 45 with Sunshine virus reliably exhibited hindbrain white matter
 46 spongiosis and gliosis with extension to the surrounding grey matter
 47 and neuronal necrosis evident in severe cases. Five out of eight
 48 infected snakes also exhibited mild bronchointerstitial pneumonia.
 49 Infection with Sunshine virus should be considered by veterinarians
 50 investigating disease outbreaks in snakes, particularly those that are
 51 associated with neurorespiratory disease.

52 **Keywords**

53 Reptile; snake; python; Sunshine virus; paramyxovirus; virus

54 **Introduction**

55 A range of pathogenic viruses have been detected in snakes
 56 throughout the world and for overviews of these viruses and their
 57 associated diseases, the interested reader is directed to the

58 excellent reviews by Wellehan and Johnson (2005), Jacobson (2007)
59 and Marschang (2011). Of the viruses that have been reported in
60 snakes, paramyxoviruses are particularly important since disease
61 outbreaks of significant morbidity and mortality have been detected
62 in Europe, USA and Brazil (Folsch and Leloup, 1976; Jacobson et al.,
63 1992; Kolesnikovas et al., 2006). Prior to the discovery of Sunshine
64 virus, all phylogenetically-characterised reptilian paramyxoviruses
65 had clustered within the recently-accepted paramyxoviral genus,
66 *Ferlavirus* (Marschang et al., 2009; ICTV, 2012). Australian native
67 species (eg. *Morelia* sp.) are present in herpetological collections all
68 over the world, and have been described as being afflicted with as
69 yet poorly described, possibly paramyxoviral neurological disease
70 (Boyer et al., 2000; Jacobson, 2005). In contrast to the rapidly-
71 expanding knowledge of snake virology that exists elsewhere in the
72 world, snake virology in Australia remains in its infancy.

73 For many years, Australian snakes, especially pythons from eastern
74 Australia, have presented to veterinarians with neurological and/or
75 respiratory disease (Rose et al., 2005). The diagnostic tests available
76 to these practitioners to investigate infectious aetiologies have been
77 limited and the cause of disease for many animals has remained
78 elusive. Information is limited to only a few reports containing
79 limited information.

80 Reovirus particles have been identified by electron microscopy in
81 the brains of Australian snakes with neurological dysfunction (Rose
82 et al., 2005).

83 In 1998, Carlisle-Nowak et al. reported on inclusion body disease
84 (IBD) in two Australian pythons. Diagnosis was based on clinical
85 signs and histopathological findings that were consistent with IBD.

86 Evidence for the presence of ferlaviruses in Australia is tenuous.
87 Serology from some captive snakes has been positive for ferlaviruses
88 but the details of testing are not provided (Rose et al., 2005).
89 Histopathology consistent with ferlaviruses has been briefly
90 described in snakes within Australia (Sullivan, 2005). However, there
91 are no reports concerning the isolation, visualisation by electron
92 microscopy, or molecular detection by PCR, of ferlavirus in an
93 Australian snake.

94 In 2008, an outbreak of neurorespiratory disease occurred in a
95 collection of 70 native Australian python species from the Sunshine
96 Coast of Queensland, Australia (approximately 100 kilometres north
97 of Brisbane). The entire collection was euthanased and samples
98 from 17 of these snakes were opportunistically-retrieved by the
99 attending veterinarian for virus isolation. A syncytium-forming virus
100 was isolated using viper heart cells (VH2) but a range of PCR primers
101 for the detection of ferlaviruses (genus-specific), paramyxoviruses
102 (family- and subfamily-specific) and reoviruses failed to identify this
103 isolate (Hyndman et al., 2012). Biochemical testing of this isolate
104 provided largely equivocal results due to the low viral titre ($TCID_{50} =$
105 $10^{2.75} \text{ mL}^{-1}$). As such, any haemagglutinating and/or neuraminidase
106 activity of this isolate could not be determined. Illumina® high-
107 throughput sequencing revealed this new virus to be a novel

108 paramyxovirus (GenBank accession number: JN192445) that was
 109 named Sunshine virus after the geographical origin of this first
 110 isolate. Phylogenetic analysis supported the assignment of Sunshine
 111 virus as a member of the family *Paramyxoviridae* but as being
 112 distinct from the two existing subfamilies: *Paramyxovirinae* and
 113 *Pneumovirinae*. The divergence between the attachment protein
 114 sequences of Sunshine virus and other paramyxoviruses, did not
 115 allow the nature of the Sunshine virus attachment protein (H, HN or
 116 G) to be determined by molecular methods.

117 This report expands the knowledge of Australian and international
 118 snake virology by describing the clinical signs, gross pathology,
 119 histological findings and the results of PCR testing associated with
 120 Sunshine virus infection.

121 **Materials and Methods**

122 **Sample Collection**

123 Samples that were analysed in this investigation came from three
 124 sources: two Australian captive collections and the archives of an
 125 Australian veterinary diagnostic laboratory.

126 **Collection 1**

127 In 2008, all the snakes (70 native Australian pythons from the
 128 genera *Aspidites*, *Morelia* and *Antaresia*) in a private collection were
 129 humanely euthanased in response to an outbreak of
 130 neurorespiratory disease. During the outbreak, but before
 131 destocking, two snakes died and a further 14 were displaying signs

132 of neurorespiratory disease (further historical details of the events
 133 leading up to destocking are presented in Supplementary Figure 1).
 134 In total, freshly frozen samples from 17 livers, kidneys and lungs, 16
 135 brains and 13 serum samples were collected from 17 snakes and
 136 submitted to Murdoch University for virus isolation and PCR testing.
 137 Snakes were selected for sample collection based on clinical signs
 138 and/or which snakes they had been in direct contact with.

139 **Collection 2**

140 In 2011, sporadic cases of neurological and other non-specific signs
 141 of disease occurred in a collection of 32 snakes (20 Australian
 142 pythons from the genera *Morelia* and *Antaresia*; four exotic boas;
 143 and eight Australian elapids). Cloacal and oral swabs were
 144 opportunistically sampled on multiple occasions from 23 of these
 145 snakes. In addition, from one snake that was euthanased, fresh
 146 samples of brain, liver, kidney and lung were collected. Samples
 147 were submitted to Murdoch University for PCR testing.

148 None of the eight venomous snakes from this collection (*Pseudechis*,
 149 the black snakes; *Oxyuranus*, the taipans; *Acanthophis*, the death
 150 adders; and *Notechis*, the tiger snakes) were showing overt signs of
 151 ill-health and for safety reasons, these snakes were not sampled.

152 For combined oral-cloacal swabs, a cotton-tipped applicator was
 153 pre-moistened in isotonic saline (or Hartmann's solution) and then
 154 the inside of the mouth (especially the glottis) and the cloaca were
 155 swabbed. Oral-only and cloacal-only swabs were also taken from a
 156 subset of the snakes. All swab tips were broken off into sterile

containers, submerged in isotonic saline (or Hartmann's solution) and then sent to Murdoch University for PCR testing. For all snakes that were PCR tested for Sunshine virus using swab samples, the combined oral-cloacal swab was tested first. If a snake tested positive, and individual swabs were available, the individual swabs were then tested to determine whether the oral-only and/or the cloacal-only swabs were positive.

Veterinary Diagnostic Laboratory

Archives of the Berrimah Veterinary Laboratories (BVL, Northern Territory, Australia) were searched for snake submissions that had histopathological evidence of neurological disease suggestive of a viral aetiology. In total, nine snakes from four collections met the inclusion criteria. Case records included historical and clinical data as well as details of the full necropsy that had been performed on each snake at the laboratory. Tissue sections that had been processed in standard fashion for histological examination and stained with haematoxylin and eosin were retrieved for review and a detailed description by one author (C.S.). In all snakes, organs examined histologically included representative sections of the brain (a parasagittal section starting from the anterior extent of the forebrain, variably including the olfactory bulbs, that extended posteriorly to the junction of the hindbrain with the spinal cord), lung, kidney, heart, stomach, and the small and large intestines. Additionally, sections of the liver, spleen and exocrine pancreas were also examined histologically in most snakes and a section of the cervical spinal cord was examined in two snakes. Paraffin blocks

183 were sent to Murdoch University where 10µm sections were cut and
184 collected into sterile microcentrifuge tubes for PCR testing. A new
185 microtome blade was used for the paraffin block(s) created from
186 each snake. Paraffin blocks for each snake contained brain and lung
187 plus a variety of other organs. Fresh frozen brain and/or lung were
188 available for virus isolation from five of these nine cases.

189 Formalin-fixed paraffin-embedded (FFPE) brain sections from six
190 snakes that had died from recent road trauma served as negative
191 controls. These sections were screened for paramyxovirus infection
192 (Sunshine virus and ferlavirus) by PCR and were also examined
193 histologically to help distinguish subtle neuropathology from normal
194 variation.

195 **Virus Isolation**

196 Fresh-frozen tissues were processed for virus isolation as previously
197 reported (Hyndman et al., 2012).

198 **Polymerase Chain Reaction**

199 Containers that contained swab tips immersed in either isotonic
200 saline or Hartmann's solution, were vigorously vortexed for at least
201 30 seconds and then a 200µL aliquot of the saline or Hartmann's
202 solution was used for nucleic acid extraction using the Purelink™
203 Viral RNA/DNA Mini Kit (Cat. No. 12280-050, Invitrogen, Victoria)
204 according to the manufacturer's instructions. Fresh-frozen tissues
205 were processed using the MELT™ Total Nucleic Acid Isolation
206 System (Cat. No. AM1983, Ambion, Texas) according to the
207 manufacturer's instructions. Total nucleic acid from both extraction

procedures was eluted into 30µL of elution buffer. 13.5µL of total nucleic acid was added to 1µL of random hexamers (100ng/µL) and 1µL of dNTPs (10mM) and incubated at 65°C for five minutes. 0.5µL of Superscript® III reverse transcriptase (200 units/µL, Cat. No. 18080-044, Invitrogen, Victoria) and 4µL of 5x buffer were then added to make a final volume of 20µL which was then incubated at 25°C for five minutes, 45°C for 45 minutes and 70°C for 15 minutes. For PCR amplification, 1µM (final concentration) of SunshineS2 (5'-TTCAAGGAGATAACCAGG) and SunshineAS1 (5'-ATTCAACATCTGGGGTC) (amplifies a 357 nucleotide segment of the viral polymerase gene), was added to 1µL of cDNA and then Platinum® PCR Supermix (Cat. No. 11306-016, Invitrogen, Victoria) was added to bring the final reaction volume to 20µL. Cycling conditions were as follows: 94°C x 2min, 40 x (94°C x 20s, 45°C x 45s, 72°C x 30s). PCR products were visualised using agarose gel electrophoresis and sequencing of appropriately-sized PCR products was accomplished using an AB3730xl DNA Analyser (Applied Biosystems, California) after PCR products were excised from agarose gels and purified using a Purelink™ Quick Gel Extraction Kit (Cat. No. K210012, Invitrogen, Victoria).

For formalin-fixed paraffin-embedded (FFPE) samples, total nucleic acid was recovered as per the methods described for fresh-frozen tissues, but with minor modification. Samples were first deparaffinised in two washes of xylene and then the xylene was cleared with two washes of ethanol. Next, deparaffinised tissues were digested overnight at 50°C in the digestion cocktail provided

234 with the Ambion kit. RNA was reverse transcribed into cDNA as per
 235 the methods described for fresh-frozen tissues. For PCR
 236 amplification, the primer pair, SunshineS1
 237 (5'GGAAAGGGAGGTCTATG) and SunshineAS1
 238 (5'ATTCAACATCTGGGGTC), was used for the detection of Sunshine
 239 virus because of the smaller amplicon that is produced (153
 240 nucleotides).
 241 An isolate of Sunshine virus (GenBank accession number: JN192445)
 242 served as a positive control for all Sunshine virus PCRs.
 243 At least one Sunshine virus PCR-positive sample from each Sunshine
 244 virus PCR-positive snake was tested for ferlavirus and reovirus. For
 245 ferlavirus PCR, the primer pair, ferlavirusqS2
 246 (5'GTTATGGCAAATCATGCTGCGATACCTTA) and ferlavirusqAS2
 247 (5'CTGATGGGAGATAATGCCTTGCCTTCAT) (amplifies a 149
 248 nucleotide segment of the polymerase (L) gene) (Hyndman et al.,
 249 2012) was used for FFPE material, while the primer set by Ahne
 250 (1999) (nested PCR that amplifies a 627 then 566 nucleotide
 251 segment of the L-gene) was used for swab and fresh-frozen tissue
 252 samples. For reovirus PCR, the hemi-nested primers 2334R/2090F
 253 and 2200R/2090F (amplifies a 292 then 162 nucleotide segment of
 254 the L1 genome segment) were used on sample types as previously
 255 described (Landolfi et al., 2010). An isolate of ferlavirus (American
 256 Type Culture Collection VR-1408) and *Nelson Bay orthoreovirus*
 257 (kindly donated by Professor Graham Wilcox, Murdoch University)
 258 served as positive controls.

259 **Results**

260 **Clinical Signs**

261 There were a variety of clinical signs in animals that were either PCR
 262 or virus isolation positive for Sunshine virus. Some infected animals
 263 displayed no overt signs of disease while for others, the clinical signs
 264 were neurological, neurorespiratory or non-specific (Tables 1 and 2).
 265 Neurological signs included head tremors, opisthotonus,
 266 incoordination, diminished righting reflexes, uncoordinated
 267 movement of the cranial and caudal body (Figure 1) and erratic
 268 mouth gaping. Respiratory signs included a mild discharge of clear
 269 viscous fluid from the mouth and dyspnoea. Non-specific signs
 270 included anorexia, stomatitis, weakness, lethargy, regurgitation and
 271 inappetence.

272 **Polymerase Chain Reaction and Virus Isolation**

273 Sunshine virus has been detected in fresh-frozen tissues (brain,
 274 kidney, lung and liver), formalin-fixed paraffin-embedded (FFPE)
 275 sections (various organs pooled), cloacal swabs, oral swabs and
 276 combined oral-cloacal swabs from three Australian python genera
 277 (Tables 1 and 2): *Antaresia*, *Aspidites* and *Morelia*.

278 From the fresh organ samples that were tested by PCR, Sunshine
 279 virus was detected most often in brain (11 out of 11 samples
 280 tested), followed by kidney (7/8), lung (8/11) and liver (5/8 for
 281 each). Similarly, for virus isolation, Sunshine virus was most often
 282 detected in samples of brain (4/10).

283 Of the 15 snakes that were positive for Sunshine virus by PCR *or*
284 virus isolation (Table 1), fresh-frozen samples from 11 snakes (all
285 seven from Collection 1 and all four from BVL Collection A) were
286 used for both PCR *and* virus isolation. From the samples that were
287 tested from these 11 snakes, a greater proportion of samples were
288 positive by PCR (23 out of 27 or 85%, pooling the results for liver and
289 kidney) than virus isolation (9 out of 27 or 33%).

290 Of the nine snakes that met the criteria to be included in the
291 veterinary diagnostic laboratory cases, Sunshine virus could not be
292 demonstrated by PCR in two snakes. These two cases were excluded
293 from further study. In one of these cases, there were no histological
294 abnormalities in the lungs although there were histological lesions in
295 the brain consistent with those associated with Sunshine virus
296 infection (detailed below). However, only paraffin-embedded brain
297 tissue was available for PCR testing, and the head, including the
298 brain, had been subjected to formalin containing 9% formic acid in
299 order to decalcify the skull prior to histological processing. A second
300 case that histologically had mild polioencephalomalacia involving
301 the forebrain, was also negative for Sunshine virus by PCR on FFPE
302 tissue. Neither ferlavirus nor reovirus could be detected by PCR in
303 any of the snakes included in Table 1. Neither Sunshine virus nor
304 ferlavirus could be detected by PCR in the six cases that were being
305 used as negative controls for the histological examination of
306 paramyxovirus-infected sections.

307 Combined oral-cloacal swab samples from snakes in Collection 2
 308 were opportunistically taken over a 105-day period and tested for
 309 Sunshine virus by PCR. Of the 39 combined oral-cloacal samples that
 310 were collected from 23 snakes, five swabs, from five different
 311 snakes, were positive for Sunshine virus (Table 2). In three of these
 312 five snakes, individual (cloacal-only and oral-only) swabs were also
 313 collected and when the combined swab was positive, the individual
 314 swabs were also positive. Of particular note are spotted pythons 3-5
 315 that tested positive for Sunshine virus, remained alive for the next
 316 sampling interval(s), and then tested negative (after which they
 317 were lost to follow-up). Spotted python 2 was symptomatic, tested
 318 negative on day 19, was later euthanased and organ samples were
 319 collected that tested positive (Table 1). The remaining 16 snakes in
 320 this collection that were tested, were asymptomatic and were only
 321 tested on days 45 and/or 105 (Supplementary Table 2). No sample
 322 from any of these snakes was positive for Sunshine virus.

323 Non-specific amplicons were produced occasionally when using the
 324 primer pair SunshineAS1-Sunshine S1 (153 nucleotide amplicon). On
 325 one occasion, a 167-nucleotide product was amplified and
 326 sequenced which was most closely related to an endonuclease from
 327 a lizard (*Anolis carolinensis*) (GenBank accession number:
 328 XM_003224137). Also with this primer pair, unsequenced amplicons
 329 that were approximately 400 and 900 nucleotides were often seen
 330 with organ sample total nucleic acid (DNA and RNA) templates that
 331 were negative for Sunshine virus. Non-specific amplicons have not
 332 been detected using the primer pairs SunshineAS2 (5'

CGGGATTCCCATAGAC)-SunshineS2 (230 nucleotides) or SunshineS2-SunshineAS1 (357 nucleotides). At least one appropriately-sized amplicon from each Sunshine virus PCR-positive snake was sequenced. In all cases (n=24), the amplicon was confirmed to be of Sunshine virus origin and single-base sequence variations were seen in two positions but both mutations were silent (see Supplementary Figure 2). No sequence variations were detected within a single collection.

Gross Pathology and Histology

Gross pathology and histology is reported only for snakes that were positive for Sunshine virus by either PCR or virus isolation.

All the Sunshine virus positive snakes from the veterinary diagnostic laboratory cases were in good to excellent body condition with moderately-sized to large coelomic fat bodies. Gross pathological findings were largely unremarkable and limited to mild or moderate pulmonary congestion and oedema in four snakes, and fibrinonecrotic exudate adherent to the oral mucosa in one snake.

The most consistent histological lesions of Sunshine virus positive snakes were in the brain. All cases exhibited mild to severe spongiosis of primarily the white matter of the hindbrain (Figures 2 and 3). In a minority of cases, the spongiosis also involved white matter tracts of the midbrain or the parenchyma of the cerebellum. In snakes with severe histological lesions, spongiosis and rarefaction of the parenchyma of the hindbrain extended the complete dorso-ventral height of the tissue and thus involved the intermingled grey

358 matter (Figure 3). In three of these severely affected snakes,
 359 neuronal chromatolysis or necrosis was evident in the hindbrain
 360 (Figure 3 inset). Mild to marked gliosis, composed of both
 361 astrocytosis and microgliosis, generally accompanied the spongiosis
 362 (Figures 2 and 3) and in four cases extended anteriorly to a lesser
 363 degree into the grey matter of the forebrain and olfactory bulb.
 364 Severely affected areas contained necrotic cell debris and low
 365 numbers of Gitter cells, primarily located in the meninges and
 366 surrounding parenchymal blood vessels. Lymphoplasmacytic
 367 perivascular cuffing and meningeal infiltration were prominent in
 368 only one snake. Axonal swellings and Wallerian degeneration were
 369 uncommon in the hindbrain. Intracytoplasmic eosinophilic or pale
 370 basophilic inclusion bodies were rarely observed in astrocytes,
 371 ependymal cells and the epithelium of the choroid plexus and in
 372 most cases deemed equivocal. The tinctorial properties of the
 373 inclusions tended to vary in the brain and in other tissues with the
 374 relative strength of the eosin or haematoxylin staining in the
 375 particular slide. In the two snakes in which cervical spinal cord was
 376 examined histologically, the tissue was normal in one snake while
 377 the other snake, which also had prominent hindbrain lesions,
 378 exhibited moderate spongiosis of the cervical white matter with
 379 accompanying Wallerian degeneration.

380 Five snakes exhibited changes indicative of mild to moderate
 381 bronchointerstitial pneumonia, variably including pulmonary septal
 382 and/or faveolar oedema or mild heterophil infiltration, mild to
 383 moderate hyperplasia, erosion or necrosis of the luminal respiratory

epithelium with associated patchy lymphoplasmacytic infiltration (Figure 4). One snake exhibited moderate diffuse type 2 pneumocyte hyperplasia. Rare equivocal intracytoplasmic inclusions were present in the respiratory epithelium, particularly in areas of eroded or necrotic epithelium. The most convincing possible viral inclusions were observed in the distal renal tubular system (primarily collecting ducts) in two snakes (Figure 5). In the five snakes in which spleen was examined, notable findings were mild to moderate lymphoid depletion in two snakes, marked lymphoid hyperplasia in one snake and a few small parenchymal heterophilic granulomas in another snake. All snakes exhibited a mild to moderate degree of macrovesicular vacuolation of hepatocyte cytoplasm (hepatic lipidosis, which is a common finding in captive snakes and considered incidental). Other miscellaneous histological findings were mild renal tubular degeneration or interstitial fibrosis in two snakes, mild to moderate colonic heterophil infiltration in two snakes and necrotising stomatitis in one snake. All other organs examined were histologically unremarkable.

Discussion

This report summarises the clinical signs, PCR results and pathological findings from the first clinical investigations of snakes infected with Sunshine virus.

Animals that were confirmed by PCR or virus isolation to be infected with Sunshine virus displayed a variety of clinical signs ranging from

no overt signs of disease to fulminant neurorespiratory disease with subsequent death. Non-specific clinical signs that are intermediate to these two extremes were also seen (e.g. weakness, lethargy and regurgitation). This suggests that the presence of neurorespiratory disease should alert the clinician to the possibility of Sunshine virus infection but also, the absence of clinical signs does not exclude the presence of this virus. These clinical findings are similar to a range of other primarily neurorespiratory diseases of snakes including ferlavirus, reovirus and inclusion body disease (reviewed by (Marschang and Chitty, 2004; Ritchie, 2006; Jacobson, 2007; Marschang, 2011)) and so these infections should also be considered in similarly-affected snakes.

Although this report is exploratory and is limited by a small number of samples that are PCR positive, our data support the recommendation that sampling the brain during a necropsy should form a priority sample during an investigation of suspected Sunshine virus infection. Similarly, our preliminary data suggest that (in order of preference) kidney, liver and lung samples may be useful when screening for this virus. There was little correlation between clinical signs (if any) and the organs that Sunshine virus was subsequently detected in by PCR so the data presented here suggests that clinical signs should not dictate sample selection. For example, we would still recommend testing the brain even in an animal without evidence of neurological clinical signs.

432 All of the serum samples that were PCR tested for Sunshine virus
 433 were negative, but considering the onset and duration of viraemia
 434 has not been determined, the significance of these results is
 435 undefined.

436 In our hands, PCR was able to positively detect Sunshine virus in
 437 pythons more often than virus isolation, therefore PCR is
 438 recommended for screening samples that may contain Sunshine
 439 virus. However, given that virus isolation does not rely on previously
 440 known sequence information, it continues to be an important tool
 441 of virus discovery. Two other papers have compared PCR to virus
 442 isolation in detecting reptilian paramyxoviruses. Both papers refer
 443 to the ferlaviruses. In a study by Kolesnikovas et al. (2006), using
 444 organ samples from three snakes infected with ferlavirus, both virus
 445 isolation (six positives out of seven samples) and PCR (three
 446 positives out of three samples) were able to detect infection in all
 447 three snakes. In a second study with a much larger data set, 203
 448 samples (organs, swabs and tracheal washes) from 102 snakes were
 449 tested for the presence of ferlaviruses by PCR and virus isolation
 450 (Papp et al., 2010). From these 102 snakes, at least one organ
 451 sample was either PCR- or virus isolation-positive in 16 snakes (in
 452 our data set, fresh-frozen organ samples from 11 snakes, that were
 453 tested by virus isolation *and* PCR, were positive by PCR *or* virus
 454 isolation). Of these 16 snakes tested by Papp et al. (2010), 36 out of
 455 51 organ samples were PCR-positive (70.6%) and three were positive
 456 by virus isolation ($3/51 = 5.9\%$). Of the 11 snakes from our data set,
 457 from which multiple samples were tested by both PCR and virus

isolation, 23 out of 27 organ samples (pooling the results of liver and kidney) were positive by PCR (85.2%) and nine were positive by virus isolation ($9/27 = 33.3\%$). There are several explanations for the differential rates of detection of virus using PCR and virus isolation between the Papp et al. (2010) study and ours, including: different paramyxoviruses were of interest, the organs that were sampled were not standardised and the PCR and virus isolation methods were not the same. Despite these limitations, PCR detected the reptilian paramyxovirus of interest far more reliably than virus isolation in both investigations.

With respect to the oral/cloacal sampling of live animals in Collection 2, spotted pythons 3 and 5 were PCR positive for Sunshine virus but both were asymptomatic at the time of sampling and were still alive and seemingly unaffected several months later. For this reason, a positive PCR result for Sunshine virus should not always be seen as a prelude to imminent death.

The diamond python and spotted python 2 that were exhibiting neurological signs from Collection 2 both initially tested negative for Sunshine virus by PCR yet later testing on both animals was positive. This suggests that repeatedly testing animals for Sunshine virus may be helpful in identifying infected snakes.

There is not yet enough data to provide an estimate for the shedding duration of Sunshine virus. The interval between a positive and a negative PCR result for spotted python 3 was 26 days and for spotted pythons 4 and 5, the interval was 60 days. In all three cases,

483 the first PCR test result was positive so the start of viral shedding
484 cannot be determined. The shedding duration of another
485 paramyxovirus of snakes, ferlavirus, might extend for several
486 months (Lloyd and Flanagan, 1991) but for paramyxoviruses in
487 other species, the shedding periods are usually brief (Lamb and
488 Parks, 2007; Aldous et al., 2010; Dortmans et al., 2011; MacLachlan
489 and Dubovi, 2011). Experimentally transmitting Sunshine virus could
490 provide further insight into viral shedding dynamics.

491 Where a combined oral-cloacal swab was positive for Sunshine virus
492 by PCR and oral-only and cloacal-only swabs were available (n=3),
493 both the oral-only and cloacal-only swabs also tested positively. This
494 suggests that the mouth, the cloaca, or both sites combined, are all
495 appropriate areas to sample. This is limited by a small number of
496 cases and future work, in particular quantitative PCR, may provide
497 different conclusions.

498 In collection 2 there were also eight asymptomatic venomous
499 snakes that were not sampled, so the susceptibility of these genera
500 to Sunshine virus is unknown. Therefore, at this time, the range of
501 host species that are susceptible to Sunshine virus cannot be
502 reported beyond three genera of pythons: *Antaresia*, *Aspidites* and
503 *Morelia*.

504 Published descriptions of the brain pathology associated with
505 previously described paramyxoviruses in snakes are limited, with
506 most publications focusing on the lung pathology since respiratory
507 signs typically predominate in the infections (Jacobson et al., 1981;

508 Jacobson et al., 1997; Kolesnikovas et al., 2006; Jacobson, 2007).
 509 However, in the few publications where the brain histology is
 510 reported, lesions are variably described as absent, ballooning
 511 degeneration and demyelination of the brainstem, degeneration of
 512 axon fibers, gliosis, lymphohistiocytic meningoencephalitis, neuronal
 513 degeneration and few eosinophilic intracytoplasmic inclusions in
 514 glial cells (Jacobson et al., 1980; Jacobson et al., 1992; West et al.,
 515 2001). Thus the brain lesions seen in these cases associated with
 516 Sunshine virus infection include many of the histological features of
 517 other paramyxoviral infections in snakes. Further studies may show
 518 that the severe lesions predominantly affecting the hindbrain are
 519 unique features of Sunshine virus infection. From a comparative
 520 pathology standpoint it is notable how similar the brain lesions
 521 associated with Sunshine virus infection are to those due to canine
 522 distemper virus in which the brainstem is frequently the most
 523 severely affected region and white matter lesions of spongiosis
 524 (intramyelinic oedema) may predominate early in the infection with
 525 eventual development of nonsuppurative inflammation,
 526 demyelination and the presence of Gitter cells (Summers et al.,
 527 1995; Caswell and Williams, 2007; Zachary, 2007).
 528 The respiratory lesions in snake paramyxovirus infections and canine
 529 distemper virus are described as bronchointerstitial pneumonia with
 530 hyperplasia of type 2 pneumocytes and variable
 531 neutrophilic/heterophilic and/or lymphocytic infiltrates, commonly
 532 with superimposed secondary bacterial bronchopneumonia
 533 (Jacobson et al., 1992; Jacobson et al., 1997; Kolesnikovas et al.,

534 2006; Caswell and Williams, 2007; MacLachlan and Dubovi, 2011).
 535 In the present cases of Sunshine virus, bronchointerstitial
 536 pneumonia was present in most cases although lesions were fairly
 537 mild, suggesting that Sunshine virus may be relatively less
 538 pneumotropic and more neurotropic compared to these other
 539 paramyxoviruses. Paramyxovirus infections may result in
 540 intracytoplasmic or intranuclear eosinophilic inclusions bodies in
 541 neurons, glial cells and a variety of epithelia, notably those of the
 542 respiratory and urinary systems (Caswell and Williams 2007,
 543 MacLachlan and Dubovy 2011, West et al 2001). In only a few cases
 544 of Sunshine virus infection were possible intracytoplasmic
 545 eosinophilic inclusions seen in the glial cells and respiratory
 546 epithelium, and those were considered equivocal since they
 547 occurred in areas of severe inflammation and could have
 548 represented fragments of necrotic cells or tissue, rather than viral
 549 inclusions. The most distinct intracytoplasmic inclusions seen in
 550 these Sunshine virus cases were in the otherwise normal renal distal
 551 tubule and collecting duct epithelia. Future work should include
 552 transmission electron microscopy of the inclusions seen in Sunshine
 553 virus, to determine if they are of viral origin.
 554 Along with paramyxoviral infection, inclusion body disease (IBD) is
 555 another infectious disease of snakes that is capable of causing
 556 neurological signs (Schumacher et al., 1994; Jacobson et al., 2001;
 557 Vancraeynest et al., 2006; Jacobson, 2007; Chang and Jacobson,
 558 2010). Neurohistopathology associated with this syndrome includes
 559 diffuse spongiosis, demyelination, neuronal degeneration, gliosis

560 and nonsuppurative or lymphoplasmacytic meningoencephalitis
561 (Schumacher et al., 1994; Carlisle-Nowak et al., 1998; Jacobson et
562 al., 2001; Vancraeynest et al., 2006). The histopathology associated
563 with Sunshine virus infection overlaps somewhat with that
564 associated with IBD. However, in most cases of IBD, bright
565 eosinophilic intracytoplasmic inclusions are readily appreciable
566 within neurons and in abundance in epithelial cells in a variety of
567 tissues (Schumacher et al., 1994; Carlisle-Nowak et al., 1998; Chang
568 and Jacobson, 2010), a feature that was not present in the Sunshine
569 virus cases detailed here.

570 Reoviruses have been either identified by electron microscopy or
571 isolated from various snakes, some with clinical signs of neurological
572 dysfunction (Ahne et al., 1987; Vieler et al., 1994; Rose et al., 2005;
573 Abbas et al., 2011). Unfortunately, the brain was not examined
574 histologically in these reports, therefore any neuropathology that is
575 associated with reovirus infection remains undescribed. Finally, an
576 intranuclear inclusion disorder has been described in *Morelia* sp.
577 that was associated with writhing and bloating (Boyer et al 2000).
578 Electron microscopy of the brain revealed accumulations of particles
579 that resembled retroviruses. However, the defining histological
580 lesion in this syndrome was abundant prominent eosinophilic or
581 amphophilic intranuclear inclusion bodies in glial cells in the brain
582 (described in (Boyer et al., 2000) and images reproduced in (Ritchie,
583 2006)), inconsistent with the rare, equivocal intracytoplasmic
584 inclusions in glial cells in these Sunshine virus cases.

585 We recommend three future areas of research that may enhance
586 the understanding of the disease that is associated with Sunshine
587 virus.

588 Firstly, investigations should be pursued that might help determine
589 if Sunshine virus has a causative relationship with disease. Although
590 the histopathological findings reported here are consistent with
591 paramyxoviral pathology and are explanatory for the clinical signs
592 seen, a causative link between infection and disease has not yet
593 been investigated through immunohistochemistry, *in situ*
594 hybridisation or a transmission study.

595 Secondly, the non-degenerate primer sets described in this report
596 should be reviewed. This is particularly important considering the
597 minimal sequence variation that has been identified in the
598 sequenced amplicons to date. Although the minimal sequence
599 variation may be explained by the highly conserved part of the
600 paramyxoviral genome (the polymerase gene, (Kurath et al., 2004))
601 that was amplified, the ability of these primers to detect different
602 strains of Sunshine virus has not been demonstrated and so the
603 application of these primers for diagnostic use may be limited.
604 Degenerate and/or (hemi)nested primer sets may improve the
605 detection capabilities for Sunshine virus possibly revealing closely
606 related viruses.

607 Lastly, the screening of animals may be improved by testing that is
608 capable of detecting an immune response to infection. Humoral
609 assays (e.g. haemagglutination inhibition and virus neutralisation)

610 are already available at a selection of diagnostic laboratories for
611 other reptilian viruses (Heard et al., 2004) and antibody testing
612 could assist the veterinarian's decision making process concerning
613 the healthcare of these animals.

614 **Conclusion**

615 Sunshine virus is a recently discovered novel paramyxovirus of
616 Australian pythons. This paper presents data based on opportunistic
617 testing on a limited number of naturally-infected snakes from
618 multiple collections. Within this framework, the following
619 preliminary conclusions can be made regarding snakes infected with
620 Sunshine virus: some snakes do not display any clinical signs of
621 disease while for others, the signs are non-specific and/or localised
622 to the neurorespiratory systems. Gross pathology is often
623 unremarkable. The most reliable histopathological finding is
624 spongiosis of primarily the white matter of the hindbrain. Given that
625 there is still much to be discovered regarding the pathogenesis and
626 infection dynamics of Sunshine virus, at necropsy, the investigation
627 should involve histopathological examination in conjunction with
628 PCR testing. PCR testing seems to be more rewarding on tissues
629 than oral/cloacal swabs. Our results suggest that (in order of
630 preference) the brain, kidney, lung and liver are all priority necropsy
631 samples but there is currently no data on other tissue samples and
632 therefore all tissues should be sampled until supported
633 recommendations suggest otherwise. In live animals, there appears
634 to be benefit in testing swabs by PCR on more than one occasion.

635 Detecting Sunshine virus by PCR on a swab sample should not be
636 seen as a prelude to imminent death but the value of an individual
637 that is possibly shedding virus should be weighed up against the
638 value of a collection.

639 Acknowledgements

640 The authors would like to acknowledge Dr Danny Brown who
641 provided valuable samples for us to investigate, Dr Stephen Cutter
642 for providing case material and for sharing his knowledge about
643 snake viral diseases, Dr Helen Owen (UQ Gatton, Veterinary Science
644 Diagnostic Services) for her input into the pathology of this disease,
645 and Dr Rachel Marschang for providing valuable feedback on this
646 manuscript.

647 References

- 648 Abbas, M.D., Marschang, R.E., Schmidt, V., Kasper, A., Papp, T.,
649 2011, A unique novel reptilian paramyxovirus, four
650 atadenovirus types and a reovirus identified in a concurrent
651 infection of a corn snake (*Pantherophis guttatus*) collection
652 in Germany. *Vet Microbiol* 150, 70-79.
- 653 Ahne, W., Batts, W.N., Kurath, G., Winton, J.R., 1999, Comparative
654 Sequence Analyses of Sixteen Reptilian Paramyxoviruses.
655 *Virus Res* 63, 65-74.
- 656 Ahne, W., Thomsen, I., Winton, J., 1987, Isolation of a Reovirus from
657 the Snake, *Python regius*. *Archives of Virology* 94, 135-139.
- 658 Aldous, E.W., Seekings, J.M., McNally, A., Nili, H., Fuller, C.M., Irvine,
659 R.M., Alexander, D.J., Brown, I.H., 2010, Infection dynamics
660 of highly pathogenic avian influenza and virulent avian
661 paramyxovirus type 1 viruses in chickens, turkeys and ducks.
662 *Avian Pathol* 39, 265-273.
- 663 Boyer, T.H., Garner, M.M., Jacobson, E.R., 2000, Intranuclear
664 Inclusion Disorder in *Morelia* spp. Proceedings of the 7th
665 Annual Conference of the Association Reptilian and
666 Amphibian Veterinarians, 93-95.
- 667 Carlisle-Nowak, M.S., Sullivan, N., Carrigan, M., Knight, C., Ryan, C.,
668 Jacobson, E.R., 1998, Inclusion Body Disease in Two Captive

- 669 Australian pythons (*Morelia spilota variegata* and *Morelia*
670 *spilota spilota*). Australian Veterinary Journal 76, 98-100.
- 671 Caswell, J., Williams, K.J., 2007, Respiratory System, In: Maxie, M.G.
672 (Ed.) Jubb, Kennedy, and Palmer's Pathology of Domestic
673 Animals. Saunders Elsevier, Philadelphia, PA, pp. 523-653.
- 674 Chang, L.W., Jacobson, E.R., 2010, Inclusion Body Disease, A
675 Worldwide Infectious Disease of Boid Snakes: A Review.
676 Journal of Exotic Pet Medicine 19, 216-225.
- 677 Dortmans, J.C., Koch, G., Rottier, P.J., Peeters, B.P., 2011, A
678 comparative infection study of pigeon and avian
679 paramyxovirus type 1 viruses in pigeons: evaluation of
680 clinical signs, virus shedding and seroconversion. Avian
681 Pathol 40, 125-130.
- 682 Folsch, D.W., Leloup, P., 1976, [Fatal endemic infection in a
683 serpentarium. Diagnosis, treatment and preventive
684 measures]. Tierarztl Prax 4, 527-536.
- 685 Heard, D., Harr, K., Wellehan, J., 2004, Diagnostic Sampling and
686 Laboratory Tests, In: BSAVA Manual of Reptiles. British
687 Small Animal Veterinary Association, Gloucester, pp. 71-86.
- 688 Hyndman, T.H., Marschang, R.E., Wellehan, J.F., Jr., Nicholls, P.K.,
689 2012, Isolation and molecular identification of Sunshine
690 virus, a novel paramyxovirus found in Australian snakes.
691 Infect Genet Evol 12, 1436-1446.
- 692 ICTV 2012. Virus Taxonomy: 2011 Release (International Committee
693 on Taxonomy of Viruses).
- 694 Jacobson, E., Gaskin, J.M., Page, D., Iverson, W.O., Johnson, J.W.,
695 1981, Illness Associated with Paramyxo-like Virus Infection
696 in a Zoologic Collection of Snakes. J Am Vet Med Assoc 179,
697 1227-1230.
- 698 Jacobson, E.R., 2005, Ophidian Paramyxovirus and Inclusion Body
699 Disease of Boid Snakes: Experiences from the United States.
700 Wildlife Disease Association International Conference, Cairns
701 2005, 215-216.
- 702 Jacobson, E.R., 2007, Viruses and Viral Diseases of Reptiles, In:
703 Infectious Diseases and Pathology of Reptiles. Taylor &
704 Francis Group, LLC, Florida, pp. 395-460.
- 705 Jacobson, E.R., Adams, H.P., Geisbert, T.W., Tucker, S.J., Hall, B.J.,
706 Homer, B.L., 1997, Pulmonary Lesions in Experimental
707 Ophidian Paramyxovirus Pneumonia of Aruba Island
708 Rattlesnakes, *Crotalus unicolor*. Veterinary Pathology 34,
709 450-459.
- 710 Jacobson, E.R., Gaskin, J.M., Simpson, C.F., Terrell, T.G., 1980,
711 Paramyxo-like Virus Infection in a Rock Rattlesnake. J Am
712 Vet Med Assoc 177, 796-799.
- 713 Jacobson, E.R., Gaskin, J.M., Wells, S., Bowler, K., Schumacher, J.,
714 1992, Epizootic of Ophidian Paramyxovirus in a Zoological
715 Collection: Pathological, Microbiological, and Serological
716 Findings. Journal of Zoo and Wildlife Medicine 23, 318-327.
- 717 Jacobson, E.R., Oros, J., Tucker, S.J., Pollock, D.P., Kelley, K.L., Munn,
718 R.J., Lock, B.A., Mergia, A., Yamamoto, J.K., 2001, Partial
719 Characterisation of Retroviruses from Boid Snakes with

- 720 Inclusion Body Disease. American Journal of Veterinary
721 Research 62, 217-224.
- 722 Kolesnikovas, C.K.M., Grego, K.F., Rameh de Albuquerque, L.C.,
723 Jacobson, E.R., Monezi, T.A., Mehnert, D.U., Catao-Dias, J.L.,
724 2006, Ophidian Paramyxovirus in Brazilian Vipers (*Bothrops*
725 *alternatus*). Vet Rec 159, 390-392.
- 726 Kurath, G., Batts, W.N., Ahne, W., Winton, J.R., 2004, Complete
727 Genome Sequence of Fer-de-Lance Virus Reveals a Novel
728 Gene in Reptilian Paramyxoviruses. Journal of Virology 78,
729 2045-2056.
- 730 Lamb, R.A., Parks, G.D., 2007, Paramyxoviridae: The Viruses and
731 Their Replication, In: Field's Virology. Lippincott, Williams &
732 Wilkins, a Wolters Kluwer Business, Philadelphia, pp. 1449-
733 1496.
- 734 Landolfi, J.A., Terio, K.A., Kinsel, M.J., Langan, J., Zachariah, T.T.,
735 Childress, A.L., Wellehan, J.F., Jr., 2010, Orthoreovirus
736 infection and concurrent cryptosporidiosis in rough green
737 snakes (*Opheodrys aestivus*): pathology and identification of
738 a novel orthoreovirus strain via polymerase chain reaction
739 and sequencing. J Vet Diagn Invest 22, 37-43.
- 740 Lloyd, M.L., Flanagan, J., 1991, Recent Developments in Ophidian
741 Paramyxovirus Research and Recommendations on Control.
742 Proceedings of the American Association of Zoo
743 Veterinarians, 148-153.
- 744 MacLachlan, N.J., Dubovi, E.J., 2011, Paramyxoviridae, In:
745 MacLachlan, N.J., Dubovi, E.J. (Eds.) Fenner's Veterinary
746 Virology. Elsevier, Inc., London, pp. 299-325.
- 747 Marschang, R.E., 2011, Viruses Infecting Reptiles. Viruses 3, 2087-
748 2126.
- 749 Marschang, R.E., Chitty, J., 2004, Infectious Diseases, In: BSAVA
750 Manual of Reptiles. British Small Animal Veterinary
751 Association, Gloucester, pp. 330-345.
- 752 Marschang, R.E., Papp, T., Frost, J.W., 2009, Comparison of
753 paramyxovirus isolates from snakes, lizards and a tortoise.
754 Virus Res 144, 272-279.
- 755 Papp, T., Pees, M., Schmidt, V., Marschang, R.E., 2010, RT-PCR
756 diagnosis followed by sequence characterization of
757 paramyxoviruses in clinical samples from snakes reveals
758 concurrent infections within populations and/or individuals.
759 Vet Microbiol 144, 466-472.
- 760 Ritchie, B., 2006, Virology, In: Medicine and Surgery of Reptiles.
761 Elsevier, St. Louis, pp. 391-417.
- 762 Rose, K., Montali, R.J., Ross, T., Srivastava, M., Rasko, J., Bailey, C.,
763 Woods, R., 2005, Investigations into Snake Viral Diseases in
764 Australia. Wildlife Disease Association International
765 Conference, Cairns 2005, 213-214.
- 766 Schumacher, J., Jacobson, E.R., Homer, B.L., Gaskin, J.M., 1994,
767 Inclusion Body Disease in Boid Snakes. Journal of Zoo and
768 Wildlife Medicine 25, 511-524.

- 769 Sullivan, N., 2005. Pathology of Ophidian Paramyxovirus (OPMV)
770 Infection. In: Australian Society for Veterinary Pathology
771 Annual Conference, Cairns, p. 19.
- 772 Summers, B.A., Cummings, J.F., de Lahunta, A., 1995, Inflammatory
773 Diseases of the Central Nervous System, In: Summers, B.A.,
774 Cummings, J.F., de Lahunta, A. (Eds.) Veterinary
775 Neuropathology. Mosby-Year Book, Inc., St. Louis, MO, pp.
776 95-188.
- 777 Vancraeynest, D., Pasmans, F., Martel, A., Chiers, K., Meulemans, G.,
778 Mast, J., Zwart, P., Ducatelle, R., 2006, Inclusion body
779 disease in snakes: a review and description of three cases in
780 boa constrictors in Belgium. Veterinary Record 158, 757-
781 761.
- 782 Vieler, E., Baumgartner, W., Herbst, W., Kohler, G., 1994,
783 Characterization of a reovirus isolate from a rattlesnake,
784 *Crotalus viridis*, with neurological dysfunction. Archives of
785 Virology 138, 341-344.
- 786 Wellehan, J.F., Johnson, A.J., 2005, Reptile virology. The veterinary
787 clinics of North America. Exotic animal practice 8, 27.
- 788 West, G., Garner, M., Raymond, J., Latimer, K.S., Nordhausen, R.,
789 2001, Meningoencephalitis in a Boelen's Python (*Morelia*
790 *boeleni*) Associated with Paramyxovirus Infection. Journal of
791 Zoo and Wildlife Medicine 32, 360-365.
- 792 Zachary, J.F., 2007, Nervous System, In: McGavin, M.D., Zachary, J.F.
793 (Eds.) Pathologic Basis of Veterinary Disease. Mosby-
794 Elsevier, St. Louis, MO, pp. 833-971.
- 795
- 796

797 **Tables**

798 **Table 1.** PCR and virus isolation results from snakes that were positive for Sunshine virus by either test. Positive virus isolation was defined by characteristic
 799 cytopathic effect (large syncytium with minimal cell lysis). - = negative. + = positive. n.s. = not sampled. n.t. = not tested. BVL = Berrimah Veterinary
 800 Laboratory. * = PCR performed on pooled formalin-fixed paraffin-embedded (FFPE) organs that included at least brain and lung. Unless otherwise stated,
 801 all organ samples were fresh or freshly-frozen. All snakes were euthanased on either humane grounds or as part of a disease investigation being undertaken
 802 by the attending veterinarian. Information on exposure and mating among snakes relates to additional historical information on the snake collection
 803 provided in Supplementary Table 1.

Species, Sex	Sample origin	Clinical History	Polymerase Chain Reaction (PCR)						Virus Isolation		
			Brain	Lung	Liver	Kidney	Serum	Various FFPE organs*	Brain	Lung	Kidney-Liver
Jungle carpet python 1, male (<i>Morelia spilota cheynei</i>)	Collection 1	Clinical respiratory disease. Mated to jungle carpet pythons 7 and 10.	+	-	-	+	-	+	-	-	-
Jungle carpet python 2, female	Collection 1	Slight head tremor. Mated to jungle carpet python 6	+	+	+	+	n.s.	n.t.	-	-	-
Jungle carpet python 3, female	Collection 1	Slight head tremor. Mated to jungle carpet python 6	+	+	+	+	-	n.t.	-	-	-
Jungle carpet python 4, female	Collection 1	Subtle neurological signs. Shared enclosure with snake that died acutely. Mated to jungle carpet python 5	+	-	+	+	-	n.t.	+	-	+
Black-headed python 1, female (<i>Aspidites melanocephalus</i>)	Collection 1	Low grade respiratory disease and stomatitis. Shared enclosure with two snakes (one after the other) that died acutely	+	+	+	+	-	n.t.	+	+	+

Black-headed python 2, male	Collection 1	Asymptomatic. Mated to snake that later died acutely	+	-	-	-	-	n.t.	-	-	-
Woma python 1, female (<i>Aspidites ramsayi</i>)	Collection 1	Chronic respiratory signs and periods of neurological dullness. Mated to woma python 3	+	+	+	+	-	n.t.	-	-	-
Spotted python 2, sex unknown (<i>Antaresia maculosa</i>)	Collection 2	Weakness and lack of coordination	+	+	-	+	n.s.	n.s.	n.t.	n.t.	n.t.
Jungle carpet python 1, male	BVL Collection A	Several snakes from collection A showed dysecdysis, anorexia, neurological signs, death over several weeks. This snake was euthanased while still relatively active	+	+	n.s.	n.s.	n.s.	+	+	+	n.s.
Jungle carpet python 2, male	BVL Collection A	Died naturally	+	+	n.s.	n.s.	n.s.	-	-	+	n.s.
Jungle carpet python 3, female	BVL Collection A	Moribund	+	n.s.	n.s.	n.s.	n.s.	+	+	n.s.	n.s.
Carpet python, male (<i>Morelia spilota</i>)	BVL Collection A	Neurological signs and dyspnoea	n.s.	+	n.s.	n.s.	n.s.	+	n.s.	-	n.s.
Carpet python 1, male	BVL Collection B	Neurological signs	n.s.	n.s.	n.s.	n.s.	n.s.	+	n.s.	n.s.	n.s.
Carpet python 2, male	BVL Collection B	Delayed righting reflex, incoordination, gaping mouth	n.s.	n.s.	n.s.	n.s.	n.s.	+	n.s.	n.s.	n.s.
Carpet python 3, male	BVL Collection B	Opisthotonus, loss of righting reflex, anorexia of 2-3 months duration	n.s.	n.s.	n.s.	n.s.	n.s.	+	n.s.	n.s.	n.s.
Total positive / total samples tested			11/11	8/11	5/8	7/8	0/6	7/8	4/10	3/10	2/7

804

805 **Table 2.** PCR results of combined oral-cloacal swabs from Collection 2 taken over a 105-day period. Only snakes that died or were positive for Sunshine virus
 806 by PCR are presented. - = negative. + = positive. n.s. = not sampled. * = dead prior to this sampling date. a = organ samples not retrieved for further testing.
 807 b = organ samples retrieved for further testing and results presented in Table 1. # = separate cloacal-only and oral-only swabs were also PCR positive. n/a =
 808 not applicable.

Species	Clinical History	day 0	day 19	day 45	day 105
Spotted python 1 (<i>Antaresia maculosa</i>)	Asymptomatic	-	n.s.	deceased ^{*a}	n/a
Diamond python (<i>Morelia spilota spilota</i>)	Weakness, regurgitation, decreased righting reflex	-	+	deceased ^{*a}	n/a
Spotted python 2	Weakness, lack of coordination	n.s.	-	euthanased ^{*b}	n/a
Spotted python 3	Asymptomatic	n.s.	+	-	-
Spotted python 4	Weakness	n.s.	n.s.	+ [#]	-
Spotted python 5	Asymptomatic	n.s.	n.s.	+ [#]	-
Coastal carpet python 1 (<i>Morelia spilota mcdowelli</i>)	Weakness, lethargy, inappetence	n.s.	n.s.	+ [#]	n.s.

809

810

811 **Figure Captions**

812 **Figure 1.** Neurological signs in two Australian snakes. Both snakes
 813 were later confirmed to be infected with Sunshine virus by PCR
 814 (unpublished). **Above:** Diamond python (*Morelia spilota spilota*)
 815 with diminished righting reflex and abnormal rigidity of caudal half
 816 of body. **Below:** Centralian carpet python (*Morelia bredli*) with
 817 abnormal posture. Photos courtesy of Robyn Kollbaum.

818 **Figure 2.** Dorsal hindbrain, Berrimah Veterinary Laboratories,
 819 Collection A, jungle carpet python 1. Moderate patchy spongiosis
 820 involving primarily the white matter of the hindbrain (HB) and to a
 821 mild degree, the granular layer of the cerebellum (CB). Note mild
 822 degree of associated gliosis and lack of inflammatory cellular
 823 infiltrate in the meninges (M). CP= choroid plexus in the fourth
 824 ventricle. Haematoxylin and eosin stain. Bar = 200 µm.

825 **Figure 3.** Brainstem, Berrimah Veterinary Laboratories, Collection B,
 826 carpet python 2. Severe spongiosis involving the complete
 827 dorsoventral height of the hindbrain (HB) with relative sparing of
 828 the cerebellum (CB), midbrain (MB, including optic tectum (OT)),
 829 cranial extent of the spinal cord (SP) and caudal extent of the
 830 forebrain (FB). The rectangle outlines the area of the inset in which
 831 moderate gliosis and neuronal necrosis (arrowheads) are evident.
 832 Haematoxylin and eosin stain. Main bar = 500 µm. Inset bar = 50
 833 µm.

834 **Figure 4.** Lung, Berrimah Veterinary Laboratories, Collection A,
835 carpet python. Mild hyperplasia and jumbling of the luminal
836 respiratory epithelium (LRE) with scattered necrotic cells and
837 associated moderate lymphoplasmacytic infiltration. Generalised
838 moderate vascular congestion and mild septal (S) oedema. The few
839 red blood cells in the air spaces (faveolae) between septae are
840 interpreted as post-mortem artefact rather than pre-mortem
841 haemorrhage. Haematoxylin and eosin stain. Bar = 50 μ m.

842 **Figure 5.** Renal collecting duct, Berrimah Veterinary Laboratories,
843 Collection A, jungle carpet python 3. Basophilic intracytoplasmic
844 inclusion bodies in epithelial cells (arrows). Haematoxylin and eosin
845 stain. Bar = 10 μ m.

Figure 1 above



Figure 1 below



Figure 2 colour

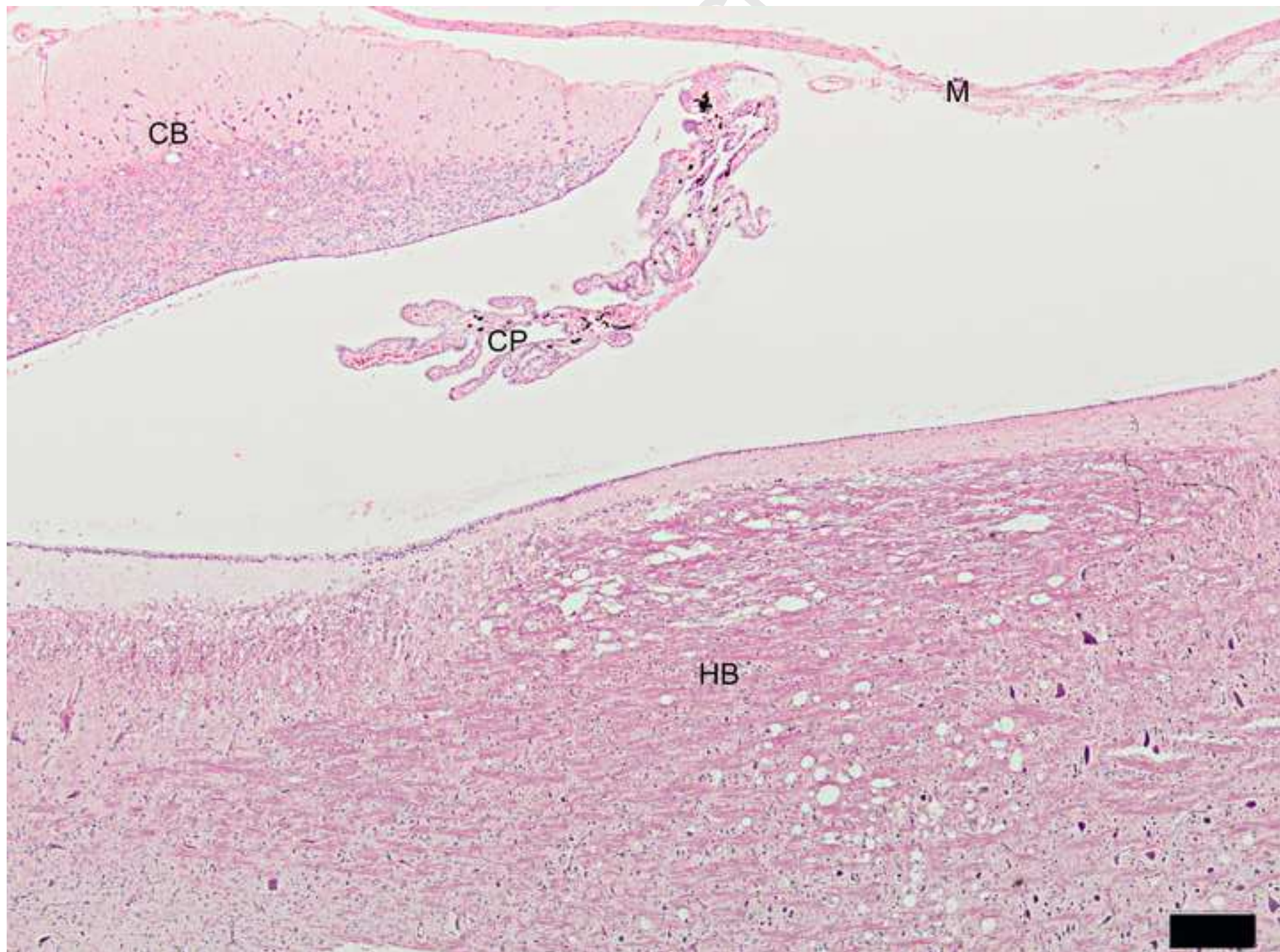

Figure 3 colour

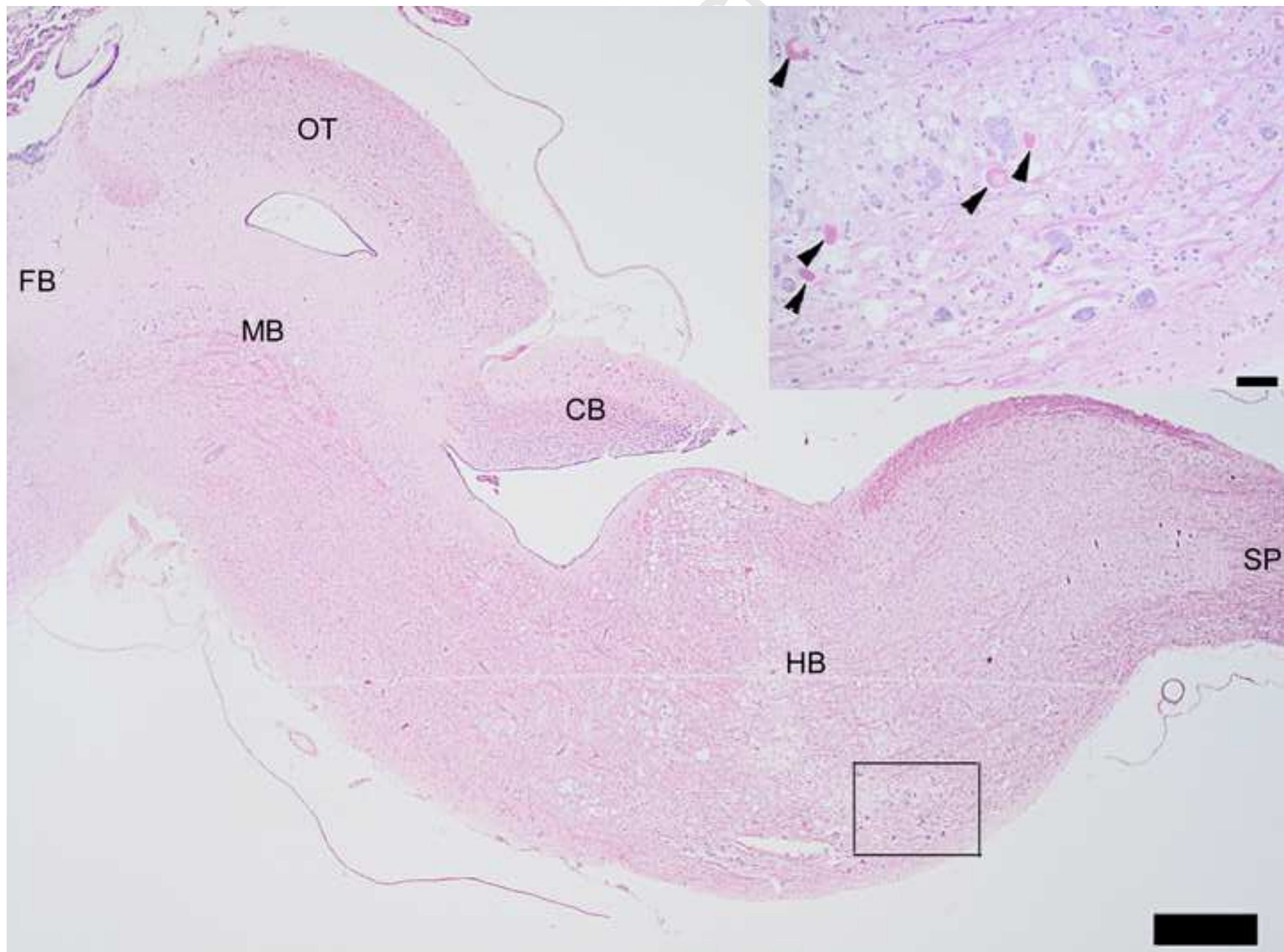

Figure 4 colour

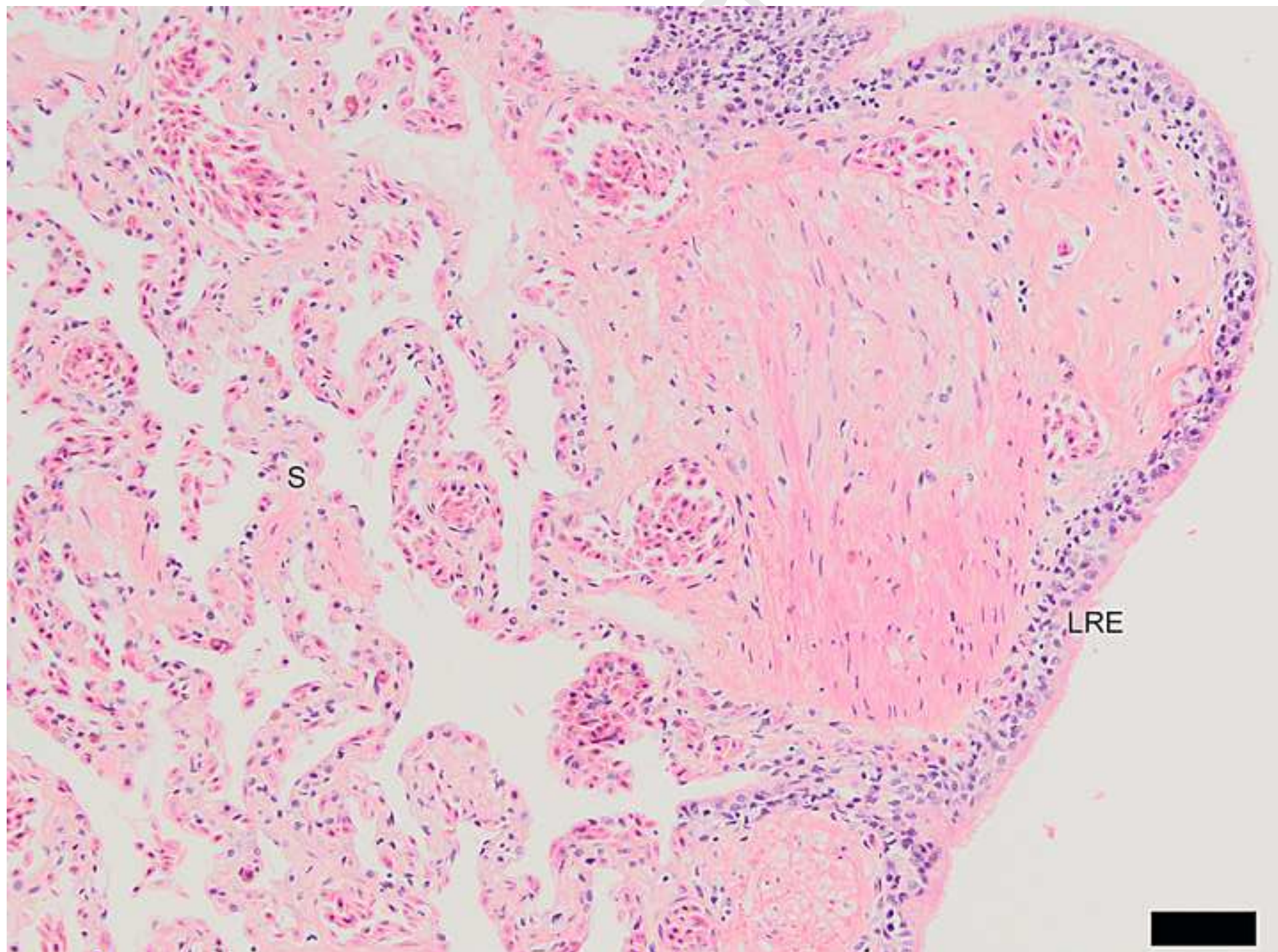

Figure 5 colour

