

Queensland University of Technology Brisbane Australia

This is the author's version of a work that was submitted/accepted for publication in the following source:

Izatt, Maree T., Adam, Clayton J., Verzin, Eugene J., Labrom, Robert D., & Askin, Geoffrey N. (2012) CT and radiographic analysis of sagittal profile changes after thoracoscopic anterior scoliosis surgery. *Scoliosis*, *7*(15).

This file was downloaded from: http://eprints.qut.edu.au/53411/

© Copyright 2012 Izatt et al. ; licensee BioMed Central Ltd.

Biomed Central is an Open Access Publisher. Authors of articles published in Scoliosis retain the copyright of their articles and are free to reproduce and disseminate their work (for further details, see the BioMed Central copyright and license agreement).

Notice: Changes introduced as a result of publishing processes such as copy-editing and formatting may not be reflected in this document. For a definitive version of this work, please refer to the published source:

http://dx.doi.org/10.1186/1748-7161-7-15

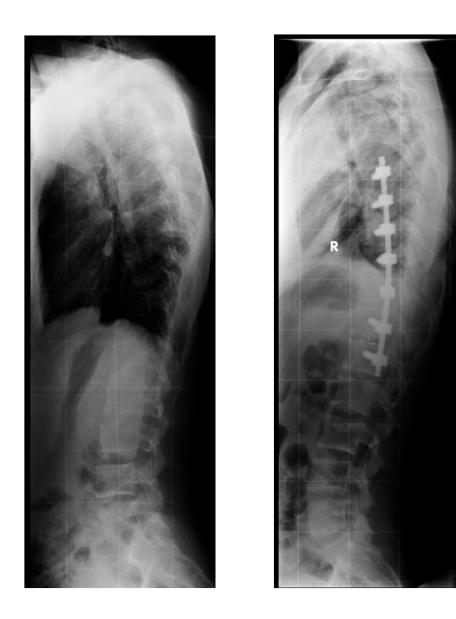

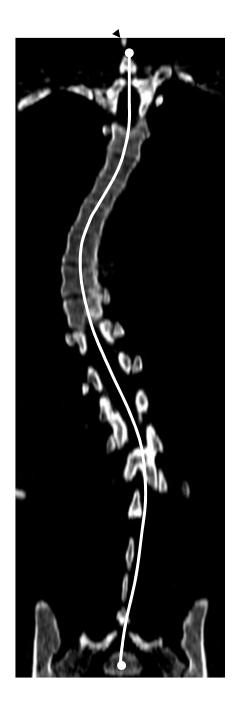

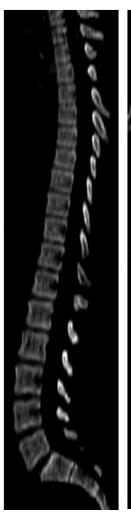

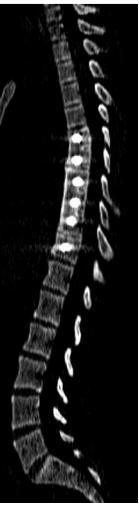

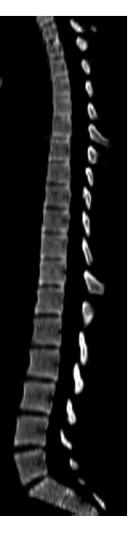

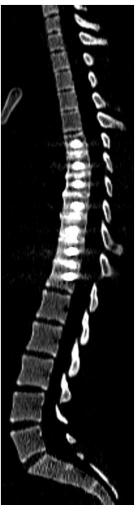

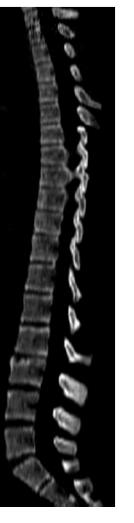

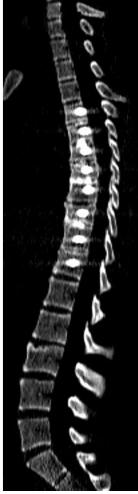

11.11





